

BRS
BOARD REVIEW SERIES

Cell Biology & Histology

SIXTH EDITION

Leslie P. Gartner

James L. Hiatt

Judy M. Strum

Free online access offers greater study flexibility

Outline format highlights the most tested topics for Step 1

More than 300 board-style questions to help test your memorization and mastery



Wolters Kluwer | Lippincott
Health Williams & Wilkins



Cell Biology and Histology

SIXTH EDITION

Leslie P. Gartner, PhD

Professor of Anatomy (Retired)
Department of Biomedical Sciences
University of Maryland Dental School
Baltimore, Maryland

James L. Hiatt, PhD

Professor Emeritus
Department of Biomedical Sciences
University of Maryland Dental School
Baltimore, Maryland

Judy M. Strum, PhD

Professor (Retired)
Department of Anatomy and Neurobiology
University of Maryland School of Medicine
Baltimore, Maryland



Wolters Kluwer | Lippincott Williams & Wilkins

Health

Philadelphia • Baltimore • New York • London
Buenos Aires • Hong Kong • Sydney • Tokyo

Acquisitions Editor: Crystal Taylor
Product Managers: Catherine Noonan and Stacey Sebring
Vendor Manager: Alicia Jackson
Designer: Holly McLaughlin
Compositor: Aptara, Inc.

Copyright © 2011 Lippincott Williams & Wilkins

351 West Camden Street
Baltimore, MD 21201

Two Commerce Square, 2001 Market Street
Philadelphia, PA 19103

All rights reserved. This book is protected by copyright. No part of this book may be reproduced in any form or by any means, including photocopying, or utilized by any information storage and retrieval system without written permission from the copyright owner.

The publisher is not responsible (as a matter of product liability, negligence, or otherwise) for any injury resulting from any material contained herein. This publication contains information relating to general principles of medical care that should not be construed as specific instructions for individual patients. Manufacturers' product information and package inserts should be reviewed for current information, including contraindications, dosages, and precautions.

Printed in the United States of America

First Edition, 1988

Second Edition, 1993

Third Edition, 1998

Fourth Edition, 2003

Fifth Edition, 2007

Korean Translation, 2005, published by ShinHeung Medscience, Inc.

Spanish Translation, 2008, published by Lippincott Williams & Wilkins

Library of Congress Cataloging-in-Publication Data

Gartner, Leslie P., 1943-

Cell biology and histology / Leslie P. Gartner, James L. Hiatt, Judy M. Strum. — 6th ed.

p. ; cm. — (Board review series)

Includes bibliographical references and index.

Summary: "BRS Cell Biology and Histology is an outline-format review for USMLE and course exams, with review questions at the end of each chapter and a comprehensive USMLE-format examination at the end of the book. Each chapter also features a high-yield section on clinical correlations. The book is concise and well illustrated, with line drawings and electron micrographs"—Provided by publisher.

ISBN 978-1-60831-321-1 (pbk. : alk. paper) 1. Histology—Outlines, syllabi, etc. 2. Cytology—Outlines, syllabi, etc. I. Hiatt, James L., 1934- II. Strum, Judy M. (Judy May) III. Title. IV. Series: Board review series.

[DNLM: 1. Histological Techniques—Outlines. 2. Cytological Techniques—Outlines. QS 18.2 G244c 2011]

QM553.G37 2011

611'.018—dc22

2010018178

DISCLAIMER

Care has been taken to confirm the accuracy of the information present and to describe generally accepted practices. However, the authors, editors, and publisher are not responsible for errors or omissions or for any consequences from application of the information in this book and make no warranty, expressed or implied, with respect to the currency, completeness, or accuracy of the contents of the publication. Application of this information in a particular situation remains the professional responsibility of the practitioner; the clinical treatments described and recommended may not be considered absolute and universal recommendations.

The authors, editors, and publisher have exerted every effort to ensure that drug selection and dosage set forth in this text are in accordance with the current recommendations and practice at the time of publication. However, in view of ongoing research, changes in government regulations, and the constant flow of information relating to drug therapy and drug reactions, the reader is urged to check the package insert for each drug for any change in indications and dosage and for added warnings and precautions. This is particularly important when the recommended agent is a new or infrequently employed drug.

Some drugs and medical devices presented in this publication have Food and Drug Administration (FDA) clearance for limited use in restricted research settings. It is the responsibility of the health care provider to ascertain the FDA status of each drug or device planned for use in their clinical practice.

To purchase additional copies of this book, call our customer service department at (800) 638-3030 or fax orders to (301) 223-2320. International customers should call (301) 223-2300.

Visit Lippincott Williams & Wilkins on the Internet: <http://www.lww.com>. Lippincott Williams & Wilkins customer service representatives are available from 8:30 am to 6:00 pm, EST.



Preface

We were very pleased with the reception of the fifth edition of this book, as well as with the many favorable comments we received from students who used it in preparation for the USMLE Step 1 or as an outline and study guide for their histology and/or cell biology courses in professional schools or undergraduate colleges.

All of the chapters have been revised and updated to incorporate current information, and we have attempted to refine the content of the text to present material emphasized on National Board Examinations as succinctly as possible while still retaining the emphasis on the relationship between cell structure and function through the vehicle of cell and molecular biology. A tremendous amount of material has been compressed into a concise but highly comprehensive presentation, using some new and revised illustrations. The relevancy of cell biology and histology to clinical practice is illustrated by the presence of clinical considerations within each chapter as appropriate.

The greatest change that occurred in the evolution of this book from its previous edition is that we have enhanced the art program by adding four color art to the figures, inserted four color summarizing photomicrographs, as well as numerous electron micrographs to illustrate the histological structures that we discuss in the various chapters.

As always, we welcome comments, suggestions, and constructive criticism of this book. These may be addressed at LWW.com.

Leslie P. Gartner, PhD
James L. Hiatt, PhD
Judy M. Strum, PhD



Acknowledgments

We thank the following individuals for their help and support during the preparation of this book: Crystal Taylor, our acquisition editor; and Catherine Noonan and Stacey Sebring, our product managers, who helped us weave all of the loose ends into a seamless whole.

Contents

Preface iii

Acknowledgments iv

1. PLASMA MEMBRANE

1

- I. Overview—The Plasma Membrane (Plasmalemma; Cell Membrane) 1
- II. Fluid Mosaic Model of the Plasma Membrane 1
- III. Plasma Membrane Transport Processes 4
- IV. Cell-to-Cell Communication 7
- V. Plasmalemma–Cytoskeleton Association 9

Review Test 11

Answers and Explanations 13

2. NUCLEUS

14

- I. Overview—The Nucleus 14
- II. Nuclear Envelope 14
- III. Nucleolus 16
- IV. Nucleoplasm 17
- V. Chromatin 17
- VI. Chromosomes 18
- VII. DNA 19
- VIII. RNA 20
- IX. Cell Cycle 23
- X. Apoptosis (Programmed Cell Death) 26
- XI. Meiosis 26

Review Test 29

Answers and Explanations 31

3. CYTOPLASM AND ORGANELLES

32

- I. Overview—The Cytoplasm 32
- II. Structural Components 32
- III. Interactions Among Organelles 45

Review Test 53

Answers and Explanations 55

4. EXTRACELLULAR MATRIX **56**

- I. Overview—The Extracellular Matrix 56
- II. Ground Substance 56
- III. Fibers 59

Review Test 64

Answers and Explanations 66

5. EPITHELIA AND GLANDS **67**

- I. Overview—Epithelia 67
- II. Lateral Epithelial Surfaces 69
- III. Basal Epithelial Surfaces 71
- IV. Apical Epithelial Surfaces 72
- V. Glands 73

Review Test 76

Answers and Explanations 78

6. CONNECTIVE TISSUE **79**

- I. Overview—Connective Tissue 79
- II. Extracellular Matrix 79
- III. Connective Tissue Cells 80
- IV. Classification of Connective Tissue 86

Review Test 89

Answers and Explanations 91

7. CARTILAGE AND BONE **92**

- I. Overview—Cartilage 92
- II. Bone 95
- III. Joints 105

Review Test 106

Answers and Explanations 108

8. MUSCLE **109**

- I. Overview—Muscle 109
- II. Structure of Skeletal Muscle 109
- III. Contraction of Skeletal Muscle 114
- IV. Innervation of Skeletal Muscle 116
- V. Cardiac Muscle 117
- VI. Smooth Muscle 120
- VII. Contractile Nonmuscle Cells 122

Review Test 123

Answers and Explanations 125

9. NERVOUS SYSTEM **126**

- I. Overview—Nervous System 126
- II. Histogenesis of the Nervous System 126
- III. Cells of Nervous System 127
- IV. Synapses 132
- V. Nerve Fibers 134
- VI. Nerves 136
- VII. Ganglia 137
- VIII. Histophysiology of Nervous System 138
- IX. Somatic Nervous System and Autonomic Nervous System (ANS) 139
- X. CNS 140
- XI. Degeneration and Regeneration of Nerve Tissue 141

Review Test 144

Answers and Explanations 146

10. BLOOD AND HEMOPOIESIS **148**

- I. Overview—Blood 148
- II. Blood Constituents 148
- III. Blood Coagulation 153
- IV. Bone Marrow 154
- V. Prenatal Hemopoiesis 155
- VI. Postnatal Hemopoiesis 155
- VII. Hemopoietic Growth Factors (Colony-Stimulating Factors [CSFs]) 159

Review Test 160

Answers and Explanations 162

11. CIRCULATORY SYSTEM **163**

- I. Overview—Blood Vascular System 163
- II. Overview—Lymphatic Vascular System 173

Review Test 174

Answers and Explanations 176

12. LYMPHOID TISSUE **178**

- I. Overview—The Lymphoid (Immune) System 178
- II. Cells of the Immune System 179
- III. Antigen Presentation and the Role of MHC Molecules 185
- IV. Immunoglobulins 186
- V. Diffuse Lymphoid Tissue 187
- VI. Lymphoid Organs 188

Review Test 193

Answers and Explanations 195

13. ENDOCRINE SYSTEM **196**

- I. Overview—The Endocrine System 196
- II. Hormones 196
- III. Overview—Pituitary Gland (Hypophysis) 196
- IV. Overview—Thyroid Gland 201
- V. Parathyroid Glands 206
- VI. Overview—Adrenal (Suprarenal) Glands 207
- VII. Pineal Gland (Pineal Body, Epiphysis) 211

Review Test 212

Answers and Explanations 214

14. SKIN **215**

- I. Overview—The Skin 215
- II. Epidermis 215
- III. Dermis 220
- IV. Glands in the Skin 220
- V. Hair Follicle and Arrector Pili Muscle 222
- VI. Nails 223

Review Test 225

Answers and Explanations 227

15. RESPIRATORY SYSTEM **228**

- I. Overview—The Respiratory System 228
- II. Conducting Portion of the Respiratory System 228
- III. Overview—Respiratory Portion of the Respiratory System 233
- IV. Lung Lobules 239
- V. Pulmonary Vascular Supply 239
- VI. Pulmonary Nerve Supply 240

Review Test 241

Answers and Explanations 243

16. DIGESTIVE SYSTEM: ORAL CAVITY AND ALIMENTARY TRACT **244**

- I. Overview—The Digestive System 244
- II. Oral Region 244
- III. Divisions of the Alimentary Canal 248
- IV. Digestion and Absorption 257

Review Test 259

Answers and Explanations 261

17. DIGESTIVE SYSTEM: GLANDS **262**

- I. Overview—Extrinsic Glands of the Digestive System 262
- II. Major Salivary Glands 262
- III. Overview—Pancreas 263
- IV. Liver 266
- V. Gallbladder 270

Review Test 272

Answers and Explanations 274

18. THE URINARY SYSTEM **275**

- I. Overview—The Urinary System 275
- II. Kidneys 275
- III. Uriniferous Tubules 276
- IV. Renal Blood Circulation 284
- V. Regulation of Urine Concentration 286
- VI. Excretory Passages 287

Review Test 291

Answers and Explanations 293

19. FEMALE REPRODUCTIVE SYSTEM **294**

- I. Overview—Female Reproductive System 294
- II. Ovaries 294
- III. Oviducts (Fallopian Tubes) 299
- IV. Uterus 300
- V. Cervix 303
- VI. Fertilization and Implantation 303
- VII. Placenta 304
- VIII. Vagina 305
- IX. External Genitalia (Vulva) 305
- X. Mammary Glands 305

Review Test 308

Answers and Explanations 310

20. MALE REPRODUCTIVE SYSTEM **311**

- I. Overview—Male Reproductive System 311
- II. Testes 311
- III. Genital Ducts 318
- IV. Accessory Genital Glands 320
- V. Penis 322

Review Test 323

Answers and Explanations 325

21. SPECIAL SENSES**326**

- I. Overview—Special Sense Receptors 326
- II. Specialized Diffuse Receptors 326
- III. Sense of Sight—Eye 328
- IV. Sense of Hearing—Ear (Vestibulocochlear Apparatus) 337

Review Test 343**Answers and Explanations 345*****Comprehensive Examination 346******Index 365***

I. OVERVIEW—THE PLASMA MEMBRANE (PLASMALEMMMA; CELL MEMBRANE)

A. Structure. The plasma membrane is approximately 7.5 nm thick and consists of two leaflets, known as the **lipid bilayer** that houses associated **integral** and **peripheral proteins**.

1. The **inner leaflet** of the plasma membrane faces the cytoplasm, and the **outer leaflet** faces the extracellular environment.
2. When examined by transmission electron microscopy (TEM), the plasma membrane displays a trilaminar (**unit membrane**) structure.

B. Function

1. The plasma membrane envelops the cell and maintains its structural and functional integrity.
2. It acts as a **semipermeable** membrane between the cytoplasm and the external environment.
3. It permits the cell to recognize macromolecules and other cells as well as to be recognized by other cells.
4. It participates in the transduction of extracellular signals into intracellular events.
5. It assists in controlling interaction between cells.
6. It maintains an electrical potential difference between the cytoplasmic and extracellular sides.

II. FLUID MOSAIC MODEL OF THE PLASMA MEMBRANE

A. The **lipid bilayer** (Figures 1.1, 1.2, and 1.3) is freely permeable to small, lipid-soluble, nonpolar molecules but is impermeable to charged ions.

1. **Molecular structure.** The lipid bilayer is composed of phospholipids, glycolipids, and cholesterol, of which, in most cells, phospholipids constitute the highest percentage.
 - a. **Phospholipids** are **amphipathic** molecules, consisting of one **polar (hydrophilic)** head and two **nonpolar (hydrophobic)** fatty acyl tails, one of which is usually unsaturated.
 - b. The two leaflets are not identical; instead the distribution of the various types of phospholipids is asymmetrical.
 - (1) The **polar head** of each molecule faces the membrane surface, whereas the **tails** project into the interior of the membrane, facing each other.
 - (2) The **tails** of the two leaflets are mostly 16–18 carbon chain fatty acids, and they form weak **noncovalent** bonds that attach the two leaflets to each other.
 - c. **Glycolipids** are restricted to the extracellular aspect of the outer leaflet. **Polar carbohydrate residues** of glycolipids extend from the outer leaflet into the extracellular space and form part of the **glycocalyx**.

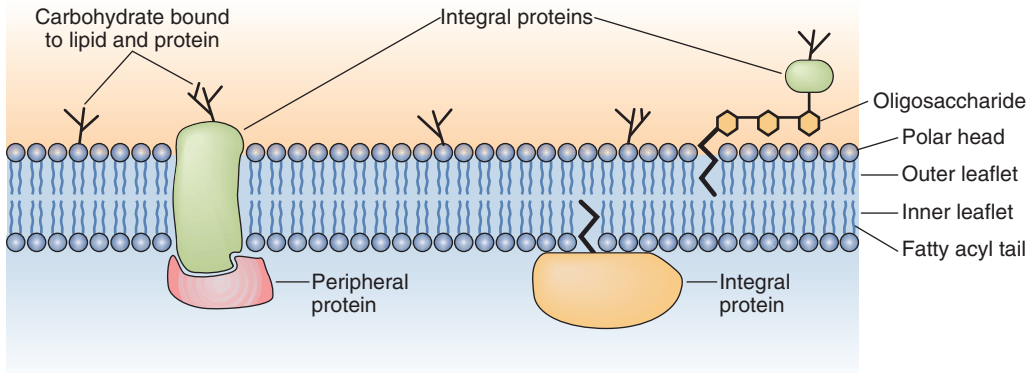

FIGURE 1.1. The plasma membrane showing the outer (*top*) and inner (*bottom*) leaflets of the unit membrane. The hydrophobic fatty acyl tails and the polar heads of the phospholipids constitute the lipid bilayer. Integral proteins are embedded in the lipid bilayer. Peripheral proteins are located primarily on the cytoplasmic aspect of the inner leaflet and are attached by noncovalent interactions to integral proteins.

- d. Cholesterol, constituting 2% of plasmalemma lipids, is present in both leaflets, and helps maintain the structural integrity of the membrane.
 - e. Cholesterol and phospholipids can form microdomains, known as **lipid rafts**, that can affect the movement of integral proteins of the plasmalemma.
2. **Fluidity** of the lipid bilayer is crucial to **exocytosis, endocytosis, membrane trafficking, and membrane biogenesis**.

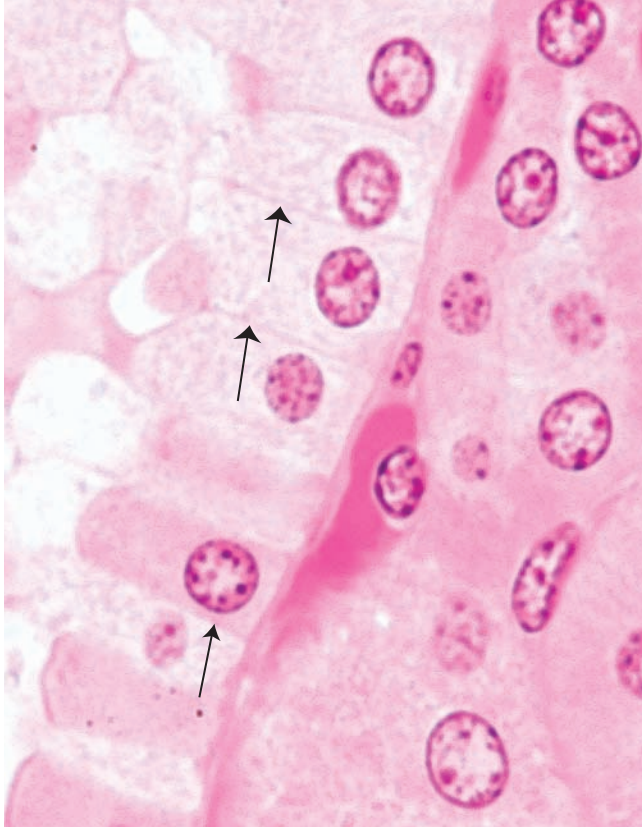

FIGURE 1.2. Photomicrograph of a collecting duct of the kidney displaying tall columnar cells. The arrows indicate the cell membranes where two cells contact each other ($\times 1,323$).

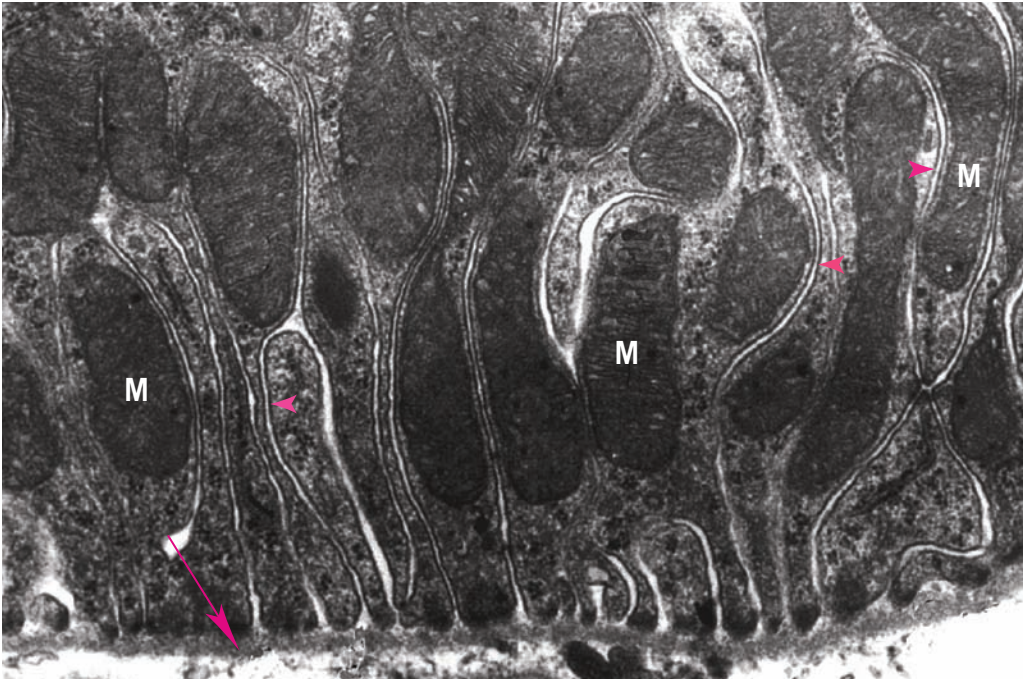

FIGURE 1.3. Transmission electron micrograph of the basal region of a columnar cell from a kidney-collecting tubule. The basal cell membrane forms numerous complex folds to increase its surface area. M, mitochondria; red arrowheads, plasmalemma; red arrow, basal lamina ($\times 28,435$).

- a. Fluidity **increases** with increased temperature and with decreased saturation of the fatty acyl tails.
- b. Fluidity **decreases** with an increase in the membrane's cholesterol content.

B. Membrane proteins (see Figure 1.1) include integral proteins and peripheral proteins and, in most cells, constitute approximately 50% of the plasma membrane composition.

1. Integral proteins are dissolved in the lipid bilayer.

a. **Transmembrane proteins** span the entire thickness of the plasma membrane and **may** function as membrane **receptors**, **enzymes**, **cell adhesion molecules**, **cell recognition proteins**, molecules that function in **message transduction**, and **transport proteins**.

(1) Most transmembrane proteins are **glycoproteins**.

(2) Transmembrane proteins are **amphipathic** and contain **hydrophilic** and **hydrophobic** amino acids, some of which interact with the hydrocarbon tails of the membrane phospholipids.

(3) Most transmembrane proteins are folded so that they pass back and forth across the plasmalemma; therefore, they are also known as **multipass proteins**.

b. Integral proteins may also be anchored to the inner (or occasionally outer) leaflet via fatty acyl or prenyl groups.

c. In freeze-fracture preparations, integral proteins remain preferentially attached to the **P-face**, the outer (protoplasmic face) surface of the inner leaflet, rather than the **E-face** (extracellular face) (Figure 1.4).

2. Peripheral proteins do not extend into the lipid bilayer.

a. These proteins are located on the cytoplasmic aspect of the inner leaflet.

b. The outer leaflets of some cells possess covalently linked glycolipids to which peripheral proteins are anchored; these peripheral proteins thus project into the **extracellular space**.

c. Peripheral proteins bind to the phospholipid polar groups or integral proteins of the membrane via noncovalent interactions.

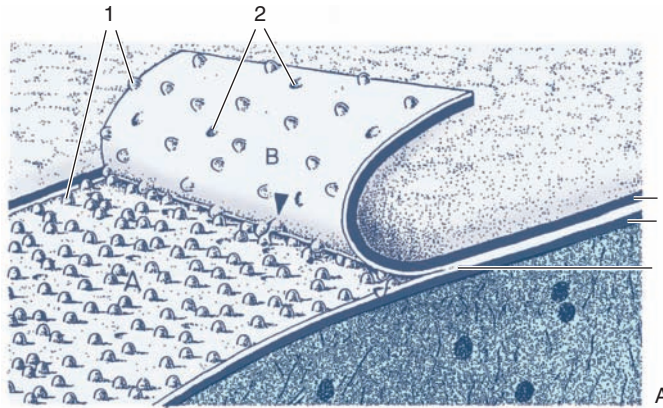

FIGURE 1.4. Freeze-fracturing cleaves the plasma membrane (5). The impressions (2) of the transmembrane proteins are evident on the E-face between the inner (3) and outer leaflets (4). The integral proteins (1) remain preferentially attached to the P-face (A), the external surface of the inner leaflet; fewer proteins remain associated with the E-face (B), the internal surface of the outer leaflet. The arrowhead indicates a transmembrane protein attached to both E-face and P-face. (Reprinted with permission from Krstic RV: *Ultrastruktur der Saugtierzelle*. Berlin, Germany, Springer Verlag, 1976, p 177.)

- d. They usually function as electron carriers (e.g., cytochrome c) part of the **cytoskeleton** or as part of an **intracellular second messenger system**.
- e. They include a group of anionic, calcium-dependent, lipid-binding proteins known as **annexins**, which act to modify the relationships of other peripheral proteins with the lipid bilayer and also to function in membrane trafficking and the formation of ion channels; **synapsin I**, which binds synaptic vesicles to the cytoskeleton; and **spectrin**, which stabilizes cell membranes of erythrocytes.

3. Functional characteristics of membrane proteins

- a. The **lipid-to-protein ratio** (by weight) in plasma membranes ranges from 1:1 in most cells to as much as 4:1 in myelin.
- b. Some membrane proteins **diffuse laterally** in the lipid bilayer; others are **immobile** and are held in place by cytoskeletal components.

C. Glycocalyx (cell coat), located on the outer surface of the outer leaflet of the plasmalemma, varies in appearance (fuzziness) and thickness (up to 50 nm).

1. **Composition.** The glycocalyx consists of polar oligosaccharide side chains linked covalently to most proteins and some lipids (glycolipids) of the plasmalemma. It also contains **proteoglycans** (**glycosaminoglycans** bound to integral proteins).
2. **Function**
 - a. The glycocalyx aids in **attachment** of some cells (e.g., fibroblasts but not epithelial cells) to extracellular matrix components.
 - b. It **binds** antigens and enzymes to the cell surface.
 - c. It facilitates **cell-cell recognition** and **interaction**.
 - d. It **protects cells** from injury by preventing contact with inappropriate substances.
 - e. It assists T cells and antigen-presenting cells in **aligning** with each other in the proper fashion and aids in preventing inappropriate enzymatic cleavage of receptors and ligands.
 - f. In blood vessels, it lines the endothelial surface to decrease frictional forces as the blood rushes by and it also diminishes loss of fluid from the vessel.

III. PLASMA MEMBRANE TRANSPORT PROCESSES

These processes include transport of a single molecule (**uniport**) or cotransport of two different molecules in the same (**symport**) or opposite (**antiport**) direction.

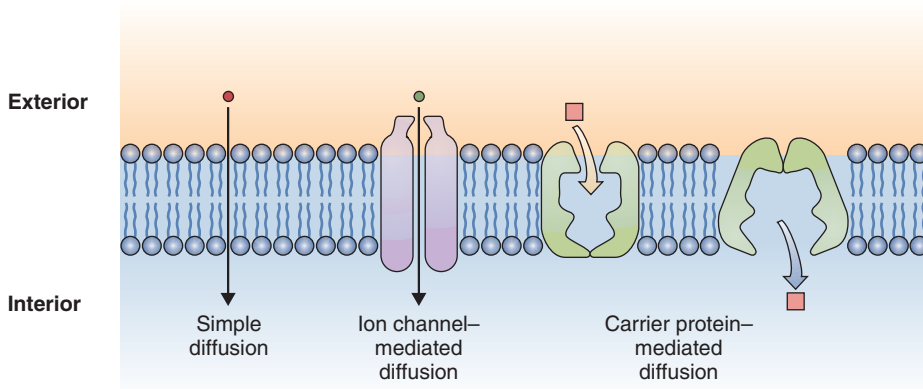

FIGURE 1.5. Passive transport of molecules across plasma membranes by simple diffusion (*left*) and by either of the two types of facilitated diffusion mediated by ion channel proteins (*center*) and carrier proteins (*right*).

A. Passive transport (Figure 1.5) includes **simple** and **facilitated diffusion**. Neither of these processes requires energy because molecules move across the plasma membrane **down a concentration or electrochemical gradient**.

1. **Simple diffusion** transports small nonpolar molecules (e.g., O_2 and N_2) and small, uncharged, polar molecules (e.g., H_2O , CO_2 , and glycerol). It exhibits little specificity, and the diffusion rate is proportional to the concentration gradient of the diffusing molecule.
2. **Facilitated diffusion** occurs via **ion channels** and/or **carrier proteins**, structures that exhibit **specificity** for the transported molecules. Not only is it faster than simple diffusion but it is also responsible for providing a pathway for ions and large polar molecules to traverse membranes that would otherwise be impermeable to them.
 - a. **Ion channel proteins** are multipass transmembrane proteins that form small aqueous pores across membranes through which specific small water-soluble molecules and ions pass down an electrochemical gradient (**passive transport**).
 - b. **Aquaporins** are channels designed for the rapid transport of water across the cell membrane without permitting an accompanying flow of protons to pass through the channels. They accomplish this by forcing the water molecules to flip-flop halfway down the channel, so that water molecules enter aquaporins with their oxygen leading into the channel and leave with their oxygen trailing the hydrogen atoms.
 - c. **Carrier proteins** are multipass transmembrane proteins that undergo reversible conformational changes to transport specific molecules across the membrane; these proteins function in both passive transport and **active transport**.

CLINICAL CONSIDERATIONS

Cystinuria is a hereditary condition caused by abnormal carrier proteins that are unable to remove cystine from the urine, resulting in the formation of kidney stones.

B. Active transport is an **energy-requiring process** that transports a molecule **against** an electrochemical gradient via carrier proteins.

1. Na^+-K^+ pump

- a. **Mechanism.** The Na^+-K^+ pump involves the **antiport** transport of Na^+ and K^+ ions mediated by the carrier protein, **Na^+-K^+ adenosine triphosphatase (ATPase)**.
 - (1) Three Na^+ ions are pumped **out** of the cell and two K^+ ions are pumped **into** the cell.
 - (2) The hydrolysis of a single ATP molecule by the Na^+-K^+ ATPase is required to transport five ions.

b. Function

- (1) The primary function is to **maintain constant cell volume** by decreasing the intracellular ion concentration (and thus the osmotic pressure) and increasing the extracellular ion concentration, thus decreasing the flow of water into the cell.
 - (2) The $\text{Na}^+ - \text{K}^+$ pump also plays a minor role in the maintenance of a **potential difference** across the plasma membrane.
2. **Glucose transport** involves the **symport** movement of glucose across an epithelium (**transepithelial transport**). Transport is frequently powered by an electrochemical Na^+ gradient, which drives carrier proteins located at specific regions of the cell surface.
 3. **ATP-binding cassette transporters (ABC-transporters)** are transmembrane proteins that have two domains, the intracellularly facing **nucleotide-binding domain (ATP binding domain)** and the **membrane-spanning domain (transmembrane domain)**. In eukaryotes, ABC-transporters function in exporting materials, such as toxins and drugs, from the cytoplasm into the extracellular space, using ATP as an energy source. ABC-transporters may have additional functions, such as those of the placenta, which presumably protect the developing fetus from **xenobiotics**, macromolecules such as antibiotics, not manufactured by cells of the mother.

**CLINICAL
CONSIDERATIONS**

Multidrug-resistant proteins (MDR proteins) are **ABC-transporters** that are present in certain cancer cells that are able to transport the cytotoxic drugs administered to treat the malignancy. It has been shown that in more than one-third of the cancer patients, the malignant cells develop MDR proteins that interfere with the treatment modality being used.

C. Facilitated diffusion of ions can occur via ion channel proteins or ionophores.

1. Selective ion channel proteins permit only certain ions to traverse them.
 - a. **K^+ leak channels** are the most common ion channels. These channels are ungated and leak K^+ , the ions most responsible for establishing a potential difference across the plasmalemma.
 - b. **Gated ion channels** open only transiently in response to various stimuli. They include the following types:
 - (1) **Voltage-gated channels** open when the potential difference across the membrane changes (e.g., voltage-gated Na^+ channels, which function in the generation of action potentials; see Chapter 9 VIII B 1 e).
 - (2) **Mechanically gated channels** open in response to a mechanical stimulus (e.g., the tactile response of the hair cells in the inner ear).
 - (3) **Ligand-gated channels** open in response to the binding of a **signaling molecule** or **ion**. These channels include neurotransmitter-gated channels, nucleotide-gated channels, and G protein-gated K^+ channels of cardiac muscle cells.

**CLINICAL
CONSIDERATIONS**

Ligand-gated ions channels are probably the location where anesthetic agents act to block the spread of action potentials.

2. **Ionophores** are lipid-miscible molecules that form a complex with ions and insert into the lipid bilayer to transport those ions across the membrane. There are two ways in which they perform this function:
 - a. They enfold the ion and pass through the lipid bilayer.
 - b. They insert into the cell membrane to form an ion channel whose lumen is hydrophilic.

Ionophores are frequently fed to cattle and poultry as antibiotic agents and growth-enhancing substances.

IV. CELL-TO-CELL COMMUNICATION

A. Signaling molecules, secreted by signaling cells, bind to receptor molecules of target cells, and in this fashion, these molecules function in cell-to-cell communication in order to coordinate cellular activities. Examples of such signaling molecules that effect communications include neurotransmitters, which are released into the synaptic cleft (see Chapter 8 IV A 1 b; Chapter 9 IV B 5); endocrine hormones, which are carried in the bloodstream and act on distant target cells; and hormones released into the intercellular space, which act on nearby cells (**paracrine hormones**) or on the releasing cell itself (**autocrine hormones**).

1. **Lipid-soluble signaling molecules** penetrate the plasma membrane and bind to *receptors within the cytoplasm* or inside the **nucleus**, activating intracellular messengers. Examples include hormones that influence gene transcription.
2. **Hydrophilic signaling molecules** bind to and activate **cell-surface receptors** (as do some lipid-soluble signaling molecules) and have diverse physiologic effects (see Chapter 13). Examples include neurotransmitters and numerous hormones (e.g., serotonin, thyroid-stimulating hormone, insulin).

B. Membrane receptors are primarily integral membrane glycoproteins. They are embedded in the lipid bilayer and have three domains, an **extracellular domain** that protrudes into the extracellular space and has binding sites for the signaling molecule, a **transmembrane domain** that passes through the lipid bilayer, and an intracellular domain that is located on the cytoplasmic aspect of the lipid bilayer and contacts either peripheral proteins or cellular organelles, thereby **transducing** the extracellular contact into an intracellular event.

CLINICAL CONSIDERATIONS

Venoms, such as those of some poisonous snakes, **inactivate acetylcholine receptors** of skeletal muscle sarcolemma at neuromuscular junctions.

Autoimmune diseases may lead to the production of antibodies that specifically **bind to and activate certain plasma membrane receptors**. An example is **Graves disease** (hyperthyroidism) (see Chapter 13 IV B).

1. Function

- a. Membrane receptors **control plasmalemma permeability** by regulating the conformation of ion channel proteins.
- b. They **regulate the entry of molecules** into the cell (e.g., the delivery of cholesterol via low-density lipoprotein receptors).
- c. They **bind extracellular matrix molecules** to the cytoskeleton via **integrins**, which are essential for cell-matrix interactions.
- d. They **act as transducers** to translate extracellular events into an intracellular response via the second messenger systems.
- e. They permit pathogens that mimic normal ligands to enter cells.

2. Types of membrane receptors

- a. **Channel-linked receptors** bind a signaling molecule that temporarily opens or closes the gate, permitting or inhibiting the movement of ions across the cell membrane. Examples include **nicotinic acetylcholine receptors** on the muscle-cell sarcolemma at the myoneural junction (see Chapter 8 IV A).
- b. **Catalytic receptors** are single-pass transmembrane proteins.
 - (1) Their extracellular moiety is a receptor and their **cytoplasmic component** is a protein kinase.
 - (2) Some catalytic receptors lack an extracytoplasmic moiety and as a result are continuously activated; such defective receptors are coded for by some **oncogenes**.
 - (3) Examples of catalytic receptors include the following:
 - (a) **Insulin**, which binds to its receptor, which **autophosphorylates**. The cell then takes up the insulin-receptor complex by **endocytosis**, enabling the complex to function within the cell.

- (b) **Growth factors** (e.g., epidermal growth factor, platelet-derived growth factor) bind to specific catalytic receptors and induce mitosis.
- c. **G protein–linked receptors** are transmembrane proteins associated with an ion channel or with an enzyme that is bound to the cytoplasmic surface of the cell membrane.
- (1) These receptors interact with **heterotrimeric G protein** (guanosine triphosphate [GTP]-binding regulatory protein) after binding of a signaling molecule. The heterotrimeric G protein is composed of three subunits: α and β and γ complex. The binding of the signaling molecule causes either
- (a) the dissociation of the α subunit from the β and γ complex where the α subunit interacts with its target or
 - (b) the three subunits do not dissociate, but either the α subunit and/or the β and γ complex become activated and can interact with their targets.
- This interaction results in the activation of **intracellular second messengers**, the most common of which are cyclic adenosine monophosphate (**cAMP**), Ca^{2+} , and the **inositol phospholipid–signaling pathway**.
- (2) Examples include the following:
- (a) **Heterotrimeric G proteins** (Table 1.1), which are folded in such a fashion that they make seven passes as they penetrate the cell membrane. These are stimulatory G protein (G_s) (Figure 1.6), inhibitory G protein (G_i), phospholipase C activator G protein (G_q), olfactory-specific G protein (G_{olf}), transducin (G_t), G_o which acts to open K^+ channels and closes Ca^{2+} channels, and $G_{12/13}$ which controls the formation of the actin component of the cytoskeleton and facilitates migration of the cell.
 - (b) **Monomeric G proteins (low-molecular-weight G proteins)** are small single-chain proteins that also function in signal transduction.
 1. Various subtypes resemble Ras, Rho, Rab, and ARF proteins.
 2. These proteins are involved in pathways that regulate cell proliferation and differentiation, protein synthesis, attachment of cells to the extracellular matrix, exocytosis, and vesicular traffic.

table 1.1 Functions and Examples of Heterotrimeric G Proteins

Type	Function	Result	Examples
G_s	Activates adenylate cyclase, leading to formation of cAMP	Activation of protein kinases	Binding of epinephrine to β -adrenergic receptors increases cAMP levels in cytosol
G_i	Inhibits adenylate cyclase, preventing formation of cAMP	Protein kinases remain inactive	Binding of epinephrine to α_2 -adrenergic receptors decreases cAMP levels in cytosol
G_q	Activates phospholipase C, leading to formation of inositol triphosphate and diacylglycerol	Influx of Ca^{2+} into cytosol and activation of protein kinase C	Binding of antigen to membrane-bound IgE causes the release of histamine by mast cells
G_o	Opens K^+ channels and closes Ca^{2+} channels	Inhibits adenylate cyclase Influx of K^+ and limits Ca^{2+} movement	Inducing contraction of smooth muscle
G_{olf}	Activates adenylate cyclase in olfactory neurons	Opens cAMP-gated Na^+ channels	Binding of odorant to G protein–linked receptors initiates generation of nerve impulse
G_t	Activates cGMP phosphodiesterase in rod cell membranes, leading to hydrolysis of cGMP	Hyperpolarization of rod cell membrane	Photon activation of rhodopsin causes rod cells to fire
$G_{12/13}$	Activates Rho family of guanosine triphosphatases	Regulates cytoskeleton assembly by controlling actin formation	Facilitating cellular migration

cAMP, cyclic adenosine monophosphate; cGMP, cyclic guanosine monophosphate; IgE, immunoglobulin E.

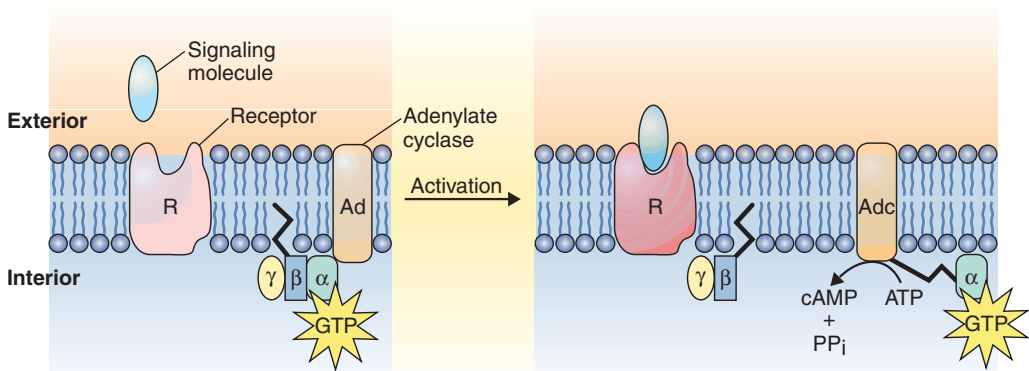

FIGURE 1.6. Functioning of G_s protein-linked receptors. The signaling molecule binds to the receptor, which causes the α -subunit of the G_s protein to bind guanosine triphosphate (GTP) and dissociate from the β and γ subunits. Activation of adenylate cyclase by the GTP- α -subunit complex stimulates synthesis of cyclic adenosine monophosphate (cAMP), one of the most common intracellular messengers.

CLINICAL CONSIDERATIONS

Cholera toxin is an exotoxin produced by the bacterium *Vibrio cholerae* that alters G_s protein so that it is unable to hydrolyze its GTP molecule. As a result, cAMP levels increase in the surface-absorptive cells of the intestine, leading to excessive loss of electrolytes and water and severe diarrhea.

Pertussis toxin, the product of the bacterium that causes whooping cough, inserts ADP-ribose into the α subunits of trimeric G proteins, causing the accumulation of the inactive form of G proteins resulting in irritation of the mucosa of the bronchial passages.

Defective G_s proteins may lead to mental retardation, diminished growth and sexual development, and decreased responses to certain hormones.

V. PLASMALEMMA–CYTOSKELETON ASSOCIATION

The plasmalemma and cytoskeleton associate through **integrins**. The extracellular domain of integrins binds to extracellular matrix components, and the intracellular domain binds to cytoskeletal components. Integrins stabilize the plasmalemma and determine and maintain cell shape.

A. Red blood cells (Figure 1.7A) have integrins, called **band 3 proteins**, which are located in the plasmalemma. The cytoskeleton of a red blood cell consists mainly of spectrin, actin, band 4.1 protein, and ankyrin.

1. **Spectrin** is a long, flexible protein (about 110 nm long), composed of an α -chain and a β -chain, that forms **tetramers** and provides a scaffold for structural reinforcement.
2. **Actin** attaches to binding sites on the spectrin tetramers and holds them together, thus aiding in the formation of a hexagonal spectrin latticework.
3. **Band 4.1 protein** binds to and stabilizes spectrin–actin complexes.
4. **Ankyrin** is linked to both band 3 proteins and spectrin tetramers, thus attaching the spectrin–actin complex to transmembrane proteins.

B. The cytoskeleton of **nonerythroid cells** (Figure 1.7B) consists of the following major components:

1. **Actin** (and perhaps **fodrin**), which serves as a nonerythroid spectrin.
2. **α -Actinin**, which cross-links actin filaments to form a meshwork.
3. **Vinculin**, which binds to α -actinin and to another protein, called **talín**, which, in turn, attaches to the integrin in the plasma membrane.

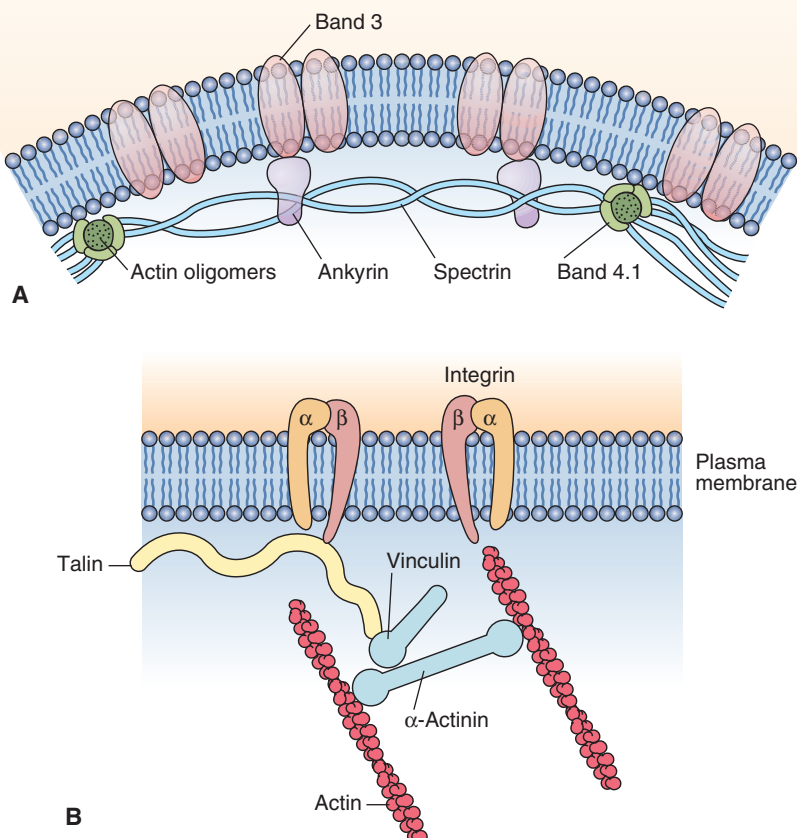

FIGURE 1.7. Plasmalemma–cytoskeleton association in red blood cells (A) and nonerythroid cells (B). (Adapted with permission from Widnell CC, Pfenninger KH: *Essential Cell Biology*. Baltimore, Williams & Wilkins, 1990, p 82.)

CLINICAL CONSIDERATIONS

1. **Hereditary spherocytosis** results from a **defective spectrin** that has a decreased ability to bind to band 4.1 protein. The disease is characterized by fragile, misshapen red blood cells, or **spherocytes**; destruction of these **spherocytes** in the spleen leads to anemia.
2. During high-speed car accidents and often in shaken baby syndrome, the sudden accelerating and decelerating forces applied to the brain cause shearing damage to axons, especially at the interface between white matter and gray matter. The stretching of the axons result in **diffuse axonal injury**, a widespread lesion whose consequence is the onset of a persistent coma from which only 10% of the affected individuals regain consciousness. Examination of the affected tissue displays irreparable cleavage of **spectrin**, with an ensuing destruction of the neuronal cytoskeleton leading to loss of plasma membrane integrity and eventual cell death.

Review Test

Directions: Each of the numbered items or incomplete statements in this section is followed by answers or by completions of the statement. Select the ONE lettered answer or completion that is BEST in each case.

1. A herpetologist is bitten by a poisonous snake and is taken to the emergency department with progressive muscle paralysis. The venom is probably incapacitating his

- (A) Na^+ channels.
- (B) Ca^{2+} channels.
- (C) phospholipids.
- (D) acetylcholine receptors.
- (E) spectrin.

2. Cholesterol functions in the plasmalemma to

- (A) increase fluidity of the lipid bilayer.
- (B) decrease fluidity of the lipid bilayer.
- (C) facilitate the diffusion of ions through the lipid bilayer.
- (D) assist in the transport of hormones across the lipid bilayer.
- (E) bind extracellular matrix molecules.

3. The cell membrane consists of various components, including integral proteins. These integral proteins

- (A) are not attached to the outer leaflet.
- (B) are not attached to the inner leaflet.
- (C) include transmembrane proteins.
- (D) are preferentially attached to the E-face.
- (E) function in the transport of cholesterol-based hormones.

4. Which one of the following transport processes requires energy?

- (A) Facilitated diffusion
- (B) Passive transport
- (C) Active transport
- (D) Simple diffusion

5. Which one of the following substances is unable to traverse the plasma membrane by simple diffusion?

- (A) O_2
- (B) N_2
- (C) Na^+
- (D) Glycerol
- (E) CO_2

6. Symport refers to the process of transporting

- (A) a molecule into the cell.
- (B) a molecule out of the cell.
- (C) two different molecules in opposite directions.
- (D) two different molecules in the same direction.
- (E) a molecule between the cytoplasm and the nucleus.

7. One of the ways that cells communicate with each other is by secretion of various molecules. The secreted molecule is known as

- (A) a receptor molecule.
- (B) a signaling molecule.
- (C) a spectrin tetramer.
- (D) an integrin.
- (E) an anticodon.

8. Adrenocorticotrophic hormone (ACTH) travels through the bloodstream, enters connective tissue spaces, and attaches to specific sites on target-cell membranes. These sites are

- (A) peripheral proteins.
- (B) signaling molecules.
- (C) G proteins.
- (D) G protein–linked receptors.
- (E) ribophorins.

9. Examination of the blood smear of a young patient reveals misshapen red blood cells, and the pathology report indicates hereditary spherocytosis. Defects in which one of the following proteins cause this condition?

- (A) Signaling molecules
- (B) G proteins
- (C) Spectrin
- (D) Hemoglobin
- (E) Ankyrin

10. Which of the following statements concerning plasma membrane components is TRUE?

- (A) All G proteins are composed of three subunits.
- (B) The glycocalyx is usually composed of phospholipids.
- (C) Ion channel proteins are energy dependent (require adenosine triphosphate).
- (D) Gated channels are always open.
- (E) Ankyrin binds to band 3 of the red blood cell plasma membrane.

Answers and Explanations

1. **D.** Snake venom usually blocks acetylcholine receptors, preventing depolarization of the muscle cell. The Na^+ and Ca^{2+} channels are not incapacitated by snake venoms (see Chapter 1 IV B).
2. **B.** The fluidity of the lipid bilayer is decreased in three ways: (1) by lowering the temperature, (2) by increasing the saturation of the fatty acyl tails of the phospholipid molecules, and (3) by increasing the membrane's cholesterol content (see Chapter 1 II A 2).
3. **C.** Integral proteins are not only closely associated with the lipid bilayer but also tightly bound to the cell membrane. These proteins frequently span the entire thickness of the plasmalemma and are thus termed transmembrane proteins (see Chapter 1 II B 1).
4. **C.** Active transport requires energy. Facilitated diffusion, which is mediated by membrane proteins, and simple diffusion, which involves passage of material directly across the lipid bilayer, are types of passive transport (see Chapter 1 III B).
5. **C.** Na^+ and other ions require channel (carrier) proteins for their transport across the plasma membrane. The other substances are small nonpolar molecules and small uncharged polar molecules. The molecules can traverse the plasma membrane by simple diffusion (see Chapter 1 III A 2).
6. **D.** The coupled transport of two different molecules in the same direction is termed “symport” (see Chapter 1 III B).
7. **B.** Cells can communicate with each other by releasing signaling molecules, which attach to receptor molecules on target cells (see Chapter 1 IV A).
8. **D.** G protein-linked receptors are sites where ACTH and some other signaling molecules attach. Binding of ACTH to its receptor causes G_s protein to activate adenylate cyclase, setting in motion the specific response elicited by the hormone (see Chapter 1 IV B 2 c).
9. **C.** Hereditary spherocytosis is caused by a defect in spectrin that renders the protein incapable of binding to band 4.1 protein, thus destabilizing the spectrin-actin complex of the cytoskeleton. Although defects in hemoglobin (the respiratory protein of erythrocytes) also cause red blood cell anomalies, hereditary spherocytosis is not one of them (see Chapter 1 V A).
10. **E.** Ankyrin is linked both to band 3 proteins and to spectrin tetramer, thus attaching the spectrin-actin complex to transmembrane proteins of the erythrocyte. There are two types of G proteins: trimeric and monomeric; glycocalyx (the sugar coat on the membrane surface) is composed mostly of polar carbohydrate residues; only carrier proteins can be energy requiring; gated channels are open only transiently (see Chapter 1 V A).

I. OVERVIEW—THE NUCLEUS (Figure 2.1)

- A. Structure.** The nucleus, the largest organelle of the cell, includes the **nuclear envelope**, **nucleolus**, **nucleoplasm**, and **chromatin** and contains the genetic material encoded in the **deoxyribonucleic acid** (DNA) of chromosomes.
- B. Function.** The nucleus directs protein synthesis in the cytoplasm via **ribosomal ribonucleic acid** (rRNA), **messenger RNA** (mRNA), and **transfer RNA** (tRNA). All forms of RNA are synthesized in the nucleus.

II. NUCLEAR ENVELOPE (Figure 2.2)

The nuclear envelope surrounds the nuclear material and consists of two parallel membranes separated from each other by a narrow perinuclear cisterna. These membranes fuse at intervals, forming openings called nuclear pores in the nuclear envelope.

A. Outer nuclear membrane

1. This membrane is about 6 nanometers (nm) thick.
2. It faces the cytoplasm and is continuous at certain sites with the rough endoplasmic reticulum (RER).
3. A loosely arranged mesh of intermediate filaments (**vimentin**) surrounds the outer nuclear membrane on its cytoplasmic aspect.
4. **Ribosomes** stud the cytoplasmic surface of the outer nuclear membrane. These ribosomes synthesize proteins that enter the perinuclear cisterna.

B. Inner nuclear membrane

1. The inner nuclear membrane is about 6 nm thick.
2. It faces the nuclear material but is separated from it and is supported on its inner surface by the **nuclear lamina**, fibrous lamina that is 80 to 300 nm thick and composed primarily of **lamins A, B, and C**. These intermediate filament proteins help organize the nuclear envelope and perinuclear chromatin. In addition, they are essential during the mitotic events, when they are responsible for the disassembly and reassembly of the nuclear envelope. Phosphorylation of lamins leads to disassembly, and dephosphorylation results in reassembly of the nuclear envelope.

C. Perinuclear cisterna

1. The perinuclear cisterna is located between the inner and outer nuclear membranes and is 20 to 40 nm wide.

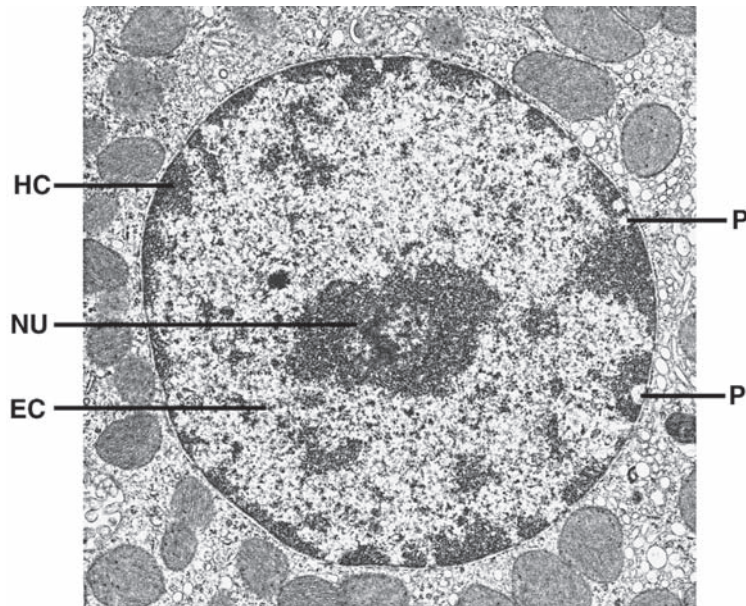

FIGURE 2.1. Electron micrograph of the cell nucleus. The nuclear envelope is interrupted by nuclear pores (P). The inactive heterochromatin (HC) is dense and mostly confined to the periphery of the nucleus. Euchromatin (EC), the active form, is less dense and is dispersed throughout. The nucleolus (NU) contains fibrillar and granular portions.

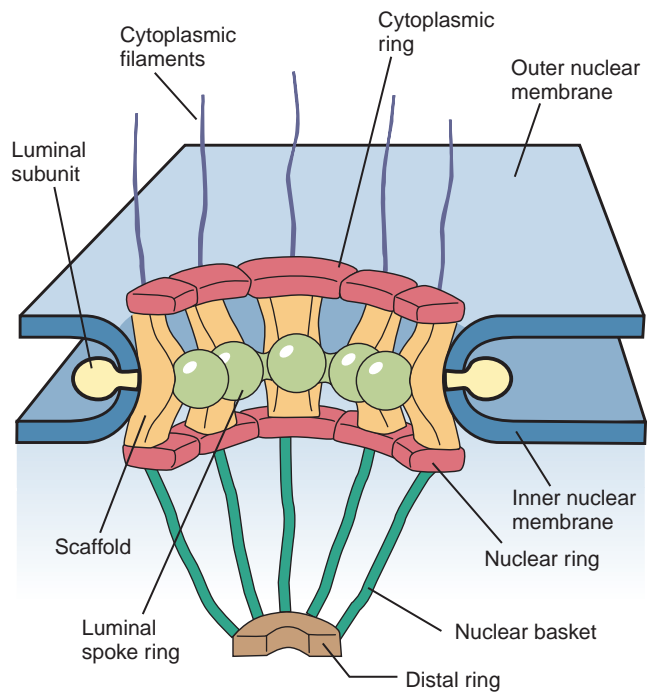

FIGURE 2.2. The nuclear pore complex. (Modified with permission from Alberts B, Bray D, Lewis J, et al.: *Molecular Biology of the Cell*, 3rd ed. New York, Garland Publishing, 1994.)

2. It is continuous with the cisterna of the RER.
3. It is perforated by nuclear pores at various locations.

D. Nuclear pores

1. Nuclear pores average 80 nm in diameter and number from dozens to thousands depending upon metabolic activity of the cell; they are associated with the nuclear pore complex (NPC).
2. They are formed by fusion of the inner and outer nuclear membranes.
3. They permit passage of certain molecules in either direction between the nucleus and the cytoplasm via a 9-nm channel opening.
4. NPCs are aided in communicating with each other by the nuclear lamina.

E. The NPC represents protein subunits surrounding the nuclear pore (Figure 2.2).

1. **Structure.** The NPC is composed of nearly 100 proteins, some of which are arranged in eightfold symmetry around the margin of the pore. The nucleoplasmic side of the pore exhibits a nuclear basket, whereas the cytoplasmic side displays fibers extending into the cytoplasm. A transporter protein is located in the central core and is believed to be responsible for transporting proteins into and out of the nucleus via **receptor-mediated transport**.
 - a. The **cytoplasmic ring** is located around the cytoplasmic margin of the nuclear pore and is composed of eight subunits, each possessing a **cytoplasmic filament** composed of a Ran-binding protein (GTP-binding protein) extending into the cytoplasm. These fibers may serve as a staging area prior to protein transport.
 - b. The **nucleoplasmic ring** is located around the nucleoplasmic margin of the nuclear pore and is composed of eight subunits. Extending from this ring into the nucleoplasm is a basket-like structure, the **nuclear basket**. Attached to the distal end of the nuclear basket is the **distal ring**. This innermost ring assists in the export of RNA into the cytoplasm.
 - c. The **luminal ring** is interposed between the cytoplasmic and nucleoplasmic rings. Eight transmembrane proteins project into the lumen of the nuclear pore, anchoring the complex into the pore rim. The lumen may be a gated channel that impedes passive diffusion. A moiety of each of these transmembrane proteins also project into the perinuclear cistern.
 - d. A structure described by some as the hourglass-shaped transporter or central plug in the center of the luminal ring is believed to be cargo being transported through the NPC rather than a structural component of the NPC.
2. **Function.** The NPC permits passive movement across the nuclear envelope via a 9- to 11-nm open channel for simple diffusion. Most proteins, regardless of size, pass in either direction only by **receptor-mediated transport**. These proteins have clusters of certain amino acids known as **nuclear localization segments (NLS)** that act as signals for transport.
3. **Transport mechanisms** involve a group of proteins, **exportins** and **importins**. The function of these proteins is regulated by **Ran**, a group of guanosine triphosphate-binding proteins. The other group of proteins called **nucleoporins** facilitates the shuttling of cargo in both directions. Transport signals of this type are called **nucleocytoplasmic shuttling (NS) signals**.

III. NUCLEOLUS

- A. Structure.** The nucleolus is a nuclear inclusion that is not surrounded by a membrane. It is observed in interphase cells that are actively synthesizing proteins; more than one nucleolus can be present in the nucleus. It contains mostly rRNA and protein along with a modest amount of DNA. It possesses **nucleolar organizer regions (NORs)**, portions of the chromosomes (in humans, chromosomes 13, 14, 15, 21, and 22) where rRNA genes are located; these regions are involved in reconstituting the nucleolus during the G₁ phase of the cell cycle. The nucleolus contains four distinct regions.

1. **Fibrillar centers** are composed of **inactive DNA**, where DNA is not being transcribed; **NORs** are also located here.
2. The **pars fibrosa** is composed of 5-nm fibrils surrounding the fibrillar centers and contains **transcriptionally active DNA** and the rRNA precursors that are being transcribed.
3. The **pars granulosa** is composed of 15-nm **maturing ribosomal precursor** particles.
4. **Nucleolar matrix** is a fiber network participating in the organization of the nucleolus.

B. Function. The nucleolus is involved in the synthesis of **rRNA** and its assembly into ribosome precursors. The nucleolus also sequesters certain nucleolar proteins that function as cell cycle checkpoint signaling proteins. Cell cycle regulator proteins have been identified within the nucleolus, in which they remain sequestered until their release is required for targets in the nucleus and/or the cytoplasm.

IV. NUCLEOPLASM

Nucleoplasm is the protoplasm within the nuclear envelope. It consists of a matrix and various types of particles.

A. Nuclear matrix acts as a scaffold that aids in organizing the nucleoplasm.

1. **Structural components** include fibrillar elements, nuclear pore–nuclear lamina complex, residual nucleoli, and a residual ribonucleoprotein (RNP) network.
2. **Functional components** are involved in the transcription and processing of mRNA and rRNA, steroid receptor-binding sites, carcinogen-binding sites, heat shock proteins, DNA viruses, viral proteins (T antigen), and perhaps many other functions that are as yet not known.
3. A **nucleoplasmic reticulum** is continuous with the endoplasmic reticulum (ER) of the cytoplasm and the nuclear envelope. It contains nuclear calcium functioning within the nucleus and possesses receptors for inositol 1,4,5-trisphosphate, regulating calcium signals within compartments of the nucleus related to gene transcription, protein transport, and perhaps other functions.

B. Nuclear particles

1. **Interchromatin granules** are clusters of irregularly distributed particles (20–25 nm in diameter) that contain RNP and various enzymes.
2. **Perichromatin granules** (Figure 2.1) are single dense granules (30–50 nm in diameter) surrounded by a less-dense **halo**. They are located at the periphery of heterochromatin and exhibit a substructure of 3-nm packed fibrils.
 - a. Perichromatin granules contain 4.7S RNA and two peptides similar to those found in heterogeneous nuclear RNPs (hnRNPs).
 - b. They may represent **messenger RNPs (mRNPs)**.
 - c. The number of granules increases in liver cells exposed to carcinogens or temperatures above 37°C.
3. The **hnRNP particles** are complexes of **precursor mRNA (pre-mRNA)** and proteins and are involved in processing of pre-mRNA.
4. **Small nuclear RNPs (snRNPs)** are complexes of proteins and **small RNAs** and are involved in hnRNP splicing or in cleavage reactions.

V. CHROMATIN (Figure 2.1)

A. Structure. Chromatin consists of double-stranded DNA complexed with **histones** and **acidic proteins**. It resides within the nucleus as heterochromatin and euchromatin. The euchromatin/heterochromatin ratio is higher in malignant cells than in normal cells.

1. **Heterochromatin**, condensed inactive chromatin, is concentrated at the periphery of the nucleus and around the nucleolus and scattered throughout the nucleoplasm.
 - a. When examined under the light microscope (LM), it appears as basophilic clumps of nucleoprotein.
 - b. Although heterochromatin is **transcriptionally inactive**, recent evidence indicates that it plays a role in interchromosomal interactions and chromosomal segregation during meiosis.
 - c. Heterochromatin corresponds to **one of two X chromosomes** and is therefore present in nearly all somatic cells of female mammals. During interphase, the inactive X chromosome is visible as a dark-staining body within the nucleus. This structure is called the **Barr body**, or **sex chromatin**.
2. **Euchromatin** is the **transcriptionally active** form of chromatin that appears in the LM as a lightly stained region of the nucleus. It appears in transmission electron microscope (TEM) as electron-lucent regions among heterochromatin and is composed of 30-nm strings of nucleosomes (see section VI) and the DNA double helix.

B. Function. Chromatin is responsible for **RNA synthesis**.

VI. CHROMOSOMES

A. Structure. Chromosomes consist of chromatin extensively folded into loops; this conformation is maintained by DNA-binding proteins (Figure 2.3). Each chromosome contains a single DNA molecule and associated proteins, assembled into **nucleosomes**, the structural unit of chromatin packaging. Chromosomes are visible with the LM only during mitosis and meiosis, when their chromatin condenses.

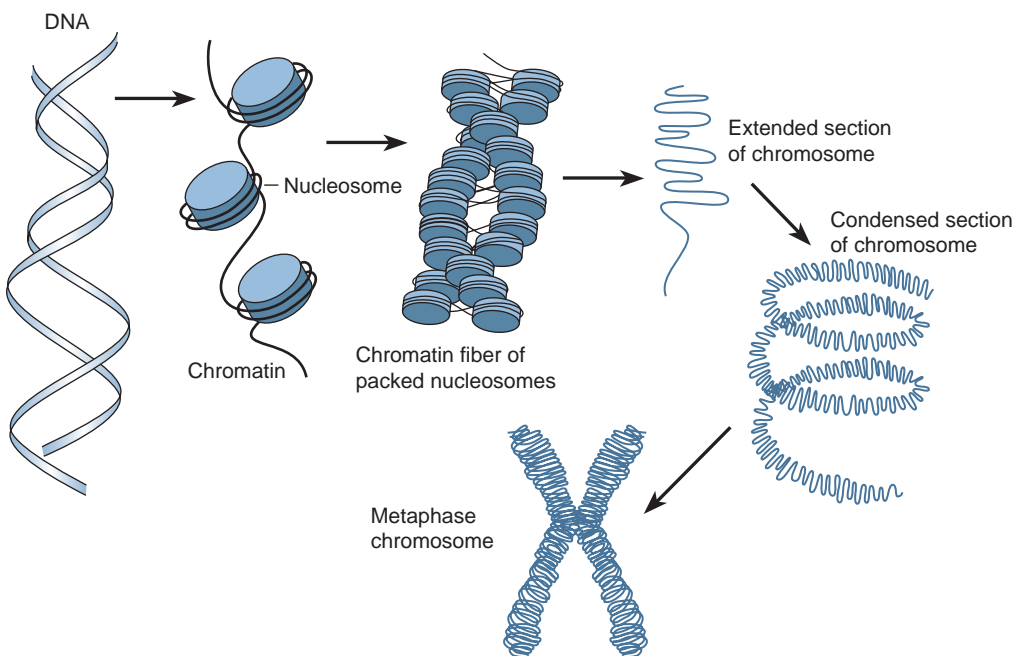

FIGURE 2.3. The packaging of chromatin into the condensed metaphase chromosome. Nucleosomes contain two copies of histones H2A, H2B, H3, and H4 in extended chromatin. An additional histone, H1, is present in condensed chromatin. DNA = deoxyribonucleic acid. (Adapted with permission from Widnell CC, Pfenninger KH: Essential Cell Biology. Baltimore, Williams & Wilkins, 1990, p 47.)

1. **Extended chromatin** forms the nucleosome core, around which the DNA double helix is wrapped two full turns.
 - a. The nucleosome core consists of two copies each of **histones H2A, H2B, H3, and H4**. Nucleosomes are spaced at intervals of 200 base pairs.
 - b. When viewed with TEM, extended chromatin resembles beads on a string; the beads represent **nucleosomes** and the string represents **linker DNA**. DNA is supported by the nucleosomes that function. Nucleosomes support DNA and regulate its accessibility for replication and transcription as well as for its repair. Chromatin is packaged into 30-nm threads as helical coils of six nucleosomes per turn and bound with **histone H₁**.
 2. **Condensed chromatin** contains an additional histone, **H1**, which wraps around groups of nucleosomes, thus forming 30-nm-diameter fibers of helical coils of six nucleosomes per turn, which is the structural unit of the chromosome.
- B. G-banding** is observed in chromosomes during mitosis after staining with Giemsa, which is specific for DNA sequences rich in **adenine (A)** and **thymine (T)**. Banding is thought to represent highly folded DNA loops. G-banding is characteristic for each species and is used to identify chromosomal anomalies.
- C. Karyotype** refers to the **number and morphology of chromosomes** and is characteristic for each species.
1. **Haploid number (n)** is the number of chromosomes in germ cells (23 in humans).
 2. **Diploid number (2n)** is the number of chromosomes in somatic cells (46 in humans).
- D. Genome**, the **total genetic complement** of an individual, is stored in its chromosomes. In humans, the genome consists of 22 pairs of **autosomes** and 1 pair of **sex chromosomes** (either **XX** or **XY**), totaling 23 pairs, or 46 chromosomes.

VII. DNA

DNA is a long double-stranded linear molecule composed of multiple nucleotide sequences. It acts as a **template for the synthesis of RNA**.

- A. Nucleotides** are composed of a base (purine or pyrimidine), a deoxyribose sugar, and a phosphate group.
1. The **purines** are **adenine (A)** and **guanine (G)**.
 2. The **pyrimidines** are **cytosine (C)** and **thymine (T)**.
- B.** The **DNA double helix** consists of **two complementary DNA strands** held together by hydrogen bonds between the base pairs A-T and G-C.
- C. Exons** are regions of the DNA molecule that **code** for specific RNAs.
- D. Introns** are regions of the DNA molecule, between exons, that **do not code** for RNAs.
- E.** A **codon** is a sequence of **three bases** in the DNA molecule that codes for a **single amino acid**.
- F.** A **gene** is a segment of the DNA molecule that is responsible for the formation of a single RNA molecule.
- G.** According to the Human Genome Study, there are approximately 25,000 genes in the human genome.

CLINICAL CONSIDERATIONS

Oncogenes are the result of **mutations of certain regulatory genes**, called **proto-oncogenes**, which normally stimulate or inhibit cell proliferation and development.

1. Genetic accidents or viruses may lead to the formation of oncogenes.
2. Whatever be their origin, oncogenes dominate the normal alleles (proto-oncogenes), causing **deregulation** of cell division, which leads to a cancerous state.
3. Bladder cancer and acute myelogenous leukemia are caused by oncogenes.

VIII. RNA

RNA is a linear molecule similar to DNA; however, it is single stranded and contains **ribose** instead of **deoxyribose sugar** and **uracil** (U) instead of **thymine** (T). RNA is synthesized by **transcription** of DNA. Transcription is catalyzed by three **RNA polymerases**: I for rRNA, II for mRNA, and III for tRNA.

A. mRNA carries the genetic code to the cytoplasm to direct **protein synthesis** (Figure 2.4).

1. This single-stranded molecule consists of hundreds to thousands of nucleotides.
2. mRNA contains codons that are **complementary** to the DNA codons from which it was transcribed, including one **start codon (AUG)** for **initiating** protein synthesis and one of three **stop codons (UAA, UAG, or UGA)** for **terminating** protein synthesis.
3. mRNA is synthesized in the following series of steps.
 - a. **RNA polymerase II** recognizes a **promoter** on a single strand of the DNA molecule and binds tightly to it.
 - b. The DNA helix unwinds about two turns, separating the DNA strands and exposing the **codons** that act as the template for synthesis of the complementary RNA molecule.
 - c. RNA polymerase II moves along the DNA strand and promotes base pairing between DNA and complementary RNA nucleotides.
 - d. When RNA polymerase II recognizes a **chain terminator** (stop codons—**UAA, UAG, or UGA**) on the DNA molecule, it terminates its association with the DNA and is released to repeat transcription.
 - e. The primary transcript, **pre-mRNA** after the introns are removed, associates with proteins to form **hnRNP**.
 - f. Exons are spliced through several steps, involving **spliceosomes** producing an **mRNP**.
 - g. Proteins are removed as the mRNP enters the cytoplasm, resulting in **functional mRNA**.
 - h. RNA segments remaining from the transcription process as introns were once thought to be degraded and recycled because they were believed to have no function. However, recent evidence shows that these RNA segments perform regulatory functions that parallel regulatory proteins related to development, gene expression, and evolution.

B. tRNA is folded into a cloverleaf shape and contains approximately 80 nucleotides, terminating in adenylic acid (where amino acids attach).

1. Each tRNA combines with a specific amino acid that has been activated by an enzyme.
2. One end of the tRNA molecule possesses an **anticodon**, a triplet of nucleotides that recognizes the complementary codon in mRNA. If recognition occurs, the anticodon ensures that the tRNA transfers its activated amino acid molecule in the proper sequence to the growing polypeptide chain.

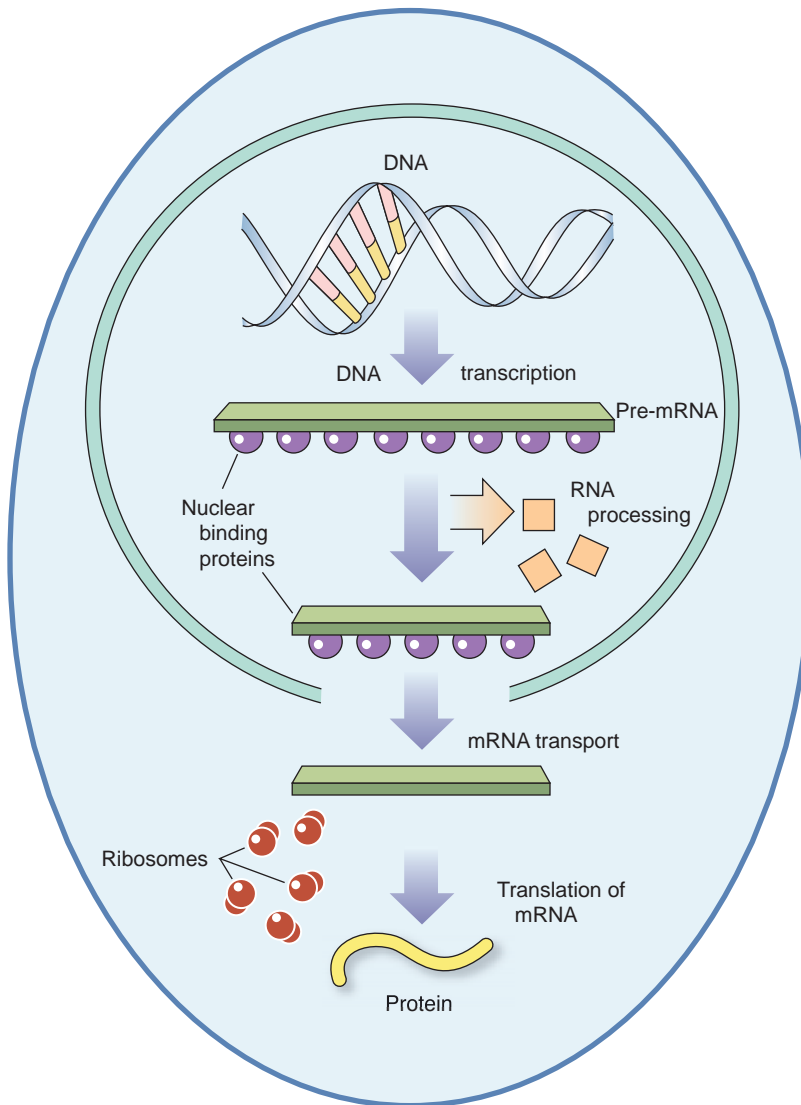

FIGURE 2.4. Steps by which genetic information encoded in deoxyribonucleic acid (DNA) is transcribed into messenger ribonucleic acid (mRNA) and ultimately converted into proteins in the cytoplasm. (Adapted with permission from Alberts B, Bray D, Lewis J, et al.: *Molecular Biology of the Cell*, 2nd ed. New York, Garland Publishing, 1989, p 482.)

C. Ribosomal RNA associates with many different proteins (including enzymes) to form **ribosomes**.

1. rRNA associates with mRNA and tRNA during protein synthesis.
2. rRNA synthesis takes place in the nucleolus and is catalyzed by RNA polymerase I. A single **45S precursor rRNA (pre-rRNA)** is formed and **processed to form ribosomes** as follows (Figure 2.5):
 - a. Pre-rRNA associates with ribosomal proteins and is cleaved into the three sizes (28S, 18S, and 5.8S) of rRNAs present in ribosomes.
 - b. The **RNP** containing 28S and 5.8S rRNA then combines with 5S rRNA, which is synthesized outside of the nucleolus, to form the **large subunit** of the ribosome.
 - c. The RNP containing 18S rRNA forms the **small subunit** of the ribosome.

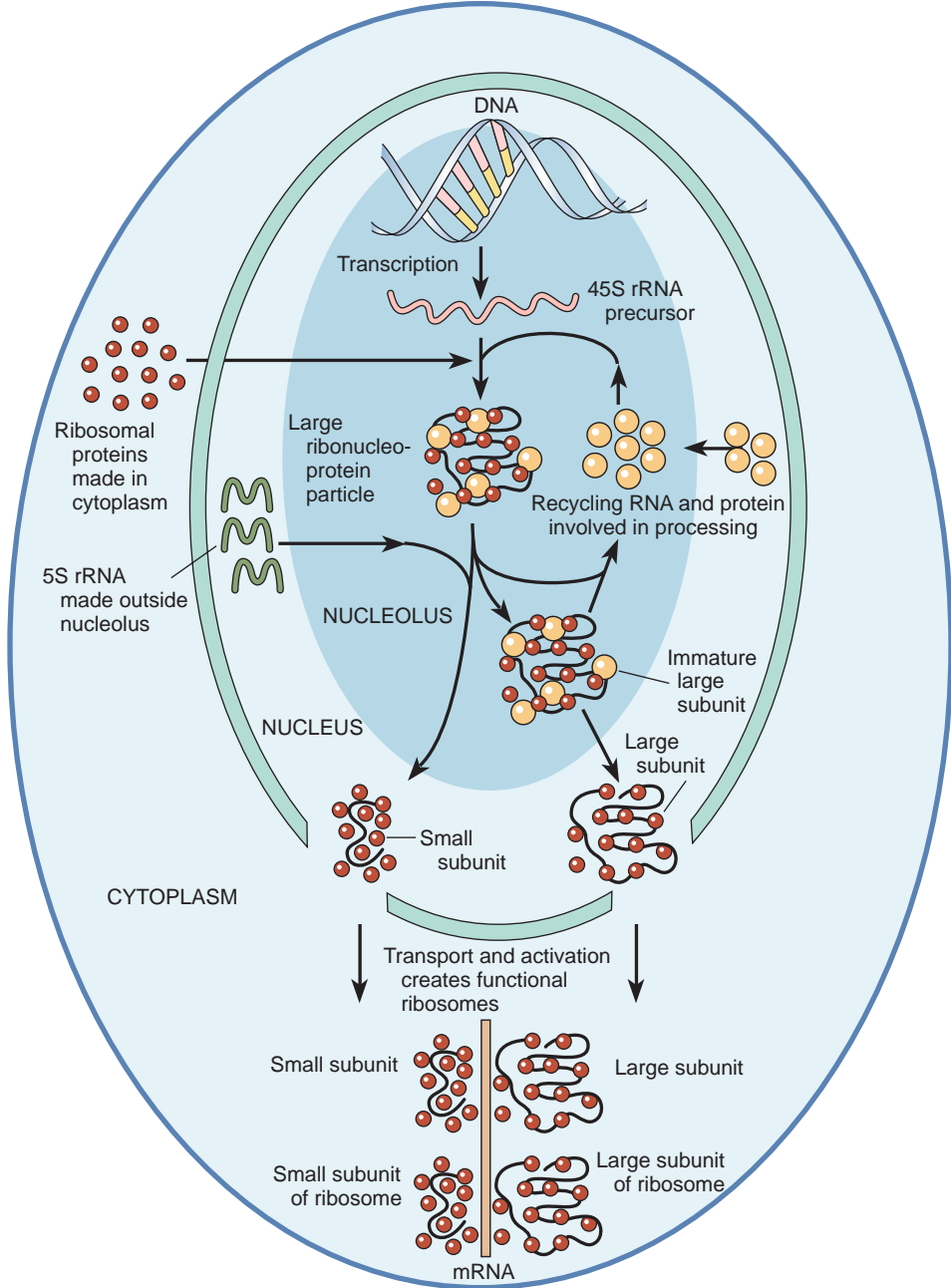

FIGURE 2.5. Formation of ribosomal ribonucleic acid (rRNA) and its processing into ribosomal subunits, which occurs in the nucleolus. (Adapted with permission from Alberts B, Bray D, Lewis J, et al.: *Molecular Biology of the Cell*, 2nd ed. New York, Garland Publishing, 1989, p 542.)

CLINICAL CONSIDERATIONS

MicroRNAs (miRNAs), first discovered in the round worm in the 1990s, are very small segments of single-stranded RNA molecules of only 21 to 23 nucleotides in length that function to regulate gene expression. Although miRNAs are transcribed from DNA, they are non-coding and are not translated into proteins. Recent research with human miRNAs have shown that their diverse expressions as gene regulators indicate that they may regulate developmental and physiological processes. The miRNA inserts into a matching portion of the RNA strand, which decreases or depresses the RNA from producing the protein; thus, the miRNA acts to regulate gene expression. It has been estimated that miRNAs may regulate a third or more of human genes. Because each miRNA can control hundreds of gene targets, they may influence most genetic pathways. Recent evidence indicates that mutations in miRNAs or malfunctioning miRNAs may be correlated with specific human cancers, suggesting that they may function as tumor suppressors. Further, miRNAs have been shown to repress certain cancer related genes. It is expected that miRNAs may prove useful in the diagnosis and treatment of cancer.

IX. CELL CYCLE (Figure 2.6)

- A.** The **cell cycle** varies in length in different types of cells but is repeated each time a cell divides. It is composed of a series of events that prepare the cell to divide into two daughter cells.
1. It is **temporarily suspended** in nondividing resting cells (e.g., peripheral lymphocytes), which are in the **G₀** state. Such cells may reenter the cycle and begin to divide again.
 2. It is **permanently interrupted** in differentiated cells that do not divide (e.g., cardiac muscle cells and neurons).
- B.** Two major periods, **interphase** (interval between cell divisions) and **M phase** (mitosis, the period of cell division) compose the cell cycle.
1. **Interphase** is considerably longer than the M phase and is the period during which **the cell doubles in size and DNA content**.

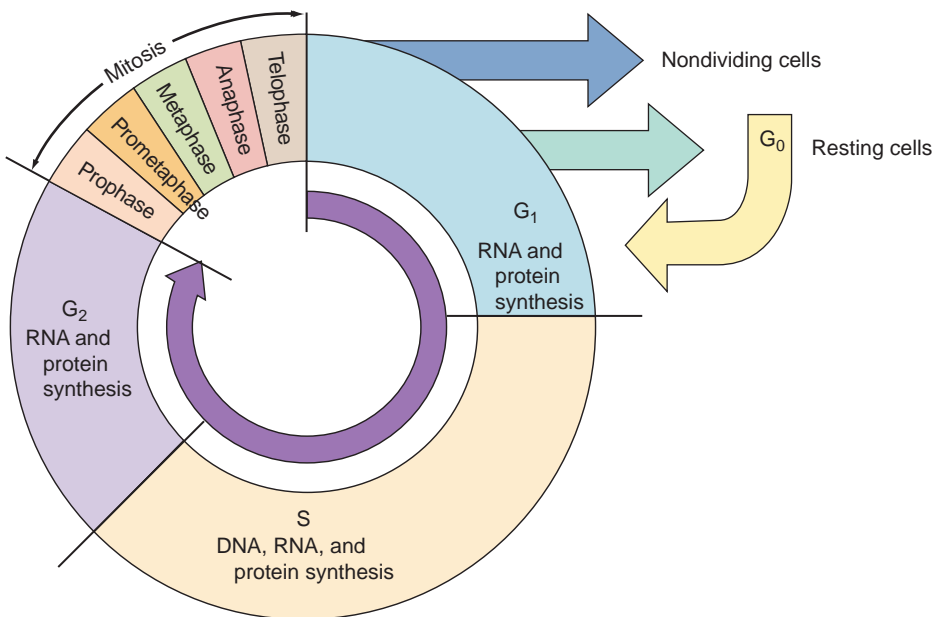

FIGURE 2.6. Stages of the cell cycle in dividing cells. Differentiated cells that no longer divide have left the cycle, whereas resting cells in the G₀ state may reenter the cycle and begin dividing again. (Adapted with permission from Widnell CC, Pfenninger KH: *Essential Cell Biology*. Baltimore, Williams & Wilkins, 1990, p 58.)

- a. Interphase is divided into three separate phases (**G₁**, **S**, and **G₂**) during which specific cellular functions occur.
 - (1) **G₁ phase (gap one phase)** lasts for hours to several days.
 - (a) Occurring after mitosis, it is the period during which the cell grows and proteins are synthesized, restoring the daughter cells to normal volume and size.
 - (b) Certain trigger proteins are synthesized; these proteins enable the cell to reach a threshold (**restriction point**) and proceed to the S phase. Cells that fail to reach the restriction point become resting cells and enter the **G₀** (outside phase) state.
 - (2) **S phase (synthetic phase)** lasts 8 to 12 hours in most cells.
 - (a) DNA is replicated and proteins are synthesized, resulting in **duplication of the chromosomes**.
 - (b) Centrosomes are also duplicated.
 - (3) **G₂ phase (gap two phase)** lasts 2 to 4 hours.
 - (a) This phase follows the S phase and extends to mitosis.
 - (b) The cell prepares to divide: the centrioles grow to maturity; energy required for the completion of mitosis is stored; and RNA and proteins necessary for mitosis are synthesized, including tubulin for the spindle apparatus.
 - b. Several **control factors** have been identified. These include a category of proteins known as cyclins as well as **cyclin-dependent kinases (CDKs)**, which initiate and/or induce progression through the cell cycle.
 - (1) During the G₁ phase, **cyclins D and E** bind to their respective CDKs; these complexes enable the cell to enter and advance through the **S phase**.
 - (2) Cyclin A binds to its CDKs, thus enabling the cell to leave the **S phase** and enter the **G₂ phase** as well as to manufacture **cyclin B**.
 - (3) Cyclin B binds to its CDK, inducing the cell to leave the **G₂ phase** and enter the **M phase**.
2. **Mitosis** (Figure 2.7; Table 2.1) lasts 1 to 3 hours. It follows the G₂ phase and completes the cell cycle. Division of the nucleus (**karyokinesis**) and cytoplasm (**cytokinesis**) results in the production of two **identical** daughter cells. It consists of five major stages.
- a. **Prophase** begins when the chromosomes condense; during prophase, the nucleolus and nuclear envelope begin to disappear.
 - (1) The **centrosome** contains **centrioles** and a pericentriolar cloud of material containing γ -tubulin rings. It is the principal **microtubule-organizing center (MTOC)** of

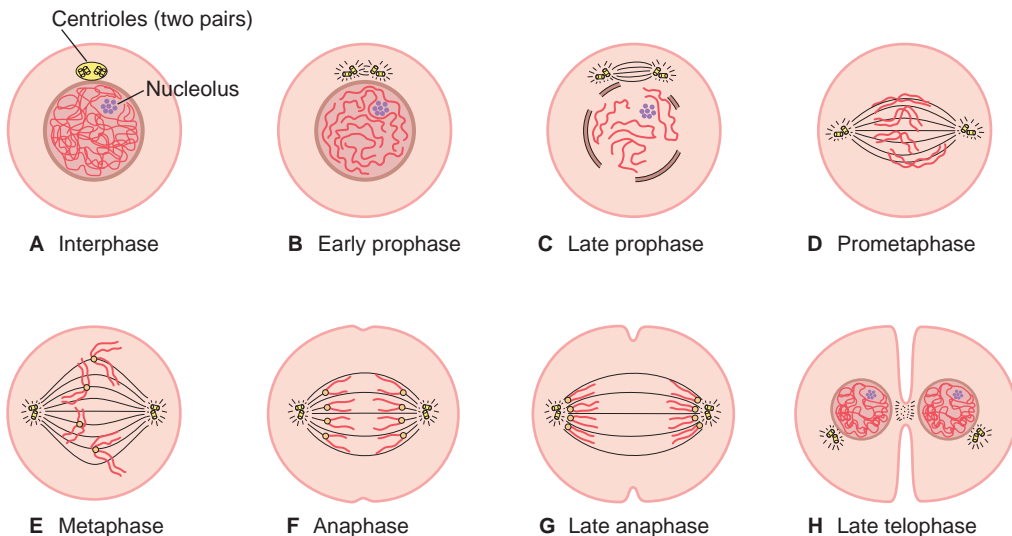

FIGURE 2.7. Events in various phases of mitosis. (Redrawn with permission from Kelly DE, Wood RL, Enders AC: Bailey's Textbook of Microscopic Anatomy, 18th ed. Baltimore, Williams & Wilkins, 1984, p 89.)

table 2.1 Stages of Mitosis

Stage	DNA Content	Identifying Characteristics
Prophase (early) Prophase (late)	DNA content doubles in the S phase of interphase (4n); also, centrioles replicate	Nuclear envelope and nucleolus begin to disappear. Chromosomes condense; they consist of two sister chromatids attached at centromere. Centrioles migrate to opposite poles and give rise to spindle fibers and astral rays.
Prometaphase	Double complement of DNA (4n)	Nuclear envelope disappears. Kinetochores develop at centromeres, and kinetochore microtubules form.
Metaphase	Double complement of DNA (4n)	Maximally condensed chromosomes align at the equatorial plate of the mitotic spindle.
Anaphase Anaphase (late)	Double complement of DNA (4n)	Daughter chromatids separate at centromere. Each chromatid migrates to an opposite pole of the cell along the microtubule (karyokinesis). In late anaphase, a cleavage furrow begins to form.
Telophase	Each new daughter cell contains a single complement of DNA (2n)	The furrow (midbody) now deepens between the newly formed daughter cells (cytokinesis). Nuclear envelope reforms, nucleoli reappear, chromosomes disperse forming new interphase nucleus.

the cell. Centrosomes migrate to opposite poles of the cell, and from them **spindle fibers** and **astral rays** of the mitotic spindle polymerize.

- (2) Chromosomes consist of two parallel **sister chromatids** (future daughter chromosomes) attached at the **centromere**, a constriction along the chromosome. **Kinetochores** develop at the centromere region and function as MTOCs.
- b. **Prometaphase** begins when the nuclear envelope disappears, allowing the chromosomes to disperse apparently randomly in the cytoplasm.
 - (1) The kinetochores complete development and attach to specific spindle microtubules, forming **kinetochore microtubules**.
 - (2) Spindle microtubules that do not attach to kinetochores are called **polar microtubules**.
- c. **Metaphase** is the phase during which the duplicated condensed chromosomes align at the equatorial plate of the mitotic spindle and become attached to spindle microtubules at their kinetochore.
- d. **Anaphase** begins as the chromatids separate at the centromere and daughter chromosomes move to opposite poles of the cell.
 - (1) The spindle elongates.
 - (2) In the later stages of anaphase, a **cleavage furrow** begins to form around the cell as the **contractile ring**, a band of actin filaments, contracts.
- e. **Telophase** is characterized by each set of chromosomes reaching the pole, a deepening of the cleavage furrow; the **midbody** (containing overlapping polar microtubules) is now between the newly forming daughter cells.
 - (1) Microtubules in the midbody are depolymerized, facilitating **cytokinesis** and formation of two identical daughter cells.
 - (2) The **nuclear envelope** is reestablished around the condensed chromosomes in the daughter cells, and **nucleoli reappear**. Nucleoli arise from the specific **NORs** (called secondary constriction sites), which are carried on five separate chromosomes in humans.
 - (3) The daughter nuclei gradually enlarge, and the condensed chromosomes disperse to form the typical interphase nucleus with heterochromatin and euchromatin.
 - (4) It appears that at the end of cytokinesis the mother centriole of the duplicated pair moves from the newly forming nuclear pole to the intercellular bridge. This event is necessary to initiate disassembly of the midbody microtubules and complete the separation of the daughter cells. If this event fails, DNA replication is arrested at one of the G_1 checkpoints during the next interphase.

CLINICAL CONSIDERATIONS

Transformed cells

1. Transformed cells have lost their ability to respond to regulatory signals controlling the cell cycle, and by this, they may undergo cell division indefinitely, thus becoming cancerous.
2. **Vinca alkaloids** may arrest these cells in mitosis, whereas drugs that block purine and pyrimidine synthesis may arrest these cells in the S phase of the cell cycle.

X. APOPTOSIS (PROGRAMMED CELL DEATH)

Apoptosis is the method whereby cells are removed from tissues in an orderly fashion as a part of normal maintenance or during development.

- A. Cells that undergo programmed cell death have several **morphological features**.
 1. They include chromatin condensation, breaking up of the nucleus, and blebbing of the plasma membrane.
 2. The cell shrinks and is fragmented into membrane-enclosed fragments called **apoptotic bodies**.
- B. Apoptotic cells do not pose a threat to surrounding cells, because changes in their plasma membranes make them subject to rapid phagocytosis by macrophages and by neighboring cells. Macrophages that phagocytose apoptotic cells do not release cytokines that initiate the inflammatory response.
- C. The signals that induce apoptosis may occur through several mechanisms.
 1. Genes that code for enzymes, called **caspases**, play an important role in the process.
 2. Certain cytokines, such as **tumor necrosis factor (TNF)**, may also activate caspases that degrade regulatory and structural proteins in the nucleus and cytoplasm, leading to the morphological changes characteristic of apoptosis.
- D. **Defects in the process** of programmed cell death contribute to many major diseases.
 1. Excessive apoptosis causes extensive nerve cell loss in Alzheimer disease and stroke.
 2. Insufficient apoptosis has been linked to cancer and other autoimmune diseases.

XI. MEIOSIS (Figure 2.8)

- A. **Meiosis** is a special form of cell division in germ cells (oogonia and spermatozoa) in which the **chromosome number** is reduced from **diploid (2n)** to **haploid (n)**.
 1. It occurs in developing germ cells in preparation for sexual reproduction. Subsequent fertilization results in **diploid zygotes**.
 2. DNA content of the original diploid cell is doubled (4n) in the S phase preparatory to meiosis.
 - a. This phase is followed by two successive cell divisions that give rise to **four haploid cells**.
 - b. In addition, **recombination** of maternal and paternal genes occurs by **crossing over** and **random assortment**, yielding the unique haploid genome of the gamete.
- B. The **stages of meiosis** are meiosis I (reductional division) and meiosis II (equatorial division).
 1. **Reductional division (meiosis I)** occurs after interphase during the cell cycle, when the DNA content is duplicated, whereas the chromosome number (46) remains unchanged, giving the cell a **4C DNA content** (considered to be the total DNA content of the cell).

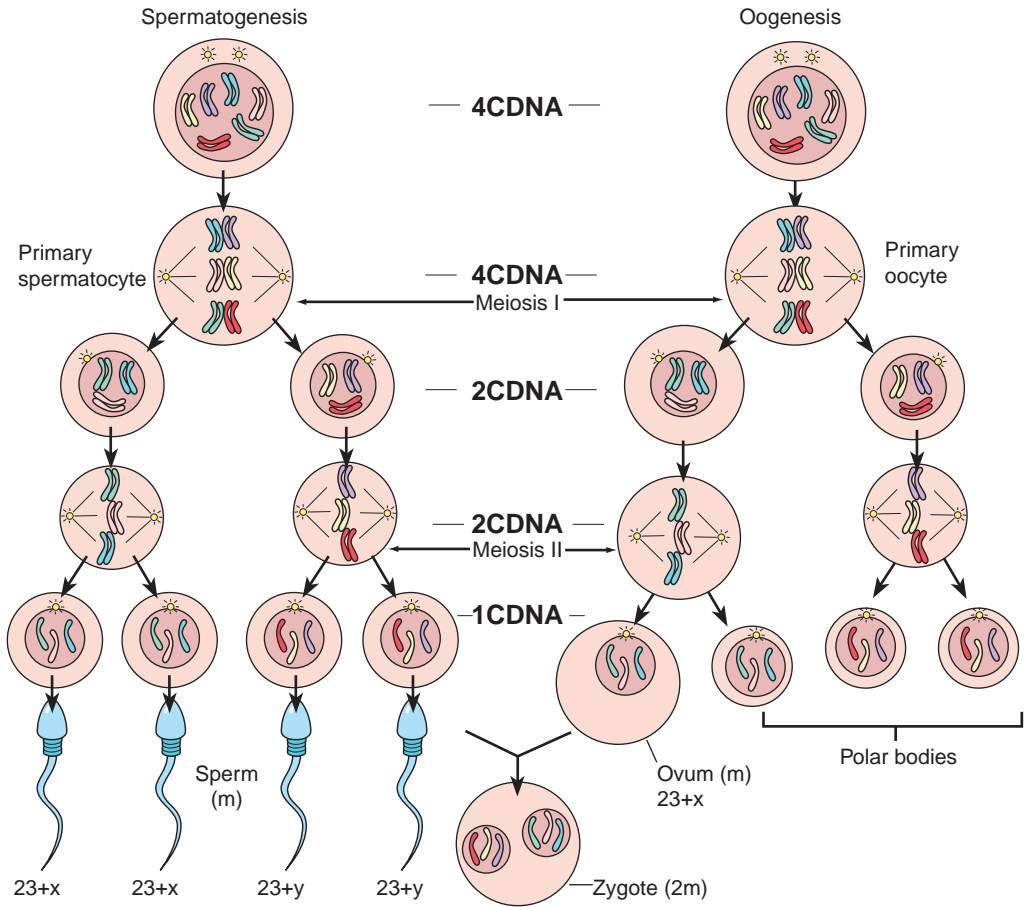

FIGURE 2.8. Meiosis in men and women. Spermatogenesis in the male gives rise to sperm, each containing the haploid number of chromosomes. Oogenesis in the female gives rise to an ovum with the haploid number of chromosomes. Fertilization reconstitutes the diploid number of chromosomes in the resulting zygote. (Adapted with permission from Widnell CC, Pfenninger KH: *Essential Cell Biology*. Baltimore, Williams & Wilkins, 1990, p 69.)

- a. **Prophase I** is divided into five stages (leptotene, zygotene, pachytene, diplotene, and diakinesis), which accomplish the following events:
 - (1) Chromatin condenses into the visible chromosomes, each containing two chromatids joined at the centromere.
 - (2) Homologous maternal and paternal chromosomes pair via the **synaptonemal complex**, forming a **tetrad**. **Crossing over** (random exchanging of genes between segments of homologous chromosomes) occurs at the **chiasmata**, thus **increasing genetic diversity**.
 - (3) The nucleolus and nuclear envelope disappear.
- b. **Metaphase I**
 - (1) Homologous pairs of chromosomes align on the equatorial plate of the spindle in a random arrangement, facilitating genetic mixing.
 - (2) Spindle fibers from either pole attach to the **kinetochore** of any one of the chromosome pairs, thus ensuring genetic mixing.
- c. **Anaphase I**
 - (1) This phase is similar to anaphase in mitosis except that each chromosome consists of **two chromatids that remain held together**.
 - (2) Chromosomes migrate to the poles.

- d. **Telophase I** is similar to telophase in mitosis in that the nuclear envelope is reestablished and two daughter cells are formed via cytokinesis.
- (1) Each daughter cell now contains 23 chromosomes (n) number but has a **2C DNA content** (the diploid amount).
 - (2) Each chromosome is composed of **two** similar **sister chromatids** (but not genetically identical following recombination).
2. **Equatorial division (meiosis II)** begins soon after the completion of meiosis I, following a brief interphase **without DNA replication**.
- a. The sister chromatids are portioned out among the two daughter cells formed in meiosis I. The two daughter cells then divide, resulting in the distribution of chromosomes into four daughter cells, each containing its own **unique recombined genetic material (1C DNA; n)**. Thus, every gamete contains its own unique set of genetic materials.
 - b. The stages of meiosis II are similar to those of mitosis; thus, the stages are named similarly (prophase II, metaphase II, anaphase II, and telophase II).
 - c. Meiosis II occurs more rapidly than mitosis.

CLINICAL CONSIDERATIONS

Nondisjunction of Chromosomes

During prophase I of meiosis I, chromosome pairs align themselves at the equatorial plate and exchange genetic materials. During anaphase I, the chromosome pairs will separate and begin their migrations to opposite poles. Sometimes the members of a pair fail to separate, resulting in one daughter cell containing an extra chromosome ($n + 1 = 24$), whereas the daughter cell at the opposite pole is minus a chromosome ($n - 1 = 22$). This development is known as **nondisjunction**. Upon fertilization with a normal gamete containing 23 chromosomes, the resulting zygote will contain either 47 chromosomes (trisomy for that extra chromosome) or 45 chromosomes (monosomy for that missing chromosome). Chromosomes 8, 9, 13, 18, and 21 are those chromosomes most frequently affected by nondisjunction.

Aneuploidy, defined as an abnormal number of chromosomes, can be detected by karyotyping.

1. **Down syndrome (trisomy 21)** is characterized by mental retardation, short stature, stubby appendages, congenital heart malformations, and other defects.
2. **Klinefelter syndrome (XXY)** is aneuploidy of the sex chromosomes, characterized by infertility, variable degrees of masculinization, and small testes.
3. **Turner syndrome (XO)** is **monosomy** of the sex chromosomes, characterized by short stature, sterility, and various other abnormalities.

Review Test

Directions: Each of the numbered items or incomplete statements in this section is followed by answers or by completions of the statement. Select the ONE lettered answer or completion that is BEST in each case.

1. The nuclear pore complex

- (A) permits free communication between the nucleus and the cytoplasm.
- (B) is bridged by a unit membrane.
- (C) is located only at specific nuclear pore sites.
- (D) permits passage of proteins via receptor-mediated transport.
- (E) has a luminal ring that faces the cytoplasm.

2. Which one of the following nucleotides is present only in RNA?

- (A) Thymine
- (B) Adenine
- (C) Uracil
- (D) Cytosine
- (E) Guanine

3. Anticodons are located in

- (A) mRNA.
- (B) rRNA.
- (C) tRNA.
- (D) snRNP.
- (E) hnRNP.

4. DNA is duplicated in the cell cycle during the

- (A) G₂ phase.
- (B) S phase.
- (C) M phase.
- (D) G₁ phase.
- (E) G₀ phase.

5. A male child at puberty is determined to have Klinefelter syndrome. Although the parents have been informed of the clinical significance, they have asked for an explanation of what happened. Identify the item that should be discussed with the parents.

- (A) Trisomy of chromosome 21
- (B) Loss of an autosome during mitosis
- (C) Loss of the Y chromosome during meiosis
- (D) Nondisjunction of the X chromosome
- (E) Loss of the X chromosome

6. Which one of the following is an inclusion not bounded by a membrane that is observable only during interphase?

- (A) Nuclear pore complex
- (B) Nucleolus
- (C) Heterochromatin
- (D) Outer nuclear membrane
- (E) Euchromatin

7. A structure that is continuous with RER is the

- (A) nuclear pore complex.
- (B) nucleolus.
- (C) heterochromatin.
- (D) outer nuclear membrane.
- (E) euchromatin.

8. Identify the structure that controls movement of proteins in and out of the nucleus.

- (A) Nuclear pore complex
- (B) Nucleolus
- (C) Heterochromatin
- (D) Outer nuclear membrane
- (E) Euchromatin

9. The site of transcriptional activity is the

- (A) nuclear pore complex.
- (B) nucleolus.
- (C) heterochromatin.
- (D) outer nuclear membrane.
- (E) euchromatin.

10. Clumps of nucleoprotein concentrated near the periphery of the nucleus are called

- (A) nuclear pore complex.
- (B) nucleolus.
- (C) heterochromatin.
- (D) outer nuclear membrane.
- (E) euchromatin.

Answers and Explanations

1. **D.** The nuclear pore complex contains a central aqueous channel that permits passage of small water-soluble molecules. However, movement of proteins in and out of the nucleus is selectively controlled by the nuclear pore complex via receptor-mediated transport (see Chapter 2 II E).
2. **C.** DNA contains the purines, adenine and guanine, and the pyrimidines, cytosine and thymine. In RNA, uracil, a pyrimidine, replaces thymine (see Chapter 2 VII A, VIII).
3. **C.** Each tRNA possesses a triplet of nucleotides, called an anticodon, which recognizes the complementary codon in mRNA (see Chapter 2 VIII B).
4. **B.** The S (synthesis) phase of the cell cycle is the period during which DNA replication and histone synthesis occur, resulting in duplication of the chromosomes. At the end of the S phase, each chromosome consists of two identical chromatids attached to one another at the centromere (see Chapter 2 IX B).
5. **D.** Klinefelter syndrome occurs only in men. This condition results from nondisjunction of the X chromosome during meiosis, resulting in an extra X chromosome in somatic cells. These cells therefore have a normal complement of autosomal chromosomes (22 pairs), and instead of one pair of sex chromosomes (XY), there is an extra X chromosome. These individuals have an XXY genotype, resulting in 47 total chromosomes rather than the normal complement of 46. This syndrome is an example of trisomy of the sex chromosomes. Down syndrome is an example of an autosomal trisomy, specifically trisomy of chromosome number 21. Both syndromes have profound complications (see Chapter 2 XI B Clinical Considerations).
6. **B.** The nucleolus is an inclusion, not bounded by a membrane, within the nucleus. It is observable during interphase but disappears during mitosis (see Chapter 2 III A).
7. **D.** The outer nuclear membrane is continuous with the rough endoplasmic reticulum (see Chapter 2 II A).
8. **A.** The nuclear pore complex selectively controls movements of water-soluble molecules and proteins in and out of the nucleus (see Chapter 2 II E).
9. **E.** The pale-staining euchromatin is the transcriptionally active chromatin in the nucleus (see Chapter 2 V A).
10. **C.** Heterochromatin is the dark-staining nucleoprotein near the periphery of the nucleus. It is transcriptionally inactive but may be responsible for proper chromosome segregation during meiosis (see Chapter 2 V A).

Cytoplasm and Organelles

I. OVERVIEW—THE CYTOPLASM

The cytoplasm contains three main structural components: **organelles**, **inclusions**, and the **cytoskeleton**. The fluid component is called the cytosol. The functional interactions among certain organelles result in the uptake and release of material by the cell, protein synthesis, and intracellular digestion.

II. STRUCTURAL COMPONENTS

A. Organelles (Figure 3.1) are metabolically active units of cellular matter.

1. The **plasma membrane**, which envelops the cell and forms a boundary between it and adjacent structures, is discussed in Chapter 1.

2. Ribosomes

- a. Structure.** Ribosomes are 12 nanometers (nm) wide and 25 nm long and consist of a **small** and a **large** subunit. The subunits are composed of several types of ribosomal ribonucleic acid (rRNA) and numerous proteins (Table 3.1; Figure 2.5).
- b.** Ribosomes may be free in the cytosol or bound to membranes of the rough endoplasmic reticulum (RER) or outer nuclear membrane. Whether free or bound, the ribosomes constitute a single interchangeable population.
- c.** A **polyribosome (polysome)** is a cluster of ribosomes along a single strand of messenger ribonucleic acid (mRNA) that is engaged in the synthesis of protein.
- d. Function.** Ribosomes are the sites where **mRNA is translated into protein**. Proteins destined for transport (secretory, membrane, and lysosomal) are synthesized on polyribosomes bound to the RER, whereas proteins not destined for transport are synthesized on polyribosomes in the cytosol.
 - (1) The **small ribosomal subunit** binds mRNA and activated transfer ribonucleic acids (tRNAs); the **codons** of the mRNA then **base-pair** with the corresponding **anti-codons** of the tRNAs.
 - (2) Next, an initiator tRNA recognizes the **start codon (AUG)** on the mRNA.
 - (3) The **large ribosomal subunit** then binds to the complex. **Peptidyl transferase** in the large subunit catalyzes peptide bond formation, resulting in addition of amino acids to the growing polypeptide chain.
 - (4) A **chain-terminating codon (UAA, UAG, or UGA)** causes release of the polypeptide from the ribosome, and the ribosomal subunits dissociate from the mRNA.

3. RER (Figures 3.1 and 3.2)

- a. Structure.** RER is a system of membrane-bounded sacs, or cavities. The outer surface of RER is studded with ribosomes, which makes it appear rough. The interior region of RER is called the **cisterna**, or the **lumen**. The outer nuclear membrane is **continuous** with the RER membrane, which brings the perinuclear cisterna into continuity with

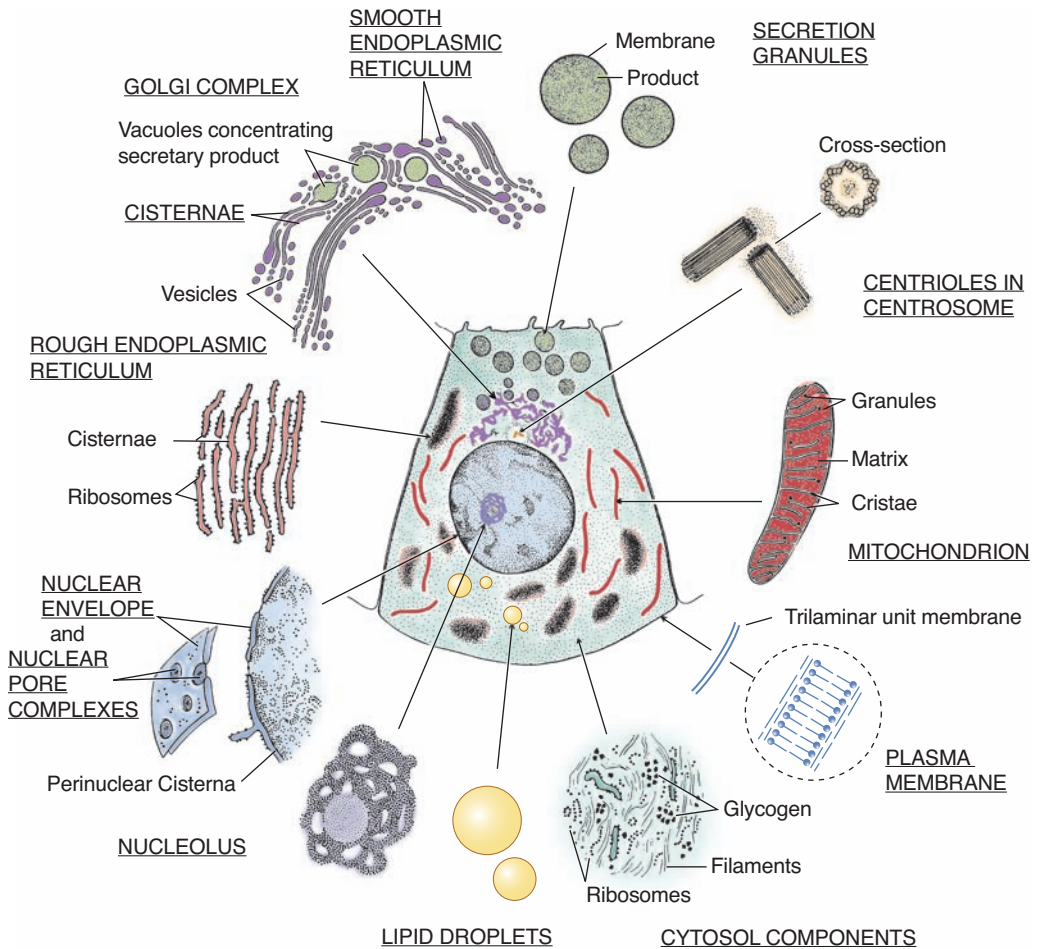

FIGURE 3.1. A eukaryotic cell and its major organelles and inclusions. (Adapted with permission from Fawcett DW: *Bloom and Fawcett's Textbook of Histology*, 12th ed. New York, Chapman & Hall, 1994, p 2.)

the cisternae of the RER. The RER membrane also has receptors (**ribophorins**) in its membrane to which the large ribosomal subunit binds.

- b.** RER is abundant in cells synthesizing **secretory proteins**; in such cells, the RER is organized into many parallel arrays.
- c.** The RER sac closest to the Golgi apparatus gives rise to buds free of ribosomes that form vesicles. It is known as a **transitional element**.
- d. Function.** The RER is where **membrane-packaged proteins** are synthesized, including secretory, plasma membrane, and lysosomal proteins. In addition, the RER **monitors** the assembly, retention, and even degradation of certain proteins.

table 3.1 Ribosome Composition

Subunit	rRNA Types	Number of Proteins
Large (60S)	5S	49
	5.8S	
	28S	
Small (40S)	18S	33

rRNA, ribosomal ribonucleic acid.

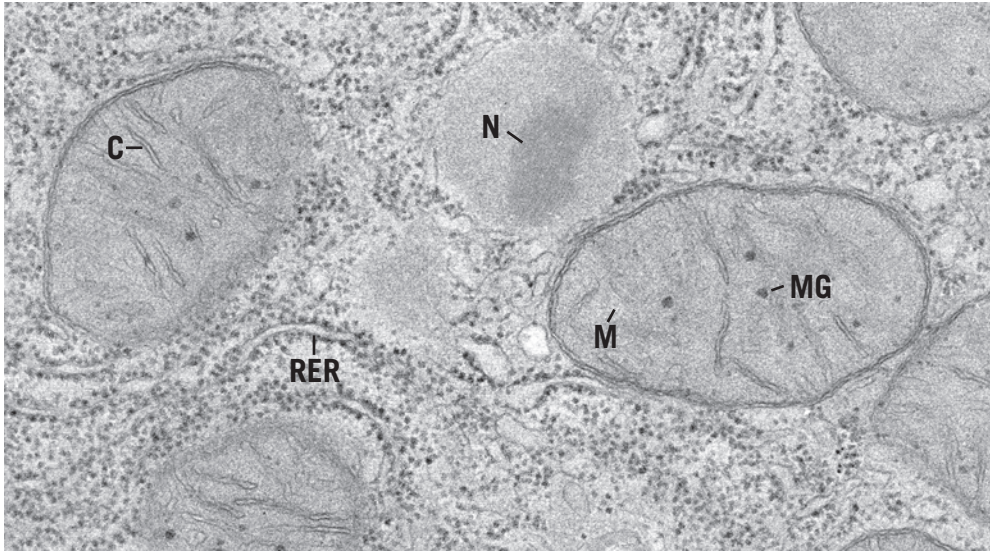

FIGURE 3.2. An electron micrograph showing rough endoplasmic reticulum (RER), portions of several mitochondria and their cristae (C), matrix (M), and matrix granules (MG), and a peroxisome with a nucleoid (N).

4. Smooth endoplasmic reticulum (SER)

- a. **Structure.** SER is an irregular network of membrane-bounded channels that lacks ribosomes on its surface, which makes it appear smooth.
- b. It usually appears as branching, anastomosing **tubules**, or **vesicles**, whose membranes do **not** contain ribophorins.
- c. SER is less common than RER but is prominent in cells synthesizing steroids, triglycerides, and cholesterol.
- d. **Function.** SER has different functions in different cell types.
 - (1) Steroid hormone synthesis occurs in SER-rich cells such as the Leydig cells of the testis, which make testosterone.
 - (2) Drug detoxification occurs in hepatocytes following proliferation of the SER in response to the drug phenobarbital; the oxidases that metabolize this drug are located in the SER.
 - (3) Muscle contraction and relaxation involve the release and recapture of Ca^{2+} by the SER in skeletal muscle cells, called the sarcoplasmic reticulum.

5. Annulate lamellae

- a. **Structure.** Annulate lamellae are parallel stacks of membranes (usually 6 to 10) that resemble the nuclear envelope, including its pore complexes. They are often arranged with their **annuli** (pores) in register and are frequently **continuous** with the RER.
- b. **Function.** Annulate lamellae are found in rapidly growing cells (e.g., germ cells, embryonic cells, and tumor cells), but their function and significance remain unknown.

6. Mitochondria (Figures 3.1 and 3.2)

- a. **Structure.** Mitochondria are rod-shaped organelles that are $0.2\ \mu\text{m}$ wide and up to $7\ \mu\text{m}$ long. They possess an outer membrane, which surrounds the organelle, and an inner membrane, which invaginates to form **cristae**. Mitochondria are subdivided into an **intermembrane compartment** between the two membranes and an inner **matrix compartment**. Granules within the matrix bind the divalent cations Mg^{2+} and Ca^{2+} .
- b. **Enzymes and genetic apparatus.** Mitochondria contain the following:
 - (1) All of the enzymes of the **Krebs (tricarboxylic acid [TCA]) cycle** in the matrix, except for succinate dehydrogenase, which is located on the inner mitochondrial membrane.
 - (2) **Elementary particles** (visible on negatively stained cristae) represent adenosine triphosphate (**ATP synthase**), a special enzyme embedded in the inner mitochondrial

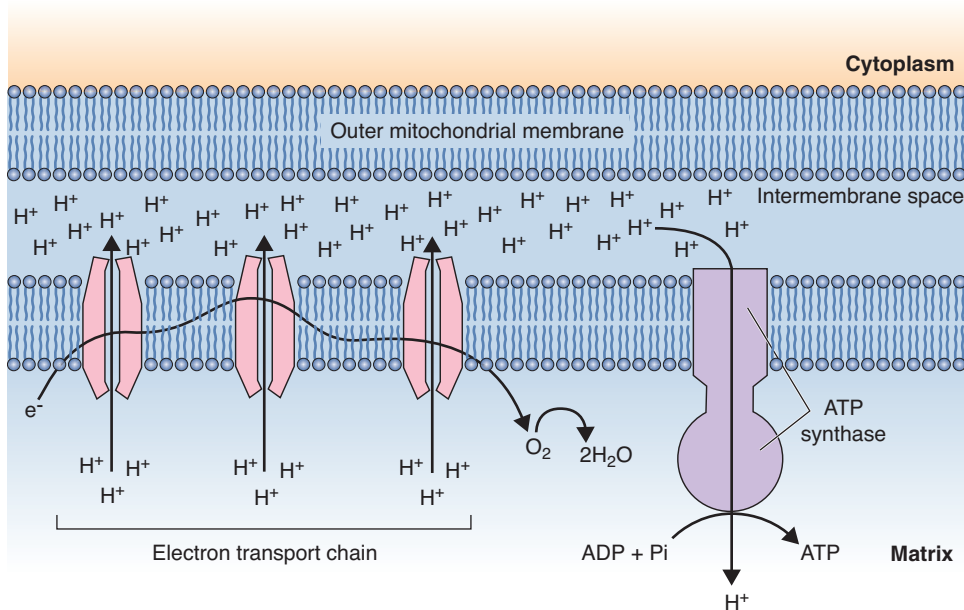

FIGURE 3.3. Chemiosmotic coupling mechanism for generating ATP in mitochondria. As electrons move (sequentially) along the enzyme complexes of the electron transport chain, H^+ ions (protons) are pumped from the matrix compartment across the inner mitochondrial membrane into the intermembrane compartment generating a proton gradient. This electrochemical proton gradient drives the production of ATP as protons pass down their electrochemical gradient through ATP synthase and reenter the matrix. As H^+ passes through ATP synthase, this enzyme uses the energy of the proton flow to drive the production of ATP from adenosine diphosphate ADP and P_i .

membrane. It consists of a head portion and a transmembrane H^+ carrier and is involved in **coupling oxidation to phosphorylation** of adenosine diphosphate (ADP) to form ATP (Figure 3.3).

- (3) A **genetic apparatus** in the matrix composed of circular deoxyribonucleic acid (DNA), mRNA, tRNA, and rRNA (with a limited coding capacity), although most mitochondrial proteins are encoded by nuclear DNA.

c. Origin and proliferation

- (1) Mitochondria may have **originated as symbionts** (intracellular parasites). According to this theory, anaerobic eukaryotic cells endocytosed aerobic microorganisms that evolved into mitochondria, which function in oxidative processes.
- (2) Mitochondria proliferate by division (fission) of preexisting mitochondria and typically have a 10-day life span. Proteins needed to sustain mitochondria are imported into them from the cytosol.

d. Mitochondrial ATP synthesis

- (1) Mitochondria synthesize ATP via the Krebs cycle, which traps chemical energy and produces ATP by **oxidation** of fatty acids, amino acids, and glucose.
- (2) ATP is also synthesized via a **chemiosmotic coupling mechanism** involving enzyme complexes of the **electron transport chain** and **ATP synthase** present in elementary particles of cristae (Figure 3.3).

e. Condensed mitochondria result from a conformational change in the orthodox form (typical morphology). The change occurs in response to an uncoupling of oxidation from phosphorylation.

- (1) In condensed mitochondria, the size of the inner compartment is decreased and the matrix density is increased. The intermembrane compartment is enlarged.
- (2) Condensed mitochondria are present in **brown fat cells**, which produce **heat**, rather than ATP because they have a special transport protein in their inner membrane that **uncouples** respiration from ATP synthesis (see Chapter 6 IV B 5 b).

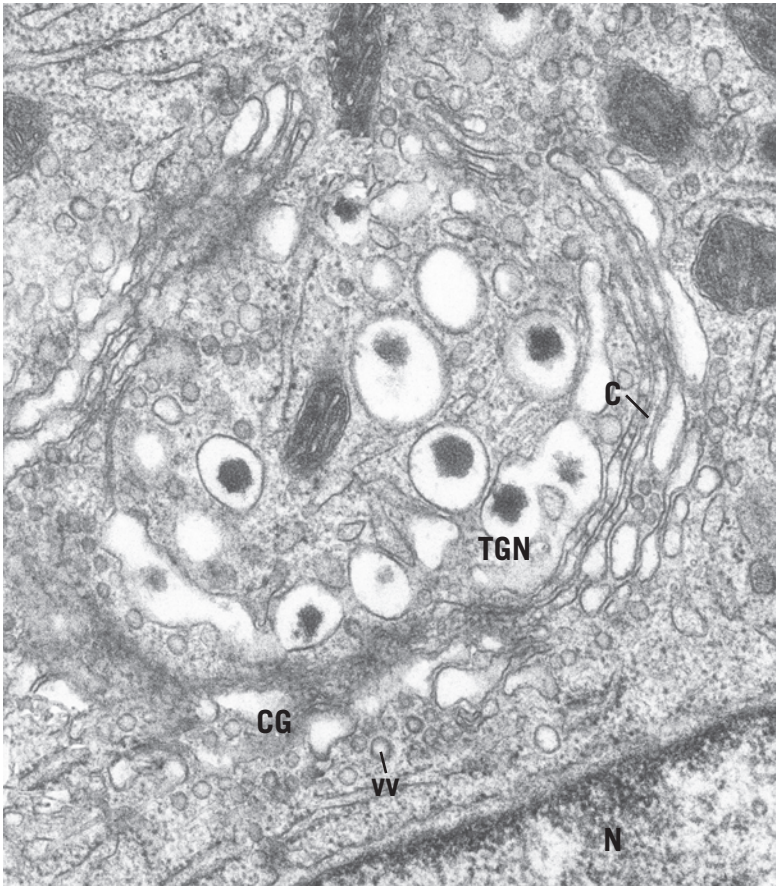

FIGURE 3.4. Electron micrograph of a Golgi apparatus showing a trans-Golgi network (TGN) with vacuoles and forming secretory granules, Golgi cisternae (C), and a VTC delivering proteins to the cis Golgi (CG) via tiny vesicles (vv). A portion of a nucleus (N) is also evident.

(3) Mitochondria **swell** in response to calcium, phosphate, and thyroxine, which induce an increase in water uptake and an uncoupling of phosphorylation; ATP reverses the swelling.

7. Golgi apparatus (complex) (Figures 3.1, 3.4, and 3.5)

a. Structure. The Golgi apparatus consists of several membrane-bounded **cisternae (sacculles)** arranged in a **stack** and positioned and held in place by microtubules. Cisternae are disk-shaped and slightly curved, with flat centers and dilated rims, but their size and shape vary. A distinct **polarity** exists across the Golgi stack with many vesicles present on one side and larger secretory granules (vacuoles) on the other.

b. Regions

- (1) The **cis face** of the Golgi apparatus typically lies deep in the cell toward the nucleus next to the RER. Its outermost cisterna is associated with a network of interconnected tubes and vesicles, called **vesicular–tubular clusters (VTC)** (Figures 3.4 and 3.5) (formerly thought to be a separate endoplasmic reticulum–Golgi-intermediate compartment called ERGIC).
- (2) The **medial compartment** of the Golgi apparatus is composed of several cisternae lying between the cis and trans faces.
- (3) The **trans face** of the Golgi apparatus lies at the side of the stack facing the plasma membrane and is associated with vacuoles and secretory granules.
- (4) The **trans-Golgi network (TGN)** lies apart from the last cisterna at the trans face and is separated from the Golgi stack. It sorts proteins for their final destinations.

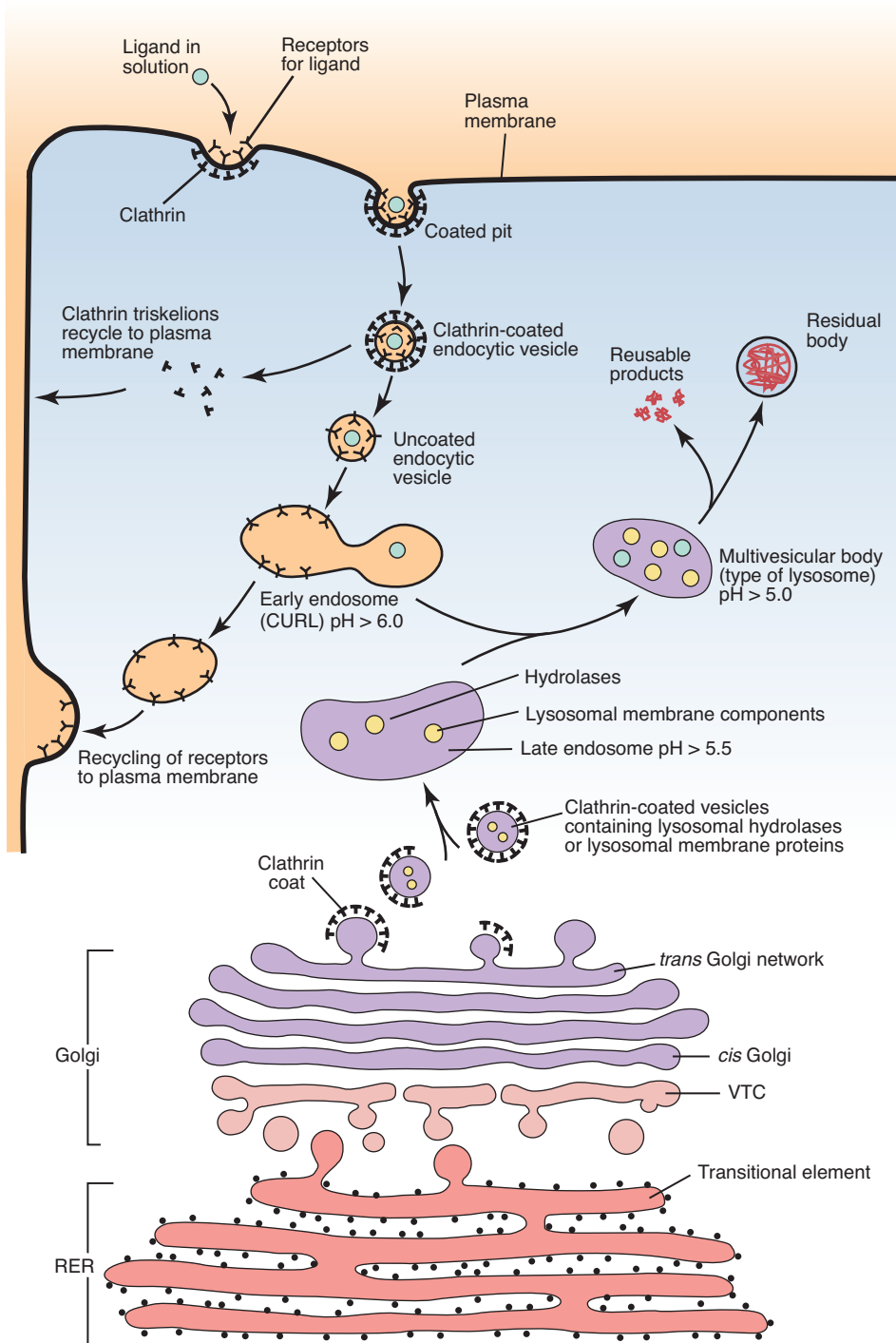

FIGURE 3.5. Receptor-mediated endocytosis of a ligand (e.g., low-density lipoproteins) and the lysosomal degradative pathway. Clathrin triskelions quickly recycle back to the plasma membrane. The receptors and ligands then uncouple in the early endosome (compartment for uncoupling of receptors and ligands [CURL]), which is followed by recycling of receptors back to the plasma membrane. The late endosome is the primary intermediate in the formation of lysosomes (e.g., multivesicular bodies). Material that is phagocytosed or organelles that undergo autophagy do not use the early endosomal pathway.

- c. Functions.** The Golgi apparatus processes membrane-packaged proteins synthesized in the RER and also recycles and redistributes membranes.
- 8. Coated vesicles** are characterized by a visible cytoplasmic surface coat.
- a. Clathrin-coated vesicles** (Figure 3.6)

(1) Structure. These vesicles are coated with clathrin, which consists of three large and three small polypeptide chains that form a **triskelion** (three-legged structure). Thirty-six clathrin triskelions associate to form a polyhedral cage-like lattice around the vesicle. Proteins called **adaptins** are also part of clathrin-coated vesicles. They recognize and recruit the clathrin coat, capture cargo receptors containing specific molecules, and help to establish the vesicle curvature. A guanosine triphosphate (GTP)-binding protein called **dynamain** forms a ring around the

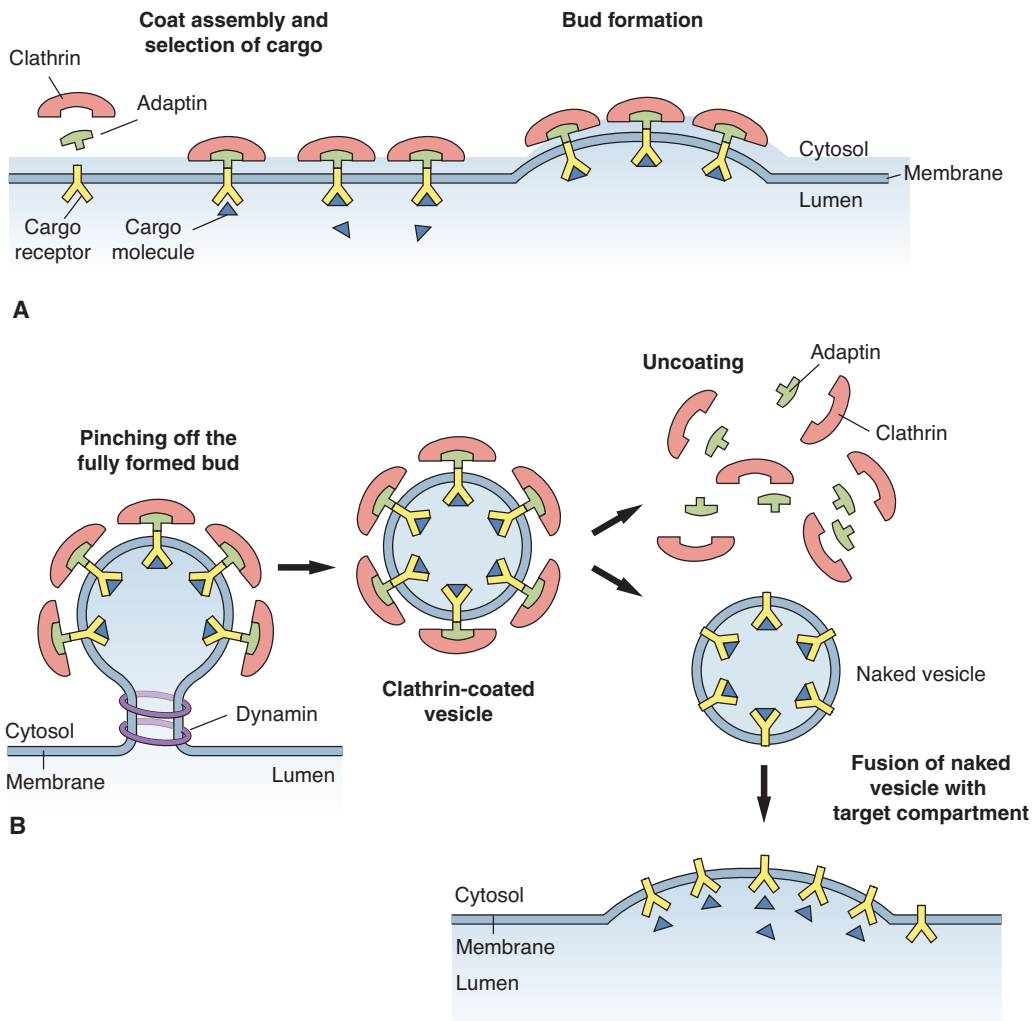

FIGURE 3.6. Formation and disassembly of a clathrin-coated vesicle involved in the transport of selected cargo molecules. **A.** Cargo receptors in the membrane of a donor organelle recognize transport signals on cargo molecules and select specific molecules. Adaptin coat proteins recognize and bind the specific cargo receptors that have captured a selected set of cargo molecules, ensuring that only they will be incorporated into the lumen of the new clathrin-coated vesicle. Adaptin also recruits clathrin and binds it to the outer surface of the forming bud. **B.** As the budding vesicle becomes fully formed, dynamain proteins assemble around its neck and constrict it to pinch off the vesicle. The clathrin and adaptin are quickly removed, and the uncoated (naked) vesicle then fuses with the membrane of its target organelle and releases the cargo molecules into its lumen. (Modified from Alberts B, Johnson A, Lewis J, et al.: *Molecular Biology of the Cell*, 4th ed. New York, Garland Publishing, 2002, p 718.)

neck of a budding vesicle or pit and aids in pinching it off the parent membrane to form a free clathrin-coated vesicle (Figure 3.6).

(2) Function

- (a) Clathrin-coated vesicles are formed during **receptor-mediated uptake (endocytosis)** of specific molecules by the cell. After uptake, the vesicles quickly lose their coats, and clathrin and adaptins return to the plasma membrane for recycling (Figure 3.5).
- (b) Clathrin-coated vesicles also function in the **signal-directed (regulated) transport** of proteins from the TGN either to the secretory granule pathway or to the late endosome–lysosome pathway. After the clathrin-coated vesicle loses its coat, the naked vesicle fuses with a donor membrane compartment, and the clathrin and adaptin molecules are reused within the cell in other transport vesicles (Figure 3.6).

b. Coatomer-coated vesicles

- (1) **Structure.** These vesicles have coats consisting of coatomer, which does not form a cage-like lattice around vesicles. Coatomer is a large protein complex formed by individual **coat protein** subunits called **COPs**. Assembly of coatomer depends on the protein **ADP-ribosylation factor (ARF)**, which binds GTP, becomes activated, and recruits coatomer subunits. ARF also helps to select the cargo molecules.

(2) Function

- (a) Coatomer-coated vesicles mediate the continuous **constitutive protein transport** (default pathway; bulk flow) within the cell. Specific GTP-binding proteins are present at each step of vesicle budding and fusion, and proteins called **SNARES** ensure that the vesicle docks and fuses only with its correct target membrane. Coated vesicle SNARES (v-SNARES) recognize and bind to complementary target SNARES (t-SNARES) to deliver not only cargo molecules but also membrane to the target compartment (Figure 3.7).
- (b) Coatomer-coated vesicles transport proteins from the RER to the VTC to the Golgi apparatus, from one Golgi cisterna to another, and from the TGN to the plasma membrane.
 - (i) COP-II transports molecules forward from the RER to the VTC to the cis Golgi and across the cisternae to the TGN (**anterograde transport**).
 - (ii) COP-I facilitates **retrograde transport** (from the VTC or any Golgi cisternal compartment or from the TGN) to the RER. It is still questionable whether or not COP-I facilitates anterograde transport, but recent findings suggest that they might move forward between Golgi regions to the TGN.

**CLINICAL
CONSIDERATIONS**

The interaction of v-SNARES with t-SNARES is essential for neurotransmitter release, via exocytosis, at chemical synapses. At the presynaptic nerve terminal, one of the t-SNARES is SNAP-25, a fusion protein. **Botox** (botulinum neurotoxin A) cleaves SNAP-25 and prevents the synaptic vesicles from anchoring and releasing their neurotransmitter, thus preventing neuromuscular transmission and contraction. This leads to a flaccid paralysis of the postsynaptic muscle.

- c. Caveolin-coated vesicles.** These coated vesicles are less common and less well understood than those of the previous two categories.

- (1) **Structure.** Caveolae are invaginations of the plasma membrane in endothelial and smooth muscle cells. They possess a distinct coat formed by the protein caveolin.
- (2) **Function.** Caveolae have been associated with cell signaling and a variety of transport processes, such as transcytosis and endocytosis.

9. Lysosomes

- a. Structure.** Lysosomes are dense membrane-bound organelles of diverse shape and size that function to degrade material. They may be identified in sections of tissue by cytochemical staining for **acid phosphatase**. Lysosomes possess special

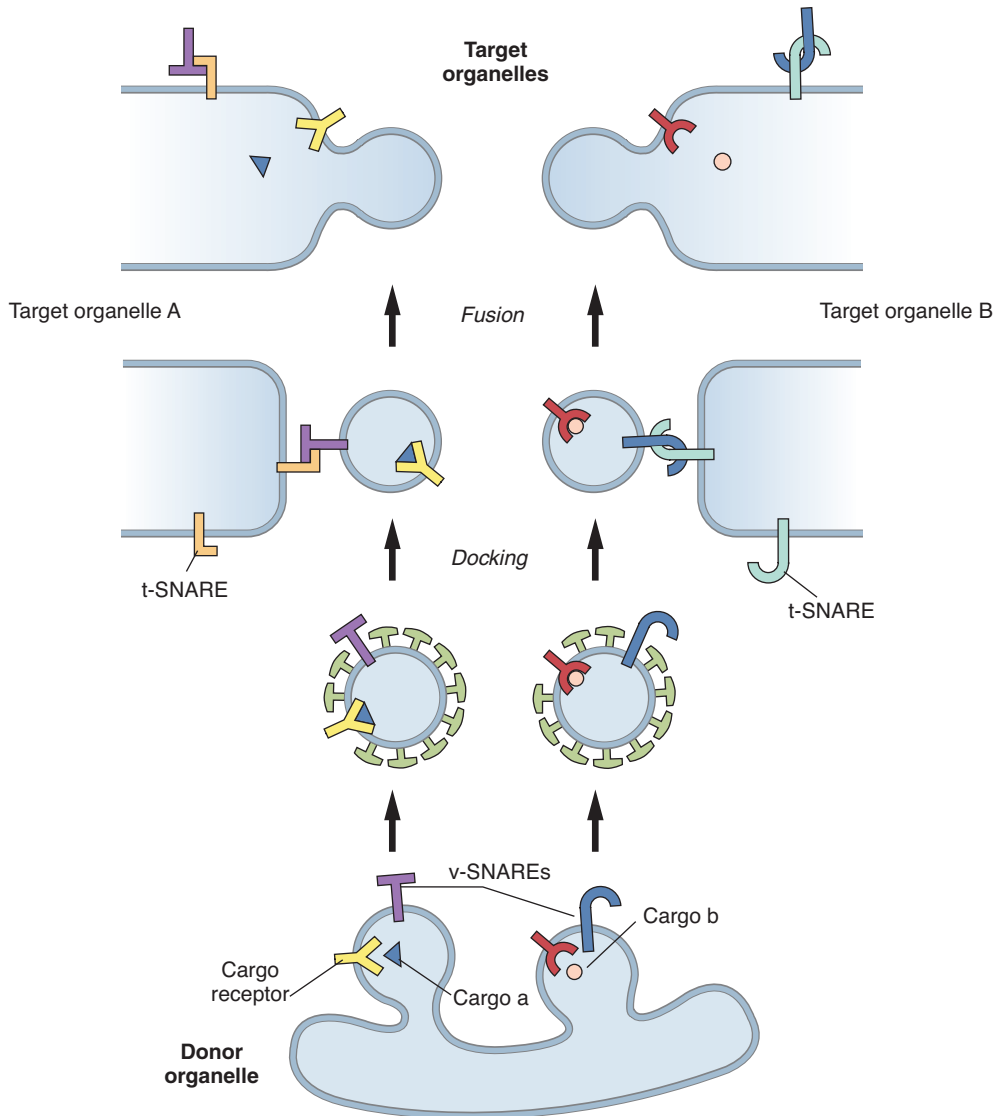

FIGURE 3.7. Coated vesicles are moved along cytoskeletal elements to their destination by motor molecules, but once there, they must recognize and fuse with only the correct target organelle membrane. This is achieved by proteins on the surface of the vesicle, called vesicle SNAREs (v-SNAREs), that recognize and bind to complementary target SNAREs (t-SNAREs) on the membrane of the correct target organelle. First docking of the vesicle and then fusion occurs as the vesicle not only contributes its contents (cargo) but also adds its membrane to that of the organelle. (Modified from Alberts B, Johnson A, Lewis J, et al.: *Molecular Biology of the Cell*, 4th ed. New York, Garland Publishing, 2002, p 721.)

membrane proteins and approximately 50 acid hydrolases, which are synthesized in the RER. ATP-powered proton pumps in the lysosome membrane maintain an **acid pH** (<5).

- b. Formation.** Lysosomes are formed when sequestered material fuses with a **late endosome**, and enzymatic degradation begins. Formation of a lysosome via one lysosomal pathway (Figure 3.5) involves the following intermediates:

(1) Early endosomes

- (a)** These irregular vesicles near the cell periphery form part of the pathway for receptor-mediated endocytosis and contain receptor–ligand complexes.

A HETEROPHAGY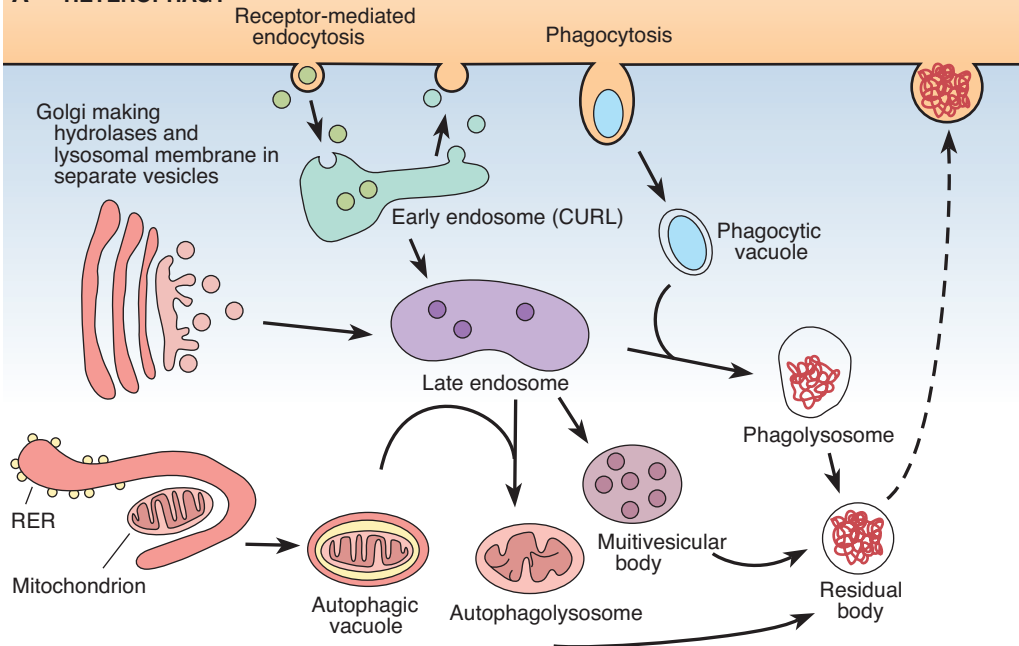 **B AUTOPHAGY**

FIGURE 3.8. Heterophagy refers to the intracellular digestion of material taken into the cell from outside (top of illustration), whereas autophagy is the digestion of parts of the cell itself (bottom). The different pathways and the types of lysosomes involved in each pathway are shown.

- (b) They are also known as the compartment for uncoupling of receptors and ligands (**CURL**).
- (c) Their acidic interiors ($\text{pH} < 6$) are maintained by ATP-driven proton pumps. The acidity aids in the uncoupling of receptors and ligands; receptors return to the plasma membrane and ligands move to a late endosome.

(2) Late endosomes

- (a) Late endosomes play a **key role** in various lysosomal pathways and therefore are sometimes known as the intermediate compartment.
- (b) These irregular vesicles ($\text{pH} < 5.5$) deep within the cell receive ligands via microtubular transport of vesicles from early endosomes.
- (c) Late endosomes contain **both lysosomal hydrolases and lysosomal membrane proteins**; these are formed in the RER, transported to the Golgi complex for processing, and delivered in separate vesicles to late endosomes.¹
- (d) Once late endosomes have received a full complement of lysosomal enzymes, they begin to degrade their ligands and are classified as lysosomes.

c. Types of lysosomes (Figure 3.8). Lysosomes are named after the content of recognizable material; otherwise, the general term **lysosome** is used.

- (1) **Multivesicular bodies** are formed by fusion of an early endosome containing endocytic vesicles with a late endosome.

¹The terms primary and virgin lysosomes, formerly used for tiny vesicles believed to be lysosomes that have not yet engaged in digestive activity, are no longer used.

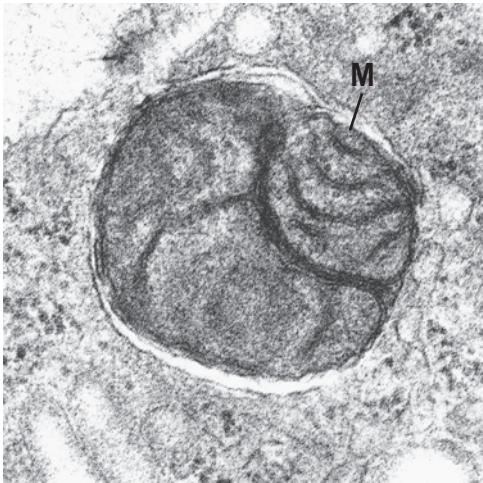

FIGURE 3.9. Electron micrograph of an autophagic vacuole containing mitochondria (M). Once an autophagic vacuole fuses with a late endosome or lysosome (to form an autophagolysosome) further digestion occurs, making the organelles inside unrecognizable and resulting in a structure identified simply as a lysosome.

- (2) **Phagolysosomes** are formed by fusion of a **phagocytic vacuole** with a late endosome or a lysosome.
- (3) **Autophagolysosomes** are formed by fusion of an **autophagic vacuole** (Figure 3.9) with a late endosome or lysosome. Autophagic vacuoles are formed when cell components targeted for destruction become enveloped by smooth areas of membranes derived from the RER.
- (4) **Residual bodies** are lysosomes of any type that have expended their capacity to degrade material. They contain **undegraded material** (e.g., lipofuscin and hemosiderin) and eventually may be excreted from the cell.

10. Peroxisomes (Figure 3.2)

- a. **Structure.** Peroxisomes (also known as **microbodies**) are membrane-bound, spherical, or ovoid organelles that may be identified in cells by a cytochemical reaction for **catalase**. In stained preparations, they appear as small organelles (0.15–0.25 μm in diameter); they may be larger in hepatocytes. Peroxisomes may contain a **nucleoid**, a crystalline core consisting of urate oxidase (uricase); the human peroxisome lacks a nucleoid.
- b. They originate from preexisting peroxisomes, which grow by importing specific cytosolic proteins that are recognized by receptor proteins (called **peroxins**) in the peroxisomal membrane. Then the peroxisome divides by fission; it has a life span of approximately 5 to 6 days.
- c. **Function.** Peroxisomes contain various **enzymes** whose functions vary from the oxidation of long-chain fatty acids to the synthesis of cholesterol to the detoxification of substances such as ethanol.

CLINICAL CONSIDERATIONS

Peroxisomal diseases

- 1. **Zellweger syndrome** is a genetic disease in which normal peroxisomes are absent. Infants with this syndrome have profound neurological disorders and liver and kidney problems and usually die within a few months. Electron micrographs of biopsies from these patients reveal empty peroxisomes, lacking enzymes. Although peroxisomal enzymes may be synthesized, they become dislocated in the cytosol.
- 2. **Adrenoleukodystrophy** is caused by the inability of peroxisomes to metabolize fatty acids. Therefore, lipids accumulate in the nervous system and adrenal glands, impairing their function.

B. Inclusions. Inclusions are accumulations of material that is **not metabolically active**. They usually are present in the cytosol only **temporarily**.

1. **Glycogen** appears as small clusters (or in hepatocytes as larger aggregates, known as **rosettes**) of electron-dense 20- to 30-nm β -particles, which are similar in appearance to but larger than ribosomes. Glycogen is not bound by a membrane but frequently lies close to the SER. Glycogen serves as a **stored energy source** that can be degraded to glucose, which enters the bloodstream to elevate blood sugar levels.
2. **Lipid droplets** vary markedly in size and appearance depending on the method of fixation, and they are not bound by a membrane. Lipid droplets are storage forms of **triglycerides** (an energy source) and **cholesterol** (used in the synthesis of steroids and membranes).
3. **Lipofuscin** appears as membrane-bound, electron-dense granular material varying greatly in size and often containing lipid droplets. Lipofuscin represents a residue of undigested material present in residual bodies. Because the amount of this material increases with age, it is called **age pigment**. It is most common in nondividing cells (e.g., cardiac muscle cells, neurons) but also is found in hepatocytes.
4. **Centrosome** (see Figures 2.7, 3.1, and 3.10)
 - a. **Structure.** The centrosome is located near the nucleus. It contains two **centrioles** and a cloud of **pericentriolar material**. The centrioles exist as a pair of cylindrical rods (each 0.2 μm wide and 0.5 μm long) at right angles to one another. Each member of the pair is composed of nine triplets of microtubules (9 + 0 axoneme pattern) arranged radially in the shape of a pinwheel.
 - b. The centrioles **self-duplicate** in the S phase of the cell cycle, as each parent centriole forms a **procentriole** at right angles to itself.
 - c. Centrioles also form **basal bodies**, which appear identical to unpaired centrioles and which give rise to the axonemes of cilia and flagella.
 - d. **Function**
 - (1) The centrosome is the major **microtubule-organizing center** in the cell.
 - (2) The **pericentriolar cloud** of material contains hundreds of ring-shaped structures composed of γ -tubulin, and each ring serves as a starting point for the polymerization of one microtubule.

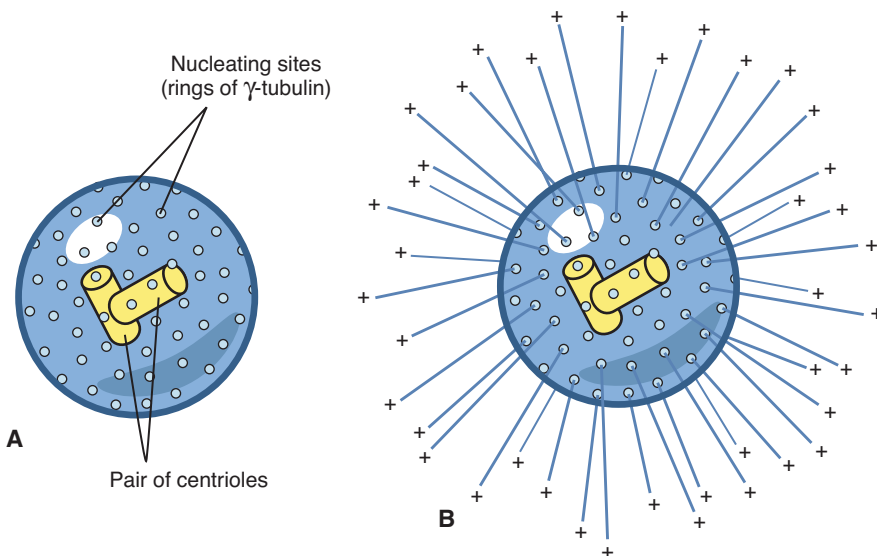

FIGURE 3.10. Polymerization of tubulin at a centrosome. **(A)** A centrosome consists of an amorphous cloud of material containing γ -tubulin rings that initiate microtubule polymerization. Within the cloud is a pair of centrioles. **(B)** A centrosome with attached microtubules. The minus end of each microtubule is embedded in the centrosome, having grown from a nucleating ring, whereas the plus end of each microtubule is free in the cytoplasm. (Modified from Alberts B, Bray D, Johnson A, et al.: *Essential Cell Biology*. New York, Garland Publishing, 1998, p 521.)

- (3) Centrioles play no role in nucleating microtubules, but they help to maintain the organization of the centrosome.
- (4) The centrosome itself is also duplicated during interphase (S phase), and then separates to form the poles of the mitotic spindle, where microtubules originate and converge.

C. Cytoskeleton. The cytoskeleton is the structural framework within the cytosol. It functions in maintaining cell shape, stabilizing cell attachments, facilitating endocytosis and exocytosis, and promoting cell movement. It includes the following major components:

1. Microtubules

- a. **Structure.** Microtubules are straight, hollow tubules 25 nm in diameter and made of **tubulin**. They have a rigid wall composed of 13 protofilaments, each of which consists of a linear arrangement of tubulin dimers; each dimer consists of nonidentical α - and β -tubulin subunits.
- b. Microtubules are **polar**, with polymerization (assembly) and depolymerization (disassembly) occurring preferentially at the **plus end** when **GTP** is bound to tubulin dimers.
- c. Microtubules have **microtubule-associated proteins** (MAPs), which stabilize them and bind them to other cytoskeletal components and organelles. They also are associated with **kinesin** and **cytoplasmic dynein**, two force-generating proteins, which serve as motors for vesicle or organelle movement. Kinesin moves cargo toward the plus end of the microtubule (outward), whereas cytoplasmic dynein moves it toward the minus end (inward).
- d. **Function.** Microtubules maintain cell shape; aid in the transport of macromolecules within the cytosol; assemble into the mitotic spindle during mitosis and ensure the correct distribution of chromosomes to daughter cells; and assist in the formation of cell appendages called cilia and flagella, which beat rhythmically and precisely.

2. Actin filaments (microfilaments)

- a. **Structure.** Actin filaments measure 7 nm in diameter and are composed of globular actin monomers (**G actin**) linked into a **double helix** (F actin). They are thin, flexible, and abundant in cells.
- b. Actin filaments display **polarity** similar to that of microtubules; that is, their polymerization and depolymerization occur preferentially at the **plus end** when **ATP** is bound by G actin.
- c. Many **actin-binding proteins** associate with G actin and modify their properties.
- d. Actin filaments are abundant at the periphery of the cell, where they are anchored to the plasma membrane via one or more intermediary proteins (e.g., α -actinin, vinculin, and talin).
- e. **Function.** Actin filaments play a role in many **cellular processes**, such as establishing focal contacts between the cell and the extracellular matrix, locomotion of nonmuscle cells, formation of the contractile ring (in dividing cells), and the folding of epithelia into tubes during development.

- 3. **Intermediate filaments** are 8 to 10 nm in diameter. They constitute a population of heterogeneous filaments that includes keratin, vimentin, desmin, glial fibrillary acidic protein (GFAP), lamins, and neurofilaments (Table 3.2). (Desmin and GFAP sometimes copolymerize with vimentin and may be categorized as vimentin-like filaments.) In general, intermediate filaments **provide mechanical strength** to cells. They lack polarity and do not require GTP or ATP for assembly, which occurs along the entire length of the filament.

CLINICAL CONSIDERATIONS

Tumor diagnosis is often based on immunocytochemical identification of the intermediate filaments in the tumor cells because the type of intermediate filament present identifies the tissue from which the metastatic cancer cells originated. For example, an undifferentiated tumor that has metastasized to the bladder can be identified as a carcinoma (of epithelial origin) if it stains immunocytochemically in a histological section after applying a cytokeratin antibody.

table 3.2 Major Classes of Intermediate Filaments

Protein	Location	Function
Keratin: 29 distinct isoforms (16 acidic, 13 neutral/basic)	Epithelial cells	Structural support and tension-bearing role; enables cells to withstand the stress caused by stretching; keratin tonofilaments are associated with desmosomes and hemidesmosomes. Keratin serves as an immunological marker for tumors arising from epithelia.
Vimentin-containing filaments	Fibroblasts, endothelial cells, chondroblasts, and various mesenchymal cells	Forms a cage-like structure around nucleus; structural support for cell. Vimentin serves as an immunological marker for tumors arising from connective tissue.
Desmin + vimentin*	Skeletal, cardiac, smooth muscle	Forms a framework linking myofibrils and myofilaments. Desmin serves as an immunological marker for tumors arising from muscle.
GFAP + vimentin*	Astrocytes, oligodendrocytes, Schwann cells, neurons	Provides structural support. GFAP serves as immunological marker for tumors arising from glia.
Neurofilaments NF-L (70 kDa) NF-M (140 kDa) NF-H (210 kDa)		Provide support for axons and dendrites. Neurofilaments serve as immunological markers for tumors of neuronal origin.
Lamina A, B, and C	Nuclear lamina of all cells	Form a two-dimensional meshwork lining the inner surface of the inner nuclear membrane; organize peripheral nuclear chromatin.

GFAP, glial fibrillary acidic protein.

*Desmin and GFAP are shown with vimentin because they may copolymerize with it; they are sometimes categorized as vimentin-like filaments.

III. INTERACTIONS AMONG ORGANELLES

Organelles are involved in important cellular processes, such as the uptake and release of material by cells, protein synthesis, and intracellular digestion. These various interactions provide the basis for a functional approach to examine some dynamics of cell biology.

A. Uptake and release of material by cells

1. Endocytosis is the **uptake (internalization) of material by cells**. Endocytosis includes pinocytosis, receptor-mediated endocytosis, and phagocytosis.

a. Pinocytosis (“cell drinking”) is the **nonspecific (random) uptake** of extracellular fluid and material in solution into pinocytic vesicles.

b. Receptor-mediated endocytosis is the **specific uptake** of a substance (e.g., low-density lipoproteins [LDLs] and protein hormones) by a cell that has a plasma membrane receptor for that substance (which is termed a **ligand**). It involves the following sequence of events (Figure 3.5):

- (1) A ligand **binds specifically** to its receptors on the cell surface.
- (2) Ligand–receptor complexes cluster into a **clathrin-coated** pit, which invaginates and gives rise to a clathrin-coated vesicle containing the ligand.
- (3) The cytoplasmic clathrin coat is rapidly **lost**, leaving an **uncoated endocytic vesicle** containing the ligand.

CLINICAL CONSIDERATIONS

Familial hypercholesterolemia is associated with a decreased ability of cells to take in cholesterol, which normally is ingested by receptor-mediated endocytosis of LDLs.

1. This disease is caused by an inherited genetic defect that results in an inability to synthesize LDL receptors or in the synthesis of defective receptors unable to bind either to LDLs or to clathrin-coated pits.
2. It is characterized by an elevated level of cholesterol in the bloodstream. This facilitates early development of **atherosclerosis**, which may be fatal.

- c. Phagocytosis (“cell eating”)** is the uptake of microorganisms, other cells, and particulate matter (frequently of foreign origin) by a cell. Phagocytosis usually involves cell surface receptors. It is characteristic of cells—particularly **macrophages**—that degrade proteins and cellular debris and involves the following sequence of events:
- (1) A macrophage binds via its **Fc receptors** to a bacterium coated with the antibody immunoglobulin G (IgG) or via its C3b receptors to a complement-coated bacterium.
 - (2) Binding progresses until the plasma membrane completely envelops the bacterium, forming a phagocytic vacuole.
- 2. Exocytosis** is the **release of material** from the cell via fusion of a secretory granule membrane and the plasma membrane. It **requires interaction of receptors in both the secretory granule membrane and the plasma membrane** as well as the **coalescence** (adherence and joining) of the two phospholipid membrane bilayers. Exocytosis takes place in both regulated and constitutive secretion.
- a. Regulated** (signal directed) **secretion** is the release, in response to an **extracellular signal**, of proteins and other materials **stored** in the cell.
 - b. Constitutive secretion** (default pathway) is the more or less **continuous** release of material (e.g., collagen and plasma proteins) without any intermediate storage step. An extracellular signal is **not** required for constitutive secretion.
- 3. Membrane recycling** maintains a relatively constant plasma membrane surface area following exocytosis. In this process, the secretory granule membrane added to the plasma membrane surface during exocytosis is **retrieved** through endocytosis via clathrin-coated vesicles. This membrane is returned to the TGN via early endosomes for further recycling. Figure 3.11 illustrates endocytic pathways used by cells.

B. Protein synthesis

- 1. Synthesis of membrane-packaged proteins** involves translation of mRNAs encoding the protein on polyribosomes at the surface of the RER, transport of the growing polypeptide chain across the RER membrane and **into the cisterna (lumen)**, and its processing within the RER. These water-soluble proteins will bud from the RER and be transported in vesicles either for transfer into the **lumen** (or interior) **of another organelle** or for **secretion** from the cell.
- a. A three-step process translates mRNA as follows:** mRNA binds to the small subunit of a ribosome that has three binding sites (A, P, and E) for tRNA molecules (Figure 3.12). The tRNA anticodon sites base-pair with complementary codon sites in the mRNA, and because only **one particular type** of the many tRNAs in a cell can base-pair with each codon, it is the **codon** that determines which amino acid will be added to the peptide chain. Once the start codon (AUG for methionine) is recognized and the initiator tRNA (bearing methionine) is attached to the P site, the large ribosome subunit combines with the small subunit, and protein synthesis begins. The next codon is recognized by an aminoacyl tRNA bearing the proper amino acid, which then binds to the A site (1st step). Methionine at the P site forms the first peptide bond with the incoming amino acid forming a dipeptide (2nd step). The mRNA moves a distance of one codon (three nucleotides) through the small subunit, and the “spent” initiator tRNA moves to the E site and is ejected, leaving the A site empty so that a new aminoacyl tRNA can bind (3rd step). The A site then becomes occupied by an aminoacyl tRNA bearing the next amino acid to be added, which forms a peptide bond with the growing chain at the P site, and the initiator tRNA is ejected from the E site and the process repeats over and over until the stop codon is reached and protein synthesis ceases. The ribosome moves along the mRNA in the 5′ to 3′ direction using acylated tRNAs as adapters to add each amino acid to the end of the growing peptide chain, which is always located at the P site of the large subunit of the ribosome.
- b. Transport of the newly formed peptide into the RER cisterna** is thought to occur by a mechanism described by the **signal hypothesis** as follows (Figure 3.13):

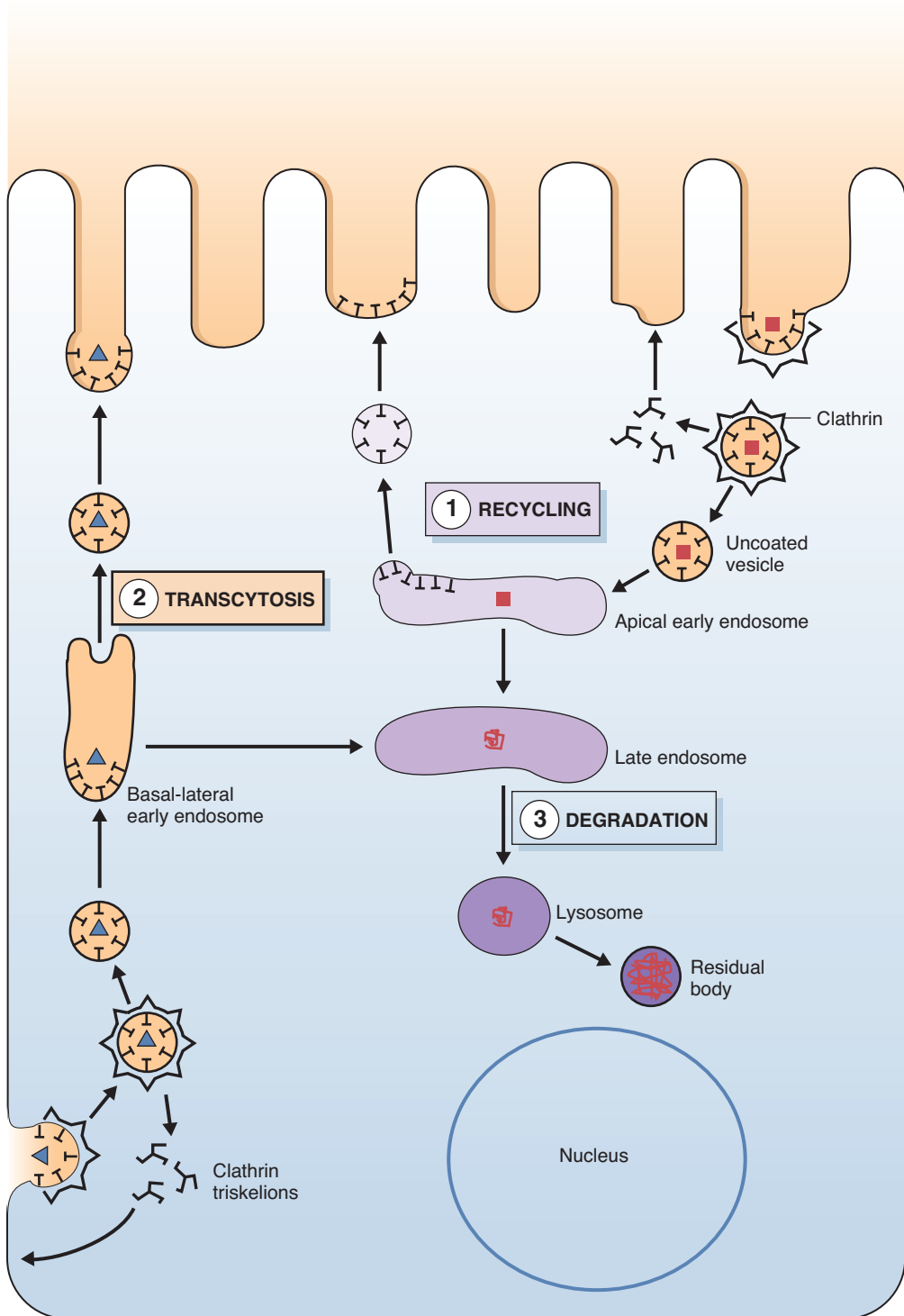

FIGURE 3.11. Pathways used by receptors and ligands following endocytosis. (1) Recycling of receptors to the same plasma membrane surface. (2) Transcytosis from one surface (e.g., basal-lateral) to another (e.g., apical). Transcytosis can occur in either direction, but separate early endosome compartments near the domain of vesicle entry are used. (3) Degradation: If not retrieved from either early endosome compartment, the ligands move to a common late endosome, which subsequently becomes a lysosome, where degradation is completed.

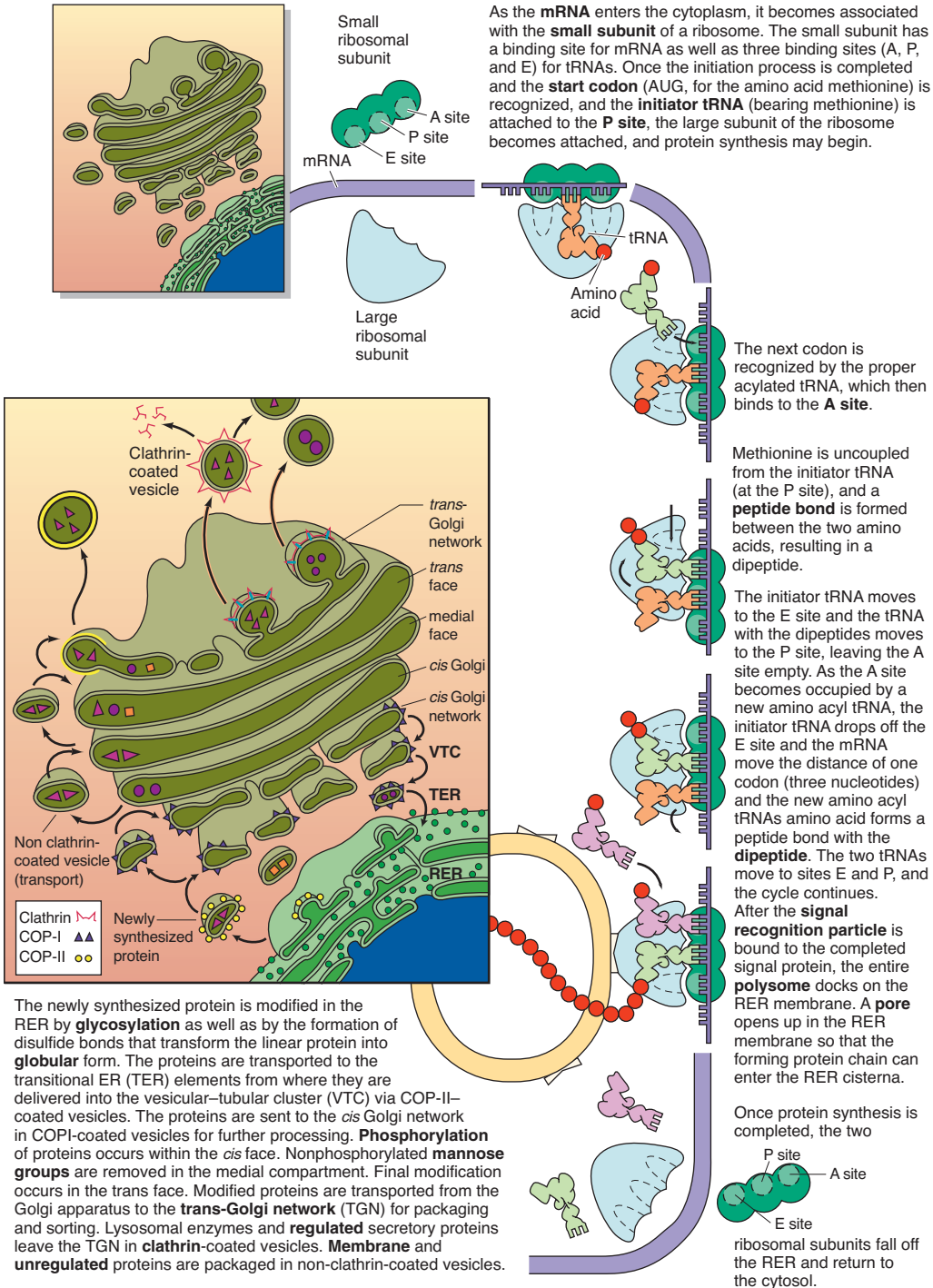

FIGURE 3.12. A diagram illustrating protein synthesis (From Gartner LP and Hiatt JL: *Color Atlas of Histology*, 5th ed. Baltimore, MD, Lippincott William & Wilkins, 2009, p 8.)

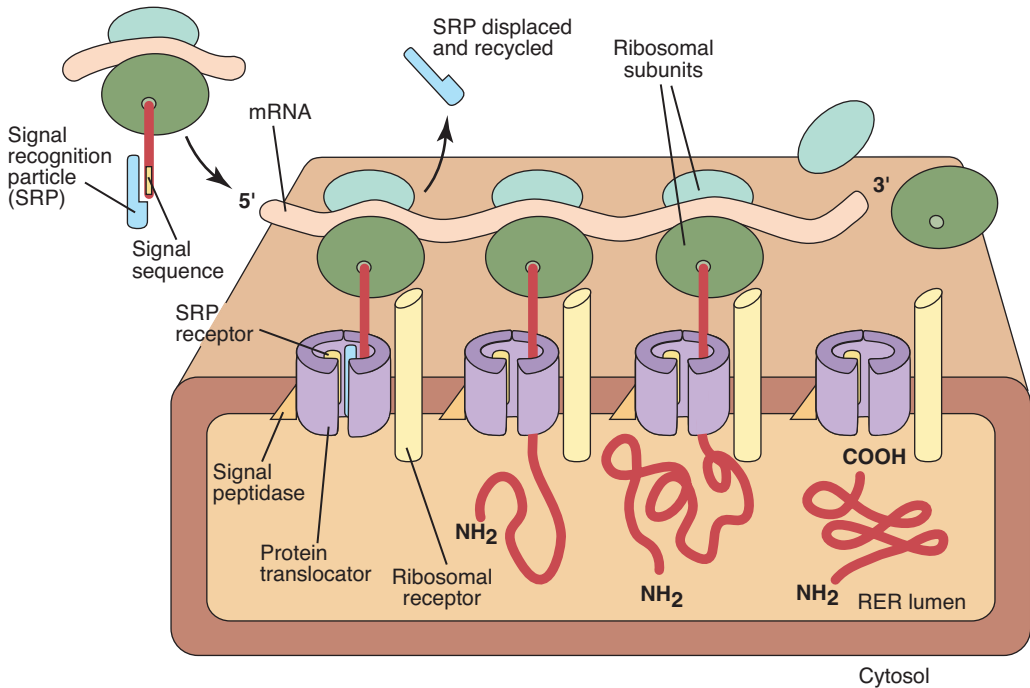

FIGURE 3.13. The signal hypothesis. The signal sequence of a newly formed secretory polypeptide binds to an SRP that delivers the ribosome–peptide–SRP complex to a receptor on the RER. The SRP is recycled, and the polypeptide is translocated into the cisterna of the RER, where a signal peptidase cleaves off the signal sequence.

- (1) mRNAs for secretory, membrane, and lysosomal proteins contain codons that encode a **signal sequence**.
- (2) When the signal sequence is formed on the ribosome, a **signal recognition particle (SRP)** in the cytosol binds to it.
- (3) Synthesis of the growing chain stops until the SRP facilitates the relocation of the polysome to **SRP receptors** in the RER membrane.
- (4) The large subunits of the ribosomes interact with ribosome receptor proteins, which bind them to the RER membrane. The SRP detaches, and multisubunit protein translocators form a **pore** across the RER membrane. Synthesis resumes, and the newly formed polypeptide is threaded through the pore and into the RER cisterna (lumen).

b. Posttranslational modification in the RER

- (1) After the newly formed polypeptide enters the cisterna, a **signal peptidase** cleaves the signal sequence from it.
- (2) The polypeptide is glycosylated.
- (3) Disulfide bonds form, converting the linear polypeptide into a globular form.

c. Protein transport from the RER to the cis Golgi (Figure 3.14)

- (1) Transitional elements of the RER give rise to **COP-II coatamer-coated vesicles** containing newly synthesized protein.
- (2) These vesicles move to the **VTC** where they deliver the protein.
- (3) The **VTC** appears to be the first way station for the segregation of anterograde versus retrograde transport in the secretory pathway. Either proteins move forward toward the **cis Golgi**, or if they are RER-resident proteins that escaped from the RER, they are captured by a specific membrane receptor protein and returned in **COP-I coatamer-coated vesicles** to the RER along a microtubule-guided pathway.

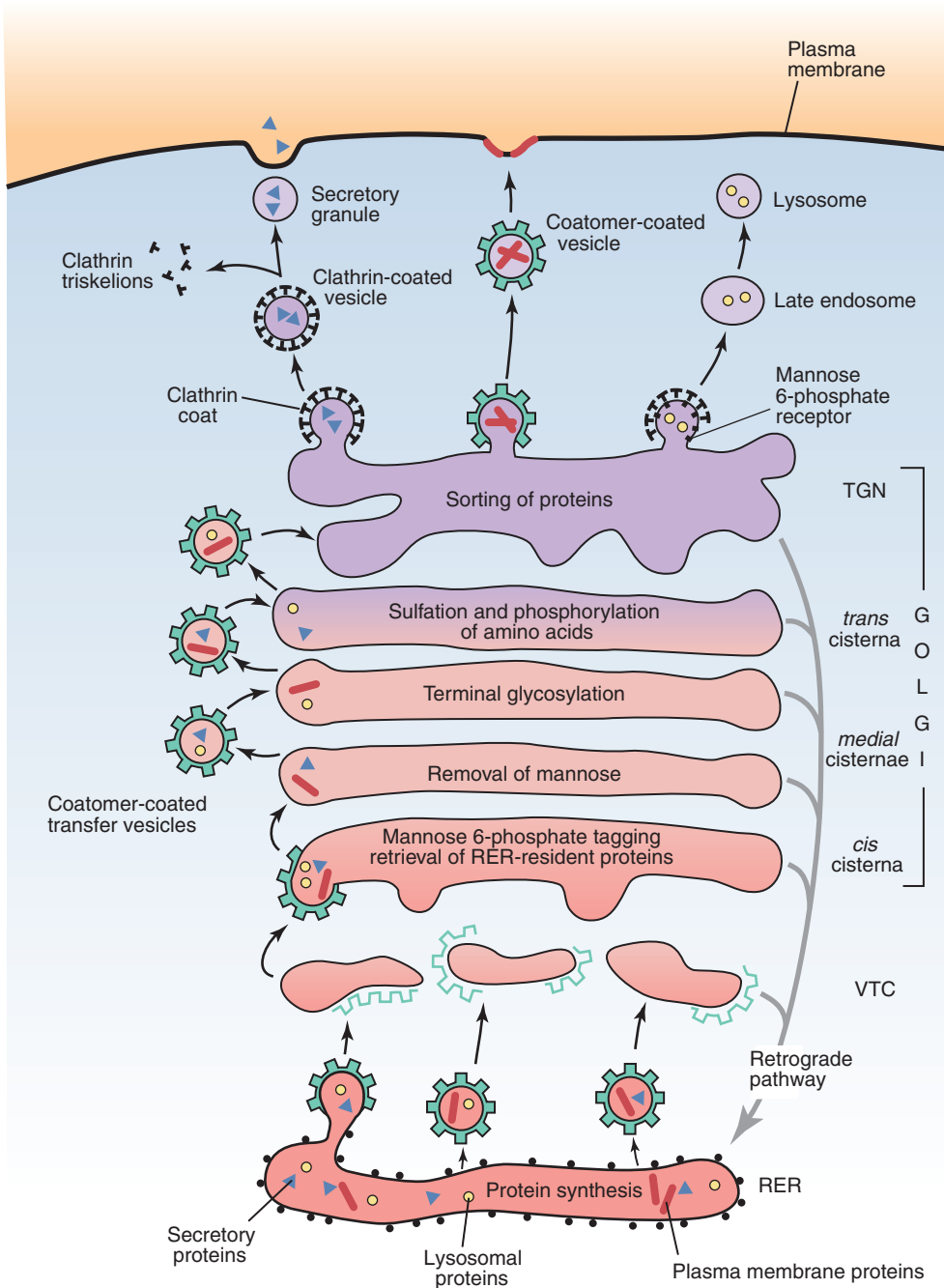

FIGURE 3.14. The pathways of secretory proteins in separate compartments of the Golgi complex. Proteins synthesized in the RER include secretory (\blacktriangle), membrane ($|$), and lysosomal (\bullet) proteins. These proteins bud off the transitional element of the RER via COP-coated vesicles and enter the vesicular-tubular cluster (VTC). From here they are transported to the cis Golgi via COP-coated vesicles. Anterograde passage through the Golgi cisternae is either via COP-coated vesicles or by cisternal maturation. Cisternal maturation coupled with retrograde vesicular transport of Golgi enzymes is currently a favored view. Only COP-I vesicles are thought to function in retrograde transport (from Golgi to VTC or RER), but both COP-II and COP-I may function in anterograde transport. Not all proteins undergo all of the chemical modifications (e.g., only lysosomal proteins undergo tagging with mannose 6-phosphate). Final sorting occurs in the trans-Golgi network (TGN).

- d. **Anterograde transport from the VTC to the cis Golgi** is via COP-II coatomer-coated vesicles.
- e. **Movement of material anterograde among the Golgi subcompartments** may occur by cisternal maturation and/or by vesicular transport, as follows:
 - (1) Cisternae containing proteins may change in biochemical composition as they move intact across the stack.
 - (2) COP-II-coated vesicles may bud off one cisterna and fuse with the dilated rim of another cisterna.
 - (3) Although both mechanisms have been observed, the precise way that anterograde transport occurs across the Golgi stack of cisternae is unresolved.
 - (4) **Retrograde** vesicular transport occurs between Golgi cisternae and between the Golgi and the **VTC** or RER via COP-I-coated vesicles.
- f. **Protein processing in the Golgi complex** (Figure 3.14) occurs as proteins move from the cis to the trans face of the Golgi complex through **distinct cisternal subcompartments**. Protein processing may include the following events, each of which occurs in a different cisternal subcompartment:
 - (1) Proteins targeted for lysosomes are tagged with mannose 6-phosphate in the *cis* cisterna.
 - (2) Mannose residues are removed in cis and medial cisternae.
 - (3) Some proteins undergo terminal glycosylation with sialic acid residues and galactose.
 - (4) Sulfation and phosphorylation of amino acid residues take place.
 - (5) A membrane similar in composition and thickness to the plasma membrane is acquired.
- g. **Sorting of proteins in TGN** (Figure 3.14)
 - (1) **Regulated secretory proteins** are sorted from membrane and lysosomal proteins and delivered via clathrin-coated vesicles to condensing vacuoles, in which removal of water via ionic exchanges yields **secretory granules**.
 - (2) **Lysosomal proteins** are sorted into clathrin-coated regions of the TGN that have receptors for mannose 6-phosphate and are delivered to late endosomes via clathrin-coated vesicles.
 - (3) **Plasma membrane proteins** are sorted into coatomer-coated regions of the TGN and delivered to the plasma membrane in COP-II coatomer-coated vesicles.
- 2. **Synthesis of transmembrane proteins** also takes place on polyribosomes at the surface of the RER, but rather than entering the lumen, the transfer process is **halted** (by a **stop-transfer sequence**), and the transmembrane protein becomes anchored in the RER membrane. The ultimate destination of this protein will be the RER membrane, the membrane of another organelle, or the plasma membrane.
- 3. **Synthesis of cytosolic proteins** takes place on polyribosomes lying **free** in the cytosol and is directed by mRNAs that **lack** signal codons. Such proteins (e.g., protein kinase and hemoglobin) are released directly into the cytosol.

C. Intracellular digestion

- 1. **Nonlysosomal digestion** is the degradation of cytosolic constituents by mechanisms outside of the vacuolar lysosomal pathway. The major site for the degradation of unwanted proteins is the **proteasome**, a cylindrical complex of nonlysosomal proteases. Proteins marked for destruction are enzymatically tagged with **ubiquitin**, which delivers them to the proteasome, where they are broken down to small peptides.
- 2. **Lysosomal digestion** (Figure 3.8) is the degradation of material within various types of lysosomes by lysosomal enzymes. Different lysosomal compartments are involved, depending on the origin of the material to be degraded.
 - a. **Heterophagy** is the ingestion and degradation of **foreign material** taken into the cell by receptor-mediated endocytosis or phagocytosis.
 - (1) Digestion of **endocytosed** ligands occurs in **multivesicular bodies** (Figure 3.8).
 - (2) Digestion of **phagocytosed** microorganisms and foreign particles begins and may be completed in **phagolysosomes**.

- b. **Autophagy** is the segregation of an organelle or other cell constituents within membranes from the RER to form an **autophagic vacuole** (Figure 3.9), which is subsequently digested in an **autophagolysosome**.
- c. **Crinophagy** is the fusion of **hormone secretory granules** and lysosomes and their subsequent digestion. Crinophagy is used to remove **excess numbers** of secretory granules from the cell.

CLINICAL CONSIDERATIONS

Lysosomal storage diseases are hereditary disorders caused by a deficiency in specific lysosomal acid hydrolases. Therefore, **lysosomes** *are unable to degrade certain compounds*, which accumulate and interfere with cell function.

1. **Tay-Sachs disease** is characterized by glycolipids (namely, G_{M2} gangliosides) accumulating in the lysosomes of neurons as a result of a deficiency of the enzyme hexosaminidase A. The disease is most common in children of central European Jewish descent. The large buildup of gangliosides in neurons of the brain results in marked degenerative changes in the central nervous system, and death usually occurs before the age of 4 years.
2. A hallmark of **Hurler syndrome** is that glycosaminoglycans (GAGs) and mucopolysaccharides accumulate in the heart, brain, liver, and other organs. This rare inherited disease is caused by a deficiency in any 1 of 10 lysosomal enzymes involved in the sequential degradation of GAGs. Clinical features of Hurler syndrome include skeletal deformities, enlarged organs, progressive mental deterioration, deafness, and death before the age of 10 years.
3. **Glycogen storage diseases** are caused by a hereditary defect in an enzyme involved in either the synthesis or the degradation of glycogen. As a result, glycogen accumulates most often in the liver, skeletal muscle, and the heart, but the major organ involvement depends on the particular enzymatic defect. There are at least 10 distinct glycogen storage diseases.

Review Test

Directions: Each of the numbered items or incomplete statements in this section is followed by answers or by completions of the statement. Select the ONE lettered answer or completion that is BEST in each case.

1. Which of the following organelles divides by fission?
(A) Golgi complex
(B) RER
(C) Peroxisome
(D) SER
(E) Centriole
2. A 30-year-old man with very high blood cholesterol levels (290 mg/dL) has been diagnosed with premature atherosclerosis. His father died of a heart attack at age 45, and his mother, aged 44, has coronary artery disease. Which of the following is the most likely explanation of his condition?
(A) He has a lysosomal storage disease and cannot digest cholesterol.
(B) He has a peroxisomal disorder and produces low levels of hydrogen peroxide.
(C) The SER in his hepatocytes has proliferated and produced excessive amounts of cholesterol.
(D) He has a genetic disorder and synthesizes defective LDL receptors.
(E) He is unable to manufacture endosomes.
3. Movement of protein from the RER to the VTC takes place in which of the following cell components?
(A) A caveolin-coated vesicle
(B) A clathrin-coated vesicle
(C) A coatamer I-coated vesicle
(D) A coatamer II-coated vesicle
(E) An early endosome
4. The retrieval of secretion granule membrane immediately after exocytosis occurs in which of the following cell components?
(A) A caveolin-coated vesicle
(B) A clathrin-coated vesicle
(C) A coatamer I-coated vesicle
(D) A coatamer II-coated vesicle
(E) An early endosome
5. Movement of protein from trans to cis Golgi cisternae occurs in which of the following cell components?
(A) A caveolin-coated vesicle
(B) A clathrin-coated vesicle
(C) A coatamer I-coated vesicle
(D) A coatamer II-coated vesicle
(E) An early endosome
6. Uncoupling of endocytosed ligands from receptors takes place in which of the following cell components?
(A) A caveolin-coated vesicle
(B) A clathrin-coated vesicle
(C) A coatamer I-coated vesicle
(D) A coatamer II-coated vesicle
(E) An early endosome
7. Movement of acid hydrolases from the trans-Golgi network to a late endosome takes place in which of the following cell components?
(A) A caveolin-coated vesicle
(B) A clathrin-coated vesicle
(C) A coatamer I-coated vesicle
(D) A coatamer II-coated vesicle
(E) An early endosome
8. Which of the following cytoskeletal components is associated with kinesin?
(A) Keratin
(B) Lamin A
(C) Microfilament
(D) Microtubule
(E) Neurofilament

9. Which of the following consists of globular actin monomers linked into a double helix?

- (A) Keratin
- (B) Lamin A
- (C) Microfilament
- (D) Microtubule
- (E) Neurofilament

10. Which of the following has a rigid wall composed of 13 protofilament strands?

- (A) Keratin
- (B) Lamin A
- (C) Microfilament
- (D) Microtubule
- (E) Neurofilament

11. Which of the following provides structural support to astrocytes?

- (A) Keratin
- (B) Lamin A
- (C) Microfilament
- (D) Microtubule
- (E) Neurofilament

12. This tissue section from a tumor has been immunochemically stained for the intermediate filament protein glial fibrillary acidic protein (GFAP). Based on the reddish-brown staining observed (arrow), the tumor has originated from which of the following?

- (A) Oligodendrocytes
- (B) Chondrocytes
- (C) Neurons
- (D) Endothelial cells
- (E) Fibroblasts



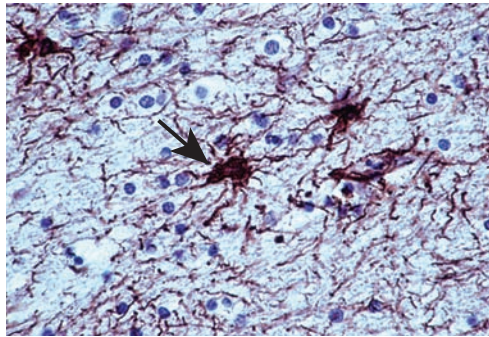

Answers and Explanations

1. **C.** A peroxisome originates from preexisting peroxisomes. It imports specific cytosolic proteins and then undergoes fission. The other organelle that divides by fission is the mitochondrion (see Chapter 3 II A 10).
2. **D.** Cells import cholesterol by the receptor-mediated uptake of LDLs in coated vesicles. Certain individuals inherit defective genes and cannot make LDL receptors, or they make defective receptors that cannot bind to clathrin-coated pits. The result is an inability to internalize LDLs, which leads to high levels of LDLs in the bloodstream. High LDL levels predispose a person to premature atherosclerosis and increase the risk of heart attacks (see Chapter 3 III A 1 Clinical Considerations).
3. **D.** Transport of protein from the RER to the VTC occurs via (COP-II) coatomer-coated vesicles (see Chapter 3 III B c).
4. **B.** Membrane recycling after exocytosis of the contents of a secretion granule occurs via clathrin-coated vesicles (see Chapter 3 III A 3).
5. **C.** Transfer of material among the cisternae of the Golgi complex in a retrograde direction takes place via (COP-I) coatomer-coated vesicles (see Chapter 3 III B e).
6. **E.** The uncoupling of ligands and receptors internalized by receptor-mediated endocytosis occurs in the early endosome (see Chapter 3 II A 9 b).
7. **B.** Proteins targeted for lysosomes (via late endosomes) leave the trans-Golgi network in clathrin-coated vesicles (see Chapter 3 II A 8 a).
8. **D.** Kinesin is a force-generating protein associated with microtubules. It serves as a molecular motor for the transport of organelles and vesicles outward, away from the centrosome (see Chapter 3 II C 1).
9. **C.** Globular actin monomers (G actin) polymerize into a double helix of filamentous actin (F actin), also called a microfilament, in response to the regulatory influence of a number of actin-binding proteins (see Chapter 3 II C 2).
10. **D.** A microtubule consists of α - and β -tubulin dimers polymerized into a spiral around a hollow lumen to form a fairly rigid tubule. When cross-sectioned, the microtubule reveals 13 protofilament strands, which represent the tubulin dimers present in one complete turn of the spiral (see Chapter 3 II C 1).
11. **E.** Glial filaments are a type of intermediate filament composed of glial fibrillary acidic protein and present in fibrous astrocytes. These filaments are supportive, but they may play additional roles in both normal and pathologic processes in the central nervous system (see Chapter 3 II C 3).
12. **A.** The intermediate filament protein glial fibrillary acidic protein (GFAP) is present in glial cells, including microglia, oligodendrocytes, fibrous astrocytes, and Schwann cells. Vimentin is found in cells of connective tissue origin, which include fibroblasts, chondrocytes, and endothelial cells. Neurons contain intermediate neurofilaments, which would not stain for either GFAP or vimentin (Chapter 3 II C 3 Clinical Considerations).

Extracellular Matrix

I. OVERVIEW—THE EXTRACELLULAR MATRIX

- A. Structure.** The extracellular matrix is an **organized meshwork of macromolecules** surrounding and underlying cells. Although it varies in composition, in general it consists of an amorphous **ground substance** (containing primarily glycosaminoglycans [GAGs], proteoglycans, and glycoproteins) and **fibers** (Figure 4.1).
- B. Functions.** The extracellular matrix, along with water and other small molecules (e.g., nutrients, ions), constitutes the **extracellular environment**. By affecting the metabolic activities of cells in contact with it, the extracellular matrix may alter the cells and influence their shape, migration, division, and differentiation.

II. GROUND SUBSTANCE

- A. GAGs** are long, unbranched polysaccharides composed of **repeating identical disaccharide units**.
1. An **amino sugar**, either *N*-acetylglucosamine or *N*-acetylgalactosamine, is always one of the repeating disaccharides.
 2. Because GAGs are commonly **sulfated** and usually possess a **uronic acid sugar**, which has a carboxyl group in the repeating disaccharide unit, they have a strong **negative charge**.
 3. GAGs are generally linked to a **core protein**.
 4. The attraction of osmotically active cations (e.g., Na^+) to GAGs results in a heavily hydrated matrix that strongly **resists compression**.
 5. Their extended random coils occupy large volumes of space because they do not fold compactly.
 6. GAGs may be classified into four main groups on the basis of their chemical structure (Table 4.1).
 - a. **Hyaluronic acid** is a very large unsulfated molecule up to 20 μm in length that is not attached to a core protein.
 - b. The other three GAG groups are **chondroitin sulfate** and **dermatan sulfate**, **heparin** and **heparan sulfate**, and **keratan sulfate**.

CLINICAL CONSIDERATIONS

Taking the popular dietary supplement **chondroitin sulfate** and/or **glucosamine** has been reported to reduce the risk of osteoarthritis, joint degeneration, and cartilage deterioration, but the findings are equivocal. In a recent large-scale study, patients with knee osteoarthritis experienced significantly less pain and increased function while taking these compounds when compared with patients on placebo, but radiographic evidence from examining knee joint degeneration was complicated by the fact that the placebo group had a smaller loss of cartilage than had been anticipated on the basis of prior research results, so no definite conclusions could be reached.

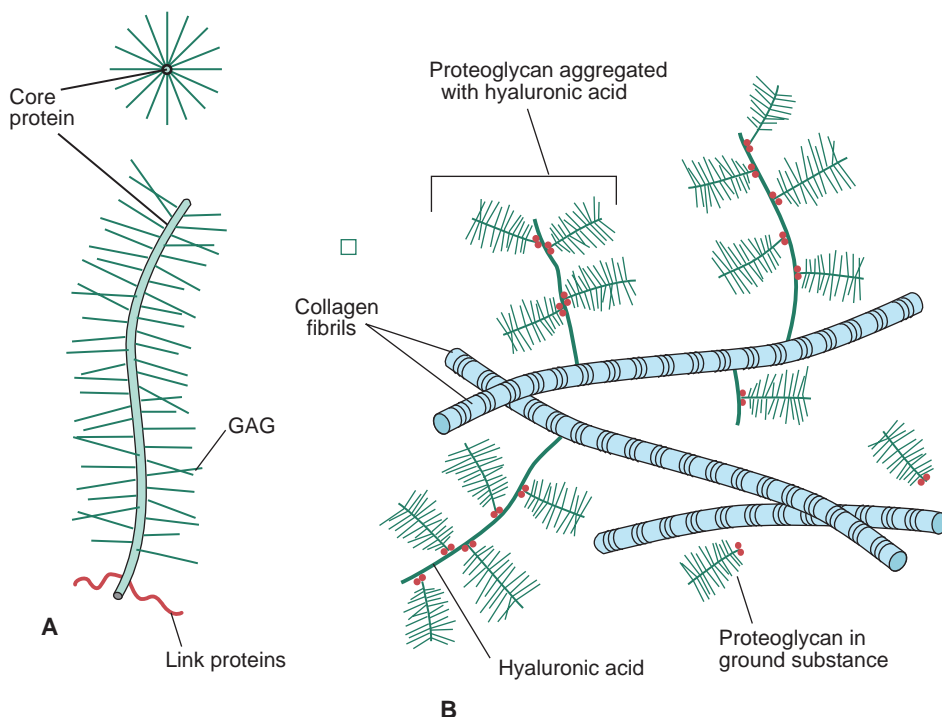

FIGURE 4.1. Components of the extracellular matrix. **(A)** Proteoglycan molecule, two views. **(B)** Relationships among various extracellular matrix molecules. GAG, glycosaminoglycan. (Adapted with permission from Henrikson RC, Kaye GI, Mazurkiewicz JE: *NMS Histology*. Baltimore, Lippincott Williams & Wilkins, 1997, p 104.)

B. Proteoglycans consist of a **core protein** from which many **GAGs** extend. These large molecules are shaped like a bottlebrush (Figure 4.1A).

1. Proteoglycans may attach to hyaluronic acid via their core proteins to form large complex aggregates.
2. Their core proteins, their molecular size, and the number and types of GAGs they contain show marked heterogeneity.
3. **Function.** Proteoglycans act as binding sites for **growth factors** (e.g., fibroblast growth factor) and **other signaling molecules**. They confer unique attributes to the extracellular matrix in certain locations (e.g., **selective permeability** in the filtration barrier of the glomerulus).

C. Glycoproteins are multifunctional molecules whose domains bind to components of the extracellular matrix and to receptors on the cell surface, thereby promoting adhesion between the cell and the matrix.

table 4.1 Classification of Glycosaminoglycans

Group	Glycosaminoglycans	Linked to Core Protein	Sulfated	Major Locations in Body
I	Hyaluronic acid	No	No	Synovial fluid, vitreous humor, cartilage, skin, most connective tissues
II	Chondroitin sulfate	Yes	Yes	Cornea, cartilage, bone, adventitia of arteries
	Dermatan sulfate	Yes	Yes	Skin, blood vessels, heart valves
III	Heparin	Yes	Yes	Lung, skin, liver, mast cells
	Heparan sulfate	Yes	Yes	Basal laminae, lung, arteries, cell surfaces
IV	Keratan sulfate	Yes	Yes	Cornea, cartilage, nucleus pulposus of intervertebral disks

1. Fibronectin

a. Types and location

- (1) Matrix fibronectin, an **adhesive glycoprotein**, forms fibrils in the extracellular matrix.
- (2) Cell surface fibronectin is a protein that transiently attaches to the surface of cells.
- (3) Plasma fibronectin is a circulating plasma protein that functions in blood clotting, wound healing, and phagocytosis.

b. Function. Fibronectin is a **multifunctional** molecule.

- (1) Fibronectin has domains for **binding collagen, heparin**, various **cell-surface receptors**, and **cell adhesion molecules (CAMs)**.
- (2) It **mediates cell adhesion** to the extracellular matrix by binding to fibronectin receptors on the cell surface.

CLINICAL CONSIDERATIONS

Wound healing in adults involves the formation of **fibronectin tracks** along which cells migrate to their destinations.

1. In **connective tissue**, wound healing is often characterized by migration of fibroblasts across blood clots, where they adhere to fibronectin.
2. In **epithelia**, wound healing involves reepithelialization, which depends on the **basal lamina serving as a scaffold** for cell migration to cover the denuded area; epithelial cell proliferation and replacement then occur.

2. **Laminin** is located in basal laminae, where it is synthesized by adjacent epithelial cells, and in external laminae surrounding muscle cells and Schwann cells.

- a. The arms of this large **cross-shaped glycoprotein** have binding sites for cell surface receptors (integrins), heparan sulfate, type IV collagen, and entactin.

- b. **Function.** Laminin mediates interaction between epithelial cells and the extracellular matrix by anchoring the cell surface to the basal lamina.

3. **Entactin** is a component of all basal (and external) laminae.

- a. This sulfated adhesive glycoprotein **binds laminin**.

- b. **Function.** Entactin links laminin with type IV collagen in the lamina densa.

4. **Tenascin** is an adhesive glycoprotein most abundant in embryonic tissues.

- a. Tenascin is secreted by glial cells in the developing nervous system.

- b. **Function.** Tenascin promotes cell–matrix adhesion and thus plays a role in cell migration.

5. **Chondronectin**, a glycoprotein in cartilage, attaches chondrocytes to type II collagen.

- a. This **multifunctional** molecule has binding sites for collagen proteoglycans and cell surface receptors.

- b. **Function.** By influencing the composition of its extracellular matrix, chondronectin plays a role in the development and maintenance of cartilage.

6. **Osteonectin**

- a. This extracellular-matrix calcium-binding glycoprotein found in bone is synthesized by osteoblasts.

- b. It has binding sites for type I collagen and for integrins of osteoblasts and osteocytes.

- c. **Function.** Osteonectin plays a role in bone formation and remodeling and in maintaining bone mass by influencing calcification.

- D. **Fibronectin receptors**, which belong to the **integrin family of receptors**, are transmembrane proteins consisting of two polypeptide chains.

1. Because they enable cells to adhere to the extracellular matrix, they are known as **CAMs**.

2. They bind to fibronectin via a specific tripeptide sequence (Arg–Gly–Asp; RGD sequence); other extracellular adhesive proteins also contain this sequence.

3. **Function.** They link fibronectin outside the cell to cytoskeletal components (e.g., actin) inside the cell (Figure 4.2) and may activate cell-signaling pathways which determine the

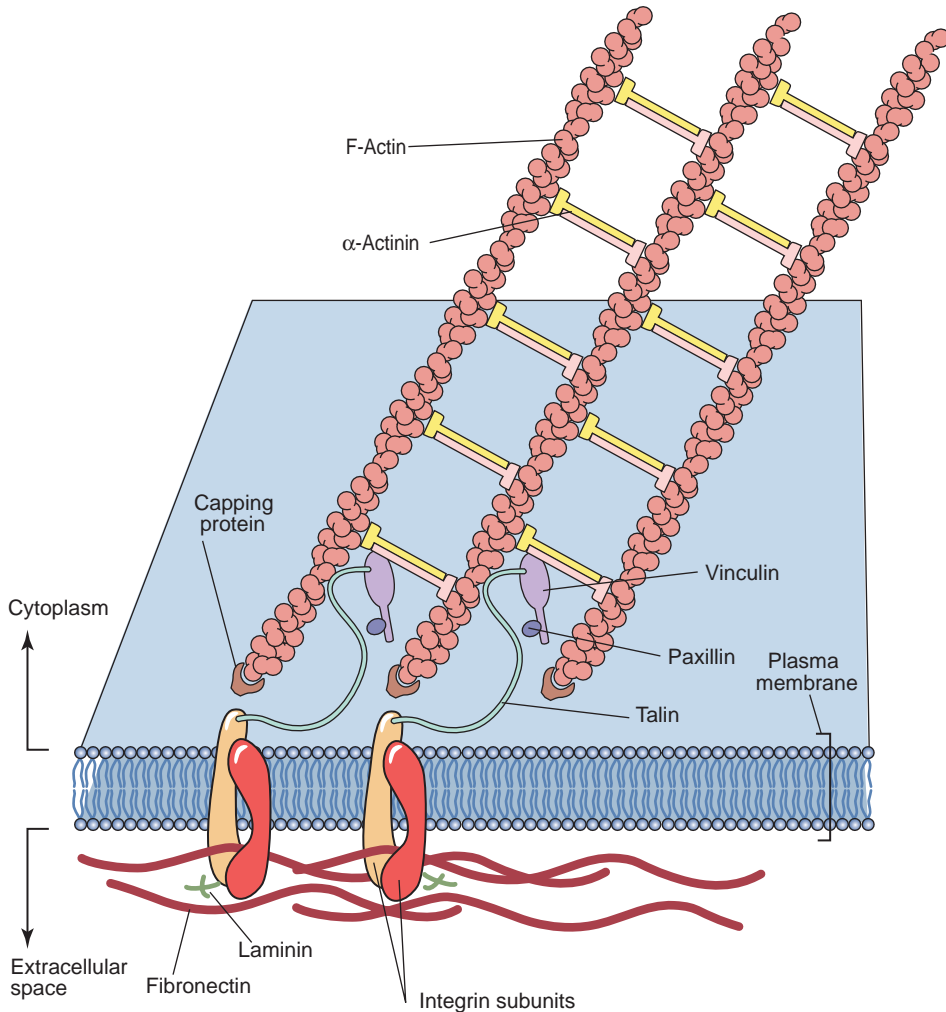

FIGURE 4.2. Integrin receptors such as the fibronectin receptor link molecules outside the cell with components inside the cell. This is common at focal contacts (adhesion plaques), where the integrins serve as transmembrane linkers that mediate reciprocal interactions between the cytoskeleton and the extracellular matrix. (Adapted from Gartner LP, Hiatt JL: *Color Textbook of Histology*, 2nd ed. New York, Saunders, 2001, p 46.)

cell's behavior; conversely, the cell can enhance or inhibit its ability to bind to the extracellular matrix.

III. FIBERS

A. Collagen is the most abundant structural protein of the extracellular matrix. It exists in at least 25 molecular types, which vary in the amino acid sequence of their three α -chains (Table 4.2).

1. Collagen synthesis and assembly into **fibrils** occurs via a series of **intracellular** and **extracellular** events (Figure 4.3).

a. **Intracellular events in collagen synthesis** occur in the following sequence:

(1) Preprocollagen synthesis occurs at the rough endoplasmic reticulum (RER) and is directed by messenger ribonucleic acid (mRNAs) that encode the different types of α -chains to be synthesized.

table 4.2 Characteristics of the Six Most Abundant Collagen Types			
Molecular Type	Cells Synthesizing	Major Locations in Body	Function
I	Fibroblast Osteoblast Odontoblast	Dermis of skin, bone, tendons, ligaments, fibrocartilage	Resists tension
II	Chondroblast	Hyaline cartilage	Resists intermittent pressure
III	Fibroblast Reticular cell Smooth muscle Schwann cell Hepatocyte	Lymphatic system, cardiovascular system, liver, lung, spleen, intestine, uterus, endoneurium	Forms structural framework in expandable organs
IV	Endothelial cell Epithelial cell Muscle cell Schwann cell	Basal lamina External lamina	Provides support and filtration Acts as scaffold for cell migration
V	Mesenchymal cell	Placenta Dermal–epidermal junction	Unknown
VII	Keratinocyte	Dermal–epidermal junction	Forms anchoring fibrils that secure lamina densa to underlying connective tissue

- (2) Hydroxylation of specific proline and lysine residues of the forming polypeptide chain occurs within the RER. The reaction is catalyzed by specific **hydroxylases** that require vitamin C as a cofactor.
- (3) Attachment of sugars (glycosylation) to specific hydroxylysine residues also occurs within the RER.
- (4) Procollagen triple-helix formation takes place in the RER and is precisely regulated by **propeptides** (extra nonhelical amino acid sequences) at both ends of each α -chain. The three α -chains align and coil into a triple helix.
- (5) Addition of carbohydrates occurs in the Golgi complex, to which procollagen is transported via transfer vesicles. With the addition of carbohydrates, the oligosaccharide side chains are completed.
- (6) Secretion of procollagen occurs by exocytosis after secretory vesicles from the trans-Golgi network are guided to the cell surface along microtubules.

CLINICAL
CONSIDERATIONS

- Scurvy** is associated with a **deficiency of vitamin C**.
- 1. Scurvy is caused by the synthesis of poorly hydroxylated tropocollagen, which is unable to form either a stable triple helix or collagen fibrils.
 - 2. **Symptoms** include bleeding gums and eventual tooth loss.
 - 3. Administration of vitamin C reverses the disease.

- b. Extracellular events in collagen synthesis** occur in the following sequence:
- (1) Cleavage of procollagen is catalyzed by **procollagen peptidases**, which remove most of the propeptide sequences at the ends of each α -chain, yielding **tropocollagen** or simply collagen.
 - (2) Self-assembly of tropocollagen occurs as insoluble tropocollagen molecules aggregate near the cell surface.
 - (a) **Fibrils** characteristic of types I, II, III, V, and VII collagen are produced.
 - (b) These fibrils have a transverse banding periodicity of 67 nm in types I, II, and III collagen (Figures 4.4 and 4.5); the periodicity varies in other types of collagen.
 - (3) Covalent bond formation (cross-linking) occurs between adjacent tropocollagen molecules and involves formation of lysine- and hydroxylysine-derived aldehydes. This cross-linking imparts great tensile strength to collagen fibrils.

INTRACELLULAR EVENTS



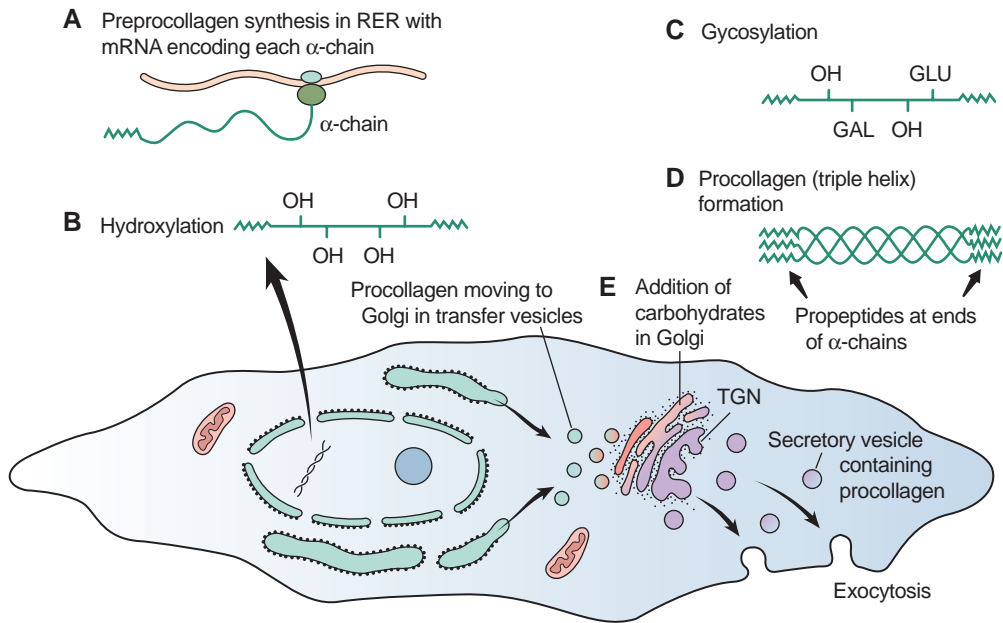

EXTRACELLULAR EVENTS



FIGURE 4.3. The intracellular and extracellular steps involved in the synthesis of a collagen fibril. RER, rough endoplasmic reticulum; mRNA, messenger ribonucleic acid; TGN, trans Golgi network. (Adapted with permission from Junqueira LC, Carneiro J, Kelley RO: *Basic Histology*, 9th ed. Norwalk, CT, Appleton & Lange, 1998, p 101.)

CLINICAL CONSIDERATIONS

Ehlers-Danlos type IV syndrome

1. This syndrome results from a genetic defect in transcription of deoxyribonucleic acid (DNA) or translation of mRNA encoding **type III collagen**, the major component of **reticular fibers**.
2. Clinical findings include skin that is thin, translucent, fragile, easily bruised, and sometimes stretchy (elastic) and joints that are abnormally flexible and that may be easily dislocated.
3. Patients often present with a rupture of the bowel and/or large arteries, where reticular fibers normally ensheath smooth muscle cells.

2. Synthesis of **type IV collagen** is unique in that it assembles into a meshwork rather than fibrils.
 - a. Type IV collagen constitutes most of the **lamina densa** of basal laminae and external laminae.
 - b. It differs from other collagen types as follows:
 - (1) The propeptide sequences are not removed from the ends of its procollagen molecules.

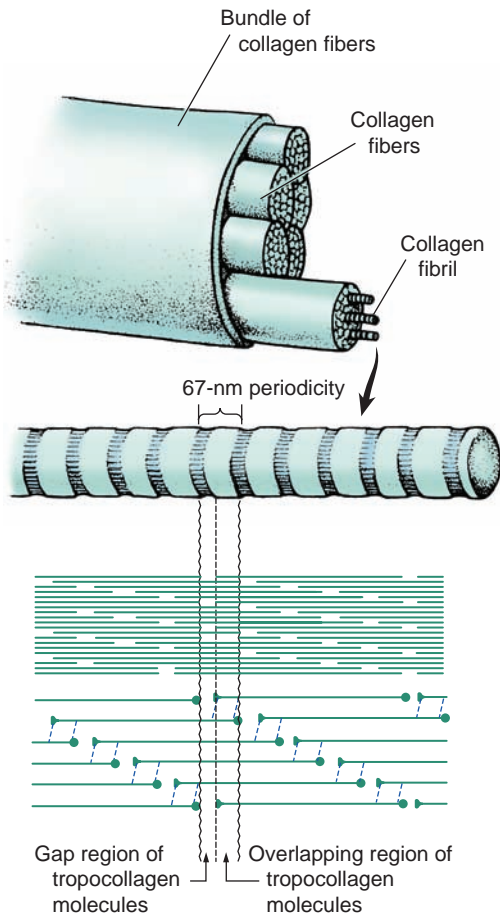

FIGURE 4.4. The levels of organization in collagen fibers. As seen by light microscopy, collagen fibers consist of collagen fibrils, which typically reveal a 67-nm cross-banding when observed by electron microscopy. The periodicity along the collagen fibril is due to the precise arrangement of tropocollagen molecules, which overlap each other, producing gap regions where electron-dense stains penetrate and produce a transverse banding across the fibril. (Adapted with permission from Junqueira LC, Carneiro J, Kelley RO: *Basic Histology*, 9th ed. Norwalk, CT, Appleton & Lange, 1998, p 99.)

- (2) Its triple-stranded helical structure is interrupted in many regions.
- (3) It forms head-to-head dimers that interact to form lateral associations, creating a sheetlike meshwork.

B. Elastic fibers

1. Components

a. **Elastin**, an amorphous structural protein, imparts remarkable elasticity to the extracellular matrix; 90% of elastic fibers or elastic sheets are composed of elastin.

- (1) Elastin is unusual in that its lysine molecules form unique linkages with one another.
- (2) Lysine residues of four different chains form covalent bonds called desmosine cross-links to create an extensive elastic network.
- (3) Like a rubber band, after being stretched, the elastin returns to its original shape once the tensile force is released.

b. **Fibrillin**, a glycoprotein, organizes elastin into fibers and is the main component of the **peripheral microfibrils** of elastic fibers.

2. **Synthesis of elastic fibers** is carried out by **fibroblasts** in elastic ligaments, **smooth muscle cells** in large arteries, and **chondrocytes** and **chondroblasts** in elastic cartilage.

- a. Synthesis begins with the elaboration of **fibrillin microfibrils** that appear near the surface of the cell.
- b. Elastin then forms among the bundles of microfibrils.

FIGURE 4.5. Electron micrograph showing a number of collagen fibrils with their characteristic 67-nm cross-banding. The large black structures represent calcium phosphate deposits.

CLINICAL CONSIDERATIONS

Marfan syndrome results from mutations in the genes encoding **fibrillin**, a critical component of elastic fibers.

1. Patients with this condition have unusually long, slender limbs and long fingers.
2. The lens of the eye often dislocates; cardiovascular problems are common; and the aorta may rupture, causing death.
3. Treatment includes drugs that decrease blood pressure and in severe cases surgically replacing the aorta.

Review Test

Directions: Each of the numbered items or incomplete statements in this section is followed by answers or by completions of the statement. Select the ONE lettered answer or completion that is BEST in each case.

1. Which one of the following statements about the fibronectin receptor is true?
 - (A) It is located exclusively in the basal lamina.
 - (B) It is a cross-shaped glycoprotein.
 - (C) It mediates the linkage of molecules outside the cell with cytoskeletal elements inside the cell.
 - (D) It belongs to the entactin family of receptors.
 - (E) Its absence is associated with scurvy.
2. Which one of the following events in collagen synthesis occurs outside of the cell?
 - (A) Synthesis of procollagen
 - (B) Hydroxylation of lysine residues
 - (C) Triple helix formation
 - (D) Carbohydrate addition to procollagen
 - (E) Cleavage of procollagen by procollagen peptidases
3. A medical student goes to the emergency department and is diagnosed with a ruptured bowel, the result of a genetic condition called Ehlers-Danlos type IV syndrome. Which one of the following statements about this patient's condition is true?
 - (A) He has a defect in the synthesis of mRNA encoding type I collagen.
 - (B) He has a defect in the genes encoding type IV collagen.
 - (C) He has defective type II collagen.
 - (D) He has an increased risk of breaking his bones.
 - (E) He has a defect in the translation of mRNA for type III collagen.
4. Which one of the following statements about hyaluronic acid is true?
 - (A) It is a component of elastic fibers.
 - (B) It is a glycosaminoglycan.
 - (C) It is a proteoglycan with a shape resembling a bottlebrush.
 - (D) It is sulfated.
 - (E) It is a small molecule.
5. Which one of the following statements about osteonectin is true?
 - (A) It is present in the lacunae of bone.
 - (B) It is a proteoglycan.
 - (C) It binds to type II collagen.
 - (D) It influences calcification of bone.
 - (E) It is synthesized by osteoclasts.
6. Which of the following statements about scurvy is true?
 - (A) One of its symptoms is bowlegs.
 - (B) It is caused by excessive glycosylation of tropocollagen.
 - (C) It is caused by a deficiency of vitamin A.
 - (D) It is associated with structurally defective elastic fibers.
 - (E) It is alleviated by eating citrus fruits.
7. Which one of the following is a glycoprotein across which fibroblasts migrate during wound healing?
 - (A) Fibrillin
 - (B) Fibronectin
 - (C) Elastin
 - (D) Entactin
 - (E) Laminin

8. Which of the following is an adhesive glycoprotein that links type IV collagen with laminin in the lamina densa?

- (A) Fibrillin
- (B) Fibronectin
- (C) Elastin
- (D) Entactin
- (E) Tenascin

9. Which one of the following is a main component of peripheral microfibrils in an elastic fiber?

- (A) Fibrillin
- (B) Fibronectin
- (C) Elastin
- (D) Entactin
- (E) Laminin

10. Which one of the following is present in the basement membrane and is manufactured by connective tissue cells?

- (A) Fibrillin
- (B) Fibronectin
- (C) Elastin
- (D) Entactin
- (E) Laminin

Answers and Explanations

1. **C.** The fibronectin receptor is a transmembrane protein that enables cells to adhere to the extracellular matrix. Laminin is a cross-shaped glycoprotein in the basal lamina, where entactin is also present (see Chapter 4 II D).
2. **E.** In the extracellular space, peptidases cleave off end sequences of procollagen to yield tropocollagen, which self-assembles to form collagen fibrils (see Chapter 4 III A 1).
3. **E.** Ehlers-Danlos type IV syndrome is associated with a defect in the synthesis and translation of mRNA for type III reticular collagen (see Chapter 4 III A 1 Clinical Considerations).
4. **B.** Hyaluronic acid is a glycosaminoglycan, not a proteoglycan. The core protein of proteoglycans can attach to hyaluronic acid forming large aggregates (see Chapter 4 II A).
5. **D.** Osteonectin synthesized by osteoblasts influences the calcification of bone and binds to type I collagen in the bone matrix. Type II collagen is found in cartilage (see Chapter 4 II C).
6. **E.** Scurvy is caused by a deficiency of vitamin C, a necessary cofactor in the hydroxylation of procollagen. Citrus fruits are rich in vitamin C (see Chapter 4 III A 1 Clinical Considerations).
7. **B.** Fibronectin forms tracks along which cells migrate. During wound healing in connective tissue, fibroblasts adhere to fibronectin in blood clots, facilitating the healing process (see Chapter 4 II C 1 Clinical Considerations).
8. **D.** Entactin is a sulfated adhesive glycoprotein in basal and external laminae that binds both type IV collagen and laminin (see Chapter 4 II C).
9. **A.** Fibrillin is the major component of the peripheral microfibrils of elastic fibers (see Chapter 4 III B).
10. **B.** Fibronectin is synthesized by cells of the connective tissue, usually fibroblasts, and is located in the lamina reticularis near the lamina densa (see Chapter 4 II C 1).

I. OVERVIEW—EPITHELIA

A. Structure. Epithelia are **specialized layers** that line the internal and cover the external surfaces of the body. An epithelium consists of a **sheet of cells** lying close together with little intercellular space. These cells have distinct biochemical, functional, and structural domains that confer **polarity**, or sidedness, to epithelia.

1. The **basement membrane** separates the epithelium from underlying connective tissue and blood vessels.
2. Epithelia are **avascular** and receive nourishment by diffusion of molecules through the **basal lamina**.

B. Classification (Table 5.1). Epithelia are classified into various types on the basis of the **number** of cell layers (one cell layer is **simple**; more than one is **stratified**) and the **shape of the superficial cells** (Figure 5.1). **Pseudostratified** epithelia appear to have multiple cell layers, but all cells are in contact with the basal lamina (Figure 5.2).

C. Function

1. **Transcellular transport** of molecules from one epithelial surface to another occurs by various processes, including the following:
 - a. **Diffusion** of oxygen and carbon dioxide across the epithelial cells of lung alveoli and capillaries
 - b. **Carrier protein-mediated** transport of amino acids and glucose across intestinal epithelia
 - c. **Vesicle-mediated** transport of immunoglobulin A (IgA) and other molecules
2. **Absorption** occurs via **endocytosis** or **pinocytosis** (see Chapter 3 III A) in various organs (e.g., the proximal convoluted tubule of the kidney).
3. **Secretion** of various molecules (e.g., hormones, mucus, proteins) occurs by **exocytosis**.
4. **Selective permeability** results from the presence of **tight junctions** between epithelial cells and permits fluids with different compositions and concentrations to exist on separate sides of an epithelial layer (e.g., intestinal epithelium).
5. **Protection** from abrasion and injury is provided by the **epidermis**, the epithelial layer of the skin.

CLINICAL CONSIDERATIONS

First-degree burns are lesions caused by heat, friction, or other agents.

1. Damage is limited to the superficial layers of the **epithelium** (usually the epidermis of the skin).
2. Redness and edema occur, but blisters do not form.
 - a. Mitotically active cells remain viable in the deeper layers of the epidermis.
 - b. They divide and replace the damaged or destroyed cells.

table

5.1

Classification of Epithelia

Type	Shape of Superficial Cell Layer	Typical Locations
One cell layer		
Simple squamous	Flattened	Endothelium (lining of blood vessels), mesothelium (lining of peritoneum and pleura)
Simple cuboidal	Cuboidal	Lining of distal tubule in kidney and ducts in some glands, surface of ovary
Simple columnar	Columnar	Lining of intestine, stomach, and excretory ducts in some glands
Pseudostratified	All cells rest on basal lamina, but not all reach the lumen; thus, the epithelium appears falsely stratified	Lining of trachea, primary bronchi, nasal cavity, and excretory ducts in parotid gland
More than one cell layer		
Stratified squamous (nonkeratinized)	Flattened (nucleated)	Lining of esophagus, vagina, mouth, and true vocal cords
Stratified squamous (keratinized)	Flattened (without nuclei)	Epidermis of skin
Stratified cuboidal	Cuboidal	Lining of ducts in sweat glands
Stratified columnar	Columnar	Lining of large excretory ducts in some glands and cavernous urethra
Transitional	Dome-shaped (when relaxed), flattened (when stretched)	Lining of urinary passages from renal calyces to the urethra

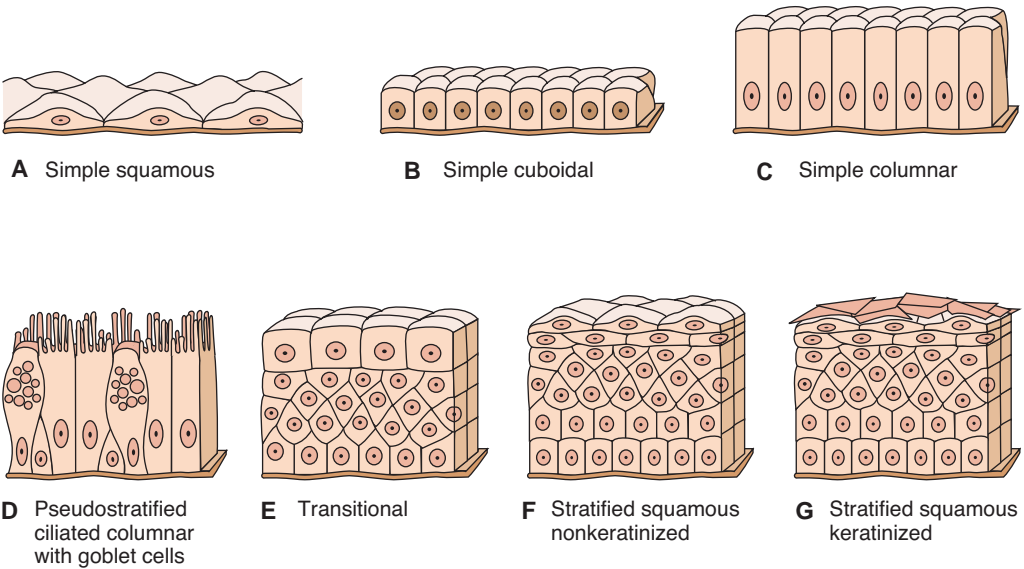

FIGURE 5.1. Classifications of epithelia.

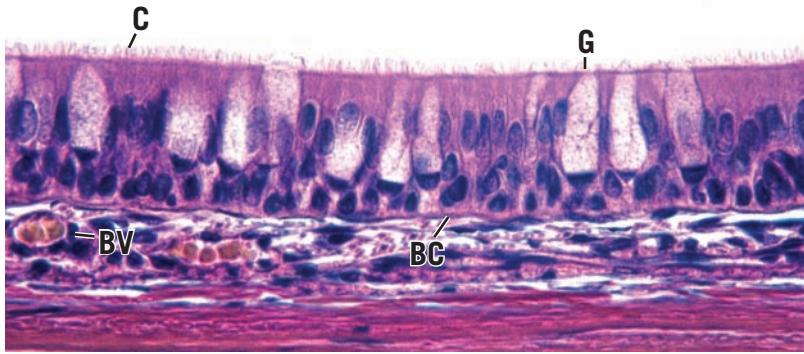

FIGURE 5.2. A light micrograph of pseudostratified ciliated (C) columnar epithelium with goblet cells (G) lining the trachea. All of the cells in this epithelium rest on the basal lamina (note the basal cell [BC]), but not all of them extend to the lumen, giving a falsely stratified appearance. Blood vessels (BV) containing red blood cells are seen in the underlying connective tissue.

II. LATERAL EPITHELIAL SURFACES (Figure 5.3)

These surfaces contain specialized **junctions** that provide adhesion between cells and restrict movement of materials into and out of lumina.

A. The **junctional complex** is an intricate arrangement of membrane-associated structures that functions in cell-to-cell attachment of columnar epithelial cells. It corresponds to the terminal bar observed in epithelia by light microscopy and consists of three distinct components that are visible by electron microscopy.

1. The **tight junction (zonula occludens)** is a zone that surrounds the entire apical perimeter of adjacent cells and is formed by **fusion of the outer leaflets** of the cells' plasma membranes (Figure 5.3).
 - a. In freeze-fracture preparations of this zone, the tight junction is visible as a branching anastomosing network of intramembrane **strands** on the plasma membrane inner leaflet next to the cytoplasm (P-face) and **grooves** on the corresponding external E-face, the inner aspect of the outer leaflet (Figure 5.3). The strands consist of transmembrane **proteins** of each cell **attached directly to one another**, thus sealing off the intercellular space.
 - b. The tight junction **prevents** movement of substances into the **intercellular space** from the lumen. This ability (its tightness) is directly related to the number and complexity of the intramembrane strands.
 - c. The tight junction is analogous to the **fascia occludens**, a ribbonlike area of fusion between transmembrane proteins on adjacent **endothelial cells** lining capillaries.
2. The **intermediate junction (belt desmosome; zonula adherens)** is the zone that surrounds the entire perimeter of epithelial cells just basal to the tight junction (Figure 5.3).
 - a. It is characterized by a 10- to 20-nm separation between the adjacent plasma membranes, where the extracellular portions of cadherin molecules occupy the intercellular space.
 - b. A mat of **actin filaments** is located on each of its cytoplasmic surfaces. The actin filaments are linked, via α -actinin and vinculin, to the transmembrane glycoprotein **E-cadherin**. This protein is markedly dependent on calcium ions for promoting **adhesion** at this structurally supportive junction.
 - c. It is analogous to the **fascia adherens**, a ribbonlike adhesion zone in the **intercalated disks** of cardiac muscle.
3. A **desmosome (macula adherens)** is a small, discrete, disk-shaped **adhesive site**. It is also commonly found at sites other than the junctional complex, where it joins epithelial cells.
 - a. It is characterized by a **dense plaque** of **intracellular** attachment proteins, called **desmoplakins**, on the cytoplasmic surface of each opposing cell.

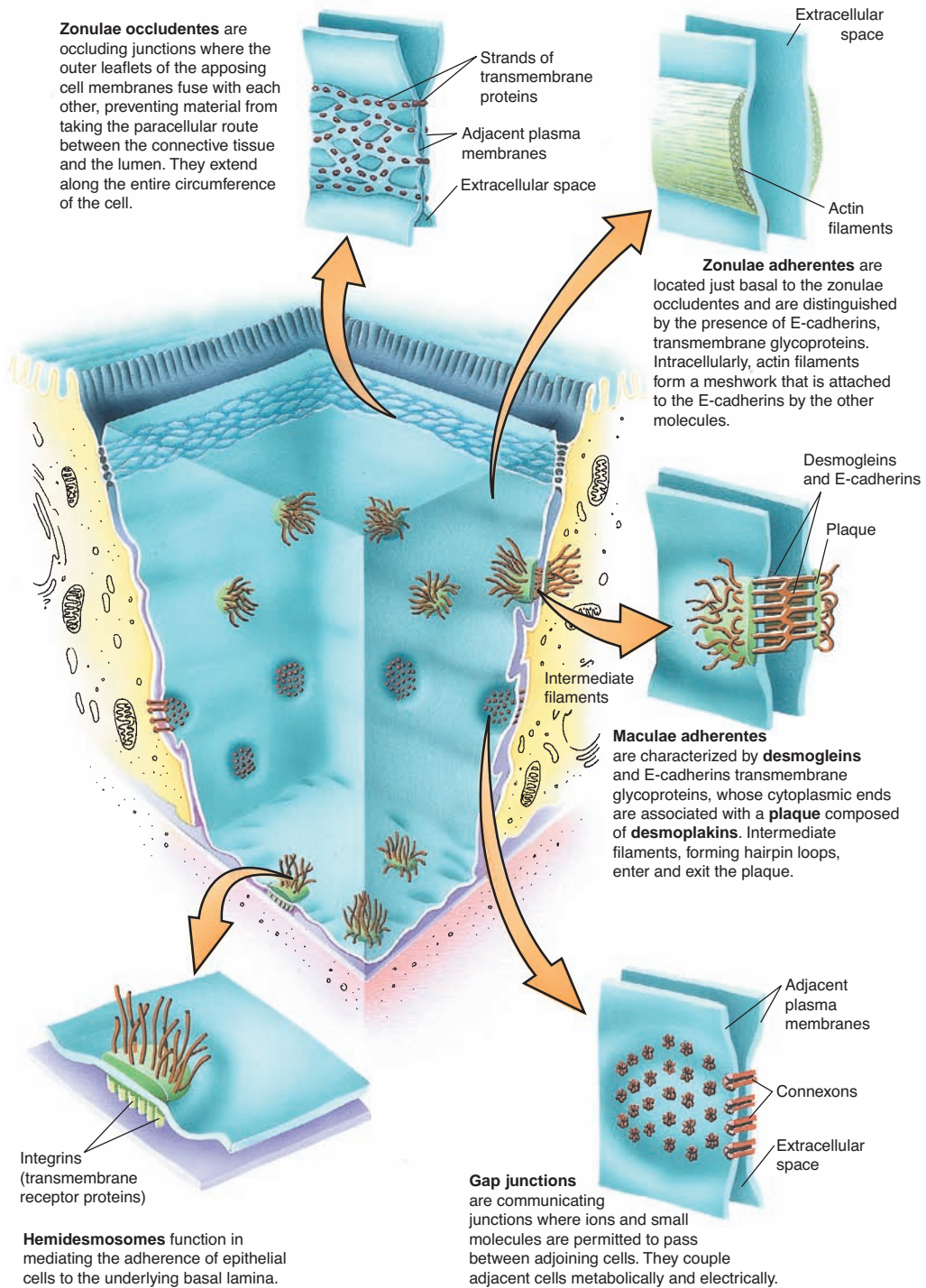

FIGURE 5.3. A diagram illustrating the location and features of junctional specializations found in epithelial cells: the junctional complex, the desmosome, the gap junction, and the hemidesmosome. (From Gartner LP, Hiatt JL: *Color Atlas of Histology*, 5th ed. Baltimore, Lippincott, William & Wilkins, 2009, p 33.)

- b. **Keratin** intermediate filaments in bundles (tonofilaments) loop into and out of the dense plaque from the cytoplasm.
 - c. Between the adjacent cells are **transmembrane** linker glycoproteins, called desmogleins and desmocollins, that are **cadherin** molecules (Figure 5.3).
- B. The gap junction (communicating junction; nexus)** is not part of the junctional complex and is common in certain tissues other than epithelia (e.g., central nervous system, cardiac muscle, and smooth muscle).
- 1. Gap junctions **couple adjacent cells** metabolically and electrically.
 - 2. The gap junction is a plaquelike entity composed of an **ordered array of subunits** called connexons, which extend beyond the cell surface into the **gap** to keep the opposing plasma membranes approximately 2 nm apart (Figure 5.3).
 - a. **Connexons** consist of six cylindrical subunits (composed of proteins called **connexins**), which are arranged radially around a central channel with a diameter of 1.5 nm.
 - b. Precise **alignment** of connexons on adjacent cells produces a junction where **cell-to-cell channels** permit passage of ions and small molecules with a molecular weight of less than 1,200 d (daltons).
 - c. Connexins may alter their conformation to shut off communication between cells.
- C. Lateral interdigitations** are irregular fingerlike projections that **interlock** adjacent epithelial cells.

III. BASAL EPITHELIAL SURFACES (Figures 5.3 and 5.4)

- A. The basal lamina** is an **extracellular** supportive structure 20 to 100 nm thick that is visible only by electron microscopy. It is produced by the epithelium resting upon it and is composed mainly of **type IV collagen, laminin, entactin, and proteoglycans** (rich in heparan sulfate).
- 1. It consists of two zones: the **lamina lucida** (or **lamina rara**), which lies next to the plasma membrane, and the **lamina densa**, a denser meshwork of type IV collagen, glycoproteins, and glycosaminoglycans, which lies adjacent to the reticular lamina of the deeper connective tissue.
 - 2. The basal lamina plus the underlying **reticular lamina** constitute the **basement membrane**, which is observable by light microscopy.

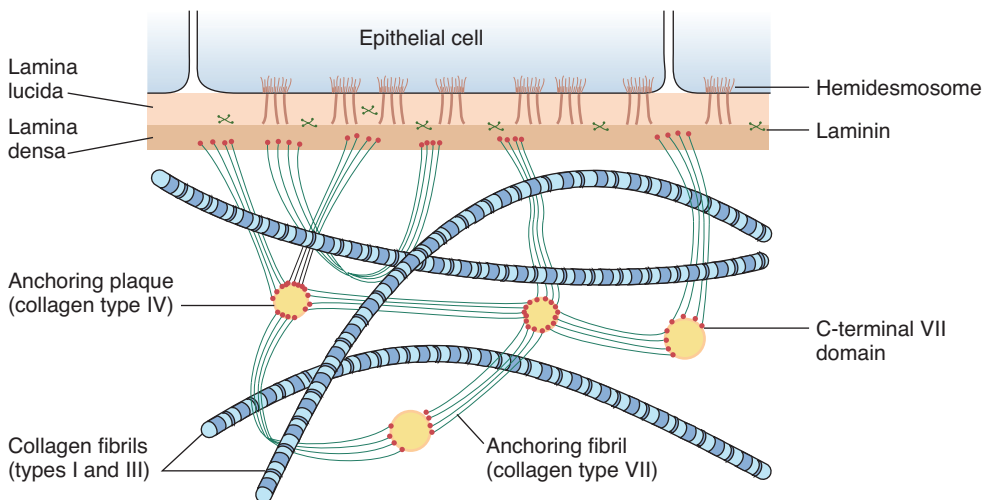

FIGURE 5.4. Basal specializations beneath an epithelium. (Adapted with permission from Keene DR, Sakai LY, Lunstrum GP, et al.: Type VII collagen forms an extended network of anchoring fibrils. *J Cell Biol* 104:611, 1987.)

B. Hemidesmosomes are specialized junctions that resemble half of a desmosome. They mediate **adhesion** of epithelial cells to the underlying extracellular matrix.

1. These junctions are present on the basal surface of **basal cells** in certain epithelia (e.g., tracheal epithelium and stratified squamous epithelium) and on **myoepithelial cells**, where they lie adjacent to the basal lamina.
2. They consist of a **dense cytoplasmic plaque**, which is linked via transmembrane receptor proteins (**integrins**) to laminins in the basal lamina. Anchoring filaments (type VII collagen) from the basal lamina extend deeper into the underlying connective tissue and insert into plaques of type IV collagen.
3. Keratin filaments (tonofilaments) in the cell terminate in the hemidesmosome plaque, allowing these junctions to **link** the cytoskeleton with the extracellular matrix.

CLINICAL CONSIDERATIONS

Bullous pemphigoid is an **autoimmune disease** in which antibodies against hemidesmosomes are produced.

1. This disease is characterized by chronic generalized **blisters** in the skin.
2. These blisters cause the epithelium to separate from the underlying substratum.

C. Basal plasma membrane infoldings are common in **ion-transporting epithelia** (e.g., distal convoluted tubule of the kidney, striated ducts in salivary glands).

1. They form deep invaginations that compartmentalize mitochondria.
2. **Function.** They increase the surface area and bring ion pumps ($\text{Na}^+ - \text{K}^+$ adenosine triphosphatase [ATPase]) in the plasma membrane close to their energy supply (ATP produced in mitochondria).

IV. APICAL EPITHELIAL SURFACES

These surfaces may possess specialized structures such as microvilli, stereocilia, and cilia.

A. Microvilli are fingerlike projections of epithelia approximately 1 μm long that **extend into a lumen** and increase the cell's surface area.

1. A **glycocalyx** (sugar coat) is present on their surfaces (see Chapter 1 II C).
2. A bundle of approximately 30 **actin filaments** runs longitudinally through the core of each microvillus and extends into the **terminal web**, a zone of intersecting filaments in the apical cytoplasm.
3. Microvilli constitute the **brush border** of kidney proximal tubule cells and the **striated border** of intestinal absorptive cells.

B. Stereocilia are very **long microvilli** (not cilia) in the epididymis and vas deferens of the male reproductive tract.

C. Cilia are **actively motile** processes 5 to 10 μm long extending from certain epithelia (e.g., tracheobronchial and oviduct epithelium) that propel substances along their surfaces. They contain a **core of longitudinally arranged microtubules** (the axoneme), which arises from a basal body during ciliogenesis.

1. The **axoneme** (Figure 5.5A) consists of nine doublet microtubules uniformly spaced around two central microtubules (**9 + 2 configuration**), as well as the following components:
 - a. **Ciliary dynein arms**, which extend unidirectionally from one member of each doublet microtubule and interact with adjacent doublets, so that they slide past one another. These arms consist of **ciliary dynein**, with a head that is an **ATPase** that splits ATP to liberate the energy necessary for active movement of a cilium.
 - b. **Radial spokes** that extend from each of the nine outer doublets toward the central sheath.
 - c. **Central sheath**, which surrounds the two central microtubules; it and the radial spokes regulate the ciliary beat.

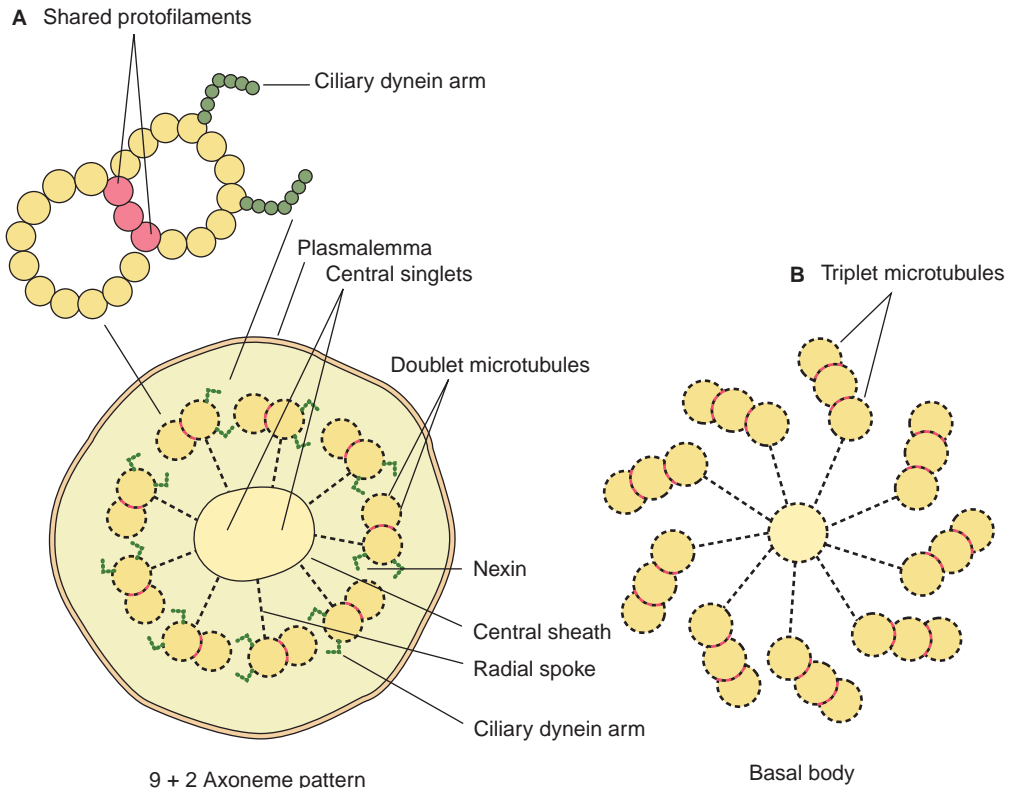

FIGURE 5.5. Cross-sections of a cilium and basal body. (Part A adapted with permission from Junqueira LC, Carneiro J, Kelley RO: *Basic Histology*, 9th ed. Norwalk, CT, Appleton & Lange, 1998, p 45. Part B adapted with permission from West JB: *Best and Taylor Physiological Basis of Medical Practice*, 12th ed. Baltimore, Williams & Wilkins, 1991, p 12.)

- d. **Nexin**, an elastic protein that connects adjacent doublet microtubules and helps maintain the shape of the cilium.
2. The **basal body** (Figure 5.5B) is a cylindrical structure at the **base of each cilium** that consists of nine triplet microtubules arranged radially in the shape of a pinwheel (**9 + 0 configuration**). It resembles a centriole (see Figures 3.1 and 5.6) but has a less complex central organization. The inner two triplets of the basal body give rise to the doublet microtubules of the cilium axoneme.

CLINICAL CONSIDERATIONS

Immotile cilia syndrome results from a genetic defect that causes an abnormal ciliary beat or the absence of a beat.

1. In this syndrome, cilia have axonemes that lack ciliary dynein arms and have other abnormalities.
2. The syndrome is associated with recurrent lower respiratory tract infections and reduced fertility in women and sterility in men.

V. GLANDS

They originate from an epithelium that penetrates the connective tissue and forms secretory units.

- A. Structure.** A gland consists of a functional portion (**parenchyma**) of secretory and ductal epithelial cells, which is separated by a basal lamina from supporting connective tissue elements (**stroma**).

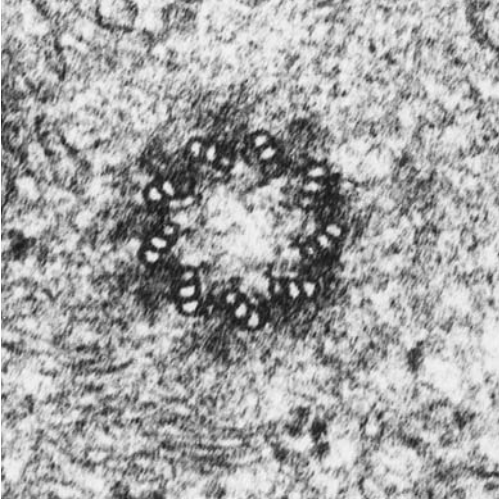

FIGURE 5.6. Electron micrograph of a cross-sectioned centriole. Notice the nine triplet microtubules arranged radially in the shape of a pinwheel. This is known as the 9 + 0 configuration (compare with the cilium), and little central organization is observed.

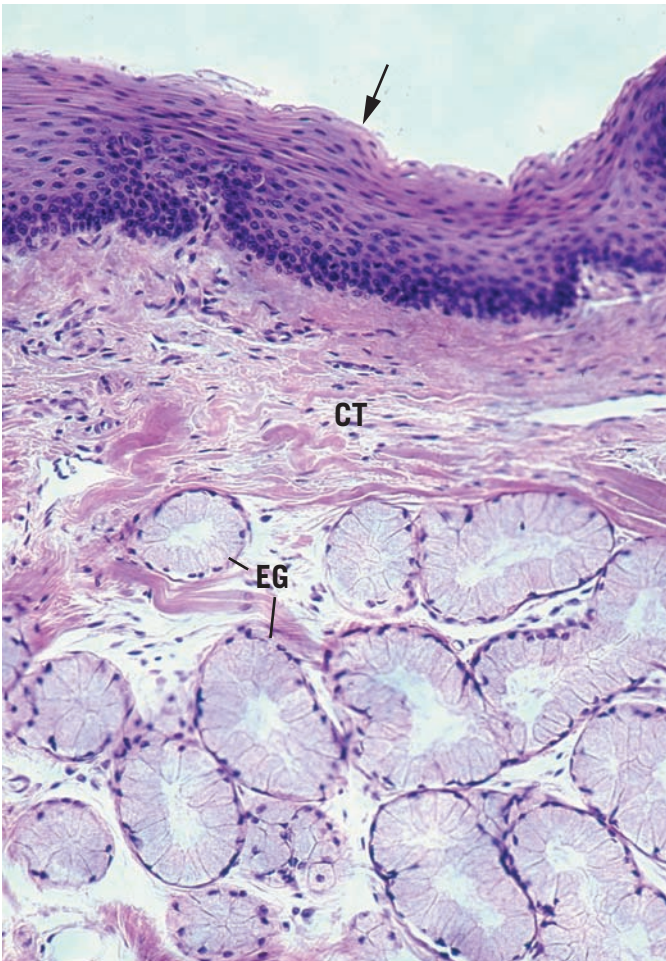

FIGURE 5.7. Light micrograph showing stratified squamous nonkeratinized epithelium (*arrow*) lining the lumen of the esophagus. This epithelium is thick and cells in its upper layers are flattened or squamous, whereas the basal cells, which undergo mitosis and give rise to cells of the upper layer, are cuboidal. Esophageal cardiac glands (EG) are present in the connective tissue (CT) layer (lamina propria) deep to the epithelium. These glands are located in the vicinity of the esophago-cardiac junction and are lined by simple columnar epithelial cells that secrete mucus.

B. Classification. Glands are classified into three types on the basis of the site of secretion. **Exocrine glands** secrete into a duct or onto a surface. **Endocrine glands** secrete into the bloodstream. **Paracrine glands** secrete into the local extracellular space.

1. Exocrine glands

a. Unicellular glands are composed of a single cell (e.g., goblet cells in tracheal epithelium).

b. Multicellular glands (Figure 5.7)

(1) Classification is based on two criteria:

(a) Multicellular glands are classified according to **duct branching** as **simple glands** (duct does not branch) or **compound glands** (duct branches).

(b) They are further classified according to the **shape of the secretory unit** as **acinar** or **alveolar** (saclike or flasklike) or **tubular** (straight, coiled, or branched).

(2) A connective tissue capsule may surround the gland, or septa of connective tissue may divide the gland into **lobes** and smaller **lobules**.

(3) Glands may have **ducts** between lobes (**interlobar**), within lobes (**intralobar**), between lobules (**interlobular**), or within lobules (**intralobular**), such as striated and intercalated ducts.

(4) Multicellular glands secrete various substances.

(a) Mucus is a viscous material that usually protects or lubricates cell surfaces.

(b) Serous secretions are watery and often rich in enzymes.

(c) Mixed secretions contain both mucous and serous components.

(5) Mechanisms of secretion vary.

(a) In **merocrine** glands (e.g., parotid gland), the secretory cells release their contents by exocytosis.

(b) In **apocrine** glands (e.g., lactating mammary gland), part of the apical cytoplasm of the secretory cell is released along with the contents.

(c) In **holocrine** glands (e.g., sebaceous gland), the entire secretory cell along with its contents is released.

2. Endocrine glands may be **unicellular** (e.g., individual endocrine cells in gastrointestinal and respiratory epithelia) or **multicellular** (e.g., adrenal gland), and they **lack a duct system**. In multicellular glands, secretory material is released into fenestrated capillaries, which are abundant just outside the basal lamina of the glandular epithelium.

CLINICAL CONSIDERATIONS

A. Epithelia sometimes undergo **metaplasia** in response to persistent injury. Metaplasia is the conversion of one type of differentiated epithelium into another. Most commonly a glandular epithelium is transformed into a squamous epithelium. However, in cases of chronic acid reflux from the stomach into the lower esophagus, the stratified squamous nonkeratinized epithelium is replaced by a glandular mucus-secreting epithelium (**Barrett epithelium**) similar to that found lining the cardia of the stomach. This helps protect the esophagus against the injurious effects of the acid and pepsin, but is also a well-known precursor of esophageal adenocarcinoma.

B. Epithelial cell tumors occur when cells fail to respond to normal growth regulatory mechanisms.

1. These tumors are **benign** when they remain **local**.

2. They are **malignant** when they **invade neighboring tissues**. Then, they may (or may not) **metastasize** to other parts of the body.

a. Carcinomas are malignant tumors that arise from **surface epithelia**.

b. Adenocarcinomas are malignant tumors that arise from **glands**.

Review Test

Directions: Each of the numbered items or incomplete statements in this section is followed by answers or by completions of the statement. Select the ONE lettered answer or completion that is BEST in each case.

1. Which one of the following statements about the desmosome is true?
 - (A) It is sometimes called a nexus.
 - (B) It permits the passage of large proteins from one cell to an adjacent cell.
 - (C) It has a plaque made up of many connexons.
 - (D) It facilitates metabolic coupling between adjacent cells.
 - (E) It is a disk-shaped adhesion site between epithelial cells.
2. A medical student who has chronic lower respiratory infections seeks the advice of an ear, nose, and throat specialist. A biopsy of the student's respiratory epithelium reveals alterations in certain epithelial structures. This patient is most likely to have abnormal
 - (A) microvilli.
 - (B) desmosomes.
 - (C) cilia.
 - (D) hemidesmosomes.
 - (E) basal plasmalemma infoldings.
3. Which one of the following statements about the gap junction is true?
 - (A) It extends as a zone around the apical perimeter of adjacent cells.
 - (B) It possesses dense plaques composed in part of desmoplakins.
 - (C) It permits the passage of ions from one cell to an adjacent cell.
 - (D) Its adhesion is dependent upon calcium ions.
 - (E) It possesses transmembrane linker glycoproteins.
4. Which one of the following statements about glands is true?
 - (A) Exocrine glands lack ducts.
 - (B) Simple glands have ducts that branch.
 - (C) Endocrine glands secrete into ducts.
 - (D) Serous secretions are watery.
 - (E) Holocrine glands release their contents by exocytosis.
5. Which one of the following statements about epithelia is true?
 - (A) They are polarized.
 - (B) They are vascular.
 - (C) They are completely surrounded by a basal lamina.
 - (D) They contain wide intercellular spaces.
 - (E) They are not part of the wall of blood vessels.
6. Which one of the following statements about cilia is true?
 - (A) They possess a 9 + 0 configuration of microtubules.
 - (B) They do not contain an axoneme.
 - (C) They contain ciliary dynein arms.
 - (D) They are nearly identical to centrioles.
 - (E) They play a major function in absorption.

7. Which one of the following statements about stratified squamous epithelium is true?

- (A) The surface layer of cells is always keratinized.
- (B) The cells in its most superficial layer are flattened.
- (C) Its basal cells rest on an elastic lamina.
- (D) Its cells lack desmosomes.
- (E) It lines the ducts of sweat glands.

8. Which one of the following is an autoimmune disease?

- (A) Adenocarcinoma
- (B) Bullous pemphigoid
- (C) Carcinoma
- (D) First-degree burn
- (E) Immotile cilia syndrome

9. Which one of the following is a hereditary disease that may be associated with infertility?

- (A) Adenocarcinoma
- (B) Bullous pemphigoid
- (C) Carcinoma
- (D) Edema
- (E) Immotile cilia syndrome

10. Which one of the following is a tumor arising from glandular epithelium?

- (A) Adenocarcinoma
- (B) Bullous pemphigoid
- (C) Carcinoma
- (D) Edema
- (E) Immotile cilia syndrome

11. Which of the following is a condition affecting the epidermis of the skin in which blisters do not form?

- (A) Adenocarcinoma
- (B) Bullous pemphigoid
- (C) Carcinoma
- (D) First-degree burn
- (E) Immotile cilia syndrome

Answers and Explanations

1. **E.** Desmosomes are sites of adhesion characterized by dense cytoplasmic plaques and associated keratin filaments. Only gap junctions permit cell-to-cell communication of small molecules via their connexon channels (see Chapter 5 II A).
2. **C.** Individuals with abnormal respiratory cilia commonly have recurrent respiratory infections if the cilia are unable to clear the respiratory epithelium of microorganisms, debris, and so forth. The student may have immotile cilia syndrome, which is caused by a genetic defect resulting in cilia with axonemes that lack ciliary dynein arms and thus are unable to beat (see Chapter 5 IV C 2 Clinical Considerations).
3. **C.** The gap junction channel regulates the passage of ions and small molecules from cell to cell, excluding those having a molecular weight greater than 1,200 d. The tight junction is the zone of adhesion around the apical perimeter of adjacent cells. The other statements are characteristics of desmosomes (see Chapter 5 II B).
4. **D.** Serous secretions produced by glands are often rich in enzymes and watery in consistency. Exocrine glands secrete into ducts and endocrine glands lack ducts. Merocrine glands use exocytosis to release their products (see Chapter 5 V B).
5. **A.** Epithelia are polarized, meaning they show sidedness and have apical and basolateral surfaces with specific functions (see Chapter 5 I A).
6. **C.** Cilia contain an axoneme with ciliary dynein arms extending unidirectionally from one member of each doublet. Ciliary dynein has ATPase activity, and when it splits ATP, the adjacent doublets slide past one another and the cilium moves. Microvilli, not cilia, function in absorption (see Chapter 5 IV C).
7. **B.** Stratified squamous epithelium is characterized by flattened cells with or without nuclei in its superficial layer. It may or may not be keratinized, and it rests on a basal lamina produced by the epithelium. Stratified cuboidal epithelium lines the ducts in sweat glands (see Chapter 5 I B).
8. **B.** Bullous pemphigoid is an autoimmune disease. Affected individuals form antibodies against their own hemidesmosomes (see Chapter 5 III B Clinical Considerations).
9. **E.** Immotile cilia syndrome results from a genetic defect that prevents synthesis of ciliary dynein ATPase, resulting in cilia that cannot actively move. Men are sterile because their sperm are not motile (the flagella in their tails lack this enzyme). Women may be infertile because cilia along their oviducts may fail to move oocytes toward the uterus (see Chapter 5 IV C 2 Clinical Considerations).
10. **A.** Adenocarcinomas are epithelial tumors that originate in glandular epithelia. Carcinomas originate from surface epithelia (see Chapter 5V B 2 Clinical Considerations).
11. **D.** First-degree burns damage the upper layers of the epidermis only, and blisters do not form in the skin (see Chapter 5 I C Clinical Considerations).

I. OVERVIEW—CONNECTIVE TISSUE

- A. Structure.** Connective tissue is formed primarily of **extracellular matrix**, consisting of **ground substance**, and **fibers**, in which various connective tissue **cells** are embedded.
- B. Function.** Connective tissue **supports** organs and cells, acts as a **medium for exchange** of nutrients and wastes between the blood and tissues, **protects** against microorganisms, **repairs** damaged tissues, and **stores fat**.

II. EXTRACELLULAR MATRIX

The extracellular matrix provides a medium for the transfer of nutrients and waste materials between connective tissue cells and the bloodstream.

- A. Ground substance** is a colorless, transparent, gel-like material in which the cells and fibers of connective tissue are embedded.
1. It is a complex mixture of **glycosaminoglycans**, **proteoglycans**, and **glycoproteins** (see Chapter 4 for details of these components).
 2. Ground substance serves as a lubricant, helps prevent invasion of tissues by foreign agents, and resists forces of compression.
- B. Fibers** (collagen, reticular, and elastic) are long, slender protein polymers present in different proportions in different types of connective tissue.
1. **Collagen fibers.** Although there are at least 25 different types of collagen, the most common collagen types in connective tissue proper are **type I** and **type III collagen**, both consisting of many closely packed **tropocollagen** fibrils. The diameter of individual type I collagen fibrils varies greatly (10–300 nm). These fibrils may aggregate and form cable-like structures up to several centimeters in length and display 67-nm periodicity (see Chapter 4 and Figure 4.4).
 - a. Collagen fibers are produced in a two-stage process, involving both intracellular and extracellular events (see Chapter 4 Figure 4.3).
 - b. Collagen fibers have great tensile strength, which imparts both flexibility and strength to tissues containing them.
 - c. Bone, skin, cartilage, tendon, and many other structures of the body contain collagen fibers.
 2. **Reticular fibers** are extremely **thin** (0.5–2.0 μm) in diameter and are composed primarily of **type III collagen**; they have higher carbohydrate content than other collagen fibers.
 - a. Type III collagen fibers constitute the architectural framework of certain organs and glands.

- b. Because of their high carbohydrate content, they stain black with silver salts.
- 3. **Elastic fibers** are coiled branching fibers 0.2 to 1.0 μm in diameter that sometimes form loose networks.
 - a. These fibers may be stretched up to 150% of their resting length.
 - b. They are composed of **elastin** and microfibrils of **fibrillin** (see Chapter 4 III B).
 - c. Elastic fibers require special staining to be observed by light microscopy.

III. CONNECTIVE TISSUE CELLS

Connective tissue cells include many types with different functions. Some originate locally and remain in the connective tissue (**fixed cells**), whereas others originate elsewhere and remain only temporarily in connective tissue (**transient cells**) (Figure 6.1). **Fixed connective tissue cells** include fibroblasts, pericytes, adipose cells, mast cells, and fixed macrophages. **Transient connective tissue cells** include certain macrophages, lymphocytes, plasma cells, neutrophils, eosinophils, and basophils.

A. Fixed Cells of Connective Tissue

1. **Fibroblasts** arise from mesenchymal cells and are the predominant cells in connective tissue proper. (Figure 6.2) They often possess an oval nucleus with two or more nucleoli. Fibroblasts seldom undergo mitosis except in wound healing. They may differentiate into other cell types under certain conditions.

Active fibroblasts are spindle shaped (fusiform) and contain well-developed rough endoplasmic reticulum (RER) and many Golgi complexes. Myosin is located throughout the cytoplasm, and actin and α -actinin are located at the cell periphery. **Synthetically active**, they produce procollagen and other components of the extracellular matrix.

CLINICAL CONSIDERATIONS

Fibroblasts undergo mitosis only during wound healing. However, under certain conditions, fibroblasts may differentiate into adipose cells, or during fibrocartilage formation, they may differentiate into chondrocytes. In addition, under pathological conditions, fibroblasts may differentiate into osteoblasts.

2. **Pericytes** are derived from embryonic mesenchymal cells and may retain a **pluripotential role**.
 - a. They possess characteristics of endothelial cells as well as smooth muscle cells because they contain actin, myosin, and tropomyosin, suggesting that they may function in contraction.
 - b. They are smaller than fibroblasts and are located mostly along capillaries, yet they lie within their own basal lamina.
 - c. Pericytes contain actin, myosin, and tropomyosin and may function as contractile cells that modify capillary blood flow.
 - d. During blood vessel formation and repair, they may differentiate into smooth muscle cells as well as endothelial cells.
 - e. In response to injury, pericytes may give rise to endothelial cells, fibroblasts, and smooth muscle cells of blood vessel walls.
3. **Adipose cells (adipocytes)** (Figures 6.1 and 6.3) arise from mesenchymal cells and perhaps from fibroblasts. They do not normally undergo cell division because they are fully differentiated cells. However, they do increase in number in early neonatal life. There is debate about normal proliferation of adipocytes beyond 2 years after birth. They are surrounded by a basal lamina and are responsible for the **synthesis, storage, and release of fat**.

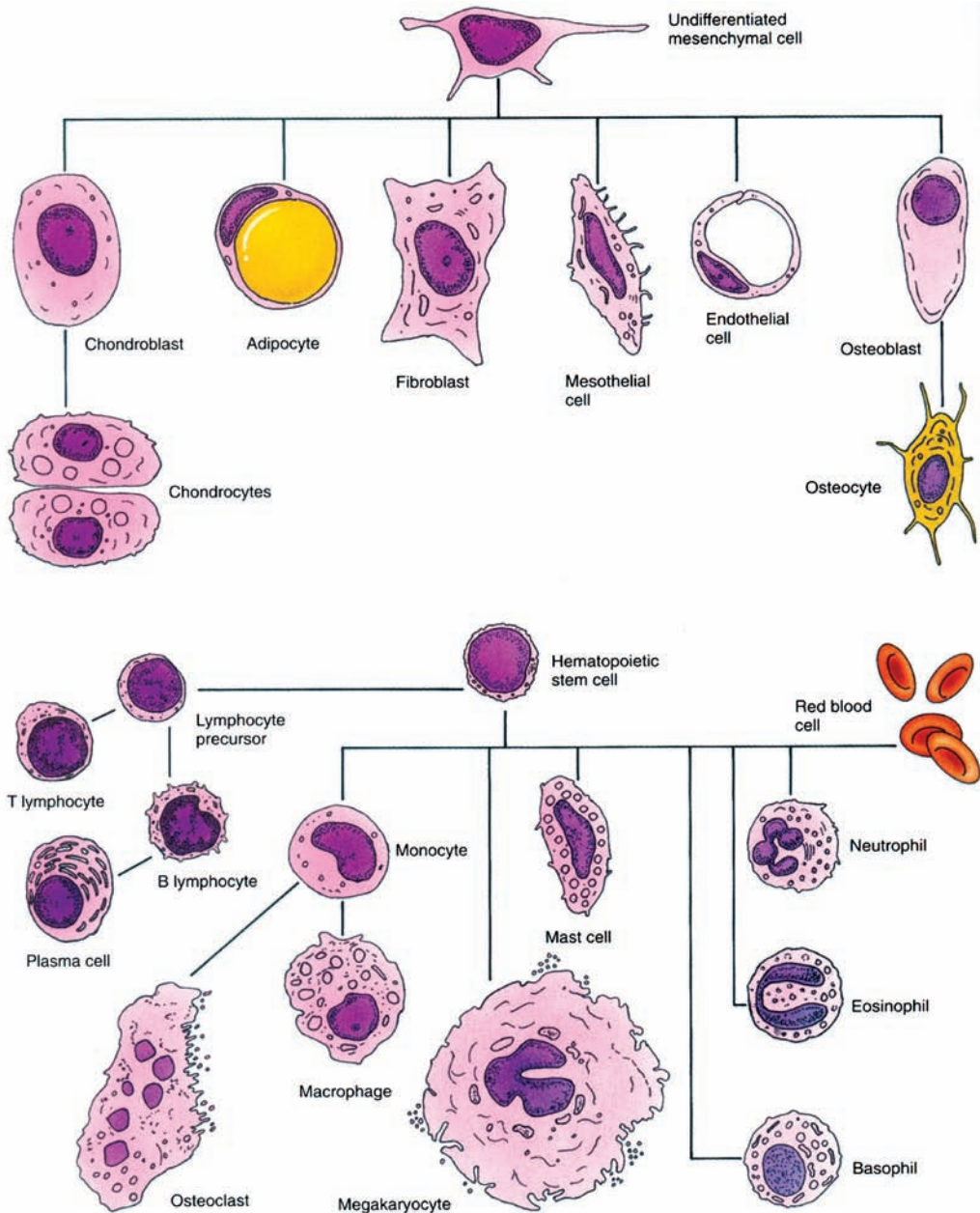

FIGURE 6.1. Origin of connective tissue cells. Cells arising from undifferentiated mesenchymal cells are formed in connective tissue and remain there. Cells arising from hematopoietic stem cells are formed in the bone marrow and reside transiently in connective tissue. (Reprinted with permission from Gartner LP, Hiatt JL: *Color Textbook of Histology*, 3rd ed. Philadelphia, Saunders (Elsevier), 2007, p 112.)

a. Unilocular adipose cells (white adipose tissue) contain a single large fat droplet. To accommodate the droplet, the cytoplasm and nucleus are squeezed into a thin rim around the cell's periphery.

(1) These cells have plasmalemma **receptors** for insulin, growth hormone, norepinephrine, and glucocorticoids to **control the uptake and release of free fatty acids and triglycerides**.

(2) They are surrounded by a basal lamina and are responsible for the **synthesis, storage, and release of fat**.

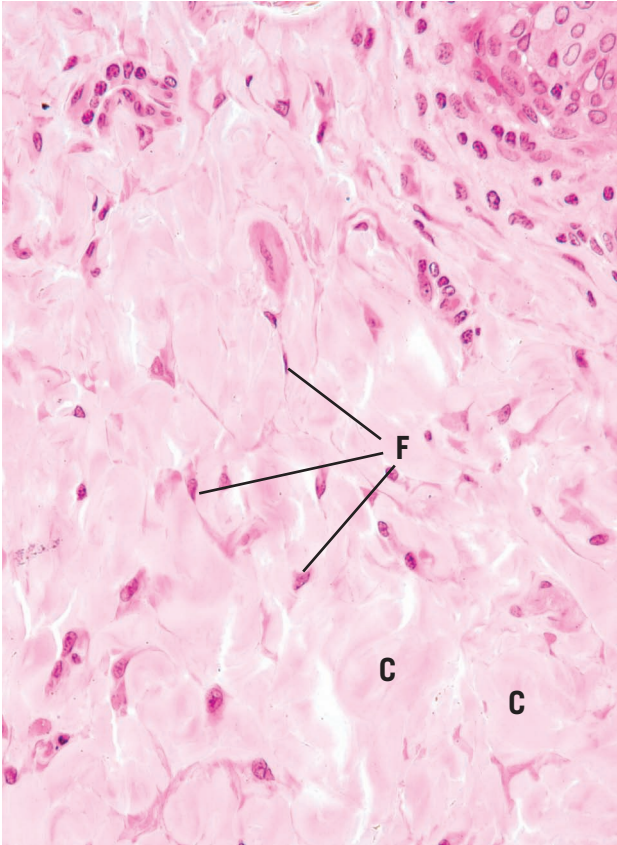

FIGURE 6.2. Light micrograph of monkey bladder ($\times 270$) illustrating fibroblasts (F) and collagen bundles (C) within the connective tissue.

- b. Multilocular adipose cells** (brown adipose tissue) are smaller than unilocular adipose cells and the fat is stored as many small fat droplets, and thus the spherical nucleus is centrally located.
- 4. Mast cells** (Figure 6.1) arise from myeloid stem cells in bone marrow and usually reside near small blood vessels. Although they share many structural and functional characteristics with basophils, they develop from different precursors and are not related.
 - a.** These cells are one of the largest cells of connective tissue proper. They possess a central spherical nucleus; their cytoplasm is filled with coarse, deeply stained metachromatic granules; their contents (known as **primary mediators**) are listed in Table 6.1.
 - b.** Their surfaces are folded, and in electron micrographs they have a well-developed Golgi complex, scant RER, and many dense lamellated granules. Two populations of mast cells exist. **Connective tissue mast cells** possess secretory granules containing heparin. The other population, the smaller **mucosal mast cells** whose secretory granules contain chondroitin sulfate, is located in the mucosa of the alimentary canal and of the respiratory tract.
 - c.** When mast cells become activated during a type I hypersensitivity reaction (see next item), phospholipids of their cell membranes can be converted into arachidonic acid by the enzyme phospholipase A_2 . Arachidonic acid is, in turn, converted into **secondary mediators** (Table 6.1).

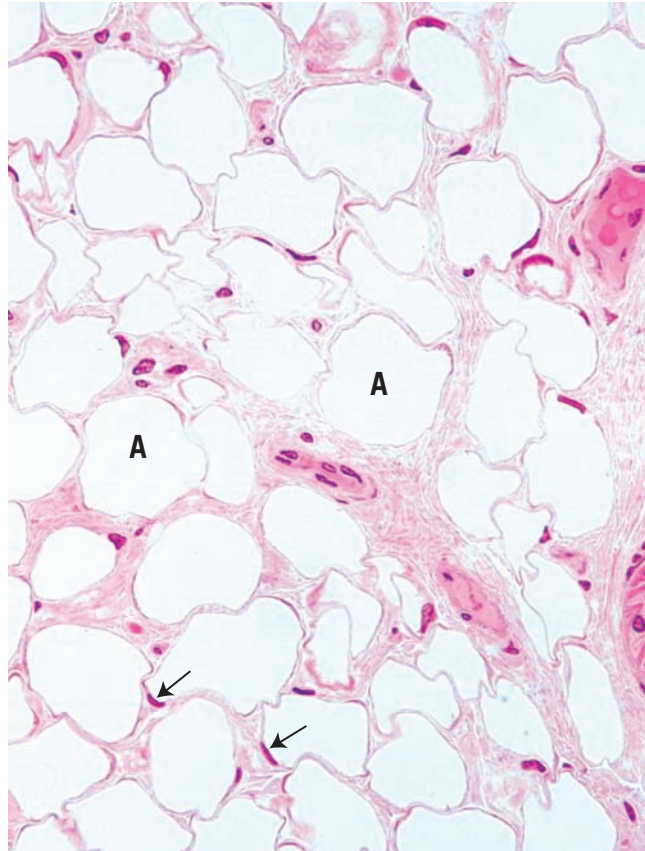

FIGURE 6.3. Light micrograph of monkey skin ($\times 270$). Observe the fat cells (adipocytes) (**A**) and their nuclei (*arrows*) that have been displaced to the periphery of the cell. Note that the fat was extracted during processing.

table 6.1 Major Mediators Released by Mast Cells

Substance	Intracellular Source	Action
Primary mediators		
Histamine	Granules	Vasodilator; increases vascular permeability; causes contraction of bronchial smooth muscle; increases mucus production
Heparin	Granules	Anticoagulant; inactivates histamine
Eosinophil chemotactic factor	Granules	Attractant for eosinophils to site of inflammation
Neutrophil chemotactic factor	Granules	Attractant for neutrophils to site of inflammation
Aryl sulfate	Granules	Inactivates leukotriene C_4 , limiting inflammatory response
Chondroitin sulfate	Granules	Binds and inactivates histamine
Neutral proteases	Granules	Protein cleavage to activate complement; increases inflammatory response
Secondary mediators		
Prostaglandin D_2	Membrane lipid	Causes contraction of bronchial smooth muscle; increases mucus secretion; vasoconstriction
Leukotrienes C_4 , D_4 , E_4	Membrane lipid	Vasodilators; increases vascular permeability; contraction of bronchial smooth muscle
Bradykinins	Membrane lipid	Causes vascular permeability; responsible for pain sensation
Thromboxane A_2	Membrane lipid	Causes platelet aggregation; vasoconstriction
Platelet-activating factor	Activated by phospholipase A_2	Attracts neutrophils and eosinophils; causes vascular permeability; contraction of bronchial smooth muscle

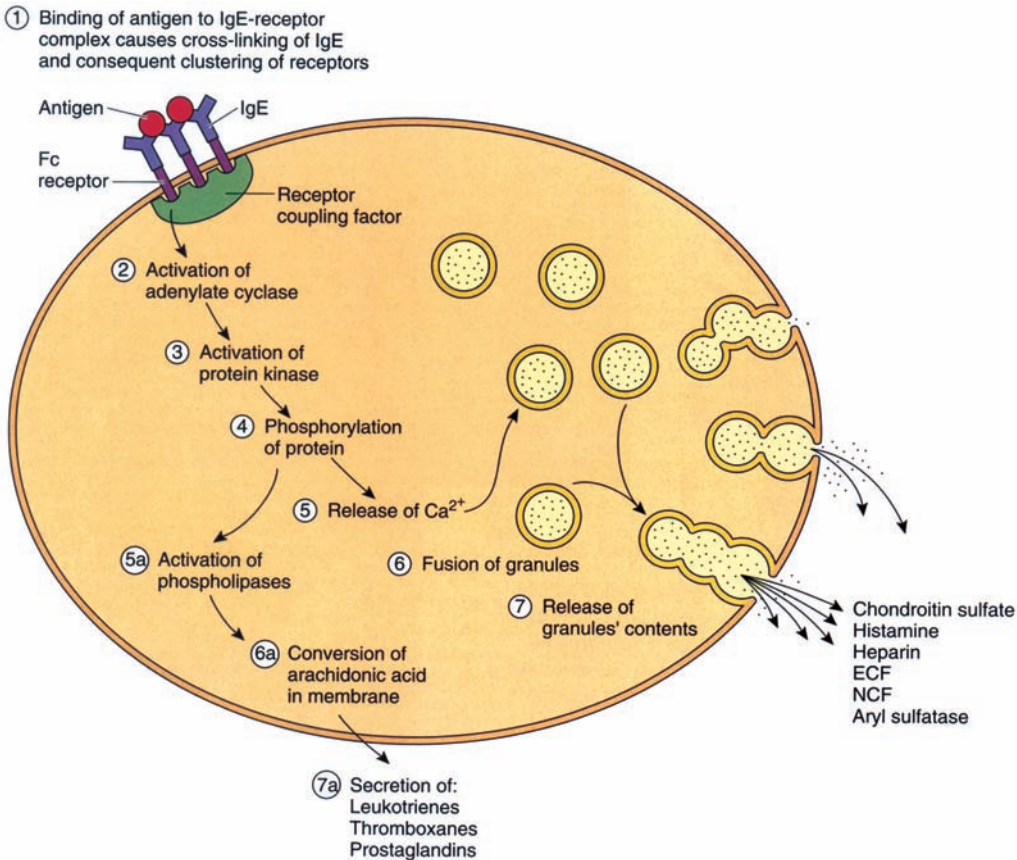

FIGURE 6.4. Activation and degranulation of the mast cell. ECF, eosinophil chemotactic factor; NCF, neutrophil chemotactic factor. (Adapted with permission from Gartner LP, Hiatt JL: *Color Textbook of Histology*, 3rd ed. Philadelphia, Saunders, 1997, p 120.)

d. Mast cells mediate **immediate (type I) hypersensitivity reactions (anaphylactic reactions)** as follows:

- (1) After the first exposure to an allergen, plasma cells manufacture immunoglobulin E (IgE) antibodies, which bind to **Fc receptors (FcεRI receptors)** on the surface of mast cells and basophils, causing these cells to become **sensitized**. Common antigens that may evoke this response include plant **pollens**, insect **venoms**, certain **drugs**, and **foreign serum**.
- (2) During the second exposure to the same allergen, the membrane-bound IgE binds the allergen. Subsequent cross-linking and clustering of the allergen-IgE complexes trigger degranulation of mast cells and the release of primary and secondary mediators (Figure 6.4 and Table 6.1; see Chapter 12).

CLINICAL CONSIDERATIONS

Hay fever and asthma

Hay fever is characterized by nasal congestion caused by localized edema in the nasal mucosa. This edema results from the increased permeability of small blood vessels because of excessive release of **histamine** from mast cells in the nasal mucosa.

People with **asthma** have difficulty breathing due to bronchospasms resulting from **leukotrienes** released in the lungs.

Anaphylactic shock results from the effects of powerful mediators released during an **immediate hypersensitivity reaction** following a second exposure to an allergen.

1. This reaction can occur within seconds or minutes after contact with an allergen.
2. Signs and symptoms include shortness of breath, decreasing blood pressure, and other signs and symptoms of shock.
3. Anaphylactic shock may be life-threatening if untreated.

B. Transient Cells of Connective Tissue

1. **Macrophages** (Figure 6.1) are the principal **phagocytosing cells** of connective tissue. They are responsible for removing large particulate matter and assisting in the **immune response**. They also secrete substances that function in wound healing.
 - a. Macrophages originate in the bone marrow as **monocytes**, circulate in the bloodstream, then migrate into the connective tissue, where they mature into functional macrophages (see Chapter 10 VI E). Macrophages increase in number because of the activity of the macrophage colony-stimulating factor (M-CSF). In addition, the colony-forming unit monocyte (CFU-M) facilitates the mitosis and differentiation of monocytes to form macrophages.
 - b. Macrophages are members of the **mononuclear phagocyte system**. They display FcεRI receptors and receptors for complement.
 - c. When activated, they display filopodia, an eccentric kidney-shaped nucleus, phagocytic vacuoles, lysosomes, and residual bodies.
 - d. When stimulated, they may fuse to form **foreign body giant cells**. These **multinucleated cells** surround and phagocytose large foreign bodies.
2. **Lymphoid cells** (Figure 6.1) arise from lymphoid stem cells during hemopoiesis (see Chapter 10 VI G). They are located throughout the body in the subepithelial connective tissue and accumulate in the respiratory system, gastrointestinal tract, and elsewhere in areas of chronic inflammation. (For more information concerning lymphoid cells, see Chapter 12 II.)
 - a. **T lymphocytes (T cells)** initiate the **cell-mediated immune response**.
 - b. **B lymphocytes (B cells)**, following activation by an antigen, differentiate into plasma cells, which function in the **humoral immune response**.
 - c. **Natural killer cells (NK cells)** lack the surface determinants characteristic of T and B lymphocytes but may display **cytotoxic activity** against tumor cells.
3. **Plasma cells** (Figure 6.1) are **antibody-manufacturing cells** that arise from activated B lymphocytes and are responsible for **humoral immunity**.
 - a. These ovoid cells contain an eccentric nucleus possessing **clumps of heterochromatin**, which appear to be arranged in a wheel-spoke fashion.
 - b. Their cytoplasm is deeply basophilic because of an abundance of RER.
 - c. A prominent area adjacent to the nucleus appears pale and contains the Golgi complex (negative Golgi image).
 - d. They are most abundant at wound entry sites or in areas of chronic inflammation.
4. **Granulocytes** (Figure 6.1) are white blood cells that possess cytoplasmic granules and arise from myeloid stem cells during hemopoiesis. At sites of inflammation, they leave the bloodstream and enter the loose connective tissue, where they perform their specific functions (see Chapter 10 II B 2 a).
 - a. **Neutrophils phagocytose, kill, and digest bacteria** at sites of acute inflammation. **Pus** is an accumulation of dead neutrophils, bacteria, extracellular fluid, and additional debris at an inflammatory site.
 - b. **Eosinophils** bind to antigen–antibody complexes on the surface of parasites (e.g., helminths) and then release cytotoxins that damage the parasites.
 - (1) They are most prevalent at sites of chronic or allergic inflammation.
 - (2) Eosinophils are attracted by eosinophil chemotactic factor (ECF), which is secreted by mast cells and basophils, to sites of allergic inflammation. There, eosinophils release enzymes that cleave histamine and leukotriene C, thus **moderating the allergic reaction**.
 - (3) These cells also phagocytose antibody–antigen complexes.

- c. **Basophils** are similar to mast cells in that they possess FcεRI receptors; their granules house the same primary mediators; and the same secondary mediators are manufactured *de novo* from the phospholipids of their plasmalemma. They differ, however, in that they circulate via the bloodstream, whereas mast cells do not.

IV. CLASSIFICATION OF CONNECTIVE TISSUE

Classification is based on the proportion of cells to fibers and on the arrangement and type of fibers (embryonic connective tissue, connective tissue proper, or specialized connective tissue).

A. Embryonic connective tissue

1. **Mucous tissue (Wharton jelly)** is a loose connective tissue that is the main constituent of the umbilical cord. It consists of a jellylike matrix with some collagen fibers in which large stellate fibroblasts are embedded.
2. **Mesenchymal tissue** is found only in **embryos**. It consists of a gel-like amorphous matrix containing only a few scattered reticular fibers, in which star-shaped, pale-staining mesenchymal cells are embedded. Mitotic figures are often observed in these pluripotent cells.

B. Connective tissue proper

1. **Loose connective tissue (areolar tissue)** possesses fewer fibers but more cells than dense connective tissue.
 - a. This tissue is **well vascularized, flexible**, and **not very resistant to stress**.
 - b. It is **more abundant** than dense connective tissue and is the connective tissue that fills in the spaces just deep to the skin.

CLINICAL CONSIDERATIONS

Edema is a pathologic process resulting in an **increased volume of tissue fluid**.

Edema may be caused by venous obstruction or decreased venous blood flow (as in congestive heart failure), increased capillary permeability (due to injury), starvation, excessive release of histamine, and obstruction of lymphatic vessels.

Edema that is responsive to localized pressure (i.e., depressions persist after release of pressure) is called **pitting edema**.

2. **Dense connective tissue** contains more fibers but fewer cells than loose connective tissue. It is classified by the orientation of its fiber bundles into two types:
 - a. **Dense, irregular connective tissue** (most common), which contains fiber bundles that have no definite orientation. This tissue is characteristic of the **dermis** and **capsules of many organs**.
 - b. **Dense regular connective tissue**, which contains fiber bundles and attenuated fibroblasts that are arranged in a uniform parallel fashion.
 - (1) It is present only in **tendons** and **ligaments**.
 - (2) This tissue may be collagenous or elastic.
3. **Elastic tissue** is composed of coarse, branching elastic fibers with a sparse network of collagen fibers and some fibroblasts filling the interstitial spaces. It is present in the dermis, lungs, elastic cartilage, and elastic ligaments and in large (conducting) blood vessels, where it forms fenestrated sheaths.
4. **Reticular tissue** consists mostly of a network of branched reticular fibers (**type III collagen**) (Figure 6.5).

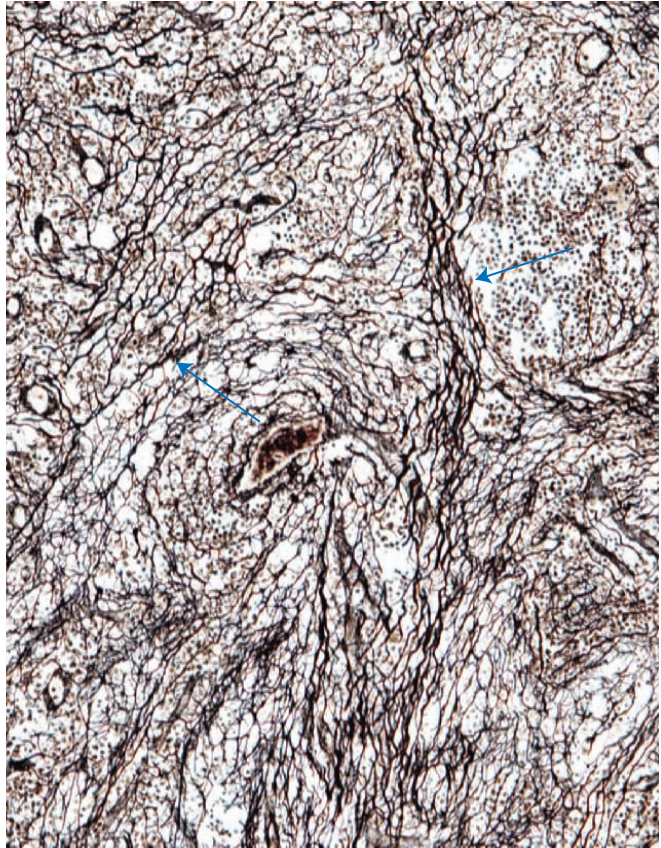

FIGURE 6.5. Light micrograph of reticular tissue (silver stain) ($\times 132$). Observe the reticular fibers at the tips of the arrows.

- a. This tissue invests liver sinusoids, smooth muscle cells, and fat cells and forms the stroma of lymphatic organs, bone marrow, and endocrine glands.
- b. It also forms the reticular lamina of basement membranes.
- 5. **Adipose tissue** is the primary site for storage of energy (in the form of **triglycerides**) and has a rich neurovascular supply.
 - a. **White adipose tissue** is composed of **unilocular** adipose cells.
 - (1) This tissue constitutes nearly all of the adult adipose tissue throughout the body.
 - (2) It **stores and releases lipids** as follows:
 - (a) Adipose cells synthesize the enzyme **lipoprotein lipase**, which is transferred to the luminal aspect of the capillary endothelium.
 - (b) Dietary fat is transported to adipose tissue as **very-low-density lipoproteins** (VLDLs) and **chylomicrons**. Lipoprotein lipase then hydrolyzes these substances into fatty acids and glycerol.
 - (c) The free fatty acids enter the adipose cells, where they are reesterified and stored as triglycerides (in fat droplets). Adipose cells also synthesize fatty acids from glucose.
 - (d) Lipid storage is stimulated by **insulin**, which increases the rate of synthesis of lipoprotein lipase and the uptake of glucose by adipose cells.
 - (e) Release of lipids is affected by neural impulses and/or adrenaline. Stored triglycerides are hydrolyzed by **hormone-sensitive lipase**, which is activated by cyclic adenosine monophosphate (cAMP). The free fatty acids are released into the extracellular matrix and then enter the capillary lumen.
 - (f) Adipose tissue also secretes **leptin**, a hormone that stimulates cells in the hypothalamus, to regulate appetite and to increase energy consumption.

CLINICAL CONSIDERATIONS

Obesity occurs as either **hypertrophic obesity**, characterized by an increase in adipose cell **size** resulting from increased fat storage (**adult onset**), or **hypercellular (hyperplastic) obesity**, characterized by an increase in the **number** of adipose cells that begins in childhood and is usually lifelong.

A genetic basis for obesity—is the result of mutations in the gene for the hormone **leptin**, thus preventing the production of leptin or producing an inactive form of the hormone. Since leptin functions in the regulation of appetite, persons affected by either of these two conditions possess an insatiable appetite bringing about unrestrained weight gain.

b. Brown adipose tissue is composed of **multilocular** adipose cells, which contain many large mitochondria.

- (1) This tissue is capable of **generating heat** by **uncoupling oxidative phosphorylation**. **Thermogenin**, a transmembrane protein in mitochondria, causes the release of protons away from adenosine triphosphate (ATP) synthesis, resulting in heat production.
- (2) This tissue is found in infants (also in hibernating animals) and is much reduced in adults.

CLINICAL CONSIDERATIONS

Adipose tumors may be either benign or malignant. **Lipomas** are benign fatty tissue tumors. **Liposarcomas** are the most common malignant adipose tumors. Although liposarcomas are most frequently located in the leg and/or the retroperitoneal tissues, they are not restricted to these sites. Liposarcomas are difficult to diagnose since they resemble lipomas. Adipocytes of the malignant tissue resemble either unilocular or multilocular adipocytes. Presently, chromosome markers are used to differentially diagnose liposarcomas.

C. Specialized connective tissue

1. Cartilage and bone are discussed in Chapter 7.
2. Blood is discussed in Chapter 10.

Review Test

Directions: Each of the numbered items or incomplete statements in this section is followed by answers or by completions of the statement. Select the ONE lettered answer or completion that is BEST in each case.

1. Which one of the following statements regarding collagen is true?
 - (A) It is composed of tropocollagen.
 - (B) Reticular fibers are composed of type II collagen.
 - (C) It is synthesized mostly by mast cells.
 - (D) Elastic fibers are composed of type IV collagen.
 - (E) Type II collagen is most common in connective tissue proper.
2. Dense regular connective tissue is present in
 - (A) capsules of organs.
 - (B) basement membrane.
 - (C) tendons.
 - (D) skin.
 - (E) dermis.
3. Of the following cell types found in connective tissue, which is most often present along capillaries and resembles fibroblasts?
 - (A) Plasma cell
 - (B) Lymphocyte
 - (C) Macrophage
 - (D) Mast cell
 - (E) Pericyte
4. Synovial fluids of normal joints are usually devoid of collagen. Patients with rheumatoid diseases have various types of collagen in their synovial fluid, depending on the tissue being damaged. If a patient has type II collagen in the synovial joint, which of the following tissues is being eroded?
 - (A) Vascular endothelium
 - (B) Compact bone
 - (C) Vascular smooth muscle
 - (D) Articular cartilage
 - (E) Synovial membrane
5. Which one of the following cell types arises from monocytes?
 - (A) Plasma cells
 - (B) Fibroblasts
 - (C) Lymphocytes
 - (D) Macrophages
 - (E) Mast cells
6. Foreign body giant cells are formed by the coalescence of
 - (A) macrophages.
 - (B) lymphocytes.
 - (C) fibroblasts.
 - (D) adipose cells.
 - (E) plasma cells.
7. Which one of the following cell types in the connective tissue arises from myeloid stem cells?
 - (A) Pericytes
 - (B) Eosinophils
 - (C) Fibroblasts
 - (D) Osteoblasts
 - (E) Adipocytes
8. Which of the following cell types is responsible for anaphylactic shock?
 - (A) Fibroblasts
 - (B) Eosinophils
 - (C) Pericytes
 - (D) Mast cells
 - (E) Macrophages

9. Which one of the following statements regarding proteoglycans is true?
- (A) They consist of a core of fibrous protein covalently bound to glycoproteins.
 - (B) They are attached to ribonucleic acid.
 - (C) They are binding sites for deoxyribonucleic acid (DNA).
 - (D) They are composed of a protein core to which glycosaminoglycans are attached.
 - (E) They are the exclusive substance of the extracellular matrix along with collagen.
10. Which one of the following statements concerning loose connective tissue is true?
- (A) It is less abundant than dense connective tissue.
 - (B) It has a lower proportion of cells to fibers than does dense connective tissue.
 - (C) It acts as a medium for exchange of nutrients and wastes between the blood and tissues.
 - (D) It provides structural support for organs.
 - (E) It consists of many fibers in which various types of cells are embedded.

Answers and Explanations

1. **A.** Collagen is composed of closely packed tropocollagen molecules. Reticular fibers are composed of type III collagen, whereas elastic fibers are composed of elastin microfibrils rather than collagen. Fibrocytes are inactive nonsecreting fibroblasts that synthesize the procollagen molecules (see Chapter 6 II B 1).
2. **C.** Tendons are composed of dense regular connective tissue containing collagen fibers arranged in a uniform parallel fashion (see Chapter 6 IV B 2).
3. **E.** Pericytes are pluripotential cells that resemble fibroblasts, although they are smaller, and are adjacent to capillaries (see Chapter 6 III B).
4. **D.** Type II collagen is present only in hyaline and elastic cartilages; therefore, finding type II collagen in the synovial fluid of a joint indicates erosion of the articular cartilage (see Chapter 6 II B 1).
5. **D.** Monocytes leave the bloodstream and migrate into the connective tissue, where they mature into functional macrophages (see Chapter 6 III E).
6. **A.** Foreign body giant cells result when macrophages coalesce (see Chapter 6 III E 3).
7. **B.** Eosinophils arise from myeloid stem cells during hemopoiesis and migrate to sites of inflammation within the connective tissue. Pericytes, fibroblasts, osteoblasts, and adipocytes arise from undifferentiated mesenchymal cells (see Chapter 6 III H 2).
8. **D.** After first exposure to an allergen, plasma cells make IgE antibodies that bind to FcεRI receptors on mast cells (and basophils), sensitizing them. At the second exposure, the allergen binds to IgE, initiating degranulation of mast cells and releasing several mediators that give rise to type I hypersensitivity reaction (see Chapter 6 III D 4).
9. **D.** Proteoglycans consist of a protein core to which glycosaminoglycans are attached (see Chapter 6 II A).
10. **C.** Both loose and dense connective tissues are composed of three elements: an amorphous ground substance, fibers, and various types of cells. The amorphous ground substance of loose connective tissue is the medium of exchange between the connective tissue cells and the bloodstream (see Chapter 6 IV B 1).

Cartilage and Bone

I. OVERVIEW—CARTILAGE

Cartilage is an **avascular** specialized **fibrous connective tissue**. It has a **firm extracellular matrix** that is less pliable than that of connective tissue proper, and it contains **chondrocytes** embedded in the matrix. Cartilage **functions** primarily to support soft tissues and assist in the development and growth of long bones. The three types of cartilage—**hyaline cartilage**, **elastic cartilage**, and **fibrocartilage**—vary in certain matrix components (Table 7.1).

A. Hyaline cartilage (Figures 7.1 and 7.2; Table 7.1) is the most abundant cartilage in the body and it also serves as a temporary skeleton in the fetus until it is replaced by bone.

1. Structure

a. Matrix

- (1) The matrix is composed of an amorphous ground substance containing **proteoglycan aggregates** and **chondronectin**, in which **type II collagen** is embedded (see Tables 4.2 and 7.1).
- (2) The matrix that is adjacent to chondrocytes is called the **territorial matrix**. This part of the matrix is poor in collagen but rich in proteoglycans, and it stains more deeply than does the **interterritorial matrix**.

b. Perichondrium is a layer of dense, irregular connective tissue that surrounds hyaline cartilage except at articular surfaces.

- (1) It consists of an **outer fibrous layer** containing **type I collagen**, fibroblasts, and blood vessels and an **inner cellular layer** containing chondrogenic cells and chondroblasts.
- (2) It **provides the nearest blood supply** to the avascular cartilaginous tissue.

c. Chondroblasts manufacture the cartilage matrix through which nutrients and waste materials pass to and from the cells, respectively. These cells contain an extensive Golgi complex, abundant rough endoplasmic reticulum (RER), lipid droplets, and glycogen. Mesenchymal cells can be induced to become secreting chondroblasts in the proper environment, but if removed and grown as a monolayer in a low-density substrate, they will discontinue secreting cartilage matrix, become fibroblastlike, and secrete type I rather than type II collagen.

d. Chondrocytes are mature cartilage cells that are embedded within **lacunae** in the matrix.

- (1) They arise by differentiation of mesenchymal **chondrogenic cells** and from chondrogenic cells within the inner layer of the perichondrium into chondroblasts, which are the earliest cells to produce cartilage matrix. Once these cells become totally enveloped by matrix, they are referred to as **chondrocytes** (see Figure 6.1).
- (2) Chondrocytes located **superficially** are ovoid and positioned with their longitudinal axis parallel to the cartilage surface. Those located **deeper** are more nearly spherical and may occur in groups of four to eight cells (**isogenous groups**).

table 7.1 Cartilage Types, Characteristics, and Locations

Type of Cartilage	Identifying Characteristics	Perichondrium	Location
Hyaline	Type II collagen, basophilic matrix, chondrocytes usually arranged in groups (isogenous groups)	Perichondrium usually present except on articular surfaces	Articular ends of long bones, nose, larynx, trachea, bronchi, ventral ends of ribs, template for endochondral bone formation
Elastic	Type II collagen elastic fibers	Perichondrium present	Pinna of ear, auditory canal and tube, epiglottis, some laryngeal cartilages
Fibrocartilage	Type I collagen, acidophilic matrix, chondrocytes arranged in parallel rows between bundles of collagen, always associated with dense collagenous connective tissue and/or hyaline cartilage	Perichondrium absent	Intervertebral discs, articular discs, pubic symphysis, insertion of tendons, meniscus of knee

Adapted with permission from Gartner LP, Hiatt JL: *Color Textbook of Histology*. Philadelphia, Saunders, 1997, p 133.

2. **Histogenesis of hyaline cartilage** is similar to that of elastic cartilage and fibrocartilage and is affected by certain hormones and vitamins (Table 7.2). It occurs by the following two processes:
 - a. **Interstitial growth** results from cell **division of preexisting chondrocytes**. This type of growth occurs only during the early stages of cartilage formation and in articular cartilage and the epiphyseal plates of long bones.
 - b. **Appositional growth** results from differentiation of chondrogenic cells in the perichondrium. This type of growth results in the formation of chondroblasts and/or new chondrocytes, which elaborate a new layer of cartilage matrix at the periphery.
3. **Degeneration of hyaline cartilage** occurs when chondrocytes undergo hypertrophy and die and the matrix becomes calcified, a process that becomes more frequent with age. Degeneration of hyaline cartilage is a normal part of endochondral bone formation (discussed later).

CLINICAL CONSIDERATIONS

Arthritis. One of the processes of aging is the degeneration of hyaline cartilage especially as it covers the articulating surfaces of the members of bony joints. Over time, this causes joint pain, redness, swelling, stiffness, and restricts joint mobility.

Osteoarthritis is usually caused by wear and tear on the joint where the hyaline cartilage is worn away resulting in bone grinding on bone. Other causes include joint injury or infection within the joint.

Rheumatoid arthritis is a very severe form of arthritis, where the immune system attacks the joint including the cartilage, bone, and the synovial membrane. If left untreated, it may destroy the joint including the cartilage and the bone.

table 7.2 Effects of Hormones and Vitamins on Hyaline Cartilage

Hormones	
Thyroxine, testosterone, somatotropin	Stimulate cartilage histogenesis.
Cortisone, hydrocortisone, estradiol	Inhibit cartilage histogenesis.
Vitamins	
Hypovitaminosis A	Diminishes thickness of epiphyseal plates.
Hypervitaminosis A	Accelerates ossification of epiphyseal plates.
Hypovitaminosis C	Stops matrix production, distorts cartilage columns in epiphyseal plates; scurvy develops.
Hypovitaminosis D	Deficient absorption of calcium and phosphorus: epiphyseal cartilage cells proliferate, but matrix fails to calcify, and growing bones become deformed; rickets develops.

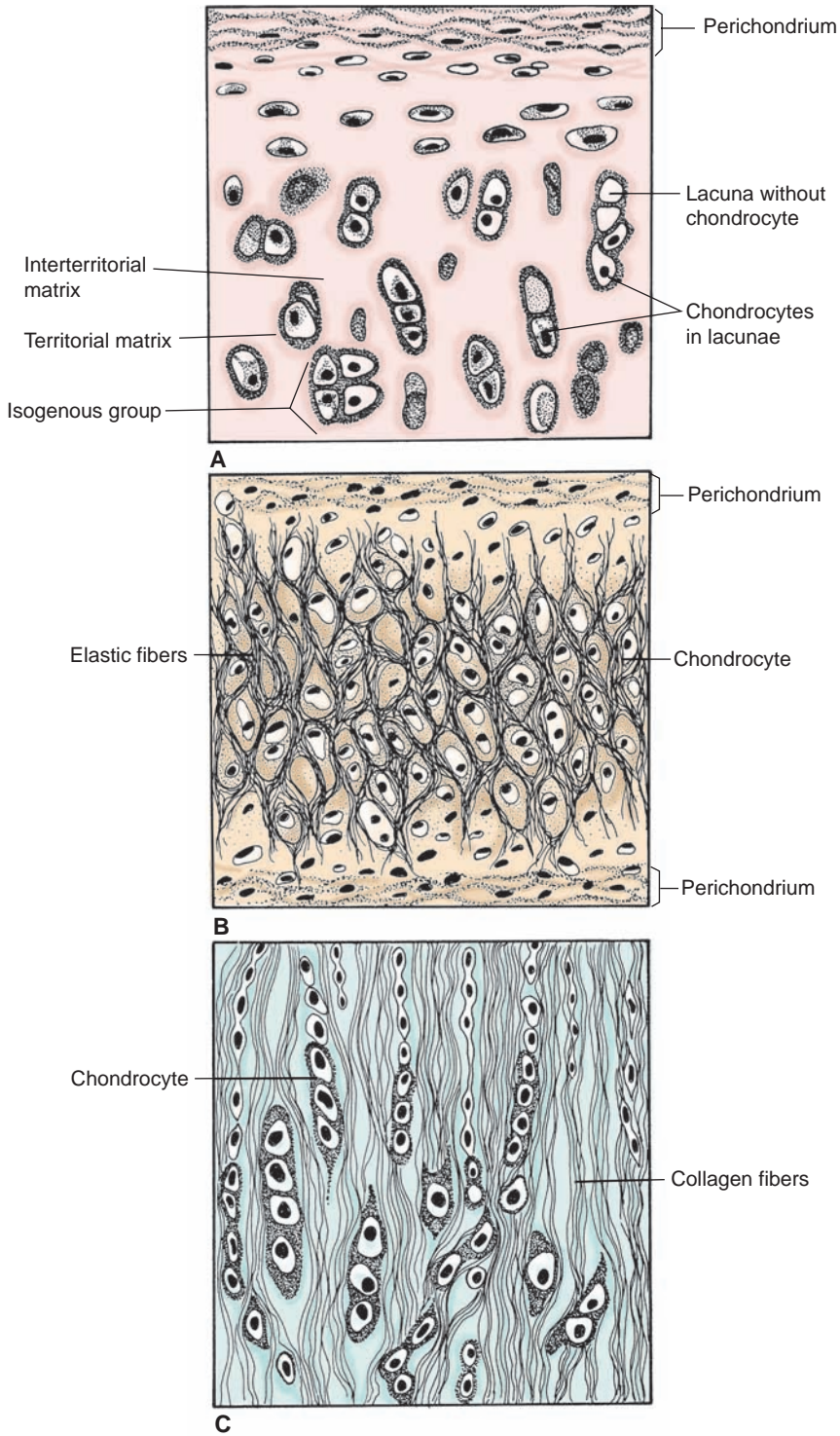

FIGURE 7.1. The three types of cartilage. (A) Hyaline cartilage. (B) Elastic cartilage. (C) Fibrocartilage. (Reprinted with permission from Borysenko M, Berringer T: *Functional Histology*, 2nd ed. Boston, Little, Brown, 1984.)

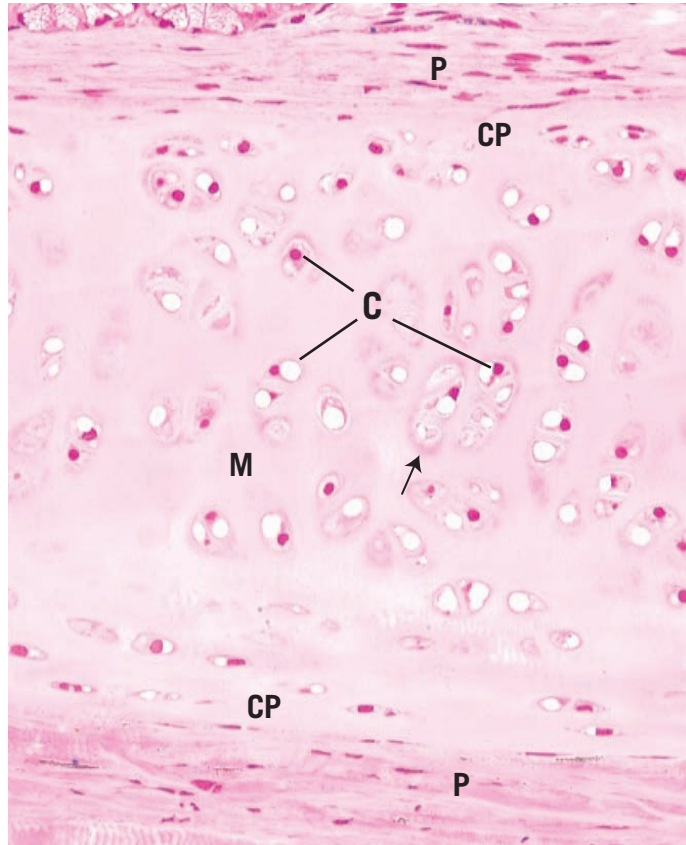

FIGURE 7.2. Light micrograph of hyaline cartilage of the monkey trachea ($\times 270$). Observe the chondrocytes (C), perichondrium (P), chondrogenic perichondrium (CP), matrix (M), and the lacuna (arrow).

- B. Elastic cartilage** (Figure 7.1; Table 7.1) possesses a perichondrium and is nearly identical to hyaline cartilage except for a network of elastic fibers, which impart a **yellowish** color. Although it contains type II collagen, it is less prone to degeneration than hyaline cartilage and is located in areas where **flexible support** is required.
- C. Fibrocartilage** (Figure 7.1; Table 7.1) **lacks** an identifiable perichondrium. It is characterized by alternating rows of fibroblast-derived chondrocytes surrounded by scant matrix and thick parallel bundles of **type I collagen** fibers. Fibrocartilage is located in areas where **support and tensile strength** are required.

II. BONE

- A. Overview.** Bone is the primary constituent of the adult skeleton. It is a specialized type of connective tissue with a **calcified** extracellular matrix in which characteristic cells are embedded. Bone **functions** to protect vital organs, support fleshy structures, and provide a calcium reserve (bone contains about 99% of the body's calcium). It is a dynamic tissue that constantly undergoes changes in shape. **Applied pressure results in bone resorption. Applied tension results in bone formation.**

B. Structure

1. Bone matrix

- a. The inorganic (calcified) portion of the bone matrix** (about 65% of the dry weight) is composed of calcium, phosphate, bicarbonate, citrate, magnesium, potassium, and

sodium. It consists primarily of **hydroxyapatite crystals**, which have the composition $\text{Ca}_{10}(\text{PO}_4)_6(\text{OH})_2$.

- b. The **organic portion of the bone matrix** (about 35% of the dry weight) consists primarily of **type I collagen** (95%). It has a ground substance that contains **chondroitin sulfate** and **keratan sulfate**.
 - (1) Osteocalcin and osteopontin, both glycoproteins, bind to hydroxyapatite and also bind to integrins on osteoblasts and osteoclasts.
 - (2) Bone sialoprotein is a matrix protein that also binds to integrins of the osteoblasts and osteocytes and is thus related to adherence of bone cells to bone matrix.
2. The **periosteum** is a layer of **noncalcified** connective tissue covering bone on its **external** surfaces, except at synovial articulations and muscle attachments.
 - a. It is composed of an outer dense **fibrous** collagenous layer and an inner cellular **osteoprogenitor (osteogenic)** layer.
 - b. **Sharpey fibers** (type I collagen) attach the periosteum to the bone surface.
 - c. The periosteum functions to distribute blood vessels to bone.
3. The **endosteum** is a thin specialized connective tissue that lines the **marrow cavities** and supplies **osteoprogenitor cells** and **osteoblasts** for bone growth and repair.

C. Bone cells

1. **Osteoprogenitor cells**
 - a. These spindle-shaped cells are derived from embryonic mesenchyme and are **located in the periosteum and the endosteum**.
 - b. They are capable of differentiating into osteoblasts. However, at **low oxygen tensions**, they may change into **chondrogenic cells**.
2. **Osteoblasts**
 - a. These cells are derived from osteoprogenitor cells under the influence of members of the **bone morphogenic protein (BMP) family** and also **transforming growth factor- β** . They possess receptors for parathyroid hormone (PTH) (see Chapter 13 V). Osteoblasts are responsible for the synthesis of organic protein components of bone matrix, including type I collagen, proteoglycans, and glycoproteins, which they secrete as **osteoid** (uncalcified bone matrix). In addition, they produce macrophage colony-stimulating factor (**M-CSF**), receptor for the activation of nuclear factor Kappa B (**RANKL**), **osteocalcin** (for bone mineralization), **osteopontin** (for formation of sealing zone between osteoclasts and the subosteoclastic compartment), **osteonectin** (related to bone mineralization), and **bone sialoprotein** (binding osteoblasts to extracellular matrix).
 - b. On bony surfaces, they resemble a layer of cuboidal, basophilic cells as they secrete organic matrix (see Figure 6.1).
 - c. They possess cytoplasmic processes with which they contact the processes of other osteoblasts and osteocytes and form **gap junctions**.
 - d. **When synthetically active**, they have a well-developed RER and Golgi complex.
 - e. These cells become entrapped in **lacunae** but maintain contact with other cells via their cytoplasmic processes. Entrapped osteoblasts are known as osteocytes.
3. **Osteocytes** (Figure 7.3)
 - a. Osteocytes are **mature bone cells** housed in their own lacunae.
 - b. They have narrow cytoplasmic processes that extend through **canaliculi** in the calcified matrix (see Figures 6.1 and 7.3).
 - c. They maintain communication with each other via **gap junctions** between their processes.
 - d. They are nourished and maintained by nutrients, metabolites, and signal molecules carried by the extracellular fluid that flows through the lacunae and canaliculi. In addition, calcium released from bone enters the extracellular fluid located within these spaces.
 - e. They contain abundant heterochromatin, a paucity of RER, and a small Golgi complex.
4. **Osteoclasts**
 - a. **Overview.** **Osteoclasts** are large, motile, multinucleated cells (up to 50 nuclei) that resorb bone. They are derived from cells of the **mononuclear-phagocyte system**.

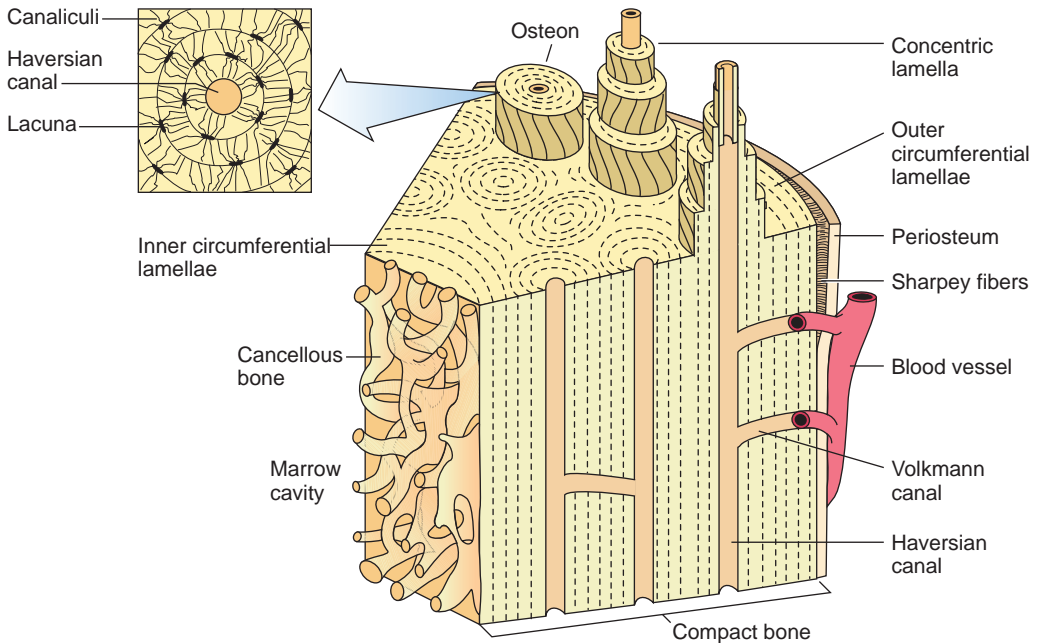

FIGURE 7.3. Histological aspects of a long bone. Inset: cross-section of an osteon. (Adapted with permission from Denhardt D, Guo X: A protein with diverse functions. *FASEB J* 7:1475–1482, 1993.)

- (1) Osteoclasts possess cell surface receptors: **colony-stimulating factor-1 receptor**, **calcitonin receptor**; and **RANK (nuclear factor kappa B)**.
 - (2) Osteoblasts that have been stimulated by PTH promote osteoclast formation, whereas osteoblasts that have been stimulated by calcitonin inhibit osteoclast formation by stimulating osteoid synthesis and calcium deposition.
 - (3) Via a series of three osteoblast signals, osteoclast precursors (macrophages) are stimulated by **M-CSF** to undergo mitosis. Another signaling molecule, **RANKL**, binds to the precursor, inducing it to differentiate into the multinucleated osteoclast, thus activating it to commence bone resorption. A third signal, **osteoprotegerin (OPG)**, a member of the **tumor necrosis factor receptor (TNFR)** family produced by osteoblasts and other cells, can prohibit RANKL from binding to the macrophage, thus prohibiting osteoclast formation.
- b.** Osteoclast cytoplasm is usually **acidophilic**. Osteoclasts function in the **resorption of bone** (osteolysis). They form and reside in depressions known as **Howship's lacunae**, which represent areas of bone resorption.
- c. Morphology.** Osteoclasts display four regions in electron micrographs.
- (1) **Basal zone** is the region that houses most of the organelles of the osteoclast and is the farthest from the subosteoclastic compartment
 - (2) The **ruffled border** is the site of active bone resorption. It is composed of irregular fingerlike cytoplasmic projections extending into the **subosteoclastic compartment**, a slight depression that deepens as the osteoclast resorbs bone and then that depression is referred to as **Howship's lacuna**.
 - (3) The **clear zone** surrounds the ruffled border. It contains actin filaments at the periphery that help osteoclasts maintain contact with the bony surface and isolates the region of osteolytic activity. **Osteopontin**, secreted by osteoblasts, is used to seal the zone between osteoclasts and the subosteoclastic compartment.
 - (4) The **vesicular zone** contains exocytotic vesicles that transfer lysosomal enzymes to Howship's lacunae and endocytotic vesicles that transfer degraded bone products from Howship's lacunae to the interior of the cell.

CLINICAL CONSIDERATIONS

Osteopetrosis, unlike osteoporosis, is a genetic disorder affecting osteoclasts so that they do not possess ruffled borders; therefore, these osteoclasts cannot resorb bone, which creates an imbalance between bone formation and bone resorption. Thus, persons with osteopetrosis display increased bone density. This condition leads to anemia because of decreased marrow space, blindness, deafness, and damage to the cranial nerves as the foramina of the skull become narrow and impinge on the nerves.

d. **Bone resorption** (Figure 7.4) involves the following events:

- (1) Osteoclasts secrete **acid**, which decalcifies the surface layer of bone.
- (2) Acid hydrolases, collagenases, and other proteolytic enzymes secreted by osteoclasts then **degrade the organic portion** of the bone.
- (3) Osteoclasts resorb the organic and inorganic residues of the bone matrix and release them into connective tissue capillaries.

D. Classification of bone is based on both gross and microscopic properties.

1. **Gross observation** (Figure 7.3) of cross-sections of bone reveals two types:

a. **Spongy (cancellous) bone**, which is composed of interconnected trabeculae. Bony trabeculae surround cavities filled with bone marrow. The trabeculae contain osteocytes and are lined on both surfaces by a single layer of osteoblasts. Spongy bone is always surrounded by compact bone.

b. **Compact (dense) bone** has no trabeculae or bone marrow cavities.

2. **Microscopic observation** of bone reveals two types:

a. **Primary bone**, also known as **immature** or **woven** bone

- (1) Primary bone contains many osteocytes and large, irregularly arranged type I collagen bundles.
- (2) It has a low mineral content.
- (3) It is the first compact bone produced during fetal development and bone repair.
- (4) It is **remodeled and replaced by secondary bone** except in a few places (e.g., tooth sockets, near suture lines in skull bones, and at insertion sites of tendons).

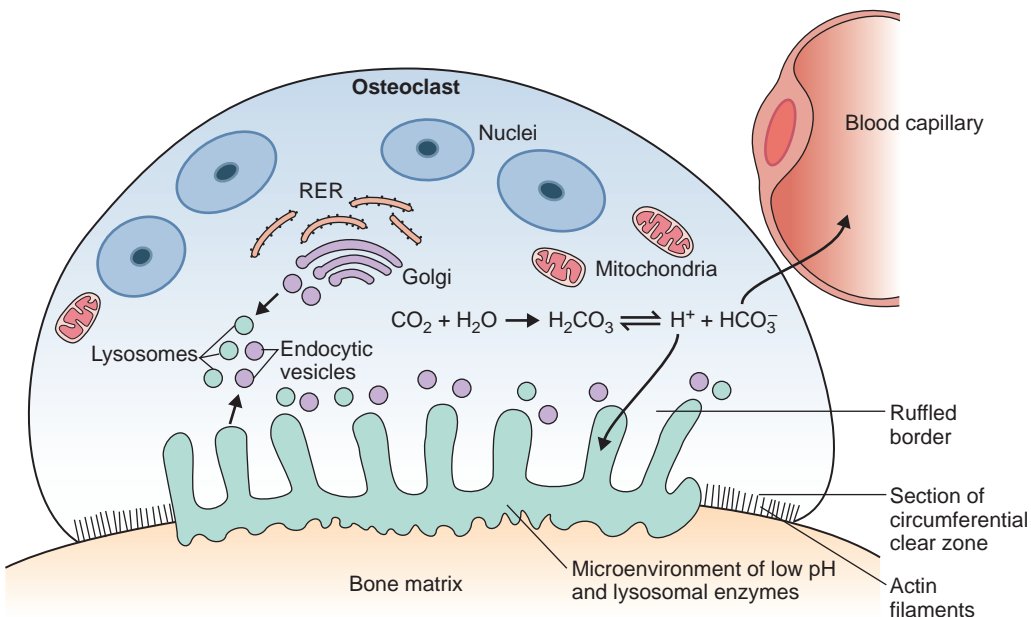

FIGURE 7.4. Osteoclastic function. RER, rough endoplasmic reticulum.

b. Secondary bone, is also known as **mature** or **lamellar** bone

- (1) Secondary bone is the compact bone of adults.
- (2) It has a **calcified matrix arranged in regular layers**, or **lamellae**. Each lamella is 3 to 7 μm thick.
- (3) It contains osteocytes in lacunae between, and occasionally within, lamellae.

E. Organization of lamellae in compact bone (e.g., diaphysis of long bones) is characteristic and consists of the following elements (Figure 7.5):

- 1. Haversian systems (osteons)** are long cylindrical structures that run approximately parallel to the long axis of the diaphysis.
 - a.** Haversian systems are composed of 4 to 20 lamellae surrounding a central haversian canal, which contains blood vessels, nerves, and loose connective tissue. They are lined by osteoprogenitor cells and osteoblasts.
 - b.** They are often surrounded by an amorphous **cementing substance**.
 - c.** They are interconnected by **Volkmann canals**, which also connect to the periosteum and endosteum and **carry the neurovascular supply**.
- 2. Interstitial lamellae** are irregularly shaped lamellae between haversian systems. They are remnants of remodeled haversian systems.

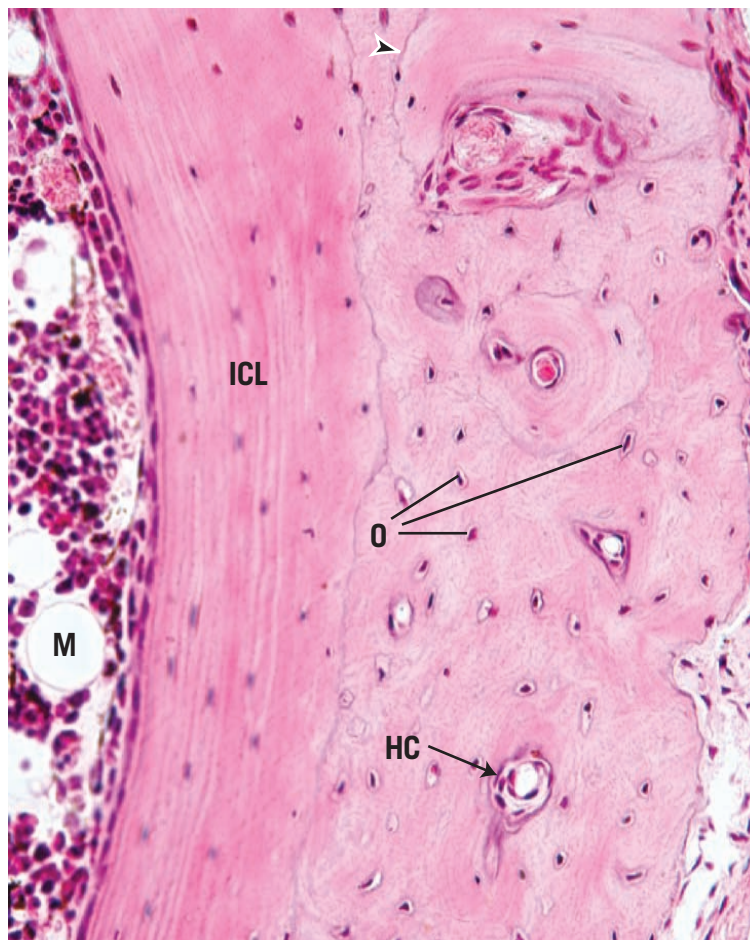

FIGURE 7.5. Light micrograph of bone and bone marrow from the rib ($\times 270$). M, bone marrow; ICL, inner circumferential lamellae; O, osteocytes; HC, haversian canal.

3. **Outer and inner circumferential lamellae** are located at the external and internal surfaces of the diaphysis, respectively (Figure 7.6).

F. Histogenesis of bone occurs by two processes, **intramembranous** and **endochondral bone formation**. Both processes produce bone that appears histologically identical. Bone histogenesis is accompanied by bone resorption. The combination of bone formation and resorption, termed **remodeling**, occurs throughout life, although it is slower in secondary than in primary bone.

1. **Intramembranous bone formation** (Figure 7.7) is the process by which most of the **flat bones** (e.g., parietal bones of the skull) are formed. It involves the following events:
- Mesenchymal cells, in the presence of a vascular zone, condense into **primary ossification centers**, differentiate into osteoblasts, and begin secreting **osteoid**.
 - As calcification occurs, osteoblasts become trapped in their own matrix and become osteocytes. These centers of developing bone are called **trabeculae** (fused spicules).
 - Fusion of the bony trabeculae produces **spongy bone** as blood vessels invade the area and other undifferentiated mesenchymal cells give rise to the bone marrow.
 - The periosteum and endosteum develop from portions of the mesenchymal layer that do not undergo ossification.

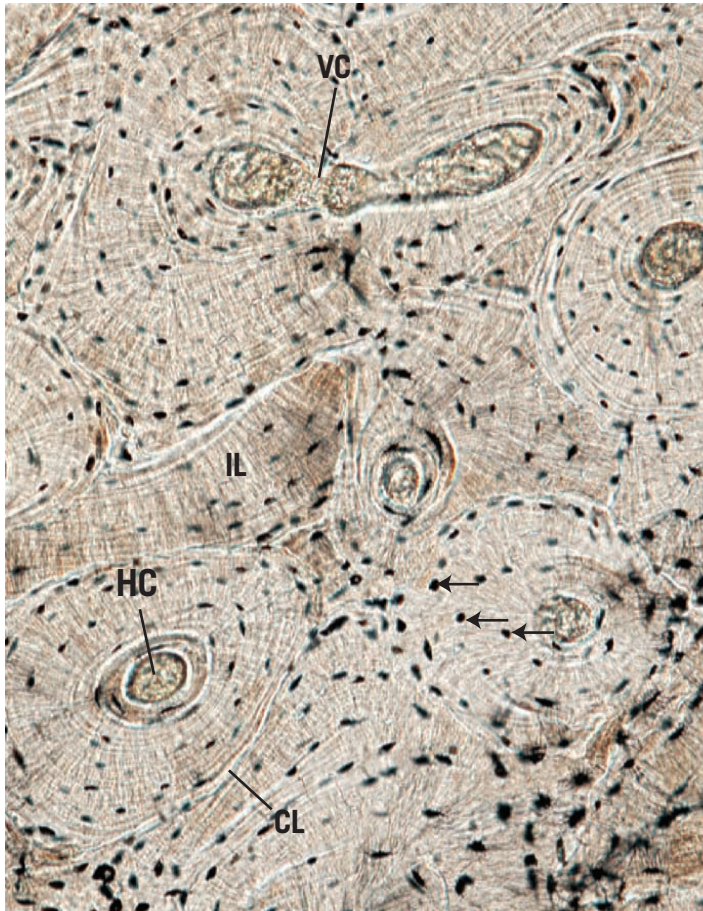

FIGURE 7.6. Light micrograph of ground bone ($\times 132$). Observe the haversian canal (HC), cementing line (CL), interstitial lamellae (IL), Volkmann's canal (VC), and osteocytes within lamellae (arrows).

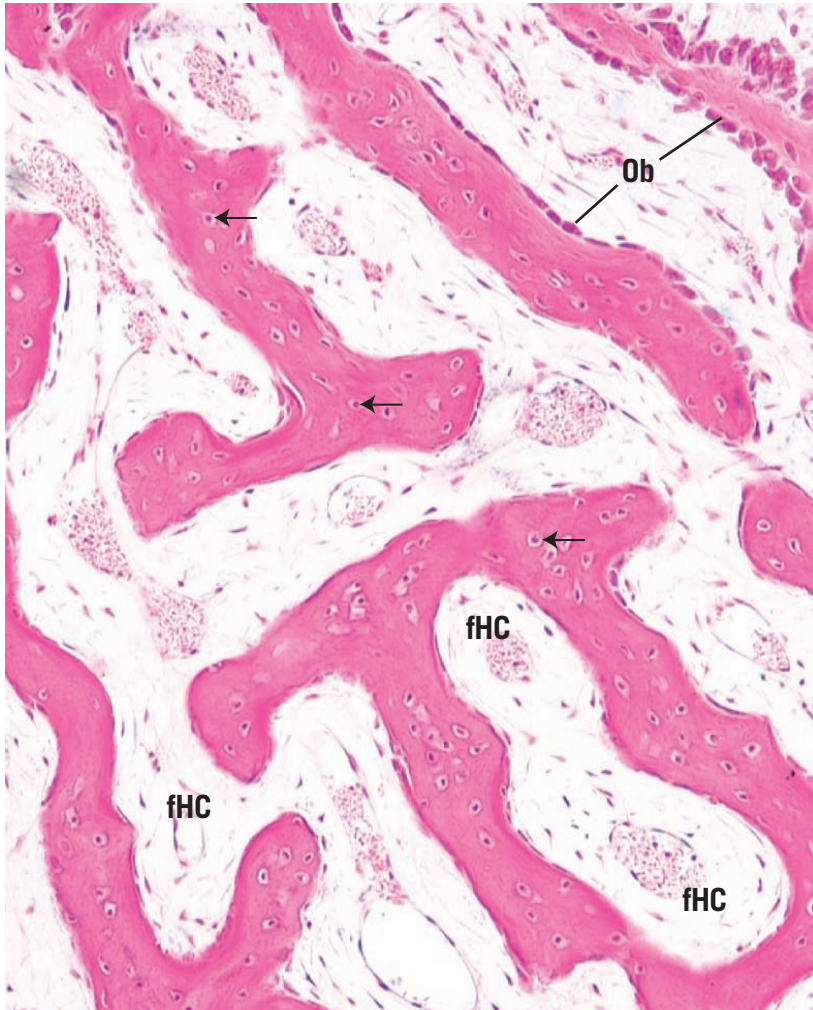

FIGURE 7.7. Light micrograph of membranous bone formation ($\times 132$). Observe the forming haversian canals (fHC), osteoblasts (Ob), and osteocytes (arrows).

- e. Mitotic activity of the mesenchymal cells gives rise to osteoprogenitor cells, which undergo cell division and form more osteoprogenitor cells or differentiate into osteoblasts within the inner layer of the developing periosteum.
- 2. Endochondral bone formation** (Figure 7.8) is the process by which **long bones** are formed. It begins in a segment of **hyaline cartilage** that serves as a small **model** for the bone. The two stages of endochondral bone formation involve the development of primary and secondary centers of ossification.
- a. The **primary center of ossification** develops at the **midriff of the diaphysis** of the hyaline cartilage model by the following sequence of events:
 - (1) Vascularization of the perichondrium at this site causes the transformation of chondrogenic cells to osteoprogenitor cells, which differentiate into osteoblasts. This region of the perichondrium is now called the **periosteum**.
 - (2) Osteoblasts elaborate matrix deep to the periosteum, and via **intramembranous bone formation**, form the **subperiosteal bone collar**.
 - (3) Chondrocytes within the core of the cartilaginous model undergo **hypertrophy** and degenerate, and their lacunae become confluent, forming large cavities (eventual marrow spaces).

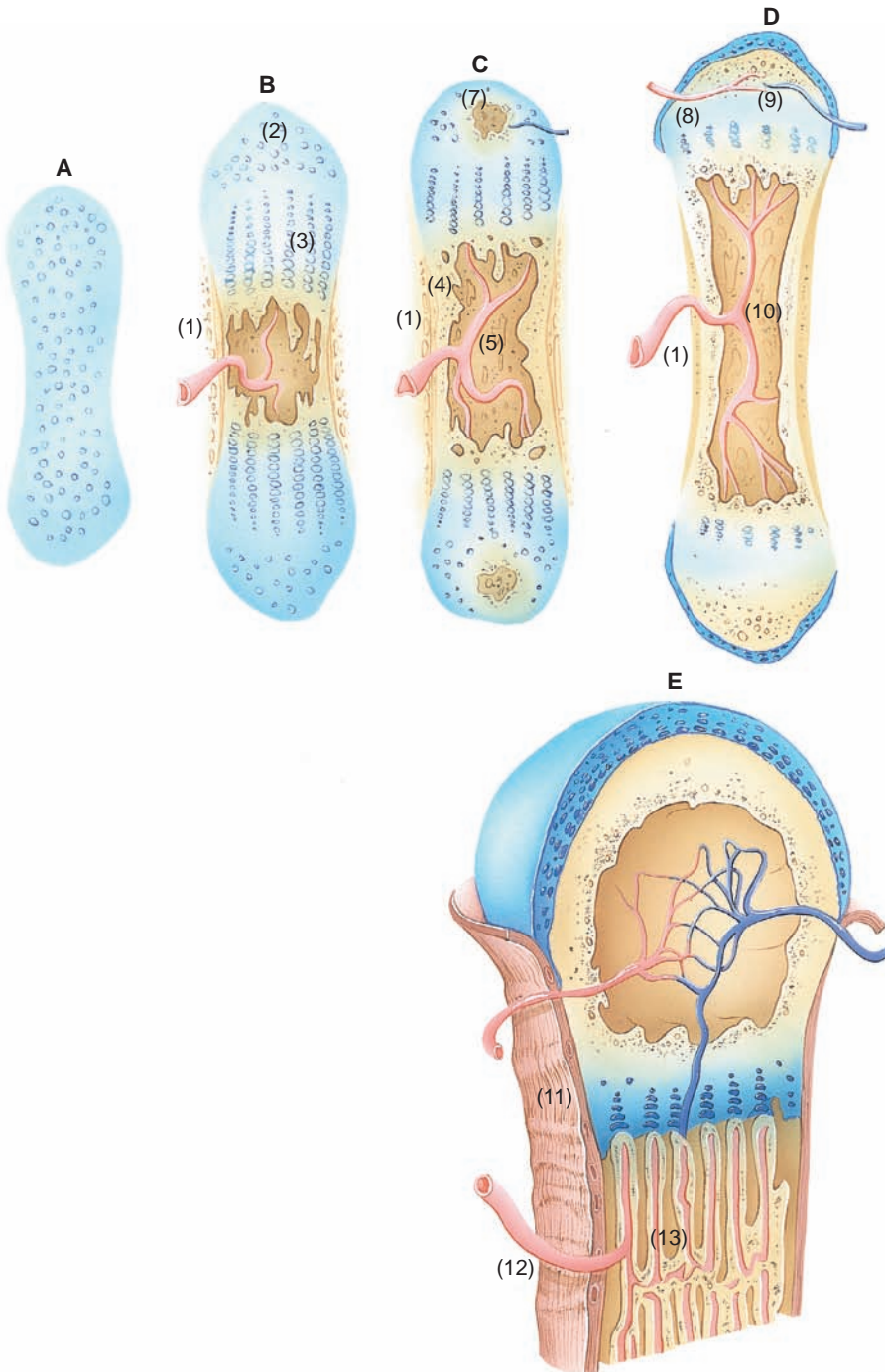

FIGURE 7.8. Endochondral bone formation. **(A)** Endochondral bone formation requires the presence of a hyaline cartilage model. **(B)** Vascularization of the diaphysis perichondrium (2) results in the transformation of chondrogenic cells to osteogenic cells, hence formation via intramembranous bone formation of a subperiosteal bone collar (1) that quickly becomes perforated by osteoclastic activity. Chondrocytes in the center of the cartilage hypertrophy (3) and their lacunae become confluent. **(C)** The subperiosteal bone collar (1) increases in length and width. The confluent lacunae are invaded by the periosteal bud (4). Osteoclastic activity forms a primitive marrow cavity (5) whose walls are composed of calcified cartilage—calcified bone complex. The epiphyses display the beginning of secondary ossification centers (7). **(D and E)** The subperiosteal bone collar (1) is now large enough to support the developing long bone, so that much of the cartilage has been resorbed except for the epiphyseal plate (8) and the covering of the epiphyses (9). Ossification in the epiphyses occurs from the center (10); thus, the vascular periosteum (11) does not cover the cartilaginous surface. Blood vessels (12) enter the epiphyses, without vascularizing the cartilage, to constitute the vascular network (13) around which spongy bone will form. (Reprinted with permission from Gartner LP, Hiatt JL: *Color Atlas of Histology*, 5th ed. Baltimore, Lippincott Williams & Wilkins, 2009.)

- (4) Osteoclasts create perforations in the bone collar that permit the **periosteal bud** (blood vessels, osteoprogenitor cells, and mesenchymal cells) to enter the newly formed spaces in the cartilaginous model. The cartilage that constitutes the walls of these spaces then becomes calcified.
- (5) Newly developed osteoblasts elaborate bone matrix that becomes calcified on the surface of the calcified cartilage, forming a **calcified cartilage–calcified bone complex**. In histological sections, the calcified cartilage stains **basophilic**, whereas the calcified bone stains **acidophilic**.
- (6) The subperiosteal bone collar becomes thicker and elongates toward the epiphysis.
- (7) Osteoclasts begin to resorb the calcified cartilage–calcified bone complex, thus enlarging the primitive marrow cavity.
- (8) Repetition of this sequence of events results in bone formation spreading toward the **epiphyses**.
- b. Secondary centers of ossification** develop at the **epiphyses** in a sequence of events similar to that described for the primary center, except a bone collar is not formed.
 - (1) Development of these centers begins when osteoprogenitor cells invade the epiphysis and differentiate into osteoblasts, which elaborate bone matrix to replace the disintegrating cartilage. When the epiphyses are filled with bone tissue, cartilage remains in two areas, the articular surfaces and the epiphyseal plates.
 - (2) Articular cartilage persists and does not contribute to bone formation.
 - (3) Epiphyseal plates continue to grow by adding new cartilage at the epiphyseal end while it is being replaced with bone at the diaphyseal end (lengthening the bone).
 - (4) Ossification of the epiphyseal plates and cessation of growth occur at about 20 years of age.
- 3. Zones of the epiphyseal plates** are histologically distinctive and arranged in the following order:
 - a. The zone of reserve** cartilage is at the epiphyseal side of the plate. It possesses small, randomly arranged inactive chondrocytes.
 - b. The zone of proliferation** (of chondrocytes) is a region of rapid mitotic divisions giving rise to rows of isogenous cell groups.
 - c. The zone of cell hypertrophy and maturation** is the region where the chondrocytes are greatly enlarged.
 - d. The zone of calcification** is the region where hypertrophied chondrocytes die and the cartilage becomes calcified.
 - e. The zone of ossification** is the area where newly formed osteoblasts elaborate bone matrix on the calcified cartilage, forming a calcified cartilage–calcified bone complex, which is resorbed and replaced by bone.
- 4. Calcification** of bone is not clearly understood, however,
 - a. Osteonectin, proteoglycans, and bone sialoprotein**, are known to stimulate calcification.
 - b. Matrix vesicles**, released by osteoblasts, contain high concentrations of calcium Ca^{2+} and PO_4^{3-} ions along with several other organic compounds and enzymes.
 - c. Calcium pumps** in the matrix membranes bring in more calcium, concentrating it and forming calcium hydroxyapatite crystals that grow and eventually puncture the matrix vesicle expelling its contents.
 - d. Calcium hydroxyapatite crystals** that become free in the matrix become **nidi of crystallization**.
 - e. Released enzymes** free phosphate ions that unite with the calcium forming calcium phosphate.
 - f. Calcium phosphate** then begins to calcify the matrix around the nidi of crystallization.
 - g. Water** is removed from the matrix permitting hydroxyapatite crystals to be deposited into gaps within the collagen fibrils.
 - h. Nidi of mineralization**, enlarge, fuse with neighboring nidi eventually calcifying the entire matrix.

G. Bone remodeling. Bone is constantly being remodeled as necessary for growth and to alter its structural makeup to adapt to changing stresses in the environment throughout life.

1. Early on, bone development outpaces bone resorption as new haversian systems are added and fewer are resorbed.
2. Later, when the epiphyseal plates are closed, ending bone growth, bone development, and resorption are balanced.

Several factors, including **calcitonin** and PTH, are responsible for this phenomenon regarding compact bone (see section II J). Remodeling of cancellous bone is under the control of many factors within the bone marrow.

H. Repair of a bone fracture. A bone fracture damages the matrix, bone cells, and blood vessels in the region and is accompanied by localized hemorrhaging and blood clot formation.

1. **Proliferation of osteoprogenitor cells** occurs in the periosteum and endosteum in the vicinity of the fracture. As a result of this proliferation, cellular tissue surrounds the fracture and penetrates between the ends of the damaged bone.
2. **Formation of a bony callus** occurs both internally and externally at a fracture site.
 - a. Fibrous connective tissue and hyaline cartilage are formed in the fracture zone.
 - b. Endochondral bone formation replaces the cartilage with primary bone.
 - c. Intramembranous bone formation also produces primary bone in the area.
 - d. The irregularly arranged trabeculae of primary bone join the ends of the fractured bone, forming a **bony callus**.
 - e. The primary bone is resorbed and replaced with secondary bone as the fracture heals.

CLINICAL CONSIDERATIONS

Bone Repair. After severe injury where segments of bone have been lost or must be removed, the remaining bone is prevented from forming a bony union followed by a bony callus that over time would result in completed bone repair. When the bony union is not possible, a bone graft is required. For this purpose, bone fragments that are stored frozen to maintain osteogenic potential then may be utilized in bone grafts.

Autographs are most successful since the bone donor is the recipient.

Homographs are of bone donated from a different individual.

Heterographs are the least successful because the donor bone comes from another species. However, calf bone that has been frozen can serve as a viable bone graft when necessary.

I. Role of vitamins in bone formation

1. **Vitamin D** is necessary for **absorption of calcium** from the small intestine. Vitamin D deficiency results in poorly calcified (soft) bone, a condition known as **rickets** in children and **osteomalacia** in adults. Vitamin D is also necessary for **bone formation** (ossification), whereas an excess of vitamin D causes bone resorption.
2. **Vitamin A** deficiency inhibits proper bone formation and growth, whereas an excess accelerates ossification of the epiphyseal plates. Deficiency or excess of vitamin A results in small stature.
3. **Vitamin C** is necessary for **collagen formation**. Deficiency results in **scurvy**, characterized by poor bone growth and inadequate fracture repair.

CLINICAL CONSIDERATIONS

Rickets occurs in children deficient in vitamin D, which results in calcium deficiency. It is characterized by deficient calcification in newly formed bone and is generally accompanied by deformation of the bone spicules in epiphyseal plates; as a result, bones grow more slowly than normal and are deformed by the stress of weight bearing.

Osteomalacia (rickets of adults) results from calcium deficiency.

1. It is characterized by deficient calcification in newly formed bone and decalcification of already calcified bone.
2. This disease may be severe during pregnancy because the calcium requirements of the fetus may lead to calcium loss from the mother.

J. Role of hormones in bone formation

1. **Parathyroid hormone** activates osteoblasts to secrete **osteoclast-stimulating factor**, which then activates osteoclasts to **resorb bone**, thus **elevating blood calcium levels**. Excess PTH (hyperparathyroidism) renders bone **more susceptible to fracture** and subsequent deposition of calcium in arterial walls and certain organs, such as the kidney.
2. **Calcitonin** is produced by parafollicular cells (C cells) of the thyroid gland. It eliminates the ruffled border of osteoclasts and **inhibits bone matrix resorption**, preventing the release of calcium.
3. **Pituitary growth hormone (somatotropin)** is produced in the pars distalis of the pituitary gland. It stimulates overall growth, especially that of epiphyseal plates, and influences bone development via insulinlike growth factors (somatomedins), especially stimulating growth of the epiphyseal plates. Children deficient in this hormone exhibit dwarfism, whereas adults with an excess of somatotropin in their growing years display **pituitary gigantism** and **acromegaly**.

CLINICAL CONSIDERATIONS

Osteoporosis is a disease characterized by **low bone mass (low bone mineral density)** and structural deterioration of bone tissue, making the

bone fragile and susceptible to fracture. Osteoporosis is associated with an abnormal ratio of mineral to matrix.

1. It results from increased bone resorption, decreased bone formation, or both.
2. Estrogen activates bone formation by osteoblasts, and in its absence an imbalance causes osteoclastic activity to render bones fragile and susceptible to fracture.
 - a. Osteoporosis is most common in postmenopausal women because of diminished estrogen secretion and in immobile patients because of lack of physical stress on the bone.
 - b. Estrogen therapy was employed for decades to minimize the onset of osteoporosis. Recently, it was determined that estrogen replacement therapy increases the risk of heart disease, stroke, breast cancer, and blood clots. Now, instead of estrogen, a recent new group of drugs, the bisphosphonates, has been developed that reduce the incidence of osteoporosis.
 - c. Preventive measures include a balanced diet rich in calcium and vitamin D and weight-bearing exercise.

Acromegaly

Acromegaly results from an **excess of pituitary growth hormone** in adults. It is characterized by **very thick bones** in the extremities and in portions of the facial skeleton.

III. JOINTS

A. Synarthroses are **immovable joints** composed of connective tissue, cartilage, or bone. These joints unite the first rib to the sternum and connect the skull bones to each other.

B. Diarthroses (synovial joints) permit **maximum movement** and generally unite long bones. These joints are surrounded by a two-layered **capsule**, enclosing and sealing the articular cavity. The articular cavity contains **synovial fluid**, a colorless, viscous fluid that is rich in hyaluronic acid and proteins.

1. The **external (fibrous) capsular layer** is a tough, fibrous layer of dense connective tissue.
2. The **internal (synovial) capsular layer** is also called the **synovial membrane**. It is lined by a layer of squamous to cuboidal epithelial cells on its internal surface. Two cell types are displayed in electron micrographs of this epithelium.
 - a. **Type A cells** are intensely phagocytic and have a well-developed Golgi complex, many lysosomes, and sparse RER.
 - b. **Type B cells** resemble fibroblasts and have a well-developed RER; these cells probably secrete synovial fluid.

Review Test

Directions: Each of the numbered items or incomplete statements in this section is followed by answers or by completions of the statement. Select the ONE lettered answer or completion that is BEST in each case.

1. Which of the following statements characterizes osteoclasts?
 - (A) They are enucleated cells.
 - (B) They produce collagen.
 - (C) They secrete osteoid.
 - (D) They are derived from osteoprogenitor cells.
 - (E) They occupy Howship's lacunae.
2. Which one of the following statements is correct concerning the periosteum?
 - (A) It is devoid of a blood supply.
 - (B) It produces osteoclasts.
 - (C) It is responsible for interstitial bone growth.
 - (D) Its inner layer contains osteoprogenitor cells.
 - (E) Its outer layer is devoid of fibers.
3. Which one of the following statements is characteristic of osteocytes?
 - (A) They communicate via gap junctions between their processes.
 - (B) They contain large amounts of RER.
 - (C) They are immature bone cells.
 - (D) They are housed as isogenous groups in lacunae.
 - (E) They give rise to osteoclasts.
4. Which one of the following statements concerning hyaline cartilage is correct?
 - (A) It is vascular.
 - (B) It contains type IV collagen.
 - (C) It undergoes appositional growth only.
 - (D) It is located at the articular ends of long bones.
 - (E) Its chondrocytes are aligned in rows.
5. A 7-year-old boy is seen by his pediatrician because the child broke his humerus as he tripped and fell while walking. The pediatrician asked about the child's diet and learned that he might have a dietary deficiency. Which of the following may be lacking in his diet?
 - (A) Potassium
 - (B) Calcium
 - (C) Iron
 - (D) Carbohydrates
 - (E) Protein
6. A 22-year-old woman is seen for the first time by her new physician, who notes that she has very thick bones in her extremities and face. The physician suspects acromegaly, caused by which of the following?
 - (A) Hypervitaminosis A
 - (B) Excess growth hormone
 - (C) Hypovitaminosis A
 - (D) Hypervitaminosis D
 - (E) Hypovitaminosis D
7. Which of the following statements is characteristic of bone?
 - (A) Bone matrix contains primarily type II collagen.
 - (B) About 65% of the dry weight of bone is organic.
 - (C) Haversian canals are interconnected via Volkmann canals.
 - (D) Bone growth occurs via interstitial growth only.
 - (E) Bone growth occurs via appositional growth only.

8. Which one of the following inhibits histogenesis of cartilage?
- (A) Thyroxine
 - (B) Hypervitaminosis A
 - (C) Hypovitaminosis D
 - (D) Hydrocortisone
 - (E) Hypovitaminosis C
9. Which one of the following stimulates cartilage histogenesis?
- (A) Thyroxine
 - (B) Hypervitaminosis A
 - (C) Hypovitaminosis D
 - (D) Hydrocortisone
 - (E) Hypovitaminosis C
10. Which one of the following accelerates epiphyseal ossification?
- (A) Thyroxine
 - (B) Hypervitaminosis A
 - (C) Absence of vitamin D
 - (D) Hydrocortisone
 - (E) Hypovitaminosis C
11. Which one of the following makes epiphyseal cartilage matrix fail to calcify?
- (A) Thyroxine
 - (B) Hypervitaminosis A
 - (C) Hypovitaminosis D
 - (D) Hydrocortisone
 - (E) Hypovitaminosis C
12. A 25-year-old patient, anemic for several years, complains of failing eyesight and hearing loss. During a physical examination, it is determined that the patient has lost function of some of the cranial nerves. The diagnosis could be which one of the following?
- (A) Osteoporosis
 - (B) Osteomalacia
 - (C) Rickets
 - (D) Acromegaly
 - (E) Osteopetrosis

Answers and Explanations

1. **E.** Osteoclasts are multinucleated cells that produce proteolytic enzymes and occupy Howship's lacunae. They are not derived from osteoprogenitor cells but from monocyte precursors (see Chapter 7 II C 4).
2. **D.** The inner layer of the periosteum possesses osteoprogenitor cells, whereas the outer layer of the periosteum is fibrous. The periosteum functions to distribute blood vessels to the bone; thus, appositional bone growth takes place here (see Chapter 7 II B 2).
3. **A.** Osteocytes communicate with each other via gap junctions on narrow cytoplasmic processes that extend through canaliculi. They are mature bone cells that occupy individual lacunae as mature resting bone cells (see Chapter 7 II C 3).
4. **D.** Hyaline cartilage is avascular, contains type II collagen, and grows both interstitially and appositionally. It is located at the articulating ends of long bones (see Chapter 7 I A).
5. **B.** Because calcium must be maintained at a constant level in the blood and the tissues, a diet deficient in calcium leads to calcium loss from the bones. As a result, the bones become fragile (see Chapter 7 II I Clinical Considerations).
6. **B.** Excessive growth hormone causes acromegaly. Excessive vitamin D causes bone resorption. Both an excess and a deficiency of vitamin A result in short stature (see Chapter 7 II J Clinical Considerations).
7. **C.** Haversian canals run longitudinally, parallel to the long axis of bone. They are connected to one another by Volkmann canals that run perpendicular (or obliquely) to them (see Chapter 7 II E 1).
8. **D.** Hydrocortisone inhibits cartilage growth and matrix formation (see Chapter 7 I A 2).
9. **A.** Thyroxine, testosterone, and somatotropin stimulate cartilage growth and matrix formation (see Chapter 7 I A 2).
10. **B.** Hypervitaminosis A accelerates ossification of epiphyseal plates, whereas hypovitaminosis A reduces the width of the epiphyseal plates (see Chapter 7 II I).
11. **C.** In the absence of vitamin D, epiphyseal chondrocytes continue to proliferate, but their matrix does not calcify, which leads to rickets (see Chapter 7 II I Clinical Considerations).
12. **E.** Osteopetrosis is a genetic defect involving the osteoclasts. Persons with this defect possess osteoclasts without ruffled borders, which prohibit them from resorbing bone. Therefore, bone forms but is not resorbed. This leads to increased bone density, anemia, blindness, deafness, and cranial nerve involvement because the nerves are impinged upon as they exit the cranium via their foramina (see Chapter 7 II B Clinical Considerations).

I. OVERVIEW—MUSCLE

- A. Muscle is classified into two types: **striated** and **smooth**, and striated muscle has two subdivisions: **skeletal** and **cardiac muscles**.
- B. Muscle cells possess **contractile filaments** whose major components are **actin** and **myosin**.
- C. Contraction may be **voluntary** (skeletal muscles) or **involuntary** (cardiac and smooth muscles).

II. STRUCTURE OF SKELETAL MUSCLE

- A. **Connective tissue investments** convey neural and vascular elements to muscle cells and provide a vehicle that harnesses the forces of muscle contraction.
 - 1. **Epimysium** surrounds an entire muscle and forms **aponeuroses**, which connect skeletal muscle to muscle, and **tendons**, which connect skeletal muscle to bone.
 - 2. **Perimysium** surrounds **fascicles** (small bundles) of muscle cells.
 - 3. **Endomysium** surrounds individual muscle cells and is composed of **reticular fibers** and an **external lamina**.
- B. **Types of skeletal muscle cells**
 - 1. Types of skeletal muscle cells (also known as **muscle fibers**) include **red** (slow contraction but do not fatigue easily), **white** (fast contraction but fatigue easily), and **intermediate**. All three types may be present in a given muscle.
 - 2. These three types differ from each other in their content of **myoglobin** (a protein that is similar to hemoglobin in that it binds O₂), **number of mitochondria**, **concentration of various enzymes**, and **rate of contraction** (Table 8.1).
 - 3. A change in **innervation** can change a fiber's type. If a red fiber is denervated and its innervation replaced with that of a white fiber, the red fiber will change its characteristics and will become a white fiber.
- C. **Skeletal muscle cells** (Figures 8.1 and 8.2) are long, cylindrical, **multinucleated** and are enveloped by an external lamina and reticular fibers. Their cytoplasm is called **sarcoplasm**, and their plasmalemma is called the **sarcolemma** and forms deep tubular invaginations, or **T (transverse) tubules**, which extend into the cells. Skeletal muscle cells possess cylindrical collections of **myofibrils**, 1 to 2 μm in diameter, which extend the entire length of the cell.
 - 1. **Myofibrils** are composed of longitudinally arranged, cylindrical bundles of **thick** and **thin myofilaments** observable by transmission electron microscopy (see Figure 8.1).

table 8.1 Characteristics of Red and White Muscle Fibers

Type	Myoglobin Content	Number of Mitochondria	Enzyme Content	Contraction	Primary Method of Adenosine Triphosphate Generation
Red (slow; type 1)	High	Many	High in oxidative enzymes; low in ATPase	Slow but repetitive; not easily fatigued	Oxidative phosphorylation
Intermediate (type 2A)	Intermediate	Intermediate	Intermediate in oxidative enzymes and ATPase	Fast but not easily fatigued	Oxidative phosphorylation and anaerobic glycolysis
White (fast; type 2B)	Low	Few	Low in oxidative enzymes; high in ATPase and phosphorylases	Fast and easily fatigued	Anaerobic glycolysis

ATPase, adenosine triphosphatase.

- a. Precise alignment of myofibrils results in a characteristic banding pattern visible by light microscopy as alternating dark **A bands** and light **I bands**; the latter are bisected by **Z disks** (see Figure 8.1).
- b. Myofibrils are held in alignment by the intermediate filament **desmin** (and during embryonic development also **vimentin**), assisted by **plectin**, which tethers Z disks of adjacent myofibrils to one another.
- c. Desmin has also been shown to connect the cytoskeleton, nucleus, motor end plates, and mitochondria to the myofibrils, and in this fashion distribute the force of contraction throughout the entire cell, protecting the structural integrity of the muscle fiber.

CLINICAL CONSIDERATIONS

Desmin-related myopathy (DRM) is a rare, inherited disease where a mutation is responsible for the formation of desmin molecules that form desmin aggregates rather than the normal desmin filaments. The absence of filamentous desmin results in disorganized myofilaments and skeletal muscle fibers. The symptoms of the disease begin as progressive weakness in the muscles of the legs, followed by weakness in the trunk and the rest of the body. Because DRM affects cardiac and smooth muscles also, respiratory insufficiency, heart failure, and gastrointestinal functions follow with possibly fatal consequences.

- 2. The **sarcomere** is the regular repeating region between successive Z disks and constitutes the **functional unit of contraction** in skeletal muscle.
 - 3. The **sarcoplasmic reticulum (SR)** is a modified smooth endoplasmic reticulum (SER) that surrounds myofilaments and forms a meshwork around each myofibril.
 - a. The SR forms a pair of dilated **terminal cisternae**, which encircle the myofibrils at the junction of each A and I band.
 - b. It **regulates muscle contraction** by sequestering calcium ions (leading to relaxation) or releasing calcium ions (leading to contraction).
 - 4. **Triads** are specialized complexes consisting of a narrow central T tubule flanked on each side by terminal cisternae of the SR. They are located at the A–I junction in mammalian skeletal muscle cells and **help provide uniform contraction** throughout the muscle cell.
 - 5. **Myofilaments** include **thick** filaments (15 nm in diameter and 1.5 μm long) and **thin** filaments (7 nm in diameter and 1.0 μm long). They lie parallel to the long axis of the myofibril in a precise arrangement that is responsible for the sarcomere banding pattern.
- D. **Satellite cells** (**myoblastlike cells** that probably are left over from embryonic development) lie within the external lamina (basal lamina) of skeletal muscle cells. These **regenerative cells** differentiate, fuse with one another, and form skeletal muscle cells when the need arises.

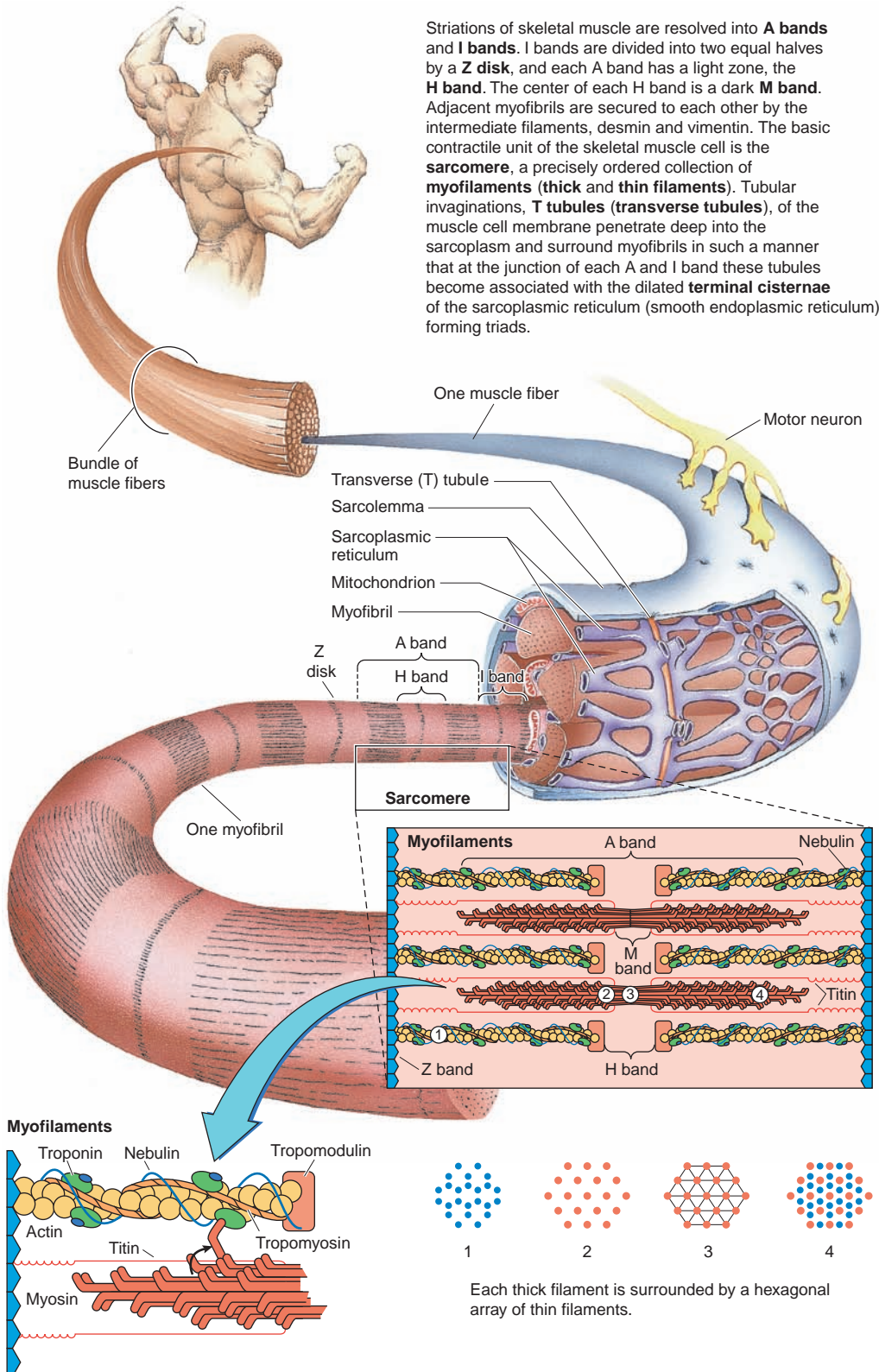

FIGURE 8.1. Diagram of skeletal muscle and its components as observed by light and electron microscopy. (Reprinted with permission from Gartner LP, Hiatt JL: *Color Atlas of Histology*, 5th ed. Baltimore, Lippincott Williams & Wilkins, 2009, p 116.)

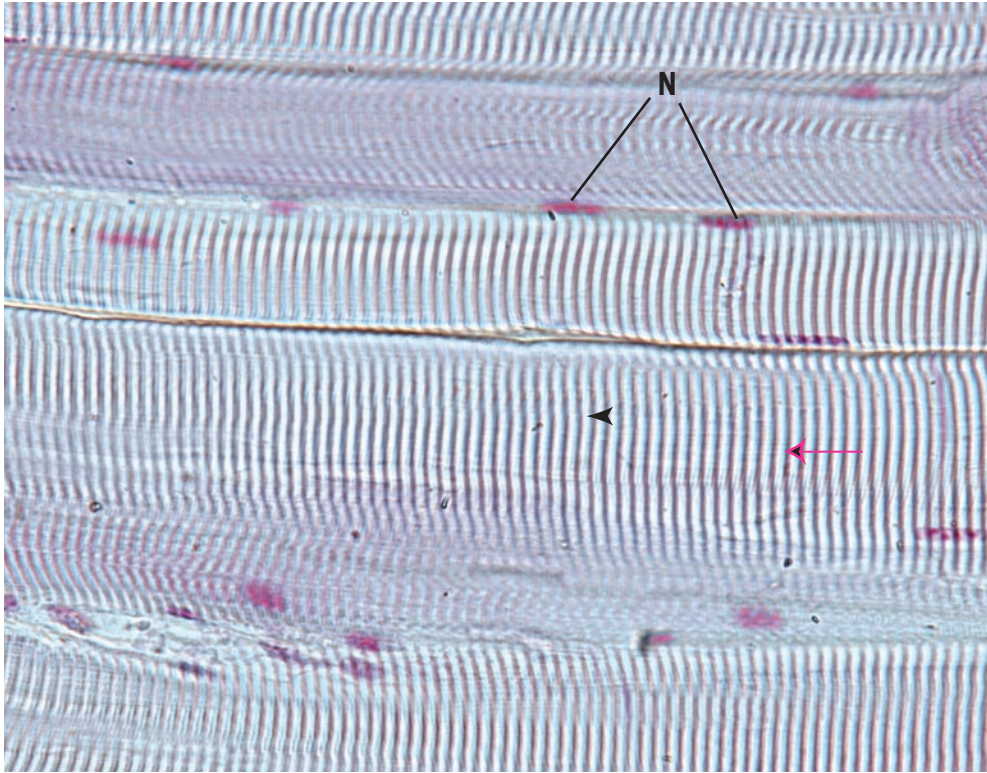

FIGURE 8.2. Light micrograph of a longitudinal section of monkey skeletal muscle fibers. N, nuclei of skeletal muscle cells; arrowhead, I band; red arrow, A band. Plastic section ($\times 540$).

CLINICAL CONSIDERATIONS

In order to ensure that a muscle cell does not become overly long or broad, muscle cells manufacture and release a protein, **myostatin**, a member of the tumor growth factor β superfamily, that restricts the size of individual skeletal muscle cells.

Anabolic steroid use is prevalent among athletes and high school-aged male students. It is estimated that almost 10% of high school-aged male students use anabolic steroids (similar to testosterone) to increase their muscle mass. Approximately 65% of the abusers of anabolic steroids are football and baseball players, weight lifters, and wrestlers. Of the two forms, tablets and injected, the tablets are more insidious because they may cause jaundice and liver damage as well as aspermia, reduction in testis size, and breast induction in males. In females, anabolic steroid use may result in a decrease in breast size, irregular menstrual cycles, and male-pattern baldness. Additional side effects are increased libido, increased acne, and mood swings and aggressive behavior that may become violent. The presence of anabolic steroids is detectable in the body fluids for a half a year after the last dose was taken.

E. Skeletal muscle cross-striations (see Figure 8.1)

- A bands** are anisotropic with polarized light; they usually stain dark. They contain **both thin and thick filaments**, which overlap and interdigitate. Six thin filaments surround each thick filament (see Figures 8.1 and 8.2).
- I bands** are isotropic with polarized light and appear lightly stained in routine histologic preparations. They contain only **thin filaments**.
- H bands** are light regions transecting A bands; they consist of **thick filaments** only.
- M lines** are narrow, dark regions at the center of H bands formed by several cross-connections (**M-bridges**) at the centers of adjacent thick filaments.
- Z disks (lines)** are dense regions bisecting each I band.
 - Z disks contain **α -actinin** and **Cap Z**, two proteins that bind to thin filaments and anchor them to Z disks with the assistance of **nebulin**.

- b. **Desmin**, aided by **plectin**, anchors Z disks to each other. Peripherally located Z disks are anchored to regions of the sarcolemma, known as **costameres**, by **vinculin** and **dystrophin**.

CLINICAL CONSIDERATIONS

Duchenne muscular dystrophy (DMD) is caused by a **sex-linked, recessive** genetic defect that results in the inability to synthesize

dystrophin, an actin-binding protein normally present in small amounts in the sarcolemma. Dystrophin also stabilizes the sarcolemma and acts as a link between the cytoskeleton and the extracellular matrix.

1. This common, serious degenerative disorder occurs in young men and results in death usually before 20 years of age.
2. DMD is characterized by the replacement of degenerating skeletal muscle cells by fatty and fibrous connective tissue, but it may also affect cardiac muscle.

F. Molecular organization of myofilaments

1. **Thin filaments** are composed of F-actin, tropomyosin, troponin, and associated proteins.
 - a. **F-actin** (see Figure 8.1) is a polymer of G-actin monomers arranged in a double helix.
 - (1) Each monomer possesses an **active site** that can interact with myosin.
 - (2) F-actin is present as filaments (with a diameter of 5–7 nm) that exhibit **polarity**, having a plus (+) and a minus (–) end, where the plus end is tethered to **cap Z** of the Z disk and the minus end, capped by **tropomodulin**, is located at the H band and is the growing end of the F-actin.
 - (3) **F-actin** loses and gains back G-actin molecules at both its plus and minus ends, but this turn over rate is very slow, occurring over a period of several days, whereas in other cells this turnover occurs every few minutes.
 - b. **Tropomyosin** molecules are about 40 nm in length. They bind head to tail, forming filaments that are located in the grooves of the F-actin helix.
 - c. **Troponin** is associated with each tropomyosin molecule and is composed of the following:
 - (1) **Troponin T (TnT)**, which forms the tail of the molecule and functions in binding the troponin complex to tropomyosin.
 - (2) **Troponin C (TnC)**, which possesses four binding sites for calcium. It may be related to calmodulin.
 - (3) **Troponin I (TnI)**, which binds to actin, inhibiting interaction of myosin and actin.
 - d. **Nebulin** is a long, inelastic protein. Two nebulin molecules wrap around each thin filament and assist in anchoring it to the Z disk (see Figure 8.1).
 - (1) Each nebulin molecule is embedded in the Z disk by its carboxy terminal but does not span the entire Z disk.
 - (2) The amino terminal of each nebulin molecule ends in the A band, at or near the free end of its thin filament.
 - (3) Nebulin in skeletal muscle is thought to determine the length of its associated thin filament, although in cardiac muscle it extends only one-quarter of the length of the thin filament.
 - e. **Tropomodulin** caps the minus end of each thin filament and prevents the addition of more G-actin molecules to the growing end.
2. **Thick filaments** each contain approximately 250 **myosin II** molecules arranged in an antiparallel fashion and three associated proteins—myomesin, titin, and C protein.
 - a. **Myosin II** (see Figure 8.1) is composed of two identical heavy chains and two pairs of light chains. There are at least 18 different subtypes of myosin, and the one present in skeletal muscle is myosin II. This particular type of myosin molecule resembles a double-headed golf club and will be referred to as “myosin” without its numerical appellation in this textbook.
 - (1) Myosin **heavy chains** consist of a long rodlike “tail” and a globular “head.” The tails of the heavy chains wind around each other in an α -helical configuration.
 - (a) Tails function in the self-assembly of myosin molecules into bipolar thick filaments.

- (b) Actin-binding sites of the heads function in contraction.
- (2) Myosin **light chains** are of two types; one molecule of each type is associated with the globular head of each heavy chain.
- (3) **Digestion of myosin**
 - (a) The enzyme **trypsin** cleaves myosin into **light meromyosin** (part of the tail portion) and **heavy meromyosin** (the two heads and the remainder of the tail) (see Figure 8.1).
 - (b) The enzyme **papain** cleaves the heavy meromyosin, releasing the short tail (**S2 fragment**) and the two globular heads (**S1 fragments**). These S1 fragments have adenosine triphosphatase (ATPase) activity but require interaction with actin to release the noncovalently bound adenosine diphosphate (ADP) and P_i .
- b. **Myomesin** is a protein at the M line that cross-links adjacent thick filaments to one another to maintain their spatial relations.
- c. **C protein** binds to thick filaments in the vicinity of M lines along much of their lengths (between the M line and the end of the thin filament in the vicinity of the A–I junction). This region of the A band is referred to as the **C zone**.
- d. **Titin** is a large linear protein that displays axial periodicity. It forms an elastic lattice that parallels the thick and thin filaments, and two titin filaments anchor each thick filament to the Z disk, thus maintaining their architectural relationships to each other (see Figure 8.1).
 - (1) The amino terminal of the titin molecule spans the entire thickness of the Z disk and binds to α -actinin and Z proteins.
 - (2) Within the Z disk, titin overlaps with other titin molecules from the neighboring sarcomere and probably forms bonds with them or with unidentified linker proteins.
 - (3) The carboxyl terminal of the titin molecule spans the entire M line and overlaps with titin molecules from the other half of the same sarcomere, and binds to the protein **myomesin**.
 - (4) Within the I band, in the vicinity of the Z disk, titin interacts with thin filaments.
 - (5) Within the A band, titin interacts with **C protein**.

III. CONTRACTION OF SKELETAL MUSCLE

The contraction cycle (Figure 8.3) involves the binding, hydrolysis, and release of adenosine triphosphate (ATP).

A. Huxley's sliding-filament model (Table 8.2)

1. During contraction, thick and thin filaments do not shorten but increase their overlap.
2. Thin filaments slide past thick filaments and penetrate more deeply into the A band, which remains constant in length.
3. I bands and H bands shorten as Z disks are drawn closer together.

B. Initiation and regulation of contraction

1. Depolarization, accompanied by the release of Ca^{2+} , triggers the binding of actin and myosin, leading to muscle contraction.
 - a. The **sarcolemma** is depolarized at the myoneural junction.
 - b. **T tubules** convey the wave of depolarization to the myofibrils. **Voltage-sensitive dihydropyridine (DHP) receptors** alter their conformation as a function of membrane depolarization.
 - c. Ca^{2+} is released into the cytosol at the A–I junctions via **Ca^{2+} -release channels (junctional feet, ryanodine receptors)** of the SR terminal cisternae that are opened by activated DHP receptors. As long as the Ca^{2+} level is sufficiently high, the contraction cycle will continue.
2. **Activation of actin by Ca^{2+}**

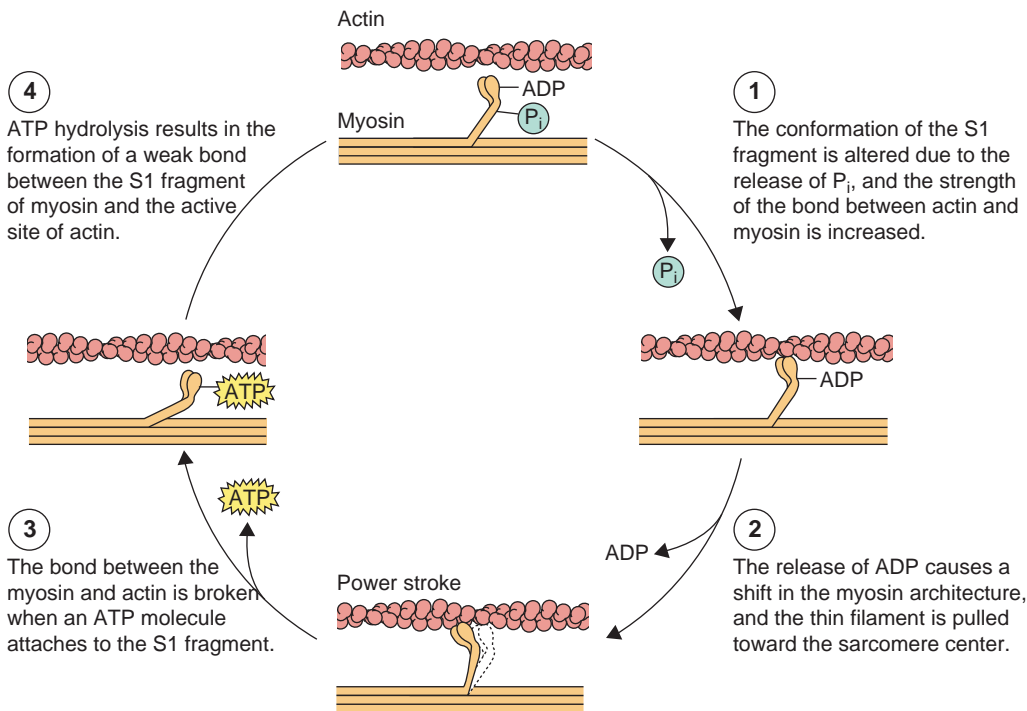

FIGURE 8.3. Contraction cycle in skeletal muscle cells. This sequence of steps is repeated many times, leading to extensive overlay of thick and thin filaments, which shortens the sarcomere and consequently the entire skeletal muscle fiber. ADP, adenosine diphosphate; ATP, adenosine triphosphate. (Adapted with permission from Alberts B, Bray D, Lewis J, et al.: *Molecular Biology of the Cell*, 3rd ed. New York, Garland Publishing, 1994, p 852.)

- a. In the **resting state**, the myosin-binding sites on thin (actin) filaments are partially covered by tropomyosin. Also, TnI is bound to actin and hinders myosin–actin interaction.
 - b. Ca^{2+} binding by TnC results in a **conformational change** that breaks the TnI–actin bond; tropomyosin shifts its position slightly and uncovers the myosin-binding sites (**active state**).
- C. Relaxation** occurs when Ca^{2+} concentration in the cytosol is reduced enough that TnC loses its bound Ca^{2+} .
- 1. As a result, tropomyosin returns to its resting position, covering actin’s binding sites and restoring the resting state.
 - 2. Relaxation depends on a **Ca^{2+} pump** in the SR, which pumps Ca^{2+} from the cytosol to the inner surface of the SR membrane to be bound by **calsequestrin**.

**CLINICAL
CONSIDERATIONS**

Rigor mortis is a postmortem rigidity appearing as hardening of skeletal muscles caused by the inability of muscle cells to synthesize ATP. As a result, myosin remains bound to actin, and the muscles remain contracted.

table 8.2 Effects of Contraction on Skeletal Muscle Cross-Bands		
Bands	Myofilament Component	Change in Bands During Contraction
I	Thin only	Shorten
H	Thick only	Shorten
A	Thick and thin	No change in length
Z disks	Thin only (attached by α -actinin)	Move closer together

- D.** A **motor unit** consists of a neuron and every muscle cell it innervates. A **muscle** may contract with varying degrees of strength because only some of the muscle cells contract, but an individual muscle cell obeys the “**all or none law**” (i.e., it either contracts or does not contract). All muscle cells of a single motor unit contract in unison, and a large muscle such as the trapezius may have thousands of muscle cells in a motor unit, whereas a muscle such as the superior oblique muscle of the eye may have as few as 10 to 15 muscle cells in a motor unit.

CLINICAL CONSIDERATIONS

Normally, as a muscle contracts the sarcomeres shorten and, consequently, the entire muscle becomes shorter, this type of contraction is referred to as **concentric contraction**, as in picking up a dumbbell and doing curls. Another type of contraction is **isometric contraction**, where the sarcomeres do not shorten; thus, the entire muscle remains the same length, as in squeezing a hard object such as a solid metal ball.

IV. INNERVATION OF SKELETAL MUSCLE

Innervation consists of **motor** nerve endings (myoneural junctions) and two types of **sensory** nerve endings (muscle spindles and Golgi tendon organs). Both types of sensory nerve endings function in **proprioception**.

- A.** The **myoneural junction** (neuromuscular junction) is a **synapse** between a branch of a motor nerve axon and a skeletal muscle cell.

1. Structural components

- a.** The **axon terminal** lacks myelin but has a **Schwann cell** on its nonsynaptic surface.
 - (1) The membrane on the synaptic surface of the axon terminal is called the **presynaptic membrane**.
 - (2) The axon terminal contains mitochondria, **synaptic vesicles** (containing the neurotransmitter **acetylcholine**), and SER elements.
- b.** The **synaptic cleft** is a narrow space between the presynaptic membrane of the axon terminal and the **postsynaptic membrane** (also known as the **motor end plate**) of the muscle cell. The synaptic cleft contains an amorphous external lamina, a basal lamina-like material, derived from the muscle cell.
- c. Muscle cell near the myoneural junction**
 - (1) Sarcolemmal invaginations (of the postsynaptic membrane), called **junctional folds**, are lined by an external lamina and extend inward from the synaptic cleft.
 - (2) **Acetylcholine receptors** are located in the postsynaptic membrane.
 - (3) The sarcoplasm is rich in mitochondria, ribosomes, and rough endoplasmic reticulum (RER).

2. Conduction of a nerve impulse across a myoneural junction

- a.** The presynaptic membrane is depolarized and **voltage-gated Ca^{2+} channels** open, permitting the entry of extracellular Ca^{2+} into the axon terminal.
- b.** The rise in cytosolic Ca^{2+} triggers the synaptic vesicles to release acetylcholine in multimolecular quantities (**quanta**) into the synaptic cleft. A quantum is approximately equivalent to 20,000 acetylcholine molecules.
- c.** The released acetylcholine binds to receptors of the postsynaptic membrane, resulting in **depolarization** of the sarcolemma and generation of an **action potential**.
- d.** The enzyme, **acetylcholinesterase** located in the external lamina lining the junctional folds of the motor end plate degrades acetylcholine, thus ending the depolarizing signal to the muscle cell.
- e.** Acetylcholine is recycled as **choline** and is returned to the axon terminal to be recombined with acetyl coenzyme A (CoA) (from mitochondria) under the influence of the enzyme **choline acetyl transferase** to form acetylcholine, which is then stored in synaptic vesicles.

- f. Membranes of the emptied synaptic vesicles are recycled via **clathrin-coated endocytic vesicles** (see Figure 3.5).

CLINICAL CONSIDERATIONS

Amyotrophic lateral sclerosis (ALS, or Lou Gehrig disease) is marked by degeneration of motor neurons of the spinal cord, resulting in muscle atrophy. Death is usually due to respiratory muscle failure.

Myasthenia gravis is an **autoimmune disease** in which **antibodies block acetylcholine receptors** of myoneural junctions, reducing the number of sites available for initiation of sarcolemma depolarization.

1. Myasthenia gravis is characterized by gradual weakening of skeletal muscles, especially the most active ones (e.g., muscles of the eyes, tongue, face, and extremities). Death may result from respiratory compromise and pulmonary infections.
2. Clinical signs include thymic hyperplasia (thymoma) and the presence of circulating antibodies to acetylcholine receptors.

Botulism is a form of **food poisoning** caused by ingestion of *Clostridium botulinum* toxin, which inhibits acetylcholine release at myoneural junctions. Botulism is marked by muscle paralysis, vomiting, nausea, and visual disorders and is fatal if untreated.

- B. The **muscle spindle (neuromuscular spindle)** is an elongated, fusiform sensory organ within skeletal muscle that functions primarily as a **stretch receptor**.

1. Structure

- a. It is bounded by a connective tissue capsule enclosing the fluid-filled **periaxial space** and 8 to 10 modified skeletal muscle fibers (**intrafusal fibers**).
- b. Normal skeletal muscle fibers (**extrafusal fibers**) surround it.
- c. It is anchored via the capsule to the perimysium and endomysium of the extrafusal fibers.

2. Function

- a. **Stretching of a muscle** also stretches the muscle spindle and thus stimulates the afferent nerve endings to send impulses to the central nervous system. The response is to both the **rate (phasic response)** and **duration (tonic response)** of stretching.
- b. **Depolarization of γ -efferent neurons** also stimulates the intrafusal nerve endings; the rate and duration of the stimulation are monitored in the same way as stretching.
- c. **Muscle overstimulation** results from stretching at too great a frequency or for too long a time. Overstimulation causes stimulation of **α -efferent neurons** to the muscle, initiating contraction and thus counteracting the stretching.

- C. The **Golgi tendon organ**, located in tendons, counteracts the effects of muscle spindles.

1. **Structure.** It is composed of encapsulated **collagen fibers** that are surrounded by terminal branches of **type Ib sensory nerves**.
2. It is stimulated when the muscle contracts too strenuously, increasing tension on the tendon. Impulses from type Ib neurons **inhibit** α -efferent (motor) neurons to the muscle, preventing further contraction.

V. CARDIAC MUSCLE

- A. **General features—cardiac muscle cells** (Table 8.3). Cardiac muscle cells have the following features:

1. **Contract spontaneously and display a rhythmic beat**, which is modified by hormonal and neural (sympathetic and parasympathetic) stimuli.
2. May branch at their ends to form connections with adjacent cells.

table 8.3 Comparison of Skeletal, Cardiac, and Smooth Muscle

Property	Skeletal Muscle	Cardiac Muscle	Smooth Muscle
Shape and size of cells	Long, cylindrical	Blunt-ended, branched	Short, spindle shaped
Number and location of nucleus	Many, peripheral	One or two, central	One, central
Striations	Yes	Yes	No
T tubules and sarcoplasmic reticulum	Has triads at A-I junctions	Has dyads at Z disks	Has caveolae (but no T tubules) and some smooth endoplasmic reticulum
Gap junctions	No	Yes (in intercalated disks)	Yes (in sarcolemma); known as the nexus
Sarcomere	Yes	Yes	No
Regeneration	Restricted	None	Extensive
Voluntary contraction	Yes	No	No
Distinctive characteristics	Peripheral nuclei	Intercalated disks	Lack of striations

3. Contain one centrally located nucleus, or occasionally two nuclei.
4. Contain **glycogen granules**, especially at either pole of the nucleus, and the sarcoplasm is rich in **myoglobin**.
5. Possess thick and thin filaments arranged in **poorly defined myofibrils**.
6. Exhibit a cross-banding pattern identical to that in skeletal muscle.
7. **Do not regenerate**; injuries to cardiac muscle are repaired by the formation of fibrous connective (scar) tissue by fibroblasts (but note Clinical considerations, below).

B. Structural components of cardiac muscle cells differ from those of skeletal muscle as follows:

1. **T tubules** are larger than those in skeletal muscle and are lined by external lamina. They invaginate from the sarcolemma at Z disks, not at A-I junctions as in skeletal muscle.
2. **SR** is poorly defined and contributes to the formation of **dyads**, each of which consists of one T tubule and one profile of SR. SR is also present in the vicinity of Z disks as small, basketlike saccules known as **corbular sarcoplasmic reticulum**, a region rich in **Ca²⁺-release channels (junctional feet)** and, therefore, analogous to the SR terminal cisternae.
3. **Calcium ions**
 - a. During relaxation, Ca²⁺ **leaks** into the sarcoplasm at a slow rate, resulting in automatic rhythm. Ca²⁺ also enters cardiac muscle cells from the extracellular environment via voltage-gated Ca²⁺ channels of T tubules and sarcolemma.
 - b. In response to calcium entering through the voltage-gated Ca²⁺ channels, Ca²⁺ is released from the SR and corbular sarcoplasmic reticulum (both via **ryanodine receptors**) to cause contraction of cardiac muscle.
 - c. The force of cardiac muscle contraction is directly dependent on the availability of Ca²⁺ in the sarcoplasm. During basal cardiac contraction, only 50% of the available calcium-binding sites of TnC are occupied.
4. **Mitochondria** are more abundant than in skeletal muscle; they lie parallel to the I bands and often are adjacent to lipids.
5. **Atrial granules** are present in the atrial cardiac muscle cells and contain the precursor of **atrial natriuretic peptide**, which acts to *decrease* resorption of sodium and water in the kidneys, reducing body fluid volume and blood pressure.
6. **Intercalated disks** (Figures 8.4 and 8.5) are complex steplike junctions forming end-to-end attachments between adjacent cardiac muscle cells.
 - a. The **transverse portion of intercalated disks** runs across muscle fibers at right angles and possesses three specializations: **fasciae adherentes** (analogous to zonula adherentes) to which actin filaments attach, **desmosomes** (macula adherentes), and **gap junctions** (see Chapter 5 II).

FIGURE 8.4. An intercalated disk's two regions, the transverse and lateral portions. (Adapted with permission from Junqueira LC, Carneiro J, Kelley RO: *Basic Histology*, 8th ed. Norwalk, CT, Appleton & Lange, 1995, p 197.)



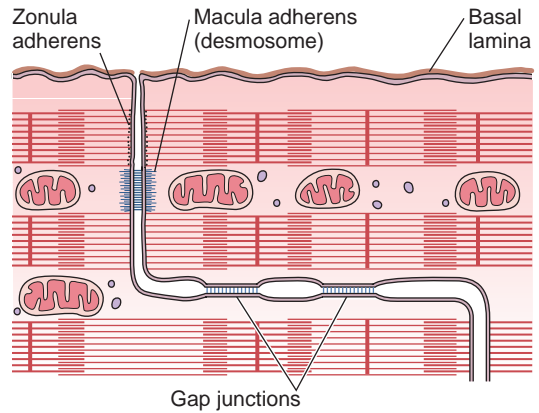

- b. The **lateral portion of intercalated disks** has desmosomes and numerous large gap junctions, which facilitate **ionic coupling** between cells and aid in coordinating contraction; thus, cardiac muscle behaves as a **functional syncytium**.
- 7. Their thin filaments are secured to the Z disk by α -actinin as well as by **nebulette**, a nebulinlike molecule that extends only as far as the proximal 25% of the length of the thin filament.

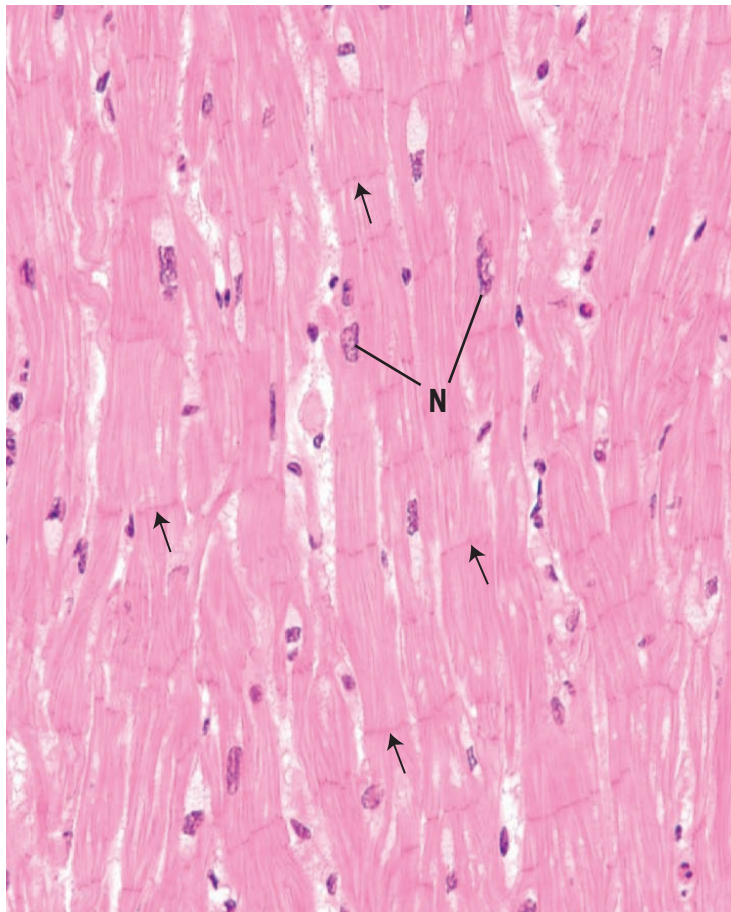

FIGURE 8.5. Light micrograph of a longitudinal section of monkey cardiac muscle fibers. N, nuclei of cardiac muscle cells; arrows, intercalated disks. Plastic section, $\times 270$.

8. **Connective tissue elements** support a rich capillary bed that supplies sufficient nutrients and oxygen to maintain the high metabolic rate of cardiac muscle. At least 90% of the energy production of cardiac muscle cells is generated by aerobic respiration.
9. **Purkinje fibers** are **modified** cardiac muscle cells located in the **bundle of His**. They are specialized for **conduction** and contain a few peripheral myofibrils.
 - a. These large, pale cells are rich in glycogen and mitochondria.
 - b. They form gap junctions, fasciae adherentes, and desmosomes with cardiac muscle cells (but not through typical intercalated disks).

CLINICAL CONSIDERATIONS

Although it was mentioned above that no new cardiac muscle cells can be generated in the adult human, recent studies performed on tissue sources procured from the Karolinska Institute in Sweden and from the UK Human Tissue Bank in Great Britain, based on the ^{14}C levels in the DNA of heart muscles of individuals who were born before the nuclear bomb testing began, showed otherwise. It appears that approximately 1% of heart muscle fibers of 20-year-old individuals and almost 50% of the cardiac muscle cells of 50-year-old individuals were formed after these individuals were born.

Myocardial infarct is an irreversible necrosis of cardiac muscle cells due to prolonged ischemia. It may result in death if the cardiac muscle damage is extensive.

VI. SMOOTH MUSCLE

A. Structure—smooth muscle cells (see Table 8.3; Figures 8.6 and 8.7). Smooth muscle cells are **nonstriated, fusiform** cells that range in length from 20 μm in small blood vessels to 500 μm in the uterus of pregnant women. They contain a single nucleus and actively divide and **regenerate**. They are surrounded by an external lamina and a reticular fiber network and may be arranged in layers, small bundles, or helices (in arteries).

1. Nucleus

- a. The centrally located nucleus may not be visible in each cell in cross-sections of smooth muscle because some nuclei lie outside the plane of section.
- b. The nucleus in longitudinal sections of contracted smooth muscle has a **corkscrew shape** and is **deeply indented**.

2. Cytoplasmic organelles

- a. **Mitochondria, RER, and the Golgi complex** are concentrated near the nucleus and are involved in synthesis of type III collagen, elastin, glycosaminoglycans, external lamina, and growth factors.



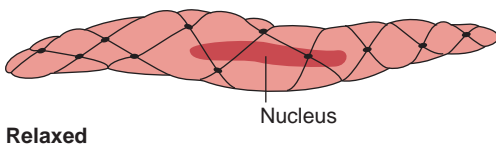

Relaxed



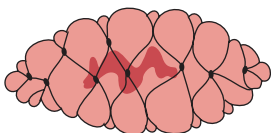

Contracted

FIGURE 8.6. Relaxed and contracted smooth muscle cells: cytoplasmic and peripheral densities. The nucleus of the smooth muscle cell assumes a corkscrew shape. (Adapted with permission from Gartner LP, Hiatt JL: *Color Textbook of Histology*. Philadelphia, Saunders, 1997, p 151.)

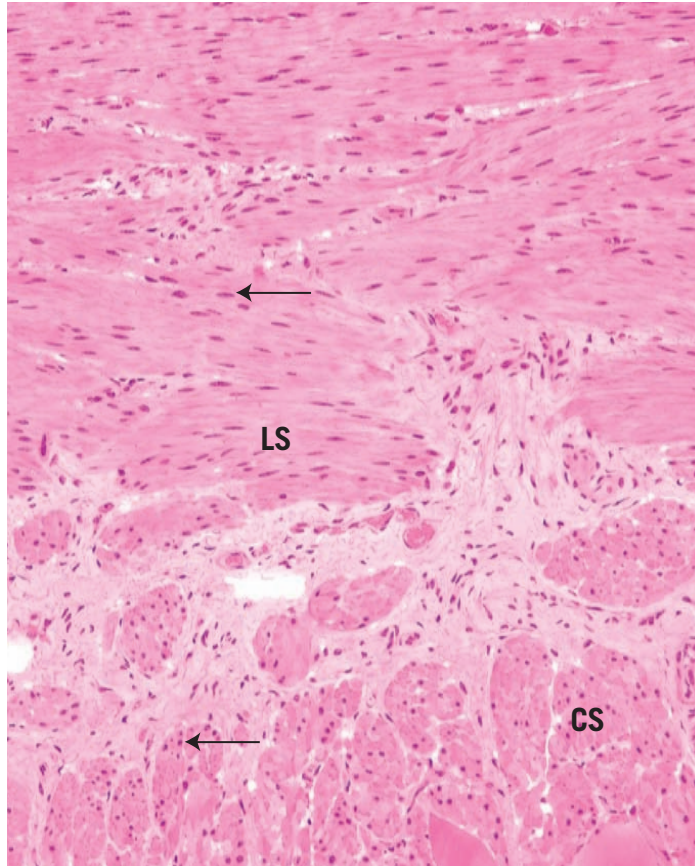

FIGURE 8.7. Light micrograph of a longitudinal section and cross-sections of smooth muscle cells from the monkey duodenum. LS, longitudinal section of smooth muscle fibers; CS, cross-section of smooth muscle fibers; arrows, nuclei of smooth muscle cells. Plastic section ($\times 270$).

- b. **Sarcolemmal vesicles (caveolae)**, present along the periphery of smooth muscle cells, may function in the uptake and release of Ca^{2+} .
- c. **SER** is sparse and may be associated with caveolae.

3. Filaments in smooth muscle

- a. **Contractile filaments (actin and myosin)** are **not** organized into myofibrils. They are attached to peripheral and cytoplasmic densities and aligned obliquely to the longitudinal axis of smooth muscle cells.

- (1) **Thick filaments** (composed of **myosin II**) are each surrounded by as many as 15 thin filaments. In contrast to striated muscle, the heads of the myosin molecules all point in the same direction.

- (2) **Thin filaments** are composed of **actin**, **caldesmon**, **tropomyosin**, and **calponin**. Caldesmon functions similarly to TnT and TnI.

- b. Intermediate filaments are attached to cytoplasmic densities and include **vimentin** and **desmin** in **vascular** smooth muscle cells and **desmin** only in **nonvascular** smooth muscle cells.

- 4. **Cytoplasmic densities** are believed to be **analogous to Z disks**, contain α -actinin, and function as **filament attachment sites**.

- 5. **Gap junctions** between smooth muscle cells facilitate the spread of excitation. These gap junctions are collectively called a **nexus**.

B. Contraction of smooth muscle occurs more slowly and lasts longer than contraction of skeletal muscle because the rate of ATP hydrolysis is slower. Contraction of smooth muscle is regulated by a different mechanism from that of skeletal muscle contraction.

- 1. The **contraction cycle** is stimulated by a transient increase in cytosolic Ca^{2+} .

- a. Ca^{2+} binds to **calmodulin**, altering its conformation.
- b. The Ca^{2+} –calmodulin complex activates the enzyme myosin light-chain kinase, which catalyzes phosphorylation of one of the light chains of myosin.
- c. In the presence of Ca^{2+} , the inhibitory effect of the caldesmon–tropomyosin complex on the actin–myosin interaction is eliminated (caldesmon masks the active site of G-actin). Another inhibitor of contraction is calponin, which, when phosphorylated, loses its inhibitory capability.
- d. The globular head of phosphorylated myosin interacts with actin and stimulates myosin ATPase, resulting in contraction. As long as myosin is in its phosphorylated form, the contraction cycle continues.
- e. Dephosphorylation of myosin disturbs the myosin–actin interaction and leads to relaxation.

2. Initiation of contraction

- a. In **vascular smooth muscle**, contraction is usually triggered by a **nerve impulse**, with little spread of the impulse from cell to cell.
- b. In **visceral smooth muscle**, it is triggered by stretching of the muscle itself (**myogenic**); the signal spreads from cell to cell.
- c. In the **uterus** during labor, it is triggered by **oxytocin**.
- d. In smooth muscle elsewhere in the body, it is triggered by **epinephrine**.

C. Innervation of smooth muscle is by **sympathetic** (noradrenergic) nerves and **parasympathetic** (cholinergic) nerves of the autonomic nervous system, which act in an antagonistic fashion to stimulate or depress activity of the muscle.

VII. CONTRACTILE NONMUSCLE CELLS

A. Myoepithelial cells

- 1. In certain glands, these cells share basal laminae of secretory and duct cells.
- 2. They arise from **ectoderm** and can **contract** to express secretory material from glandular epithelium into ducts and out of the gland.
- 3. Although generally similar in morphology to smooth muscle cells, they have a **basketlike shape** and several radiating **processes**.
- 4. They are attached to the underlying basal lamina via hemidesmosomes.
- 5. They contain **actin**, **myosin**, and intermediate filaments, as well as cytoplasmic and peripheral densities to which these filaments attach.
- 6. Contraction is similar to that of smooth muscle and occurs via a **calmodulin-mediated process**. In lactating **mammary glands**, they contract in response to **oxytocin**. In **lacrimal glands**, they contract in response to **acetylcholine**.

B. Myofibroblasts

- 1. Although they resemble fibroblasts, they possess higher amounts of **actin** and **myosin** and are capable of **contraction**.
- 2. They may contract during wound healing to decrease the size of the defect (**wound contraction**).

Review Test

Directions: Each of the numbered items or incomplete statements in this section is followed by answers or by completions of the statement. Select the ONE lettered answer or completion that is BEST in each case.

1. Which of the following is true for mammalian skeletal muscle?
 - (A) T tubules are located at the Z disk.
 - (B) T tubules are absent.
 - (C) Troponin is absent.
 - (D) It possesses triads.
 - (E) It possesses caveolae.
2. Which of the following is true for cardiac muscle?
 - (A) T tubules are located at the Z disk.
 - (B) T tubules have a smaller diameter than those of skeletal muscle.
 - (C) Troponin is absent.
 - (D) It possesses triads.
 - (E) Oxytocin triggers contraction.
3. Which of the following is true for smooth muscle?
 - (A) T tubules are located at the Z disk.
 - (B) It possesses dyads.
 - (C) Caveolae store and release calcium ions.
 - (D) It possesses triads.
 - (E) T tubules are located at the A-I interface.
4. Contraction in all types of muscle requires calcium ions. Which of the following muscle components can bind or sequester calcium ions?
 - (A) Rough endoplasmic reticulum
 - (B) Tropomyosin
 - (C) Troponin
 - (D) Active sites on actin
 - (E) Titin
5. Each smooth muscle cell
 - (A) has triads associated with its contraction.
 - (B) has dyads associated with its contraction.
 - (C) possesses a single central nucleus.
 - (D) is characterized by the absence of sarcolemmal vesicles.
 - (E) contains troponin.
6. Thick filaments are anchored to Z disks by
 - (A) C protein.
 - (B) nebulin.
 - (C) titin.
 - (D) myomesin.
 - (E) α -actinin.
7. The endomysium is a connective tissue investment that surrounds
 - (A) individual muscle fibers.
 - (B) muscle fascicles.
 - (C) individual myofibrils.
 - (D) an entire muscle.
 - (E) small bundles of muscle cells.
8. Which of the following statements concerning triads in mammalian skeletal muscle is true?
 - (A) They are located in the Z disk.
 - (B) They consist of two terminal cisternae of the SR separated by a T tubule.
 - (C) They can be observed with the light microscope.
 - (D) They are characterized by a T tubule that sequesters calcium ions.
 - (E) They consist of two T tubules separated by a central terminal cisterna.

9. Which one of the following statements concerning cardiac muscle cells is true?

- (A) They are spindle shaped.
- (B) They require an external stimulus to undergo contraction.
- (C) They are multinuclear cells.
- (D) They are joined together end to end by intercalated disks.
- (E) They possess numerous caveolae.

10. A 19-year-old male patient and his mother arrive in the emergency department, both with nausea, vomiting, and visual disorders. The physician taking their history notes that they both had canned green beans that tasted funny. Which of the following possibilities should the physician consider?

- (A) Duchenne muscular dystrophy
- (B) Amyotrophic lateral sclerosis
- (C) Botulism
- (D) Myasthenia gravis
- (E) Myocardial infarct

Answers and Explanations

1. **D.** The T tubules of skeletal muscle cells are positioned so that they form triads with the terminal cisternae of the SR at the interface of the A and I bands (see Chapter 8 II C).
2. **A.** The T tubules of cardiac muscle cells are wider than those of skeletal muscle cells and are lined by external lamina (a basal lamina-like material). In contrast to skeletal muscle, the T tubules are located at the Z disk, where they often form dyads, not triads (see Chapter 8 V B 6).
3. **C.** Smooth muscle cells do not have T tubules. Contraction may be initiated by stretching, neural impulses, the intercellular passage of small molecules via gap junctions, or the action of hormones such as oxytocin. Contraction is not dependent on troponin, which is absent from the thin filament of smooth muscle. Instead, Ca^{2+} controlled by sarcolemmal vesicles known as caveolae is released into the cytosol, where it binds with calmodulin. The calcium-calmodulin complex activates myosin light-chain kinase, which participates in the contraction process (see Chapter 8 VI A 2).
4. **C.** Binding of Ca^{2+} to the TnC subunit of troponin leads to the uncovering of myosin-binding sites on actin (thin filaments) (see Chapter 8 II F 1 c).
5. **C.** Smooth muscle cells contain one centrally located nucleus (see Chapter 8 VI A 1).
6. **C.** Titin forms an elastic lattice that anchors thick filaments to Z disks (see Chapter 8 II F 2 c).
7. **A.** The endomysium is a thin connective tissue layer composed of reticular fibers and an external lamina that invests individual muscle fibers (cells). The epimysium surrounds the entire muscle, and the perimysium surrounds bundles (fascicles) of muscle fibers (see Chapter 8 II A 3).
8. **B.** A triad in skeletal muscle is composed of three components, a T tubule and two terminal cisternae of the SR that flank it. The SR, not the T tubules, sequesters Ca^{2+} (see Chapter 8 II C 4).
9. **D.** Cardiac muscle cells are joined together end to end by a unique junctional specialization called the intercalated disk (see Chapter 8 V B 6).
10. **C.** Botulism is the only possible consideration, especially since they both had canned food. Duchenne muscular dystrophy is most common in young men but very rare in older women. It would be highly unlikely that both mother and son would show symptoms of amyotrophic lateral sclerosis or myasthenia gravis or have myocardial infarct at the same time (see Chapter 8 II E Clinical Considerations).

I. OVERVIEW—NERVOUS SYSTEM

The nervous system can be organized by anatomical or functional divisions.

- A. Nervous system is divided **anatomically** into the **central nervous system** (CNS), which includes the brain and spinal cord, and the **peripheral nervous system** (PNS), which includes the nerves outside the CNS and their associated ganglia.
- B. Nervous system is divided **functionally** into a **sensory** component, which transmits electrical impulses (signals) to the CNS, and a **motor** component, which transmits impulses from the CNS to various structures of the body. The motor component is further divided into the **somatic** and **autonomic** systems.
- C. Nervous tissue contains two types of cells: **nerve cells (neurons)**, which conduct electrical impulses, and **glial (neuroglial) cells**, which support, nurture, and protect the neurons.

II. HISTOGENESIS OF THE NERVOUS SYSTEM (Figure 9.1)

- A. The **neuroepithelium** thickens and differentiates to form the neural plate.
- B. The **neural plate** invaginates and thickens to form the **neural groove**.
- C. The **neural tube**, a cylindrical structure that results from fusion of the edges of the neural groove, enlarges at its cranial end to form the **brain**. The remaining portion gives rise to the **spinal cord**.
- D. **Neural crest cells** stream off the edges of the neural groove before formation of the neural tube. These cells migrate throughout the body and give rise to the following structures:
 - 1. Sensory neurons of cranial and spinal sensory ganglia
 - 2. Most sensory neurons and Schwann cells of the PNS
 - 3. Enteric and autonomic ganglia and their postganglionic neurons and associated glia
 - 4. Most of the mesenchymal (ectomesenchymal) cells of the head and anterior portion of the neck
 - 5. Melanocytes of the skin and oral mucosa
 - 6. Odontoblasts (cells responsible for the production of dentin)
 - 7. Cells of the arachnoid and pia mater (rostral to the mesencephalon)
 - 8. Chromaffin cells of the adrenal medulla

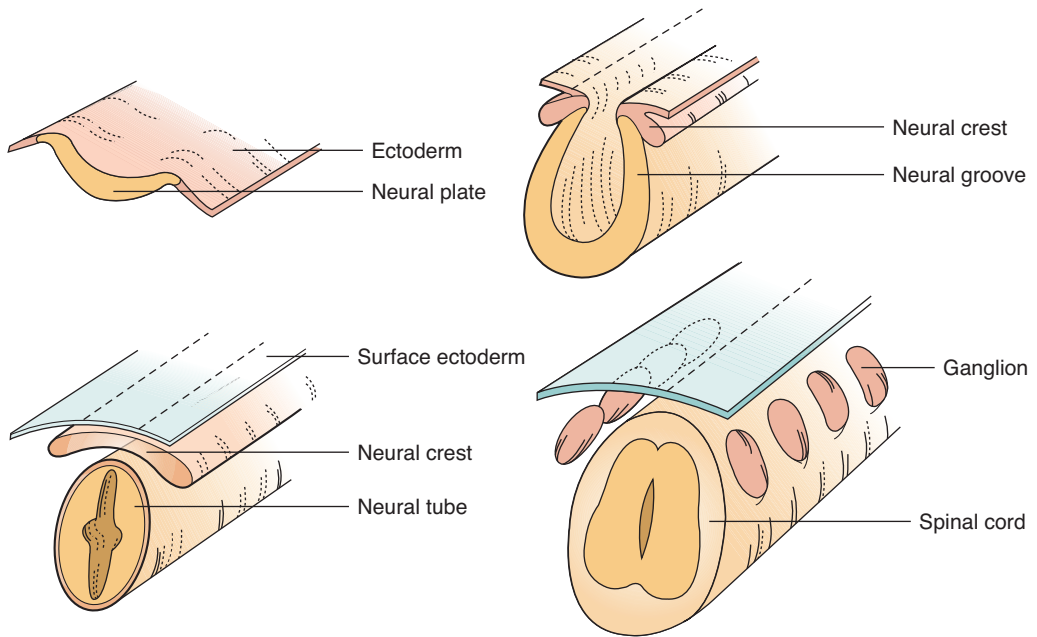

FIGURE 9.1. Early histogenesis of the nervous system. Notice how the neural crest forms and then fragments to migrate to its destinations.

CLINICAL CONSIDERATIONS

A. Abnormal histogenesis of the CNS results in congenital malformations.

B. Congenital malformations

- 1. Spina bifida** is a defective closure of the spinal column. In severe cases, the spinal cord and meninges may protrude through the unfused areas. Very severe cases may be associated with defective development of the viscera of the thorax and abdomen.
- 2. Anencephaly** is failure of the developmental anterior neuropore to close. This produces a poorly formed brain without a cranial vault. It is usually not compatible with life.
- 3. Hirschsprung disease (congenital megacolon)** is the result of abnormal organogenesis in which neural crest cells fail to migrate into the wall of the gut. The disease is characterized by the **absence of Auerbach plexus**, a part of the parasympathetic system innervating the distal segment of the colon. This loss of motor function leads to dilation of the colon.
- 4. Neuroglial tumors** constitute 50% of intracranial tumors. CNS tumors are rarely associated with neurons; they are mostly derived from neuroglial cells (e.g., astrocytes, oligodendrocytes, and ependymocytes). These tumors range in severity from slowly growing **benign oligodendrogliomas** to rapidly growing fatal **malignant astrocytomas**.
- 5.** Brains of patients with AIDS and HIV-1 possess large populations of **microglial cells**. Although these microglia do not attack neurons, they produce cytokines that are toxic to neurons.

III. CELLS OF NERVOUS SYSTEM

A. Neurons consist of a **cell body** and its processes, which usually include multiple **dendrites** and a single **axon**. Neurons comprise the smallest and largest cells of the body, ranging from 5 to 150 μm in diameter.

1. Morphologic classification of neurons (Figure 9.2)

- a. Unipolar neurons** possess a single process but are rare in vertebrates (see section III A 1 d).

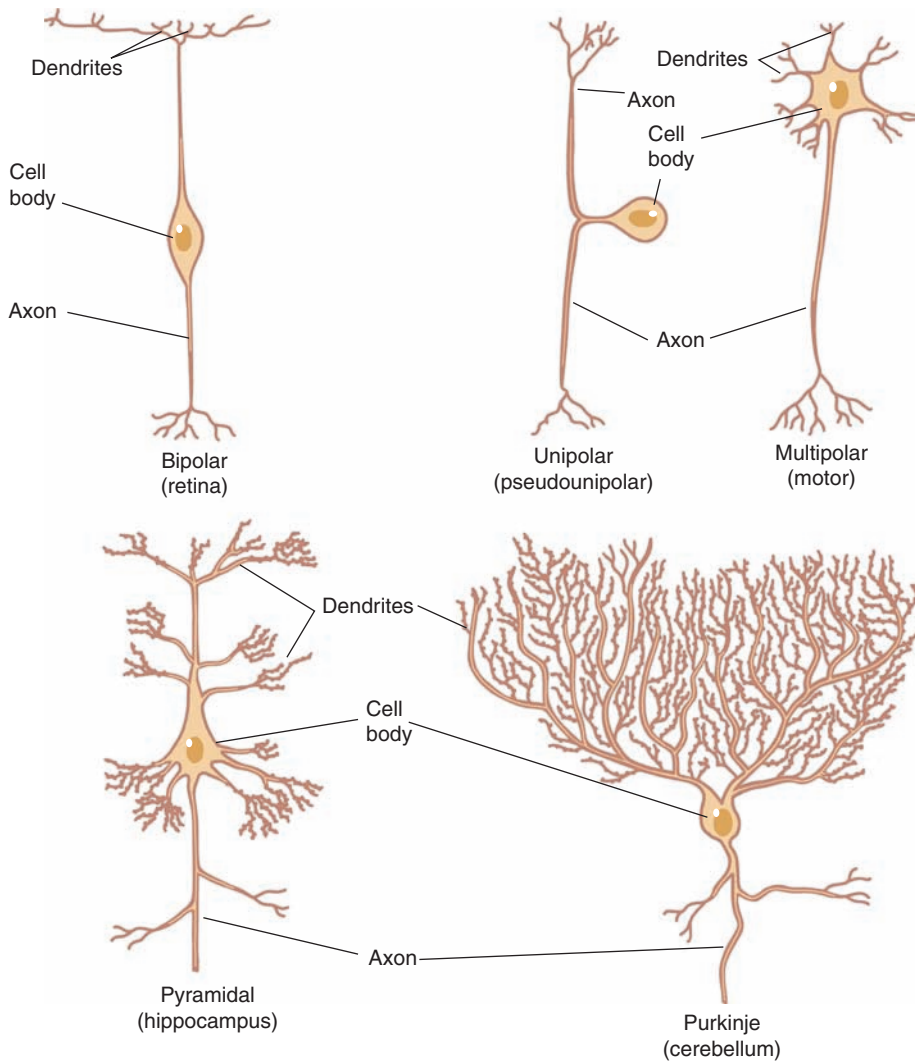

FIGURE 9.2. Various types of neurons. (Reprinted with permission from Gartner LP, Hiatt JL: *Color Textbook of Histology*, 2nd ed. Philadelphia, Saunders, 2001, p 187.)

- b. Bipolar neurons** possess a single axon and a single dendrite. These neurons are present in some sense organs (e.g., the vestibular–cochlear mechanism).
 - c. Multipolar neurons** possess a single axon and more than one dendrite. These neurons are the **most common type** of neuron in vertebrates.
 - d. Pseudounipolar neurons** possess a single process that extends from the cell body and subsequently branches into an axon and dendrite. They are present in spinal and cranial ganglia.
 - (1) These neurons originate embryologically as bipolar cells whose axon and dendrite later fuse into a single process functionally categorized as an axon.
 - (2) They are frequently referred to as unipolar neurons.
- 2. Functional classification of neurons**
- a. Sensory neurons** receive stimuli from the internal and external environments. They conduct impulses **to the CNS** for processing and analysis.
 - b. Interneurons** connect other neurons in a chain or sequence. They commonly connect sensory and motor neurons; they also regulate signals transmitted to neurons.
 - c. Motor neurons** conduct impulses **from the CNS** to other neurons, muscles, and glands.

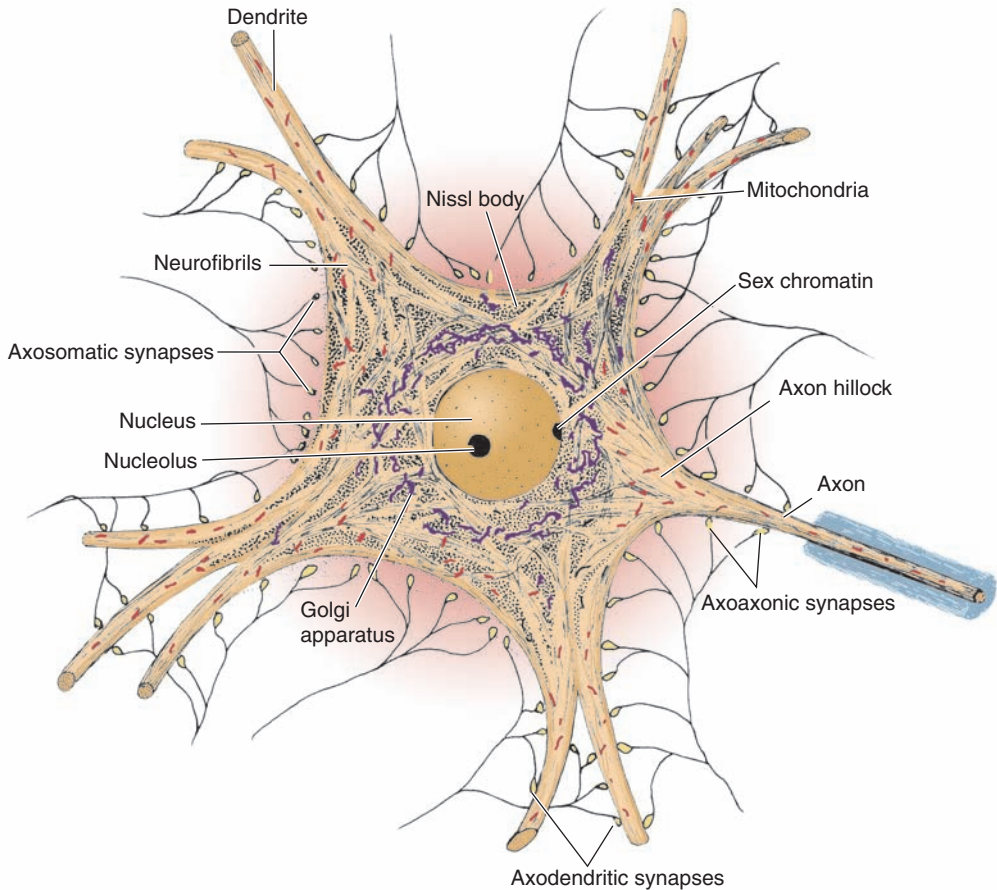

FIGURE 9.3. A typical neuron with its constituents and synapses. (Reprinted with permission from Kiernan JA: *Barr's The Human Nervous System: An Anatomical Viewpoint*, 8th ed. Baltimore, Lippincott Williams & Wilkins, 2005, p 19.)

3. Neuron structure (Figure 9.3)

a. Neuronal cell body (soma, perikaryon) is the region of a neuron containing the nucleus, various cytoplasmic organelles and inclusions, and cytoskeletal components.

(1) The **nucleus** is large, spherical, and pale staining and is **centrally located** in the soma of most neurons. It contains abundant euchromatin and a large nucleolus (owl-eye nucleus).

(2) Cytoplasmic organelles and inclusions

(a) **Nissl bodies** are composed of polysomes and rough endoplasmic reticulum (RER). They appear as clumps under light microscopy and are most abundant in large motor neurons.

(b) The **Golgi complex** is near the nucleus, and **mitochondria** are scattered throughout the cytoplasm.

(c) **Melanin-containing granules** are present in some neurons in the CNS and in the dorsal root and sympathetic ganglia.

(d) **Lipofuscin-containing granules** are present in some neurons and increase in number with age.

(e) **Lipid droplets** occasionally are present.

(3) Cytoskeletal components (Figure 9.4)

(a) **Neurofilaments** (10 nm in diameter) are abundant and run throughout the soma cytoplasm. They are intermediate filaments composed of three intertwining polypeptide chains.

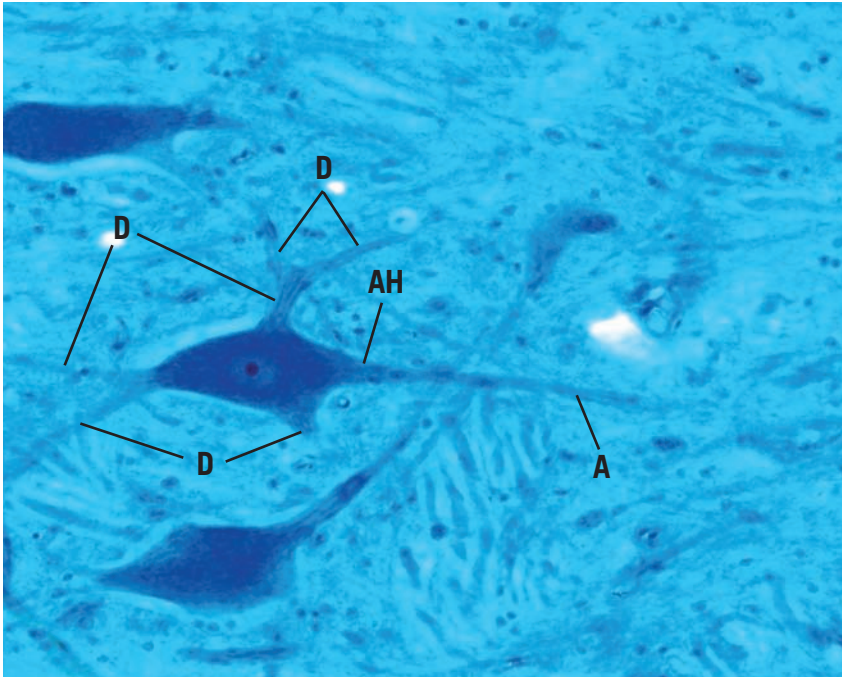

FIGURE 9.4. Light micrograph of the spinal cord in cross-section ($\times 540$). Observe the multipolar neurons in the ventral horn of the spinal cord. D, dendrites; AH, axon hillock; A, axon.

(b) **Microtubules** (24 nm in diameter) are also present in the soma cytoplasm.

(c) **Microfilaments (actin filaments)** 6 nm in diameter) are associated with the plasma membrane.

b. Dendrites receive stimuli (signals) from sensory cells, axons, or other neurons and convert these signals into small electrical impulses (action potentials) that are **transmitted toward** the soma.

- (1) Dendrites possess **arborized terminals** (except in bipolar neurons), which permit a neuron to receive stimuli simultaneously from many other neurons.
- (2) The dendrite cytoplasm is similar to that of the soma except that it lacks a Golgi complex.
- (3) Organelles are reduced in number or absent near the terminals except for mitochondria, which are abundant.
- (4) Spines on the surface of dendrites increase the area available for synapse formation with other neurons. These diminish with age and poor nutrition and exhibit altered configurations in individuals with trisomy 21 or trisomy 13.

c. Axons conduct impulses **away from** the soma to the axon terminals without any diminution in their strength.

- (1) The diameter and length of axons in different types of neurons vary. Some axons are as long as 100 cm.
- (2) Axons originate from the **axon hillock**, a specialized region of the soma that lacks RER, ribosomes, Golgi cisternae, and Nissl bodies but contains many microtubules and neurofilaments; abundance of the latter may regulate neuron diameter. Further, it permits passage of mitochondria and vesicles into the axon.
- (3) Axons may have **collaterals**, branching at right angles from the main trunk.
- (4) Axon cytoplasm (**axoplasm**) lacks a Golgi complex but contains smooth endoplasmic reticulum (SER), RER, and elongated mitochondria.
- (5) A plasma membrane surrounding the axon is called the **axolemma**.
- (6) Axons terminate in many small branches (**axon terminals**) from which impulses are passed to another neuron or other types of cells.

CLINICAL CONSIDERATIONS

Alzheimer disease is the most common cause of dementia. Currently, about 5 million persons in the United States have been diagnosed with Alzheimer disease. It is regarded as a disease of aging because about 5% of the US population between 65 and 74 years of age have Alzheimer disease, whereas nearly half of the population older than 85 years of age have the disease. It starts with memory loss and confusion, loss of finding words, loss of abstract thinking, disorientation, depression, followed by irritability and mood swings with aggression. Finally, there is withdrawal and decline of senses and the loss of bodily functions. It appears that a combination of genetics, lifestyle, and the environment all play a role in triggering the onset. The disease is characterized by the loss of neurons and synapses mainly within the cerebral cortex followed by atrophy of the individual cerebral lobes. Patients with Alzheimer disease develop β -amyloid plaques and neurofibrillary tangles that render the neurons nonfunctional.

B. Neuroglial cells are located only in the CNS (Schwann cells are the PNS equivalent).

1. General characteristics. Neuroglial cells comprise several cell types and outnumber neurons by approximately 10 to 1. These cells are embedded in a web of tissue composed of modified ectodermal elements; the entire supporting structure is termed the **neuroglia**. They function to **support and protect neurons**, but they do not conduct impulses or form synapses with other cells. Neuroglial cells possess the capacity to undergo cell division. Neuroglia are revealed in histologic sections of the CNS only with special gold and silver stains.

2. Types of neuroglial cells (Figure 9.5)

a. Astrocytes

(1) Astrocytes are the largest of the neuroglial cells. They have many processes, some of which possess expanded pedicles (**vascular feet**) that surround blood vessels, whereas others exhibit processes that contact the pia mater.

(2) Function

(a) Astrocytes scavenge ions and debris from neuron metabolism and supply energy for metabolism.

(b) Along with other components of the neuroglia, astroglia form a protective **sealed barrier** between the pia mater and the nervous tissue of the brain and the spinal cord.

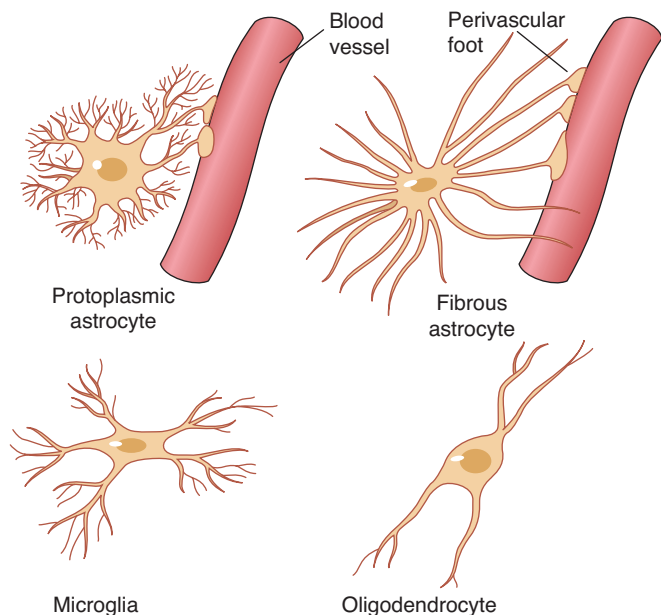

FIGURE 9.5. Various types of neuroglial cells. (Adapted with permission from Gartner LP, Hiatt JL: *Color Textbook of Histology*, 2nd ed. Philadelphia, Saunders, 2001, p 192.)

- (c) They provide **structural support** for nervous tissue.
- (d) They proliferate to form **scar tissue** after injury to the CNS.
- (3) Types of astrocytes
 - (a) **Protoplasmic astrocytes** reside mostly in gray matter and have branched processes that envelop blood vessels, neurons, and synaptic areas. They contain some intermediate filaments composed of **glial fibrillar acidic protein** (GFAP). These astrocytes help establish the **blood–brain barrier** and may contribute to its maintenance.
 - (b) **Fibrous astrocytes** reside mostly in **white matter** and have long, slender processes with few branches. They contain many intermediate filaments composed of GFAP.
- b. **Oligodendrocytes**
 - (1) Oligodendrocytes are neuroglial cells that live **symbiotically** with neurons (i.e., each cell type is affected by the metabolic activities of the other). They are necessary for the survival of neurons in the CNS.
 - (2) They are located in both **gray matter** and **white matter**.
 - (3) They possess a small, round, condensed nucleus and only a few short processes.
 - (4) Their electron-dense cytoplasm contains ribosomes, numerous microtubules, many mitochondria, RER, and a large Golgi complex.
 - (5) Oligodendrocytes produce **myelin**, a lipoprotein material organized into a sheath that insulates and protects axons in the CNS. Each oligodendrocyte produces myelin for several axons.
- c. **Schwann cells**
 - (1) Schwann cells are flat cells with only a few mitochondria and a small Golgi region.
 - (2) Although Schwann cells are derived from neural crest cells, they are still considered neuroglial cells.
 - (3) These cells perform the same function in the PNS as oligodendrocytes in the CNS: they protect and insulate neurons. Schwann cells form either unmyelinated or myelinated coverings over neurons. However, a single Schwann cell can only insulate a single axon, whereas a single oligodendrocyte may insulate several axons. A myelin sheath consists of several Schwann cell plasmalemmae wrapped around a **single axon** (see section V).
- d. **Microglia** are small, **phagocytic** neuroglial cells that are derived from the mononuclear phagocytic cell population in the bone marrow. They have a condensed, elongated nucleus and many short, branching processes. Activated microglial cells become antigen-presenting cells and secrete cytokines.
- e. **Ependymal cells**, derived from the neuroepithelium, are the **epithelial cells** that line the neural tube and ventricles of the brain. In certain regions of the brain, they possess **cilia**, which aid in moving the cerebrospinal fluid (CSF). Modified ependymal cells contribute to the formation of the **choroid plexus**.

IV. SYNAPSES

Synapses are sites of **functional apposition** where signals are transmitted from one neuron to another or from a neuron to another type of cell (e.g., muscle cell).

A. Classification. Synapses are classified according to the site of synaptic contact and the method of signal transmission (Figure 9.3).

1. Site of synaptic contact

- a. **Axodendritic synapses** are located between an axon and a dendrite.
- b. **Axosomatic synapses** are located between an axon and a soma. The CNS primarily contains axodendritic and axosomatic synapses.
- c. **Axoaxonic synapses** are located between axons.
- d. **Dendrodendritic synapses** are located between dendrites.

2. Method of signal transmission

a. Chemical synapses

- (1) These synapses involve the release of a chemical substance (**neurotransmitter** or **neuromodulator**) by the presynaptic cell, which acts on the postsynaptic cell to generate an action potential.
- (2) Chemical synapses are the most common neuron–neuron synapse and the only neuron–muscle synapse.
- (3) Signal transmission across these synapses is **delayed** by about 0.5 ms, the time required for secretion and diffusion of neurotransmitter from the presynaptic membrane of the first cell into the synaptic cleft and then to the postsynaptic membrane of the receiving cell.
- (4) Neurotransmitters do not effect the change, they only activate a response in the receiving cell.

CLINICAL CONSIDERATIONS

Parkinson disease

Parkinson disease is a progressive degenerative disease characterized by tremors, muscular rigidity, difficulty in initiating movements, slow voluntary shuffling movement, and masklike facial expression. The cause is the loss of dopaminergic neurons from the substantia nigra of the brain. Although the cause of the loss of these cells is unclear, it is known that certain industrial toxins, such as those to which manganese miners are exposed, and the poisonous MPTP (methyl-phenyl-tetrahydropyridine), a substance present in illegally manufactured heroin, cause Parkinson disease. Treatment modalities include administering levodopa, which gives some relief, although the cells continue to die. Transplanting fetal adrenal gland tissue has provided only transient relief. Advances in stem cell research may be applied one day to curing this deadly disease.

Huntington chorea

Huntington chorea is a fatal hereditary disease that becomes evident during the third and fourth decades of life, first presenting as painful joints and progressing to uncontrolled flicking of joints, motor disfunction, dementia, and death. The cause is thought to be the loss of neurons that produce the neurotransmitter γ -aminobutyric acid (GABA). The symptoms of dementia are thought to be related to the loss of the cells secreting acetylcholine.

b. Electrical synapses

- (1) These synapses involve movement of ions from one neuron to another via **gap junctions**, which transmit the action potential of the presynaptic cell directly to the postsynaptic cell.
- (2) Electrical synapses are much less numerous than chemical synapses.
- (3) Signal transmission across these synapses is **nearly instantaneous**.

B. Synaptic morphology

1. **Axon terminals** may vary morphologically depending on the site of synaptic contact.

a. **Boutons terminaux** are bulbous expansions that occur singly at the end of axon terminals.

b. **Boutons en passage** are swellings along the axon terminal; synapses may occur at each swelling.

2. The **presynaptic membrane** is the thickened axolemma of the neuron that is transmitting the impulse. It contains **voltage-gated Ca^{2+}** channels, which regulate the entry of calcium ions into the axon terminal. Synaptic vesicles fuse with and become incorporated into the presynaptic membrane before releasing their neurotransmitter substances.
3. The **postsynaptic membrane** is the thickened plasma membrane of the neuron or other target cell that is receiving the impulse.
4. The **synaptic cleft** is the narrow space (20–30 nm wide) between the presynaptic and postsynaptic membranes. Neurotransmitters diffuse across the synaptic cleft.

table 9.1 Common Neurotransmitters		
Neurotransmitter	Location	Function
Acetylcholine	Myoneural junctions; all parasympathetic synapses; preganglionic sympathetic synapses	Activates skeletal muscle, autonomic nerves, brain functions
Norepinephrine	Postganglionic sympathetic synapses	Increases cardiac output
Glutamate	CNS; presynaptic sensory and cortex	Most common excitatory neurotransmitter of CNS
γ -Aminobutyric acid	CNS	Most common inhibitory neurotransmitter of CNS
Dopamine	CNS	Inhibitory and excitatory, depending on receptor
Glycine	Brainstem and spinal cord	Inhibitory
Serotonin	CNS	Pain inhibitor; mood control; sleep
Aspartate	CNS	Excitatory
Enkephalins	CNS	Analgesic; pain suppression
Endorphins	CNS	Analgesic; pain suppression

CNS, central nervous system.

5. **Synaptic vesicles** are small, membrane-bound structures (40–60 nm in diameter) in the axoplasm of the transmitting neuron. They **discharge neurotransmitters** into the synaptic cleft by exocytosis.

C. **Neurotransmitters** (Table 9.1) are produced, stored, and released by presynaptic neurons. They diffuse across the synaptic cleft and bind to receptors in the postsynaptic membrane, leading to generation of an action potential.

V. NERVE FIBERS

Nerve fibers are individual axons enveloped by a myelin sheath, Schwann cells in the PNS, or oligodendrocytes in the CNS.

A. **Myelin sheath** (Figure 9.6)

1. The myelin sheath is produced by **oligodendrocytes** in the CNS and by **Schwann cells** in the PNS.
2. It consists of several spiral layers of the plasma membrane of an oligodendrocyte or Schwann cell wrapping around the axon.
3. It is not continuous along the length of the axon but is interrupted by gaps called **nodes of Ranvier**.
4. Its thickness is constant along the length of an axon; however, thickness usually increases as axonal diameter increases.
5. The myelin sheath can be extracted by standard histological techniques. Methods using **osmium tetroxide** preserve the myelin sheath and stain it black.
6. Under electron microscopy, the myelin sheath displays the following features:
 - a. **Major dense lines** represent **fusions** between the cytoplasmic surfaces of the plasma membranes of Schwann cells (or oligodendrocytes)
 - b. **Intraperiod lines** represent **close contact**, but not fusion, of the extracellular surfaces of adjacent Schwann cell (or oligodendrocyte) plasma membranes
 - c. **Clefts (incisures) of Schmidt–Lanterman** (observed in both electron and light microscopy) are cone-shaped oblique **discontinuities** of the myelin sheath due to the presence of Schwann cell (or oligodendrocyte) cytoplasm within the myelin

B. **Nodes of Ranvier** are regions along the axon that **lack myelin** and represent discontinuities between adjacent Schwann cells or oligodendrocytes.

1. In the PNS, the axon at the nodes of Ranvier is covered by interdigitated cytoplasmic processes of adjacent Schwann cells that protect the myelin-free surface of the axon. In

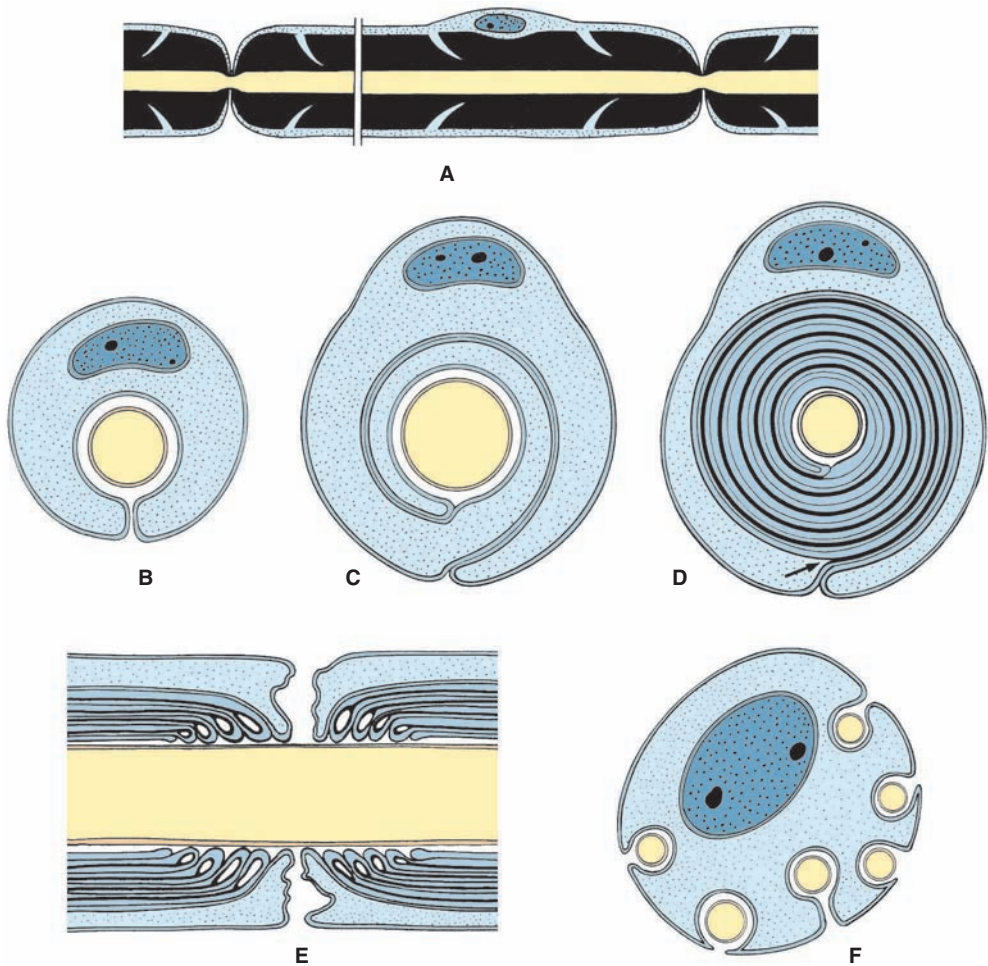

FIGURE 9.6. Myelin sheath formation. (A) Myelin sheath and the Schwann cell as they are seen (ideally) by light microscopy. (B, C, D) Successive stages in the development of the myelin sheath from plasma membrane of the Schwann cell. (E) Ultrastructure of a node of Ranvier, sectioned longitudinally. (F) Relation of the Schwann cell to several unmyelinated axons. (Reprinted with permission from Kiernan JA: *Barr's The Human Nervous System: An Anatomical Viewpoint*, 8th ed. Baltimore, Lippincott Williams & Wilkins, 2005, p 22.)

the CNS, however, the axon is not covered by cytoplasmic processes of oligodendrocytes. Instead, the myelin-free surface of the axon at the node of Ranvier is covered by a foot plate of an astrocyte.

2. The axolemma at the nodes contains **many Na^+** pumps, and in electron micrographs, it displays a characteristic electron density.

C. Internodes are the segments of a nerve fiber **between adjacent nodes of Ranvier**. They vary in length from 0.08 to 1 mm, depending on the size of the Schwann cells or oligodendrocytes associated with the fiber.

CLINICAL CONSIDERATIONS

Multiple sclerosis

Multiple sclerosis (MS) is an immune-mediated disease characterized by chronic and progressive dysfunction of the nervous system due to demyelination of the CNS, especially in the brain, spinal cord, and optic nerves. MS afflicts about 1 in 700 in this country, most

commonly in the 20- to 40-year age group, affecting 2 females to 1 male. There are random episodes of inflammation, edema, and demyelination of axons followed by periods of remission that may last for months to years. Each episode may reduce the vitality of the patient and be sufficient to cause death within months. It is believed that an autoimmune disease such as MS may be the consequence of an attack by an infectious agent. Present treatments include immunosuppression with corticosteroids.

VI. NERVES

Nerves are cordlike bundles of nerve fibers surrounded by connective tissue sheaths (Figure 9.7). They are **visible to the unaided eye** and usually appear **whitish** because of the presence of myelin.

A. Connective tissue investments

1. **Epineurium** is the layer of fibrous dense connective tissue (**fascia**) that forms the external coat of the nerves.
2. **Perineurium** surrounds each bundle of nerve fibers (**fascicle**). Its inner surface consists of layers of flattened cells joined by **tight junctions** (zonulae occludentes) that prohibit passage of most macromolecules. (Figure 9.8)
3. **Endoneurium** is a thin layer of reticular fibers, produced mainly by Schwann cells, that surrounds individual nerve fibers.

CLINICAL CONSIDERATIONS

Meningitis

Meningitis results from an inflammation of the meninges caused by viral or bacterial infection of the CSF. Viral meningitis is not severe, but bacterial meningitis is contagious and dangerous, leading to hearing loss, learning disability, brain damage, and death, sometimes within 24 hours if untreated. In the United States, children 4 years of age or younger have been

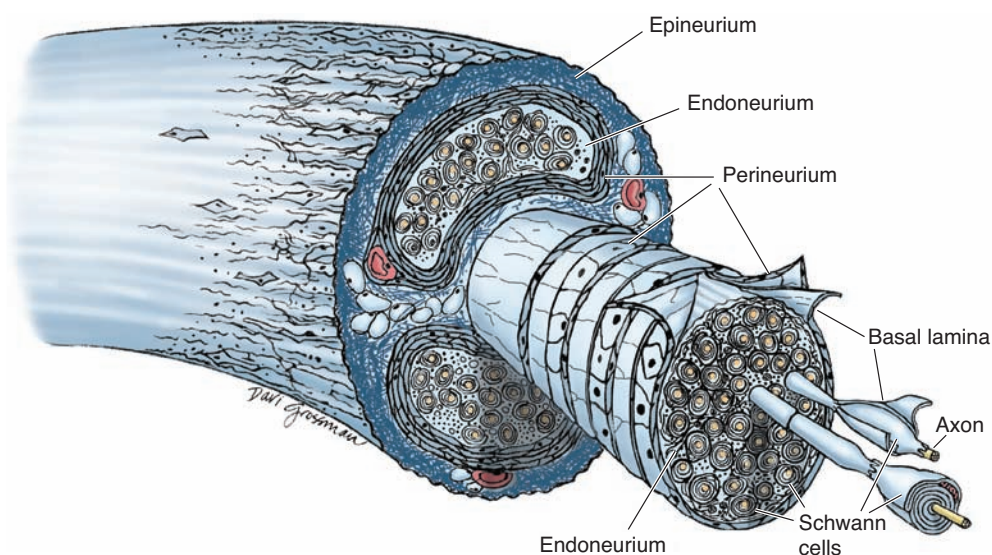

FIGURE 9.7. A peripheral nerve in cross-section showing the various connective tissue sheaths. Each bundle of nerve fibers, or fascicle (one is extended in drawing), is covered by perineurium. (Reprinted with permission from Kelly DE, Wood RL, Enders AC: *Bailey's Textbook of Microscopic Anatomy*, 18th ed. Baltimore, Williams & Wilkins, 1984, p 353.)

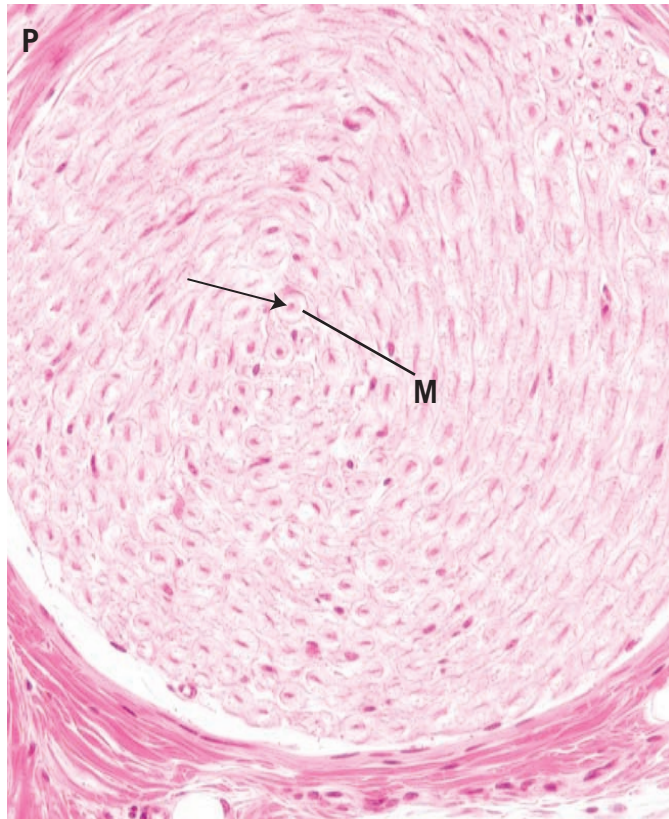

FIGURE 9.8. Light micrograph of peripheral nerve in cross-section ($\times 132$). Note that an axon (tip of arrow) is located in the center of the myelin sheath (M). P, perineurium.

vaccinated for the most prevalent form of the bacterium. Recently, because of so many outbreaks of meningitis on college campuses, several schools have chosen to vaccinate all students and those in close contact with them. Major symptoms include fever, headache, stiff neck, and alteration of consciousness with rapid onset and progression. Spinal tap and culture of CSF to determine the bacterial species is the only diagnosis. This is followed by treatment with a specific antibiotic. Bacterial meningitis can be spread by respiratory and throat secretions (i.e., coughing, sneezing, kissing).

B. Functional classification of nerves

1. **Sensory nerves** contain **afferent** fibers and carry sensory signals only from the internal and external environments to the CNS.
2. **Motor nerves** contain **efferent** fibers and carry signals only from the CNS to effector organs.
3. **Mixed nerves** are the most common type of nerve, containing both afferent and efferent fibers and thus carry both sensory and motor signals.

VII. GANGLIA

Ganglia are encapsulated aggregations of **neuronal cell bodies (soma)** outside the CNS.

A. Autonomic ganglia are **motor** ganglia in which axons of preganglionic neurons synapse on postganglionic neurons.

B. Craniospinal ganglia are **sensory** ganglia associated with most cranial nerves and the dorsal roots of spinal nerves (**dorsal root ganglia**). Unlike autonomic ganglia, craniospinal ganglia **do not possess synapses**. These ganglia contain the cell bodies of sensory neurons, which are **pseudounipolar (unipolar)** and transmit sensory signals from receptors to the CNS.

VIII. HISTOPHYSIOLOGY OF NERVOUS SYSTEM

A. Resting membrane potential

1. The resting membrane potential exists across the plasma membrane of all cells. The resting potential of most neuron plasmalemmae is negative, -70 mV inside the cell compared to outside the cell.
2. It is established and maintained mostly by K^+ leak channels and to a lesser extent by the **Na^+-K^+ pump**, which actively transports three Na^+ ions out of the cell in exchange for two K^+ ions. The resting potential exists when there is no net movement of K^+ (i.e., when outward diffusion of K^+ is just balanced by the external positive charge acting against further diffusion).

B. An action potential is the electrical activity that occurs in a neuron as an impulse is propagated along the axon and is observed as a **movement of negative charges along the outside of an axon**. It is an **all-or-nothing event with a constant amplitude and duration**.

1. Generation of the action potential

- a. An excitatory stimulus on a postsynaptic neuron partially **depolarizes** a portion of the plasma membrane (the potential difference is **less negative**).
- b. Once the membrane potential reaches a critical **threshold**, **voltage-gated Na^+ channels** in the membrane open, permitting Na^+ to enter the cell (Figure 9.9).
- c. The influx of Na^+ leads to **reversal of the resting potential** in the immediate area (i.e., the external side becomes negative).
- d. The Na^+ channels close spontaneously and are inactivated for 1 to 2 ms (**refractory period**).
- e. Opening of **voltage-gated K^+ channels** is also triggered by depolarization. Because these channels remain open longer than the Na^+ channels, exit of K^+ during the refractory period **repolarizes** the membrane to its resting potential.
- f. The ion channels then return to their normal states. The cell is now ready to respond to another stimulus.

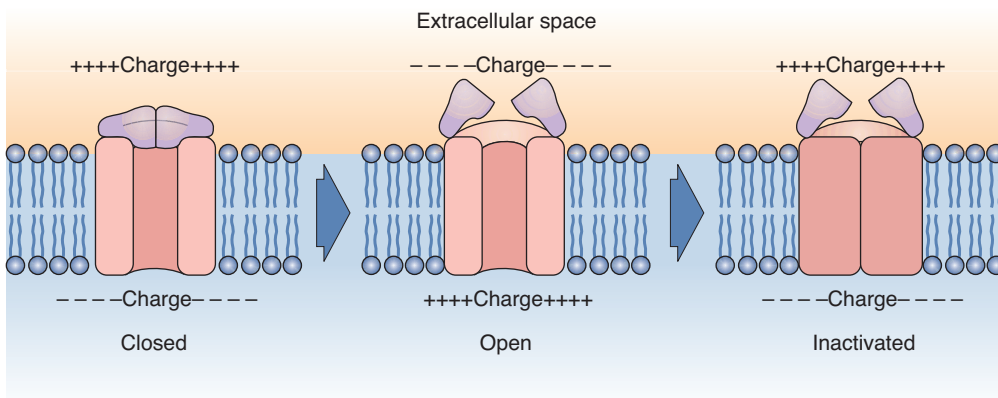

FIGURE 9.9. Model of the voltage-gated Na^+ channel showing the transition between its closed, open, and inactivated states. In the resting state, the channel-blocking segment and gating keep the channel closed to entry of extracellular Na^+ . Depolarization of the membrane causes a conformational change that opens the channel to influx of Na^+ . The channel closes spontaneously and becomes inactive within a millisecond after opening.

2. Propagation of the action potential

- a. Propagation results from longitudinal diffusion of Na^+ (which enters the cell at the initial site of excitation) toward the axon terminals (**orthodromic spread**). The longitudinal diffusion of Na^+ depolarizes the adjacent region of membrane, giving rise to a new action potential at this site.
- b. Propagation does **not** result from diffusion of Na^+ toward the soma (**antidromic spread**), because the Na^+ channels are inactivated in this region.
- c. Action potentials are propagated most rapidly in myelinated fibers, which exhibit **saltatory conduction**. In this type of conduction, the action potential jumps from one node of Ranvier to the next.

C. **Axonal transport** of proteins, organelles, and vesicles occurs at high, intermediate, and low velocities, depending on the nature of the transported materials.

1. **Anterograde transport** carries material away from the soma.
2. **Retrograde transport** carries material toward the soma for reuse, recycling, or degradation. However, some viruses (e.g., herpes simplex and rabies) spread in this fashion. Also, some toxins (e.g., tetanus) move from the periphery to the CNS in this manner.

D. Trophic function of nervous tissue

1. **Denervation** of a muscle or gland leads to its atrophy.
2. **Reinnervation** of a muscle or gland restores its structure and function.

IX. SOMATIC NERVOUS SYSTEM AND AUTONOMIC NERVOUS SYSTEM (ANS)

Somatic and autonomic are functional concepts relating to all the neural elements involved in transmission of impulses from the CNS to the somatic and visceral components of the body, respectively.

A. The **somatic nervous system** contains sensory fibers that bring information to the CNS and the motor fibers that originate in the CNS that innervate voluntary **skeletal muscles**.

B. The **ANS** is generally considered to be purely motor in function as it contains motor fibers that control and regulate **smooth muscle, cardiac muscle, and some glands**. It establishes and maintains **homeostasis** of the body's visceral functions. Anatomically and functionally, the ANS is divided into three parts: the **sympathetic, parasympathetic, and enteric nervous systems**. The sympathetic and parasympathetic nervous systems generally **function antagonistically** in a given organ (i.e., when the sympathetic system stimulates an organ, the parasympathetic inhibits it, and vice versa). The enteric nervous system is confined to the digestive system where it controls the digestive process, however, it is modulated by the sympathetic and parasympathetic nervous systems.

1. Autonomic nerve chains

- a. Cell bodies of preganglionic neurons are located in the CNS and extend their **preganglionic fibers** (axons) to an **autonomic ganglion** located outside of the CNS.
- b. In the ganglion, the preganglionic fibers synapse with postganglionic neurons, which typically are multipolar and surrounded by satellite cells.
- c. **Postganglionic fibers** leave the ganglion and terminate in the **effector organ** (smooth muscle, cardiac muscle, and glands).

2. Sympathetic system (thoracolumbar outflow)

- a. Preganglionic cell bodies of the sympathetic nervous system are located in the thoracic and the first two lumbar segments of the spinal cord.
- b. **Function**. The sympathetic system effects **vasoconstriction**. In general, it functions to prepare the body for flight-or-fight responses by increasing heart rate, respiration,

blood pressure, and blood flow to skeletal muscles; dilating pupils; and decreasing visceral function.

3. Parasympathetic system (craniosacral outflow)

- a. Preganglionic cell bodies of the parasympathetic nervous system are located in certain cranial nerve nuclei within the brain and in some sacral segments of the spinal cord.
- b. **Function.** The parasympathetic system stimulates secretion (**secretomotor** function). In general, it functions to prepare the body for rest-or-digest functions by decreasing heart rate, respiration, and blood pressure; constricting pupils; and increasing visceral function.

X. CNS

A. White matter and gray matter are both present in the CNS.

1. **White matter** contains mostly myelinated nerve fibers but also some unmyelinated fibers and neuroglial cells.
2. **Gray matter** contains neuronal cell bodies, many unmyelinated fibers, some myelinated fibers, and neuroglial cells.
3. **Spinal cord gray matter** appears in the shape of an H in cross-sections of the spinal cord (Figure 9.10).
 - a. A small **central canal**, lined by ependymal cells, is at the center of the crossbar in the H. This canal is a remnant of the embryonic neural tube.
 - b. The dorsal vertical bars of the H (**dorsal horns**) consist of **sensory** fibers extending from the dorsal root ganglia and cell bodies of interneurons.
 - c. The ventral vertical bars of the H (**ventral horns**) consist of cell bodies and fibers of large multipolar motor neurons.
4. **Brain gray matter** is located at the periphery (cortex) of the cerebrum and cerebellum. White matter lies beneath the gray matter in these structures.
 - a. The **Purkinje cell layer** (cerebellar cortex only) consists of flask-shaped Purkinje cells. These cells have a central nucleus, highly branched (arborized) dendrites, and a single myelinated axon. These cells may receive several hundred thousand excitatory and inhibitory impulses to sort and integrate (Figure 9.11).

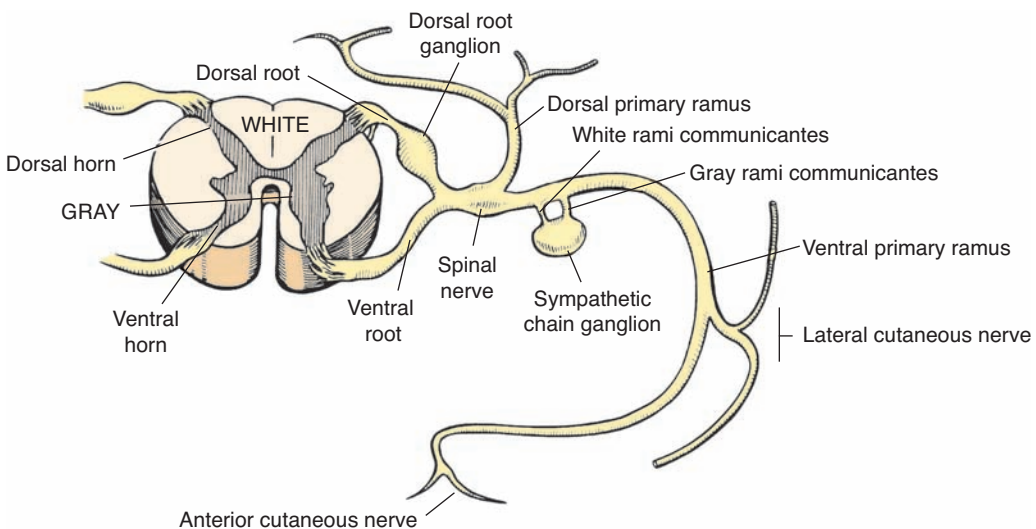

FIGURE 9.10. Typical thoracic spinal cord segment with spinal nerve. (Reprinted with permission from Hiatt JL, Gartner LP: *Textbook of Head and Neck Anatomy*, 4th ed. Baltimore, Lippincott Williams & Wilkins, 2010, p 25.)

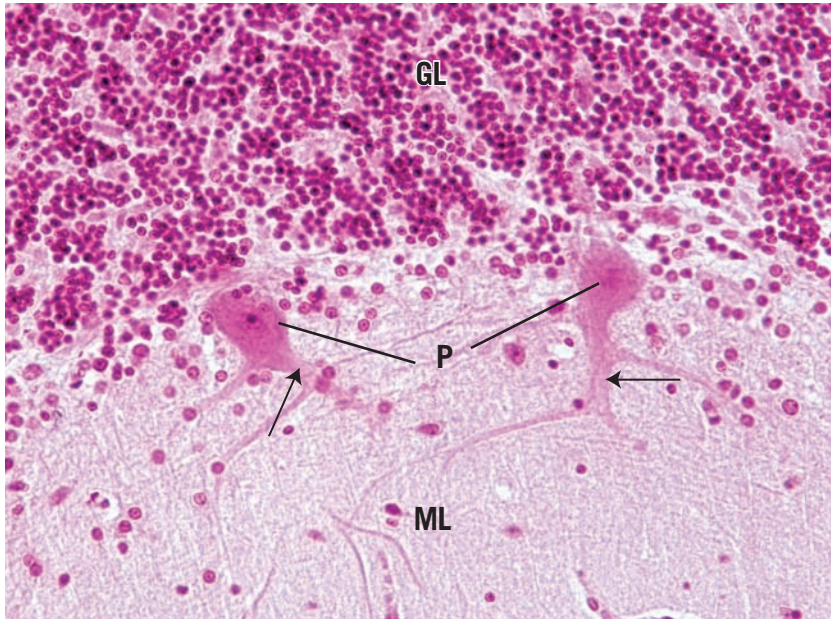

FIGURE 9.11. Light micrograph of the cerebellum ($\times 132$). Observe the Purkinje cells (P) with their dendritic trees (arrows) protruding into the molecular layer (ML). The heavily populated and deeply stained region is the granular layer of the cerebellum.

- b. Brain gray matter also forms the **basal ganglia**, which are deep within the cerebrum and are surrounded by white matter.

B. Meninges are **membranous coverings of the brain and spinal cord**. They are formed from connective tissue. There are three layers of meninges: the outermost **dura mater**; the intermediate **arachnoid mater**; and the innermost, highly vascular **pia mater**.

C. Cerebrospinal fluid (CSF)

1. CSF is a clear fluid produced primarily by cells of the **choroid plexus** in the ventricles of the brain. The choroid plexus is composed of folds of pia mater and capillaries that are surrounded by cuboidal ependymal cells.
2. CSF circulates through the ventricles, subarachnoid space, and central canal, bathing and nourishing the brain and spinal cord; it also acts as a shock-absorbing cushion to protect these structures.
3. CSF is about 90% water and ions; it contains little protein, occasional white blood cells, and infrequent desquamated cells.
4. CSF is continuously produced and is reabsorbed by **arachnoid granulations** that transport it into the superior sagittal sinus. If reabsorption is blocked, **hydrocephalus** may occur.

XI. DEGENERATION AND REGENERATION OF NERVE TISSUE

A. Death of neurons occurs as the result of injury to or disease affecting the somata.

1. Neuronal death has been described until recently as resulting in degeneration and permanent loss of nerve tissue because it was believed that neurons of the CNS could not divide. However, there is now evidence that neuronal stem cells within the brain exhibit multipotential capability and can be stimulated to differentiate into glial cells and neurons, replacing those that were lost or injured in the damaged tissue.

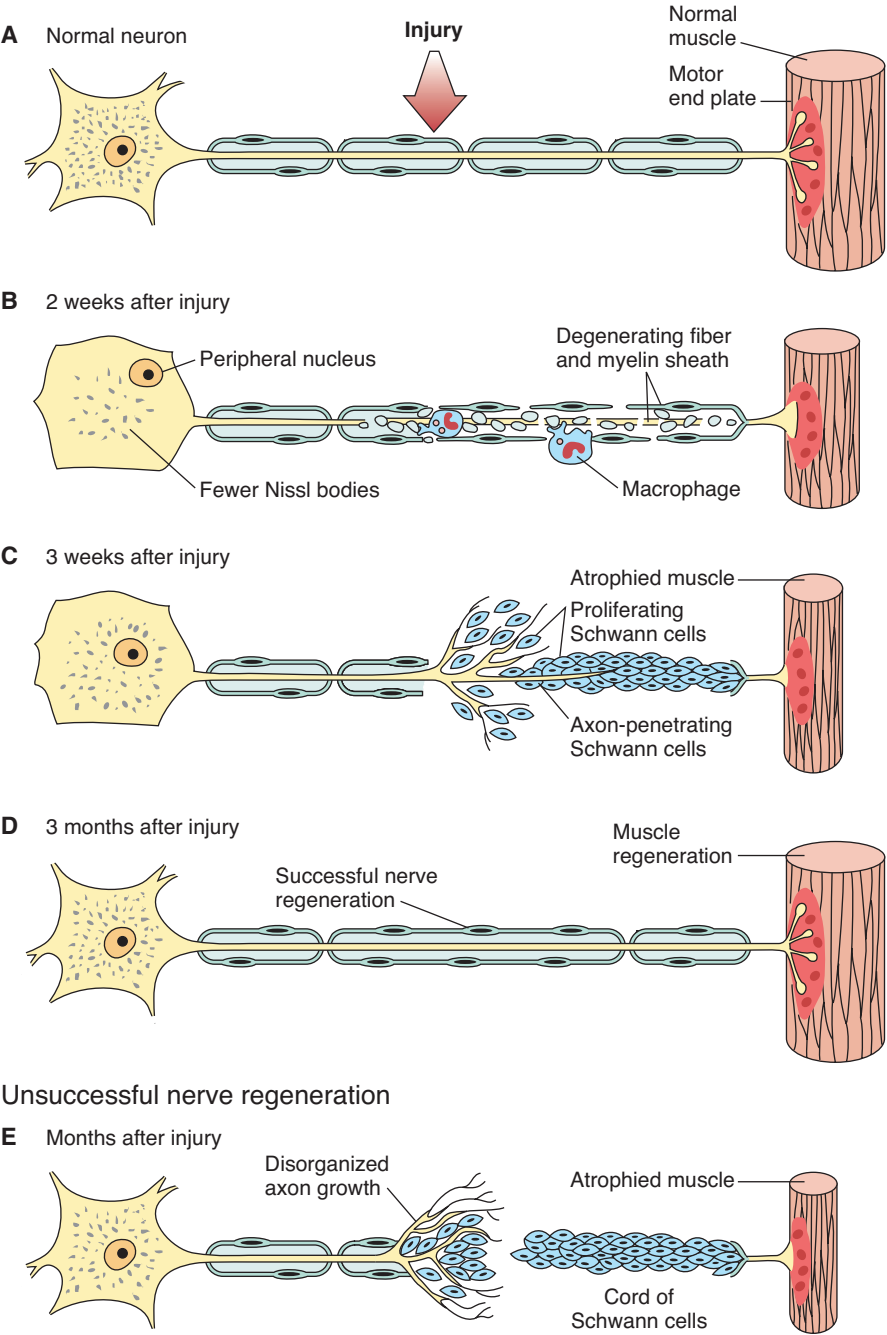

FIGURE 9.12. Peripheral nerve regeneration. (Adapted with permission from Gartner LP, Hiatt JL: *Color Textbook of Histology*. Philadelphia, Saunders, 1997, p 185.)

2. In the CNS, neuronal death may be followed by proliferation of the neuroglia, which fills in areas left by dead neurons.
- B.** Transection of peripheral axons induces changes in the soma, including **chromatolysis** (disruption of Nissl bodies with a concomitant loss of cytoplasmic basophilia), increase in soma volume, and movement of the nucleus to a peripheral position.
1. **Degeneration of distal axonal segment** (anterograde changes)
 - a. The axon and its myelin sheath, which are separated from the soma, degenerate completely (**wallerian degeneration**), and the remnants are removed by macrophages.
 - b. Schwann cells proliferate, forming a **solid cellular column** that is distal to the injury and that remains attached to the effector cell.
 2. **Regeneration of proximal axonal segment** (retrograde changes) (Figure 9.12)
 - a. The distal end, closest to the wound, initially degenerates, and the remnants are removed by macrophages.
 - b. Growth at the distal end then begins (0.5–3 mm/day) and progresses toward the columns of Schwann cells.
 - c. Regeneration is successful if the sprouting axon penetrates a Schwann cell column and reestablishes contact with the effector cell.

Review Test

Directions: Each of the numbered items or incomplete statements in this section is followed by answers or by completions of the statement. Select the ONE lettered answer or completion that is BEST in each case.

1. Neural crest cells give rise to which of the following?
 - (A) Dorsal horns of the spinal cord
 - (B) Adrenal cortex
 - (C) Sympathetic ganglia
 - (D) Preganglionic autonomic nerves
 - (E) Somatic motor neurons
2. Which one of the following neurotransmitters functions to increase cardiac output?
 - (A) Dopamine
 - (B) Serotonin
 - (C) Norepinephrine
 - (D) Glutamate
 - (E) GABA
3. Which of the following statements regarding nerve cell membrane potentials is true?
 - (A) Membrane potentials are maintained at rest by Na^+ entering the cell.
 - (B) Entrance of K^+ causes the membrane to return to its resting potential.
 - (C) Depolarization triggers the opening of voltage-gated K^+ channels.
 - (D) Voltage-gated Na^+ channels become activated during the refractory period.
 - (E) The influx of K^+ reverses the resting potential.
4. Which of the following statements is characteristic of the perineurium?
 - (A) It is a fascia surrounding many bundles of nerve fibers.
 - (B) It is the fascia surrounding a single nerve fiber.
 - (C) It is a thin layer of reticular fibers covering individual nerve fibers.
 - (D) It is a fascia that excludes macromolecules and forms the external coat of nerves.
 - (E) It consists in part of epithelioid cells that surround a bundle (fascicle) of nerve fibers.
5. Acetylcholine is the only neurotransmitter in which of the following regions of the nervous system?
 - (A) Central nervous system
 - (B) Presynaptic sensory cortex
 - (C) Myoneural junctions
 - (D) Postganglionic sympathetic synapses
 - (E) Motor cortex
6. Nissl bodies are composed of
 - (A) synaptic vesicles and acetylcholine.
 - (B) polyribosomes and rough endoplasmic reticulum.
 - (C) lipoprotein and melanin.
 - (D) neurofilaments and microtubules.
 - (E) smooth endoplasmic reticulum and mitochondria.
7. The axon hillock contains
 - (A) rough endoplasmic reticulum.
 - (B) ribosomes.
 - (C) microtubules.
 - (D) Golgi complex.
 - (E) synaptic vesicles.
8. Synaptic vesicles possess which of the following characteristics?
 - (A) Manufacture neurotransmitter
 - (B) Enter the synaptic cleft
 - (C) Become incorporated into the presynaptic membrane
 - (D) Become incorporated into the postsynaptic membrane
 - (E) Release neurotransmitter via endocytosis

9. A patient with Hirschsprung presents with which of the following symptoms?
- (A) Absent cranial vault
 - (B) Exposed spinal cord
 - (C) Headache
 - (D) Large, dilated colon
 - (E) Absent small intestine
10. Myelination of peripheral nerves is accomplished by
- (A) astrocytes.
 - (B) oligodendrocytes.
 - (C) Schwann cells.
 - (D) neural crest cells.
 - (E) basket cells.
11. Episodes of demyelination are associated with
- (A) meningitis.
 - (B) Huntington chorea.
 - (C) spina bifida.
 - (D) Parkinson disease.
 - (E) multiple sclerosis.
12. Tremors, shuffling gate, and masklike facial expressions are associated with
- (A) meningitis.
 - (B) Huntington chorea.
 - (C) spina bifida.
 - (D) Parkinson disease.
 - (E) multiple sclerosis.
13. Loss of neurotransmitter GABA is associated with
- (A) meningitis.
 - (B) Huntington chorea.
 - (C) spina bifida.
 - (D) Parkinson disease.
 - (E) multiple sclerosis.
14. Rapid onset of fever, stiff neck, headache, and an altered state of consciousness are associated with
- (A) meningitis.
 - (B) Huntington chorea.
 - (C) spina bifida.
 - (D) Parkinson disease.
 - (E) multiple sclerosis.
15. Deterioration and death of the dopaminergic neurons within the substantia nigra of the brain are associated with
- (A) meningitis.
 - (B) Huntington chorea.
 - (C) spina bifida.
 - (D) Parkinson disease.
 - (E) multiple sclerosis.

Answers and Explanations

1. **C.** Neural crest cells migrate throughout the body and give rise to ganglia and other structures, including portions of the adrenal medulla, but they do not contribute to the development of preganglionic autonomic nerves, adrenal cortex, or the dorsal horns of the spinal cord (see Chapter 9 II D).
2. **C.** Norepinephrine increases cardiac output, whereas dopamine and γ -aminobutyric acid are CNS inhibitors. Glutamate is the most common excitatory neurotransmitter of the CNS. Serotonin functions as a pain inhibitor in mood control and in sleep (see Chapter 9 IV C).
3. **C.** Once the critical threshold is reached, voltage-gated Na^+ channels open and Na^+ enters the cell, which depolarizes the cell. Depolarization triggers the opening of voltage-gated K^+ channels, and K^+ then exits the cell (see Chapter 9 VIII A).
4. **E.** Each bundle of nerve fibers is surrounded by the perineurium, which consists primarily of several layers of epithelioid cells. Tight junctions between these cells exclude most macromolecules. The external coat of nerves, the epineurium, surrounds many fascicles but does not exclude macromolecules. The layer of reticular fibers that covers individual nerve fibers is the endoneurium; it also does not exclude macromolecules (see Chapter 9 VI A).
5. **C.** Acetylcholine is the neurotransmitter for myoneural junctions as well as for preganglionic sympathetic and preganglionic and postganglionic parasympathetic synapses (Table 9.1).
6. **B.** Nissl bodies are large, granular basophilic bodies composed of polysomes and rough endoplasmic reticulum. They are found only in neurons (in the soma cytoplasm) (see Chapter 9 III A 3).
7. **C.** The axon hillock is devoid of large organelles, such as Nissl bodies and Golgi cisternae, but it does contain microtubules arranged in bundles and permits passage of neurofilaments, mitochondria, and vesicles into the axon (see Chapter 9 III A 3 c).
8. **C.** Synaptic vesicles release neurotransmitter into the synaptic cleft by exocytosis. In this process, the vesicle membrane is incorporated into the presynaptic membrane. Although these vesicles contain neurotransmitter, they do not manufacture it (see Chapter 9 IV B 2).
9. **D.** Hirschsprung disease is characterized by a dilated colon caused by the absence of the parasympathetic myenteric ganglia known as Auerbach plexus (see Chapter 9 II D Clinical Considerations).
10. **C.** Schwann cells produce myelin in the peripheral nervous system, whereas oligodendrocytes produce myelin in the central nervous system. Astrocytes, neural crest cells, and basket cells do not produce myelin (see Chapter 9 V A B).
11. **E. Multiple sclerosis** is an immune-mediated disease exhibiting chronic and progressive dysfunction of the nervous system due to demyelination of the CNS and optic nerves, striking the 20- to 40-year age group affecting 1.5 times more women than men. There are random episodes of inflammation, edema, and demyelination of axons followed by periods of remission. Each episode may reduce the vitality of the patient and be sufficient to cause death within months (see Chapter 9 V B Clinical Considerations).

- 12. D. Parkinson disease** is a progressive degenerative disease characterized by tremors, muscular rigidity, difficulty in initiating movements, slow voluntary shuffling movement, and masklike face. The cause is the loss of dopaminergic neurons from the substantia nigra of the brain. Although the cause of the loss of these cells is unclear, it is known that certain poisons and environmental factors cause Parkinson disease (see Chapter 9 IV A Clinical Considerations).
- 13. B. Huntington chorea** is a fatal heredity disease that becomes evident during the third and fourth decades of life. It progresses to uncontrolled flicking of joints, motor disfunction, dementia, and death. The cause is apparently the loss of neurons that produce the neurotransmitter GABA. Dementia symptoms are thought to be related to the loss of cells secreting acetylcholine (see Chapter 9 IV A Clinical Considerations).
- 14. A. Meningitis** results from an inflammation of the meninges caused by viral or bacterial infection in the CSF. Although viral meningitis is not severe, bacterial meningitis is contagious and dangerous, leading to hearing loss, learning disability, brain damage, and death if untreated, sometimes within 24 hours. Major symptoms include fever, headache, stiff neck, and alteration of consciousness with rapid onset and progression. Spinal tap and culture of CSF to determine the bacterial species is the only diagnosis. Treatment is by species-specific antibiotic. Bacterial meningitis can be spread by respiratory and throat secretions (i.e., coughing, sneezing, kissing) (see Chapter 9 VI A Clinical Considerations).
- 15. D. Parkinson disease** is a progressive degenerative disease characterized by tremors, muscular rigidity, difficulty in initiating movements, slow voluntary shuffling movement, and masklike face. It is caused by the loss of dopaminergic neurons from the substantia nigra of the brain (see Chapter 9 IV A Clinical Considerations).

I. OVERVIEW—BLOOD

- A. Blood is a specialized connective tissue that consists of formed elements (**erythrocytes, leukocytes, and platelets**) and a fluid component called **plasma**.
- B. The volume of blood in an average human adult is approximately **5 L**.
- C. Blood circulates in a closed system of vessels and **transports** nutrients, waste products, hormones, proteins, ions, oxygen (O₂), carbon dioxide (CO₂), and formed elements.
- D. It also **regulates body temperature** and assists in regulation of **osmotic** and **acid–base balance**.
- E. Blood cells have short life spans and are continuously replaced by a process called **hemopoiesis**.

II. BLOOD CONSTITUENTS

- A. **Plasma** consists of 90% **water**; 9% **organic compounds** (such as proteins, amino acids, and hormones); and 1% **inorganic salts**, dissolved **gases**, and **nutrients**.

- 1. **Main plasma proteins**

- a. **Albumin**, a small protein (60,000 molecular weight), preserves osmotic pressure in the vascular system and helps transport some metabolites.
 - b. **γ-Globulins** are antibodies (immunoglobulins) (see Chapter 12).
 - c. **α-Globulins** and **β-globulins** transport metal ions (e.g., iron and copper) and lipids (in the form of lipoproteins).
 - d. Clotting proteins, including **fibrinogen**, a soluble protein that is converted into fibrin during blood clotting.
 - e. **Complement proteins** (C1–C9) are part of the innate immune system, and they function in nonspecific host defense and initiate the inflammatory process.
- 2. **Serum** is the **yellowish fluid** that remains after blood has clotted. It is similar to plasma but lacks fibrinogen and clotting factors.

- B. **Formed elements of blood** (Table 10.1 and Figure 10.1)

- 1. **Erythrocytes (red blood cells [RBCs])**

- a. **General features**

- (1) RBCs are round, **anucleate**, biconcave cells that **stain light salmon pink** with either Wright or Giemsa stains (Figure 10.1).

table 10.1 Size and Number of Formed Elements in Human Blood

Cell Type	Diameter (μm)		Cells/ mm^3	Leukocytes (%)
	Smear	Section		
Erythrocyte	7–8	6–7	5×10^6 (men) 4.5×10^6 (women)	—
Agranulocytes				
Lymphocyte	8–10	7–8	1,500–2,500	20–25
Monocyte	12–15	10–12	200–800	3–8
Granulocytes				
Neutrophil	9–12	8–9	3,500–7,000	60–70
Eosinophil	10–14	9–11	150–400	2–4
Basophil	8–10	7–8	50–100	0.5–1
Platelet	2–4	1–3	250,000–400,000	—

Reprinted from Gartner LP, Hiatt JL: *Color Atlas of Histology*, 2nd ed. Baltimore, Williams & Wilkins, 1994, p 84.

- (2) The average life span of an RBC is 120 days. Aged RBCs are fragile and express membrane surface oligosaccharides that are recognized by splenic, hepatic, and bone marrow macrophages, which destroy those erythrocytes.
- (3) Carbohydrate determinants for the **A, B, and O blood groups** are located on the external surface of the erythrocyte's plasmalemma.
- (4) Several **cytoskeletal proteins** (ankyrin, band 4.1 and band 3 proteins, spectrin, and actin) maintain the shape of RBCs (see Chapter 1 V A).
- (5) Mature erythrocytes possess no organelles but are filled with **hemoglobin (Hb)**.

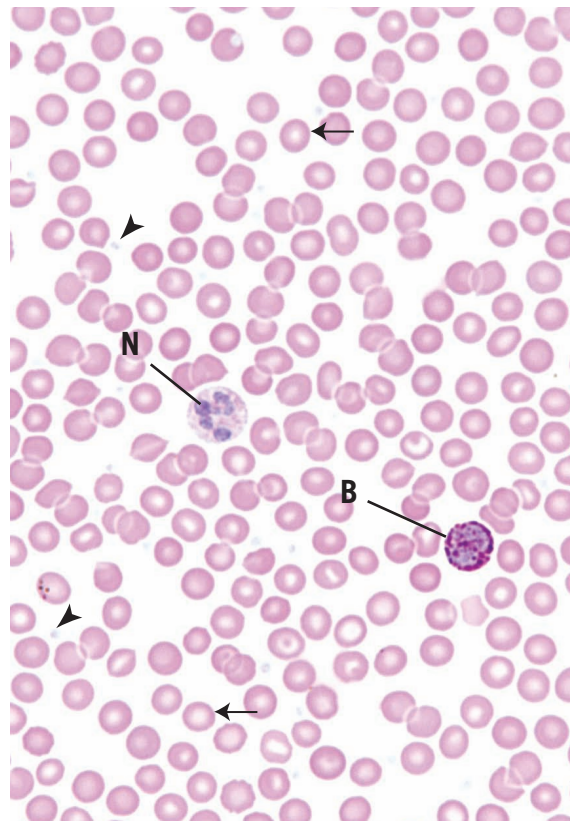

FIGURE 10.1. Light micrograph of a human blood smear. N, neutrophil; B, basophil; arrows, erythrocytes; arrowheads, platelets. Wright stain ($\times 540$).

- (6) Erythrocytes also contain **soluble enzymes** that are responsible for glycolysis, the hexose monophosphate pathway, and the production of adenosine triphosphate (ATP).
- b. The hematocrit** is an estimation of the **volume of packed erythrocytes per unit volume of blood**.
- (1) The hematocrit is expressed as a percentage.
 - (2) Normal values are 40% to 50% in adult men, 35% to 45% in adult women, 35% in children up to 10 years of age, and 45% to 60% in newborns.
- c. Hb** is a protein composed of four polypeptide chains, each covalently linked to a heme group. The four chains that normally occur in humans are α , β , γ , and δ . Each chain differs in its amino acid sequence.
- (1) Hb occurs in several normal forms that differ in their **chain composition**.
 - (a) The predominant form of adult Hb is **HbA₁** ($\alpha_2\beta_2$).
 - (b) A minor form is **HbA₂** ($\alpha_2\delta_2$).
 - (c) Fetal Hb is designated **HbF** ($\alpha_2\gamma_2$).
 - (2) Abnormal forms include **HbS**, which occurs as a result of a point mutation in the β -chain (substitution of the amino acid **valine** for **glutamate**). Erythrocytes containing HbS are sickle shaped and fragile, and they cause **sickle cell anemia**.
- d. Transport of CO₂ and O₂** to and from the tissues of the body is carried out by erythrocytes and plasma.
- (1) Every minute approximately 200 mL of CO₂ is formed by cells of the body. Since the partial pressure of CO₂ is higher in the tissue than in the capillaries, the CO₂ enters the capillaries via simple diffusion.
 - (a) Twenty milliliters of the CO₂ is transported in the plasma, 40 mL binds to the globin moiety of Hb (forming **carbaminohemoglobin**), and 140 mL enters the RBC cytosol.
 - (b) Within the cytosol, the enzyme **carbonic anhydrase** forms H₂CO₃ by combining CO₂ with H₂O. H₂CO₃ dissociates and the HCO₃⁻ leaves the RBC to enter the plasma and Cl⁻ from the plasma enters the erythrocyte cytosol to maintain electrical equilibrium. This exchange of ions between the RBC cytosol and the plasma is referred to as the **chloride shift**.
 - (c) Meanwhile, since the partial pressure of O₂ is greater in the RBC than in the tissue, the O₂ is released from the Hb, forming **deoxyhemoglobin**, and the place of O₂ is taken up by the binding of **2,3-diphosphoglycerate**.
 - (2) The partial pressure of O₂ is greater in the alveolar airspace than in the alveoli of the lung than in the capillaries; therefore, O₂ enters the capillaries via simple diffusion.
 - (a) O₂ enters the erythrocyte cytosol and binds to the heme moiety of the Hb molecule to form **oxyhemoglobin**.
 - (b) Bicarbonate ions of the plasma reenter the RBC cytosol and in exchange Cl⁻ ions leave the RBC to enter the plasma (a reversal of the chloride shift). The bicarbonate ion is combined with H⁺ ions to form H₂CO₃, which is cleaved by carbonic anhydrase to form CO₂ and H₂O. The CO₂ enters the plasma, and from there the alveolar airspace via simple diffusion to be exhaled.
 - (3) Because carbon monoxide binds avidly to Hb, it can block binding of O₂ and cause **carbon monoxide asphyxiation** if it is inhaled in sufficient amounts.
 - (4) Nitric oxide, a neurotransmitter substance, also binds to Hb and in O₂-poor areas facilitates dilation of blood vessels and a more efficacious exchange of O₂ for CO₂.

CLINICAL CONSIDERATIONS

- 1. Sickle cell anemia** is caused by a point mutation in the deoxyribonucleic acid (DNA) encoding the Hb molecule, leading to production of an **abnormal Hb** (HbS).
 - a.** Although this disease occurs almost exclusively among people of African descent (1 in 500 is affected in the United States); among the US Hispanic population, 1 in 1,000 to 1,400 people is affected with sickle cell anemia.

- b. Crystallization of Hb under low O₂ tension gives RBCs the characteristic sickle shape. **Sickle RBCs** are fragile and have a **higher rate of destruction** than normal cells.
- c. Signs include hypoxia, increased bilirubin levels, low RBC count, and capillary stasis.
- 2. **Pernicious anemia** is caused by a severe **deficiency of vitamin B₁₂**, resulting from impaired production of **gastric intrinsic factor** by the parietal cells of the stomach. This factor is required for the proper absorption of vitamin B₁₂.
- 3. Newborns are frequently deficient in **vitamin K**, an essential cofactor for the clotting process, and if they do not receive exogenous administration of this vitamin, they may die from hemorrhagic disease of the newborn. Adults who are unable to absorb lipids may also suffer from excessive bleeding, but the supplemental injection of vitamin K improves this condition.

- 2. **Leukocytes, or white blood cells (WBCs)** (Table 10.1 and Figure 10.1) possess varying numbers of **azurophilic granules**. These are lysosomes containing various hydrolytic enzymes.
 - a. **Granulocytes** (Table 10.2) include **neutrophils**, **eosinophils**, and **basophils** (Figure 10.1).
 - (1) Granulocytes possess **specific granules** with type-specific contents.
 - (2) These cells generate ATP via the glycolytic pathway, Krebs cycle (basophils), and anaerobic pathways (neutrophils).
 - (3) Destruction of phagocytosed microorganisms by neutrophils occurs in two ways.
 - (a) Azurophilic granules release **hydrolytic enzymes** into phagosomes to destroy microorganisms.
 - (b) Reactive O₂ compounds **superoxide (O₂⁻)**, hydrogen peroxide (H₂O₂), and hypochlorous acid (HOCl) formed within phagosomes (catalyzed by **myeloperoxidase**) destroy microorganisms.
 - b. **Agranulocytes** (Table 10.3) lack specific granules.
 - (1) They include **lymphocytes** and **monocytes**.

table 10.2 Selected Characteristics of Granulocytes

Characteristic	Neutrophils	Eosinophils	Basophils
Nuclear shape	Lobulated (3 or 4 lobes)	Bilobed	S-shaped
Number of azurophilic granules	Many	Few	Few
Specific granules			
Size	Small	Large	Large
Color*	Light pink	Dark pink	Dark blue to black
Contents	Alkaline phosphatase Collagenase Lactoferrin Lysozyme Phagocytin	Acid phosphatase Arylsulfatase β-Glucuronidase Cathepsin Major basic protein Peroxidase Phospholipase Ribonuclease	Eosinophil chemotactic factor Heparin Histamine Peroxidase
Life span	1 week	Few hours in blood, 2 weeks in connective tissue	Very long (1–2 years in mice)
Main functions	Phagocytose, kill, and digest bacteria	Moderate inflammatory reactions by inactivating histamine and leukotriene C	Mediate inflammatory responses in a manner similar to mast cells
Special properties	Form H ₂ O ₂ during phagocytosis	Are decreased in number by corticosteroids	Have receptors for immunoglobulin E on their plasma membrane

*Cells stained with Giemsa or Wright stain.

table 10.3 Selected Characteristics of Agranulocytes			
Characteristic	Monocytes	T Lymphocytes	B Lymphocytes
Plasma membrane	Form filopodia and pinocytic vesicles	Have T-cell receptors	Have Fc receptors and antibodies
Number of azurophilic granules	Many	Few	Few
Life span	Less than 3 days in blood	Several years	Few months
Main functions	Become macrophages in connective tissue	Generate cell-mediated immune response, secrete numerous growth factors	Generate humoral immune response

(2) There are three categories of lymphocytes: B lymphocytes, T lymphocytes, and null cells. B lymphocytes are responsible for the humoral immune response, and T lymphocytes are responsible for the cellular immune response. Null cells constitute approximately 5% of the circulating lymphocytes and are of two types, pluripotent hemopoietic stem cells (PHSCs) and natural killer (NK) cells. Null cells resemble lymphocytes but lack their characteristic surface determinants.

CLINICAL
CONSIDERATIONS

1. **Infectious mononucleosis** is caused by **Epstein–Barr virus (EBV)**, which is related to the herpesvirus.
- a. This disease mostly affects young individuals of high school and college age.
- b. Signs and symptoms include fatigue, swollen and tender lymph nodes, fever, sore throat, and an increase in circulating lymphocytes.
- c. EBV may be transmitted by saliva (as in kissing).
- d. Infectious mononucleosis may be life-threatening in immunosuppressed or immunodeficient individuals, whose B cells can undergo intense proliferation leading to death.
2. **Burkitt lymphoma** is also caused by EBV.
- a. In central Africa, it causes a type of non-Hodgkin lymphoma that originates from B lymphocytes and invades nonlymph node regions, such as the brain, cerebrospinal fluid, blood, and bone marrow.
- b. It is not understood why the EBV causes infectious mononucleosis in the United States and this very serious lymphoma in central Africa.
- c. Unlike mononucleosis, Burkitt lymphoma is not infectious; it does not spread from infected to uninfected individuals.
- d. It is fatal if untreated, but aggressive chemotherapy can offer a cure in 70% of cases if caught early, 50% of cases if it has not involved the bone marrow or the central nervous system, but only 20% of cases if the central nervous system and bone marrow are involved.
3. **Leukemias** are characterized by the replacement of normal hemopoietic cells of the bone marrow by neoplastic cells and are classified according to the **type** and **maturity** of the cells involved.
- a. **Acute leukemias** occur mostly in children.
- (1) These leukemias involve **immature cells**.
- (2) **Rapid onset** of the following signs and symptoms occur: anemia; high WBC count and/or many circulating immature WBCs; low platelet count; tenderness in bones; enlarged lymph nodes, spleen, and liver; vomiting; and headache.
- b. **Chronic leukemias** occur mainly in adults.
- (1) These leukemias initially involve relatively **mature cells**.
- (2) Early signs include **slow onset** of a mild leukocytosis and enlarged lymph nodes; later, signs and symptoms include anemia, weakness, enlarged spleen and liver, and reduced platelet count.

table 10.4 Platelet Components

Structure	Hyalomere	Function	Granules	Size (nm)	Granulomere Contents	Function
Actin and myosin		Platelet contraction	α	300–500	Fibrinogen, platelet thromboplastin, factors V and VIII, platelet-derived growth factor	Repair of vessel, platelet aggregation, coagulation
Microtubule bundles		Maintains platelet shape	β (dense bodies)	250–300	Pyrophosphate, adenosine diphosphate, adenosine triphosphate, histamine, serotonin, Ca^{2+}	Vasoconstriction, platelet aggregation and adhesion
Surface opening tubule system		Facilitates exocytosis and endocytosis in activated platelets	λ	200–250	Lysosomal enzymes	Clot removal
Dense tubular system		Prevents platelet stickiness by sequestering Ca^{2+}				

3. Platelets (thrombocytes) (Tables 10.1 and 10.4; Figure 10.1) are anucleated disk-shaped cell fragments that arise from megakaryocytes in bone marrow.

- A clear peripheral region, the **hyalomere**, and a region containing purple granules, the **granulomere**, are visible in stained blood smears.
- Platelets are surrounded by a **glycocalyx**, which coats the plasmalemma. **Calcium ions** and **adenosine diphosphate** (ADP) increase the stickiness of the glycocalyx and enhance platelet adherence.
- Platelets function in **blood coagulation** by aggregating at lesions in vessel walls and producing various factors that aid in clot formation.
- They are also responsible for **clot retraction** and contribute to **clot removal**.

III. BLOOD COAGULATION

- Blood coagulation contributes to hemostasis and is normally controlled very stringently so that it occurs **only in regions where the endothelium is damaged**.
- The activation of at least 13 plasma proteins, **coagulation factors**, is necessary for blood coagulation. The coagulation factors participate in a cascade of reactions.
- Platelet membranes** and **Ca^{2+}** (also known as factor IV) are also required for blood coagulation.
- Blood coagulation occurs via two interrelated pathways, the **intrinsic** and **extrinsic pathways**. The final steps in both pathways involve the transformation of prothrombin to **thrombin**, an enzyme that catalyzes the conversion of fibrinogen (factor I) to **fibrin monomers**, which coalesce to form a **reticulum of clot**.
 - The **extrinsic pathway** occurs in response to damaged blood vessels. It is initiated within seconds (**rapid onset**) after trauma that releases **tissue thromboplastin** (factor III).
 - The **intrinsic pathway** is initiated within several minutes (**slow onset**) after trauma to blood vessels or when platelets or factor XII are exposed to collagen in the vessel wall. This pathway depends on **von Willebrand factor** and **factor VIII**. These factors form a complex that binds to subendothelial collagen and to receptors on platelet membranes, thus promoting **platelet aggregation** and **adherence to collagen** in the vessel wall.

**CLINICAL
CONSIDERATIONS**

Coagulation disorders frequently result from inherited or acquired defects of coagulation factors.

1. **Factor VIII deficiency (hemophilia A)** is an X-linked disorder that affects mostly men.
 - a. Severity varies with the extent of reduction in the level of factor VIII (produced by hepatocytes).
 - b. Hemophilia A results in excessive bleeding (into joints, in severe cases).
 - c. Affected individuals have a normal platelet count, normal bleeding time, and no petechiae, but thromboplastin time is increased.
2. **von Willebrand disease** is an autosomal–dominant genetic defect, resulting in a **decrease in the amount of von Willebrand factor**, which is required in the intrinsic pathway of coagulation.
 - a. Most cases are mild and do not involve bleeding into the joints.
 - b. Severe cases are characterized by excessive and/or spontaneous bleeding from mucous membranes and wounds.

IV. BONE MARROW

- A. Yellow marrow** is located in the long bones of adults and is highly infiltrated with fat. It is **not** hemopoietic, but it has the potential to become so if necessary.
- B. In adults, red marrow** is located in the epiphyses of long bones and in flat, irregular, and short bones (Figure 10.2). It is highly vascular and composed of a **stroma**, irregular **sinusoids**, and

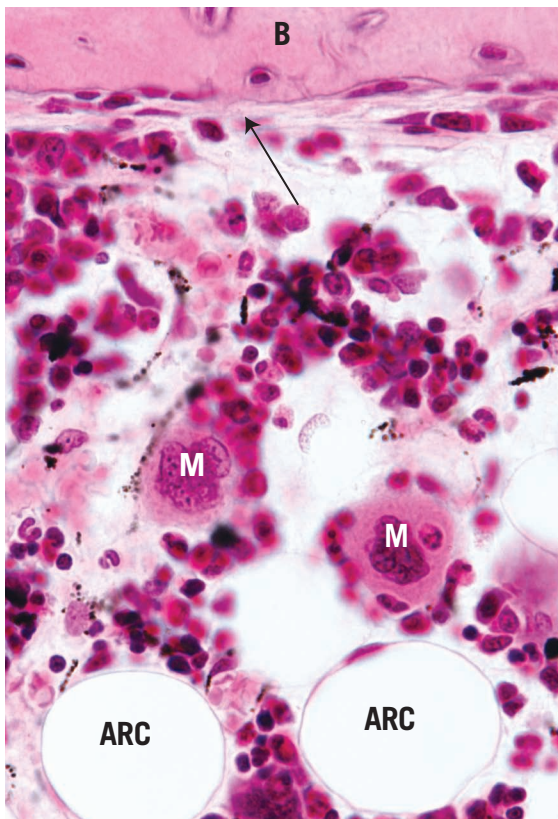

FIGURE 10.2. Light micrograph of a cross section of a human rib displaying its bone marrow. B, bone; M, megakaryocytes; ARC, adventitial reticular cells; arrow, endosteum ($\times 540$).

islands of **hemopoietic cells**. Red marrow is the site of blood cell **differentiation** and **maturati-**
tion. The largest cells of bone marrow are the **megakaryocytes** (Figure 10.2), precursors of
platelets.

1. **Sinusoids** are large vessels with highly attenuated (very thin) endothelia. They are asso-
ciated on their extravascular surfaces with reticular fibers and **adventitial reticular cells**,
which manufacture these fibers.
2. **Stromal cells** include macrophages, adventitial reticular cells, fibroblasts, and endothe-
lial cells. These cells produce and release various **hemopoietic growth factors**.
 - a. **Macrophages** are located in extravascular areas near sinusoids and extend processes
between endothelial cells into sinusoidal lumina.
 - b. **Adventitial reticular cells** (Figure 10.2) are believed to subdivide the bone marrow cav-
ity into smaller compartments, which are occupied by **islands of hemopoietic cells**.
Adventitial reticular cells may accumulate fat (instead of fat cells), thus transforming
red marrow into yellow marrow.

V. PRENATAL HEMOPOIESIS

This process occurs successively in the yolk sac, liver, spleen, and bone marrow.

- A. The bone marrow first participates in hemopoiesis at about 6 months' gestation and
assumes an increasingly large role thereafter.
- B. The liver and spleen cease hemopoiesis at about the time of birth.

VI. POSTNATAL HEMOPOIESIS

This process involves three classes of cells: **stem**, **progenitor**, and **precursor cells**.

A. Comparison of stem, progenitor, and precursor cells

1. **Stem cells** are capable of **self-renewal** and can undergo enormous proliferation.
 - a. These cells can differentiate into **multiple** cell lineages.
 - b. They are present in circulation (as null cells) and in bone marrow.
2. **Progenitor cells** have reduced potentiality and are committed to a single cell lineage.
 - a. They **proliferate** and **differentiate** into precursor cells in the presence of appropriate
growth factors.
 - b. They are morphologically indistinguishable from stem cells, and both appear similar
to small lymphocytes.
3. **Precursor cells** are all the cells in each lineage that display **distinct morphological charac-**
teristics.

B. Initial steps in blood formation (stem cells)

1. **PHSCs** (pluripotential hemopoietic stem cells) give rise to multipotential hemopoietic
stem cells in the bone marrow.
2. **Multipotential hemopoietic stem cells** are of two types: (1) **colony-forming unit—**
granulocyte, erythrocyte, monocyte, megakaryocyte (CFU-GEMM), (formerly known
as colony-forming unit—spleen [**CFU-S**]) and (2) colony-forming unit—lymphocyte
(**CFU-Ly**). These cells divide and differentiate in bone marrow to form progenitor cells.
 - a. **CFU-GEMM**, the **myeloid stem cell**, is the multipotential stem cell that gives rise to
erythrocytes, granulocytes, monocytes, and platelets. Probably, **Hox 2 genes** are
active in the early stages of differentiation of the erythroid lines, and **Hox 1 genes**
may be active in the early stages of differentiation of granulocytes, monocytes, and
platelets.

b. **CFU-Ly**, the **lymphoid stem cell**, is the multipotential stem cell that gives rise to T and B lymphocytes and NK cells.

C. **Erythrocyte formation (erythropoiesis)** begins with formation of two types of progenitor cells: **burst-forming unit—erythroid (BFU-E)**, derived from CFU-GEMM, and **colony-forming unit—erythroid (CFU-E)**, which arises from BFU-E. Erythropoiesis yields about 1 trillion RBCs daily in a normal adult.

1. **Erythroid progenitor cells**

- a. **BFU-E** has a high rate of mitotic activity and responds to high concentrations of **erythropoietin**, a hormone that stimulates erythropoiesis.
- b. **CFU-E** responds to low concentrations of erythropoietin and gives rise to the first histologically recognizable erythrocyte precursor, the **proerythroblast**.

2. **Erythrocyte precursor cells** include a series of cell types (the **erythroid series**) that differentiate sequentially to form mature erythrocytes (Table 10.5 and Figure 10.3).

D. **Granulocyte formation** begins with production of three unipotential or bipotential cells, all of which are descendants of CFU-GEMM. Granulocyte formation yields about 1 million granulocytes daily in a normal adult.

1. **Granulocyte progenitor** cells give rise to histologically identical **myeloblasts** and **promyelocytes** in all three cell lineages.

- a. **Colony-forming unit—eosinophil (CFU-Eo)** is the progenitor of the **eosinophil** lineage.
- b. **Colony-forming unit—basophil (CFU-Ba)** is the progenitor of the **basophil** lineage.
- c. **Colony-forming unit—granulocyte-monocyte (CFU-GM)**, the common progenitor of **neutrophils** and **monocytes**, gives rise to **CFU-G** (granulocyte, specifically neutrophil) and **CFU-M** (monocyte).

2. **Granulocyte precursor cells** are histologically similar in the early stages of all three lineages (myeloblasts and promyelocytes). They develop characteristic granules unique to each cell type during the myelocyte stage and a distinctive nuclear shape during the stab (band) stage (Table 10.6 and Figure 10.3).

E. **Monocyte formation (CFU-M)** begins with the common progenitor colony-forming unit—neutrophil-monocyte (CFU-NM) and involves only two precursor cells: **monoblasts** and **promonocytes**. Monocyte formation yields about 10 trillion monocytes daily in a normal adult.

table 10.5 Selected Characteristics of Erythrocyte Precursor Cells

Characteristic	Proerythroblast	Basophilic Erythroblast	Polychromatophilic Erythroblast (Normoblast)	Orthochromatophilic Erythroblast	Reticulocyte
Nucleus shape	Round	Round	Round and small	Round	None
Color*	Burgundy red	Burgundy red	Dense blue	Dark, may be extruding	None
Chromatin network	Very fine	Fine	Coarse	Pyknotic	None
Number of nucleoli	3–5 (very pale gray)	1–2	None	None	None
Mitosis	Yes	Yes	Yes	No	No
Cytoplasmic color*	Pale gray with blue clumps	Grayish pink with intensely blue clumps	Yellowish pink with bluish background	Pink with trace of blue	Pink†
Hemoglobin	None (ferritin is present)	Some	Abundant	Abundant	Abundant

*Cells stained with Giemsa or Wright stain.

†Cells stained supravitaly with brilliant cresyl blue display a reticulum.

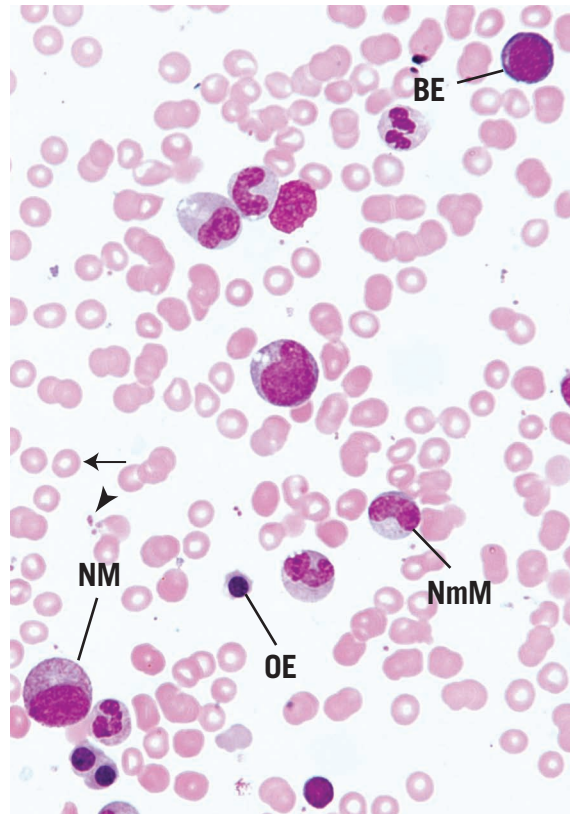

FIGURE 10.3. Light micrograph of a human bone marrow smear. BE, basophilic erythroblast; NM, neutrophilic myelocyte; NmM, neutrophilic metamyelocyte; OE, orthochromatophilic erythroblast; arrow, erythrocyte; arrowhead, platelet. Wright stain ($\times 540$).

- Promonocytes** are reported to be large cells (16–18 μm in diameter) and contain a kidney-shaped acentric nucleus, numerous azurophilic granules, an extensive rough endoplasmic reticulum (RER) and Golgi complex, and many mitochondria. They undergo cell division and subsequently develop into **monocytes**.
- Monocytes** leave the bone marrow to enter the circulation. From the bloodstream, they enter connective tissue, where they **differentiate into macrophages**.

table 10.6 Selected Characteristics of Neutrophil Precursor Cells

Characteristic	Myeloblast	Promyelocyte	Neutrophilic Myelocyte	Neutrophilic Metamyelocyte	Neutrophilic Stab Cell
Cell diameter (μm)	12–14	16–24	10–12	10–12	11–12
Nucleus shape	Large, round	Large, round	Flat (acentric)	Kidney (acentric)	Horseshoe
Color*	Reddish blue	Reddish blue	Blue to dark blue	Dark blue	Dark blue
Chromatin network	Very fine	Fine	Coarse	Very coarse	Very coarse
Number of nucleoli	2 or 3 (pale gray)	1 or 2 (pale gray)	Perhaps 1	None	None
Mitosis	Yes	Yes	Yes	No	No
Cytoplasmic appearance*	Blue clumps in pale blue background, cytoplasmic blebs at cell periphery	Bluish hue, no cytoplasmic blebs	Pale blue	Blue	Similar to mature neutrophils
Granules	None	Azurophilic	Azurophilic and specific	Azurophilic and specific	Azurophilic and specific

*Cells stained with Giemsa or Wright stain.

table 10.7 Hemopoietic Growth Factors

Factors	Principal Action of the Factor	Site of Origin of the Factor
Stem cell factor	Facilitates hemopoiesis	Stromal cells of bone marrow
GM-CSF	Facilitates CFU-GM mitosis, differentiation, granulocyte activity	T cells, endothelial cells
G-CSF	Induces mitosis, differentiation of CFU-G; facilitates neutrophil activity	Macrophages, endothelial cells
M-CSF	Facilitates mitosis, differentiation of CFU-M	Macrophages, endothelial cells
IL-1 (IL-3, IL-6)	Facilitates proliferation of pluripotent hemopoietic stem cell, CFU-S, CFU-Ly; suppresses erythroid precursors	Monocytes, macrophages, endothelial cells
IL-2	Promotes proliferation of activated T cells, B cells; facilitates NK cell differentiation	Activated T cells
IL-3	Same as IL-1; also facilitates proliferation of unipotent precursors except LyB and LyT	Activated T and B cells
IL-4	Promotes activation of T cells, B cells; facilitates development of mast cells, basophils	Activated T cells
IL-5	Facilitates proliferation of CFU-Eo; activates eosinophils	T cells
IL-6	Same as IL-1; also promotes differentiation of CTLs and B cells	Monocyte, fibroblasts
IL-7	Stimulates CFU-LyB and NK cell differentiation	Adventitial reticular cells?
IL-8	Promotes migration and degranulation of neutrophils	Leukocytes, endothelial cells, smooth muscle cells
IL-9	Promotes activation, proliferation of mast cells, modulates immunoglobulin E synthesis, stimulates proliferation of T helper cells	T helper cells
IL-10	Inhibits synthesis of cytokines by NK cells, macrophages, T cells; promotes CTL differentiation and B cell and mast cell proliferation	Macrophages, T cells
IL-12	Stimulates NK cells; promotes CTL and NK cell function	Macrophages
γ -Interferons	Activates monocytes, B cells; promotes CTL differentiation; enhances expression of class II human leukocyte antigen	T cells, NK cells
Erythropoietin	Promotes CFU-E differentiation, proliferation of burst-forming unit—erythroid	Endothelial cells of peritubular capillary network of kidney, hepatocytes
Thrombopoietin	Enhances mitosis, differentiation of CFU-Meg and megakaryoblasts	Not known

Modified with permission from Gartner LP, Hiatt JL: *Color Textbook of Histology*, 2nd ed. Philadelphia, Saunders, 2001.

CFU, colony-forming unit; CSF, colony-stimulating factor; CTL, cytotoxic lymphocyte; Eo, eosinophil; G, granulocyte; GM, granulocyte-monocyte; IL, interleukin; Ly, lymphocyte; M, monocyte; Meg, megakaryocyte; NK, natural killer; S, spleen.

F. Platelet formation begins with the progenitor **CFU-Meg**, which arises from CFU-GEMM and involves a single precursor cell (the **megakaryoblast**), and the mature **megakaryocyte**, which remains in the bone marrow and sheds platelets.

1. Megakaryoblasts

- These large cells (25–40 μm in diameter) have a single large nucleus that may be indented or lobed and displays a fine chromatin network.
- Their basophilic, nongranular cytoplasm contains large mitochondria, many polysomes, some RER, and a large Golgi complex.
- They divide endomitotically (i.e., no daughter cells are formed) and enlarge; the ploidy of the nucleus increases to as much as 64 N, giving rise to megakaryocytes.

2. Megakaryocytes

- These extremely large cells (40–100 μm in diameter), have a single large **polyploid** nucleus that is highly indented (Figure 10.2).

- b. They possess a well-developed Golgi complex associated with the formation of α -granules, lysosomes, and dense bodies (δ -granules); they also contain many mitochondria and an extensive RER.
- c. Megakaryocytes lie just outside the sinusoids in the bone marrow and form **platelet demarcation channels**, which fragment into proplatelets (clusters of adhering platelets) or single platelets that are released into the sinusoidal lumen.

G. Lymphocyte formation (lymphopoiesis) begins with differentiation of CFU-Ly, the lymphoid stem cell, into the **immunoincompetent** progenitor cells **CFU-LyB** and **CFU-LyT**. These **prelymphocytes** are processed and become mature immunocompetent cells.

1. B lymphocyte (B-cell) maturation

- a. Pre-B lymphocytes acquire cell surface markers, including membrane-bound **antibodies**, which confer **immunocompetence**.
- b. In mammals, B-cell maturation occurs in the bone marrow, whereas in birds, it occurs in the bursa of Fabricius (hence, **B** lymphocytes).

2. T-lymphocyte (T-cell) maturation involves migration of progenitor T lymphocytes to the **thymic cortex**, where they acquire cell surface markers, including **T-cell receptors**, which confer **immunocompetence**. Most of the newly formed T lymphocytes are destroyed in the cortex of the thymus and do not enter into circulation.

3. Mature B and T lymphocytes leave the bone marrow and thymus, respectively, and circulate to peripheral organs (e.g., the lymph nodes and spleen) to establish **clones** of immunocompetent lymphocytes (see Chapter 12).

VII. HEMOPOIETIC GROWTH FACTORS (COLONY-STIMULATING FACTORS [CSFs])

- A. Hemopoiesis** is modulated by several **growth factors** and **cytokines**, including CSFs, stem cell factor (steel factor), interleukins, and macrophage inhibiting protein- α (Table 10.7).
- B.** These factors may circulate in the bloodstream, acting as hormones, or they may act as local factors produced in the bone marrow that facilitate and stimulate formation of blood cells in their vicinity.
- C.** They act at low concentrations and bind to specific membrane receptors on single target cells.
- D.** Their various effects on target cells include control of mitotic rate, enhancement of cell survival, control of the number of times the cells divide before they differentiate, and promotion of cell differentiation.
- E. Hemopoietic stem cells** that do not contact growth factors usually enter **apoptosis** and are eliminated by **macrophages**.

Review Test

Directions: Each of the numbered items or incomplete statements in this section is followed by answers or completions of the statement. Select the ONE lettered answer that is BEST in each case.

1. Which of the following proteins associated with the erythrocyte plasma membrane is responsible for maintaining the cell's biconcave disk shape?

- (A) HbA₁
- (B) HbA₂
- (C) Porphyrin
- (D) Spectrin
- (E) α -Actinin

2. Which of the following is an immunocompetent cell?

- (A) Red blood cell
- (B) Lymphocyte
- (C) Platelet
- (D) Neutrophil
- (E) Basophil

3. Which of the following is derived from CFU-Meg?

- (A) Red blood cell
- (B) Lymphocyte
- (C) Platelet
- (D) Neutrophil
- (E) Basophil

4. Which of the following is derived from CFU-E?

- (A) Red blood cell
- (B) Lymphocyte
- (C) Platelet
- (D) Neutrophil
- (E) Basophil

5. Which of the following is derived from CFU-GM?

- (A) Red blood cell
- (B) Lymphocyte
- (C) Platelet
- (D) Neutrophil
- (E) Basophil

6. Which of the following is associated with demarcation channels?

- (A) Red blood cell
- (B) Lymphocyte
- (C) Platelet
- (D) Neutrophil
- (E) Basophil

7. Which of the following is derived from myeloblasts?

- (A) Red blood cell
- (B) Lymphocyte
- (C) Platelet
- (D) Monocyte
- (E) Basophil

8. Which one of the following cells is associated with antibody production?

- (A) Red blood cell
- (B) Lymphocyte
- (C) Monocyte
- (D) Neutrophil
- (E) Basophil

9. Which of the following possesses specific and azurophilic granules?
- (A) Red blood cell
 - (B) Lymphocyte
 - (C) Platelet
 - (D) Neutrophil
 - (E) Monocyte
10. Which of the following is derived from reticulocytes?
- (A) Red blood cell
 - (B) Lymphocyte
 - (C) Platelet
 - (D) Neutrophil
 - (E) Basophil
11. A 4-year-old boy is taken by his parents to the pediatrician because of vomiting, headaches, and tenderness in the bones of his arms and legs. On palpation, the physician notes that many lymph nodes are enlarged, as is the liver. The pediatrician should order a complete blood count in order to determine whether or not the child may have
- (A) chronic leukemia.
 - (B) infectious mononucleosis.
 - (C) von Willebrand disease.
 - (D) acute leukemia.
 - (E) pernicious anemia.

Answers and Explanations

1. **D.** Spectrin is associated with the erythrocyte cell membrane and assists in maintaining its biconcave disk shape (see Chapter 10 II B).
2. **B.** Lymphocytes are immunocompetent cells (see Chapter 10 VI G).
3. **C.** Platelets are derived from CFU-Meg (see Chapter 10 VI F).
4. **A.** Red blood cells are derived from CFU-E (see Chapter 10 VI C).
5. **D.** Neutrophils are derived from CFU-GM (see Chapter 10 VI D).
6. **C.** Platelets are derived from megakaryocytes, and those cells possess demarcation channels (see Chapter 10 VI F).
7. **E.** Basophils are derived from myeloblasts (see Chapter 10 VI D).
8. **C.** Lymphocytes and plasma cells manufacture antibodies (see Chapter 10 VI G).
9. **D.** Neutrophils possess both azurophilic and specific granules (see Chapter 10 II B 2).
10. **A.** Red blood cells are derived from reticulocytes (see Table 10.5).
11. **D.** Acute leukemia is a disease of children with symptoms that include headaches; vomiting; swollen lymph nodes, liver, and spleen; and the sensation of tenderness in bones. Chronic leukemia is a disease that usually affects adults. von Willebrand disease is a coagulation disorder and does not have the same symptoms as acute leukemia. Infectious mononucleosis affects mostly young adults of high school and college age. Pernicious anemia is caused by vitamin B deficiency, and its symptoms do not resemble those of acute leukemia (see Chapter 10 II B 2 Clinical Considerations).

I. OVERVIEW—BLOOD VASCULAR SYSTEM

The blood vascular system consists of the heart, arteries, veins, and capillaries. This system transports **oxygen and nutrients to tissues**, carries **carbon dioxide and waste products from the tissues**, and circulates **hormones** from the site of synthesis to their target cells.

- A. The **heart** is a four-chambered pump composed of two **atria** and two **ventricles** and is surrounded by a fibroserous sac called the **pericardium**.

CLINICAL CONSIDERATIONS

Tetralogy of Fallot

Tetralogy of Fallot is a **congenital malformation** consisting of a defective interventricular septum, hypertrophy of the right ventricle (due to a narrow pulmonary artery or valve), and transposed (dextroposed) aorta. It should be **repaired surgically** early in life, before the pulmonary constriction becomes exacerbated.

The heart receives **sympathetic** and **parasympathetic** nerve fibers, which **modulate the rate of the heartbeat** but do not initiate it. It also produces **atrial natriuretic peptide**, a hormone that increases secretion of sodium and water by the kidneys, inhibits renin release, and decreases blood pressure.

1. Cardiac layers

- a. **Endocardium** lines the lumen of the heart and is composed of simple squamous epithelium (**endothelium**) and a thin layer of loose connective tissue. **Subendocardium**, a connective tissue layer that contains veins, nerves, and Purkinje fibers, underlies it.
 - b. **Myocardium** consists of layers of **cardiac muscle cells** arranged in a spiral fashion about the heart's chambers and inserted into the fibrous skeleton. The myocardium contracts to propel blood into arteries for distribution to the body. Specialized cardiac muscle cells in the atria produce several peptides, including **atrial natriuretic polypeptide**, **atriopeptin**, **cardiodilatin**, and **cardionatriin**, hormones that maintain fluid and electrolyte balance and decrease blood pressure.
 - c. **Epicardium**, the outermost layer of the heart, constitutes the **visceral layer of the pericardium**. It is composed of simple squamous epithelium (**mesothelium**) on the external surface. Beneath the mesothelium lies fibroelastic connective tissue, containing nerves and the coronary vessels, and adipose tissue.
2. The **fibrous skeleton of the heart** consists of thick bundles of **collagen fibers** oriented in various directions. It also contains occasional foci of fibrocartilage.
3. **Heart valves**
- a. **Atrioventricular (AV)** valves are composed of a skeleton of fibrous connective tissue, arranged like an aponeurosis, and lined on both sides by endothelium. They are attached to the **annuli fibrosi** of the fibrous skeleton. The right AV valve is formed of

three interlocking cusps (tricuspid valve), whereas the left AV valve is formed of two interlocking cusps (bicuspid or mitral valve). These valves prevent regurgitation of ventricular blood into the atria.

- b. Semilunar valves** in the pulmonary and aortic trunks are each composed of three cusps that approximate each other as they fill with arterial blood. They are lined with endothelium on both sides separated by sparse strands of connective tissue. These valves prevent regurgitation of pulmonary and aortic blood into the respective ventricles.

CLINICAL CONSIDERATIONS

Rheumatic heart valve disease is a **sequel to childhood rheumatic fever** (subsequent to streptococcal infection), which causes scarring

of the heart valves.

1. The disease is characterized by reduced elasticity of the heart valves, making them unable to close (**incompetence**) or open (**stenosis**) properly.
2. It most commonly affects the **mitral valve**, followed by the aortic valve.

4. The **impulse-generating and impulse-conducting system** of the heart comprises several specialized structures with coordinated functions that act to **initiate and regulate the heartbeat**.

- a. The sinoatrial (SA) node**, the **pacemaker** of the heart is composed of specialized cardiac cells located within the wall of the right atrium. It **generates impulses** that initiate contraction of atrial muscle cells; which are then conducted to the AV node.
- b. The AV node** is located in the wall of the right atrium, adjacent to the tricuspid valve.
- c. The AV bundle of His** is a band of conducting tissue radiating from the AV node into the interventricular septum, where it divides into two branches and continues as Purkinje fibers.
- d. Purkinje fibers** are large, modified cardiac muscle cells (see Chapter 8 V B 9) that make contact with cardiac muscle cells at the apex of the heart via gap junctions, desmosomes, and fasciae adherentes.
- e. The autonomic nervous system** modulates the heart rate and stroke volume. **Sympathetic innervation accelerates the heart rate, whereas parasympathetic stimulation slows the heart rate.**

B. Arteries conduct blood **away from the heart** to the organs and tissues. Arterial walls are composed of three layers (tunicae): the **tunica intima** (inner), **tunica media** (middle), and **tunica adventitia** (outer). Components of these layers and variations among types of arteries are summarized in Table 11.1.

1. Types of arteries

- a. Elastic arteries (conducting arteries)** are large. They include the **aorta** and its **major branches** (Figure 11.1 and 11.2).
 - (1) Elastic arteries help **reduce changes in blood pressure** associated with the heartbeat.
 - (2) Small vessels (**vasa vasorum**) and nerves are located in their tunicae adventitia and media. The vasa vasorum vascularize the walls of the elastic arteries.
 - (3) Thick, concentric sheaths of **elastic membranes**, known as **fenestrated membranes**, are located in the tunica media.
- b. Muscular arteries (distributing arteries)** distribute blood to various organs.
 - (1) They include most of the **named** arteries of the human body.
 - (2) These medium-sized arteries are smaller than elastic arteries but larger than arterioles.
 - (3) The tunica adventitia contains vasa vasorum.
 - (4) The tunica media is thick, composed of layers of smooth muscle cells. Larger muscular arteries possess an **external elastic lamina** separating their boundary with the tunica adventitia (Figure 11.3).

table 11.1 Comparison of Tunicae in Different Types of Arteries

Tunica Components	Elastic Arteries	Muscular Arteries	Arterioles	Metarterioles
Intima				
Endothelium	+	+	+	+
Factor VIII in endothelium	+	+	+	—
Basal lamina	+	+	+	+
Subendothelial layer*	+	+	±	—
Internal elastic lamina	Incomplete	Thick, complete	Some elastic fibers	—
Media				
Fenestrated elastic membranes	40–70	—	—	—
Smooth muscle cells	Interspersed between elastic membranes	≤40 layers	1 or 2 layers	Discontinuous layer
External elastic lamina	Thin	Thick	—	—
Vasa vasorum	±	—	—	—
Adventitia				
Fibroelastic connective tissue	Thin layer	Thin layer	—	—
Loose connective tissue	—	—	+	±
Vasa vasorum	+	±	—	—
Lymphatic vessels	+	+	—	—
Nerve fibers	+	+	+	—

+, present and prominent; ±, present but not prominent; —, absent.

*In elastic arteries, the subendothelial layer is composed of loose connective tissue containing fibroblasts, collagen, and elastic fibers. In arterioles, this layer is less prominent; the connective tissue is sparse and contains a few reticular fibers.

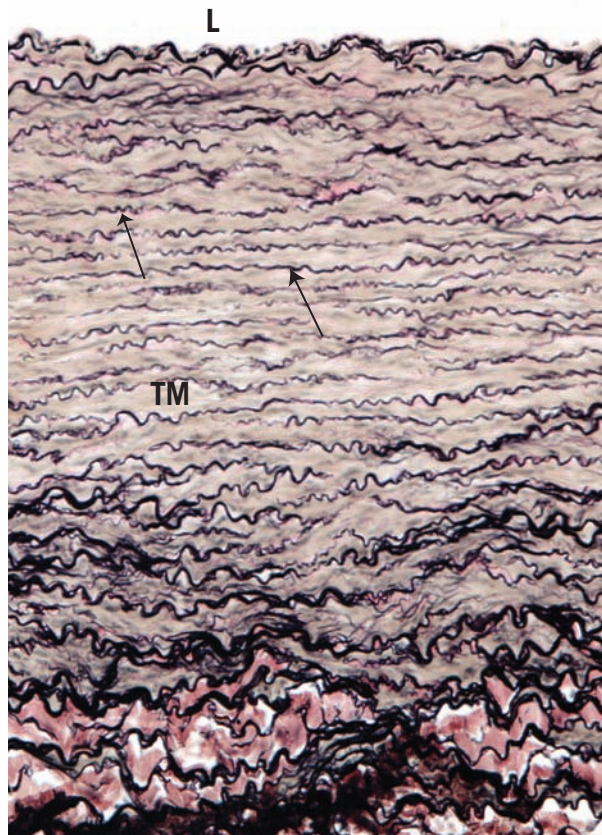

FIGURE 11.1. Light micrograph of the aorta (elastic stain) ($\times 132$). Observe the wavy elastic fibers (*arrows*) located in the tunica media (TM). Note the lumen (L) located at the top of the micrograph.

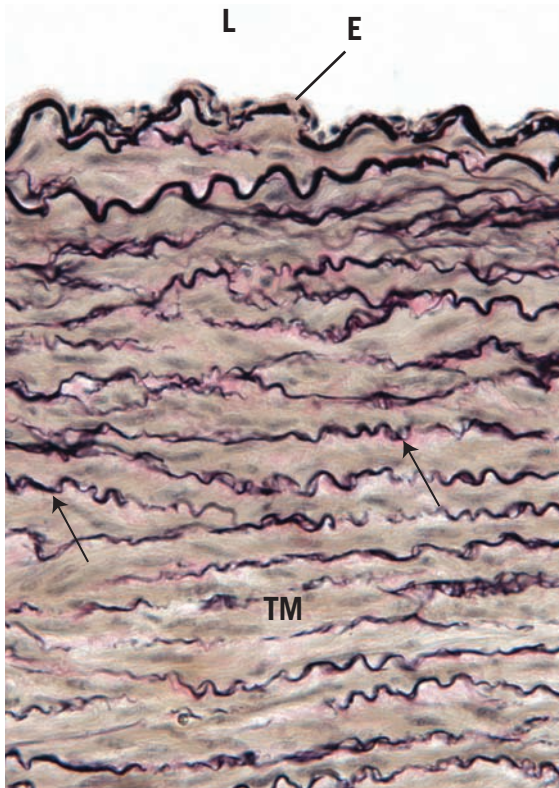

FIGURE 11.2. A light micrograph of the aorta (with elastic stain) at a higher magnification ($\times 270$). Observe the endothelial layer (E) adjacent the lumen (L). Note that the tunica media (TM) contains an abundance of elastic fibers (*arrows*).

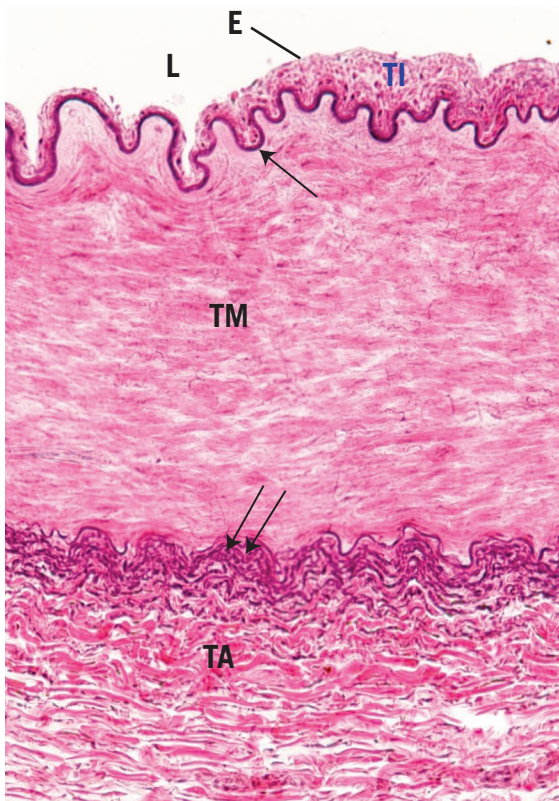

FIGURE 11.3. Light micrograph of an artery ($\times 132$). Observe the lumen (L), endothelial layer (E), internal elastic lamina (*single arrow*), tunica media (TM), external elastic lamina (*double arrows*), and tunica adventitia (TA).

- (5) The tunica intima is characterized by its endothelium and a prominent subendothelial **internal elastic lamina**.

CLINICAL CONSIDERATIONS

A. Atherosclerosis

Atherosclerosis is the most frequent cause of morbidity of the vascular diseases. It is characterized by deposits of yellowish plaques (**atheromas**) in the intima of large and medium-sized arteries. The plaques may block blood flow to the region supplied by the affected artery. Continued deposits form plaques that reduce the lumina of the vessels, and the patient may feel referred pain and pressure. Sustained narrowing results in ischemia or complete blockage, which may be fatal if untreated. Major vessels affected by atherosclerosis include terminals of the coronary arteries, larger branches of the carotid arteries, cerebral arteries, large arteries of the lower extremities, renal arteries, and mesenteric arteries. Atherosclerosis of the cerebral arteries is the major cause of stroke (brain infarct). Other atheroscleroses affect the heart (see the section on ischemic heart disease), ischemic bowel disease, and renal arterial ischemia.

B. Ischemic (coronary) heart disease

Ischemic heart disease is usually caused by **coronary atherosclerosis**, which results in decreased blood flow to the myocardium. It may result (depending on its severity) in angina pectoris, myocardial infarction, chronic ischemic cardiopathy, or sudden cardiac death. Angioplasty is the current mode of treatment for partially clogged arteries, and bypass surgery is necessary for severely clogged arteries.

- c. Arterioles regulate** blood pressure and are the terminal arterial vessels. They are the **smallest** arteries, with diameters less than 0.1 mm and a narrow lumen; their luminal diameter usually equals the wall thickness.

- (1) The tunica adventitia is scant, whereas the tunica media consists of up to two layers of smooth muscle.
- (2) The tunica intima consists of an endothelium, basal lamina, and scant connective tissue.

- d. Metarterioles** are narrow vessels arising from arterioles that give rise to **capillaries**.

- (1) They are surrounded by incomplete rings of smooth muscle cells and possess individual smooth muscle cells (**precapillary sphincters**) that surround capillaries at their origin.
- (2) Constriction of precapillary sphincters prevents blood from entering the capillary bed.

CLINICAL CONSIDERATIONS

Arteriosclerosis

Arteriosclerosis is characterized by rigidity and hyaline thickening of the blood vessel walls. It may involve the media of medium-sized arteries and eventual calcification in the media. Hyaline thickening usually attacks small arteries and arterioles in the kidneys and is usually associated with hypertension and diabetes mellitus.

- 2. Vasoconstriction** primarily involves **arterioles** and reduces blood flow to a local region. Vasoconstriction is stimulated by **sympathetic nerve fibers** (see Chapter 9 IX B) via vasomotor nerves. These nerves do not synapse on the muscle cells of the tunica media; rather they discharge the neurotransmitter norepinephrine that diffuses throughout the muscle layer and induces contraction of cells via gap junctions that reduce luminal diameter.

3. **Vasodilation** is accomplished by **parasympathetic nerve fibers** as follows:
 - a. Acetylcholine released from these nerve terminals stimulates the endothelium to release **nitric oxide**, previously known as endothelial-derived relaxing factor (EDRF).
 - b. **Nitric oxide** diffuses to smooth muscle cells in the vessel wall and activates their cyclic guanosine monophosphate (cGMP) system, resulting in relaxation, which dilates the lumen.

CLINICAL CONSIDERATIONS

Aneurysm is a **ballooning out of an artery**.

1. An aneurysm occurs because of a weakness in the arterial or venous wall, which may result in rupture. Arterial aneurysms may result from age-related displacement of elastic fibers by collagen.
2. Aneurysms may be associated with **atherosclerosis**, **syphilis**, and atherosclerosis, especially of the abdominal aorta or genetic connective tissue disorders, such as Marfan syndrome or Ehlers–Danlos syndrome (see Chapter 4 IV, Clinical Considerations).
3. Dissecting aneurysms are most often located in the ascending aorta and are represented by a longitudinal tear in the wall characterized by tearing of the elastic and muscular tissues, resulting in rupture into the pericardial sac.
4. These conditions can be life-threatening because a weakness in an arterial wall may cause the artery to burst.

C. Capillaries are small vessels (about 8–10 μm in diameter and usually less than 1 mm long). Capillaries exhibit **selective permeability**, permitting the exchange of oxygen, carbon dioxide, metabolites, nutrients, metabolic wastes, signaling molecules, hormones, and other substances between the blood and tissues. They form **capillary beds** interposed between arterioles and venules.

1. **Capillary endothelial cells—General features.** Capillaries consist of a **single layer of endothelial cells** arranged as a continuum to form a cylinder, which is surrounded by a basal lamina and occasional **pericytes** (see Chapter 6 III B). Endothelial cells
 - a. are nucleated, polygonal cells with an attenuated cytoplasm.
 - b. possess a Golgi complex, ribosomes, mitochondria, and some rough endoplasmic reticulum (RER).
 - c. contain intermediate filaments of **desmin**, **vimentin**, or both in the perinuclear zone; these filaments have a supportive function.
 - d. generally are joined by **fasciae occludentes** (tight junctions); some desmosomes and gap junctions also are present. Characteristically, they contain pinocytotic vesicles.
 - e. luminal diameter sometimes accommodates only one red blood cell at a time.
2. **Classification of capillaries.** There are three types of capillaries depending on the structure of their endothelial cells and the continuity of the basal lamina (Figure 11.4).
 - a. **Continuous (somatic) capillaries** contain numerous **pinocytotic vesicles** except in the central nervous system (CNS), where they contain only a limited number of pinocytotic vesicles (a property that is partly responsible for the blood–brain barrier).
 - (1) Continuous capillaries lack fenestrae and have a **continuous** basal lamina.
 - (2) They are located in nervous tissue, muscle, connective tissue, exocrine glands, and the lungs.
 - b. **Fenestrated (visceral) capillaries** are formed from endothelial cells that are perforated with **fenestrae**. These openings are 60 to 80 nm in diameter and are **bridged by a diaphragm** thinner than a cell membrane; in the renal glomerulus, the fenestrae are larger and lack a diaphragm.
 - (1) Fenestrated capillaries have a **continuous** basal lamina and few pinocytotic vesicles.
 - (2) They are located in endocrine glands, the intestine, the pancreas, and the glomeruli of kidneys.



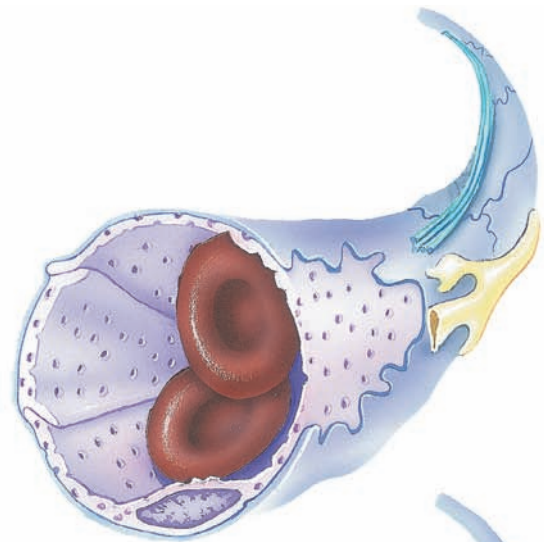

Continuous Capillary



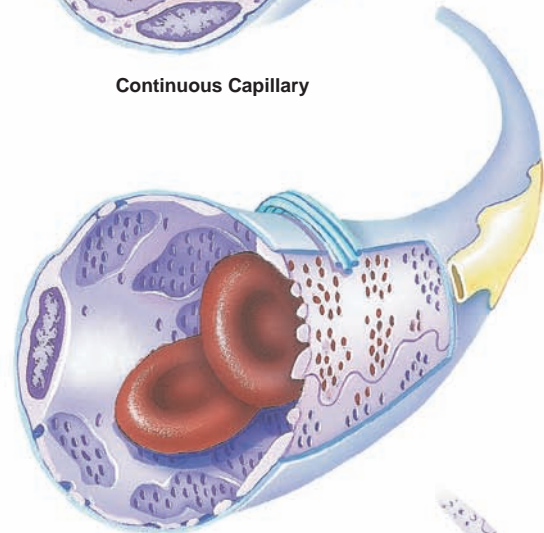

Fenestrated Capillary



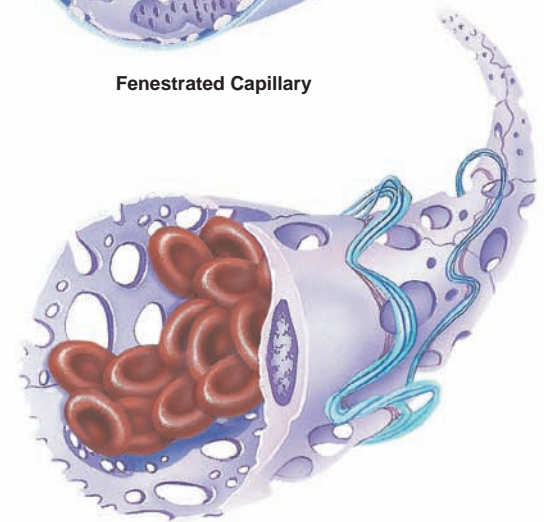

Sinusoidal (Discontinuous) Capillary

Capillaries consists of a simple squamous epithelium rolled into a narrow cylinder 8–10 μm in diameter. **Continuous (somatic) capillaries** have no fenestrae; material transverse the endothelial cell in either direction via **pinocytotic vesicles**. **Fenestrated (visceral) capillaries** are characterized by the presence of perforations, **fenestrae**, 60–80 μm in diameter, which may or may not be bridged by a diaphragm. **Sinusoidal capillaries** have a large lumen (30–40 μm in diameter), possess numerous fenestrae, have discontinuous basal lamina, and lack pinocytotic vesicles. Frequently, adjacent endothelial cells of sinusoidal capillaries overlap one another in an incomplete fashion.

FIGURE 11.4. The three types of capillaries. (Reprinted with permission from Gartner LP, Hiatt JL: *Color Atlas of Histology*. Baltimore, Lippincott Williams & Wilkins, 2009, p 163.)

- c. Sinusoidal capillaries** possess many large **fenestrae that lack diaphragms**.
- (1) Sinusoidal capillaries are 30 to 40 μm in diameter, much larger than continuous and fenestrated capillaries.
 - (2) Sinusoidal capillaries have a **discontinuous** basal lamina and lack pinocytotic vesicles.
 - (3) Gaps may be present at the cell junctions, permitting leakage between endothelial cells.
 - (4) They are located in the liver, spleen, bone marrow, lymph nodes, and adrenal cortex.
- 3. Permeability of capillaries** is dependent on the morphology of their endothelial cells and on the size, charge, and shape of the traversing molecules. Permeability is altered during the inflammatory response by **histamine** and **bradykinin**.
- a. Some substances **diffuse**, whereas others are **actively transported** across the plasma membrane of capillary endothelial cells.
 - b. Other substances move across capillary walls via **small pores** (intercellular junctions) or **large pores** (fenestrae and pinocytotic vesicles).
 - c. **Leukocytes** leave the bloodstream to enter the tissue spaces by penetrating intercellular junctions. This process is called **diapedesis**.
- 4. Metabolic functions of capillaries** are carried out by the endothelial cells and include the following:
- a. **Conversion** of inactive angiotensin I to active angiotensin II (especially in the lung). This powerful vasoconstrictor stimulates secretion of aldosterone, a hormone that promotes water retention.
 - b. **Deactivation** of various pharmacologically active substances (e.g., bradykinin, serotonin, thrombin, norepinephrine, prostaglandins).
 - c. **Breakdown of lipoproteins** to yield triglycerides and cholesterol.
 - d. **Release of prostacyclin**, a potent vasodilator and inhibitor of intravascular platelet aggregation.
 - e. **Release** of relaxing factor (**nitrous oxide**) and contraction factor (**endothelin 1**).
 - f. **Regulation** of transendothelial migration of inflammatory cells (**neutrophils**).
 - g. **Release** of tissue factors responsible for blood coagulation.
- 5. Blood flow to capillary beds** occurs either from **metarterioles** (with precapillary sphincters) or from **terminal arterioles** (Figure 11.5).

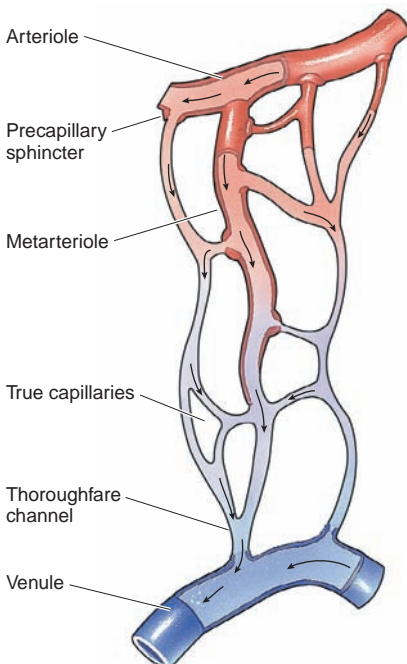

FIGURE 11.5. Blood flow to capillary beds. Some capillary beds, such as those of the skin, can be bypassed under certain circumstances. One method of controlling blood flow is the use of **central channels** that convey blood from an arteriole to a venule. The proximal half of the central channel is a **metarteriole**, a vessel with an incomplete smooth muscle coat. Flow of blood into each capillary that arises from the metarteriole is controlled by a smooth muscle cell, the **precapillary sphincter**. The distal half of the central channel is the **thoroughfare channel**, which has no smooth muscle cells and which accepts blood from the capillary bed. If the capillary bed is to be bypassed, the precapillary sphincters contract, preventing blood flow into the capillary bed, and the blood goes directly into the venule. (Reprinted with permission from Gartner LP, Hiatt JL: *Color Atlas of Histology*, 5th ed. Baltimore, Lippincott Williams & Wilkins, 2009, Graphic 8-2, p 163.)

- a. **Central channels** are vessels that traverse a capillary bed and connect arterioles to small venules. Their proximal portion is the **metarteriole** (possessing precapillary sphincters), and their distal portion is the **thoroughfare channel** (with no precapillary sphincter).
- b. Metarterioles supply blood to the capillary bed, whereas thoroughfare channels receive blood from capillary beds.

6. Bypassing a capillary bed

- a. **Contraction of precapillary sphincters** forces the blood flow from the **metarteriole** directly into the **thoroughfare channel**, thus bypassing the capillary bed and draining into a postcapillary venule.
- b. **AV anastomoses** are small vessels that directly connect arterioles to venules, bypassing the capillary bed. They function in **thermoregulation**, especially in the skin where they are abundant. These anastomoses also control blood pressure and flow.

D. Veins conduct blood away from the organs and tissues and return it **to the heart**. Veins contain about 70% of the body's total blood volume at any given time. Their walls are composed of three layers: the **tunica intima** (inner), **tunica media** (middle), and **tunica adventitia** (outer), the thickest and most prominent. Vasa vasorum are more numerous in veins than arteries. A distinct internal elastic lamina is also absent in veins. The components of these layers and the variations among different types of veins are summarized in Table 11.2.

1. **Comparison with arteries.** Veins have thinner walls and larger, more irregular lumina than the companion arteries. They may have valves in their lumina that prevent retrograde flow of the blood (Figure 11.6).
2. **Types of veins**
 - a. **Large veins** include the vena cava and pulmonary veins. These veins possess **cardiac muscle** in the tunica adventitia for a short distance as they enter the heart. This layer also contains vasa vasorum and nerves.
 - b. **Small and medium-sized veins** include the external jugular vein. These veins have a diameter of 1 to 9 mm.
 - c. **Venules** have a diameter of 0.2 to 1 mm and are involved in **exchange of metabolites** with tissues and in **diapedesis** (exiting of blood cells through vessel walls).

CLINICAL CONSIDERATIONS

Varicose veins are abnormally tortuous **dilated veins**, usually of the **leg**.

1. They are caused by a decline in muscle tone, degenerative alteration of the vessel wall, and valvular incompetence. They generally occur in older people, being most prevalent in women. Pregnant women are also susceptible to varicose veins.
2. When they occur in the region of the anorectal junction, they are known as **hemorrhoids**.

table 11.2 Comparison of Tunicae in Different Types of Veins

Tunica Components	Large Veins	Medium and Small Veins	Venules
Intima			
Endothelium	+	+	+
Basal lamina	+	+	+
Valves	In some	In some	—
Subendothelial layer	+	+	—
Media			
Connective tissue	+	Reticular, elastic fibers	±
Smooth muscle cells	+	+	±
Adventitia			
Smooth muscle cells	Longitudinal bundles	—	—
Collagen layers with fibroblasts	+	+	+

+, present and prominent; ±, present but not prominent; —, absent.

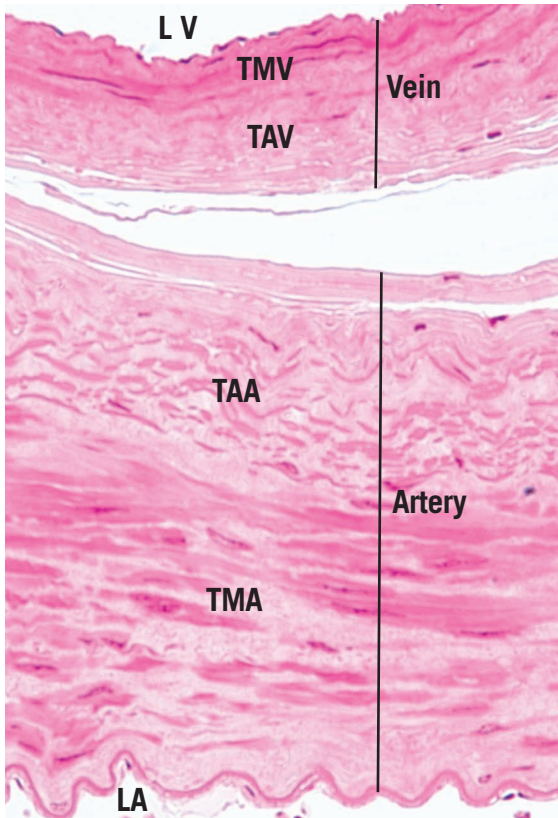

FIGURE 11.6. Light micrograph of an artery and vein ($\times 270$). Vein—lumen (LV), tunica media (TMV), and tunica adventitia (TAV). Artery—tunica adventitia (TAA), tunica media (TMA), and lumen (LA).

E. Specialized sensory mechanisms within arteries include three types of sensors: the **carotid sinus**, **carotid body**, and the **aortic bodies**.

1. **Carotid sinus** is a **baroreceptor** in the wall of the internal carotid artery just as it begins at the common carotid artery. Sensory endings of the glossopharyngeal nerve embedded with the wall of the artery are sensitive to changes in pressure that distend the vessel, thus initiating a signal to the vasomotor center of the brain. The resultant response triggers adjustments to the tension on the arterial wall via the smooth muscles of the tunica media, effecting changes in blood pressure.
2. **Carotid body** is a **chemoreceptor** at the bifurcation of the common carotid artery. Specialized nerve endings of the vagus and glossopharyngeal cranial nerves are sensitive to oxygen and carbon dioxide levels as well as H^+ concentration. Glomus (type I) cells and sheath (type II) cells, which envelop the glomus cells, constitute the parenchyma. Nerve endings lose their Schwann cells upon entering the parenchyma, becoming covered instead by sheath cells. Impulses are shuttled to the brain by these two cranial nerves for processing.
3. **Aortic bodies** are located in the wall of the arch of the aorta at the junction of the common carotid and subclavian arteries. Their structure and function are similar to those of the carotid body.
4. **Hormonal control of low blood pressure starts with the kidney:**
 - a. **Kidney produces renin**
 - b. **Renin cleaves angiotensinogen circulating in the blood, forming angiotensin I, a mild vasoconstrictor.**
 - c. **Angiotensin I is converted into angiotensin II** by angiotensin-converting enzyme (ACE), located on the luminal plasmalemmas of capillary endothelia (especially capillaries of the lungs).

- d. Angiotensin II, a potent vasoconstrictor, causes the walls of arterioles to contract, which raises blood pressure.
- e. Antidiuretic hormone (ADH), or vasopressin, secreted by the pituitary gland, is another potent vasoconstrictor employed after severe hemorrhage.

II. OVERVIEW—LYMPHATIC VASCULAR SYSTEM

This system consists of peripheral lymphatic capillaries, lymphatic vessels of gradually increasing size, and lymphatic ducts. The lymphatic vascular system **collects excess tissue fluid (lymph) and returns it to the venous portion of the cardiovascular system**. It drains most tissues with the exception of the nervous system and bone marrow.

- A. Lymphatic capillaries** are thin-walled vessels that begin as **blind-ended channels** (e.g., **lacteals**) adjacent to capillary beds where they collect lymph.
1. They are composed of a single layer of **attenuated endothelial cells** that lack fenestrae and fasciae occludentes. They possess a sparse basal lamina.
 2. Lymph enters these leaky capillaries via spaces between overlapping endothelial cells.
 3. Small lymphatic anchoring filaments between the surrounding connective tissue and the abluminal plasma membrane assist in maintaining luminal patency in these delicate vessels.
- B. Large lymphatic vessels** possess valves and are similar in structure to small veins, except that they have larger lumina and thinner walls.
1. Lymph nodes that filter the lymph are interposed along their routes.
 2. These vessels converge to form the **thoracic duct** and **right lymphatic duct**. The thoracic duct empties into the venous system at the junction of the left internal jugular vein with the subclavian vein, whereas the right lymphatic duct empties into the venous system at a similar location on the right side of the neck.

CLINICAL CONSIDERATIONS

Edema is a pathologic process resulting in an **increased volume of tissue fluid**.

Edema may be caused by venous obstruction or decreased venous blood flow (as in congestive heart failure), increased capillary permeability (due to injury), starvation, excessive release of histamine, and obstruction of lymphatic vessels. It is common during pregnancy and in older persons. Edema that is responsive to localized pressure (i.e., depressions persist after release of pressure) is called **pitting edema**. Edema can be a symptom of a serious underlying disorder including heart disease, liver disease, or diseases of the thyroid, lymphatic system or the kidneys, with serious consequences.

Review Test

Directions: Each of the numbered items or incomplete statements in this section is followed by answers or completions of the statement. Select the ONE lettered answer that is BEST in each case.

1. The epicardium is one of the three layers of the heart. It is
 - (A) continuous with the endocardium.
 - (B) also known as the visceral pericardium.
 - (C) composed of modified cardiac muscle cells.
 - (D) capable of increasing intraventricular pressure.
 - (E) capable of decreasing the rate of contraction.
2. The atrial muscle of the heart produces a hormone that
 - (A) decreases blood pressure.
 - (B) increases blood pressure.
 - (C) causes vasoconstriction.
 - (D) facilitates the release of renin.
 - (E) facilitates sodium resorption in the kidneys.
3. The generation of impulses in the normal heart is the responsibility of which of the following structures?
 - (A) Atrioventricular (AV) node
 - (B) AV bundle of His
 - (C) Sympathetic nerves
 - (D) Sinoatrial (SA) node
 - (E) Purkinje fibers
4. Metarterioles, vessels interposed between arterioles and capillary beds,
 - (A) function to control blood flow into arterioles.
 - (B) possess a complete layer of smooth muscle cells in their tunica media.
 - (C) possess precapillary sphincters.
 - (D) receive blood from thoroughfare channels.
 - (E) possess valves to regulate the direction of blood flow.
5. Which of the following statements concerning innervation of blood vessels is true?
 - (A) Vasoconstriction is controlled by parasympathetic nerve fibers.
 - (B) Acetylcholine acts directly on smooth muscle cells.
 - (C) Acetylcholine acts directly on endothelial cells.
 - (D) Vasodilation is controlled by sympathetic nerve fibers.
 - (E) Nitric oxide acts as a vasoconstrictor.
6. Which of the following characteristics distinguishes somatic capillaries from visceral capillaries?
 - (A) Presence or absence of fenestrae
 - (B) Size of the lumen
 - (C) Thickness of the vessel wall
 - (D) Presence or absence of pericytes
 - (E) Thickness of the basal lamina
7. The blood–brain barrier is thought to exist because capillaries in the central nervous system have which of the following characteristics?
 - (A) Discontinuous basal lamina
 - (B) Fenestrae with diaphragms
 - (C) Fenestrae without diaphragms
 - (D) A few pinocytotic vesicles
 - (E) No basement membrane
8. Which of the following statements about healthy, intact capillaries is true?
 - (A) They control blood pressure.
 - (B) They are lined by a simple columnar epithelium.
 - (C) They have a smooth muscle coat.
 - (D) They inhibit clot formation.
 - (E) Satellite cells share their basal lamina.

9. A patient complains of shortness of breath even after only mild exercise. She states that she has had this condition for 2 years but recently has noticed that it has become more pronounced. Her medical history indicates that she had rheumatic fever when she was a child. Auscultation indicates an enlarged heart. What may the physician expect to find with other diagnostic tests?
- (A) Mitral valve stenosis
 - (B) Tetralogy of Fallot
 - (C) Pulmonary artery aneurysm
 - (D) Coronary heart disease
 - (E) Ischemic heart disease
10. Diagnostic tests for ischemic heart disease usually reveal
- (A) malformed heart valves.
 - (B) atherosclerosis of coronary arteries.
 - (C) irregular heartbeat.
 - (D) faulty SA valve.
 - (E) arteriosclerosis of coronary arteries.
11. Vasa vasorum function in a way that is similar to
- (A) AV valves.
 - (B) semilunar valves.
 - (C) coronary arteries.
 - (D) elastic arteries.
 - (E) metarterioles.
12. Which one of the following possesses a distinct internal elastic lamina?
- (A) Capillary
 - (B) Metarteriole
 - (C) Arteriole
 - (D) Muscular artery
 - (E) Vein
13. Ischemic heart disease is the usual sequel to
- (A) arteriosclerosis.
 - (B) abdominal aortic aneurysm.
 - (C) rheumatic fever.
 - (D) varicose veins.
 - (E) atherosclerosis.

Answers and Explanations

1. **B.** The pericardium is a fibroserous sac that encloses the heart. The innermost layer of the pericardium, the epicardium, is also known as the visceral pericardium (see Chapter 11 I A 1).
2. **A.** Atrial natriuretic peptide, which decreases blood pressure, is produced mainly by cardiac muscle cells of the right atrium. It inhibits the release of renin and causes the kidneys to decrease the resorption of sodium and water (see Chapter 11 I A 1 b).
3. **D.** Impulses are generated in the sinoatrial node, which is the pacemaker of the heart. They are then conducted to the atrioventricular (AV) node. The bundle of His and Purkinje fibers conduct impulses from the AV node to the cardiac muscle cells of the ventricles. Sympathetic nerves can increase the rate of the heartbeat but do not originate it (see Chapter 11 I A 4 a).
4. **C.** The proximal portion of a central channel is known as a metarteriole, whereas its distal portion is the thoroughfare channel. Blood from metarterioles may enter the capillary bed if their precapillary sphincters are relaxed. If the precapillary sphincters of metarterioles are constricted, blood bypasses the capillary bed and flows directly into thoroughfare channels and from there into a venule (see Chapter 11 I B 1 d).
5. **C.** Acetylcholine stimulates the endothelial cells of a vessel to release nitric oxide (endothelial-derived relaxing factor), which causes relaxation of smooth muscle cells. Thus, acetylcholine does not act directly on smooth muscle cells (see Chapter 11 I B 2).
6. **A.** Somatic (continuous) capillaries lack fenestrae, whereas visceral (fenestrated) capillaries are characterized by their presence. Both types of capillary possess a continuous basal lamina and are surrounded by occasional pericytes (see Chapter 11 I C 2).
7. **D.** Capillaries in the central nervous system are of the continuous type and thus lack fenestrae but have a continuous basal lamina. In contrast to continuous capillaries in other parts of the body, they contain only a few pinocytic vesicles; this characteristic is thought to be partly responsible for the blood–brain barrier (see Chapter 11 I C 2).
8. **D.** The smooth endothelial lining of intact, healthy capillaries inhibits clot formation. Capillaries do not control blood pressure (see Chapter 11 I C 2).
9. **A.** A person who has had rheumatic fever as a child may develop heart valve disease later in life. Although the mitral valve is the one most commonly affected, the other valves may also be involved. The mitral valve becomes inflamed, fibrotic, and eventually incompetent or stenotic. This condition leads to respiratory hypertension and edema, which restricts respiratory function. The key is a history of rheumatic fever, because those individuals are predisposed to developing heart valve diseases (see Chapter 11 I A 3 Clinical Considerations).
10. **B.** Diagnostic tests for ischemic heart disease reveal atherosclerosis of the coronary vessels. Over time, excessive plaque composed of cholesterol and fats is layered beneath the intima of these vessels, thus restricting blood flow to the myocardium of the heart, leading to angina pectoris, an infarction, or perhaps sudden death (see Chapter 11 I B 1 Clinical Considerations).
11. **C.** Vasa vasorum are the small blood vessels that serve the walls of elastic and muscular arteries with oxygen and nutrients just as the coronary arteries provide for the walls of the heart (see Chapter 11 I B 1).

12. **D.** The muscular artery possesses a distinct internal elastic lamina. Elastic arteries possess an incomplete internal elastic lamina, whereas capillaries, arterioles, metarterioles and veins do not possess an internal elastic lamina (see Table 11.1 and Chapter 11 I D).
13. **E.** Ischemic heart disease is usually caused by coronary atherosclerosis, resulting in decreased blood flow to the myocardium. It may develop into angina pectoris, myocardial infarction, chronic ischemic cardiopathy, or sudden cardiac death. On the other hand, arteriosclerosis (hardening of the arteries) usually attacks renal arteries and is related to hypertension and diabetes mellitus (see Chapter 11 I B Clinical Considerations).

I. OVERVIEW—THE LYMPHOID (IMMUNE) SYSTEM

- A.** The lymphoid system consists of **capsulated lymphoid tissues** (thymus, spleen, tonsils, and lymph nodes); **diffuse lymphoid tissue**; and lymphoid cells, primarily **T lymphocytes** (T cells), **B lymphocytes** (B cells), and **macrophages**.
- B.** The **immune system** has two components, the innate immune system (nonspecific) and the adaptive immune system (specific).
1. The **innate immune system** has no immunological memory; it acts rapidly, but in a non-specific manner. Its chief constituents are complement, toll-like receptors (TLRs), mast cells, eosinophils, neutrophils, macrophages, and natural killer (NK) cells. TLRs are a family of at least 14 receptors that are integral proteins located either in the cell membranes or in the cytosol of specific cells of the innate immune system. In order to perform their function, they have to pair up with another TLRs and in that fashion have key functions in the recognition of bacterial components (Table 12.1). For instance, TLR4 recognizes lipopolysaccharides of gram-negative bacteria, and TLR2 recognizes peptidoglycan of gram-positive bacteria. Some TLRs also recognize viral components. Once these receptors bind to their ligand, they cause the release of tumor necrosis factor α (TNF- α), interleukin 12 (IL-12), and other cytokines. Activation of TLRs also facilitates the induction of an adaptive immune response.
 2. The **adaptive immune system** is evolutionarily more recent than the innate immune system. It possesses four characteristics: ability to distinguish self from nonself, memory, specificity, and diversity. The cells of the adaptive immune system, namely T lymphocytes, B lymphocytes, and antigen-presenting cells (APCs), communicate with one another by the use of signaling molecules (**cytokines**), thus relaying information to each other in response to antigenic invasion.
- C.** The immune system functions primarily to defend the organism by mounting **humoral immune responses** against foreign substances (**antigens**) and **cell-mediated immune responses** against microorganisms, tumor and transplanted cells, and virus-infected cells.

CLINICAL CONSIDERATIONS

Individuals may suffer from **congenital immunodeficiency disorders**, usually a recessive X-linked genetic defect that affects males to a much greater extent than females. The most common symptoms are recurrent respiratory infections that have a tendency to progress to pneumonia, additional indicators are multiple skin and oral infections, such as yeast infections of the mouth (thrush) or of the vagina. In some cases, such as **X-linked agammaglobulinemia**, B lymphocytes do not develop, resulting in scarcity of plasma cells and consequently lack of immunoglobulin production.

table 12.1 Toll-Like Receptors

Location	Receptor Pair	Function
In cell plasmalemma	TLR1–TLR2	Binds to proteins of parasites and to lipoproteins of bacteria
	TLR2–TLR6	Binds to lipoteichoic acid of gram-positive bacteria and to zymosan of fungi
	TLR4–TLR4	Binds to lipopolysaccharides (lipoglycans) of the outer membrane of gram-negative bacteria
	TLR5–?* TLR11–?*	Binds to flagellin, the chief component of bacterial flagella Recognizes the sporozoan <i>Toxoplasmosis gondii</i>
	TLR3–?* TLR7–?* TLR8–?* TLR9–?* TLR10–?*	Binds to double-stranded RNA of viruses Binds to single stranded RNA of viruses Binds to single stranded RNA of viruses Binds to DNA of bacteria and viruses Unknown
Cytosol		
Unknown	TLR12–?* TLR13–?* TLR15–?*	Unknown Unknown Unknown

DNA, deoxyribonucleic acid; RNA, ribonucleic acid; TLR, toll-like receptor.

*Currently, TLR partner is unknown.

II. CELLS OF THE IMMUNE SYSTEM

A. Overview—Cells of the immune system

- Cells of the immune system include **clones of T and B lymphocytes**. A clone is a small number of **identical** cells that can recognize and respond to a single or a small group of related antigenic determinants (**epitopes**). Exposure to antigen and one or more **cytokines** induces **activation** of resting T and B cells, leading to their proliferation and differentiation into **effector cells** (Figure 12.1).
- APCs** (e.g., macrophages, lymphoid dendritic cells, Langerhans cells, follicular dendritic cells, M cells, and B cells), **mast cells**, and **granulocytes** are also cells of the immune system (see Chapter 6 III D and H).¹

B. T lymphocytes

1. Overview—T lymphocytes

- T lymphocytes include several functionally distinct subtypes and are responsible for **cell-mediated immune responses**. They assist B cells in developing humoral responses to **thymic-dependent antigens**.
 - T-cell receptors** (TCRs) are present on the surfaces of T lymphocytes. TCRs recognize only **protein** antigens.
 - Because they recognize only **epitopes** that are bound to **major histocompatibility complex (MHC) molecules** on the surface of APCs, T cells are **MHC restricted**.
- Maturation of T lymphocytes** occurs in the thymus and involves the following events:
 - Immunoincompetent progenitor T lymphocytes migrate from the bone marrow to the thymus. Once in the thymus, they are also referred to as **thymocytes**.
 - Within the thymic **cortex**, thymocytes undergo **gene rearrangements** and begin to express antigen-specific TCRs, which are integral membrane proteins. Thus, the cells become **immunocompetent**.

¹Although B cells can present epitopes to T cells and are thus antigen-presenting cells, their role in this function is probably limited to the secondary (anamnestic) immune response rather than the primary immune response.

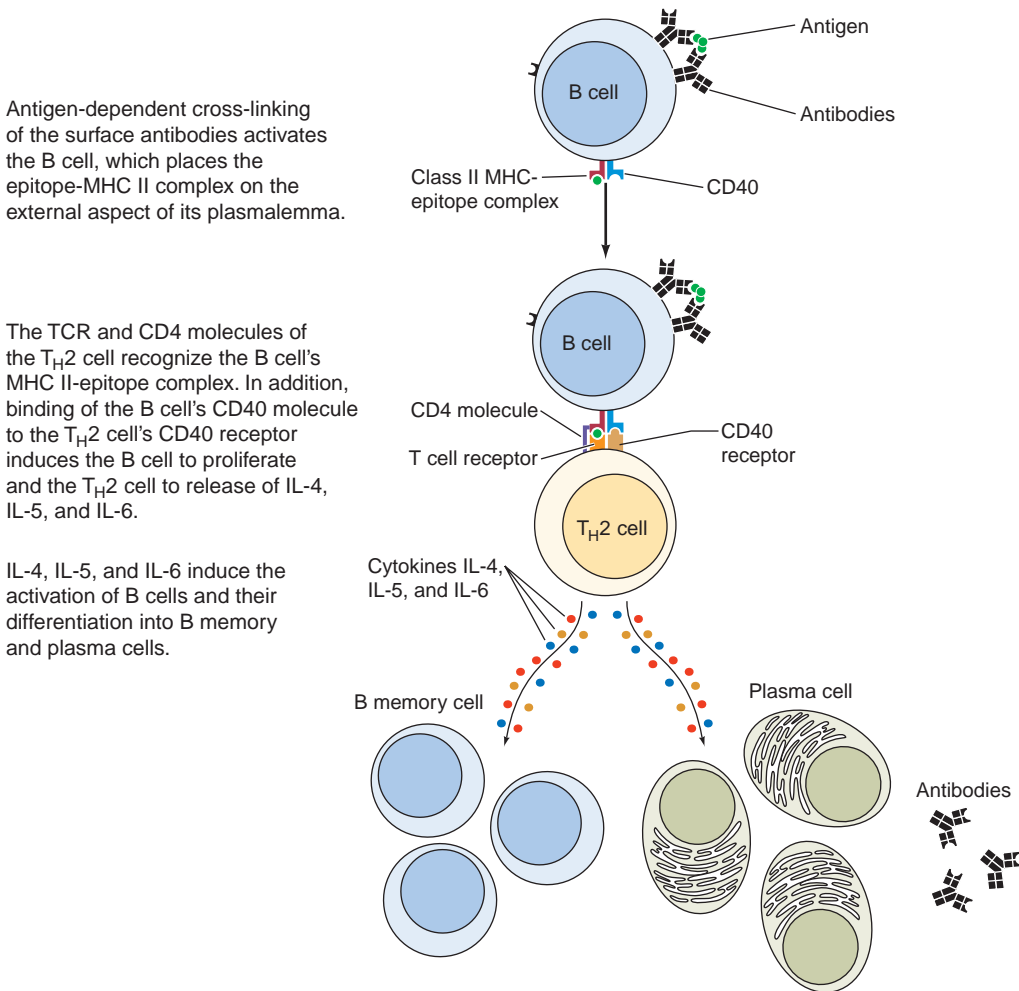

FIGURE 12.1. Schematic overview of the interactions among the various cells of the immune system. **(A)** Thymic-dependent antigen-induced B memory and plasma cell formation. (*continued*)

- c. Cortical T cells express thymus-induced **CD (cluster of differentiation) markers** (CD2, CD3, CD4, CD8, and CD28) on their surfaces.
 - d. In the thymic **medulla**, some thymocytes lose CD4 and develop into CD8⁺ cells; others lose CD8 and develop into CD4⁺ cells.
- 3. T lymphocyte subtypes.** There are three types of T cells: naïve, memory, and effector T cells. Some have a number of subtypes.
- a. **Naïve T cells** are immunologically competent cells that have not as yet been activated but possess CD45RA surface markers. Once activated, they undergo cell division and form both memory T cells and effector T cells.
 - b. **Memory T cells**, derived from naïve T cells, possess CD45RO surface molecules. There are two classes of cells, central memory T cells (CR7⁺) and effector memory T cells (CR7⁻).
- (1) Central memory T cells (**TCMs**) reside in the paracortex of lymph nodes. If they interact with an epitope that they recognize when APCs present it to them, they cause the APC to release IL-12, which induces TCMs to undergo cell division, and the newly formed cells differentiate into effector T memory cells.
 - (2) Effector T memory cells migrate to inflammatory sites, where they undergo cell division and form **effector T cells**.

The TCR and CD4 molecule of the T_H1 cell binds to the epitope and the MHC II of the APC, respectively. The binding induces the APC to express B7 molecules on its plasmalemma, which then binds to the CD28 molecule of the T_H1 cell, inducing that cell to release IL-2.

The same APC expresses the MHC I-epitope complex, which is recognized by the CD8 molecule and the TCR of the CTL. In addition, the CD28 molecule of the CTL binds with the B7 molecule on the APC plasmalemma. These interactions induce the expression of IL-2 receptors on the CTL plasma membrane. Binding of IL-2 (released by the T_H1 cell) to the IL-2 receptors of the CTL induces that cell to proliferate.

The plasmalemma of virally transformed cells expresses MHC I-epitope complex, which is recognized by the CD8 molecule and TCR of the newly formed cytotoxic T lymphocytes. The binding of the CTL induces these cells to secrete perforins and fragmentins. The former assemble to form pores in the plasma membrane of the transformed cell, and fragmentin drives the transformed cell into apoptosis.

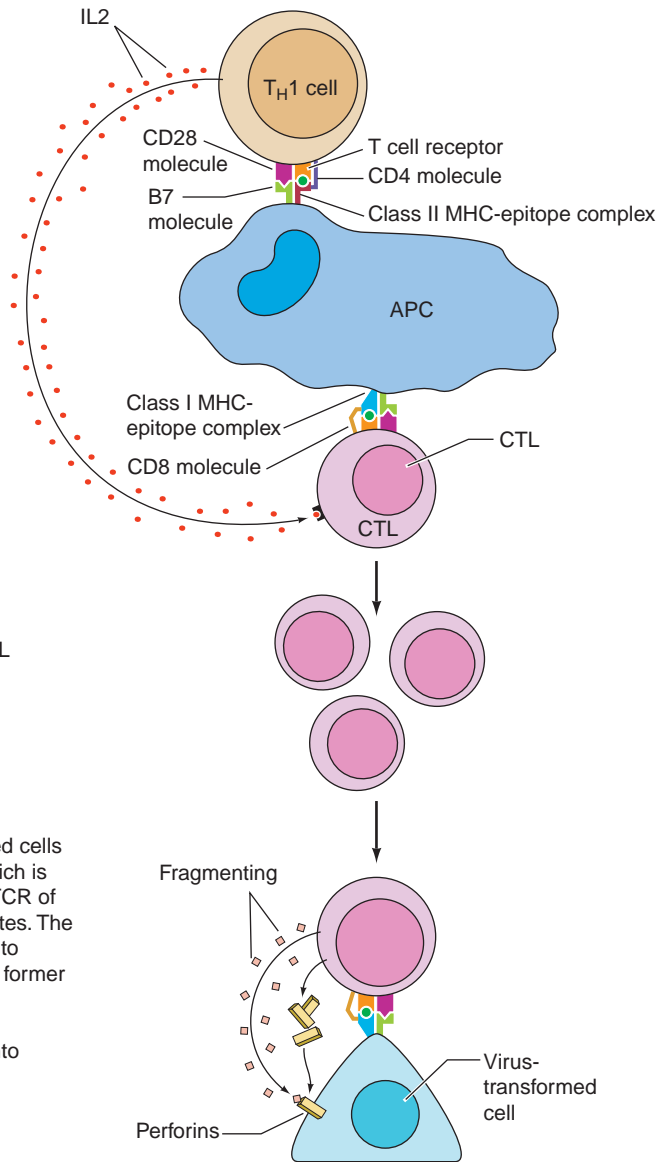

FIGURE 12.1. (Continued) (B) Cytotoxic T lymphocyte activation and cell killing. (continued)

c. Effector T cells are derived from effector T memory cells and are capable of initiating an immune response. The subtypes of effector T cells are T helper cells, cytotoxic T lymphocytes (CTLs, T killer cells), and regulatory T cells (T reg cells)

(1) T helper (T_H0 , T_H1 , T_H2 , and T_H17) cells are **CD4+** cells. After activation, these cells synthesize and release numerous growth factors known as **cytokines (lymphokines)**. T_H0 cells differentiate into the other three T helper cells. T_H1 cells regulate responses against viral or bacterial invasions and instruct macrophages in killing bacteria, T_H2 cells regulate humoral responses against parasitic or mucosal attacks, and T_H17 cells manufacture and release IL-17, which recruits neutrophils and enhances their bactericidal activities.

(a) The cytokines **IL-4**, **IL-5**, and **IL-6** released by T_H2 cells induce B cells to proliferate and mature and thus respond to an antigenic stimulus, whereas **IL-10**

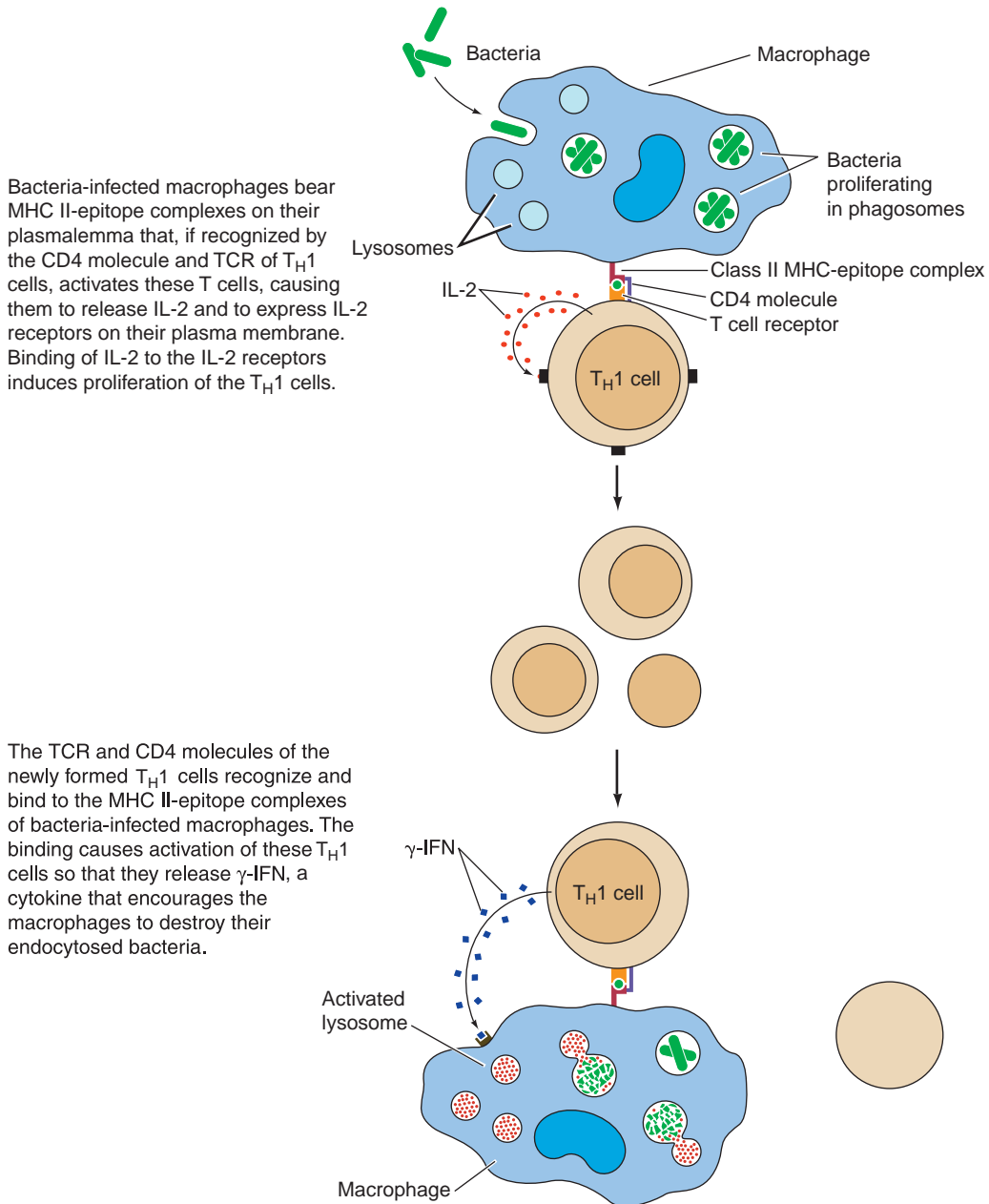

FIGURE 12.1. (Continued) (C) Macrophage activation by T_H1 cells. IL, interleukin; MHC, major histocompatibility complex; TCR, T-cell receptors; APC, antigen-presenting cell; CTL, cytotoxic T lymphocyte; IFN, interferon. (Adapted with permission from Gartner LP, Hiatt JL: *Color Textbook of Histology*, 2nd ed. Philadelphia, WB Saunders, 2001, p 282–284.)

inhibits the formation of T_H1 cells, **IL-9** enhances the proliferation of T_H2 cells as well as mast cell responses, and IL-13 retards T_H1 cell development and induces the development of B cells.

- (b) Other cytokines produced by T_H1 cells, such as IL-2, interferon (IFN) γ , and others, **modulate the immune response** in diverse ways (Table 12.2). Macrophages synthesize and release IL-12, which restricts the development of T_H2 cells and encourages the formation of T_H1 cells.

table 12.2 Biological Activities of Selected Cytokines in the Immune Response*

Cytokine	Secreted By	Target Cell	Action
IL-1a, IL-1b	Macrophages and epithelial cells	T cells, macrophages	Activates both T lymphocytes and macrophages
IL-2	T _H 1 cells	Activated T cells, B cells	Induces mitosis of activated T and B cells
IL-4	T _H 2 cells	B cells	Induces mitosis of B cells, their transformation into plasma cells; promotes isotype switching from IgM to IgG and IgE
IL-5	T _H 2 cells	B cells	Induces mitosis, maturation of B cells; promotes isotype switching from IgM to IgE
IL-6	Antigen-presenting cells and T _H 2 cells	T cells, activated B cells	Activates T cells, induces maturation of B cells to IgG-forming plasma cells
IL-10	T _H 2 cells	T _H 1 cells	Inhibits formation of T _H 1 cells; retards their ability to manufacture cytokines
IL-12	B cells, macrophages	NK cells, T cells	Activates NK cells, facilitates formation of T _H 1-like cells
TNF- α	Macrophage	Macrophages	Macrophages self-activate to manufacture, release IL-12
	T _H 1 cells	Activated macrophages	Promotes production of oxygen radicals facilitating bacterial killing within endosomes of activated macrophages
IFN- α	Virally attacked cells	NK cells, macrophages	Activates macrophages, NK cells
IFN- β	Virally attacked cells	NK cells, macrophages	Activates macrophages, NK cells
IFN- γ	T _H 1 cells	Macrophages, T cells	Activates cytotoxic T cells to kill altered and/or foreign cells; promotes phagocytosis by macrophages

Ig, immunoglobulin; IL, interleukin; INF, interferon; NK, natural killer; T_H, T helper; TNF, tumor necrosis factor.

*See Chapter 10 for discussion of cytokines involved in hemopoiesis.

CLINICAL CONSIDERATIONS

Acquired immunodeficiency syndrome (AIDS) is caused by infection with **human immunodeficiency virus (HIV)**, which preferentially invades T_H cells, causing a severe depression in their number and thus **suppressing both cell-mediated and humoral immune responses**.

1. AIDS is characterized by **secondary infections** by opportunistic microorganisms that cause pneumonia, toxoplasmosis, candidiasis, and other diseases.
2. It is also characterized by development of certain malignancies, such as **Kaposi sarcoma** and **non-Hodgkin lymphoma**.

- (2) T cytotoxic cells are **CD8+** cells. After priming by an antigenic stimulus via an APC, T cells are induced by **IL-2** to proliferate, forming new **CTLs**, which mediate (via **perforins** and **granzymes**) **apoptosis** of foreign cells as well as virally altered self-cells (Figure 12.1).
- (3) T reg cells (previously called T suppressor cells) are **CD4+** cells. T reg cells are of two types, natural and inducible.
 - (a) **Natural T reg cells** originate in the thymus and suppress the immune response in a non-antigen-specific manner.
 - (b) **Inducible T reg cells** (also known as **T_H3 cells**) originate outside the thymus from naïve T cells. They inhibit the formation of T_H1 cells, thus suppressing the immune response.
- (4) Natural T killer cells are similar to NK cells except that they have to go to the thymus to become immunologically competent. They are unusual in that they recognize **lipid antigens** that are presented to them by APCs in conjunction with a CD1 molecule. Natural T killer cells manufacture and secrete IL-4, IL-10, and INF- γ .

C. B lymphocytes

1. Overview—B lymphocytes

- a. B lymphocytes originate and mature into **immunocompetent** cells within the bone marrow. They are responsible for the **humoral immune response**.
 - b. Immunoglobulins (IgD and the monomeric form of IgM) are attached to the external aspect of their plasma membranes; all of the immunoglobulin molecules on a particular B cell recognize and bind to the **same antigenic determinant** (epitope).
 - c. CD40 molecules are present on their plasmalemma. They interact with CD40 receptors on T_H2 cells, causing release of cytokines that
 - (1) facilitate proliferation and transformation of B cells into B memory and plasma cells and
 - (2) inhibit T_H1 cell proliferation.
 - d. The specific cytokines that are released by T helper cells depend on the **invading pathogen**.
 - (1) IL-4 and IL-5 are released by T helper cells in response to parasitic worms causing B cells to switch to IgE formation.
 - (2) IL-6 and IFN- γ are released by T helper cells in response to bacteria and viruses in the connective tissue, causing B cells to switch to IgG formation.
 - (3) Transforming growth factor β (TGF- β) is released by T helper cells in response to the presence of bacteria and viruses on mucosal surfaces causing B cells to switch to IgA formation.
 - e. B lymphocytes can present epitopes complexed with class II human leukocyte antigen (HLA) to T_H1 cells.
 - f. When activated, B lymphocytes release **IL-12** to induce T_H1 cell formation and NK cell activation.
 - g. During a humoral immune response to an antigenic challenge, B lymphocytes proliferate and differentiate to form plasma cells and B memory cells (Figure 12.1A).
2. **Plasma cells** lack surface antibody and actively synthesize and secrete **antibody specific against the challenging antigen**.
3. **B memory cells** are **long-lived committed immunocompetent cells** that are formed during proliferation in response to an antigenic challenge. They do not react against the antigen but remain in the circulation or in specific regions of the lymphoid system. Since they increase the size of the original clone, they **provide a faster and greater secondary response (anamnestic response)** against a future challenge by the same antigen.

CLINICAL CONSIDERATIONS

Common variable immunodeficiency is a disease of the young, developing in patients who are between 10 and 20 years of age. Although these patients have normal B-cell population, they do not manufacture enough immunoglobulins with the consequence of recurrent respiratory infections and the development of autoimmune disorders such as rheumatoid arthritis, thyroiditis, and Addison disease. Affected individuals frequently suffer from gastrointestinal disorders, such as diarrhea and insufficient absorption of nutrients from the alimentary canal.

Hodgkin disease is a malignant **neoplastic transformation of lymphocytes**.

1. It occurs mostly in young men. It is characterized by the presence of **Reed-Sternberg cells**, which are giant cells with two large, vacuolated nuclei, each with a dense nucleolus.
2. Signs and symptoms include painless progressive **enlargement of the lymph nodes, spleen, and liver**; anemia; fever; weakness; anorexia; and weight loss.

D. NK cells belong to a category of **null cells**, a small group of peripheral-blood lymphocytes that **lack the surface determinants** that are characteristic of T and B lymphocytes.

1. As soon as they are formed, NK cells are immunocompetent. They do not have to enter the thymic environment.

2. Not only are NK cells not MHC restricted but they also exhibit an apparently **nonspecific cytotoxicity** against tumor cells and virus-infected cells. The mechanism by which NK cells recognize these target cells is not yet understood.
3. NK cells can also kill specific target cells that have antibodies bound to their surface antigens in a process known as **antibody-dependent cell-mediated cytotoxicity (ADCC)**; macrophages, neutrophils, and eosinophils also exhibit ADCC.
4. NK cells use **perforins** and **granzymes** to drive the virally altered cells or tumor cells into **apoptosis**.

E. Macrophages function both as **APCs** and as **cytotoxic effector cells** in ADCC.

1. When acting as APCs, macrophages phagocytose antigens, fragment them into small components, and present them to T cells. The most antigenic of these small compounds are known as **epitopes**.
2. Macrophages produce and release **IL-1**, which helps activate T_H cells and self-activate macrophages. Moreover, they produce **TNF- α** , which also self-activates macrophages and in conjunction with IFN- γ facilitates killing of endocytosed bacteria (Table 12.2). In addition, macrophages secrete **prostaglandin E₂ (PGE₂)**, which decreases certain immune responses.

III. ANTIGEN PRESENTATION AND THE ROLE OF MHC MOLECULES

A. MHC

1. The MHC is a large genetic complex with many loci that encode two main classes of integral membrane molecules: **class I molecules (MHC I)**, which are expressed by nearly all **nucleated cells**, and **class II molecules (MHC II)**, which are expressed by the various cells that function as **APCs**.
2. In humans, the MHC is referred to as the **HLA complex**. Therefore, MHC I is class I HLA, and MHC II is class II HLA. As described below, MHC I molecules bind epitopes derived from **endogenous proteins**, whereas MHC II molecules bind epitopes derived from **exogenous proteins**. Both types of MHC molecules present their epitopes to T cells.

B. Immunogens are molecules that are capable of **inducing an immune response**. Immunogens are **antigens**, that is, molecules that can react with an **antibody** or a **TCR**. Most, but not all, antigens are immunogens.

1. **Exogenous immunogens** are derived from proteins that were endocytosed or phagocytosed by APCs and degraded intracellularly, yielding antigenic peptides containing an epitope that enter the trans-Golgi network (TGN).
2. In the TGN, the complex is sorted into specialized antigenic peptides (containing an epitope) that associate with **class II HLA molecules** (MHC II molecules).
 - a. These epitopes are relatively long, composed of 13 to 25 amino acids.
 - b. Class II HLA molecules are synthesized on the rough endoplasmic reticulum (RER) and are loaded within the RER cisternae with a protein known as **CLIP** (class II-associated invariant protein).
 - c. The class II HLA-CLIP complex enters the Golgi apparatus, where it is delivered to MIIC vesicles (**MHC class II compartment vesicles** already contain epitopes derived from exogenous immunogens), where the CLIP is exchanged for the epitope.
 - d. The epitope-class II HLA complexes are transported to and displayed on the cell surface, where they are **presented** to T cells.
3. **Endogenous immunogens** are derived from proteins that were produced **within** host cells (these may be **viral proteins** synthesized in virus-infected cells or **tumor proteins** synthesized in cancerous cells).
 - a. **Class I HLA molecules** (MHC I molecules), synthesized on the RER surface, enter the RER cisternae.

- b. Endogenous immunogens are degraded by organelles of the host cells, known as proteasomes, into short polypeptide fragments. These fragments are antigenic peptides (8–12 amino acids in length) known as **epitopes**.
- c. The epitopes are transported by **TAP1** and **TAP2** (transporter proteins 1 and 2) into the RER cisternae.
- d. Within the RER cisternae, the epitopes derived from endogenous immunogens are loaded on the **class I HLA**.
- e. The peptide–class I HLA complexes are transported to the Golgi complex for sorting and eventual delivery within clathrin-coated vesicles to the cell surface, where they are presented to T cells.

C. HLA restriction—T lymphocytes. Each subtype of T lymphocytes (except T memory cells) recognizes only epitopes that are associated with either class I or class II HLA molecules as follows:

1. T_H1 and T_H2 cells recognize class II HLA molecules.
2. Cytotoxic T cells recognize class I HLA molecules.
3. T memory cells recognize both class I and class II HLA molecules.

IV. IMMUNOGLOBULINS

Immunoglobulins are glycoproteins that are synthesized and secreted by **plasma cells**. They constitute the active agents of the humoral immune response and have **specific antibody activity** against one antigen or a few closely related antigens. Immunoglobulins bind antigens to form antigen–antibody complexes, which are cleared from the body by various means, some of which involve the **complement system**, whereas others involve **eosinophils**.

A. Structure—Immunoglobulins

1. **Immunoglobulins** are composed of monomers containing two **heavy chains** and two **light chains**.
2. Each immunoglobulin possesses a **constant region** that is identical in all immunoglobulin molecules of the same isotype.
3. Each immunoglobulin also possesses a **variable region** that differs in the antibody molecules that recognize different antigens. Thus, the **variable regions determine the specificity** of an antibody molecule (i.e., its ability to bind to a particular antigenic determinant). Large antigens may have multiple antigenic determinants, which induce production of antibodies with different specificities.

B. Immunoglobulin classes

1. Human serum contains five classes (**isotypes**) of immunoglobulins, which differ in the amino acid composition of their **heavy-chain constant regions**.
2. The different isotypes exhibit functional differences.
 - a. **IgA** is secretory immunoglobulin that is released, in the form of dimers, into tears, bile, saliva, milk, and as part of the nasal discharge to protect the body (and the nursing infant) from pathogenic microorganisms and invading antigens. It is protected from digestive enzymes by its **secretory component** synthesized by epithelial cells and hepatocytes.
 - b. **IgD** and **IgE** are reagenic antibodies; IgE binds to IgE receptors of mast cells and basophils and prompts the release of pharmacologic agents from these cells to initiate an **immediate hypersensitivity response**. IgD binds to B-cell plasma membranes and permits these cells to recognize antigens and thus initiate a response against antigenic challenges by prompting B cells to differentiate into antibody secreting **plasma cells**.
 - c. **IgG**, the most abundant serum immunoglobulin, crosses the placental barrier to shield the fetus—a process known as **passive immunity**. It attaches to antigenic sites on

invading microorganisms, thus opsonizing these pathogens making them available for phagocytosis by macrophages and neutrophils. These antibodies activate NK cells, thus initiating **ADCC**.

- d. **IgM** forms pentamers and is the first isotype to be formed in an immune response. It activates the **complement system**. Its monomeric form binds to the B-cell plasma membrane.

V. DIFFUSE LYMPHOID TISSUE

Diffuse lymphoid tissue is especially prominent in the mucosa of the gastrointestinal and respiratory systems. It is organized as nonencapsulated clusters of lymphoid cells or as lymphoid (lymphatic) nodules. Diffuse lymphoid tissue is collectively called **mucosa-associated lymphoid tissue (MALT)**.

- A. **MALT** consists of two major types, **bronchus-associated lymphoid tissue (BALT)** and **gut-associated lymphoid tissue (GALT)**. Both types possess lymphoid nodules that are isolated from one another, except in the case of Peyer patches.

- B. **Peyer patches** are aggregates of lymphoid nodules found in the **ileum**. They are components of the GALT.

- C. **Lymphoid (lymphatic) nodules** are transitory dense spherical **accumulations of lymphocytes** (mostly B cells). The dark, peripheral region of nodules (**corona**) is composed mainly of small, newly formed lymphocytes. Lymphoid nodules of the GALT are isolated from the lumina of their respective tracts by **microfold (M) cells**, which transfer antigens from the lumen and present them (**without** processing them into epitopes) to lymphocytes and macrophages lying in deep invaginations of their basal cell surfaces. From here, an appropriate immune response is mounted by lymphoid tissue in the underlying lamina propria.

1. **Secondary nodules**, formed in response to an antigenic challenge, have a lightly staining central area called the **germinal center**, which is composed of B lymphocytes (**lymphoblasts [centroblasts]** as well as **centrocytes**). A darker region, known as the **mantle (corona)**, is composed of resting B cells that are being displaced from the germinal center by the newly formed B cells. In addition to centroblasts and centrocytes, the germinal center houses B memory cells, plasma cells, migrating dendritic cells, follicular dendritic cells, macrophages, and reticular cells.
 - a. **Centroblasts** do not display surface immunoglobulins (sIgs), whereas centrocytes have expressed sIgs.
 - b. **Centrocytes** that express sIgs against self are forced into apoptosis.
 - c. Surviving centrocytes become **B memory cells** or **plasma cells**.
 - d. **Migrating dendritic cells**, derived from the bone marrow, are located in various regions of the body, and when they encounter an antigen, they travel to a nearby lymphoid nodule or lymph node to precipitate an immune reaction.
 - e. **Follicular dendritic cells** are resident cells of lymph nodes or lymphoid nodules and challenge the sIgs of newly formed centrocytes and force those centrocytes that do not possess the proper sIgs into apoptosis. **Macrophages** phagocytose the remnants of apoptotic cells.
 - f. **Reticular cells** are fibroblastlike cells that manufacture reticular fibers (type III collagen) to form the supporting skeleton of the lymphoid nodule and lymph node.
2. **Primary nodules** lack germinal centers and are composed of resting B memory cells, plasma cells, migrating dendritic cells, follicular dendritic cells, macrophages, and reticular cells.

VI. LYMPHOID ORGANS

A. Lymph nodes

1. Overview—Lymph nodes

- a. A lymph node is a small, encapsulated ovoid to kidney-shaped structure with a capsule that sends **trabeculae** into the substance of the node (Figure 12.2).
- b. The **convex** surface of a lymph node receives afferent lymphatic vessels, whereas the **concave** surface (the **hilum**) is the site where arterioles enter and venules and efferent lymphatic vessels exit.
- c. Lymph nodes possess a **stroma** composed of a supportive framework rich in **reticular fibers**.
- d. **Function.** Lymph nodes filter lymph, maintain and produce T and B cells, and possess memory cells (especially T memory cells). Antigens delivered to lymph nodes by APCs are recognized by T cells, and an immune response is initiated.

2. Structure—Lymph nodes. Lymph nodes are divided into three regions, the outermost **cortex**, the middle **paracortex**, and the innermost **medulla** (Figure 12.2).

a. The **cortex of lymph nodes**

- (1) lies deep to the capsule, from which it is separated by a subcapsular sinus.
- (2) is incompletely subdivided into compartments by connective tissue septa derived from the capsule.
- (3) contains lymphoid nodules and sinusoids.
 - (a) Lymphoid nodules are composed mainly of B cells but also of some T cells, follicular dendritic cells, macrophages, and reticular cells. They may possess a germinal center.

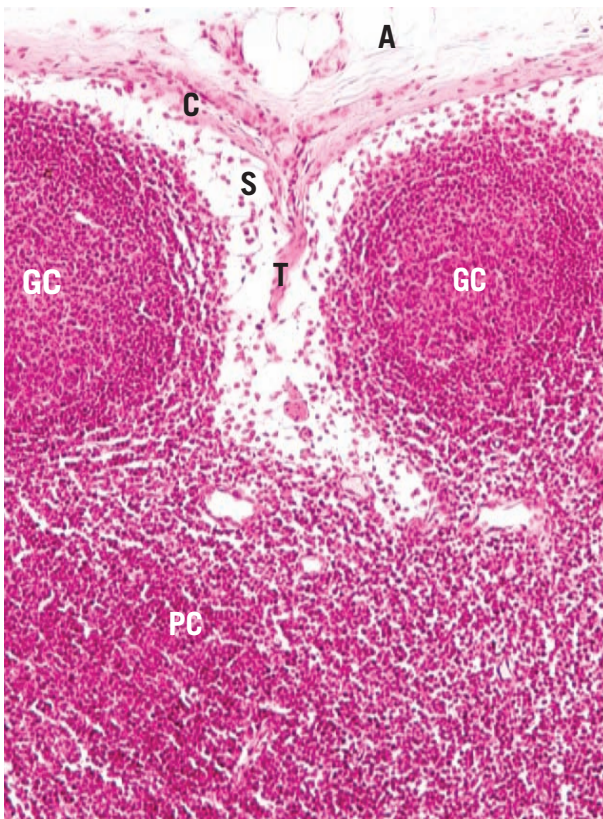

FIGURE 12.2 This photomicrograph of a human lymph node demonstrates that the capsule (C) of the node is surrounded by adipose tissue. The capsule sends trabeculae (T) into the substance of the node. Note the presence of the subcapsular and paratrabecular sinusoids (S) as well as the germinal centers (GC) of the lymphoid nodules. The paracortex (PC) is evident between the cortex and the medulla ($\times 132$).

- (b) Sinusoids are endothelium-lined lymphatic spaces that extend along the capsule and trabeculae and are known as **subcapsular** and **cortical sinusoids**, respectively.
- b. The **paracortex of the lymph node** is located between the cortex and the medulla.
 - (1) It is composed of a nonnodular arrangement of **mostly T lymphocytes** (the thymus-dependent area of the lymph node).
 - (2) The paracortex is the region where circulating lymphocytes gain access to lymph nodes via **postcapillary (high endothelial) venules**.
- c. The **medulla of a lymph node** lies deep to the paracortex and cortex, except at the region of the hilum. It is composed of medullary sinusoids and medullary cords.
 - (1) Medullary sinusoids are endothelium-lined spaces supported by reticular fibers and reticular cells. They frequently contain macrophages. Medullary sinusoids receive lymph from the cortical sinuses.
 - (2) Medullary cords are composed of lymphocytes and plasma cells.

B. Thymus

1. Overview—Thymus

- a. The thymus is derived from both **endoderm (epithelial reticular cells)** and **mesoderm (lymphocytes)**. It begins to involute near the time of puberty.
- b. A connective tissue **capsule** surrounds the thymus. The septa of this capsule divide the parenchyma into incomplete lobules, each of which contains a **cortical** and **medullary region** (Figure 12.3). The thymus does not possess lymphoid nodules.

2. Structure—Thymus

- a. The **thymic cortex** is supplied by arterioles in the septa; these arterioles provide capillary loops that enter the substance of the cortex. The cortex is the region in which **T-cell maturation** occurs.

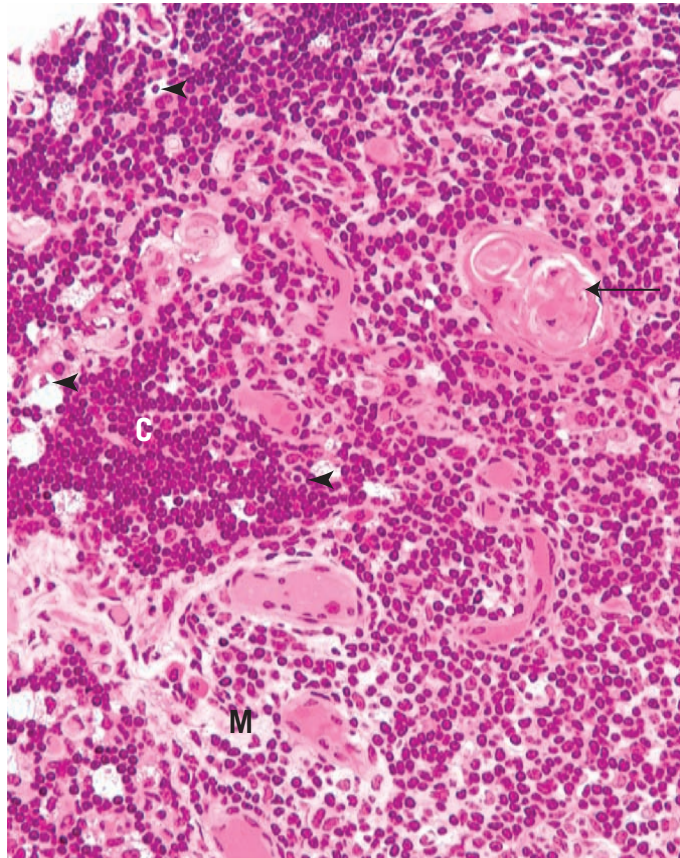

FIGURE 12.3. This low-power photomicrograph of the monkey thymus displays the dense cortex (C) and the lighter medulla (M). Note the numerous epithelial reticular cells (*arrowheads*) that are quite evident in the cortex as well as the thymic (Hassall's) corpuscles (*arrow*) in the medulla ($\times 132$).

- (1) Epithelial reticular cells (Figure 12.3)
 - (a) These cells originate from endoderm and form a meshwork with interstices in which T cells are tightly packed.
 - (b) They are pale cells (derived, during embryogenesis, from the third and perhaps fourth pharyngeal pouches) and have a large ovoid lightly staining nucleus that often displays a nucleolus.
 - (c) They possess **long processes** that surround the thymic cortex, isolating it from both the connective tissue septa and the medulla. These processes, which are filled with bundles of **tonofilaments**, form desmosomal contacts with each other.
 - (d) They manufacture **thymosin**, **serum thymic factor**, and **thymopoietin**, hormones that function in the transformation of immature T lymphocytes into immunocompetent T cells.
 - (e) Epithelial reticular cells are of six types, each with different surface markers and presumably different functions.
 - (f) Some epithelial reticular cells present HLA I and HLA II molecules to the developing T cells.
 - (2) Thymocytes
 - (a) **Thymocyte** plasmalemma possesses Notch-1 receptors that permit these cells to respond to cytokines released by epithelial reticular cells to become T cells. Once committed to the T-cell lineage, they are known as **immature T lymphocytes** and are noted to be present within the thymic cortex in different stages of differentiation.
 - (b) Thymocytes are surrounded by processes of epithelial reticular cells, which help segregate thymocytes from antigens during their maturation.
 - (c) They migrate toward the medulla as they mature; however, T cells that cannot recognize the presented HLA I or HLA II molecules, or whose TCRs recognize self proteins are forced into apoptosis and never reach the medulla. Most T cells die in the cortex, and the dead cells are phagocytosed by macrophages.
 - (d) Surviving T cells are naïve. They leave the thymus and are distributed to secondary lymphoid organs by the vascular system.
 - (3) Blood–thymus barrier
 - (a) This barrier exists in the **cortex only**, making it an immunologically protected region.
 - (b) It ensures that antigens escaping from the bloodstream do not reach developing T cells in the thymic cortex.
 - (c) It consists of the following layers: **endothelium** of the thymic capillaries and the associated basal lamina, **perivascular connective tissue** and **cells** (e.g., pericytes and macrophages), and **epithelial reticular cells** and their basal laminae.
- b. Thymic medulla**
- (1) The thymic medulla is continuous between adjacent lobules and contains large numbers of **epithelial reticular cells** and **mature T cells**, which are loosely packed, causing the medulla to stain lighter than the cortex (Figure 12.3).
 - (2) It also contains whorl-like accretions of epithelial reticular cells called **Hassall corpuscles** (thymic corpuscles). These structures display various stages of keratinization and increase in number with age. Their function is unknown, although it has been shown that these epithelial reticular cells manufacture **thymic stromal lymphopoietin (TSLP)**, a cytokine that facilitates dendritic cell maturation.
 - (3) Mature T cells exit the thymus via venules and efferent lymphatic vessels from the thymic medulla. The T cells then migrate to secondary lymphoid structures.
 - (4) Hormones acting on the thymus
 - (a) **Thymosin**, **thymopoietin**, **thymulin**, somatotropin, and **thymic humoral factor** promote the formation of T cells.
 - (b) **Thyroxine** encourages thymulin production by epithelial reticular cells.
 - (c) **Adrenocorticosteroids** depress T-cell formation in the thymus.

CLINICAL CONSIDERATIONS

DiGeorge syndrome, also called **congenital thymic aplasia**, is characterized by the congenital absence of the thymus and parathyroid glands, resulting from abnormal development of the third and fourth pharyngeal pouches.

1. This syndrome is associated with **abnormal cell-mediated immunity** but relatively normal humoral immunity.
2. It usually results in **death** from **tetany** or uncontrollable **infection**.

C. Spleen

1. Overview—Spleen

- a. A simple squamous epithelium (peritoneum) covers the dense irregular collagenous connective tissue **capsule** of the spleen, which sends **trabeculae** into the substance of the spleen to form a supportive framework (Figure 12.4).
 - b. The spleen is similar to lymph nodes in that it possesses a hilum but differs from both the thymus and lymph nodes in that it **lacks a cortex and medulla**. It further differs from lymph nodes because it has **no afferent lymphatic vessels**.
 - c. The spleen is divided into **red pulp** and **white pulp**; the latter contains lymphoid elements. These two regions are separated from each other by the **marginal zone** (Figure 12.4).
 - d. **Function—Spleen.** The spleen filters blood, stores erythrocytes, phagocytoses damaged and aged erythrocytes, and is a site of proliferation of B and T lymphocytes and the production of antibodies by plasma cells.
2. **Vascularization of the spleen** is derived from the **splenic artery**, which enters the hilum and gives rise to trabecular arteries.

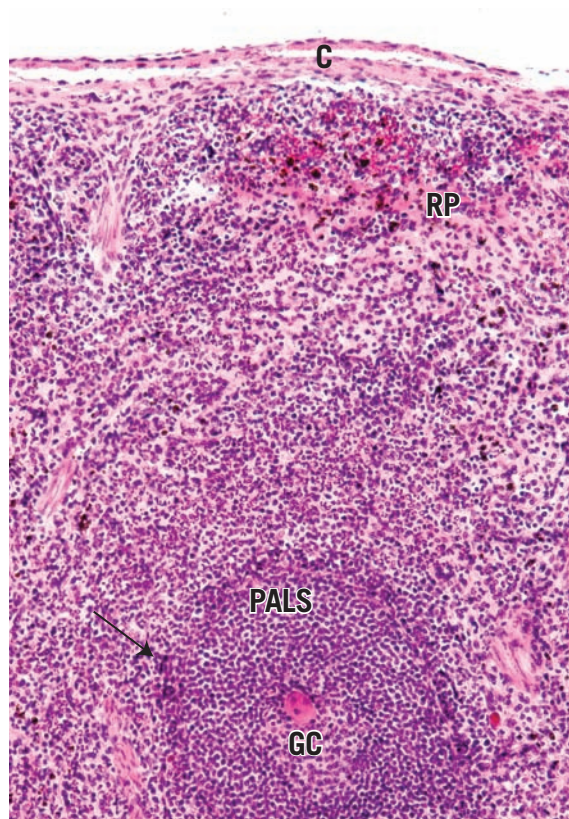

FIGURE 12.4. This low-power photomicrograph displays the smooth capsule (C) of a human spleen. Observe, that the spleen is not divided into a cortex and a medulla, instead it has red pulp (RP) and white pulp. Note the presence of a lymphoid nodule with a germinal center (GC) composed of B lymphocytes. The lymphoid nodule is invested by the T-cell-rich region of the spleen, known as the periarterial lymphatic sheath (PALS). The **arrow** points to the marginal zone located between the white pulp and the red pulp ($\times 132$).

- a. **Trabecular arteries** leave the trabeculae, become invested by a **periarterial lymphatic sheath (PALS, described later)**, and are known as central arteries.
 - b. **Central arteries** branch but maintain their lymphatic sheath until they leave the white pulp to form several straight penicillar arteries.
 - c. **Penicillar arteries** enter the red pulp. They have three regions: pulp arterioles, macrophage-sheathed arterioles, and **terminal arterial capillaries**. These last named vessels either drain directly into the splenic sinusoids (**closed circulation**) or terminate as open-ended vessels within the splenic cords of the red pulp (**open circulation**).
 - d. **Splenic sinusoids** are drained by pulp veins, which are tributaries of the trabecular veins; these in turn drain into the splenic vein, which exits the spleen at the hilum.
- 3. Structure—Spleen**
- a. **White pulp of the spleen** includes **all** of the organ's lymphoid tissue (diffuse and nodular), such as **lymphoid nodules** (mostly B cells) and **PALS** (mostly T cells) around the central arteries. It also contains macrophages and other APCs.
 - b. The **marginal zone of the spleen**
 - (1) is a **sinusoidal region** between the red and white pulps at the periphery of the PALS (Figure 12.4).
 - (2) receives blood from capillary loops derived from the central artery and thus is the **first site where blood contacts the splenic parenchyma**.
 - (3) is richly supplied by avidly phagocytic macrophages and other APCs.
 - (4) is the region where circulating T and B lymphocytes **enter the spleen** before becoming segregated to their specific locations within the organ and where **interdigitating dendritic cells** are able to display their MHC-epitope complex for recognition by T cells.
 - c. **Red pulp of the spleen** (Figure 12.4) is composed of an interconnected network of sinusoids supported by a loose type of reticular tissue (**splenic cords**).
 - (1) Sinusoids
 - (a) are lined by long fusiform endothelial cells separated by relatively large blood-containing intercellular spaces.
 - (b) have a discontinuous basal lamina underlying the endothelium and circumferentially arranged ribs of reticular fibrils.
 - (2) Splenic cords (cords of Billroth) contain plasma cells, stellate reticular cells, blood cells, and macrophages enmeshed within the spaces of the reticular fiber network. Processes of the macrophages enter the lumina of the sinusoids through the spaces between the endothelial cells.

D. Tonsils are **aggregates of lymphoid tissue**, which sometimes lack a capsule. All tonsils are in the upper section of the digestive tract, lying beneath but in contact with the epithelium. Tonsils assist in combating antigens entering via the nasal and oral epithelia.

- 1. Palatine tonsils**
 - a. possess **crypts**, deep invaginations of the stratified squamous epithelium covering of the tonsils, frequently containing debris.
 - b. possess primary and secondary (with germinal centers) lymphoid nodules.
 - c. are separated from subjacent structures by a connective tissue **capsule**.
- 2. The pharyngeal tonsil** is a **single** tonsil in the posterior wall of the nasopharynx.
 - a. It is covered by a pseudostratified ciliated columnar epithelium.
 - b. Instead of crypts, it has longitudinal pleats (infoldings).
- 3. Lingual tonsil**
 - a. is on the dorsum of the posterior third of the tongue and is covered by a stratified squamous nonkeratinized epithelium.
 - b. possesses deep **crypts**, which frequently contain cellular debris. Ducts of the posterior mucous glands of the tongue often open into the base of these crypts.

Review Test

Directions: Each of the numbered items or incomplete statements in this section is followed by answers or completions of the statement. Select the ONE lettered answer that is BEST in each case.

1. Which of the following statements concerning T helper cells is true?

- (A) They possess membrane-bound antibodies.
- (B) They can recognize and interact with antigens in the blood.
- (C) They produce numerous cytokines.
- (D) They function only in cell-mediated immunity.
- (E) Their activation depends on interferon- γ .

2. Which of the following statements concerning T cytotoxic (T_C) cells is true?

- (A) They assist macrophages in killing microorganisms.
- (B) They possess antibodies on their surfaces.
- (C) They possess CD8 surface markers.
- (D) They possess CD28 surface markers.
- (E) They secrete interferon- γ .

3. Which of the following cell types is thought to function in preventing immune responses against self-antigens?

- (A) T reg cells
- (B) B cells
- (C) T memory cells
- (D) T_H cells
- (E) Mast cells

4. Which of the following statements concerning interferon- γ is true?

- (A) It is produced by T memory cells.
- (B) It is produced by T suppressor cells.
- (C) It activates macrophages.
- (D) It inhibits macrophages.
- (E) It induces viral proliferation.

5. A patient who was given penicillin had an adverse reaction to the antibiotic. Although the reaction was due to the actions of mast cells, the response occurred because mast cells have IgE receptors in their cell membranes. Which of the following cells produced the IgE decorating the plasma cell's surface?

- (A) T memory cells
- (B) B memory cells
- (C) T helper cells
- (D) Plasma cells
- (E) T cytotoxic cells

6. Which of the following statements concerning the thymus is true?

- (A) Lymphoid nodules form much of the thymic cortex.
- (B) Epithelial reticular cells form Hassall corpuscles.
- (C) T cells migrate into the medulla, where they become immunologically competent.
- (D) Most T cells that enter the thymus are killed in the medulla.
- (E) Macrophages are essential components of the blood-thymus barrier.

7. Which of the following statements concerning Hassall corpuscles is true?

- (A) They are located in the thymic cortex of young individuals.
- (B) They are located in the thymic cortex of old individuals.
- (C) They are derived from mesoderm.
- (D) They are located in the thymic medulla.
- (E) They are derived from T memory cells.

8. After their maturation in the thymus and release into the circulation, T lymphocytes migrate preferentially to which of the following sites?

- (A) Paracortex of lymph nodes
- (B) Cortical lymphoid nodules of lymph nodes
- (C) Hilus of lymph nodes
- (D) Lymphoid nodules of the tonsils
- (E) Lymphoid nodules of the spleen

9. In which of the following sites do lymphocytes become immunocompetent?

- (A) Germinal center of secondary lymphoid nodules
- (B) White pulp of the spleen
- (C) Thymic cortex
- (D) Red pulp of the spleen
- (E) Paracortex of lymph nodes

10. Which of the following statements about IgG is true?

- (A) It is located in the serum and on the membrane of B cells.
- (B) It can cross the placental barrier.
- (C) It is involved in allergic reactions.
- (D) It exists as a pentamer.
- (E) It binds to antigens on the body surface and in the lumen of the gastrointestinal tract.

Answers and Explanations

1. **C.** T helper cells produce a number of cytokines that affect other cells involved in both the cell-mediated and humoral immune responses. T helper cells possess antigen-specific T-cell receptors (not antibodies) on their membranes. These cells recognize and interact with antigenic determinants that are associated with class II human leukocyte antigen (HLA) molecules on the surface of antigen-presenting cells. IL-1 is necessary for activation of T helper cells (see Chapter 12 II B 3 c).
2. **C.** T cytotoxic cells are CD8⁺ cells. CD28 molecules are present on T_H1 cells. IFN- γ is released by T_H1 cells, which also assist macrophages in killing microorganisms (see Chapter 12 II B 3 c).
3. **A.** The immune response is decreased by T reg cells. Their activity is thought to help prevent autoimmune responses against self-antigens (see Chapter 12 II B 3 c).
4. **C.** Interferon- γ activates macrophages, NK cells, and T cytotoxic cells, enhancing their phagocytic or cytotoxic activity or both (see Chapter 12 II E 2).
5. **D.** Individuals allergic to penicillin produce IgE antibodies. The cells that manufacture IgE are plasma cells. After an antigenic challenge, proliferation and differentiation of B cells give rise to plasma cells and B memory cells (see Chapter 12 II C 2).
6. **B.** Epithelial reticular cells of the medulla congregate to form Hassall (thymic) corpuscles (see Chapter 12 VI B 2 b).
7. **D.** Hassall corpuscles are concentric accretions of epithelial reticular cells (derived from endoderm) found only in the medulla of the thymus (see Chapter 12 VI B 2 b).
8. **A.** T lymphocytes are preferentially located in the paracortex of lymph nodes, whereas B lymphocytes are found in lymphoid nodules located in lymph nodes, tonsils, and the spleen (see Chapter 12 VI A 2 a).
9. **C.** T lymphocytes mature and become immunocompetent in the cortex of the thymus, whereas B lymphocytes do so in the bone marrow. After an antigenic challenge, lymphocytes proliferate and differentiate in various lymphoid tissues (see Chapter 12 II B 2 and II C 1).
10. **B.** IgG is the most abundant immunoglobulin isotype in the serum. It can cross the placental barrier but does not bind to the B-cell plasma membrane. It exists as a monomer, functions to activate complement, and acts as an opsonin (see Chapter 12 IV B 2).

I. OVERVIEW—THE ENDOCRINE SYSTEM

- A. The endocrine system is composed of several **ductless glands, clusters of cells** within certain organs, and isolated **endocrine cells**, so-called diffuse neuroendocrine system (DNES) cells, in the epithelial lining of the gastrointestinal and respiratory systems.
- B. Glands of the endocrine system include the **pituitary, thyroid, parathyroid, adrenal, and pineal** glands.
- C. **Function.** The endocrine system secretes hormones into nearby capillaries and interacts with the nervous system to modulate and control the body's metabolic activities.

II. HORMONES

Hormones are **chemical messengers** that are carried via the bloodstream to distant **target cells**. Hormones include low-molecular-weight **water-soluble** proteins and polypeptides (e.g., insulin, glucagon, follicle-stimulating hormone [FSH]) and **lipid-soluble** substances, principally the steroid hormones (e.g., progesterone, estradiol, testosterone).

- A. **Water-soluble hormones** interact with specific cell surface receptors on target cells, which communicate a message that generates a biological response by the cell.
 - 1. **G protein-linked receptors** are used by some hormones (e.g., epinephrine, thyroid-stimulating hormone [TSH], serotonin). Binding of the hormone to the G protein-linked receptor leads to production of a second messenger that evokes a target cell response.
 - 2. **Catalytic receptors** are used by insulin and growth hormone. Binding of the hormone to the catalytic receptor activates protein kinases that phosphorylate target proteins.
- B. **Lipid-soluble hormones** diffuse across the plasma membrane of target cells and bind to specific receptors in the cytosol or nucleus, forming hormone-receptor complexes that regulate transcription of deoxyribonucleic acid (DNA).

III. OVERVIEW—PITUITARY GLAND (HYPOPHYSIS)

The pituitary gland lies below the hypothalamus, to which it is structurally and functionally connected. It is divided into two major subdivisions, the **adenohypophysis** and the **neurohypophysis** (Figure 13.1). Each subdivision is derived from a distinct embryonic analog, which is reflected in its unique cellular constituents and functions.

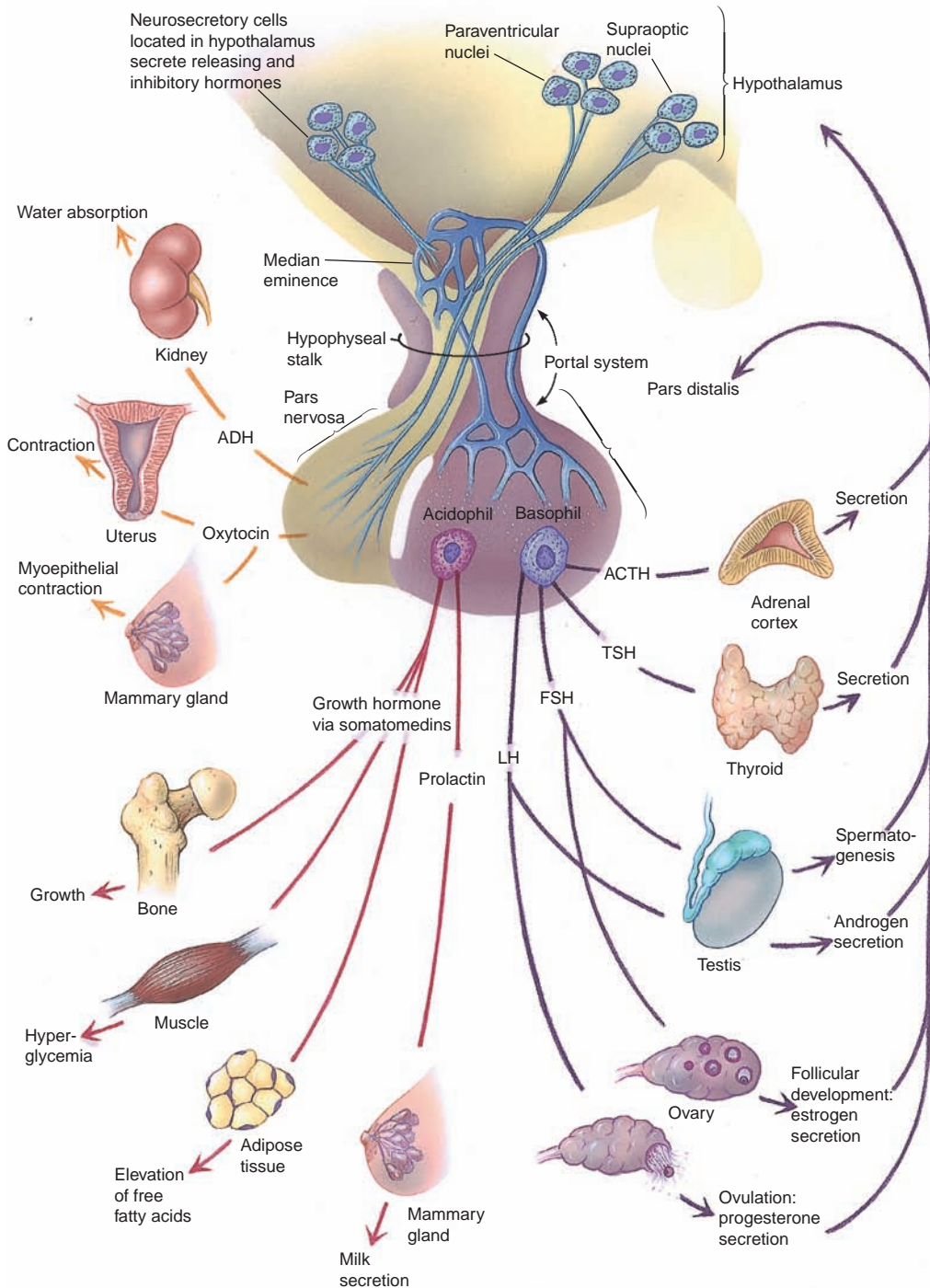

FIGURE 13.1. An illustration of the pituitary gland, showing its connections with the hypothalamus, the hormones it releases, and the effects of these hormones on organs and tissues of the body. ADH, antidiuretic hormone; ACTH, adrenocorticotropic hormone; TSH, thyroid-stimulating hormone; FSH, follicle-stimulating hormone; LH, luteinizing hormone. (From Gartner LP, Hiatt JL: *Color Atlas of Histology*, 5th ed. Baltimore, Lippincott William & Wilkins, 2009, p 206.)

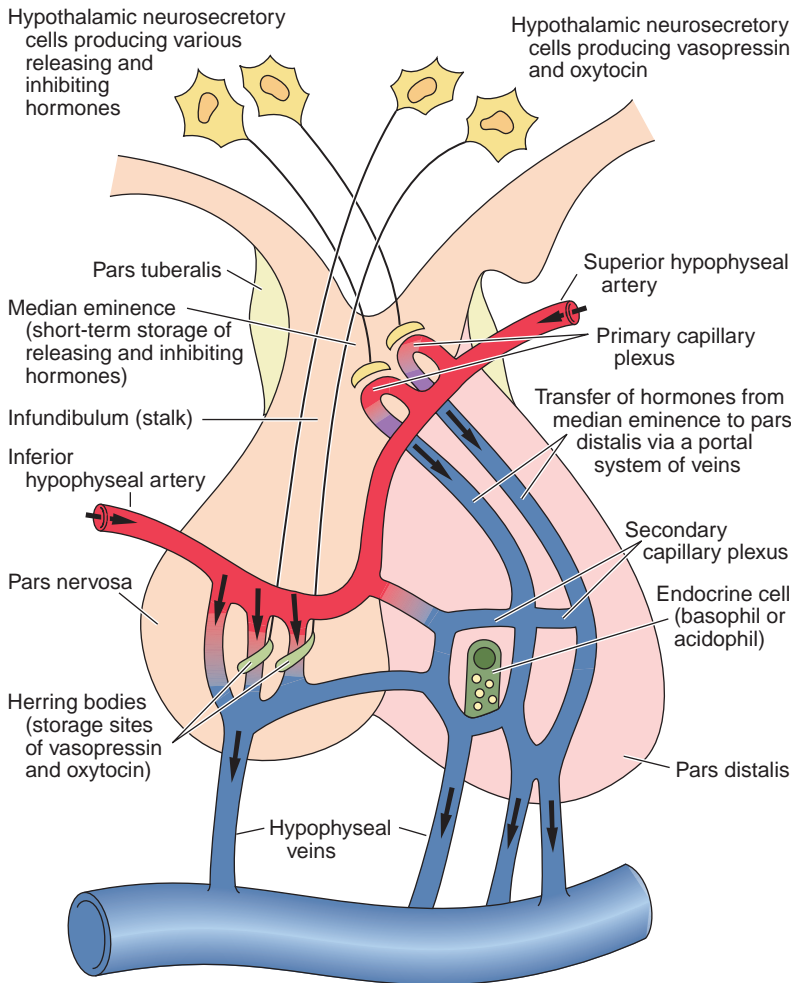

FIGURE 13.2. A diagram of the pituitary gland showing its connections to the hypothalamus, sites of hormone synthesis and storage, and vascularization. The adenohypophysis is shown at the right and consists of the pars distalis, pars tuberalis, and pars intermedia (not shown). The neurohypophysis consists of the infundibulum (stalk) and pars nervosa. Various releasing and inhibiting hormones stored in the median eminence are transferred, via the hypophyseal portal system, to the pars distalis. (Adapted with permission from Junqueira LC, Carneiro J, Kelley RO: *Basic Histology*, 9th ed. Stamford, CT, Appleton & Lange, 1998, p 380.)

A. The **adenohypophysis** is also called the **anterior pituitary gland** (Figures 13.1 and 13.2). It originates from an ectodermal diverticulum of the stomodeum (**Rathke pouch**). It is subdivided into the **pars distalis**, **pars intermedia**, and **pars tuberalis**.

1. The **pars distalis** is supported by a connective tissue capsule and framework. It consists of irregular cords of parenchymal cells lying adjacent to **fenestrated** capillaries.

a. Chromophils (Figures 13.1 and 13.3)

(1) Overview. Chromophils are parenchymal cells that stain intensely because of their hormone-containing secretory granules. They synthesize, store, and release several hormones. They are regulated by specific stimulatory and inhibitory hormones produced by neurosecretory cells in the **hypothalamus** and are conveyed to the pars distalis via a system of portal blood vessels originating in the median eminence.

(2) Types. Chromophils are classified into two types, depending on the dyes they bind using special histological stains. With hematoxylin–eosin stain, the distinction between the two cell types is much less obvious.

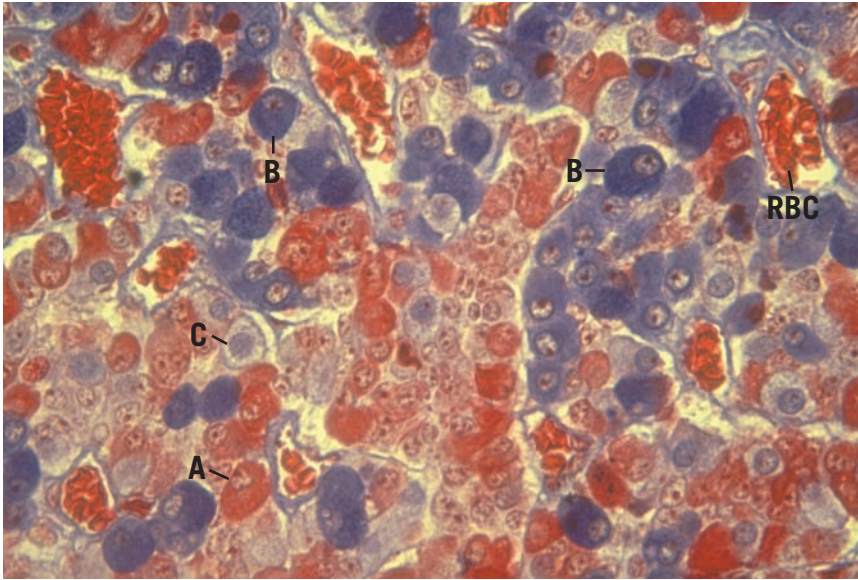

FIGURE 13.3. A light micrograph of cells in the pars distalis of the adenohypophysis. The two types of chromophil cells are easily identified using the trichrome stain. Basophils (B) stain blue, and acidophils (A) stain red. Chromophobes (C) are smaller and show little affinity for the stain. Many erythrocytes (RBC) are present in the capillaries ($\times 300$).

- (a) **Acidophils** (Table 13.1) bind acid dyes and often stain **orange** or **red**. They are small cells of two subtypes: somatotrophs and mammotrophs.
 1. **Somatotrophs**, which produce **somatotropin (growth hormone)**, are stimulated by **somatotropin-releasing hormone (SRH)** and are inhibited by **somato-statin**.
 2. **Mammotrophs** produce **prolactin**, which is stored in small secretory granules. They are stimulated by **prolactin-releasing hormone (PRH)** and are inhibited by **prolactin-inhibiting hormone (PIH)**.
- (b) **Basophils** (Table 13.1) bind basic dyes and typically stain **blue**. They include three subtypes: corticotrophs, thyrotrophs, and gonadotrophs.
 1. **Corticotrophs** produce **adrenocorticotrophic hormone (ACTH)** and **lipotropic hormone (LPH)**, a precursor of β -endorphin. They are stimulated by **corticotropin-releasing hormone (CRH)**.
 2. **Thyrotrophs** produce **TSH** and are stimulated by **thyrotropin-releasing hormone (TRH)**.
 3. **Gonadotrophs** produce **FSH** and **luteinizing hormone (LH)** in both sexes, although in men, the latter is sometimes referred to as **interstitial cell-stimulating hormone (ICSH)**. Gonadotrophs are stimulated by **gonadotropin-releasing hormone (GnRH)**, also known as LH-releasing hormone (LHRH).
- b. **Chromophobes** (Figure 13.3)
 - (1) are parenchymal cells that stain poorly.
 - (2) appear as small cells under the light microscope; the cells lack (or have only a few) secretory granules and are arranged close to one another in clusters.
 - (3) sometimes resemble degranulated chromophils in the electron microscope, suggesting that they may represent different stages in the life cycle of various acidophil and basophil populations.
 - (4) may also represent undifferentiated cells that are capable of differentiating into various types of chromophils.

table 13.1 Physiological Effects of Pituitary Hormones

Cell	Hormone	Major Function
Hormones released by the pars distalis		
<i>Acidophils</i>		
Somatotroph	Somatotropin (growth hormone)	Increases metabolism in most cells; indirectly stimulates epiphyseal plate, growth of long bones via production of liver somatomedins (insulinlike growth factors I, II)
Mammotroph	Prolactin	Development of mammary gland during pregnancy, milk synthesis during lactation
<i>Basophils</i>		
Corticotroph	Adrenocorticotrophic hormone	Stimulates glucocorticoid secretion by zona fasciculata cells of adrenal cortex
Gonadotroph	Follicle-stimulating hormone	Stimulates growth of secondary ovarian follicles, estrogen secretion in women; stimulates spermatogenesis via production of androgen-binding protein in Sertoli cells in men
	Luteinizing hormone or interstitial cell-stimulating hormone	Ovulation, formation of corpus luteum, and progesterone secretion in women; testosterone synthesis by Leydig cells of testis in men
Thyrotroph	Thyroid-stimulating hormone	Stimulates synthesis and release of T ₃ , T ₄ by follicular cells
Hormones released by the pars nervosa		
Neurosecretory cells of hypothalamus (supraoptic and paraventricular nuclei)	Oxytocin	Induces contraction of smooth muscle in wall of uterus at parturition and in myoepithelial cells of mammary gland during nursing
	Antidiuretic hormone	Renders kidney collecting tubules permeable to water, which is resorbed to produce a concentrated urine; constricts smooth muscle in wall of arterioles

c. Folliculostellate cells

- (1) are numerous in the pars distalis and lie between the chromophils and chromophobes.
 - (2) possess long processes that form gap junctions with processes of other folliculostellate cells.
 - (3) produce many peptides that are thought to regulate the production of pars distalis hormones via a paracrine effect.
2. The **pars intermedia** lies between the pars distalis and pars nervosa.
 - a. It contains many **colloid-containing cysts (Rathke cysts)** that are lined by cuboidal cells.
 - b. It also possesses **basophilic cells**, which sometimes extend into the pars nervosa. These cells secrete the **prohormone** proopiomelanocortin (**POMC**), which is cleaved to form **melanocyte-stimulating hormone (MSH)**. In humans, MSH acts in various ways to modulate inflammatory responses throughout the body, and it may play a role in controlling stores of body fat.
 3. The **pars tuberalis** surrounds the cranial part of the infundibulum (hypophyseal stalk).
 - a. It is composed of cuboidal **basophilic cells**, arranged in cords along an abundant capillary network.
 - b. Its cells may secrete FSH and LH, but this has not been confirmed.

CLINICAL CONSIDERATIONS

Pituitary adenomas are **common tumors** of the anterior pituitary.

1. They enlarge and often suppress secretions by the remaining pars distalis cells.
2. These tumors frequently destroy surrounding bone and neural tissues and are treated by surgical removal.

B. The neurohypophysis (Figures 13.1 and 13.2; Table 13.1) is also called the **posterior pituitary gland**. It originates from an evagination of the hypothalamus and is divided into the **infundibulum**, which is continuous with the hypothalamus, and the **pars nervosa**, or main body of the neurohypophysis.

1. Hypothalamohypophyseal tract

- a. contains the unmyelinated axons of **neurosecretory cells** whose cell bodies are located in the **supraoptic** and **paraventricular nuclei** of the hypothalamus.
- b. transports **oxytocin**, **antidiuretic hormone (ADH; vasopressin)**, **neurophysin** (a binding protein specific for each hormone), and adenosine triphosphate (ATP) to the pars nervosa.

2. Pars nervosa

- a. contains the distal ends of the hypothalamohypophyseal axons and is the site where the neurosecretory granules in these axons are stored in accumulations known as **Herring bodies**.
- b. releases oxytocin and ADH into fenestrated capillaries in response to nerve stimulation.

3. Pituicytes

- a. occupy approximately 25% of the volume of the pars nervosa.
- b. are glial-like cells that support axons in this region.
- c. possess numerous cytoplasmic processes and contain lipid droplets, intermediate filaments, and pigments.

CLINICAL CONSIDERATIONS

Diabetes insipidus

Diabetes insipidus results from inadequate amounts of ADH; it is discussed in Chapter 18 V C Clinical Considerations.

C. Vascularization of the pituitary gland

1. Arterial supply is from two pairs of blood vessels derived from the internal carotid artery.

- a. The right and left **superior** hypophyseal arteries serve the pars tuberalis, infundibulum, and median eminence.
- b. The right and left **inferior** hypophyseal arteries serve mostly the pars nervosa.

2. Hypophyseal portal system (Figures 13.1 and 13.2)

- a. The **primary capillary plexus** consists of fenestrated capillaries coming off the superior hypophyseal arteries.
 - (1) This plexus is located in the **median eminence**, where stored hypothalamic neurosecretory hormones enter the blood.
 - (2) It is drained by **hypophyseal portal veins**, which descend through the infundibulum into the adenohypophysis.
- b. The **secondary capillary plexus** consists of **fenestrated** capillaries coming off the hypophyseal portal veins. This plexus is located in the **pars distalis**, where neurosecretory hormones leave the blood to stimulate or inhibit the parenchymal cells.

D. Regulation of the pars distalis (Figures 13.1 and 13.2)

- 1. Neurosecretory cells in the hypothalamus synthesize specific hormones that enter the hypophyseal portal system and stimulate or inhibit the parenchymal cells of the pars distalis.
- 2. The hypothalamic neurosecretory cells in turn are regulated by the level of hormones in the blood (**negative feedback**) or by other physiological (or psychological) factors.
- 3. Some hormones (e.g., thyroid hormones, cortisol) exert negative feedback on the pars distalis directly.

IV. OVERVIEW—THYROID GLAND (Figure 13.4)

The thyroid gland is composed of two lobes connected by an **isthmus**. It is surrounded by a dense irregular collagenous connective tissue capsule, in which (posteriorly) the **parathyroid**

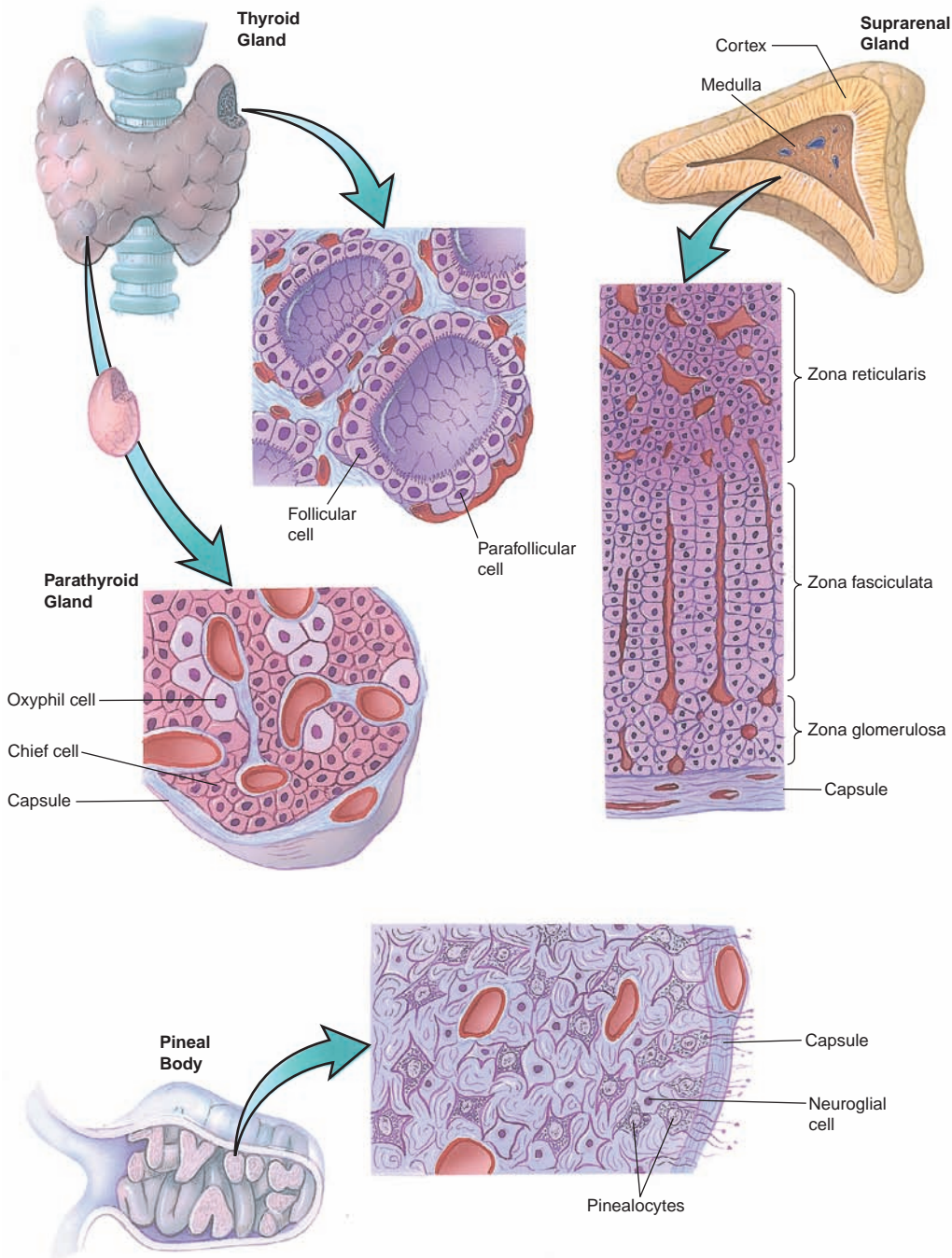

FIGURE 13.4. A diagram showing features of the thyroid, parathyroid, adrenal, and pineal glands. (From Gartner LP, Hiatt JL: *Color Atlas of Histology*, 5th ed. Baltimore, Lippincott William & Wilkins, 2009, p 207.)

glands are embedded. The thyroid gland is subdivided by capsular septa into lobules containing **follicles**. These septa also serve as conduits for blood vessels, lymphatic vessels, and nerves.

A. Thyroid follicles are spherical structures filled with **colloid**, a viscous gel consisting mostly of **iodinated thyroglobulin** (Figure 13.5)

1. Surrounding the colloid within each follicle is a single layer of epithelial cells, called **follicular cells**. In addition, one or more **parafollicular cells**, occasionally lie sandwiched

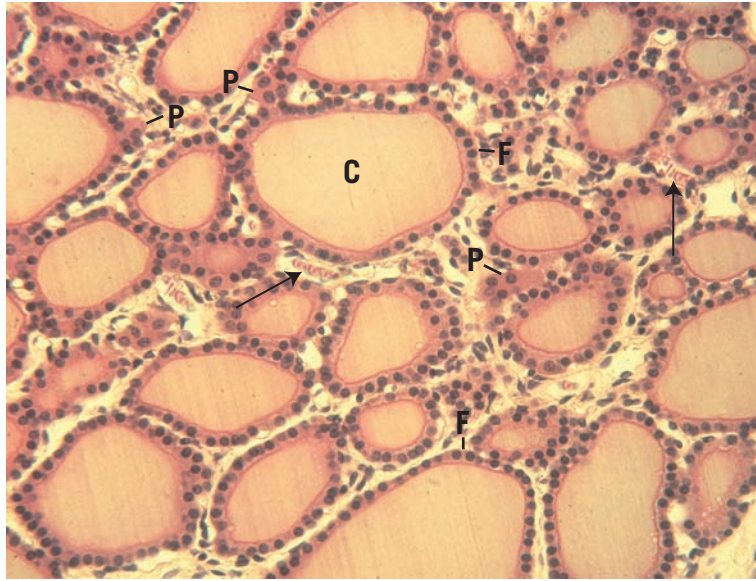

FIGURE 13.5. A light micrograph showing follicles within the thyroid gland. Each follicle is surrounded by a layer of follicular cells (F) and contains a central colloid-filled region (C). The follicular cells synthesize, and secrete thyroid hormones bound within a large protein molecule, thyroglobulin, which makes up most of the colloid. A second type of endocrine cell, the parafofollicular cell (P), is also present in the thyroid gland. It has no contact with the colloid and is often found in small clusters at or near the basal surfaces of the follicular cells. The parafofollicular cell synthesizes calcitonin and releases it into the rich network of capillaries (arrows) existing between the follicles ($\times 150$).

between the follicular cells. Both of these parenchymal cell types rest upon the basal lamina surrounding the follicle, which separates them from the abundant network of **fenestrated capillaries** in the connective tissue.

2. **Function.** Thyroid follicles synthesize, store, and release thyroid hormones.

B. Follicular cells (Figure 13.6)

1. Structure

- a. Follicular cells are normally cuboidal, but they become columnar when stimulated and squamous when inactive.
- b. They possess a distended rough endoplasmic reticulum (RER) with many ribosome-free regions, a supranuclear Golgi complex, many lysosomes, and rod-shaped mitochondria.
- c. Follicular cells also contain many small **apical vesicles**, which are involved in the transport and release of thyroglobulin and enzymes into the colloid.
- d. They possess short, blunt microvilli that extend into the colloid.

2. **Synthesis and release of the thyroid hormones thyroxine (T_4) and triiodothyronine (T_3)** occur by the sequence of events illustrated in Figure 13.7. These processes are evoked by **TSH**, which binds to G protein–linked receptors on the basal surface of follicular cells.

CLINICAL CONSIDERATIONS

Graves disease is characterized by a diffuse **enlargement of the thyroid gland** and **protrusion of the eyeballs** (exophthalmic goiter).

1. This disease is associated with the presence of columnar-shaped thyroid follicular cells, excessive production of thyroid hormones, and decreased amounts of follicular colloid.
2. It is caused by the binding of autoimmune immunoglobulin G (IgG) antibodies to TSH receptors, which stimulates the thyroid follicular cells.

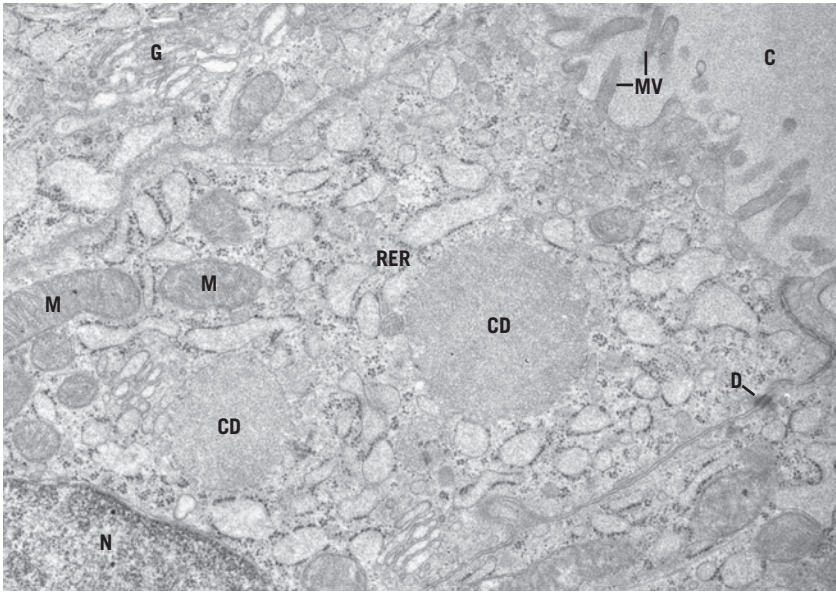

FIGURE 13.6. Electron micrograph of thyroid follicular cells. Two large colloid droplets (CD), a distended rough endoplasmic reticulum (RER) with many ribosome free regions, and a Golgi apparatus (G) are observed. Microvilli (MV) extend into the lumen of a follicle containing colloid (C). Also present are mitochondria (M), a nucleus (N) and a desmosome (D) ($\times 7,500$).

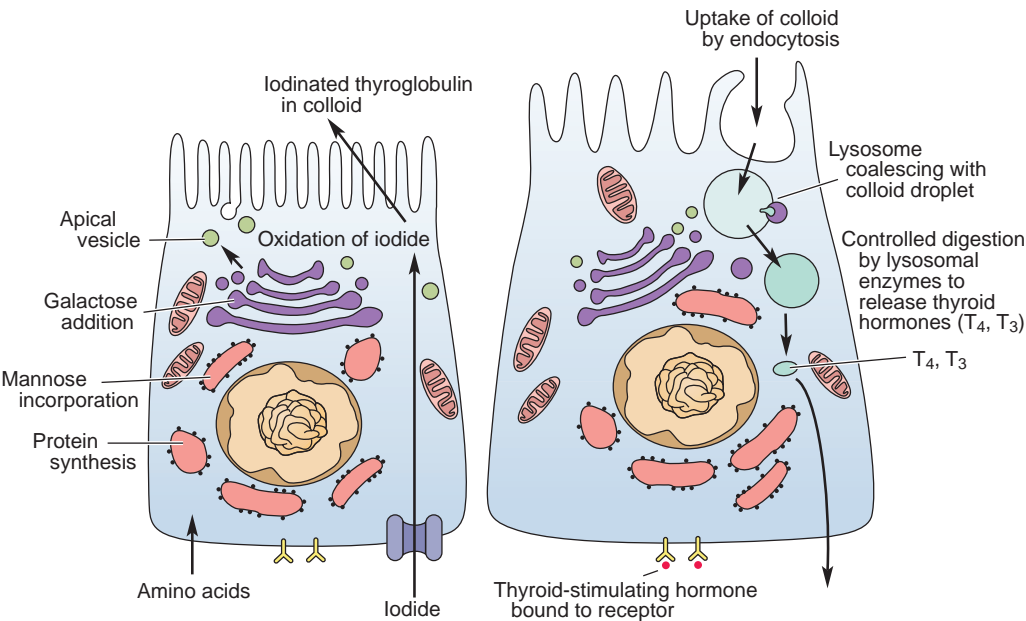

FIGURE 13.7. Synthesis and release of T_4 and T_3 by follicular cells of the thyroid gland. (A) Thyroglobulin is synthesized like other secretory proteins. Circulating iodide is actively transported into the cytosol, where a thyroid peroxidase oxidizes it and iodinates tyrosine residues on the thyroglobulin molecule; iodination occurs mostly at the apical plasma membrane. A rearrangement of the iodinated tyrosine residues of thyroglobulin in the colloid produces the iodothyronines T_4 and T_3 . (B) Binding of thyroid-stimulating hormone to receptors on the basal surface stimulates follicular cells to become columnar and to form apical pseudopods, which engulf colloid by endocytosis. After the colloid droplets fuse with lysosomes, controlled hydrolysis of iodinated thyroglobulin liberates T_3 and T_4 into the cytosol. These hormones move basally and are released basally to enter the bloodstream and lymphatic vessels. (Adapted with permission from Junqueira LC, Carneiro J, Kelley RO: *Basic Histology*, 9th ed. Stamford, CT, Appleton & Lange, 1998, p 403, and from Fawcett DW: *Bloom and Fawcett: A Textbook of Histology*, 12th ed. New York, Chapman & Hall, 1994, p 496.)

C. Parafollicular cells are also called **clear (C) cells** because they stain less intensely than thyroid follicular cells (Figures 13.5 and 13.8).

1. Parafollicular cells are present singly or in small clusters of cells between the follicular cells and basal lamina.
2. These cells belong to the population of **DNES cells**, also known as **APUD cells** (amine precursor uptake and decarboxylation cells), or enteroendocrine cells.
3. They possess elongated mitochondria, substantial amounts of RER, a well-developed Golgi complex, and many membrane-bound dense secretory granules.
4. They synthesize and release **calcitonin**, a polypeptide hormone, in response to high blood calcium levels.

D. Physiological effects of thyroid hormones

1. T_4 and T_3 act on a variety of target cells. These hormones **increase the basal metabolic rate** and thus promote heat production. They have broad effects on gene expression and the induction of protein synthesis.

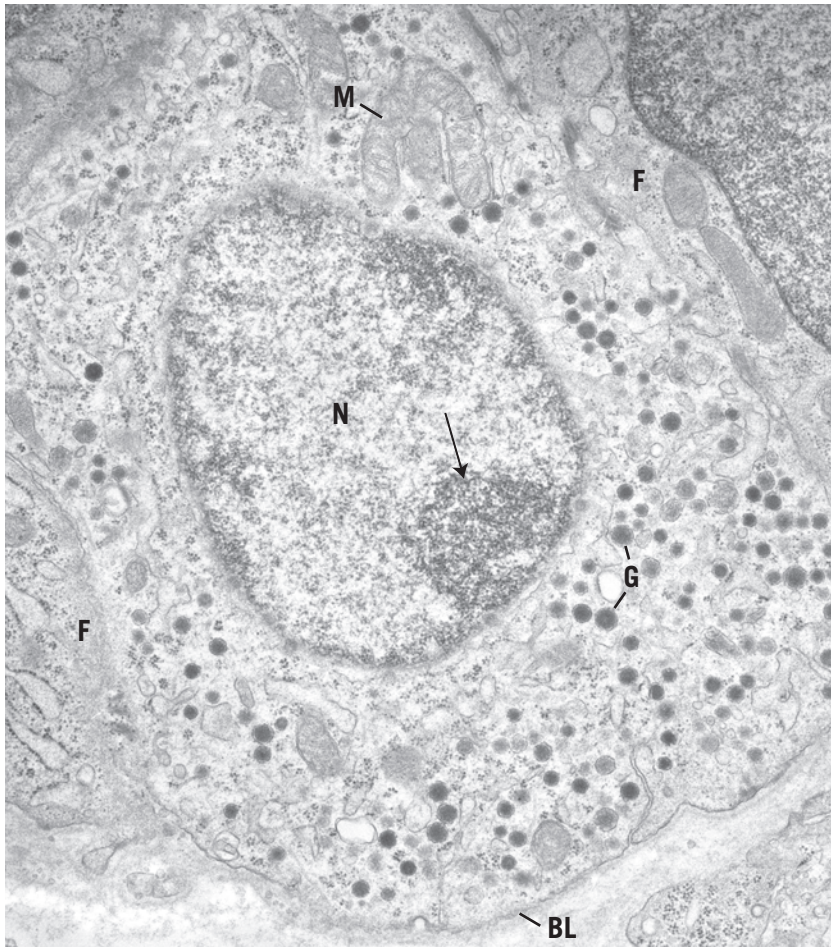

FIGURE 13.8. Electron micrograph of a parafollicular cell (clear cell, C cell) in the thyroid gland. This cell lies between the follicular cells (F) within the basal lamina (BL) enveloping the follicle. Its nucleus (N) displays a nucleolus (arrow), and its cytoplasm possesses elongated mitochondria (M). In response to high levels of calcium in the blood, the parafollicular cell releases the hormone calcitonin by exocytosis of the dense granules (G) in its cytoplasm. The calcitonin enters nearby fenestrated capillaries and lowers blood calcium levels by inhibiting osteoclast bone resorption throughout the body ($\times 7,000$).

2. **Calcitonin** functions primarily to lower blood calcium levels by inhibiting bone resorption by osteoclasts.

CLINICAL CONSIDERATIONS

Simple goiter (enlargement of the thyroid gland) is caused by insufficient iodine ($<10 \mu\text{g/day}$) in the diet.

1. It is usually not associated with either hyperthyroidism or hypothyroidism.
2. Simple goiter is treated by administration of dietary iodine.

V. PARATHYROID GLANDS (Figure 13.4)

A. Overview

1. The parathyroid glands are four small glands that lie on the posterior surface of the thyroid gland, embedded in its connective tissue capsule.
2. They have a parenchyma composed of two types of cells, **chief cells** and **oxyphil cells**.
3. They are supported by septa from the capsule, which penetrate each gland and also convey blood vessels (Figure 13.4) into its interior.
4. They become infiltrated with fat cells in older persons, and the number of oxyphil cells also increases.

B. Chief cells are small basophilic cells arranged in clusters (Figure 13.9).

1. Chief cells form anastomosing cords, surrounded by a rich, fenestrated capillary network.
2. These cells possess a central nucleus, a well-developed Golgi complex, abundant RER, small mitochondria, glycogen, and secretory granules of variable size.

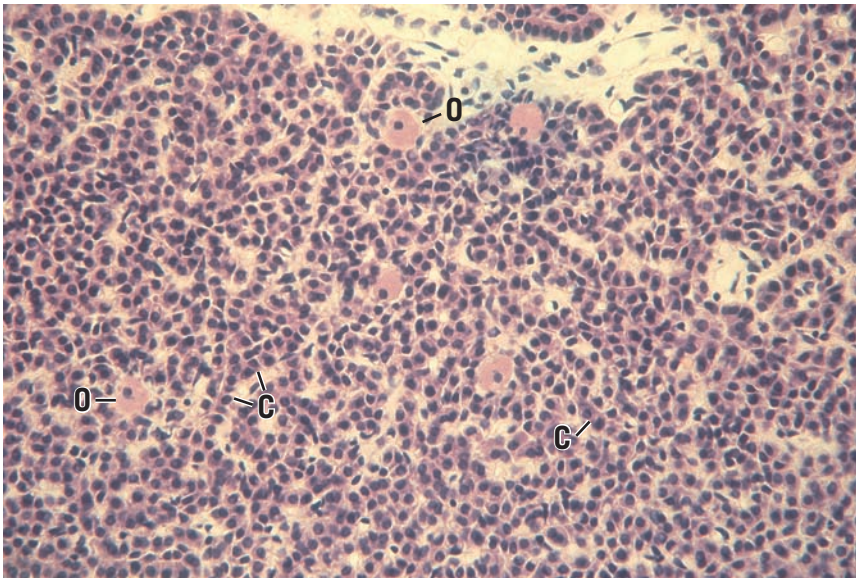

FIGURE 13.9. A light micrograph of the parathyroid gland. Chief cells (C) are small basophilic cells arranged in cords along capillaries. They synthesize and secrete parathyroid hormone that raises blood calcium levels primarily by mobilizing calcium from the bone. Oxyphil cells (O) are also present in the parathyroid gland. They are acidophilic, much larger than the chief cells and few in number, but they increase in number with age. Oxyphils contain many large elongated mitochondria but the function of these cells is not known ($\times 150$).

3. Function. They synthesize and secrete **parathyroid hormone (PTH, or parathormone)**, which raises blood calcium levels. High blood calcium levels **inhibit** the production of PTH.

C. Oxyphil cells are large, eosinophilic cells that are present singly or in small clusters within the parenchyma of the gland (Figure 13.9).

1. Oxyphil cells possess many large, elongated mitochondria, a poorly developed Golgi complex, and only a limited amount of RER.
2. Their function is not known.

D. PTH functions primarily to **increase blood calcium levels** by indirectly stimulating osteoclasts to resorb bone. With calcitonin, PTH provides a dual mechanism for regulating blood calcium levels. A near absence of PTH (hypoparathyroidism) may be caused by accidental surgical removal of the parathyroid glands, which leads to **tetany**, characterized by hyperexcitability and spastic skeletal muscle contractions throughout the body.

CLINICAL CONSIDERATIONS

Hyperparathyroidism is overactivity of the parathyroid glands, resulting in excess secretion of PTH and consequent bone resorption (see Chapter 7 II J 1).

1. Hyperparathyroidism is associated with **high blood calcium levels**, which may lead to deposition of calcium salts in the kidneys and the walls of blood vessels.
2. It may be caused by a benign tumor of the parathyroid glands.

VI. OVERVIEW—ADRENAL (SUPRARENAL) GLANDS (Figure 13.4)

Adrenal glands lie embedded in fat at the superior pole of each kidney. They are derived from two embryonic sources: the ectodermal neural crest, which gives rise to the **adrenal medulla**, and the mesoderm, which gives rise to the **adrenal cortex**. The adrenal glands are invested by their own collagenous capsule.

A. The **adrenal cortex** (Table 13.2) contains parenchymal cells that synthesize and secrete but **do not store** various steroid hormones. It is divided into three concentric histologically recognizable regions: the **zona glomerulosa**, **zona fasciculata**, and **zona reticularis** (Figure 13.10).

table 13.2 Adrenal Gland Cells and Hormones

Cell	Hormone	Function
Adrenal cortex		
Zona glomerulosa	Mineralocorticoids (mostly aldosterone)	Regulate electrolyte, water balance via effect on cells of renal tubules
Zona fasciculata	Glucocorticoids (cortisol, corticosterone)	Regulate carbohydrate metabolism by promoting gluconeogenesis; promote breakdown of proteins, fat; anti-inflammatory properties; suppress immune response
Zona reticularis	Weak androgens (dehydroepiandrosterone, androstenedione)	Promote masculine characteristics
Adrenal medulla		
Chromaffin cells	Epinephrine	Fight-or-flight response; increases heart rate, force of contraction; relaxes bronchiolar smooth muscle; promotes glycogenolysis, lipolysis Little effect on cardiac output, rarely used clinically
	Norepinephrine	



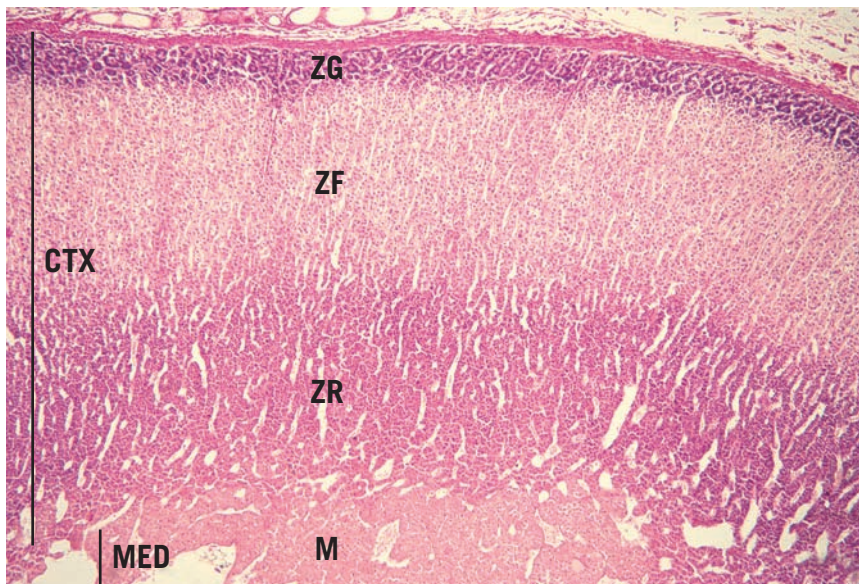

FIGURE 13.10. A light micrograph of the adrenal gland showing the different regions of the cortex (CTX) and a portion of the medulla (MED). Cells in the outermost zona glomerulosa (ZG) are arranged in clusters and secrete mineralocorticoids; cells in the middle zona fasciculata (ZF) are arranged in cords between sinusoidal capillaries and secrete glucocorticoids and small amount of androgens; and cells of the innermost zona reticularis (ZR) are arranged in anastomosing cords and secrete androgens and small amounts of glucocorticoids. Cells in the adrenal medulla (M), called chromaffin cells, synthesize, store, and secrete epinephrine and norepinephrine ($\times 16$).

1. Zona glomerulosa

- a. synthesizes and secretes **mineralocorticoids**, mostly **aldosterone** and some **deoxycorticosterone**. Hormone production is stimulated by angiotensin II and ACTH.
- b. is composed of small cells arranged in archlike cords and clusters. These cells have a few small lipid droplets, an extensive network of smooth endoplasmic reticulum (SER), and mitochondria with **shelflike cristae**.

2. Zona fasciculata

- a. synthesizes and secretes **glucocorticoids**, namely **cortisol** and **corticosterone**. Hormone production is stimulated by ACTH (Figure 13.11).
- b. is composed of columns of cells and **sinusoidal capillaries** oriented perpendicularly to the capsule.
- c. cells contain many lipid droplets and (in tissue sections) appear so vacuolated that they are called **spongiocytes** (Figure 13.12). These cells also possess spherical mitochondria with **tubular** and **vesicular cristae**, SER, RER, lysosomes, and **lipofuscin pigment granules**.

3. Zona reticularis

- a. synthesizes and secretes **weak androgens** (mostly **dehydroepiandrosterone** and some **androstenedione**) and perhaps small amounts of glucocorticoids. Hormone production is stimulated by ACTH.
- b. is composed of cells, arranged in anastomosing cords. Many large **lipofuscin pigment granules** are common in these cells (Figure 13.12) and are believed to represent lipid-containing residues of lysosomal digestion.

CLINICAL CONSIDERATIONS

Addison disease is characterized by secretion of inadequate amounts of adrenocortical hormones due to destruction of the adrenal cortex.

1. Addison disease is most often caused by an autoimmune disease or can be a sequela of tuberculosis.
2. This disease is life-threatening and requires steroid treatment.

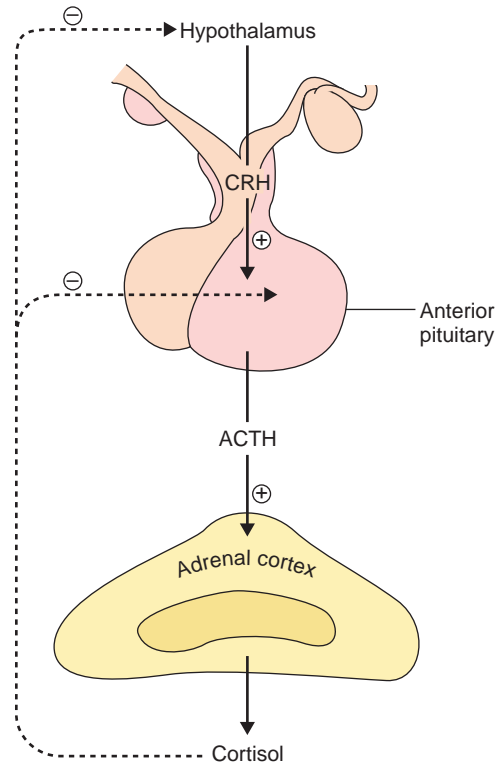

FIGURE 13.11. Regulation of glucocorticoid secretion by the adrenal cortex via stimulation by corticotropin-releasing hormone (CRH) and adrenocorticotropic hormone (ACTH) and the negative feedback of cortisol at both the pituitary and hypothalamic levels. (Adapted with permission from Junqueira LC, Carneiro J, Kelley RO: *Basic Histology*, 9th ed. Stamford, CT, Appleton & Lange, 1998, p 393.)

B. The **adrenal medulla** (Table 13.2) is completely invested by the adrenal cortex. It contains two populations of parenchymal cells, called **chromaffin cells**, which synthesize, store, and secrete the catecholamines **epinephrine** and **norepinephrine**. It also contains scattered **sympathetic ganglion cells**.

1. **Chromaffin cells** are large, polyhedral cells containing secretory granules that stain intensely with chromium salts (chromaffin reaction).
 - a. Chromaffin cells are arranged in short, irregular cords surrounded by an extensive capillary network.
 - b. They are innervated by **preganglionic sympathetic (cholinergic) fibers**, making these cells analogous in function to postganglionic sympathetic neurons.
 - c. They possess a well-developed Golgi complex, isolated regions of RER, and numerous mitochondria.
 - d. They also contain large numbers of membrane-bound granules containing one of the catecholamines, ATP, enkephalins, and **chromogranins**, which may function as binding proteins for epinephrine and norepinephrine.
2. **Catecholamine release** occurs in response to intense emotional stimuli and is mediated by the preganglionic sympathetic fibers that innervate the chromaffin cells.

CLINICAL CONSIDERATIONS

A **pheochromocytoma** is a tumor arising in catecholamine-secreting chromaffin cells of the adrenal medulla. The tumor is rare, it is found in both sexes, and 90% of the time it is benign. However, its secretion of excessive amounts of epinephrine and norepinephrine leads to **hypertension** (episodic or sustained), although the patient may remain asymptomatic. Increased levels of catecholamines and their metabolites in the urine are diagnostic of pheochromocytoma. If the tumor is detected early and is surgically removed, the hypertension is correctable, but if not, prolonged and sustained hypertension may prove fatal.

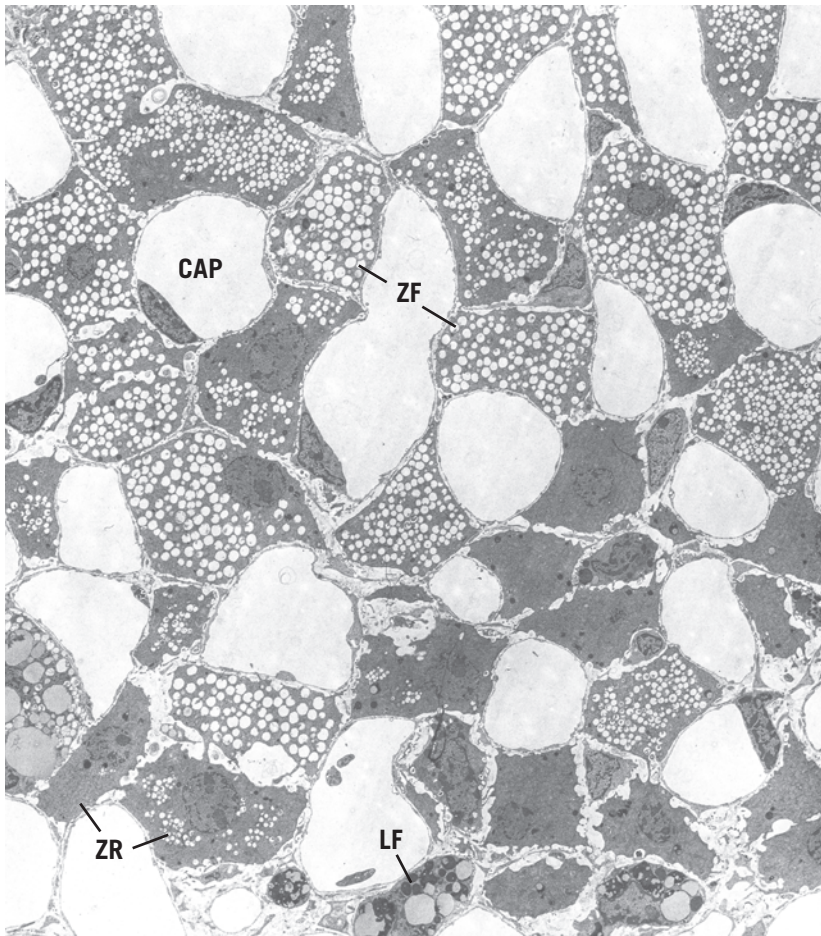

FIGURE 13.12. Cells of the zona fasciculata and zona reticularis are shown in this very low-power electron micrograph. Zona fasciculata cells (ZF) are called spongiocytes because of their appearance, which is caused by the extraction of the many lipid droplets in their cytoplasm that have been removed through the process of fixation and dehydration. The spongiocytes lie next to a rich network of sinusoidal capillaries (CAP), which have been cleared of erythrocytes by perfusion. Zona reticularis (ZR) cells are also observed and a few of them are filled with large lipofuscin (LF) pigment granules ($\times 1,500$).

C. Blood supply to the adrenal glands is derived from the superior, middle, and inferior adrenal arteries, which form three groups of vessels: to the capsule, to parenchymal cells of the cortex, and directly to the medulla.

1. Cortical blood supply

- a. A **fenestrated** capillary network bathes cells of the zona glomerulosa.
- b. **Straight, discontinuous, fenestrated** capillaries supply the zona fasciculata and zona reticularis.

2. Medullary blood supply

- a. **Venous blood** rich in hormones reaches the medulla via the discontinuous fenestrated capillaries that pass through the cortex.
- b. **Arterial blood** from direct branches of capsular arteries forms an extensive fenestrated capillary network among the chromaffin cells of the medulla.
- c. **Medullary veins** join to form the suprarenal vein, which exits the gland.

VII. PINEAL GLAND (PINEAL BODY, EPIPHYSIS)

A. Overview (Figure 13.4)

1. The pineal gland **projects from the roof of the diencephalon**.
2. Its secretions vary with the light and dark cycles of the day.
3. This gland has a capsule formed of the **pia mater**, from which septa (containing blood vessels and unmyelinated nerve fibers) extend to subdivide it into incomplete lobules.
4. It is composed primarily of pinealocytes and neuroglial cells.
5. It also contains calcified concretions (**brain sand**) in its interstitium. The function of these concretions is unknown, but they increase during short light cycles and decrease during periods of darkness.

B. Pinealocytes are pale-staining cells with numerous long processes that end in dilations near capillaries.

1. Pinealocytes contain many secretory granules, microtubules, microfilaments, and unusual structures called **synaptic ribbons**.
2. These cells synthesize and secrete **serotonin** (during the day) and **melatonin** (at night). Melatonin is used to treat jet lag and seasonal affective disorder (SAD), an emotional response to shorter daylight hours during the winter.
3. Pinealocytes may also produce **arginine vasotocin**, a peptide that appears to be an antagonist of LH and FSH.

C. Neuroglial (interstitial) cells resemble astrocytes, with elongated processes and a small, dense nucleus. They contain microtubules and many microfilaments and intermediate filaments.

Review Test

Directions: Each of the numbered items or incomplete statements in this section is followed by answers or completions of the statement. Select the ONE lettered answer that is BEST in each case.

1. Protein hormones act initially on target cells by
 - (A) attaching to receptors on the nuclear membrane.
 - (B) attaching to receptors in the nucleolus.
 - (C) diffusing through the plasma membrane.
 - (D) attaching to receptors on the plasma membrane.
 - (E) attaching to receptors on the rough endoplasmic reticulum membrane.
2. Which of the following statements concerning adrenal parenchymal cells is true?
 - (A) Those of the zona fasciculata produce androgens.
 - (B) Those of the adrenal medulla produce epinephrine and norepinephrine.
 - (C) Those of the zona glomerulosa produce glucocorticoids.
 - (D) Those of the cortex contain numerous secretory granules.
 - (E) Those of the zona reticularis produce mineralocorticoids.
3. Characteristics of pinealocytes include which one of the following?
 - (A) They produce melatonin and serotonin.
 - (B) They resemble astrocytes.
 - (C) They contain calcified concretions of unknown function.
 - (D) They act as postganglionic sympathetic cells.
 - (E) They are unaffected by dark and light cycles.
4. Prolactin is synthesized and secreted by which of the following cells?
 - (A) Acidophils in the pars distalis
 - (B) Basophils in the pars tuberalis
 - (C) Somatotrophs in the pars distalis
 - (D) Basophils in the pars intermedia
 - (E) Gonadotrophs in the pars distalis
5. ACTH is produced by which of the following cells?
 - (A) Chromophobes in the pars distalis
 - (B) Neurosecretory cells in the median eminence
 - (C) Basophils in the pars distalis
 - (D) Neurons of the paraventricular nucleus in the hypothalamus
 - (E) Basophils in the pars intermedia
6. The histological appearance of a thyroid gland being stimulated by TSH would show which of the following?
 - (A) Decreased numbers of follicular cells
 - (B) Increased numbers of parafollicular cells
 - (C) Column-shaped follicular cells
 - (D) An abundance of colloid in the lumen of the follicle
 - (E) Decreased numbers of parafollicular capillaries
7. A 40-year-old woman is diagnosed with Graves disease. Which of the following characteristics would be associated with her condition?
 - (A) Inadequate levels of iodine in her diet
 - (B) Weight gain
 - (C) Flattened thyroid follicular cells
 - (D) Excessive production of thyroid hormones
 - (E) Increased amounts of follicular colloid

8. Which one of the following hormones lowers blood calcium levels by inhibiting bone resorption?

- (A) Calcitonin
- (B) Epinephrine
- (C) Parathyroid hormone
- (D) Prolactin
- (E) T_3

9. A 51-year-old man underwent surgery for removal of a carcinoma on his trachea. After surgery, he suffered excessive nervousness, muscle cramps, and spasmodic skeletal muscle contractions in his arms, legs, and feet. Laboratory tests revealed markedly low levels of calcium in his blood. Treatment with intravenous calcium and vitamin D led to recovery in a few weeks. Which one of the following conditions is responsible for these symptoms in this patient following surgery?

- (A) Hypothyroidism
- (B) Hyperthyroidism
- (C) Hypoparathyroidism
- (D) Graves disease
- (E) Hyperparathyroidism

10. Which one of the following hormones plays a role in regulating body temperature by promoting heat production?

- (A) Calcitonin
- (B) Epinephrine
- (C) Parathyroid hormone
- (D) Prolactin
- (E) T_3

Answers and Explanations

- 1. D.** Protein hormones initiate their action by binding externally to transmembrane receptor proteins in the target-cell plasma membrane. Receptors for some hormones (e.g., thyroid-stimulating hormone, serotonin, epinephrine) are linked to G proteins; other receptors, including those for insulin and growth hormone, have protein kinase activity (see Chapter 13 II A).
- 2. B.** Chromaffin cells in the adrenal medulla synthesize and store epinephrine and norepinephrine in secretory granules, which also contain ATP, chromogranins, and enkephalins. The cortical parenchymal cells of the zona fasciculata produce glucocorticoids, and those of the zona glomerulosa produce mineralocorticoids. The cortical parenchymal cells do not store their secretory products and thus do not contain secretory granules (see Chapter 13 VI).
- 3. A.** Pinealocytes, the parenchymal cells of the pineal gland, produce melatonin at night and serotonin during the day. The pineal gland also contains neuroglial cells that resemble astrocytes, and its interstitium has calcified concretions called brain sand (see Chapter 13 VII).
- 4. A.** Prolactin is produced by mammatrophs, one of the two types of acidophils located in the pars distalis of the pituitary gland. As their name implies, these cells produce a hormone that regulates the development of the mammary gland during pregnancy and lactation (see Chapter 13 III A).
- 5. C.** ACTH is produced by corticotrophs, a type of basophil, present in the pars distalis of the pituitary gland (see Chapter 13 III A).
- 6. C.** Stimulation of the thyroid gland by TSH causes the follicular cells to become more active and column shaped. They form apical pseudopods and engulf colloid, which is removed from the lumen of the follicle by endocytosis and broken down by controlled lysosomal hydrolysis to yield the thyroid hormones T_3 and T_4 . Parafollicular cells and capillaries do not contain receptors for TSH (see Chapter 13 IV).
- 7. D.** Graves disease (exophthalmic goiter) results in an enlarged thyroid gland due to stimulation of the follicular cells by binding of autoimmune antibodies to TSH receptors. Follicular cells actively remove colloid from the lumen of the follicles. Heat intolerance and weight loss are common, but the disease is not caused by iodine deficiency (see Chapter 13 IV B Clinical Considerations).
- 8. A.** Calcitonin lowers blood calcium levels and thus has an effect antagonistic to that of parathyroid hormone. It is produced by parafollicular cells of the thyroid gland (see Chapter 13 IV D).
- 9. C.** Upon removal of the carcinoma from his neck, the parathyroid glands were also removed or damaged, causing hypoparathyroidism (a lack of parathyroid hormone which increases blood calcium). Treatment with calcium (and vitamin D, which aids in its absorption) corrected these symptoms. The marked neuromuscular irritability in the absence of calcium reveals its importance in regulating skeletal muscle contraction (see Chapter 13 V D).
- 10. E.** T_3 and T_4 both increase the basal metabolic rate, which affects heat production and body temperature. These thyroid hormones also have many other effects (see Chapter 13 IV D).

I. OVERVIEW—THE SKIN

- A. The skin is the heaviest organ, about 16% of the total body weight.
- B. It is composed of two layers, the **epidermis** and **dermis**, which interdigitate to form an irregular contour.
- C. A deeper superficial fascial layer, the **hypodermis**, lies under the skin. This layer, which is not considered part of the skin, consists of loose connective tissue that binds skin loosely to the subjacent tissue.
- D. The skin contains several **appendages** (sweat glands, hair follicles, sebaceous glands, and nails). The skin and its appendages are called the **integument**.
- E. **Function.** The skin protects the body against injury, desiccation, and infection; regulates body temperature; absorbs ultraviolet (UV) radiation, which is necessary for synthesis of vitamin D; and contains receptors for touch, temperature, and pain stimuli from the external environment.

II. EPIDERMIS

A. Overview—Epidermis

1. The epidermis is the **superficial layer** of the skin. Primarily of **ectodermal origin**, it is classified as **stratified squamous keratinized epithelium**. The epidermis is composed predominantly of **keratinocytes** and three other types of cells: **melanocytes**, **Langerhans cells**, and **Merkel cells**.
2. The epidermis is constantly being regenerated. **Regeneration**, which occurs approximately every 30 days, is carried out by the mitotic activity of keratinocytes, which normally divide at night.
3. The epidermis has deep downgrowths called **epidermal ridges** that **interdigitate** with projections of the dermis (**dermal ridges**), resulting in a highly irregular interface. Each dermal ridge is often further subdivided into two secondary dermal ridges by a narrow downgrowth of the epidermis, called an **interpapillary peg**. Where the epidermis overlies the dermal ridges, surface ridges are produced. On the fingertips, these surface ridges are visible as **fingerprints**, whose configuration is genetically determined and thus unique to each individual.

B. Layers of the epidermis (Figure 14.1, Table 14.1)

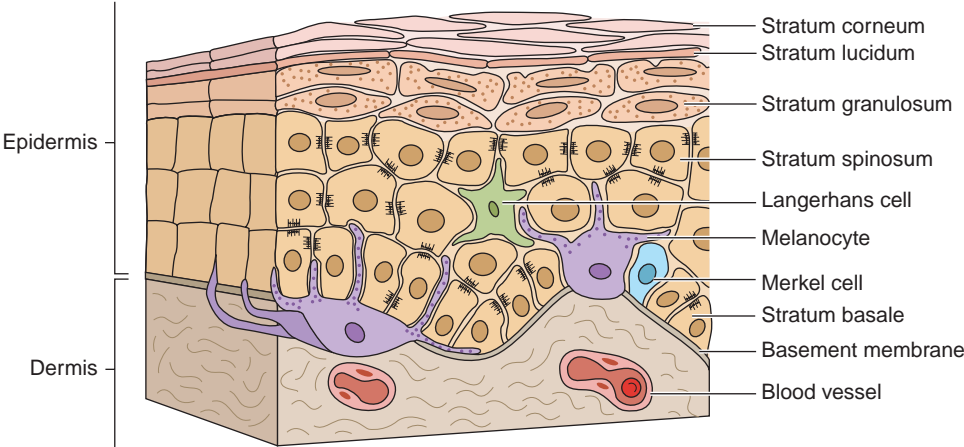

FIGURE 14.1. Layers of epidermis. The stratum lucidum is present only in thick skin and is best observed in skin from the palms of the hands and the soles of the feet. Melanocytes lie between keratinocytes in the stratum basale. (Adapted with permission from Ham AH, Cormack DH: *Histology*, 8th ed. Philadelphia, Lippincott, 1979, p 625.)

table 14.1 Histological Features of Skin		
Divisions	Layers	Characteristics
Epidermis*	Stratum corneum	The most superficial layer of epidermis Many flattened dead “cells” called squames, packed with keratin filaments Surface cells are sloughed
	Stratum lucidum	Indistinct homogeneous layer of keratinocytes; present only in thick skin Cells lack nuclei and organelles Cytoplasm is packed with keratin filaments and eleidin
	Stratum granulosum	Flattened nucleated keratinocytes arranged in 3–5 layers Cells contain many coarse keratohyalin granules associated with tonofilaments Membrane-coating (waterproofing) granules occasionally present Present only in thick skin
	Stratum spinosum	Several layers of keratinocytes, called prickle cells because they appear spiny Desmosomes, associated with tonofilaments, connect cells between processes (intercellular bridges) Keratinocytes contain membrane-coating (waterproofing) granules Keratinocytes are mitotically active, especially in deeper layers Langerhans cells also in this layer
	Stratum basale (stratum germinativum)	Deepest layer of epidermis, composed of a single layer of tall cuboidal keratinocytes Keratinocytes are mitotically active Melanocytes and Merkel cells also are present in this layer
Dermis†	Papillary layer	Superficial thin layer of connective tissue that interdigitates with epidermal ridges of the epidermis Forms dermal papillae where Meissner corpuscles and capillary loops may be found Contains delicate collagen (type I and type III) fibers Contains anchoring fibrils (type VII collagen), microfibrils (fibrillin), and elastic fibers
	Reticular layer	Extensive part of the dermis, lying deep to the papillary layer Contains thick bundles of collagen (type I) fibers and elastic fibers Arteries, veins, and lymphatics are present Location of sweat glands and their ducts, Pacinian corpuscles, and nerves In thin skin, contains hair follicles, sebaceous glands, and arrector pili muscles

*Stratified squamous keratinized epithelium.

†Dense, irregular connective tissue.

1. The **stratum basale (stratum germinativum)** is the **deepest layer** of the epidermis and is composed of keratinocytes that are cuboidal to columnar in shape. These **mitotically active** cells are attached directly to the basal lamina of the basement membrane by **hemidesmosomes** (see Chapter 5 III B) and to each other by desmosomes. This layer also contains **melanocytes** and **Merkel cells**.
2. The **stratum spinosum** consists of a few layers of polyhedral keratinocytes (**prickle cells**). Their extensions, termed “intercellular bridges” by early histologists, are now known to terminate in **desmosomes** (see Chapter 5 II A 3). This layer also contains **Langerhans cells**.
 - a. Keratinocytes in the deeper aspects of the stratum spinosum are also **mitotically active**.
 - b. The **Malpighian layer** (stratum malpighii) consists of the stratum spinosum and stratum basale. Nearly all of the mitotic activity in the epidermis occurs in this region, and cell division occurs at night.
 - c. In the superficial regions of the stratum spinosum are keratinocytes that contain **membrane-coating granules**. The contents of these granules are released into the intercellular spaces in the form of lipid-containing sheets that are **impermeable to water and many foreign substances**.

CLINICAL CONSIDERATIONS

A. UV radiation and skin damage

1. Exposure of unprotected skin to UV light can cause harmful effects to the cells, even in the absence of sunburn.
 2. Sunscreen with an SPF (sun protection factor) rating of 15 or higher may protect against UVB wavelengths but offers no protection against the longer UVA wavelengths.
 3. Recent studies have shown that UVA may be an important factor in photoaging and may ultimately lead to the development of skin cancer (especially basal cell carcinoma and melanoma) later in life.
- B. Skin cancers** commonly originate from cells in the epidermis. These cancers usually can be treated successfully if they are diagnosed early and surgically removed.
1. **Basal cell carcinoma** arises from basal keratinocytes.
 2. **Squamous cell carcinoma** arises from cells of the stratum spinosum.
- C. Malignant melanoma** is a form of skin cancer that can be life-threatening.
1. This form of cancer originates from **melanocytes** that divide, transform, and invade the dermis and then enter the lymphatic and circulatory systems, **metastasizing** to a wide variety of organs.
 2. Treatment involves **surgical removal** of the skin lesion and regional lymph nodes. **Chemotherapy** is also required because of the extensive metastases.
 3. Malignant melanoma constitutes about 3% of cancers.

3. The **stratum granulosum** is the most superficial layer in which nuclei are still present. It comprises three to five layers of flattened keratinocytes that contain **keratohyalin granules**, **bundles of keratin filaments** (tonofilaments), and occasional **membrane-coating granules**.
 - a. Keratohyalin granules (not membrane bound) contain histidine- and cystine-rich proteins, which bind the keratin filaments together.
 - b. The cytoplasmic aspect of the plasma membrane of keratinocytes in the stratum granulosum is reinforced by an electron-dense layer 10 to 12 nm thick.
4. The **stratum lucidum** is a clear, homogeneous layer just superficial to the stratum granulosum; it is often difficult to distinguish in histological sections. It is found only in **palmar and plantar skin**. This layer consists of keratinocytes that **have neither nuclei nor organelles** but contain keratin filaments and **eleidin**, a transformation product of keratohyalin.
5. The **stratum corneum** is the most **superficial layer** of the epidermis (Figure 14.2). It may consist of as many as 15 to 20 layers of flattened, nonnucleated dead “cells” filled with **keratin**. These **nonviable scalelike** structures are called **squames** (or horny cells), and have the shape of a 14-sided polygon. The outermost layer of squames is continuously shed by **desquamation**.

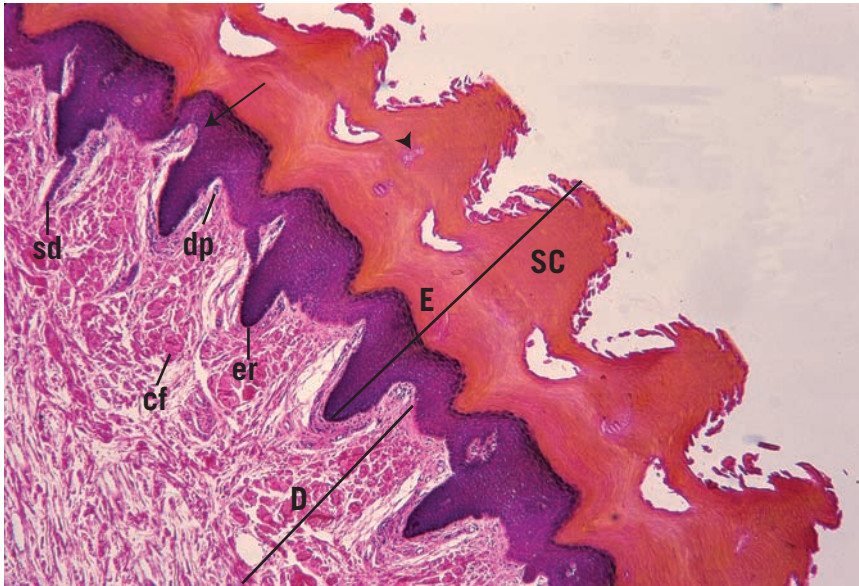

FIGURE 14.2. A light micrograph of thick skin from a fingertip. The boundary between the epidermis (E) and the dermis (D) is markedly irregular due to epidermal downgrowths, called epidermal ridges (er), which interdigitate with dermal ridges, called dermal papillae (dp). The epidermis (E) over the fingertips is very thick due to its stratum corneum (sc), which forms surface ridges that are visible as fingerprints. Sweat gland ducts (sd) penetrate the base of the epidermal ridges (at the tips of the inter-papillary pegs) and travel through all of the epidermal layers including the stratum corneum (arrowhead) to release sweat from the body. Meissner corpuscles (arrow) and capillary loops are present in the dermal papillae of the papillary layer of dermis, while thick collagen fibers (cf) and larger blood vessels are found in its reticular layer ($\times 16$).

CLINICAL CONSIDERATIONS

Psoriasis

1. Psoriasis is a condition in which reddened, inflamed patches of skin, having a whitish, flaky layer on top, appear almost anywhere on the body.
2. It is caused by an **increase in mitotic activity** of cells in the malpighian layer of the epidermis (stratum basale and stratum spinosum) that have a **shorter than normal cell cycle**.
3. The fast-growing epidermis promotes increased blood flow to nourish the accelerated growth, and inflammation may occur (both causing redness).
4. In psoriasis, the epidermis is often renewed in only days rather than in about a month.

C. Nonkeratinocytes in the epidermis

1. **Melanocytes** (Figure 14.1) are present in the **stratum basale** and originate from neural crest.
 - a. These cells synthesize a **dark brown pigment (melanin)** in oval-shaped organelles (**melanosomes**). Melanosomes contain **tyrosinase**, a UV-sensitive enzyme directly involved in melanin synthesis.
 - (1) The number of melanocytes per unit area of skin appears to be the same in dark- and light-skinned people.
 - (2) Pigmentation differences are due to the rate of melanin synthesis, melanosome size, content, rate of transfer, and degradation patterns
 - (3) Melanin protects against tissue damage caused by UV radiation.
 - b. **Long melanosome-containing processes** of the melanocytes extend between the cells of the stratum basale and stratum spinosum. Melanin is transferred via a unique

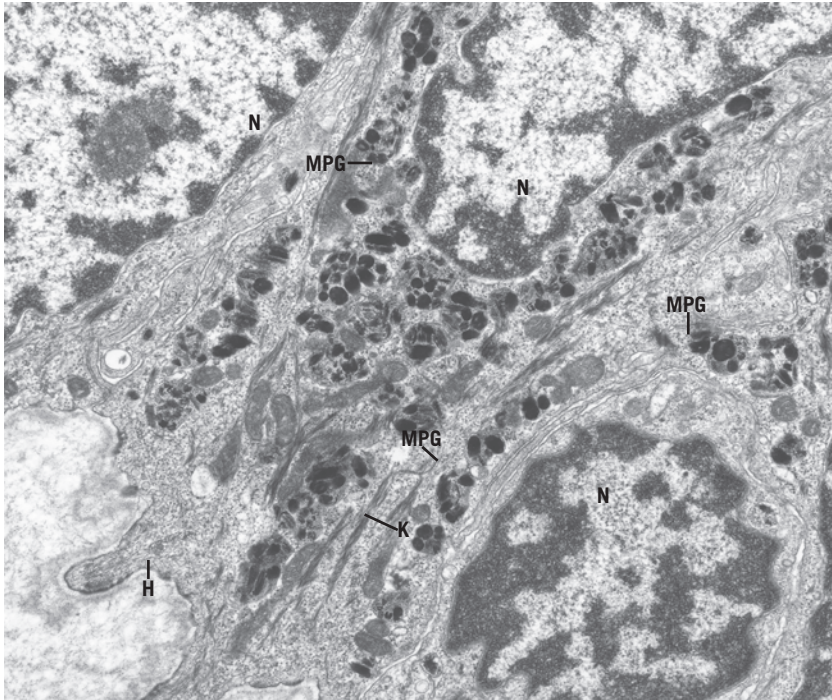

FIGURE 14.3. An electron micrograph of keratinocytes in the stratum basale of skin. Melanin pigment granules (MPG) are abundant in the cytoplasm, having been transferred to the cells via melanocyte processes. A few keratin filaments (K), mitochondria, and portions of nuclei (N) are observed. The base of keratinocytes in this layer attaches to the basal lamina by hemidesmosomes (H), and they attach to neighboring cells by way of desmosomes ($\times 9,500$).

mechanism known as **cytokrine secretion** from these melanosome-filled tips into keratinocytes (Figure 14.3) of these layers.

2. **Langerhans cells** are **dendritic cells** (so named because of their long processes) that originate in the bone marrow. They are located primarily in the **stratum spinosum**, contain characteristic paddle-shaped **Birbeck granules**, and function as **antigen-presenting cells** in immune responses to contact antigens (contact allergies) and some skin grafts (see Chapter 12 III).
3. **Merkel cells** are present in small numbers in the **stratum basale**, near areas of well-vascularized, richly innervated connective tissue.
 - a. They possess desmosomes and keratin filaments, suggesting an epithelial origin.
 - b. Their pale cytoplasm contains **small, dense-cored granules** that are similar in appearance to those in some cells of the diffuse neuroendocrine system (DNES).
 - c. They receive afferent nerve terminals and are believed to function as **sensory mechanoreceptors**.

D. Thick and thin skin are distinguished on the basis of the **thickness of the epidermis**.

1. **Thick skin** has an epidermis that is **400 to 600 μm thick**.
 - a. It is characterized by a prominent stratum corneum, a well-developed stratum granulosum, and often a distinct stratum lucidum.
 - b. It lines the palms of the hands and the soles of the feet.
 - c. Thick skin **lacks** hair follicles, sebaceous glands, and arrector pili muscles.
2. **Thin skin** has an epidermis that is **75 to 150 μm thick**.
 - a. It has a less prominent stratum corneum than thick skin and generally lacks a stratum granulosum and stratum lucidum, although it contains individual cells that are similar to the cells of these layers.
 - b. Thin skin covers most of the body and contains hair follicles, sebaceous glands, and arrector pili muscles.

CLINICAL CONSIDERATIONS

Epidermolysis bullosa is a group of **hereditary** diseases of the skin characterized by **blister formation** following minor trauma. These diseases are caused by **defects in the keratinocyte intermediate filaments** that provide mechanical stability and in the **anchoring fibrils** that attach the epidermis to the dermis.

III. DERMIS

The dermis is the layer of the skin underlying the epidermis. It is of **mesodermal origin** and is composed of dense, irregular connective tissue that contains many **type I collagen fibers** and networks of thick **elastic fibers**. Although it is divided into a **superficial** papillary layer and a **deeper**, more extensive reticular layer, no distinct boundary exists between these layers (Table 14.1).

- A. The **dermal papillary layer** is uneven (Figure 14.2) and forms **dermal ridges (dermal papillae)**, which interdigitate with the epidermal downgrowths (epidermal ridges). This dermal layer is composed of thin, loosely arranged fibers and cells and contains capillary loops and **Meissner corpuscles**, which are fine-touch receptors (i.e., making it possible to specifically identify two different coins in your pocket simply by feeling them).
- B. The **dermal reticular layer** constitutes the major portion of the dermis. It is composed of **dense bundles of collagen fibers and thick elastic fibers**. In its deeper aspects, it may contain **Pacinian corpuscles** (Figure 14.4), which are pressure receptors, as well as **Krause end-bulbs** (formerly thought to be cold receptors, but their function is uncertain).

CLINICAL CONSIDERATIONS

Keloids are swellings in the skin that result from increased collagen formation in hyperplastic scar tissue. They are most prevalent in African Americans.

IV. GLANDS IN THE SKIN (Figure 14.5)

- A. **Eccrine sweat glands** (Figure 14.4) are **simple coiled tubular glands** consisting of a secretory unit and a single duct. These glands are present in skin throughout the body.
 1. The **secretory unit of eccrine sweat glands** is embedded in the dermis and is composed of three cell types.
 - a. **Dark cells** line the lumen of the gland and contain many mucinogen-rich secretory granules.
 - b. **Clear cells** underlie the dark cells, are rich in mitochondria and glycogen, and contain intercellular canaliculi that extend to the lumen of the gland. These cells secrete a watery, electrolyte-rich material.
 - c. **Myoepithelial cells** lie scattered in an incomplete layer beneath the clear cells. They contract and aid in expressing the gland's secretions into the duct.
 2. The **duct** (Figure 14.4) of **eccrine sweat glands** is **narrow** and lined by **stratified cuboidal epithelial cells**, which contain many keratin filaments and have a prominent terminal web. The cells forming the external (basal) layer of the duct have many mitochondria and a prominent nucleus.
 - a. The duct leads from the secretory unit through the superficial portions of the dermis to penetrate an **interpapillary peg** of the epidermis and spiral through all of its layers to deliver sweat to the outside (Figure 14.2).

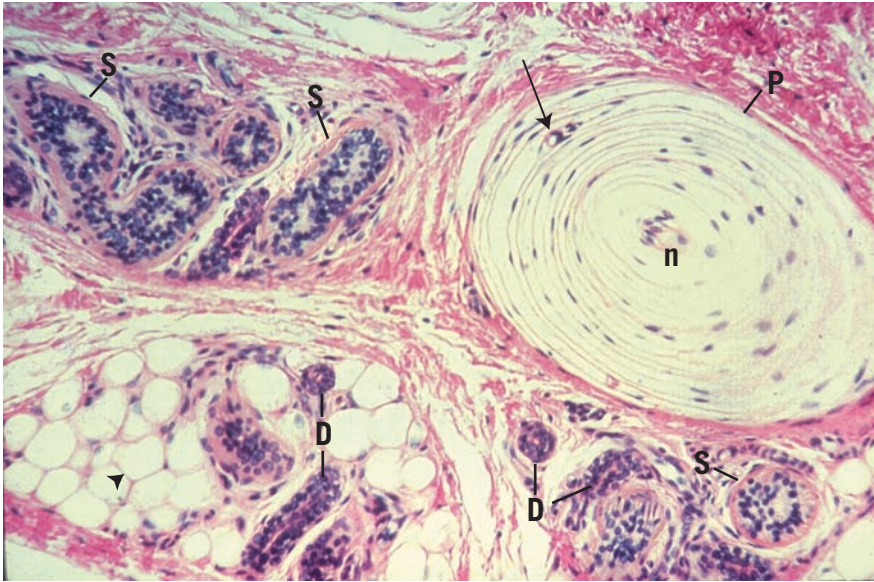

FIGURE 14.4 A light micrograph of eccrine sweat glands and a Pacinian corpuscle in the dermis of the skin. Sweat glands are also present in the hypodermis among adipose cells (*arrowhead*). The secretory units (S) of the sweat glands are wrapped by fingerlike processes of myoepithelial cells (M) and stain more lightly than the ducts (D) that are lined by a stratified cuboidal epithelium. This Pacinian corpuscle (P) lies deep in the dermis and is composed of a centrally located nerve (n) surrounded by concentric layers of connective tissue. The nuclei of fibroblasts are seen and so is a capillary (*arrow*), which helps to nourish the structure. Pacinian corpuscles are mechanoreceptors that respond to deep pressure ($\times 150$).

- b. As the secreted material passes through the duct, its cells reabsorb some electrolytes and excrete other substances (such as urea, lactic acid, ions, and certain drugs).

CLINICAL CONSIDERATIONS

Hyperhidrosis is a disorder of excessive sweating caused by overperspiration from secretion by eccrine sweat glands in the skin. Treatment with drugs have been unsatisfactorily in alleviating the symptoms of this condition, but injecting a highly diluted form of **Botox** directly into the skin on the palms of the hands, soles of the feet, or of the axillae offers relief. The toxin blocks sympathetic nerve impulses to the cells of the eccrine sweat glands and decreases their ability to secrete. A single injection of Botox may provide months of relief, and the injections can be repeated when excessive sweating resumes.

B. Apocrine sweat glands (Figure 14.5) include the **large, specialized sweat glands** in various areas of the body (e.g., axilla, areola of the nipple, perianal region) and the ceruminous (wax) glands of the external auditory canal.

1. These glands do not begin to function until puberty and are **responsive to hormonal influences**.
2. Their large coiled secretory units are enveloped by scattered myoepithelial cells.
3. These glands empty their viscous, odorless secretions into hair follicles at a location superficial to the entry of sebaceous gland ducts. Bacteria act on these secretions to produce odors that are somewhat specific to each individual.
4. Although the term **apocrine** implies that a portion of the cytoplasm becomes part of the secretion, electron micrographs have shown that the **cytoplasm does not become part of the secretions** of apocrine sweat glands.



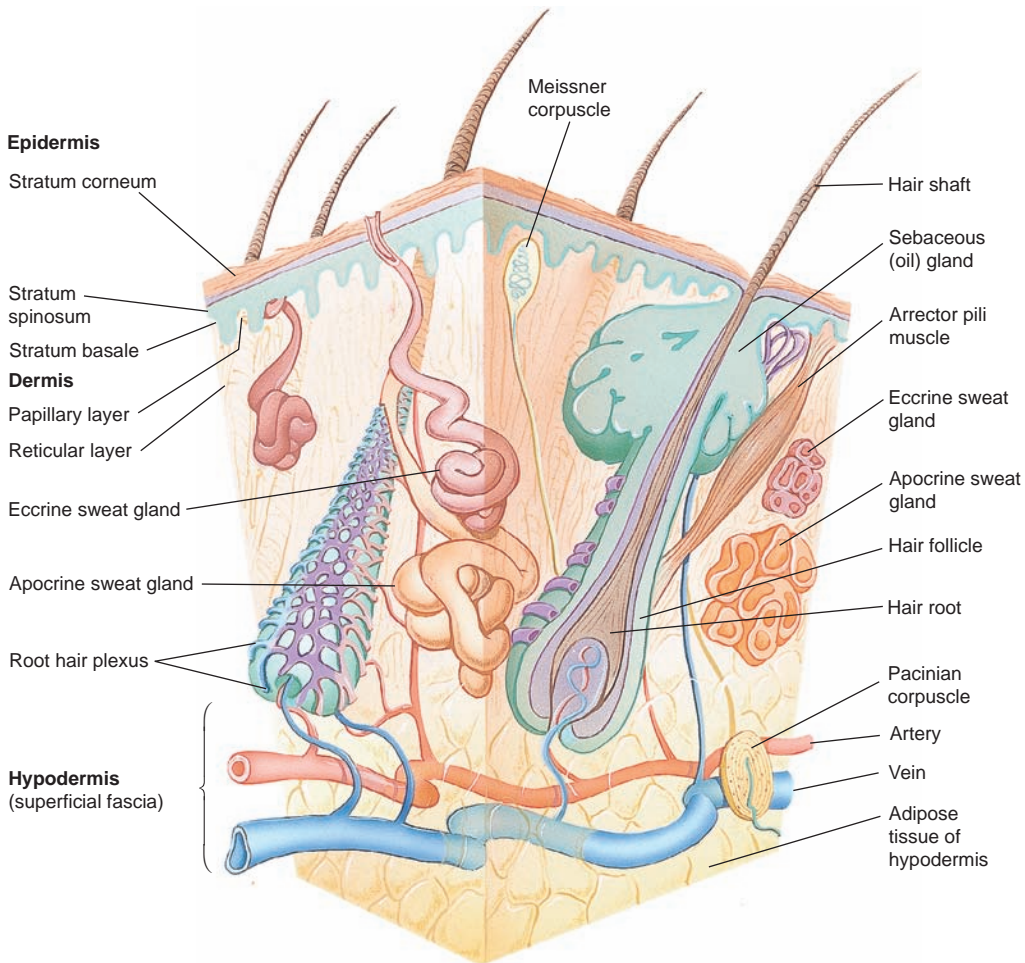

Skin and its appendages, **hair**, **sweat glands** (both **eccrine** and **apocrine**), **sebaceous glands**, and **nails**, are known as the **integument**. Skin may be **thick** or **thin**, depending on the thickness of its epidermis. Thick skin epidermis is composed of five distinct layers of **keratinocytes** (strata basale, spinosum, granulosum, lucidum, and corneum) interspersed with three additional cell types, **melanocytes**, **Merkel cells**, and **Langerhans cells**. Thin skin epidermis lacks strata granulosum and lucidum, although individual cells that constitute the absent layers are present.

FIGURE 14.5. A diagram illustrating skin and its derivatives. (From Gartner LP, Hiatt JL: *Color Atlas of Histology*, 5th ed. Baltimore, Lippincott William & Wilkins, 2009, p 230.)

C. Sebaceous glands (Figure 14.5) are **branched acinar glands** having a lobular appearance. The clustered acini of one sebaceous gland empty into a single short duct.

1. The duct empties into the neck of a hair follicle.
2. Sebaceous glands are embedded in the dermis over most of the body's surface but are absent from the palms and soles. They are most abundant on the face, forehead, and scalp.
3. These **holocrine glands** release **sebum** (composed of an oily secretion and degenerating epithelial cells).

V. HAIR FOLLICLE AND ARRECTOR PILI MUSCLE (Figure 14.6)

A. A hair follicle is an **invagination of the epidermis** extending deep into the dermis.

1. The **hair shaft** is a long, slender filament in the center of the follicle that extends above the surface of the epidermis. It consists of an inner **medulla**, **cortex**, and outer **cuticle of the hair**. At its deep end, it is continuous with the **hair root**.

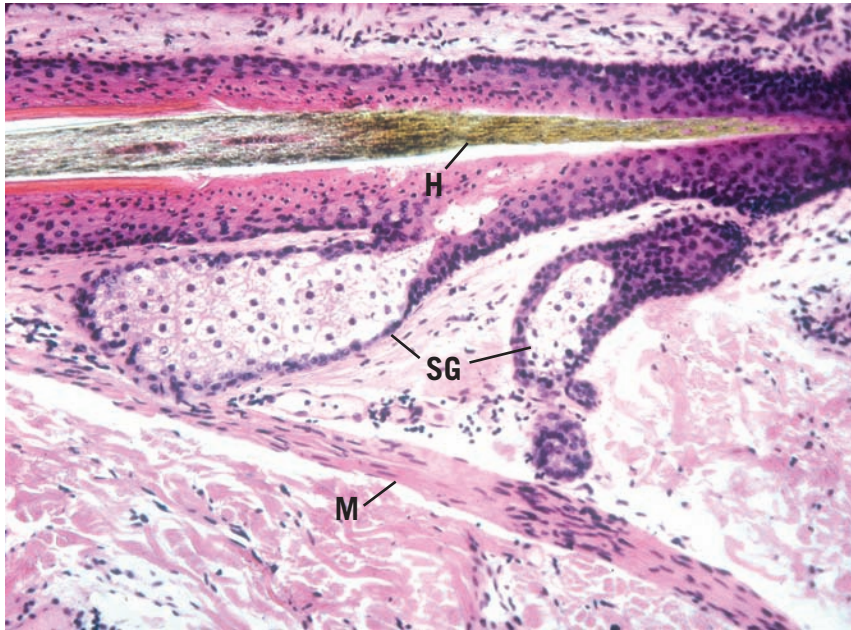

FIGURE 14.6. Light micrograph showing a portion of a hair follicle in thin skin. A hair shaft (H) is present within the follicle and the surface of the skin is out of view at the right. Two sebaceous glands (SG) and an arrector pili muscle (M) are also observed. This muscle originates in the papillary layer of the dermis and passes obliquely to insert on the hair follicle. When it contracts, it causes the hair to stand more upright, makes the surface of the skin dimple (causing “goose flesh”), and compresses the sebaceous gland so that it expresses sebum into the shaft of the hair follicle ($\times 50$).

2. The **hair bulb** is the terminal expanded region of the hair follicle in which the hair is rooted. It is deeply indented by a **dermal papilla**, which contains a capillary network necessary for sustaining the follicle. The hair bulb contains cells that form the internal root sheath and medulla of the hair shaft.
3. The **internal root sheath** lies deep to the entrance of the sebaceous gland. It is composed of the **Henle layer**, the **Huxley layer**, and the **cuticle**.
4. The **external root sheath** is a direct continuation of the stratum malpighii of the epidermis.
5. The **glassy membrane** is a **noncellular layer**, a thickening of the basement membrane. It separates the hair follicle from the surrounding dermal sheath.

- B.** The **arrector pili muscle** attaches at an **oblique angle to the dermal sheath** surrounding a hair follicle.
1. It extends superficially to underlie sebaceous glands, passing through the reticular layer of the dermis and **inserting into the papillary layer** of the dermis.
 2. The contraction of this **smooth muscle** elevates the hair and is responsible for formation of goose bumps, caused by depressions of the skin where the muscle attaches to the papillary layer of the dermis.

VI. NAILS (Figure 14.7)

Nails are located on the distal phalanx of each finger and toe.

- A.** Nails are hard keratinized plates that rest on the nail bed of the epidermis.

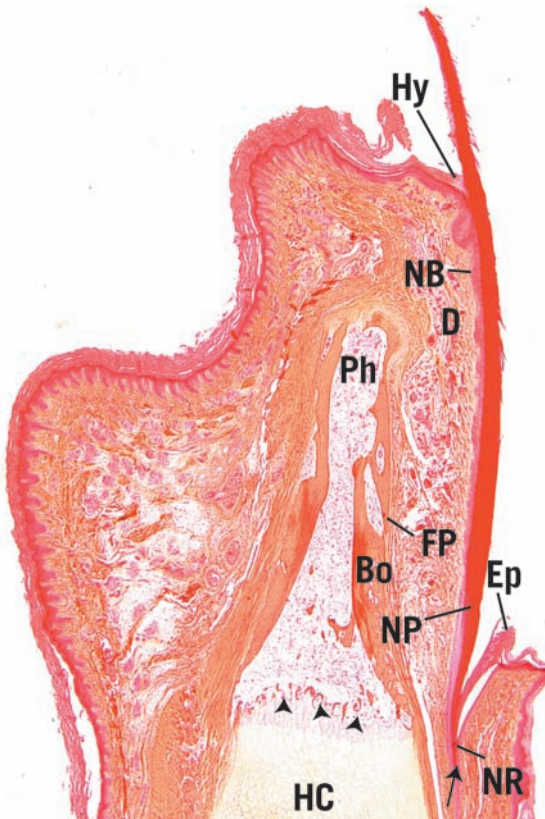

FIGURE 14.7. A fingernail on the dorsal surface of a distal phalanx (Ph) is illustrated. The highly keratinized nail plate (NP) extends deep into the dermis (D) to form the nail root (NR). The epidermis of the distal phalanx forms a continuous fold, resulting in the eponychium (Ep), or cuticle, the nail bed (NB) underlying the nail plate, and the hyponychium (Hy). The epithelium (arrow) surrounding the nail root is responsible for the continuous elongation of the nail. The dermis between the nail bed and the bone (Bo) of the distal phalanx is tightly secured to the fibrous periosteum (FP). The presence of hyaline cartilage (HC) and endochondral osteogenesis (arrowheads) indicate that this is a developing finger.

- B.** At the proximal end, each is covered by a fold of epidermis, called the **cuticle** or **eponychium**, which corresponds to the stratum corneum. The cuticle overlies the crescent-shaped whitish **lunula**.
- C.** At the distal (free) edge, each is underlain by the **hyponychium**, which is also composed of stratum corneum.
- D.** Nails grow as the result of mitoses of cells in the matrix of the **nail root**.

CLINICAL CONSIDERATIONS

Warts (verrucae) are common **skin lesions** caused by a **virus**.

1. They may occur anywhere on the skin or on the oral mucosa but are most common on the dorsal surfaces of the hands, often **close to the nails**.
2. Histological features of warts include marked epidermal hyperplasia, eosinophilic cytoplasmic inclusions, and deeply basophilic nuclei. By electron microscopy, many intranuclear viral particles can be observed in the keratinocytes.

Review Test

Directions: Each of the numbered items or incomplete statements in this section is followed by answers or completions of the statement. Select the ONE lettered answer that is BEST in each case.

1. Intercellular bridges are characteristic of which of the following layers of the epidermis?
 - (A) Stratum granulosum
 - (B) Stratum lucidum
 - (C) Stratum corneum
 - (D) Stratum spinosum
 - (E) Stratum basale
2. Which of the following statements concerning the stratum granulosum is true?
 - (A) It contains melanosomes.
 - (B) It lies superficial to the stratum lucidum.
 - (C) It is the thickest layer of the epidermis in thick skin.
 - (D) It contains keratohyalin granules.
 - (E) It contains large numbers of dividing cells.
3. Which of the following statements about Langerhans cells is true?
 - (A) They commonly are found in the dermis.
 - (B) They function as sensory mechanoreceptors.
 - (C) They function as receptors for cold.
 - (D) They play an immunological role in the skin.
 - (E) They are of epithelial origin.
4. Meissner corpuscles are present in which of the following regions of the skin?
 - (A) Dermal reticular layer
 - (B) Dermal papillary layer
 - (C) Hypodermis
 - (D) Stratum basale
 - (E) Epidermal ridges
5. Which of the following statements concerning thin skin is true?
 - (A) It does not contain sweat glands.
 - (B) It lacks a stratum corneum.
 - (C) It is less abundant than thick skin.
 - (D) It contains hair follicles.
 - (E) Its epidermis does not rest on a basement membrane.
6. Which of the following statements about eccrine sweat glands is true?
 - (A) They are absent in thick skin.
 - (B) They are holocrine glands.
 - (C) They have a narrow duct lined by a stratified cuboidal epithelium.
 - (D) They secrete an oily material called sebum.
 - (E) They empty into hair follicles.
7. Which of the following statements about hair follicles is true?
 - (A) They are always associated with an eccrine sweat gland.
 - (B) They are present in thin skin but not in thick skin.
 - (C) Their associated arrector pili muscle is composed of striated fibers.
 - (D) Their hair shaft inserts into the papillary layer of the epidermis.
 - (E) They do not extend into the dermis.

8. Which of the following statements concerning skin melanocytes is true?

- (A) They synthesize a pigment that protects against damage caused by UV radiation.
- (B) They are located only in the dermis.
- (C) They produce keratohyalin granules.
- (D) They may give rise to basal cell carcinoma.
- (E) They originate from the mesoderm.

9. Which of the following statements concerning sebaceous glands is true?

- (A) They do not begin to function until puberty.
- (B) They employ the mechanism of holocrine secretion.
- (C) They are present in thick skin.
- (D) They secrete only in response to hormones.
- (E) They produce a watery enzyme-rich secretion.

10. Which of the following is an appendage of skin?

- (A) Meissner corpuscle
- (B) Langerhans cell
- (C) Krause end-bulb
- (D) Pacinian corpuscle
- (E) Nail

Answers and Explanations

1. **D.** Observations with an electron microscope show that intercellular bridges are associated with desmosomes (maculae adherentes), linking the processes of adjacent cells in the stratum spinosum. Desmosomes also link cells within the other epidermal layers, but these cells do not form processes characteristic of bridges. The keratinocytes of the stratum basale also contain hemidesmosomes, which attach the cells to the underlying basal lamina (see Chapter 14 II B).
2. **D.** The stratum granulosum contains a number of dense keratohyalin granules but not melanosomes. It lies just deep to the stratum lucidum and is a relatively thin layer in the epidermis of thick skin. Only rarely would a cell undergo mitosis in this layer of the skin (see Chapter 14 II B).
3. **D.** Langerhans cells in the epidermis function as antigen-presenting cells by trapping antigens that penetrate the epidermis and transporting them to regional lymph nodes, where they are presented to T lymphocytes. In this way, these cells assist in the immune defense of the body. They originate in the bone marrow and do not arise from epithelium (see Chapter 14 II C).
4. **B.** Meissner corpuscles are encapsulated nerve endings present in dermal papillae, which are part of the papillary layer of the dermis. These corpuscles function as receptors for fine touch (see Chapter 14 III A).
5. **D.** In contrast to thick skin, which lacks hair follicles, thin skin contains many of them (see Chapter 14 II D).
6. **C.** Eccrine sweat glands are simple, coiled tubular glands that have a duct lined by a stratified cuboidal epithelium. They are found in both thick and thin skin and are classified as merocrine glands, meaning they release only their secretory product, which does not include cells or portions of cells (see Chapter 14 IV A).
7. **B.** Hair follicles are present only in thin skin. They are associated with sebaceous glands and arrector pili smooth muscle bundles (see Chapter 14 V).
8. **A.** Melanocytes are present in the stratum basale of the epidermis. They synthesize melanin pigment and transfer it to keratinocytes to protect against damage caused by UV radiation. Melanocytes sometimes give rise to a form of skin cancer called malignant melanoma. They derive from neural crest and migrate into the epidermis early during embryonic development (see Chapter 14 II C).
9. **B.** Sebaceous glands produce sebum, an oily material, and release it into the upper shaft of the hair follicle by a mechanism called holocrine secretion (which means the product and cellular debris are both released from the gland) (see Chapter 14 IV C).
10. **E.** The nail is one appendage of the skin. Other skin appendages are hair follicles, sweat glands, and sebaceous glands (see Chapter 14 VI).

I. OVERVIEW—THE RESPIRATORY SYSTEM

- A. The respiratory system includes the **lungs** and a series of **airways** that connect the lungs to the external environment.
- B. The respiratory system can be functionally classified into two major subdivisions: a **conducting portion**, consisting of airways that deliver air to the lungs, and a **respiratory portion**, consisting of structures within the lungs in which oxygen in the inspired air is exchanged for carbon dioxide in the blood.
- C. The components of the respiratory system possess characteristic lining epithelia, supporting structures, glands, and other features, which are summarized in Table 15.1.

II. CONDUCTING PORTION OF THE RESPIRATORY SYSTEM

This portion of the respiratory system includes the nose, nasopharynx, larynx, trachea, bronchi, and bronchioles of decreasing diameters, including and ending at the terminal bronchioles. These structures **warm, moisten, and filter the air** before it reaches the respiratory components, where gas exchange occurs.

A. Nasal cavity

1. The **nares** are the nostrils; their outer portions are lined by **thin skin**. They open into the vestibule.
2. The **vestibule** is the first portion of the nasal cavity, where the epithelial lining becomes **nonkeratinized**. Posteriorly, the lining changes to **respiratory epithelium** (pseudostratified ciliated columnar epithelium with goblet cells).
 - a. The vestibule contains **vibrissae** (thick, short hairs), which filter large particles from the inspired air.
 - b. It has a richly **vascularized** lamina propria (many venous plexuses) and contains **sero-mucous glands**.
3. **Olfactory epithelium**
 - a. **Overview**
 - (1) The olfactory epithelium is located in the roof of the nasal cavity, on either side of the nasal septum and on the superior nasal conchae.
 - (2) It is a tall, **pseudostratified columnar epithelium** consisting of olfactory cells, supporting (sustentacular) cells, and basal cells.
 - (3) It has a lamina propria that contains many **veins** and **unmyelinated nerves** and houses **Bowman glands**.

table 15.1 Comparison of Respiratory System Components

Division	Support	Glands	Epithelium	Ciliated Cells	Goblet Cells	Special Features
Nasal cavity						
Vestibule	Hyaline cartilage	Sebaceous and sweat glands	Stratified squamous keratinized	No	No	Vibrissae
Respiratory	Bone and hyaline cartilage	Seromucous	Pseudostratified ciliated columnar	Yes	Yes	Large venous plexuses
Olfactory	Nasal conchae (bone)	Bowman glands	Pseudostratified ciliated columnar (tall)	Yes	No	Bipolar olfactory cells, sustentacular cells, basal cells, nerve fibers
Nasopharynx						
	Muscle	Seromucous	Pseudostratified ciliated columnar	Yes	Yes	Pharyngeal tonsil, entrance of eustachian tube
Larynx						
	Hyaline, elastic cartilage	Mucous, seromucous	Stratified squamous nonkeratinized, pseudostratified ciliated columnar	Yes	Yes	Vocal cords, striated muscle (vocalis), epiglottis
Trachea						
Primary bronchi	C-shaped hyaline cartilage rings	Mucous, seromucous	Pseudostratified ciliated columnar	Yes	Yes	Trachealis (smooth) muscle, elastic lamina, two mucous cell types, short cells, diffuse endocrine cells
Intrapulmonary bronchi						
	Plates of hyaline cartilage	Seromucous	Pseudostratified ciliated columnar	Yes	Yes	Two helically oriented ribbons of smooth muscle
Primary bronchioles						
	Smooth muscle	None	Simple ciliated columnar to simple cuboidal	Yes	Only in larger ones	Clara cells
Terminal bronchioles						
	Smooth muscle	None	Simple cuboidal	Some	None	Clara cells
Respiratory bronchioles						
	Some smooth muscle	None	Simple cuboidal except where interrupted by alveoli	Some	None	Occasional alveoli, Clara cells
Alveolar ducts						
	Smooth muscle at alveolar openings, some reticular fibers	None	Simple squamous	None	Linear structure formed by adjacent alveoli, type I and II pneumocytes, alveolar macrophages	
Alveoli						
	Reticular fibers, elastic fibers at alveolar openings	None	Simple squamous	None	Type I and II pneumocytes, alveolar macrophages	

Modified with permission from Gartner LP, Hiatt JL: *Color Atlas of Histology*, 2nd ed. Baltimore, Williams & Wilkins, 1994, p 240.

b. Olfactory cells are **bipolar nerve cells** characterized by a bulbous apical projection (**olfactory vesicle**) from which several modified cilia extend.

(1) Olfactory cilia (olfactory hairs)

(a) are very **long, nonmotile cilia** that extend over the surface of the olfactory epithelium. Their proximal third contains a typical **9 + 2 axoneme pattern**, but their distal two-thirds are composed of 9 peripheral **singlet** microtubules surrounding a central pair of microtubules.

(b) act as receptors for odor.

(2) Supporting (sustentacular) cells

(a) possess nuclei that are more apically located than those of the other two cell types.

(b) have many **microvilli** and a prominent **terminal web** of filaments.

(3) Basal cells

(a) rest on the basal lamina but do not extend to the surface.

(b) form an incomplete layer of cells.

(c) are believed to be **regenerative** for all three cell types.

(4) Bowman glands produce a **thin, watery secretion** that is released onto the olfactory epithelial surface via narrow ducts. Odorous substances dissolved in this watery material are detected by the olfactory cilia. The secretion also flushes the epithelial surface, preparing the receptors to receive new odorous stimuli.

B. Nasopharynx

1. The nasopharynx, the posterior continuation of the nasal cavities, becomes continuous with the oropharynx at the level of the soft palate.
2. It is lined by **respiratory epithelium**, whereas the oropharynx and laryngopharynx are lined by **stratified squamous nonkeratinized epithelium**.
3. The lamina propria of the nasopharynx, located beneath the respiratory epithelium, contains **mucous** and **serous glands** as well as an abundance of lymphoid tissue, including the **pharyngeal tonsil**. When the pharyngeal tonsil is inflamed, it is called an **adenoid**.

C. Larynx

1. Overview

- a. The larynx connects the pharynx with the trachea.
 - b. The wall of the larynx is supported by **hyaline cartilages** (thyroid, cricoid, and lower part of arytenoids) and **elastic cartilages** (epiglottis, corniculate, and tips of arytenoids).
 - c. The wall also possesses **skeletal muscle**, connective tissue, and **glands**.
2. The **vocal cords** consist of skeletal muscle (the **vocalis muscle**), the **vocal ligament** (formed by a band of elastic fibers), and a covering of **stratified squamous nonkeratinized epithelium**.
 - a. Contraction of the laryngeal muscles changes the size of the opening between the vocal cords, which affects the pitch of the sounds caused by air passing through the larynx.
 - b. Inferior to the vocal cords, the lining epithelium changes to **respiratory epithelium**, which lines air passages down through the trachea and intrapulmonary bronchi.
 3. **Vestibular folds (false vocal cords)** lie superior to the vocal cords.
 - a. These folds of loose connective tissue contain glands, lymphoid aggregations, and fat cells.
 - b. They are covered by **stratified squamous nonkeratinized epithelium**.

D. Trachea and extrapulmonary (primary) bronchi

1. Overview

- a. The walls of these structures are supported by **C-shaped hyaline cartilages** (C-rings), whose open ends face posteriorly. Smooth muscle (**trachealis muscle** in the trachea) extends between the open ends of these cartilages.
- b. Dense **fibroelastic** connective tissue is located between adjacent C-rings, which permits elongation of the trachea during inhalation.

2. Mucosa

- a. The **respiratory epithelium** in the trachea possesses the following cell types.
 - (1) Ciliated cells
 - (a) have **long, actively motile cilia** that beat toward the mouth.
 - (b) move inhaled particulate matter trapped in mucus toward the oropharynx, thus protecting the delicate lung tissue from damage.
 - (c) also possess **microvilli**.
 - (2) Mature goblet cells are goblet shaped and are filled with **large secretory granules, containing mucinogen droplets**, which are secreted onto the epithelial surface to trap inhaled particles.
 - (3) Small mucous granule cells
 - (a) contain varying numbers of **small mucous granules**.
 - (b) are sometimes called brush cells because of their many uniform **microvilli**.
 - (c) actively **divide** and often replace recently desquamated cells.
 - (d) may represent goblet cells after they have secreted their mucinogen.
 - (4) Diffuse neuroendocrine cells (DNES cells)
 - (a) are also known as **small granule cells**, amine precursor uptake and decarboxylation (**APUD**) **cells**, or **enteroendocrine cells**.
 - (b) contain many small granules concentrated in their **basal** cytoplasm.
 - (c) synthesize different **polypeptide hormones** and **serotonin**, which often exert a local effect on nearby cells and structures (**paracrine regulation**). The peptide hormones may also enter the bloodstream and have an **endocrine effect** on distant cells and structures.
 - (5) Short (basal) cells
 - (a) rest on the basal lamina but do not extend to the lumen; thus, this epithelium is pseudostratified.
 - (b) are able to **divide** and replace the other cell types.
 - b. The **basement membrane** is a very thick layer underlying the epithelium.
 - c. The **lamina propria** is a thin layer of connective tissue that lies beneath the basement membrane. It contains longitudinal **elastic fibers** separating the lamina propria from the submucosa.
3. The **submucosa** is a connective tissue layer containing many **seromucous glands**.
 4. The **adventitia** contains **C-shaped hyaline cartilages** and forms the outermost layer of the trachea.

E. Intrapulmonary bronchi (secondary bronchi) (Figure 15.1)

1. Intrapulmonary bronchi arise from subdivisions of the primary bronchi.
2. They divide many times and give rise to **lobar** and segmental bronchi.
3. Their walls contain **irregular cartilage plates**.
4. They are lined by **respiratory epithelium**.
5. **Spiraling smooth muscle bundles** separate the lamina propria from the submucosa, which contains **seromucous glands**.

CLINICAL CONSIDERATIONS

Lung cancer

1. Lung cancer is the leading cause of death from cancer in men and women; most of it (90%) is a consequence of cigarette smoking.
2. Two types of lung cancer that are increased in smokers include squamous cell carcinoma and small cell (oat cell) carcinoma.
3. **Squamous cell carcinoma** typically arises in the bronchi, where cigarette smoking causes the respiratory epithelium to change to a stratified squamous epithelium (a metaplastic change). Then, a disorderly proliferation of cells showing great variability in nuclear size and shape occurs in the epithelium (dysplasia), followed by atypical changes that result in a carcinoma (a malignant neoplasm).
4. **Small cell (oat cell) carcinoma** is a highly aggressive carcinoma of bronchial origin whose incidence is greatly increased in smokers. It has a poor prognosis.



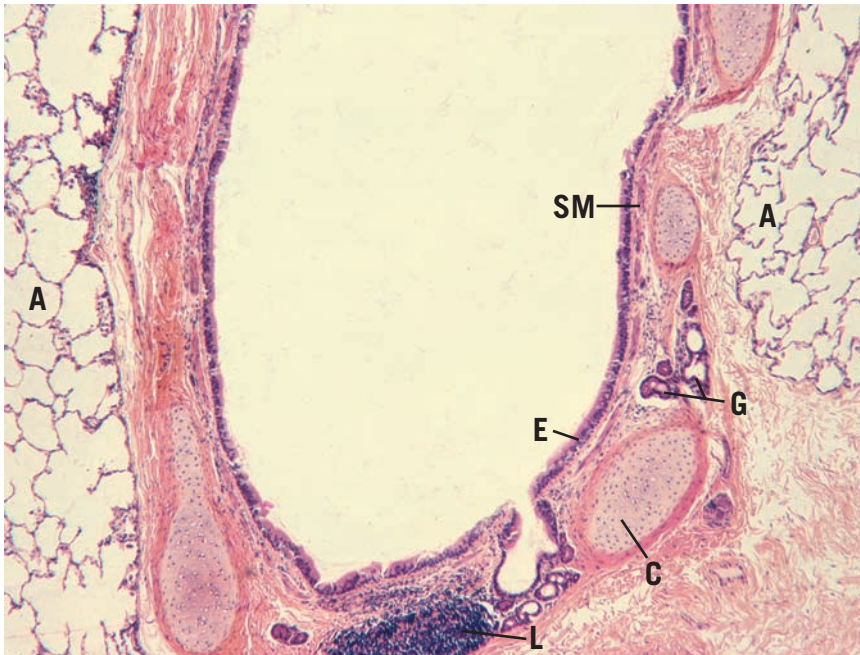

FIGURE 15.1. A light micrograph of an intrapulmonary bronchus cut in cross-section. Lining its lumen is a pseudostratified ciliated columnar epithelium with goblet cells (E). Beneath the epithelium in the lamina propria of loose, fibroelastic connective tissue are bundles of smooth muscle cells (SM) wrapped in a spiraling arrangement around the lumen. In the submucosal connective tissue outside of the smooth muscle are irregular plates of cartilage (C), seromucous glands (G), and lymphoid tissue (L). Alveoli (A) are evident in the nearby respiratory tissue ($\times 75$).

F. Primary and terminal bronchioles lack glands in their submucosa. Their walls contain **smooth muscle** rather than cartilage plates (Figure 15.2).

1. Primary bronchioles

- a. Primary bronchioles have a diameter of 1 mm or less.
- b. They are lined by epithelium that varies from **ciliated columnar with goblet cells** in the larger airways to **ciliated cuboidal with Clara cells** in the smaller passages.
- c. They divide to form several terminal bronchioles after entering the **pulmonary lobules**.

2. Terminal bronchioles

- a. Terminal bronchioles are the **most distal part of the conducting portion** of the respiratory system.
- b. They have a diameter of less than 0.5 mm.
- c. They are lined by a **simple cuboidal epithelium** that contains mostly **Clara cells**, some ciliated cells, and no goblet cells.
- d. **Function.** Clara cells have the following functions:
 - (1) Clara cells **divide**, and some of them differentiate to form ciliated cells.
 - (2) They **secrete glycosaminoglycans**.
 - (3) They **metabolize airborne toxins**, a process that is carried out by cytochrome P450 enzymes in their abundant smooth endoplasmic reticulum (SER).

**CLINICAL
CONSIDERATIONS**

Asthma

1. Asthma is marked by widespread **constriction of smooth muscle in the bronchioles**, causing a decrease in their diameter.
2. It is associated with **extremely difficult expiration** of air, **accumulation of mucus** in the passageways, and **infiltration of inflammatory cells**.
3. It is often treated with drugs, such as albuterol, that act to relax the bronchiolar smooth muscle cells and dilate the passageways and/or with corticosteroids, which are anti-inflammatory.

FIGURE 15.2. A light micrograph of a bronchiole in cross-section. A simple columnar epithelium (E) lines its lumen, and smooth muscle cells (SM) support its wall. Surrounding the bronchiole is lung tissue with alveoli and no cartilage or glands are present. Nearby, a muscular artery (MA) is evident ($\times 75$).



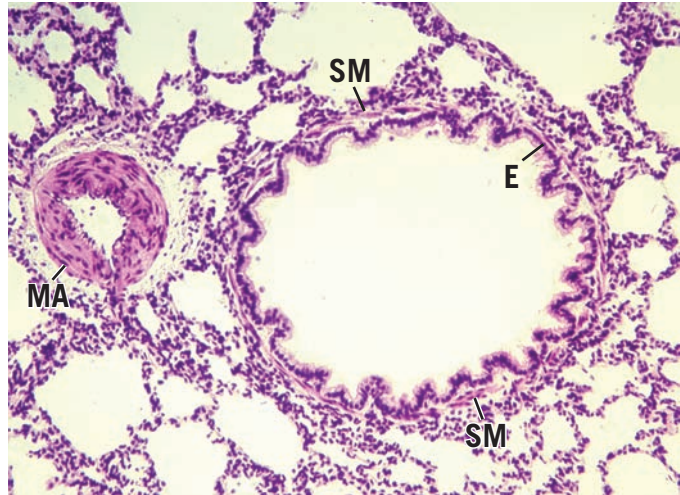

III. OVERVIEW—RESPIRATORY PORTION OF THE RESPIRATORY SYSTEM (Figure 15.3)

This portion of the respiratory system includes the respiratory bronchioles, alveolar ducts, alveolar sacs, and alveoli, all in the lung. The **exchange of gases** takes place in this portion of the respiratory system.

A. Respiratory bronchioles (Figure 15.4)

1. The respiratory bronchioles mark the transition from the conducting to the respiratory portion of the respiratory system.
2. They are lined by a **simple cuboidal epithelium** that contains mostly **Clara cells** and some **ciliated cells**, except where their walls are interrupted by **alveoli**, the sites where gas exchange occurs and where the lining abruptly changes to a simple epithelium composed of highly attenuated squamous cells.

B. Alveolar ducts (Figure 15.5)

1. Alveolar ducts are **linear passageways** continuous with the respiratory bronchioles.
2. Their walls consist of **adjacent alveoli**, which are separated from one another only by an **interalveolar septum**.
3. They are the most distal portion of the respiratory system to contain **smooth muscle cells**, which rim the openings of adjacent alveoli and which often appear as **knobs** in histological sections.
4. Alveolar ducts are lined by **type II pneumocytes** and the highly **attenuated simple squamous epithelium** of **type I pneumocytes**.

C. Alveolar sacs are expanded outpouchings of numerous alveoli at the distal ends of alveolar ducts (Figure 15.5).

D. Alveoli

1. Overview

- a. Alveoli are pouchlike evaginations about $200\ \mu\text{m}$ in diameter in the walls of respiratory bronchioles, in alveolar ducts, and in alveolar sacs.
- b. They have thin walls, across which oxygen and carbon dioxide diffuses between the air and the blood.

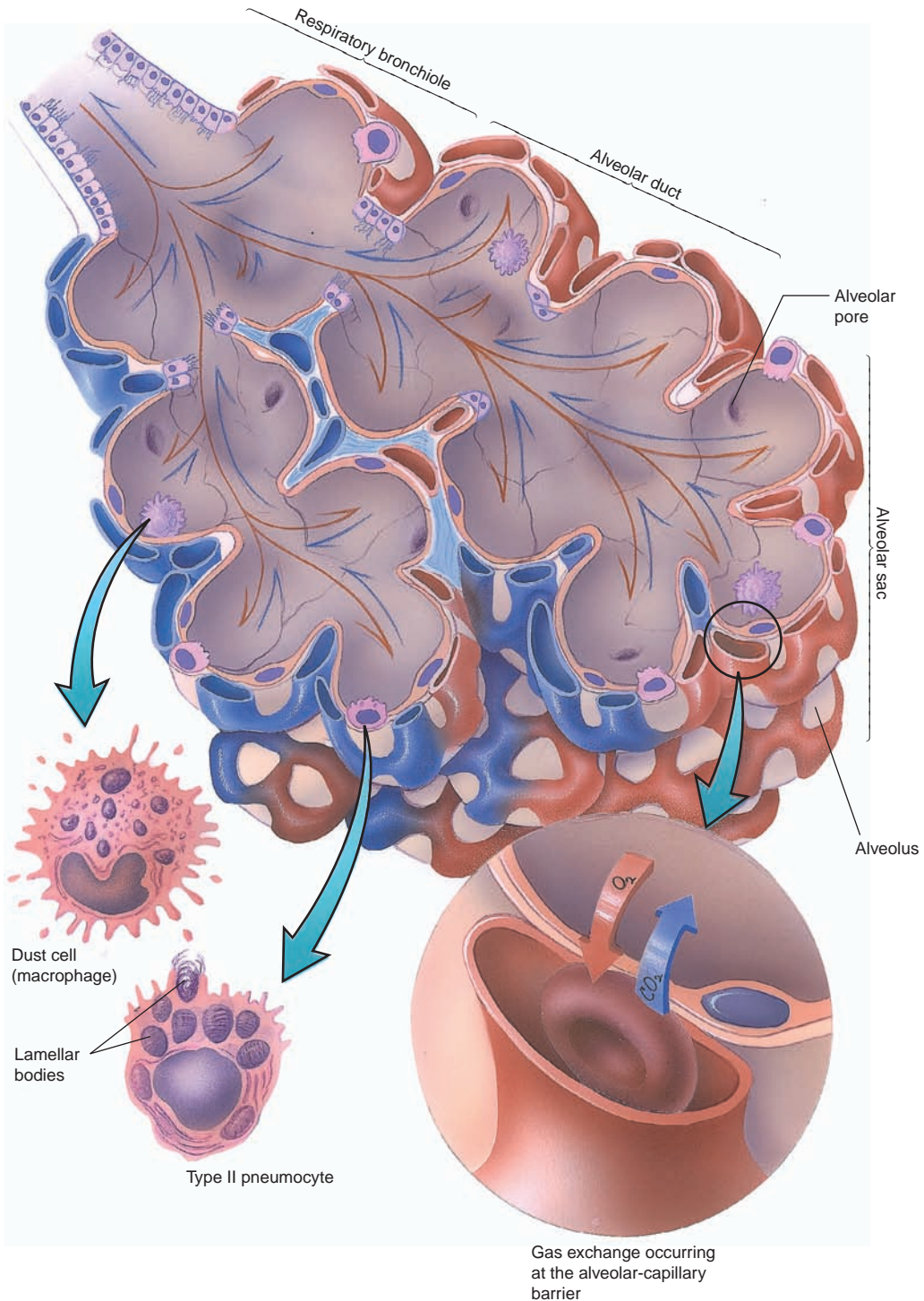

FIGURE 15.3. Components of the respiratory portion of the respiratory system, including a respiratory bronchiole, alveolar duct, and alveolar sac, are illustrated, as well as the exchange of oxygen (O_2) and carbon dioxide (CO_2) across the blood-gas barrier. (From Gartner LP, Hiatt JL: *Color Atlas of Histology*, 5th ed. Baltimore, Lippincott William & Wilkins, 2009, p 251.)

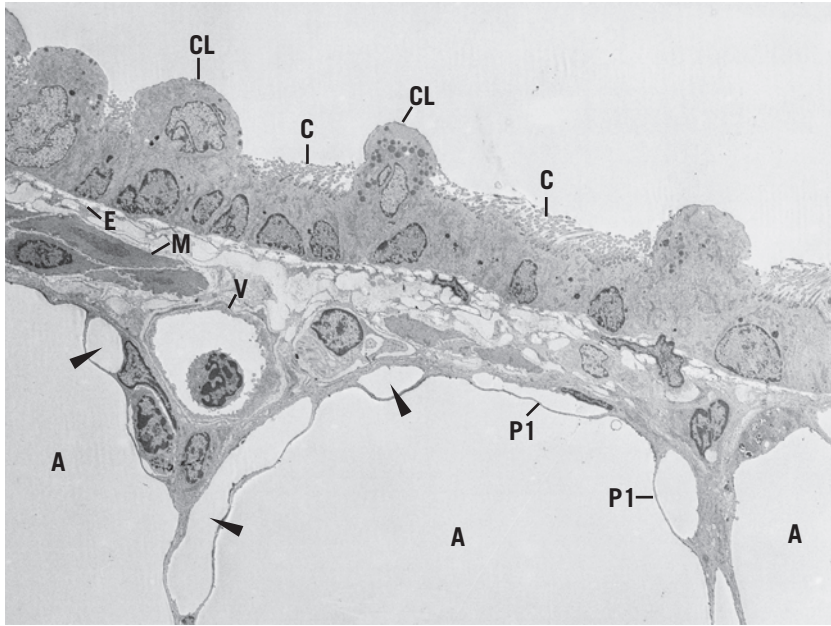

FIGURE 15.4. A low magnification electron micrograph showing part of a terminal or respiratory bronchiole lined by a simple cuboidal epithelium composed of two cell types: Clara cells (CL) and ciliated cells (C). In the wall of the bronchiole, smooth muscle cells (M) and elastic tissue (E) are present. A venule (V) containing a white blood cell, several capillaries (arrowheads) cleared of blood cells, and alveoli (A) lined by the markedly thin cytoplasm of type I pneumocytes (P1) are also present ($\times 1,500$).

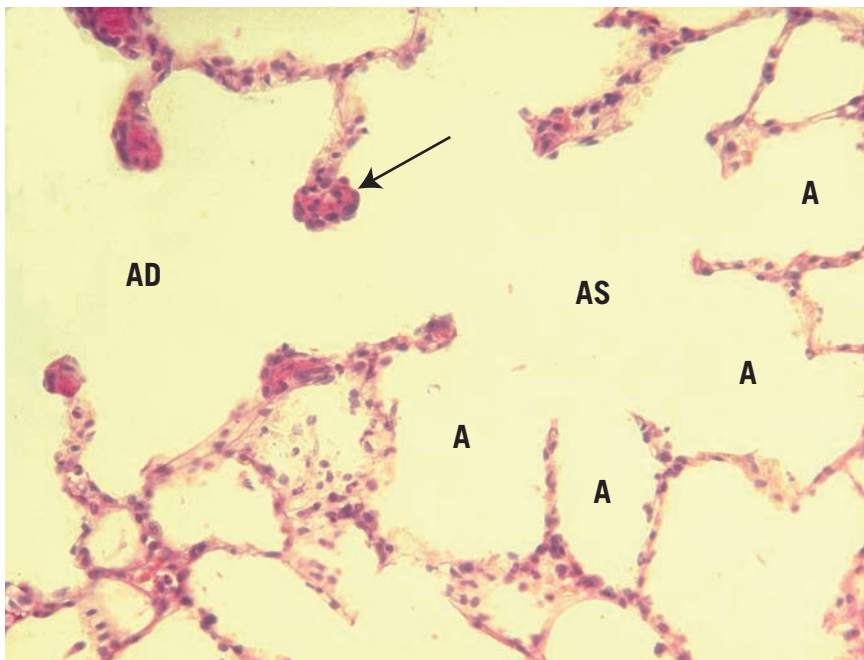

FIGURE 15.5. A light micrograph of an alveolar duct (AD) leading from a respiratory bronchiole into an alveolar sac (AS). The alveolar duct consists of adjacent alveoli, separated from one another only by an interalveolar septum. At the rims of the adjacent alveoli are a few smooth muscle cells (arrow) that appear as knobs in histological sections. Notice that the rims of alveoli (A) in the alveolar sac do not contain smooth muscle.

- c. They are separated from each other by **interalveolar septa** that may contain one or more **alveolar pores** (pores of Kohn). These pores permit equalization of pressure between alveoli.
 - d. They are rimmed by **elastic fibers** at their openings (except in alveolar ducts, where they are rimmed by smooth muscle cells) and are supported by many **reticular fibers** in their walls.
 - e. They are lined by a **highly attenuated simple squamous epithelium** composed of type I and type II **pneumocytes**.
- 2. Alveolar cells**
- a. **Type I pneumocytes (type I alveolar cells)**
 - (1) cover about 95% of the alveolar surface and form part of the blood-gas barrier where exchange of oxygen and carbon dioxide occurs.
 - (2) have an extremely **thin cytoplasm** that may be less than 80 nm thick (see Figure 15.4).
 - (3) form **tight junctions** with adjacent cells.
 - (4) may have **phagocytic** capabilities.
 - (5) are **not** able to divide.
 - b. **Type II pneumocytes (type II alveolar cells; great alveolar cells; granular pneumocytes; septal cells)** (Figure 15.6)
 - (1) are **cuboidal** and are most often found **near septal intersections**.
 - (2) bulge into the alveolus and have a free surface that contains short **microvilli** around their peripheral borders.
 - (3) are able to **divide** and **regenerate** both types of alveolar pneumocytes.
 - (4) form **tight junctions** with adjacent cells.
 - (5) synthesize **pulmonary surfactant**, which is stored in cytoplasmic **lamellar bodies**.
 - (a) **Structure—Pulmonary surfactant.** Pulmonary surfactant consists of **phospholipids** and at least four **proteins**. It forms **tubular myelin** (a network configuration) when it is first released from lamellar bodies; it then spreads to produce a **monomolecular film** over the alveolar surface, forming a **lower aqueous phase** and a **superficial lipid phase**.
 - (b) **Function—Pulmonary surfactant.** Pulmonary surfactant **reduces the surface tension** of the alveolar surface, permitting the alveoli to expand easily during inspiration and preventing alveolar collapse during expiration.

CLINICAL CONSIDERATIONS

Hyaline membrane disease; infant respiratory distress syndrome (IRDS)

1. Hyaline membrane disease is frequently observed in **premature infants (<28 weeks' gestational age)** who **lack adequate amounts of pulmonary surfactant**.
2. It is characterized by **labored breathing**, which results from difficulty expanding the alveoli because of a high alveolar surface tension.
3. If detected before birth, hyaline membrane disease can often be prevented by prolonging pregnancy and sometimes by administering **glucocorticoids** to the expectant mother a few days prior to delivery to help induce the synthesis of surfactant.

Spontaneous pneumothorax

A **spontaneous pneumothorax** is the collection of gas in the pleural cavity, the potential space between the visceral and parietal pleurae. It causes sudden sharp, severe chest pain on the same side as the affected lung and leads to shortness of breath. The condition occurs most often in young people who have no known underlying pulmonary disease. But computed tomography scans typically reveal **blebs near the lung surface which rupture**, allowing gas to invade the pleural space and causing the lung to collapse (either partially or completely). A minor lung collapse will often resolve on its own, but when the pneumothorax is larger, a needle or tube is usually inserted between the ribs to remove the gas over a period of a few days, which permits the lung to reinflate.

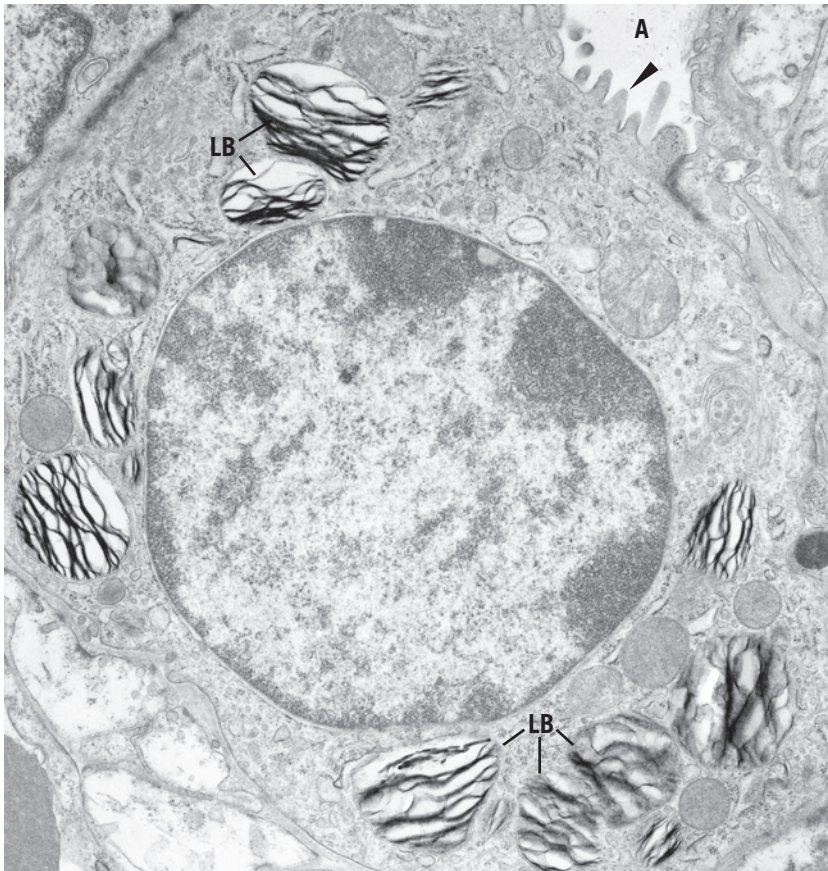

FIGURE 15.6. Electron micrograph of a type II pneumocyte that synthesizes surfactant and stores it in lamellar bodies (LB) in its cytoplasm. Type II pneumocytes are present mainly near the septal intersections and line only small portions of the alveoli (A). They possess microvilli (arrowhead) and are cuboidal in shape ($\times 7,000$).

c. Alveolar macrophages (alveolar phagocytes; dust cells) (see Figure 15.3)

- (1) are the principal mononuclear **phagocytes** of the alveolar surface.
- (2) remove inhaled dust, bacteria, and other particulate matter trapped in the pulmonary surfactant, thus providing a vital line of defense in the lungs.
- (3) migrate to the bronchioles after filling with debris. From there, they are carried via **ciliary action** to the upper airways, eventually reaching the oropharynx, where they are either swallowed or expectorated.
- (4) may also exit by migrating into the interstitium and leaving via lymphatic vessels.

CLINICAL CONSIDERATIONS

Asbestosis

1. Asbestosis is a pulmonary disease caused by inhaling asbestos fibers (used in insulation materials, tiles, etc.).
2. The fibers deposit in the alveolar ducts and alveoli. The smaller fibers are phagocytosed by macrophages, but the larger ones penetrate the lung interstitium.
3. Activated macrophages release inflammatory mediators, which lead to **interstitial pulmonary fibrosis** in the walls of respiratory bronchioles, alveolar ducts, and alveoli.
4. **Asbestos bodies**, fibers 10 to 50 μm long encrusted with beads of protein, form in the interstitium and alveolar spaces. The asbestos bodies stain strongly for iron because of the hemoglobin protein released from small hemorrhages that accompany the fibrosis.

Emphysema

1. Emphysema results from **destruction of alveolar walls** and formation of large cystlike sacs, reducing the surface area available for gas exchange.
2. It is marked by **decreased elasticity** of the lungs, which are unable to recoil adequately during expiration. In time, the lungs expand and enlarge the thoracic cavity (barrel chest).
3. Emphysema is associated with exposure to **cigarette smoke** and **other substances that inhibit α_1 -antitrypsin**, a protein that normally protects the lungs from the action of **elastase** produced by alveolar macrophages.
4. It can be a hereditary condition resulting from a defective α_1 -antitrypsin. In such cases, gene therapy with recombinant α_1 -antitrypsin is being used in an effort to correct the problem and it has recently been successful in boosting the availability of this protective protein.

E. Inter-alveolar septum

1. The inter-alveolar septum is the wall, or partition, between two adjacent alveoli.
2. It is bounded on its outer surfaces by the extremely thin simple squamous epithelium lining the alveoli.
3. It contains many **elastic and reticular fibers** in its thicker regions.
4. It houses **continuous capillaries** in its central (interior) region.
5. It accommodates the **blood-gas barrier**, which separates the alveolar airspace from the capillary lumen.
 - a. **Structure—Blood-gas barrier** (Figure 15.7)
 - (1) The thinnest regions of the barrier are 0.2 μm or less in thickness and consist of the following layers:
 - (a) **Type I pneumocytes and layer of surfactant** lining the alveolar airspace
 - (b) **Fused basal laminae of type I pneumocytes and capillary endothelial cells**
 - (c) **Endothelium of the continuous capillaries** within the inter-alveolar septum

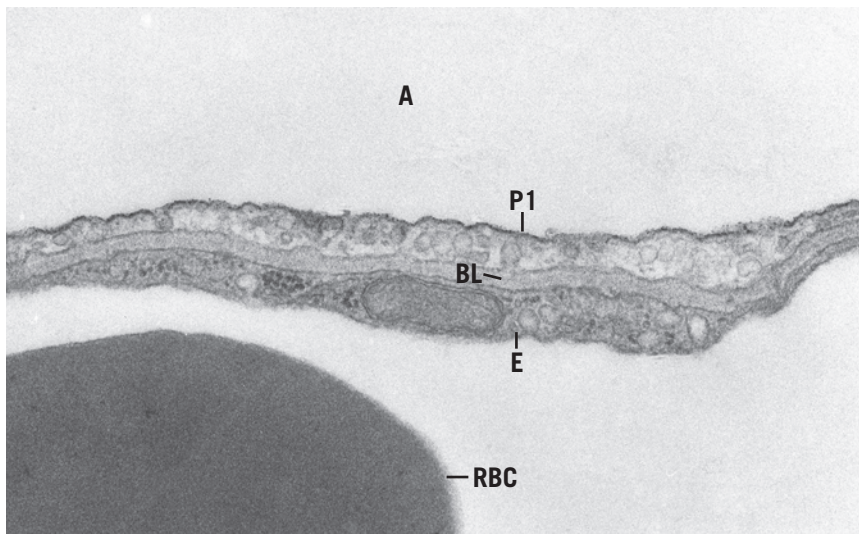

FIGURE 15.7. Electron micrograph showing the blood-gas barrier in the lung, which permits the exchange of gases between the alveolar airspace and the blood. Oxygen diffused from the alveolus (A) into the capillary containing erythrocytes (RBC) and carbon dioxide diffused from the capillary blood into the alveolus. The barrier shown here consists of the following three layers: the cytoplasm of a type I pneumocyte (P1), the fused basal laminae (BL) of a type I pneumocyte and a capillary endothelial cell, and the cytoplasm of the endothelial cell (E) ($\times 14,000$).

- (2) Thicker regions of the barrier measure as much as $0.5\text{ }\mu\text{m}$ across and have an **interstitial area** interposed between the two unfused basal laminae.
- b. Function—Blood-gas barrier.** The blood-gas barrier permits the **diffusion of gases** between the alveolar airspace and the blood. **Oxygen** passes from the alveolus into the capillary, and **carbon dioxide** passes from the capillary blood into the alveolus.

CLINICAL CONSIDERATIONS

Carbon monoxide poisoning

1. Carbon monoxide is an odorless, tasteless gas that **binds to hemoglobin** in red blood cells with **a greater affinity than does oxygen**. It is produced whenever fuel-burning appliances are used, which explains the importance of using carbon monoxide detectors.
2. Individuals exposed to carbon monoxide are often unaware of the symptoms it may cause (such as nausea, headache, and sleepiness). Death may occur as the gas replaces oxygen in red blood cells of the lung and blocks the delivery of oxygen to tissues of the body.
3. Treatment consists of exposing the patient to 100% oxygen (sometimes in a hyperbaric chamber) until oxygen displaces the carbon monoxide and recovery occurs.

IV. LUNG LOBULES

- A.** Lung lobules vary greatly in size and shape, but each has an apex directed toward the pulmonary hilum and a wider base directed outward.
- B.** Each lobule contains a **single primary bronchiole**, which enters at the apex and branches to form five to seven terminal bronchioles. The terminal bronchioles in turn divide, ultimately giving rise to alveoli at the base of the lobule.

V. PULMONARY VASCULAR SUPPLY

A. Pulmonary artery

1. The pulmonary artery carries blood to the lungs to be **oxygenated**.
2. It enters the root of each lung and extends branches along the divisions of the bronchial tree.
3. It enters lung lobules, where **its branches follow the bronchioles** (see Figure 15.2).

B. Pulmonary veins

1. In lung lobules, pulmonary veins run in the intersegmental connective tissue, **separated from the arteries**.
2. After leaving the lobules, the pulmonary veins come close to divisions of the bronchial tree and **run parallel to branches of the pulmonary artery** as they accompany bronchi to the root of the lung.

C. Bronchial arteries and veins

1. Bronchial arteries and veins provide nutrients to and remove wastes from the nonrespiratory portions of the lung (bronchi, bronchioles, interstitium, and pleura).
2. They follow the branching pattern of the bronchial tree and form anastomoses with the pulmonary vessels near capillary beds.

VI. PULMONARY NERVE SUPPLY

The pulmonary nerve supply consists primarily of **autonomic fibers to the smooth muscle of bronchi and bronchioles**. Axons are also present in the thicker parts of the interalveolar septa.

- A. **Parasympathetic stimulation** causes **contraction** of pulmonary smooth muscle.
- B. **Sympathetic stimulation** causes **relaxation** of pulmonary smooth muscle and can be mimicked by certain drugs that cause dilation of bronchi and bronchioles.

Review Test

Directions: Each of the numbered items or incomplete statements in this section is followed by answers or completions of the statement. Select the ONE lettered answer that is BEST in each case.

1. Characteristics of olfactory epithelium include which one of the following?
 - (A) It is located in the inferior region of the nasal cavity.
 - (B) It is classified as simple columnar.
 - (C) It has an underlying lamina propria containing mucous glands.
 - (D) It has modified cilia, which act as receptors for odor.
 - (E) It is unable to regenerate.
2. Which of the following statements concerning terminal bronchioles is true?
 - (A) They are part of the conducting portion of the respiratory system.
 - (B) They function in gas exchange.
 - (C) They do not contain ciliated cells.
 - (D) They have cartilage plates present in their walls.
 - (E) They do not contain secretory cells.
3. The trachea possesses which one of the following components?
 - (A) Irregular cartilage plates in its wall
 - (B) Skeletal muscle in its wall
 - (C) An epithelium containing only two cell types
 - (D) A thick basement membrane underlying its epithelium
 - (E) Bowman glands in its lamina propria
4. Which of the following statements concerning respiratory bronchioles is true?
 - (A) No gas exchange occurs in them.
 - (B) They do not have alveoli forming part of their wall.
 - (C) They contain goblet cells in their lining epithelium.
 - (D) They are included in the conducting portion of the respiratory system.
 - (E) Ciliated cells comprise a portion of their lining epithelium.
5. True statements about asthma include which one of the following?
 - (A) It is due to a loss of lung elasticity.
 - (B) It eventually causes the lungs to expand and leads to a barrel chest.
 - (C) It is associated with difficulty expiring air from the lungs.
 - (D) It may be helped by gene therapy using recombinant α_1 -antitrypsin.
 - (E) It is usually not associated with inflammation.
6. Which of the following statements concerning alveolar macrophages is true?
 - (A) They secrete α_1 -antitrypsin.
 - (B) They secrete elastase.
 - (C) They originate from blood neutrophils.
 - (D) They may play a role in causing hyaline membrane disease.
 - (E) They secrete small amounts of surfactant.
7. Which one of the following disorders may in some cases be successfully treated with antielastase (α_1 -antitrypsin)?
 - (A) Asbestosis
 - (B) Asthma
 - (C) Carbon monoxide poisoning
 - (D) Emphysema
 - (E) Hyaline membrane disease
8. Which one of the following is characterized by interstitial pulmonary fibrosis?
 - (A) Asbestosis
 - (B) Asthma
 - (C) Carbon monoxide poisoning
 - (D) Emphysema
 - (E) Hyaline membrane disease

9. Which one of the following is associated with a barrel chest?

- (A) Asbestosis
- (B) Asthma
- (C) Carbon monoxide poisoning
- (D) Emphysema
- (E) Hyaline membrane disease

10. Which one of the following is frequently treated successfully with glucocorticoids?

- (A) Asbestosis
- (B) Asthma
- (C) Carbon monoxide poisoning
- (D) Emphysema
- (E) Hyaline membrane disease

Answers and Explanations

1. **D.** The olfactory epithelium possesses nonmotile cilia, which act as receptors for odor. They are extensions of the bipolar nerve cells that form part of this tall, pseudostratified epithelium located in the roof of the nasal cavity. Bowman glands, which lie in the lamina propria beneath this epithelium, produce a watery secretion, which moistens the olfactory surface (see Chapter 15 II A).
2. **A.** Terminal bronchioles are the most distal components of the conducting portion of the respiratory system. They lack alveoli and thus do not function in gas exchange. They are lined by an epithelium composed of two cell types: secretory (Clara) cells and ciliated cells. Cartilage is not present in bronchioles (see Chapter 15 II F).
3. **D.** The pseudostratified ciliated columnar epithelium lining the trachea rests on a thick basement membrane and contains five cell types. The trachea possesses C-shaped cartilages with smooth muscle (the trachealis) extending between their ends. Bowman glands are found only in the nasal cavity and produce a thin watery secretion (see Chapter 15 II D).
4. **E.** Respiratory bronchioles have alveoli interrupting their walls, so some gas exchange takes place at this level. Their remaining walls are lined by a simple cuboidal epithelium consisting of Clara cells and ciliated cells. Respiratory bronchioles are categorized as part of the respiratory portion of the system (see Chapter 15 III A).
5. **C.** Asthma results from the constriction of smooth muscle in the bronchioles, which decreases their diameter and makes the expiration of air very difficult. Mucus accumulates in the airways, and inflammatory cells invade the bronchiolar walls (see Chapter 15 II F Clinical Considerations).
6. **B.** Alveolar macrophages secrete elastase. Normally, α_1 -antitrypsin, a serum protein, interacts with elastase, thereby protecting the lung against damage that may lead to emphysema. Alveolar macrophages, like all macrophages, arise from blood monocytes; they do not secrete surfactant; and they are unrelated to the pathogenesis of hyaline membrane disease (see Chapter 15 III D Clinical Considerations).
7. **D.** Hereditary forms of emphysema are now being treated with recombinant α_1 -antitrypsin, which has antielastase activity (see Chapter 15 III D Clinical Considerations).
8. **A.** Inhaling asbestos fibers causes interstitial pulmonary fibrosis in the walls of respiratory bronchioles, alveolar ducts, and alveoli. Asbestos bodies are a classic feature of asbestosis. After prolonged heavy exposure to asbestos, this disease may progress to mesothelioma (a malignant tumor) (see Chapter 15 III D Clinical Considerations).
9. **D.** A loss of lung elasticity in emphysema makes it difficult for the lungs to recoil normally during expiration. The lungs and thoracic cavity enlarge, producing a barrel chest (see Chapter 15 III D Clinical Considerations).
10. **E.** Glucocorticoids, which stimulate synthesis of pulmonary surfactant, are often administered to the expectant mother a few days prior to delivery to prevent or alleviate hyaline membrane disease in the premature infant (see Chapter 15 III D Clinical Considerations).

Digestive System: Oral Cavity and Alimentary Tract

I. OVERVIEW—THE DIGESTIVE SYSTEM

- A. The digestive system comprises the **oral region** and **alimentary canal** (**esophagus**, **stomach**, and **small** and **large intestines**) and several **extrinsic glands**.
- B. It consists of a hollow tube (highly modified in the oral cavity) of varying diameter, composed of a **mucosa**, **submucosa**, **muscularis externa**, and **serosa** (or **adventitia**).
- C. **Function.** The digestive system secretes **enzymes** and **hormones** that function in ingestion, digestion, and absorption of nutrients and in the elimination of indigestible materials.

II. ORAL REGION

The oral region includes the **lips**, **palate**, **teeth** and **associated structures**, **tongue**, major salivary glands, and lingual tonsil. It is lined in most places by a **stratified squamous epithelium** whose **epithelial ridges** interdigitate with tall **connective tissue papillae** (connective tissue ridges) of the subjacent connective tissue. The epithelial ridges and the connective tissue ridges are known collectively as the **rete apparatus**. The epithelium and connective tissue together form the mucosa. The oral cavity has three types of mucosae: **lining mucosa**, whose epithelium is nonkeratinized; **masticatory mucosa**, whose epithelium is keratinized; and **specialized mucosa**, whose nonkeratinized stratified squamous epithelium possesses taste buds. The dorsal surface of the tongue, hard palate, and gingivae are the only regions that possess masticatory mucosa; the dorsum of the tongue, soft palate, and regions of the pharynx possess specialized mucosa; the remainder of the oral cavity is lined by lining mucosa.

- A. The **lips** are divided into the **external (skin) region**, the **vermilion zone**, and the **internal (mucosal) region**. The first two regions are covered by stratified squamous keratinized epithelium, whereas the internal region is lined by a wet stratified squamous nonkeratinized epithelium.
 - 1. A dense irregular connective tissue core envelops skeletal muscle.
 - 2. **Sebaceous glands**, **sweat glands**, and **hair follicles** are present in the external region; **minor salivary glands** in the internal region; and occasional, nonfunctional sebaceous glands (known as **Fordyce's granules**) in the internal region and vermilion zone.
- B. The **palate** is divided into an anterior **hard palate** (possessing a bony shelf in its core) and a posterior **soft palate** (possessing skeletal muscle in its core). The palate separates the nasal cavity from the oral cavity. Therefore, the palate has a nasal aspect and an oral aspect. The entire **nasal aspect** of the palate (with the exception of the uvula) is lined by **pseudostratified ciliated columnar epithelium** (respiratory epithelium).

1. The **hard palate** is lined on its oral aspect by stratified squamous **parakeratinized** to stratified squamous **keratinized** epithelium. It contains adipose tissue anteriorly and minor mucous salivary glands posteriorly in the oral aspect of its connective tissue.
2. The **soft palate** is lined on its oral aspect by stratified squamous **nonkeratinized** epithelium. It contains minor mucous salivary glands in the oral aspect of its connective tissue.

CLINICAL CONSIDERATIONS

- a. **Herpetic stomatitis** is caused by herpes simplex virus (HSV) type I. In the dormant state, this virus resides in the trigeminal ganglia. HSV type 1 infection is very common and is transmitted by kissing. This infection is characterized by painful fever blisters on the lips or in the vicinity of the nostrils. These blisters exude a clear fluid or are covered by a scab.
- b. **Angular cheilitis (perlèche)** is a painful condition, usually in patients older than 50 years of age, in which the corners of the mouth have short erythematous fissures and cracks that are inflamed and may become infected with *Candida albicans* or with occasional secondary bacterial colonization by *Staphylococcus aureus*. Licking the corner of the mouth exacerbates and prolongs the condition. Treatment is usually with an antifungal ointment and in case of a secondary bacterial infection, an antibiotic regimen and behavioral modification, that is, having the patient resist the urge to lick the corners of the mouth.
- c. **Cancers of the oral region** most commonly affect the lips, tongue, and floor of the mouth. These cancers initially resemble leukoplakia and are asymptomatic. Survival rate is high if these cancers are recognized and treated in the early stages.

C. Teeth

1. Overview—Teeth

- a. Teeth are composed of an internal soft tissue, the **pulp**, and three calcified tissues: **enamel** and **cementum**, which form the surface layer, and **dentin**, which lies between the surface layer and pulp. As in bone, **calcium hydroxyapatite** is the mineral material in the calcified dental tissues.
- b. Teeth have an enamel-covered **crown**, a cementum-covered root, and a **cervix**, the region where the two surface materials meet.

2. Components—Teeth

a. Enamel

- (1) has a highly calcified matrix with an organic component that is composed mostly of the fibrous keratinlike protein, **enamelin**, a substance that is elaborated by **ameloblasts** during formation of the crown and becomes calcified by the deposition of **calcium-hydroxyapatite crystals**. It consists of only 4% organic material and 96% inorganic material and, thus, is the most calcified tissue in the body.
- (2) is **acellular after tooth eruption** and therefore cannot repair itself.

CLINICAL CONSIDERATIONS

The bacterial flora of the oral cavity acts on food remnants lodged between teeth and in the gingival sulcus, the normally tiny crevice between the gum and the enamel of the tooth. As the bacteria metabolize the sugars in the food debris, they produce lactic acid that can dissolve enough of the calcium-hydroxyapatite crystals to form carious lesions (tooth decay), unless the individual practices good oral hygiene. The use of fluoride in the water supply (systemic application), as well as the addition of fluoride in toothpaste (topical application), makes enamel more resistant to bacterial acids by altering the hydroxyapatite crystals (fluoride replaces hydroxyl molecules). Moreover, the presence of fluoride on the enamel surface catalyzes its remineralization.

b. Dentin

- (1) surrounds the central **pulp chamber** of the crown and **pulp (root) canal**.
- (2) has a calcified matrix containing **type I collagen fibers**.
- (3) is manufactured by **odontoblasts**, which persist and continue to elaborate dentin for the life of the tooth

c. Cementum

- (1) has a **type I collagen-containing** calcified matrix, which is produced by cementoblasts.
- (2) is **continuously elaborated** even after tooth eruption, since it compensates for the decrease in tooth length resulting from abrasion of the enamel.

d. Dental pulp

- (1) is a gelatinous, richly vascularized connective tissue containing **odontoblasts** in its peripheral layer (closest to the dentin), fibroblasts and mesenchymal cells, and thin types I and III collagen fibers.
- (2) contains **afferent nerve fibers**. All sensations from the pulp are interpreted as pain in the central nervous system.

3. Crown formation

- a. The crown begins to form 6 to 7 weeks after conception as a horseshoe-shaped band, the **dental lamina**, which is derived from the **oral epithelium**. A dental lamina develops in each jaw and projects into the underlying **ectomesenchyme**.
- b. The crown forms **before** the root formation begins.
- c. The sequential stages of crown formation are **bud, cap, bell**, and **appositional stages**.

4. Root formation follows completion of the crown and is accompanied by tooth eruption.**D. Dental-supporting structures**

- 1. The **periodontal ligament** is composed of a dense irregular collagenous connective tissue whose type I collagen fibers are arranged in five **principal fiber bundles**, which extend from cementum to bone (alveolar crest, horizontal, oblique, apical, and interradicular fiber groups), suspending the tooth in its **alveolus**.
- 2. **Gingivae (gums)** are covered by stratified squamous **keratinized** (or **parakeratinized**) epithelium; their collagen fibers are also arranged in five **principal fiber bundles** (alveologingival, dentogingival, circular, dentoperiosteal, and transseptal fiber groups).
- 3. **Alveolar bone** consists of an inner layer of compact bone (**cribriform plate**, or **alveolar bone proper**). There is also an outer layer (**cortical plate**) of compact bone with an intervening layer of cancellous bone (**spongiosa**).

E. Tongue**1. Overview—Tongue**

- a. The tongue is divided into an anterior two-thirds and a posterior one-third by the V-shaped **sulcus terminalis**, whose apex ends in the **foramen cecum**.
- b. Its dorsal surface is covered by stratified squamous **parakeratinized** to **keratinized** epithelium, whereas its ventral surface is covered by stratified squamous **nonkeratinized** epithelium. Both epithelial surfaces are underlain by a **lamina propria** and **submucosa** of dense irregular collagenous connective tissue.
- c. The tongue possesses a **core of skeletal muscle**, which forms the bulk of the tongue.
- 2. **Lingual papillae** are located on the **dorsal surface of the anterior two-thirds** of the tongue.
 - a. **Filiform papillae** are short, narrow, **highly keratinized** structures lacking taste buds.
 - b. **Fungiform papillae** are mushroom-shaped structures interspersed among the filiform papillae; they contain **occasional taste buds**.
 - c. **Foliate papillae** are shallow longitudinal furrows on the lateral aspect of the posterior region of the anterior two-thirds of the tongue. Their taste buds degenerate shortly after the second year of life.
 - d. **Circumvallate papillae** are 10 to 15 large circular papillae, each of which is surrounded by a moatlike furrow. They lie just anterior to the **sulcus terminalis** and possess taste buds.

(1) Taste buds

- (a) Each taste bud is composed of 60 to 80 spindle-shaped cells that form a barrel-shaped **intraepithelial structure**. These structures are located on the superior surface of fungiform papillae, on the **lateral surfaces** of circumvallate papillae, and in the **walls** of the surrounding moatlike furrows. Each taste bud has a small opening, the **taste pore**, from which microvilli (**taste hairs**) project into the oral cavity (or into the moat surrounding the circumvallate papilla).
- (b) **Function.** Taste buds perceive salt, sour, bitter, sweet, and umami (glutamate receptor that senses delicious flavors) taste sensations, and some, in individuals who have the genetic capability, may specialize in tasting fats. The chemical moieties of the food substances that are recognized by taste buds are known as **tastants**.
- (c) Four different cells may be recognized, three of which are spindle shaped: dark cells (type I cells), light cells (type II cells), and intermediate cells (type III cells) have short life spans; the fourth type are the short, regenerative, basal cells. Types I, II, and III cells form **synapses** with **afferent nerve fibers** that deliver the taste information to the central nervous system.
- (d) When basal cells divide, they give rise to a basal cell and a dark cell. As the dark cell matures, it becomes a light cell, and as it degenerates, it becomes an intermediate cell. These three cell types are **neuroepithelial** cells whose microvilli, the taste hairs, recognize one specific tastant. The process of going from a newly formed dark cell to a dead intermediate cell takes about 10 days. A particular taste bud contains a variety of neuroepithelial cells that recognize all tastants, but each taste bud appears to be specialized to respond to only one or two of the tastants.
- (e) Salt and sour tastants stimulate ion channels directly; sweet, bitter, and umami tastants stimulate G protein–linked receptors; and fatty tastants stimulate fatty acid transporters.

**CLINICAL
CONSIDERATIONS**

It appears that the more molecules of a particular tastant bind to a neuroepithelial cell, the stronger the taste sensation. Recently, it has been shown that the taste receptors also have binding sites for nontastant molecules that act as **enhancer molecules**. Therefore, when enhancer molecules bind along with tastants, the tastants are locked in the receptor for a longer period of time. Thus, the tastant-enhancer molecule combination augments the taste sensation so that the binding of only a few tastant molecules is interpreted as if many such tastants molecules were present.

The sense of taste is a complex interaction between the information that the brain receives from the taste buds, from sensory cells that determine the temperature, spiciness, and texture of the food, as well as from **retronasal olfaction**. The process of retronasal olfaction depends on olfactory cells located in the posterior aspect of the nasal cavity, and the odor that they perceive arises from the back of the mouth rather than the more commonly thought of **orthonasal olfaction**, where the odor is perceived via air entering the nasal cavity. An additional component of the perception of taste is the visual information that the brain gleams via the sense of sight. An unusually colored version of a particular food morsel may elicit a sense of disgust, a perceived altered taste, and the inability to consume the food substance.

- (2) Glands of von Ebner are minor salivary glands that deliver their **serous secretion** into the furrow surrounding each papilla, assisting the taste buds in perceiving stimuli. These glands also deliver their saliva into the furrows of the foliate papillae.
- 3. The **muscular core of the tongue** is composed of bundles of **skeletal muscle fibers** arranged in three planes with **minor salivary glands** interspersed among them.
- 4. A **lingual tonsil** is located on the dorsal surface of the **posterior one-third** of the tongue.

III. DIVISIONS OF THE ALIMENTARY CANAL

Divisions of the alimentary canal are determined by the histophysiological variations of the layers (Table 16.1). The alimentary canal is said to have a general plan of histological organization, in that the lumen is lined by a **mucosa**, composed of **epithelium**, a loose, cellular connective tissue housing glands, the **lamina propria**, and the **muscularis mucosae**. The mucosa is surrounded by a denser connective tissue, the **submucosa** that houses glands but only in the esophagus and the duodenum. The submucosa is surrounded by the **muscularis externa**, which, in turn, is covered either by a **serosa** or an **adventitia**. Variations of the components of these layers permit regional structural and functional specialization of the alimentary canal. Innervation of the

table 16.1 Selected Histological Features of the Alimentary Canal

Region	Epithelium	Lamina Propria	Layers of Muscularis Mucosae [*]	Submucosa	Layers of Muscularis Externa [†]
Esophagus	Stratified squamous	Esophageal cardiac glands	Longitudinal	Collagenous CT, esophageal glands proper	Inner circular, outer longitudinal
Stomach	Simple columnar, no goblet cells	Gastric glands	Inner circular, outer longitudinal, sometimes outermost circular	Collagenous CT, no glands	Inner oblique, middle circular, outer longitudinal
Small intestine	Simple columnar with goblet cells	Villi, crypts of Lieberkühn, Peyer patches in ileum (extend into submucosa), lymphoid nodules	Inner circular, outer longitudinal	Fibroelastic CT, Brunner glands in duodenum	Inner circular, outer longitudinal
Large intestine, cecum, colon	Simple columnar with goblet cells	Crypts of Lieberkühn (lack Paneth cells), lymphoid nodules	Inner circular, outer longitudinal	Fibroelastic CT, no glands	Inner circular, outer longitudinal (modified to form teniae coli)
Rectum	Simple columnar with goblet cells	Crypts of Lieberkühn (fewer but deeper than in colon), lymphoid nodules	Inner circular, outer longitudinal	Fibroelastic CT, no glands	Two layers: Inner circular, outer longitudinal
Anal canal	Simple columnar cuboidal (proximal), stratified squamous nonkeratinized (distal to anal valves), stratified squamous keratinized (anus)	Sebaceous glands, circumanal glands, lymphoid nodules, rectal columns or Morgagni (involve entire mucosa), hair follicles (anus)	Inner circular, outer longitudinal	Fibroelastic CT with large veins, no glands	Inner circular (forms internal anal sphincter), outer longitudinal
Appendix	Simple columnar with goblet cells	Crypts of Lieberkühn (shallow), lymphoid nodules (large, numerous and may extend into the submucosa)	Inner circular, outer longitudinal	Fibroelastic CT, confluent lymphoid nodules, no glands, fat tissue (sometimes)	Inner circular, outer longitudinal

CT, connective tissue.
^{*}The muscularis mucosae is composed entirely of smooth muscle throughout the alimentary canal.
[†]The muscularis externa is composed entirely of smooth muscle in all regions except the esophagus. The upper third of the esophageal muscularis externa is all skeletal muscle; the middle third is a mixture of skeletal and smooth muscle; and the lower third is all smooth muscle.

alimentary canal is accomplished by the **enteric nervous system** (whose neurons are located in **Meissner** and **Auerbach plexuses**). The function of the enteric nervous system is modified by the **sympathetic** and **parasympathetic** components of the **autonomic nervous system**.

A. Esophagus

1. The esophagus is lined by a **stratified squamous nonkeratinized epithelium**.
2. The lamina propria contains mucus-secreting **esophageal cardiac glands**, and the submucosa contains mucus-secreting **esophageal glands proper**.
3. The **muscularis mucosae** varies in thickness and is composed of a single longitudinal layer of smooth muscle.
4. The upper third of the **muscularis externa** is composed only of **skeletal muscle**; the middle third is composed of a combination of **smooth and skeletal muscle**; and the lower third is composed only of **smooth muscle**.
5. The esophagus conveys a **bolus** of food from the pharynx into the stomach by **peristaltic activity of the muscularis externa**. Two physiological **sphincters** (the pharyngoesophageal and the gastroesophageal) in the muscularis externa ensure that the bolus is transported in one direction only, toward the stomach.

B. Stomach. The **stomach acidifies** and converts the bolus into a thick, viscous fluid known as chyme. It also produces **digestive enzymes** and **hormones**.

1. General structure—Stomach

- a. The stomach exhibits longitudinal folds of the mucosa and submucosa (called **rugae**), which disappear in the distended stomach.
- b. It has many **gastric pits** (foveolae), which are shallowest in the cardia and deepest in the pylorus (Figure 16.1).

(1) Gastric mucosa

- (a) The **simple columnar** epithelium of the gastric mucosa is composed of mucinogen-producing **surface lining cells** (Figure 16.1), but they are not goblet cells.

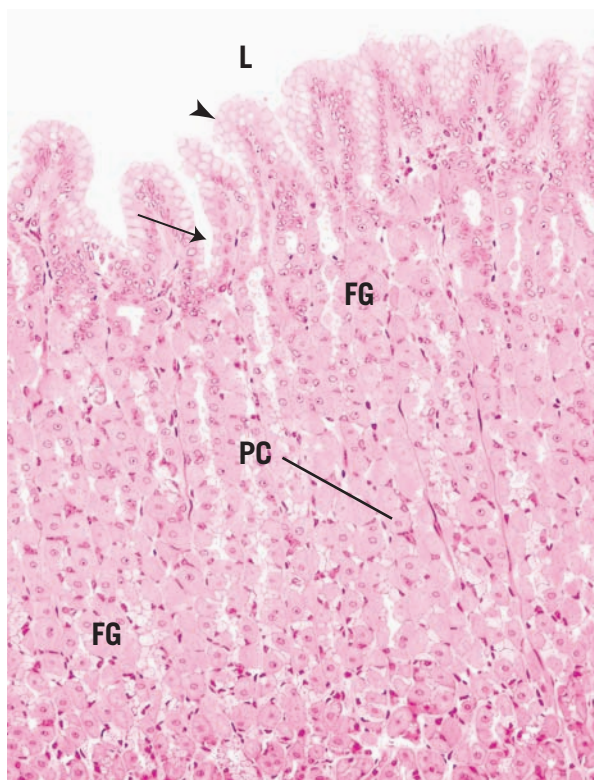

FIGURE 16.1. The gastric pits (*arrow*) of the fundic region of the stomach open into the lumen of the stomach (L), which is lined by mucus-producing surface lining cells. The lumina of the fundic glands (FG) open into the bottom of the gastric pits. Observe the large parietal cells (PC) that abound in the fundic glands ($\times 132$).

- (b) The **lamina propria** is a loose connective tissue housing smooth muscle cells, lymphocytes, plasma cells, mast cells, and fibroblasts. It contains **gastric glands**.
- (c) The **muscularis mucosae** is composed of a poorly defined inner circular layer, an outer longitudinal layer, and occasionally an outermost circular layer of smooth muscle.
- (2) Gastric submucosa
 - (a) is composed of dense, irregular **collagenous** connective tissue.
 - (b) contains fibroblasts, mast cells, and lymphoid elements embedded in the connective tissue.
 - (c) houses **Meissner (submucosal) plexus**.
 - (d) possesses arterial and venous plexuses that respectively supply and drain the vessels of the mucosa.
- (3) Gastric muscularis externa
 - (a) is composed of **three layers** of smooth muscle: an incomplete inner oblique layer, a thick middle circular layer that forms the **pyloric sphincter**, and an outer longitudinal layer. **Auerbach myenteric plexus** is located between the middle circular and outer longitudinal smooth muscle layers.
 - (b) is responsible for mixing of gastric contents and emptying of the stomach.
 - (c) is affected by various characteristics of the chyme (e.g., lipid content, viscosity, osmolality, caloric density, and pH), which influence the **emptying rate** of the stomach and the rate of muscle contraction.
- (4) A serosa covers the external surface of the stomach.
- 2. **Gastric glands** are simple branched tubular glands in the lamina propria of the **cardia**, **fundus**, and **pylorus**. Each gland consists of an **isthmus**, which connects the gland to the base of a gastric pit; a **neck**; and a **base**.
 - a. **Cells of the fundic glands**
 - (1) Parietal (oxyntic) cells (Figure 16.1)
 - (a) These are pyramidal cells concentrated in the upper half of the gland.
 - (b) They secrete **hydrochloric acid** (HCl) and **gastric intrinsic factor**. The latter is necessary for absorption of vitamin B₁₂ in the ileum.
 - (c) They possess a unique intracellular **tubulovesicular system**, many mitochondria, and secretory **intracellular canaliculi** (deep invaginations of the apical plasma membrane) lined by **microvilli**.
 - (d) When the parietal cells are stimulated to secrete HCl, the number and length of microvilli increase and the complexity of the tubulovesicular system decreases (suggesting that tubulovesicle membranes are incorporated into the intracellular canaliculi, thus lengthening the microvilli).
 - (2) Chief (zymogenic) cells
 - (a) are pyramidal cells residing in the lower half of the **gland**.
 - (b) secrete **pepsinogen** (a precursor of the enzyme pepsin) and the precursors of two other enzymes, **rennin** and **lipase**.
 - (c) display an abundance of basal rough endoplasmic reticulum (RER), a supranuclear Golgi complex, and many apical zymogen (secretory) granules.
 - (3) Mucous neck cells
 - (a) are located in the neck of the gland (and may be able to divide).
 - (b) possess short microvilli, apical mucous granules, a prominent Golgi complex, numerous mitochondria, and some basal RER.
 - (4) Diffuse neuroendocrine system (DNES) cells
 - (a) are also referred to as **enteroendocrine cells** or as **APUD cells** (amine precursor uptake and decarboxylation cells).
 - (b) include more than a dozen types of cells that house many small hormone-containing granules, usually concentrated in the **basal** cytoplasm. Each particular enteroendocrine cell is believed to secrete only one hormone (Table 16.2).
 - (c) possess an abundance of mitochondria and RER and a moderately well-developed Golgi complex.

table 16.2 Selected Hormones Secreted by Cells of the Alimentary Canal*

Hormone	Cell	Site of Secretion	Physiological Effect
Cholecystokinin	I	Small intestine	Stimulates release of pancreatic enzymes, contraction of gallbladder (with release of bile)
Gastric inhibitory peptide	K	Small intestine	Inhibits gastric HCl secretion
Gastrin	G	Pylorus, duodenum	Stimulates gastric secretion of HCl, pepsinogen
Glicentin	GL	Stomach to colon	Stimulates hepatic glycogenolysis
Glucagon	A	Stomach, duodenum	Stimulates hepatic glycogenolysis
Motilin	Mo	Small intestine	Increases gut motility
Neurotensin	N	Small intestine	Inhibits gut motility, stimulates blood flow to ileum
Secretin	S	Small intestine	Stimulates bicarbonate secretion by pancreas and biliary tract
Serotonin, substance P	EC	Stomach to colon	Increases gut motility
Somatostatin	D	Pylorus, duodenum	Inhibits nearby enteroendocrine cells
Urogastrone [†]		Duodenum (Brunner glands)	Inhibits gastric HCl secretion, enhances epithelial cell division
VIP	VIP	Stomach to colon	Increases gut motility, stimulates intestinal ion, water secretion

A, α -cell-like cell; D, δ -cell-like cell; EC, enterochromaffinlike cell; G, gastrin-producing cell; GL, glicentin-producing cell; HCl, hydrochloric acid; Mo, motilin-producing cell; N, neurotensin-producing cell; S, secretin-producing cell; VIP, vasoactive intestinal peptide.

*Some of these hormones also are secreted in other parts of the body and have additional physiological effects.

[†]Not produced by diffuse neuroendocrine system cell.

(5) Regenerative cells are located primarily in the neck and isthmus; they replace all the epithelial cells of the gland, gastric pit, and luminal surface.

b. Cardiac and pyloric glands are different from fundic glands in that they are coiled tubular mucus-secreting glands and lack chief cells.

3. Gastric juice contains water, HCl, mucus, pepsin, lipase, rennin, and electrolytes. It is **very acidic** (pH 2.0) and facilitates the activation of pepsinogen to pepsin, which catalyzes the partial hydrolysis of proteins.

4. Regulation of gastric secretion is effected by neural activity (vagus nerve) and by several hormones.

a. Gastrin and **histamine**, released by enteroendocrine cells in the gastric and duodenal mucosa, together with acetylcholine released by parasympathetic nerve fibers of the vagus nerve, **stimulate HCl secretion**.

b. Somatostatin, produced by enteroendocrine cells of the pylorus and duodenum, inhibits the release of gastrin and thus **indirectly inhibits HCl secretion**.

c. Urogastrone (also known as human epidermal growth factor), produced by Brunner glands of the duodenum, and **gastric inhibitory peptide** along with **prostaglandins**, produced by enteroendocrine cells in the small intestine, **directly inhibit HCl secretion**.

C. Small intestine

1. Overview—Small intestine

a. The small intestine is approximately 7 m long and has three regions: the **duodenum** (proximal), **jejunum** (middle), and **ileum** (distal).

b. Function. The small intestine secretes several **hormones**; it continues and largely completes the **digestion** of foodstuffs and **absorbs** the resulting metabolites.

2. Luminal surface modifications—Small intestine. The luminal surface of the small intestine possesses plicae circulares, intestinal villi, and microvilli, which collectively *increase the luminal surface area by a factor of 400 to 600*.

a. Plicae circulares (valves of Kerckring) are permanent spiral folds of the **mucosa** and **submucosa** that are present in the distal half of the duodenum, the entire jejunum, and the proximal half of the ileum. Plicae circulares *increase the surface area twofold to threefold*.

b. Intestinal villi (Figures 16.2 and 16.3) are permanent evaginations that possess, in their connective tissue core (lamina propria), numerous plasma cells and lymphocytes,

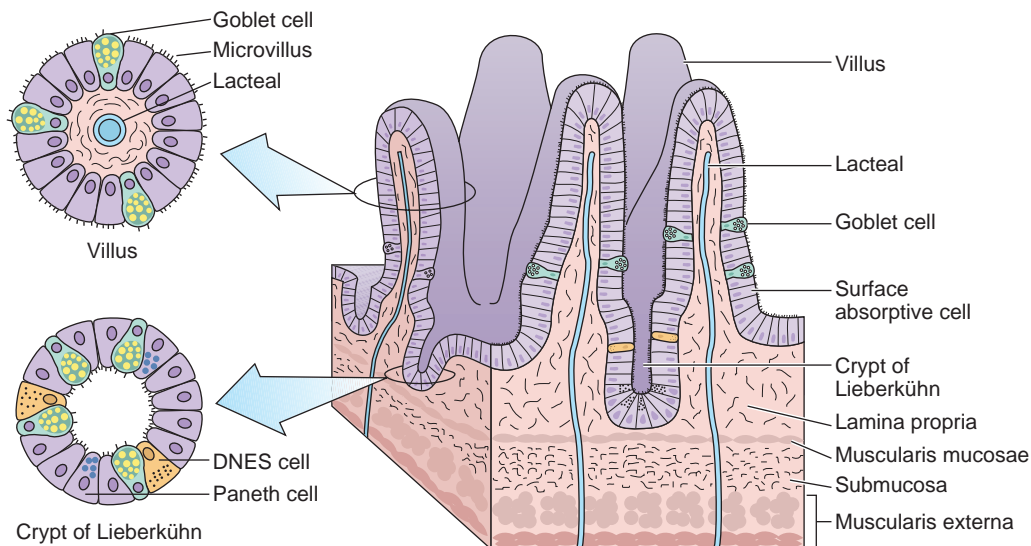

FIGURE 16.2. The spatial relationship of intestinal villi; crypts of Lieberkühn; and underlying muscularis mucosae, submucosa, and muscularis externa of the small intestine. Intestinal villi are evaginations of the epithelium and lamina propria. Each villus contains a single blind-ended lacteal and capillary loop. The submucosa, muscularis externa, and serosa are also depicted. DNES, diffuse neuroendocrine system.

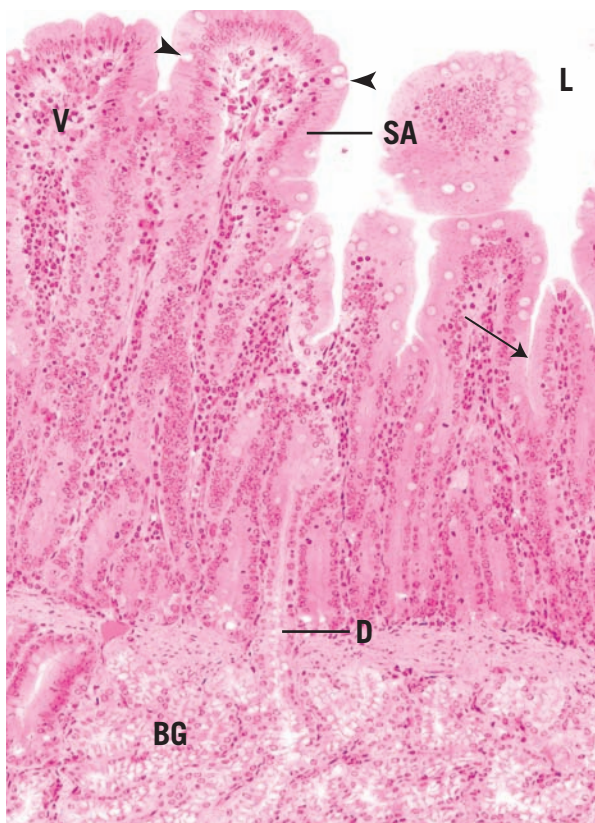

FIGURE 16.3. The villi (V) of the duodenum are covered mostly by surface absorptive cells (SA) as well as by goblet cells (arrowheads). The arrow is pointing to the approximate junction between the intervillar spaces that are continuous with the lumen (L) of the duodenum and the beginning of the crypts of Lieberkühn. The submucosa of the duodenum possesses Brunner glands (BG) whose ducts (D) open into the base of the crypts of Lieberkühn and, sometimes, into the intervillar spaces ($\times 132$).

fibroblasts, mast cells, smooth muscle cells, capillary loops, and a **single lacteal** (blind-ended lymphatic capillary). Villi *increase the surface area 10-fold*.

- c. **Microvilli** of the **apical** surface of the epithelial cells of each villus possess actin filaments that interact with myosin filaments in the terminal web. Microvilli *increase the surface area about 20-fold*.

3. Mucosa of the small intestine

- a. The **epithelium** of the mucosa of the small intestine is **simple columnar**. It is composed of goblet cells, surface absorptive cells, and some DNES cells (Figure 16.3).

(1) Goblet cells

- (a) are **unicellular glands** that produce **mucinogen**, which accumulates in membrane-bounded granules, distending the **apical** region (**theca**) of the cell. After being released, mucinogen becomes hydrated and is thus converted to **mucin**, a thick, viscous substance that acts as a **protective coating** of the epithelial lining of the lumen.

- (b) have their nucleus and other organelles in the basal region (**stem**) of the cell.

- (c) increase in number from the duodenum to the ileum.

(2) Surface absorptive cells

- (a) are tall columnar cells (Figure 16.3) with numerous mitochondria, smooth endoplasmic reticulum (SER) and RER, and a Golgi complex.

- (b) possess a layer of closely packed microvilli (**striated border**) on their free apical surface.

- (c) have a **glycocalyx**, which overlies the microvilli and binds various enzymes, including disaccharidases and dipeptidases.

- (d) have well-developed **tight junctions and zonula adherens**.

- (3) DNES cells produce and secrete **gastrin, cholecystokinin, gastric inhibitory peptide**, and several other hormones (Table 16.2).

b. **Lamina propria**

- (1) occupies the cores of the villi and the interstices between the numerous **glands (crypts) of Lieberkühn** (Figure 16.3).

- (2) consists of loose connective tissue with lymphoid cells, fibroblasts, mast cells, smooth muscle cells, nerve endings, and **lymphoid nodules**.

- (3) also contains **lacteals** (blind-ended lymphatic vessels) and **capillary loops**.

- (a) **Crypts of Lieberkühn** are simple tubular glands that extend from the intervillous spaces to the muscularis mucosae of the intestine. They are composed of goblet and oligomucous cells, columnar cells (similar to surface absorptive cells), DNES cells, regenerative cells, and Paneth cells.

- (i) **Paneth cells**, located at the base of the crypts of Lieberkühn, are pyramidal cells that secrete the antibacterial enzyme **lysozyme** stored in large, apical, membrane-bounded secretory granules. These cells also release other antibacterial agents, **defensins** and **tumor necrosis factor α** and display extensive RER (basally), a large supranuclear Golgi complex, and many mitochondria.

- (ii) **Regenerative cells**, located in the basal half of the crypts of Lieberkühn, are thin, tall, columnar **stem cells** that divide to replace themselves and the other types of epithelial cells.

- (b) **Lymphoid nodules** are usually small and solitary and are located in the lamina propria of the duodenum and jejunum. They increase in size and number in the ileum, where they form large contiguous aggregates, known as **Peyer patches**, which frequently extend through the muscularis mucosae into the submucosa.

- (i) **M (microfold) cells** are highly specialized, have an unusual shape, and lie in the epithelium over lymphoid nodules and Peyer patches. They are derived from undifferentiated cells of the crypts of Lieberkühn. They sample antigens as well as bacteria, viruses, and parasitic microorganisms. The endocytosed particles are conveyed via transcytosis to macrophages and lymphocytes that lie in the infoldings of the basal plasmalemma of M cells. These macrophages and the B and T lymphocytes are actually located in the lamina propria.

- (ii) **Activated B lymphocytes** respond to antigenic challenge by forming more B cells, which enter the lymph and blood circulation, then home back to their original locations, where they populate the lamina propria and differentiate into immunoglobulin A (IgA) producing plasma cells.
- (iii) **Plasma cells** manufacture **IgA**, some of which is taken up by and bound to **secretory protein** within the epithelial cells and is transported across the intestinal epithelium (**transcytosis**) to the glycocalyx, where it remains as an immunological defense against bacteria and antigens in the lumen. Much of the IgA enters blood vessels and goes to the liver, where it is picked up by hepatocytes to be secreted as part of bile. From the liver, IgA enters the gallbladder to be released into the lumen of the duodenum.
- c. The **muscularis mucosae** is composed of an inner circular and an outer longitudinal layer of smooth muscle.

CLINICAL CONSIDERATIONS

It is interesting to note that the immune system of the alimentary canal, under normal conditions, is tolerant of the normal bacterial flora and of epithelial cells lining the gut that are in close contact with bacteria. It has been shown that this tolerance is due to dendritic cells that inhibit T cells from initiating an immune response. However, if the conditions become inimical to health, as in an inflammatory reaction, the dendritic cells instruct the T cells to respond and elicit an immune reaction. In order to assist the dendritic cells in their function of dictating tolerance, stromal cells of lymph nodes present proteins produced by cells of the alimentary canal to naïve T cells, instructing them to be tolerant of those proteins unless instructed otherwise by dendritic cells.

4. Submucosa of the small intestine

- a. consists of **fibroelastic** connective tissue containing blood and lymphatic vessels, nerve fibers, and **Meissner plexus**.
- b. also houses **Brunner glands** (Figure 16.3), which are present **only in the duodenum**. These glands produce an **alkaline fluid** and **urogastrone**. The former protects the duodenal epithelium from the acidic chyme; the latter is a polypeptide hormone (**human epidermal growth factor**) that enhances epithelial cell division and inhibits gastric HCl production.
- 5. The **muscularis externa of the small intestine** is composed of **two** layers of smooth muscle: an inner circular and an outer longitudinal layer. The inner layer participates in the formation of the **ileocecal sphincter**. **Auerbach (myenteric) plexus** is housed between the two layers.
- 6. **External layer of the small intestine**
 - a. **Serosa** covers all of the jejunum and ileum and part of the duodenum.
 - b. **Adventitia** covers the remainder of the duodenum.

D. Large intestine

1. Overview—Large intestine

- a. The large intestine consists of the **cecum**, **colon** (ascending, transverse, descending, and sigmoid), **rectum**, **anal canal**, and **appendix**.
- b. The large intestine contains some digestive enzymes received from the small intestine.
- c. It houses bacteria that produce **vitamin B₁₂** and **vitamin K**; the former is necessary for hemopoiesis and the latter for coagulation.
- d. The large intestine produces **abundant mucus**, which lubricates its lining and facilitates the passage and elimination of feces.
- e. **Function**. The large intestine functions primarily in the **absorption of electrolytes, fluids, and gases**. Dead bacteria and indigestible remnants of the ingested material are compacted into **feces**.

2. Cecum and colon

- a. The **mucosa of the cecum and colon lacks villi** and possesses no specialized folds.
 - (1) The **epithelium** of the mucosa of the cecum and colon is **simple columnar** with numerous goblet cells, surface absorptive cells, and occasional DNES cells.
 - (2) The **lamina propria** is similar to that of the small intestine, possessing lymphoid nodules, blood and lymph vessels, and closely packed crypts of Lieberkühn, which lack Paneth cells.
 - (3) The **muscularis mucosae** consists of an inner circular and outer longitudinal layer of smooth muscle cells.
- b. The **submucosa of the cecum and colon** is composed of **fibroelastic** connective tissue. It contains blood and lymphatic vessels, nerves, and **Meissner (submucosal) plexus**.
- c. The **muscularis externa of the cecum and colon** is composed of an inner circular and a modified outer longitudinal layer of smooth muscle. The outer layer is gathered into three flat, longitudinal ribbons of smooth muscle that form the **teniae coli**. When continuously contracted, the teniae coli form sacculations of the wall known as **haustra coli**. **Auerbach (myenteric) plexus** is housed between the two layers of smooth muscle.
- d. **External layer of the cecum and colon**
 - (1) Adventitia covers the ascending and descending portions of the colon.
 - (2) Serosa covers the cecum and the remainder of the colon. Fat-filled outpocketings of the serosa (**appendices epiploicae**) are characteristic of the transverse and sigmoid colon.

CLINICAL CONSIDERATIONS

- a. **Malabsorption disorders** may lead to malnutrition, resulting in wasting diseases, if major nutrients (carbohydrates, amino acids, ions) cannot be assimilated.
 - (i) **Gluten enteropathy** (nontropical sprue) results from the destructive effects of certain glutes (particularly of rye and wheat) on the intestinal villi, which reduce the surface area available for absorption. It is treated by eliminating wheat and rye products from the diet.
 - (ii) **Malabsorption of vitamin B₁₂** may cause pernicious anemia. It usually results from inadequate production of gastric intrinsic factor by the parietal cells of the gastric mucosa.
- b. **Cholera-induced diarrhea** is caused by the action of cholera toxin, which blocks intestinal absorption of sodium ions and promotes excretion of water and electrolytes. It causes death shortly after onset unless the lost electrolytes and water are replaced.

3. The **rectum** is similar to the colon but contains fewer and deeper crypts of Lieberkühn (Table 16.1).
4. The **anal canal** is the constricted continuation of the rectum.
 - a. The **anal mucosa** displays longitudinal folds called **anal columns** (or **rectal columns of Morgagni**), which join each other to form **anal valves**. The regions between adjacent valves are known as **anal sinuses**.
 - (1) Epithelium of the anal canal
 - (a) is simple columnar changing to **simple cuboidal** proximal to the anal valves.
 - (b) is **stratified squamous nonkeratinized** distal to the anal valves.
 - (c) changes to **stratified squamous keratinized** (epidermis) at the anus.
 - (2) The **lamina propria** is composed of **fibroelastic** connective tissue and contains sebaceous glands, circumanal glands, hair follicles, and large veins.
 - (3) The **muscularis mucosae** consists of an inner circular and an outer longitudinal layer of smooth muscle, both of which terminate at the anal valves.
 - b. The **anal submucosa** is composed of dense, irregular fibroelastic connective tissue that houses large veins.
 - c. The **anal muscularis externa** is composed of an inner circular and an outer longitudinal layer of smooth muscle. The inner circular layer forms the **internal anal sphincter**.
 - d. **Anal adventitia** attaches the anus to surrounding structures.

- e. The **external anal sphincter** is composed of **skeletal muscle** whose superficial and deep layers invest the anal canal. It exhibits **continuous tonus**, thus maintaining a closed anal orifice. The degree of tonus is under **voluntary control**, so the retention or evacuation of feces normally can be controlled at will.

CLINICAL CONSIDERATIONS

- a. **Colorectal carcinoma** is the second highest cause of cancer death in the United States. It most commonly affects individuals who are 55 years of age or older. It usually arises from adenomatous polyps and may be asymptomatic for many years. Rectal bleeding is frequently present. Colorectal carcinoma is probably related to diet. Diets high in fat and refined carbohydrates and low in fiber appear to be associated with colorectal carcinoma.
- b. **Hemorrhoids** are very common in people older than 50 years. They present as rectal bleeding during defecation. Hemorrhoids are caused by the breakage of dilated, thin-walled vessels of venous plexuses either above (internal hemorrhoids) or below (external hemorrhoids) the anorectal line.

5. Appendix

a. Overview—Appendix

- (1) The appendix is a short **diverticulum** arising from the blind terminus of the cecum.
- (2) It has a narrow, stellate, or irregularly shaped lumen that often contains debris.
- (3) The wall is **thickened** by large aggregates of **lymphoid nodules** in the mucosa and even in the submucosa (in middle-aged and older individuals).

b. Mucosa of the appendix

- (1) The **epithelium** is **simple columnar** and contains surface columnar cells and goblet cells (Figure 16.4).
- (2) The **lamina propria** displays **numerous lymphoid nodules** (capped by M cells) and lymphoid cells. It does not form villi but possesses **shallow crypts of Lieberkühn** with some goblet cells, surface columnar cells, regenerative cells, occasional Paneth cells, and numerous DNES cells, especially deep in the crypts.



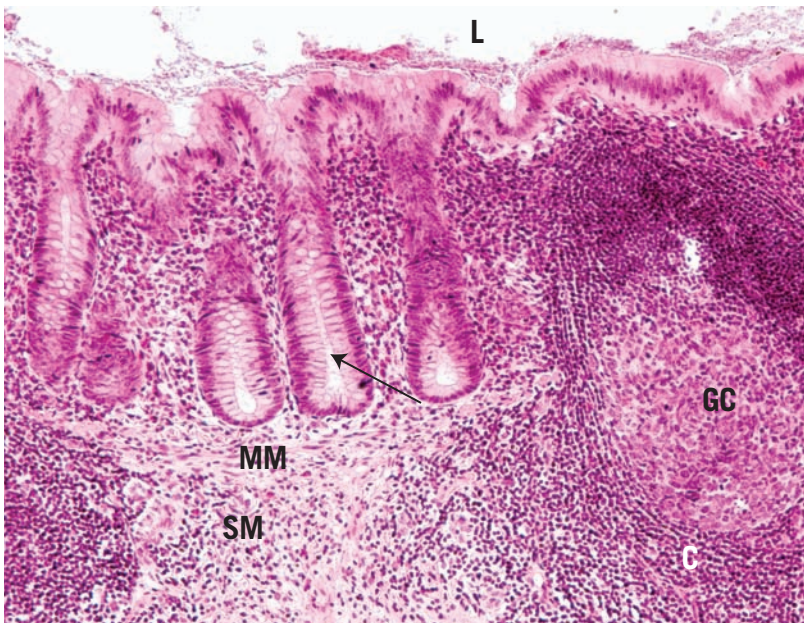

FIGURE 16.4. The histology of the appendix is similar to that of the colon, but it is smaller in diameter and has fewer crypts of Lieberkühn (*arrow*), its lumen (L) usually houses debris, and it is richly endowed by lymphoid elements with germinal centers (GC) and a corona (C). The muscularis mucosae (MM) is infiltrated by lymphocytes as is the submucosa (SM). Because this is an appendix from a human, the patient probably had appendicitis that would account for the great amount of lymphoid tissue ($\times 270$).

- (3) The **muscularis mucosae** is composed of an inner circular and outer longitudinal layer of smooth muscle.
- c. The **submucosa of the appendix** is composed of **fibroelastic** connective tissue containing confluent lymphoid nodules and associated cell populations.
- d. The **muscularis externa of the appendix** is composed of an inner circular and an outer longitudinal layer of smooth muscle.
- e. The **serosa** completely surrounds the appendix.

CLINICAL CONSIDERATIONS

- a. The **function** of the appendix is not known, although recent studies demonstrated a very high concentration of bacterial biofilm in this small portion of the gut. It has been suggested that the appendix acts as a reservoir for the normal bacterial gut flora and in case of severe diarrhea, such as that caused by cholera toxins, when the normal bacterial population is decimated by the disease, reserve bacteria residing in the appendix are able to reestablish the normal intestinal flora.
- b. **Appendicitis**, an inflammation of the appendix, is usually associated with pain and/or discomfort in the lower right abdominal region, fever, nausea, vomiting, and an elevated white blood count.

IV. DIGESTION AND ABSORPTION

A. Carbohydrates

- 1. **Salivary and pancreatic amylases** hydrolyze carbohydrates to **disaccharides**. This process begins in the oral cavity, continues in the stomach, and is completed in the small intestine.
- 2. **Disaccharidases** present in the glycocalyx of the brush border cleave disaccharides into monosaccharides.
- 3. **Monosaccharides are actively transported** into surface absorptive cells and then discharged into the lamina propria, where they enter the circulation.

B. Proteins

- 1. **Pepsin** in the lumen of the stomach partially hydrolyzes proteins, forming a mixture of high-molecular-weight **polypeptides**. Pepsin activity is greatest at low pH.
- 2. **Pancreatic proteases** within the lumen of the small intestine hydrolyze the polypeptides received from the stomach into dipeptides.
- 3. **Dipeptides** are cleaved into amino acids by dipeptidases present in the glycocalyx of the brush border. Amino acids are transported into surface absorptive cells. Amino acids are discharged into the lamina propria, where they enter the circulation.

C. Fats are degraded by **pancreatic lipase** into **monoglycerides**, **free fatty acids**, and **glycerol** in the lumen of the small intestine (Figure 16.5).

- 1. **Absorption of lipid digestion products** occurs primarily in the **duodenum** and **upper jejunum**.
 - a. **Bile salts** act on the free fatty acids and monoglycerides, forming **water-soluble micelles**.
 - b. **Micelles** and **glycerol** then enter the surface absorptive cells.
- 2. **Formation of chyle**
 - a. **Triglycerides** are resynthesized from monoglycerides and free fatty acids within the SER.
 - b. **Chylomicrons** are formed in the Golgi complex by the complexing of the resynthesized triglycerides with proteins. Chylomicrons are transported to the lateral cell membrane and released by exocytosis; after crossing the basal lamina, they enter **lacteals** in the lamina propria to contribute to the formation of **chyle**.

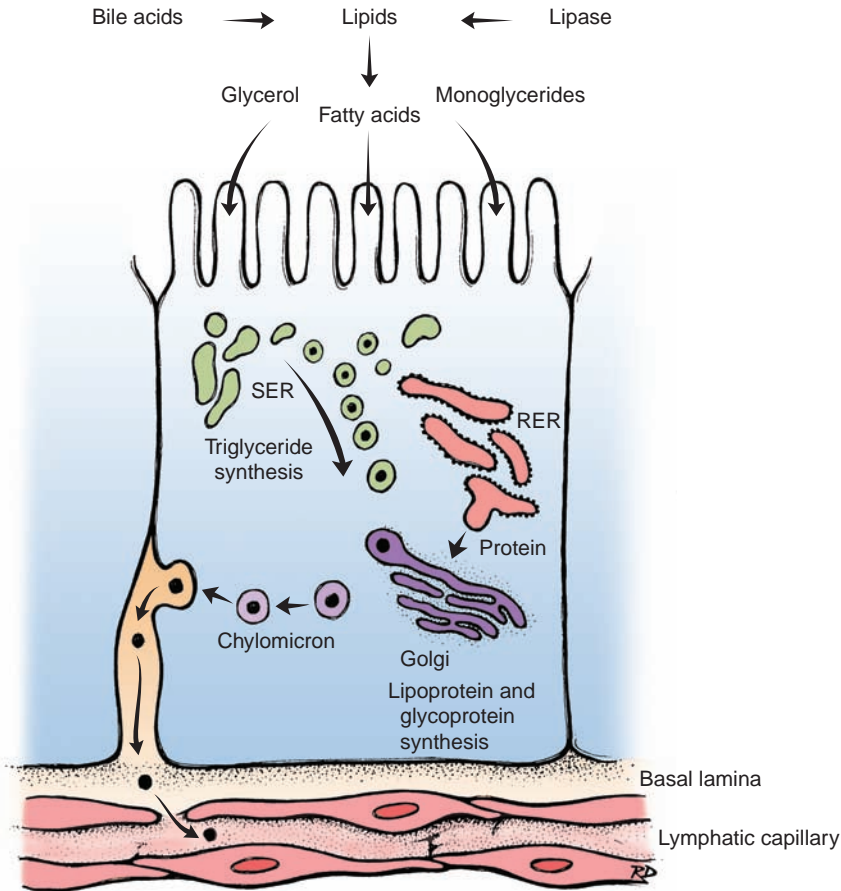

FIGURE 16.5. Absorption of lipids by surface absorptive cells of the small intestine and the formation of chylomicrons. SER, smooth endoplasmic reticulum; RER, rough endoplasmic reticulum.

c. Chyle enters the submucosal lymphatic plexus by contraction of smooth muscle cells in the intestinal villi.

3. Short-chain fatty acids of less than 10 to 12 carbon atoms are not reesterified but leave the surface absorptive cells directly and enter blood vessels of the lamina propria.

D. Water and electrolytes are absorbed by surface absorptive cells of both the small and large intestine, whereas **gases** are absorbed mostly in the large intestine.

Review Test

Directions: Each of the numbered items or incomplete statements in this section is followed by answers or completions of the statement. Select the ONE lettered answer that is BEST in each case.

1. The type of epithelium associated with the vermilion zone of the lips is
 - (A) stratified squamous nonkeratinized.
 - (B) pseudostratified ciliated columnar.
 - (C) stratified squamous keratinized.
 - (D) stratified cuboidal.
 - (E) stratified columnar.
2. Which of the following cell types is present in the gastric glands of the pyloric stomach?
 - (A) Goblet cells
 - (B) Mucous neck cells
 - (C) Paneth cells
 - (D) Basal cells
 - (E) Chief cells
3. Secretin and cholecystokinin are produced and secreted by cells in the lining of the alimentary tract. Which of the following statements about these two substances is true?
 - (A) They are produced by diffuse neuroendocrine cells (DNES cells) in the lining of the stomach and small intestine.
 - (B) They are digestive enzymes present within the lumen of the duodenum.
 - (C) They are produced by Paneth cells.
 - (D) They are hormones that have target cells in the pancreas and biliary tract.
 - (E) They are produced by Brunner glands and released into the lumina of the crypts of Lieberkühn.
4. If odontoblasts malfunction because of developmental anomalies, which of the following will be affected?
 - (A) Cementum
 - (B) Enamel
 - (C) Dentin
 - (D) Tooth crown only
 - (E) Tooth root only
5. Which of the following statements concerning the principal fiber bundles of the periodontal ligament is true?
 - (A) They are composed of elastin.
 - (B) They extend from the cementum to the enamel.
 - (C) They extend from the dentin to the cementum.
 - (D) They are composed of collagen.
 - (E) They extend from one tooth to the next.
6. A patient goes to the emergency department, and the physician notes one of the classic symptoms of appendicitis. Which of the following is that symptom?
 - (A) Apnea
 - (B) Vomiting of blood
 - (C) Depressed white cell count
 - (D) Rectal bleeding
 - (E) Abdominal pain
7. Passage of a bolus through the esophagus into the stomach is facilitated by which of the following?
 - (A) Peristaltic activity of the esophageal muscularis externa
 - (B) Peristaltic activity of the gastric muscularis mucosae
 - (C) Reflux through the pharyngoesophageal sphincter
 - (D) Smooth muscle in the esophageal muscularis mucosae
 - (E) Reflux through the gastroesophageal sphincter

8. The small intestine has three histologically distinct regions. Which of the following statements concerning the histological differences in the three regions is true?
- (A) Peyer patches are present only in the ileum.
 - (B) Goblet cells are present only in the epithelium of the duodenum.
 - (C) Brunner glands are located in the duodenum and jejunum but not the ileum.
 - (D) Lacteals are present only in the lamina propria of the ileum.
 - (E) The muscularis mucosae contains three layers of smooth muscle in the ileum and two layers in the duodenum and jejunum.
9. Which of the following materials can be absorbed directly by the surface lining cells of the stomach?
- (A) Vitamin B₁₂
 - (B) Polysaccharides
 - (C) Chylomicrons
 - (D) Triglycerides
 - (E) Alcohol
10. Which of the following is characteristic of angular cheilitis?
- (A) Patients in the early 20s
 - (B) Presence of herpes virus
 - (C) Erythematous lesions at the corners of the mouth
 - (D) Apnea
 - (E) High blood levels of secretin

Answers and Explanations

1. **C.** The external aspect and vermillion zone of the lips are covered by thin skin, which contains a stratified squamous keratinized epithelium. The internal aspect of the lips is lined by a wet mucosa containing a stratified squamous nonkeratinized epithelium (see Chapter 16 II A).
2. **B.** Mucous neck cells are located in the neck of gastric glands in all parts of the stomach, whereas only fundic glands contain chief (zymogenic) cells (see Chapter 16 III B 2).
3. **D.** Secretin and cholecystokinin are hormones produced by enteroendocrine cells in the small intestine. Secretin stimulates bicarbonate secretion in the pancreas and biliary tract. Cholecystokinin stimulates the release of pancreatic enzymes and contraction of the gall bladder (see Chapter 16 III C 3).
4. **C.** Dentin is manufactured by odontoblasts (see Chapter 16 II C 2).
5. **D.** The principal fiber bundles of the periodontal ligament are composed of collagen fibers. They suspend a tooth in its alveolus, extending from the cribriform plate of the alveolar bone to the cementum on the root of the tooth. The fibers that extend from one tooth to the next are the transseptal fibers of the gingivae (see Chapter 16 II D 1).
6. **E.** Rectal bleeding or vomiting of blood often accompanies gastrointestinal pathologies but not appendicitis. Elevated, not depressed, white cell count and abdominal pain are classic signs of appendicitis (see Chapter 16 III D 5 Clinical Considerations).
7. **A.** The smooth muscle of the muscularis mucosae plays no role in the movement of a bolus through the esophagus. This movement is accomplished by peristalsis of the esophageal muscularis externa, which contains both skeletal and smooth muscle. The sphincters at the proximal and distal ends of the esophagus permit movement of food in only one direction, toward the stomach (see Chapter 16 III A 5).
8. **A.** The primary histological differences in the three regions of the small intestine are the presence of Peyer patches in the lamina propria of the ileum and the presence of Brunner glands in the submucosa of the duodenum. The duodenum and jejunum lack Peyer patches, and the jejunum and ileum lack Brunner glands. Goblet cells are present throughout the small intestine (see Chapter 16 III C 3).
9. **E.** Only a few simple substances, such as alcohol, can be absorbed by the epithelial lining of the stomach (see Chapter 16 III B 1).
10. **C.** The corners of the mouth have painful erythematous lesions (see Chapter 16 II B 2 Clinical Considerations).

I. OVERVIEW—EXTRINSIC GLANDS OF THE DIGESTIVE SYSTEM

- A. The extrinsic glands of the digestive system include the **major salivary glands**, the **pancreas**, and the **liver** (with the associated **gallbladder**), all of which are outside the wall of the digestive tract.
- B. These glands produce enzymes, buffers, emulsifiers, and lubricants that are delivered to the lumen of the digestive tract via a system of ducts.
- C. They also produce hormones, blood proteins, and other products.

II. MAJOR SALIVARY GLANDS

A. Overview

- 1. The major salivary glands consist of three **paired exocrine** glands: the **parotid**, **submandibular**, and **sublingual**.
- 2. **Function.** They synthesize and secrete **salivary amylase**, **lysozyme**, **lactoferrin**, and **secretory component**. The last of these, secretory component, is a molecule that complexes with **immunoglobulin A (IgA)** dimers, produced by plasma cells in the connective tissue, forming a complex that resists enzymatic digestion in the saliva but can still perform its immune function. These glands also release the enzyme **kallikrein** into the connective tissue, which enters the bloodstream, where it converts **kininogens** into the vasodilator and bronchial smooth muscle contractant **bradykinin**.

- B. **Structure.** The major salivary glands are **compound tubuloacinar** (tubuloalveolar) glands. They are further classified as **serous**, **mucous**, or **mixed** (both serous and mucous), depending on the type of secretory acini they contain. These glands are surrounded by a capsule of dense irregular collagenous connective tissue with septa that subdivide each gland into lobes and lobules. Neurovascular elements serving these glands are conveyed to the acinar cells within the connective tissue septa.

1. Salivary gland acini

- a. Salivary gland acini consist of pyramidal serous or mucous cells arranged around a central lumen that connects with an **intercalated duct**. Mucous acini may be overlaid with a crescent-shaped collection of serous cells called **serous demilunes**.
- b. They possess **myoepithelial cells** that share the basal lamina of the acinar cells. The acinus and its associated intercalated and striated ducts form the **salivon**, the functional unit of a salivary gland.
- c. They release a **primary secretion** that resembles extracellular fluid. This secretion is modified in the ducts to produce the **final secretion**.

- d. Salivary glands are classified according to their types of acini.
 - (1) Parotid glands consist of **serous** acini and are classified as serous.
 - (2) Sublingual glands consist mostly of **mucous** acini capped with **serous demilunes**. They are classified as mixed.
 - (3) Submandibular glands consist of both **serous** and **mucous** acini (some also have serous demilunes). They are classified as mixed.
- 2. **Salivary gland ducts**
 - a. **Intercalated ducts** originate in the acini and join to form striated ducts. They may deliver **bicarbonate ions** into the primary secretion.
 - b. **Striated (intralobular) ducts**
 - (1) Striated ducts are lined by **ion-transporting cells** that remove sodium and chloride ions from the luminal fluid (via a sodium pump) and actively pump potassium and bicarbonate ions into it, thus transforming the initial saliva (**primary saliva**) produced by the acinar cells into secondary saliva, which leaves the striated duct (**secondary saliva**) and eventually enters the oral cavity.
 - (2) Striated ducts converge in each lobule to form **interlobular (excretory) ducts**, which run in the connective tissue septa. These ducts drain into the main duct of each gland, which empties into the oral cavity.

C. Saliva

- 1. Saliva is a **hypotonic** solution produced at the rate of about 1 L per day.
- 2. **Function**
 - a. Saliva **lubricates** and **cleanses** the oral cavity by means of its water and glycoprotein content.
 - b. It **controls bacterial flora** by the action of lysozyme, lactoferrin, and IgA, as well as by its cleansing action.
 - c. It initiates **digestion of carbohydrates** by the action of salivary amylase.
 - d. It acts as a solvent for substances that stimulate the taste buds.
 - e. It assists in the process of deglutition (swallowing).

CLINICAL CONSIDERATIONS

- (1) The flow of saliva is important not only for the easy swallowing of masticated food but also as a vehicle that facilitates the sensation of taste and the initiation of digestion but also for the maintenance of proper oral health. Individuals who had radiation treatment for cancers of the head and/or neck and those who are being treated with chemotherapy frequently have xerostomia, dry mouth, because of reduced salivary gland function. Frequently, these patients have to use artificial saliva to maintain a moist oral environment. Usually, subsequent to the cessation of radiation therapy or chemotherapy, salivary gland function returns to normal.
- (2) **Sjögren syndrome** is believed to be an autoimmune disease whose symptoms are xerostomia (dry mouth), dry eyes, and generally dry mucous membranes. Although there is no cure for this painful and potentially debilitating disorder, eyedrops, the frequent intake of fluids, and/or the use of artificial saliva relieve some of the symptoms.
- (3) **Salivary calculus** is a calcification that is formed usually in the parotid gland. It may block the flow of saliva through the parotid duct. Occasionally, the blockage results in the backflow of saliva, with a concomitant painful swelling of the parotid gland. Frequently, a simple massage of the parotid duct can dislodge the stone; otherwise a surgical approach may be necessary.

III. OVERVIEW—PANCREAS

The pancreas has a slender connective tissue capsule. This gland produces **digestive enzymes** in its exocrine portion and a number of **hormones** in its endocrine portion (**islets of Langerhans**).

A. The exocrine pancreas is a serous compound tubuloacinar gland.

1. Pancreatic acinar cells

- a. Pancreatic acinar cells are pyramidal serous cells arranged around a central lumen.
- b. They possess a round basal nucleus, abundant rough endoplasmic reticulum (RER), an extensive Golgi complex, numerous mitochondria, and many free ribosomes.
- c. **Zymogen (secretory) granules** are membrane bound and densely packed in the **apical** region of pancreatic acinar cells. They contain enzymes and proenzymes packaged in the Golgi complex.
- d. Their basal plasmalemma has receptors for cholecystokinin and acetylcholine.

2. Pancreatic ducts

- a. The initial intra-acinar portion of the intercalated ducts is formed by **centroacinar cells**, which are low cuboidal with a pale cytoplasm.
- b. From the initial portion, the intercalated ducts converge into a small number of **intralobular ducts**, which in turn empty into large **interlobular ducts** that empty into the main (or accessory) pancreatic duct.
- c. The **main pancreatic duct** fuses with the common bile duct, forming the ampulla of Vater, which delivers secretions of the exocrine pancreas and the contents of the gallbladder into the duodenum at the **major duodenal papilla**.

3. Exocrine pancreatic secretions

a. Enzyme-poor alkaline fluid

- (1) Enzyme-poor alkaline fluid is released in large quantities by **intercalated duct cells** stimulated by **secretin** in conjunction with acetylcholine.
- (2) Function. It probably **neutralizes** the acidic chyme as it enters the duodenum.

b. Digestive enzymes

- (1) Digestive enzymes are synthesized and stored in the pancreatic **acinar cells**. Their release is stimulated by **cholecystokinin**, previously known as **pancreozymin** and costimulated by acetylcholine released by postganglionic parasympathetic fibers.
- (2) Digestive enzymes are secreted as **enzymes** or **proenzymes** that must be activated in the intestinal lumen.
- (3) Enzymes include pancreatic amylase, pancreatic lipases, ribonuclease, and deoxyribonuclease; **proenzymes** include trypsinogen, chymotrypsinogen, procarboxypeptidase, and proelastase.
- (4) In order to protect themselves from the digestive enzyme trypsin, these cells manufacture **trypsin inhibitor** so that trypsinogen cannot be converted to trypsin within the cytosol.

B. Islets of Langerhans (endocrine pancreas) (Figure 17.1)

- 1. Islets of Langerhans are richly vascularized spherical clusters (100–200 μm in diameter) of endocrine cells surrounded by a fine network of **reticular fibers**. They are scattered among the acini of the exocrine pancreas in an apparently random fashion.

2. Islet cells (Table 17.1)

- a. Islet cells are of several types that can be differentiated from each other only by immunocytochemistry or by the use of special stains.
- b. They produce several polypeptide hormones, but *each cell type produces only one hormone*.

3. Islet hormones

- a. **Glucagon** is produced by α -cells and acts to *elevate the blood glucose level*.
- b. **Insulin** is produced by β -cells and acts to *decrease the blood glucose level*.
- c. **Somatostatin** is produced by δ -cells. It **inhibits** release of hormones by nearby secretory cells and **reduces** motility of the gastrointestinal tract and gallbladder by decreasing contraction of their smooth muscles.
- d. **Gastrin**, produced by G cells, **stimulates** (in conjunction with histamine and acetylcholine) gastric hydrochloric acid (HCl) secretion.
- e. **Pancreatic polypeptide**, produced by PP cells, **inhibits** release of exocrine pancreatic secretions.

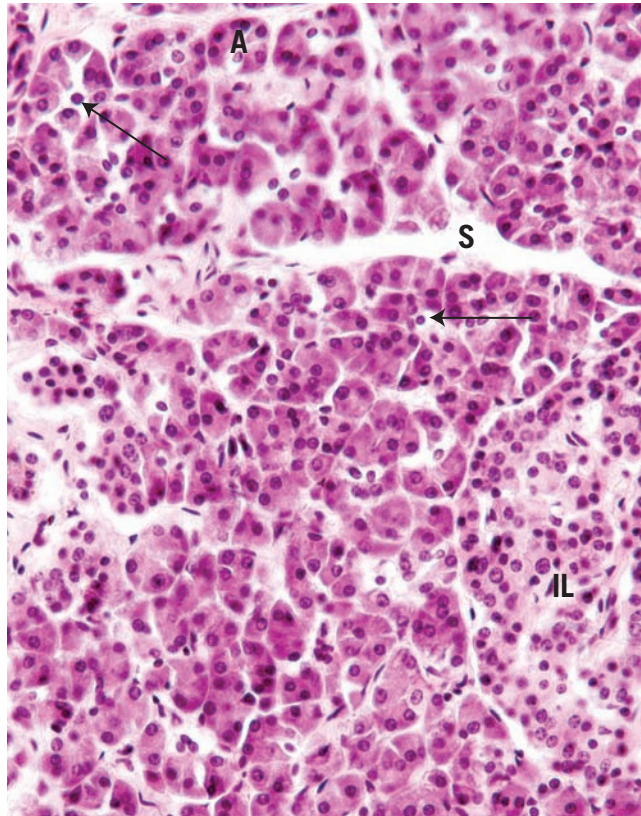

FIGURE 17.1. The islets of Langerhans (IL) represent the endocrine portion of the pancreas, whereas the acini (A), with their centroacinar cells (*arrows*), represent the exocrine portion of the pancreas. Observe the connective tissue septa (S) that subdivide the pancreas into lobes and lobules ($\times 270$).

table 17.1 Comparison of Secretory Cells in Islets of Langerhans

Cell Type	Granule Characteristics	Relative Numbers	Location in Islets	Hormone	Function
Alpha	Round; small halo between membrane and electron-dense core	~20%	Mostly at periphery	Glucagon	Elevate blood glucose levels
Beta	Small; obvious halo between membrane, irregular dense core	~70%	Mainly central; present throughout	Insulin	Decrease blood glucose levels
Delta	Large and electron lucent	<5%	Scattered throughout	Somatostatin	Inhibit hormone release by nearby cells
Gastrin-producing	Small	Rare	Scattered throughout	Gastrin	Stimulate hydrochloric acid secretion
Pancreatic	Small	Rare	Scattered throughout	Pancreatic polypeptide	Inhibit release of exocrine pancreatic secretions

CLINICAL CONSIDERATIONS

- (1) Individuals who have low blood glucose and high blood insulin levels may be suffering from **insulinoma**, a tumor of the β -cells of the Islet of Langerhans. Insulinomas are benign in 90% of the cases, and the condition is usually resolved by surgical excision of the tumor.
- (2) **Type I (insulin-dependent) diabetes mellitus (IDDM)**
 - a. IDDM results from a **low level of plasma insulin**.
 - b. It is characterized by **polyphagia** (insatiable hunger), **polydipsia** (unquenchable thirst), and **polyuria** (excessive urination).
 - c. It usually has a **sudden onset** before 20 years of age and is distinguished by damage to and destruction of β -cells of the islets of Langerhans. Because of its early onset, IDDM is also known as **juvenile-onset diabetes mellitus**.
 - d. It is treated with a combination of insulin therapy and diet.
- (3) **Type II (non-insulin-dependent) diabetes mellitus (NIDDM)**
 - a. NIDDM does **not** result from low levels of plasma insulin and is **insulin resistant**, which is a major factor in its pathogenesis. The resistance to insulin is due to decreased binding of insulin to its plasmalemma receptors and to defects in postreceptor insulin action.
 - b. It commonly occurs in overweight individuals older than 40 years.
 - c. It is usually controlled by diet.
 - d. Older individuals with type II diabetes often present with memory problems probably because **amyloid β -derived diffusible ligands (ADDLs)** bind to the presynaptic membranes of the axons of certain neurons that are responsible for memory storage. This condition prevents the replenishment of **insulin receptors** of these axons, even though the receptors, synthesized in the soma, are available in the soma's cytoplasm. Apparently, the receptors are prevented from being transferred from the cytosol of the soma to the axoplasm of the axon. This makes these neurons insulin resistant and unable to regulate their glucose metabolism and in turn these neurons cannot function normally and the patient has memory loss and Alzheimer disease—associated dementia. Some researchers suggest this to be type III diabetes.
- (4) **Pancreatic cancer** is a malignant neoplasm, and most patients die within 6 months to 1 year after diagnosis. Most of the cases are **adenocarcinomas** in the head of the pancreas. Its incidence is three to four times greater in male patients than in female patients. Although its symptoms include anorexia, flatulence, fatty stool if the bile duct is obstructed, sudden loss of weight, weakness, back pain, and jaundice, exploratory biopsy is commonly required for a definitive diagnosis.

IV. LIVER

A. Overview

1. The liver is composed of a single type of parenchymal cell, the **hepatocyte**.
2. It is surrounded by a dense, irregular collagenous connective tissue known as **Glisson capsule**, which gives rise to septa that subdivide the liver into lobes and lobules.
3. **Function.** The liver produces **bile** and plasma proteins and has a myriad of other functions.

B. Liver lobules (Figure 17.2)

1. The **classic liver lobule** is a hexagonal mass of tissue primarily composed of **plates of hepatocytes**, which radiate from the region of the **central vein** toward the periphery (Figure 17.3).
 - a. **Portal areas (portal canals or portal triads)**
 - (1) The portal areas are regions of the connective tissue between lobules that contain branches of the portal vein, hepatic artery, lymph vessel, and bile duct.
 - (2) They are present at alternate corners of a classic liver lobule.

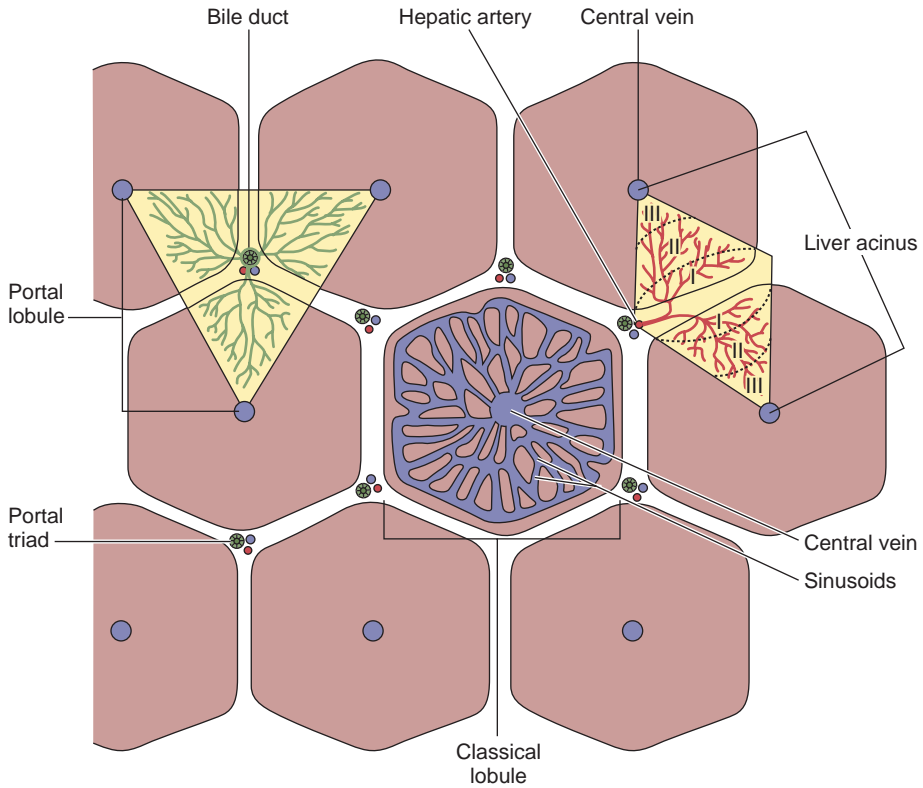

FIGURE 17.2. The defining characteristics of the classic liver lobule, portal lobule, and liver hepatic acinus of Rappaport. Observe the zonulation within the acinus of Rappaport. (Adapted with permission from Krause WJ, Cutts JH: *Concise Textbook of Histology*, 2nd ed. Baltimore, Williams & Wilkins, 1986, p 331.)

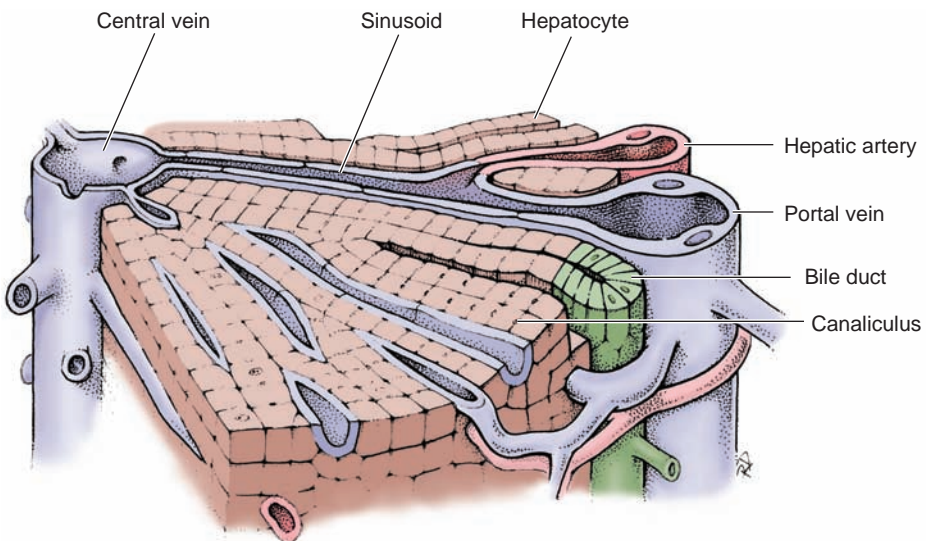

FIGURE 17.3. A portion of the classic liver lobule showing the area served by one portal triad.

b. Liver sinusoids

- (1) Liver sinusoids are sinusoidal capillaries that arise at the periphery of a lobule and run between adjacent plates of hepatocytes.
- (2) They receive blood from the vessels in the portal areas and deliver it to the central vein.
- (3) They are lined by **sinusoidal lining cells** (endothelial cells) that have large discontinuities between them, display **fenestrations**, and **lack basal laminae**.
- (4) They also contain **phagocytic cells (Kupffer cells)** derived from monocytes; these cells remove debris, old erythrocytes, and cellular fragments from the bloodstream.

c. Space of Disse

- (1) The space of Disse is the **subendothelial space** between hepatocytes and sinusoidal lining cells.
- (2) It contains the short microvilli of hepatocytes, reticular fibers (which maintain the architecture of the sinusoids), and occasional nonmyelinated nerve fibers.
- (3) It also contains stellate **fat-storing cells (Ito cells, perisinusoidal stellate cells)**, which preferentially store vitamin A. However, when the liver is compromised, hepatocytes release **tumor growth factor β** and, in response, these fat-storing cells can divide, change their phenotype, and begin to synthesize collagen, leading to fibrosis and, if necessary, differentiate into myofibroblasts to control blood flow into the sinusoids.
- (4) Function. The space of Disse functions in the exchange of material between the bloodstream and hepatocytes. Hepatocytes do not directly contact the bloodstream.

2. Portal lobule

- a. The portal lobule, viewed in two dimensions, is a **triangular region** with three apices that are neighboring central veins and a center in a portal area (Figure 17.2).
- b. It contains portions of **three** adjacent classic liver lobules.
- c. The portal lobule is defined in terms of **bile flow**. In this concept of liver lobulation, the bile duct is in the center of the lobule.

3. Hepatic acinus of Rappaport

- a. The hepatic acinus of Rappaport, viewed in two dimensions, is a **diamond-shaped region** encompassing triangular sections of **two** adjacent classic liver lobules (with apices that are the central veins) and is divided by the common distributing vessels (Figure 17.2).
- b. This concept of liver lobulation is defined in terms of **blood flow** from the distributing vessels in a single portal area. This concept was established to explain the histological appearance of pathological changes that occur in liver disease.
- c. The hepatic acinus of Rappaport can be divided into **three zones** on the basis of the proximity of the hepatocytes to the incoming blood.

C. Blood and bile flow (Figure 17.3)

1. **Blood flow into the liver** is derived from two sources and is directed from the portal triads at the periphery of each classic liver lobule toward the central vein.
 - a. The **hepatic artery** brings oxygen-rich blood from the abdominal aorta and supplies 20% to 30% of the liver's blood.
 - b. The **portal vein** brings nutrient-rich blood from the alimentary canal and spleen; it supplies 70% to 80% of the liver's blood.
2. **Blood flow out of the liver** occurs via the **hepatic vein**, formed by the union of numerous **sublobular veins**, which collect blood from the **central veins** (Figure 17.4).
3. **Bile flow** is directed toward the periphery of the classic liver lobule (in the **opposite** direction of blood flow). Bile is carried in a system of ducts that culminate in the left and right **hepatic ducts**, which leave the liver and carry bile to the gallbladder.
 - a. **Bile canaliculi**
 - (1) The bile canaliculi are expanded intercellular spaces between adjacent hepatocytes that form tiny canals for the initial flow of bile.

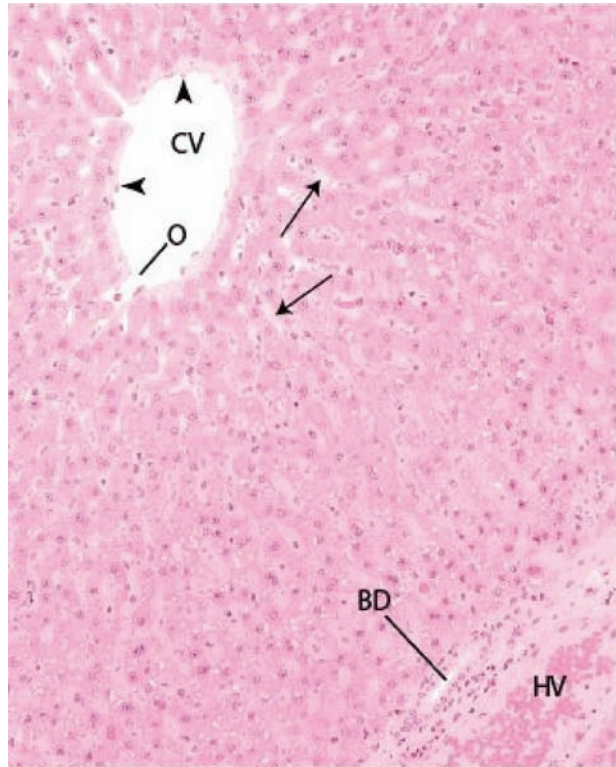

FIGURE 17.4. The central vein (CV) of the liver is lined by endothelial cells (*arrowheads*) that are continuous with those lining the liver sinusoid (*arrows*) where these sinusoids open (O) into the central vein. Observe the bile duct (BD) and a branch of the portal vein (HV) in a relatively large portal area ($\times 132$).

- (2) They receive the liver's **exocrine secretion** (bile) and carry it to the **canals of Hering** (bile ductules) at the very periphery of classic liver lobules.

b. Bile ducts

- (1) Bile ducts are located in the portal areas.
- (2) They receive bile from the canals of Hering.
- (3) They enlarge and fuse to form the hepatic ducts, which leave the liver at the porta hepatis.

D. Hepatocytes

1. Hepatocytes are large polyhedral cells (20–30 μm in diameter) that possess abundant RER and smooth endoplasmic reticulum (SER); numerous mitochondria, lysosomes, and peroxisomes; several Golgi complexes; and many lipid droplets and glycogen deposits.
2. They usually contain one round central nucleus; about 25% of the cells are binucleated. Occasionally, nuclei are polyploid.
3. **Hepatocyte surfaces**
 - a. **Hepatocyte surfaces facing the space of Disse** possess microvilli, which by increasing the surface area facilitate the transfer of materials (e.g., endocrine secretions) between the hepatocytes and the blood.
 - b. **Abutting surfaces of adjacent hepatocytes**
 - (1) frequently delineate bile canaliculi, small, tunnel-like expansions of the intercellular space. The **bile canaliculi** are sealed off from the remaining intercellular space by **occluding junctions** located on each side of each canaliculus.
 - (2) possess microvilli that extend into the bile canaliculus
 - (3) also have **gap junctions**

E. Hepatic functions

1. **Exocrine secretion** involves the production and release of 600 to 1200 mL of **bile** per day. Bile is a fluid composed of bilirubin glucuronide (bile pigment), bile acids (bile salts), cholesterol, lecithin, phospholipids, ions, IgA, and water. Hydrophobic bilirubin, a breakdown product of hemoglobin, is converted into water-soluble bilirubin glucuronide (a nontoxic compound) in the SER of the hepatocytes.
2. **Endocrine secretion** involves the production and release of several **plasma proteins** (e.g., prothrombin, fibrinogen, albumin, factor III, and lipoproteins) and urea. Hepatocytes can also manufacture and release nonessential amino acids.
3. **Metabolites** are **stored** in the form of **glycogen** (stored glucose) and **triglycerides** (stored lipid).
4. **Gluconeogenesis** is the conversion of amino acids and lipids into glucose, a complex process catalyzed by a series of enzymes.
5. **Detoxification** entails the inactivation of various substances, such as drugs, noxious chemicals, and toxins, by enzymes, such as the **microsomal mixed-function oxidase** system, that catalyze the oxidation, methylation, or conjugation of such substances. These reactions usually occur in the SER or in peroxisomes, as in the case of alcohol.
6. **IgA transfer** involves the uptake of IgA across the space of Disse and its release into bile canaliculi. IgA is transported through the hepatobiliary duct system to the intestine, where it serves an immunological protective function.

CLINICAL CONSIDERATIONS

1. **Hepatitis** is an inflammation of the liver, usually due to a viral infection but occasionally due to toxic materials.
 - a. **Viral hepatitis A (infectious hepatitis)** is caused by hepatitis A virus, which is frequently **transmitted by the fecal-oral route**. It has a **short incubation period** (2–6 weeks) and is usually not fatal but may cause jaundice.
 - b. **Viral hepatitis B (serum hepatitis)** is caused by hepatitis B virus, which is **transmitted by blood** and its derivatives.
 - (1) It has a **long incubation period** (6 weeks to 5 months).
 - (2) Its clinical symptoms are similar to those associated with viral hepatitis A, but with more serious consequences, including cirrhosis, jaundice, and death.
 - c. **Viral hepatitis C** is caused by hepatitis C virus and is responsible for most transfusion-related cases of hepatitis. It is also associated with **hepatocellular carcinoma**.
2. **Jaundice (icterus)**
 - a. Jaundice is characterized by **excess bilirubin** in the blood and deposition of **bile pigment** in the skin and sclera of the eyes, resulting in a yellowish appearance.
 - b. It may be hereditary or caused by pathological conditions, such as excessive destruction of red blood cells (**hemolytic jaundice**), liver dysfunction, and obstruction of the biliary passages (**obstructive jaundice**).

V. GALLBLADDER

- A. The gallbladder communicates with the common hepatic duct via the **cystic duct**, which originates at the neck of the gallbladder.
- B. It has a muscular wall whose contraction, stimulated by **cholecystokinin** (possibly in conjunction with acetylcholine), forces bile from its lumen into the duodenum. The wall has four layers:
 1. The **mucosa** is composed of a **simple columnar epithelium** and a richly vascularized lamina propria. When the gallbladder is empty, the mucosa displays highly convoluted folds (Figure 17.5).



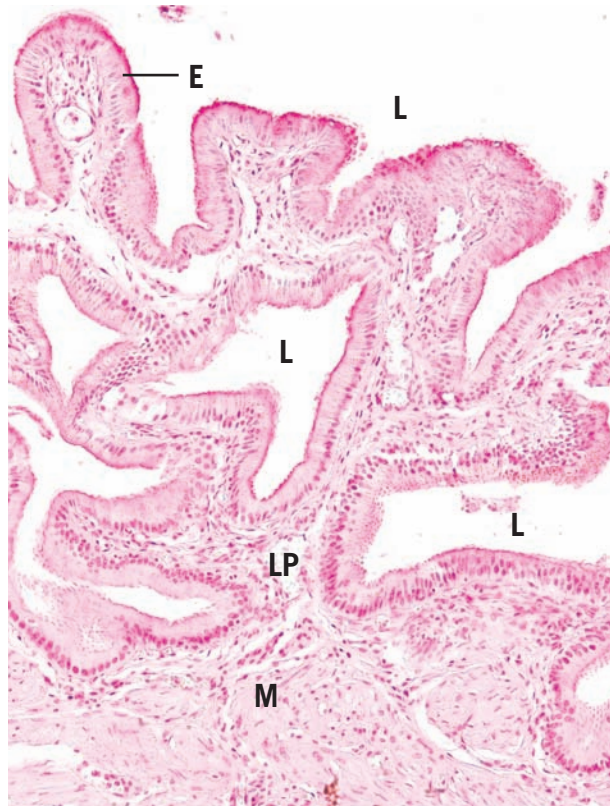

FIGURE 17.5. The mucosa of the empty gallbladder is highly folded making the lumen (L) appear to be enclosed by the folds. The columnar epithelium (E) lining the lumen overlies a richly vascularized lamina propria (LP) that is surrounded by the smooth muscle (M) coat of the gallbladder ($\times 132$).

2. The **muscle layer** is composed of a thin, oblique layer of **smooth muscle cells**.
3. The **connective tissue layer** consists of dense irregular collagenous connective tissue and houses nerves and blood vessels.
4. The **serosa** covers most of the gallbladder, but adventitia is present where the organ is attached to the liver.

C. Function. The gallbladder concentrates, stores, and releases bile.

CLINICAL CONSIDERATIONS

1. Gallstones (biliary calculi)

- a. Gallstones are concretions, usually of fused crystals of **cholesterol**, which form in the gallbladder or bile duct.
 - b. Accumulation of gallstones may lead to the blockage of the cystic duct, which prevents emptying of the gallbladder.
 - c. Gallstones may have to be surgically removed if less invasive methods fail to dissolve or pulverize them.
2. Inflammation of the gallbladder, whether **chronic** or **acute**, usually due to the presence of gallstones, obstructing the access to the cystic duct, is known as **cholecystitis**. Chronic cholecystitis is frequently the result of multiple bouts of acute cystitis. The acute form of the condition is quite painful and the pain is experienced in the upper right quadrant of the abdomen and may be so severe as to induce nausea and vomiting. Frequently, the condition is treated by surgical removal of the gallbladder.

Review Test

Directions: Each of the numbered items or incomplete statements in this section is followed by answers or completions of the statement. Select the ONE lettered answer that is BEST in each case.

1. An 18-year-old man feels faint. Symptoms include constant hunger, thirst, and excessive urination. The probable diagnosis is

- (A) viral hepatitis A.
- (B) type I diabetes mellitus.
- (C) type II diabetes mellitus.
- (D) cirrhosis.
- (E) mumps.

2. Which of the following statements concerning liver sinusoids is true?

- (A) They are continuous with bile canaliculi.
- (B) They are surrounded by a well-developed basal lamina.
- (C) They are lined by nonfenestrated endothelial cells.
- (D) They deliver blood to the central vein.
- (E) They deliver blood to the portal vein.

3. A woman has yellow sclera and yellowish pallor. Blood test results indicate a low red blood cell count. The probable diagnosis is

- (A) viral hepatitis A.
- (B) viral hepatitis B.
- (C) cirrhosis.
- (D) hemolytic jaundice.
- (E) type II diabetes mellitus.

4. Which of the following statements concerning the gallbladder is true?

- (A) It synthesizes bile.
- (B) It is lined by a simple columnar epithelium.
- (C) Bile leaves the gallbladder via the common bile duct.
- (D) It has no muscle cells in the walls.
- (E) It is affected by the hormone secretin.

5. A patient complains to her physician about sudden weight loss, loss of appetite, weakness, and back pain. Because the patient's sclera and skin have a yellowish pallor, the doctor suspects

- (A) type II diabetes.
- (B) gallstones.
- (C) pancreatic cancer.
- (D) viral hepatitis A.
- (E) viral hepatitis B.

6. Acinar cells of the exocrine pancreas secrete

- (A) glucagon.
- (B) lysozyme.
- (C) insulin.
- (D) plasma proteins.
- (E) proteases.

7. Pancreatic α -cells secrete

- (A) glucagon.
- (B) lysozyme.
- (C) insulin.
- (D) plasma proteins.
- (E) proteases.

8. Pancreatic β -cells secrete

- (A) glucagon.
- (B) lysozyme.
- (C) insulin.
- (D) plasma proteins.
- (E) proteases.

9. Submandibular acinar cells secrete

- (A) glucagon.
- (B) lysozyme.
- (C) insulin.
- (D) plasma proteins.
- (E) proteases.

10. Hepatocytes secrete

- (A) glucagon.
- (B) lysozyme.
- (C) insulin.
- (D) plasma proteins.
- (E) proteases.

Answers and Explanations

- 1. B.** The three classic signs of type I diabetes (juvenile onset) are polyphagia (excessive eating), polyuria (excessive urination), and polydipsia (excessive drinking). The condition occurs in young individuals, usually before 20 years of age (see Chapter 17 III B 3 Clinical Considerations).
- 2. D.** Liver sinusoids are lined by fenestrated endothelial cells, lack a basal lamina, and deliver blood directly to the central vein (see Chapter 17 IV B 1 b).
- 3. D.** Yellow skin and yellow sclera are indicative of jaundice. Because the patient had a low red blood cell count, the most probable diagnosis is hemolytic jaundice (see Chapter 17 IV E 6 Clinical Considerations).
- 4. B.** The gallbladder is lined by a simple columnar epithelium (see Chapter 17 V).
- 5. C.** Pancreatic cancer has all of the symptoms listed, namely sudden weight loss, a loss of appetite, weakness, back pain, and jaundice. Although jaundice is noted in hepatitis A and B and in the presence of obstructive jaundice caused by gallstones, sudden weight loss, loss of appetite, and weakness are not diagnostic of these diseases. Diabetes mellitus does not cause jaundice, loss of appetite, or weight loss (see Chapter 17 III B 3 Clinical Considerations).
- 6. E.** Several proteases are synthesized by pancreatic acinar cells and are delivered via the pancreatic duct to the duodenum (see Chapter 17 III A 3).
- 7. A.** Glucagon is produced by α -cells of the islets of Langerhans. They are the second most abundant secretory cells of the endocrine pancreas (see Chapter 17 III B 3).
- 8. C.** Insulin is produced by pancreatic β -cells, which are the most abundant cell type of the islets of Langerhans (see Chapter 17 III B 3).
- 9. B.** Lysozyme, an enzyme with antibacterial activity, is produced primarily by the submandibular salivary gland acinar cells (see Chapter 17 II B 1).
- 10. D.** Hepatocytes synthesize several plasma proteins, including fibrinogen, prothrombin, and albumin (see Chapter 17 IV E 2).

I. OVERVIEW—THE URINARY SYSTEM

- A. Structure.** The urinary system is composed of the paired **kidneys** and **ureters** and the **bladder** and **urethra**.
- B. Function.** The urinary system produces and excretes **urine**, thereby clearing the blood of waste products. The kidneys also regulate the electrolyte levels in the extracellular fluid and synthesize renin and erythropoietin.

II. KIDNEYS

A. General structure

1. Kidneys are paired bean-shaped organs enveloped by a thin **capsule** of connective tissue.
 2. Each kidney is divided into an outer **cortex** and an inner **medulla**.
 3. Each kidney contains about 2 million **nephrons**. A nephron and the collecting tubule into which it drains form a **uriniferous tubule**.
- B.** The **renal hilum** is a concavity on the medial border of the kidney. It houses arteries, veins, lymphatic vessels, nerves, and the renal pelvis.
- C.** The **renal pelvis** (Figure 18.1) is a funnel-shaped expansion of the upper end of the **ureter**. It is continuous with the **major renal calyces**, which in turn have several small branches, the **minor calyces**.
- D.** The **renal medulla** lies deep to the cortex but sends extensions (**medullary rays**) into the cortex.
1. **Renal (medullary) pyramids** are conical or pyramidal structures that compose the bulk of the renal medulla.
 - a. Each kidney contains 10 to 18 renal pyramids.
 - b. Each pyramid consists primarily of the thin limbs of **loops of Henle**, blood vessels, and **collecting tubules**.
 2. The **renal papilla** is located at the **apex** of each renal pyramid. It has a perforated tip (**area cribrosa**) that projects into the lumen of a minor calyx.
- E.** The **renal cortex** is the superficial layer of the kidney beneath the capsule. It consists primarily of **renal corpuscles** and **convoluted tubules**.
1. **Renal columns of Bertin** are extensions of cortical tissue between adjacent renal pyramids.
 2. **Medullary rays** are groups of **straight tubules** that extend from the base of each renal (medullary) pyramid into the **cortex**.

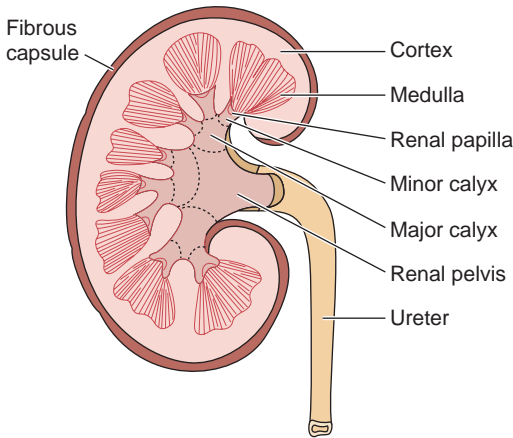

FIGURE 18.1. The internal structure of a bisected kidney.

- F.** The **renal lobe** consists of a renal pyramid and its closely associated cortical tissue.
- G.** The **renal lobule** consists of a central medullary ray and the closely associated cortical tissue on either side of it, extending as far as an **interlobular artery**. Its many **nephrons** drain into the collecting tubules of the medullary ray.
- H.** The **renal interstitium** is the connective tissue compartment of the kidney. It consists primarily of **fibroblasts** and **mononuclear cells** (probably macrophages). In the medulla, it consists of two additional cell types:
- 1. Pericytes** (see Chapter VI III B) are located along the blood vessels that supply the loops of Henle.
 - 2. Interstitial cells** have long **processes** that extend toward (and perhaps encircle) capillaries and tubules in the medulla. These cells manufacture **medullipin I**, a vasodepressor hormone that is converted to **medullipin II** in the liver. Medullipin II is a vasodilator that acts to reduce blood pressure.

III. URINIFEROUS TUBULES (Table 18.1)

- A. Nephrons.** Nephrons consist of a **renal corpuscle**, **proximal convoluted tubule**, **loop of Henle**, and **distal convoluted tubule**.
- 1. Classification.** Nephrons can be classified as **cortical** or **juxtamedullary**, depending upon the location of the renal corpuscle. Juxtamedullary nephrons possess longer loops of Henle than do cortical nephrons and are responsible for establishing the interstitial concentration gradient in the medulla.
 - 2. A renal corpuscle** (Figure 18.2) consists of the **glomerulus** and the **Bowman capsule** and is the structure in which the **filtration of blood** occurs.
 - a. The Bowman capsule**
 - (1)** The **parietal layer** is the simple squamous epithelium that lines the outer wall of the Bowman capsule.
 - (2)** The **visceral layer** (glomerular epithelium) is the modified simple squamous epithelium composed of **podocytes** that lines the inner wall of the Bowman capsule and envelops the glomerular capillaries.
 - (3)** The Bowman space (also known as capsular space or urinary space) is the narrow chalice-shaped cavity between the visceral and parietal layers into which the ultrafiltrate passes.
 - (4)** The **vascular pole** is the site on the Bowman capsule where the afferent glomerular arteriole enters and the efferent glomerular arteriole leaves the glomerulus.

table 18.1 Important Structural and Functional Characteristics of the Uriniferous Tubule

Region	Epithelium	Major Functions	Summary
Renal corpuscle	Simple squamous epithelium lining Bowman capsule: podocytes (visceral layer), outer (parietal layer)	Filters blood	Filtration barrier of fenestrated endothelial cells, fused basal laminae, filtration slits between podocyte secondary processes (pedicels)
Proximal convoluted tubule	Simple cuboidal epithelium with brush border; many compartmentalized mitochondria	Resorbs all glucose, amino acids, filtered proteins; at least 80% Na, Cl, H ₂ O	The activity of Na pumps in basolateral membranes, transporting Na ⁺ out of tubule, reduces volume of ultrafiltrate, maintains its isotonicity with blood
Loop of Henle, descending thick limb	Lined by simple cuboidal epithelium with brush border	Same as for proximal convoluted tubule	Same as for proximal convoluted tubule
Loop of Henle, descending thin limb	Simple squamous epithelium	Permeable to H ₂ O which exits ultrafiltrate and enters interstitium; Na, Cl enter ultrafiltrate	Ultrafiltrate becomes hypertonic with respect to blood; urea, from interstitium, also enters lumen of tubule
Loop of Henle, ascending thin limb	Simple squamous epithelium	Somewhat permeable to H ₂ O which enters ultrafiltrate from interstitium; Na, Cl exit ultrafiltrate	Ultrafiltrate remains hypertonic with respect to blood; urea, from interstitium, also enters lumen of tubule
Loop of Henle, ascending thick limb	Simple cuboidal epithelium; compartmentalized mitochondria	Impermeable to H ₂ O; Cl actively transported out of tubule into interstitium; Na follows	Ultrafiltrate becomes hypotonic with respect to blood; Cl pump in basolateral membranes is primarily responsible for establishing osmotic gradient in interstitium of outer medulla
JG apparatus macula densa	Simple cuboidal epithelium	Monitors level of Na (or decrease of fluid volume) in ultrafiltrate of distal tubule	Macula densa cells communicate with JG cells in afferent arteriole via gap junctions
JG cells in afferent arteriole	Modified smooth muscle cells containing renin granules	Cells synthesize renin, release it into bloodstream	Renin acts on plasma protein, to trigger events leading to formation of angiotensin II, release of aldosterone from adrenal
Distal convoluted tubule	Simple cuboidal cells; compartmentalized mitochondria	Cells respond to aldosterone by removing Na from ultrafiltrate	Ultrafiltrate more hypotonic in presence of aldosterone; K ⁺ , NH ₄ ⁺ , H ⁺ enter ultrafiltrate
Collecting tubules	Simple cuboidal epithelium; simple columnar epithelium	In absence of ADH, tubule impermeable to H ₂ O; hypotonic urine excreted	In presence of ADH, tubule permeable to H ₂ O, which is removed from filtrate, producing hypertonic urine

ADH, antidiuretic hormone; JG, juxtaglomerular.

(5) The **urinary pole** is the site on the Bowman capsule where the capsular space becomes continuous with the lumen of the proximal convoluted tubule.

b. Podocytes are highly modified epithelial cells that form the **visceral layer** of the Bowman capsule. They have complex shapes and possess several **primary processes** that give rise to many secondary processes called **pedicels**.

(1) **Pedicels**

(a) Pedicels embrace the glomerular capillaries and interdigitate with pedicels arising from other primary processes.

(b) Their surfaces facing the Bowman space are coated with **podocalyxin**, a protein that is thought to maintain their organization and shape.



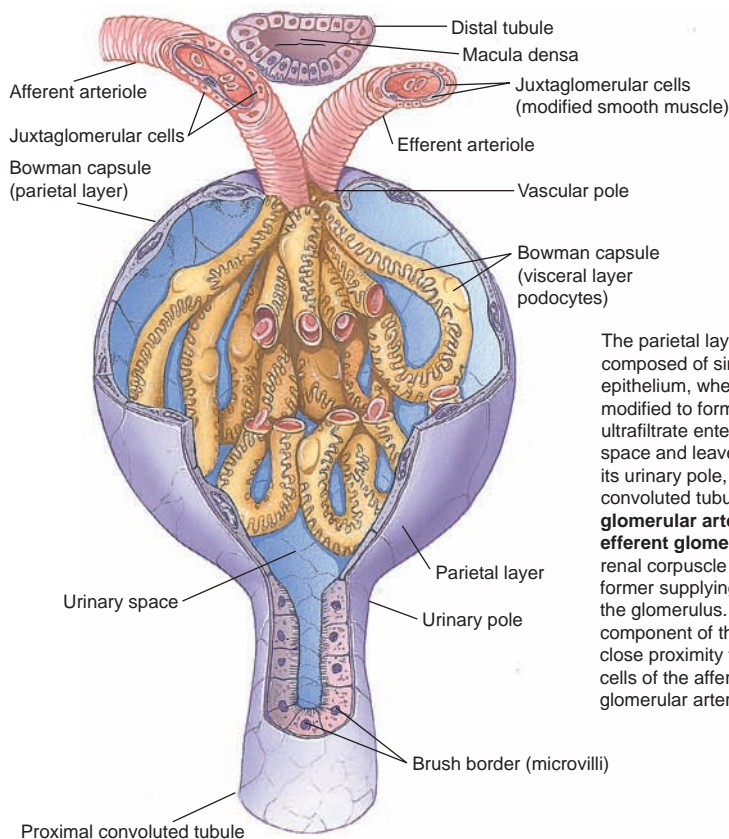

The parietal layer of **Bowman capsule** is composed of simple squamous epithelium, whereas its visceral layer is modified to form podocytes. The ultrafiltrate enters **Bowman (urinary)** space and leaves the renal corpuscle at its urinary pole, via the proximal convoluted tubule. The **afferent glomerular arteriole** enters and the **efferent glomerular arteriole** leaves the renal corpuscle at its **vascular pole**, the former supplying and the latter draining the glomerulus. The **macula densa** component of the distal tubule comes in close proximity to the juxtaglomerular cells of the afferent (and efferent) glomerular arterioles.



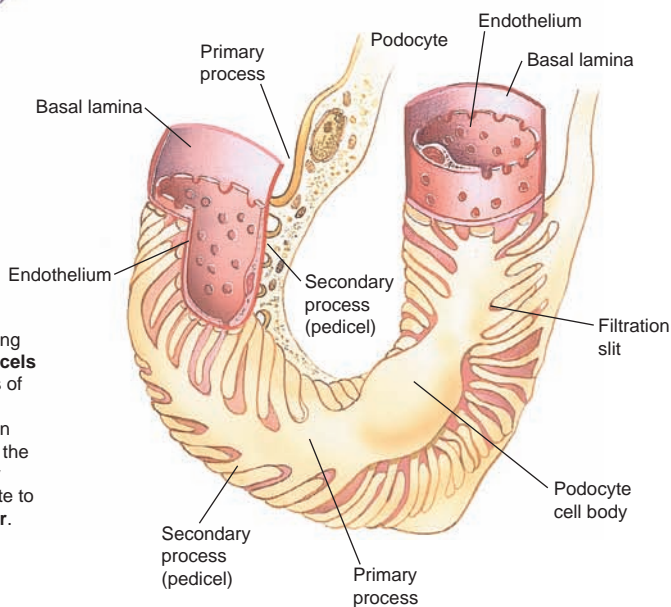

The fenestrated capillaries constituting the glomerulus are invested by **pedicels** arising from the **primary processes** of podocytes. Filtration slits between adjoining pedicles are bridged by thin diaphragms that, in association with the fused **basal laminae** of the capillary endothelium and podocyte, contribute to the formation of the **filtration barrier**.

FIGURE 18.2. A diagram illustrating components of the renal corpuscle. (From Gartner LP, Hiatt JL: *Color Atlas of Histology*, 5th ed. Baltimore, Lippincott William & Wilkins, 2009, p 337.)

- (2) Filtration slits are elongated spaces between adjacent pedicels. **Diaphragms**, composed of a layer of **filamentous material**, bridge each filtration slit.
- c. The **renal glomerulus** is the **tuft of capillaries** that extends into the Bowman capsule.
 - (1) Glomerular endothelial cells
 - (a) form the inner layer of the capillary walls.
 - (b) have a thin cytoplasm that is thicker around the nucleus, where most organelles are located.
 - (c) possess large **fenestrae** (60–90 nm in diameter) but **lack the thin diaphragms** that typically span the openings in other fenestrated capillaries.
 - (2) The **basal lamina** is **between** the podocytes and the glomerular endothelial cells and is manufactured by **both** cell populations. It is unusually **thick** (0.15–0.5 μm) and contains three distinct **zones**:
 - (a) The **lamina rara externa**, an electron-lucent zone adjacent to the podocyte epithelium
 - (b) The **lamina densa**, a thicker, electron-dense intermediate zone of amorphous material
 - (c) The **lamina rara interna**, an electron-lucent zone adjacent to the capillary endothelium
 - (3) The **mesangium** is the interstitial tissue between glomerular capillaries. It is composed of mesangial cells and an amorphous extracellular matrix elaborated by these cells.
 - (a) **Mesangial cells**
 - (i) **phagocytose** large protein molecules and debris, which may accumulate during filtration or in certain disease states.
 - (ii) can also **contract**, thereby decreasing the surface area available for filtration.
 - (iii) possess **receptors for angiotensin II** and **atrial natriuretic peptide**.
 - (b) The **mesangial matrix** helps support glomerular capillaries.
- d. **Renal filtration barrier** (Figure 18.3)

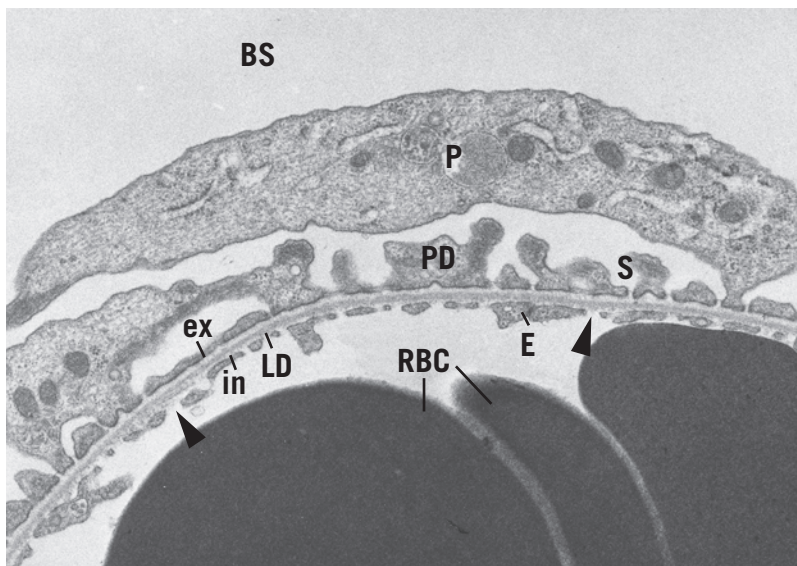

FIGURE 18.3. An electron micrograph of the renal filtration barrier. The primary process of a podocyte (P) in Bowman space (BS) gives off secondary processes, called pedicels (PD), which form a layer along the basal lamina enveloping the glomerular capillary. Between adjacent pedicels are the filtration slits (S) bridged by barely visible dense thin lines representing filtration slit membranes. The basal lamina consists of the lamina densa (LD), which is the major filtration barrier, and the laminae rara interna (in) and lamina rara externa (ex). Note the fenestrations (arrowheads) within the endothelial cells (E) lining the capillary, where red blood cells (RBC) are present ($\times 14,000$).

- (1) **Structure.** The renal filtration barrier is composed of the **fenestrated endothelium** of the glomerular capillaries, the **basal lamina** (laminae rarae and lamina densa), and the **filtration slits** with diaphragms between pedicels.
- (2) **Function.** The renal filtration barrier **permits passage** of water, ions, and small molecules from the bloodstream into the capsular space but **prevents passage** of large and/or most negatively charged proteins, thus forming an **ultrafiltrate of blood plasma** in the Bowman space.
 - (a) The **laminae rarae** contain **heparan sulfate**, a polyanionic glycosaminoglycan that assists in **restricting the passage of negatively charged proteins** into the Bowman space.
 - (b) The **lamina densa** contains **type IV collagen**, which acts as a **selective macromolecular filter** preventing passage of large protein molecules (molecular weight greater than 69,000 daltons) into the Bowman space.

CLINICAL CONSIDERATIONS

Glomerulonephritis

1. Glomerulonephritis is a type of nephritis characterized by **inflammation of the glomeruli**.
2. It is sometimes marked by proliferation of podocytes, endothelial cells, and mesangial cells in the glomerular tuft; infiltration of leukocytes is also common.
3. This disease often occurs **secondary to a streptococcal infection** elsewhere in the body, which is thought to result in deposition of immune complexes in the glomerular basal lamina. The immune complexes damage the glomerular basal lamina and markedly reduce its filtering ability.
4. It also may result from **immune or autoimmune disorders**.
5. It is associated with production of urine-containing blood (**hematuria**), protein (**proteinuria**), or both; in severe cases, decreased urine output (**oliguria**) is common.
6. It occurs in acute, subacute, and chronic forms. The chronic form, in which the destruction of glomeruli continues, leads eventually to renal failure and death.

Chronic renal failure

1. Chronic renal failure can result from a variety of diseases (e.g., diabetes mellitus, hypertension, atherosclerosis) in which blood flow to the kidneys is reduced, causing a decrease in glomerular filtration and tubular ischemia.
2. It is associated with pathological changes (hyalinization) in the glomeruli and atrophy of the tubules, which impair virtually all aspects of renal function.
3. It is marked by **acidosis** and **hyperkalemia** because the acid–base balance cannot be maintained, and by **uremia** because of the inability to eliminate metabolic wastes.
4. If untreated, chronic renal failure leads to neurological problems, coma, and death.

3. Proximal convoluted tubule (Figures 18.4 and 18.5)

- a. The proximal convoluted tubule is lined by a single layer of **irregularly shaped** (cuboidal to columnar) epithelial cells that have microvilli forming a prominent **brush border**. These cells exhibit the following structures:
 - (1) Apical canaliculi, vesicles, and vacuoles (endocytic complex), which function in **protein absorption**
 - (2) Prominent interdigitations along their lateral borders, which interlock adjacent cells with one another
 - (3) Numerous **mitochondria** compartmentalized in the basal region by extensive infoldings of the basal plasma membrane, which supply energy for the **active transport of Na⁺** out of the tubule
- b. **Function**
 - (1) The proximal convoluted tubule drains the Bowman space at the urinary pole of the renal corpuscle.
 - (2) It **resorbs** from the glomerular filtrate all of the glucose, amino acids, and small proteins and at least 80% of the sodium chloride and water.
 - (3) It **exchanges H⁺** in the interstitium for HCO₃[−] in the filtrate.

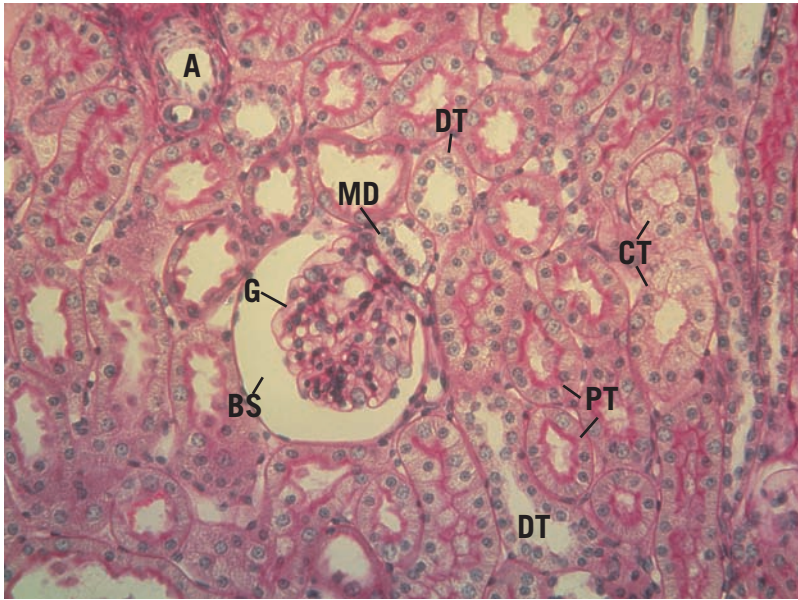

FIGURE 18.4. A light micrograph of components in the cortex of the kidney. A renal corpuscle showing Bowman space (BS) and a glomerulus (G); the macula densa (MD) of a juxta-glomerular apparatus; many proximal tubules (PT) with prominent brush borders, and a few distal tubules (DT) and collecting tubules (CT), as well as an artery (A) are illustrated ($\times 150$).

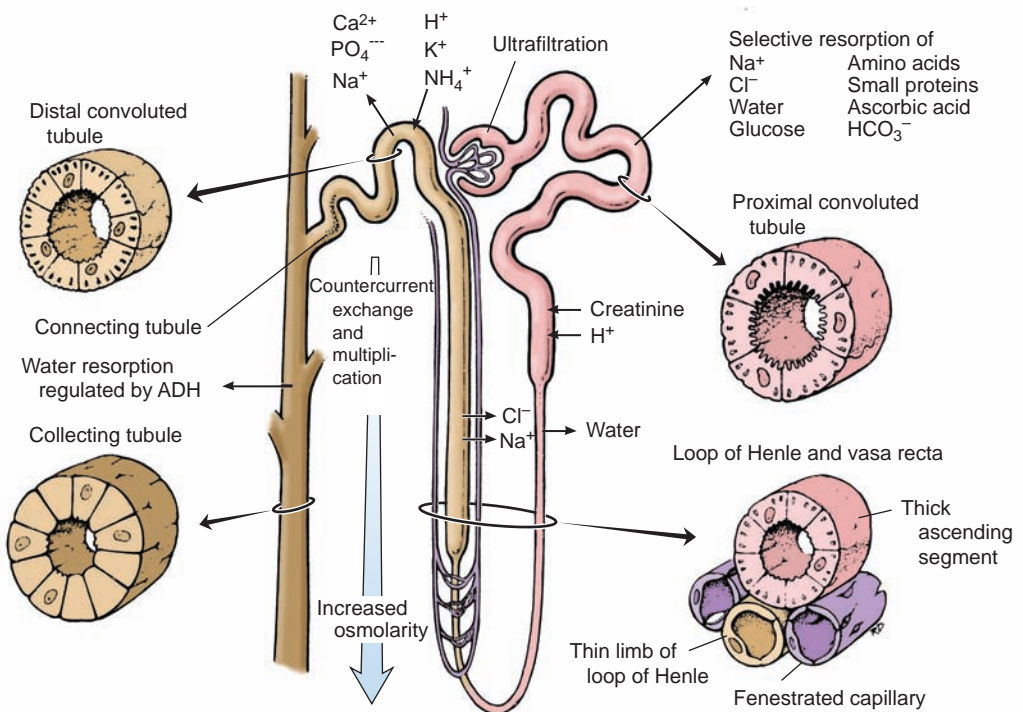

FIGURE 18.5. A uriniferous tubule showing its major structural and functional features and its vascular associations. ADH, antidiuretic hormone. (Adapted with permission from Williams PL, Warwick R, eds: *Gray's Anatomy*, 36th British ed. London, Churchill Livingstone, 1980, p 1393.)

- (4) It **secretes** organic acids (e.g., creatinine) and bases and certain foreign substances into the filtrate.
4. **Loop of Henle** (Figure 18.5)
- a. **Descending thick limb of the Henle loop**
- (1) The descending limb of the Henle loop is also known as the straight portion (**pars recta**) of the proximal tubule.
 - (2) It is lined by a simple **cuboidal** epithelium that has a prominent **brush border** and is similar to that lining the proximal convoluted tubule.
 - (3) Its function is to resorb, exchange, and secrete in a manner similar to that of the proximal convoluted tubule.
- b. **Thin limb of the Henle loop** (Figure 18.6)
- (1) The thin limb of the Henle loop is composed of a descending segment, a loop, and an ascending segment, all of which are lined by simple **squamous** epithelial cells possessing a few short microvilli. The nuclei of these cells bulge into the lumen.
 - (2) In juxtamedullary nephrons, the thin limb can be divided into **three** distinct portions on the basis of the shape of the epithelial cells, their organelle content, the depth of their tight junctions, and their permeability to water.
- c. **Ascending thick limb of the Henle loop**
- (1) The ascending thick limb of the Henle loop is also known as the straight portion (**pars recta**) of the distal tubule.
 - (2) It is lined by **cuboidal** epithelial cells that possess only a few microvilli, an apical nucleus, and mitochondria compartmentalized within basal plasma membrane infoldings.
 - (3) It establishes a gradient of osmolarity in the medulla (see section V).
 - (4) The ascending thick limb returns to the renal corpuscle of origin, where it is in close association with the afferent and efferent glomerular arterioles. In this region, the wall of the tubule is modified, forming the **macula densa**, which is part of the juxtaglomerular (JG) apparatus.
5. The **JG apparatus** is located at the **vascular pole** of the renal corpuscle.

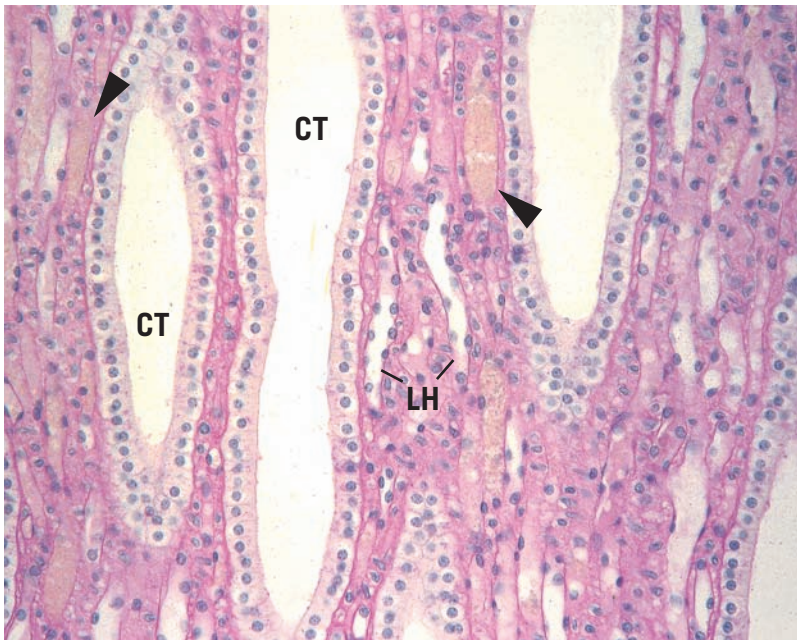

FIGURE 18.6. A light micrograph of components in the medulla of the kidney. Collecting tubules (CT) are lined by a simple columnar epithelium composed of cells displaying distinct lateral surfaces. The thin limbs of the loops of Henle (LH) are lined by a simple squamous epithelium whose cell nuclei bulge into the lumen, and capillaries (arrowheads) may be identified by the numerous red blood cells filling their lumens ($\times 150$).

a. Components**(1) JG cells**

- (a) are **modified smooth muscle cells** that exhibit some characteristics of protein-secreting cells.
- (b) are located primarily in the wall of the **afferent arteriole**, but a few may also be present in the efferent arteriole.
- (c) synthesize **renin** (a proteolytic enzyme) and store it in secretory granules.

(2) Macula densa cells (Figure 18.4)

- (a) are tall, narrow, closely packed epithelial cells of the **distal tubule**.
- (b) have elongated, closely packed nuclei that appear as a dense spot (macula densa) by light microscopy.
- (c) may **monitor the osmolarity and volume** of the fluid in the distal tubule and transmit this information to JG cells via the gap junctions between the two cell types.

(3) Extraglomerular mesangial cells

- (a) are also known as **polkissen** (pole cushion) or **lakis cells**.
- (b) lie between the afferent and efferent glomerular arterioles.

b. Function. The JG apparatus **maintains blood pressure** by the following mechanism:

- (1) A **decrease in extracellular fluid volume** (perhaps detected by the macula densa) stimulates JG cells to release renin into the bloodstream.
- (2) Renin acts on angiotensinogen in the plasma, converting it to **angiotensin I**. In capillaries of the lung and elsewhere, angiotensin I is converted by angiotensin-converting enzyme (ACE) to **angiotensin II**, a potent vasoconstrictor that stimulates release of **aldosterone** in the adrenal cortex.
- (3) Aldosterone stimulates the epithelial cells of the distal convoluted tubule to remove Na^+ and Cl^- . **Water follows the ions**, thereby **increasing the fluid volume** in the extracellular compartment, which leads to an increase in blood pressure.

6. Distal convoluted tubule (Figure 18.7)

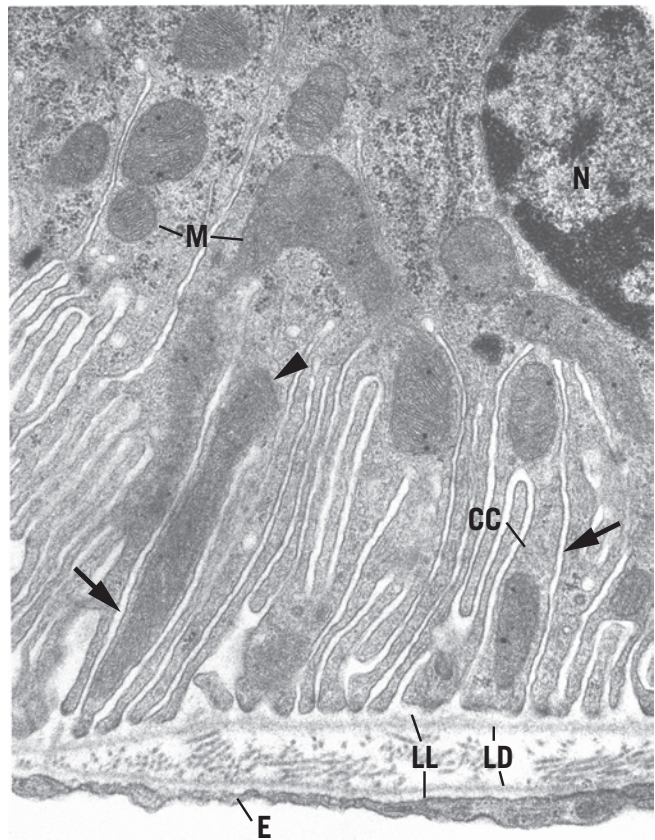

FIGURE 18.7. An electron micrograph of a cell in the distal convoluted tubule of the kidney. Elongated mitochondria (M) are located (arrowhead) within cytoplasmic compartments (CC) formed by deep infoldings of the basal plasma membrane where enzymes associated with ion transport are located. In between these extensive infoldings is extracellular space (arrows). These cells resorb Na^+ from the filtrate and actively transport it into the renal interstitium (aldosterone stimulates this process) and also transfer K^+ , NH_4^+ , and H^+ into the filtrate from the interstitium. Note the lamina densa (LD) and lamina lucida (LL) which form the basal lamina, the endothelial cell (E) lining a fenestrated capillary, and the apical nucleus (N) ($\times 6,000$).

- a. The distal convoluted tubule is continuous with the macula densa and is similar histologically to the ascending thick limb of the Henle loop.
 - b. It is much shorter, has a wider lumen than the proximal convoluted tubule, and **lacks a brush border**.
 - c. **Function.** The distal convoluted tubule **resorbs Na^+** from the filtrate and actively transports it into the renal interstitium; this process is stimulated by **aldosterone**. It also transfers K^+ , NH_4^+ , and H^+ into the filtrate from the interstitium.
7. The **connecting** tubule is a short segment between the distal convoluted tubule and the collecting tubule into which it drains. It is lined by the following two types of epithelial cells:
- a. **Principal cells** have many infoldings of the basal plasma membrane. These cells **remove Na^+** from the filtrate and **secrete K^+** into it.
 - b. **Intercalated cells** have many apical vesicles and mitochondria. These cells **remove K^+** from the filtrate and **secrete H^+** into it.

CLINICAL CONSIDERATIONS

Nephrotoxic acute tubular necrosis is the death of kidney tubule cells caused by their exposure to a toxic drug or molecule, rather than a lack of oxygen (**ischemic** acute tubular necrosis). When a person suffers a crush injury causing significant muscle trauma, myoglobin is released from the muscle and enters the bloodstream. The myoglobin is filtered through the glomeruli but it is toxic to cells of the kidney tubules causing nephrotoxic acute tubular necrosis. If the damage is not too severe, the kidney tubule cells may be able to replace themselves, but in severe cases, they cannot and the kidney may not completely recover.

B. Collecting tubules (Figure 18.5) have a different embryological origin from that of nephrons. They have segments in both the cortex and medulla and converge to form larger and larger tubules.

1. **Cortical collecting tubules** are located primarily within medullary rays, although a few are interspersed among the convoluted tubules in the cortex (**cortical labyrinth**). They are lined by a simple epithelium containing two types of **cuboidal** cells.
 - a. **Principal (light) cells** possess a round central nucleus and a single central **cilium**.
 - b. **Intercalated (dark) cells** are less numerous than principal cells and possess **microplcae** (folds) on their apical surface and numerous apical cytoplasmic **vesicles**.
2. **Medullary collecting tubules.** In the **outer** medulla, medullary collecting tubules are similar in structure to cortical collecting tubules and contain both **principal** and **intercalated cells** in their lining epithelium. In the inner medulla, the collecting tubules are lined only by **principal cells** (Figure 18.6).
3. **Papillary collecting tubules (ducts of Bellini)**
 - a. Papillary collecting tubules are large collecting tubules (200–300 μm in diameter) formed from converging smaller tubules.
 - b. They are lined by a simple epithelium composed of **columnar** cells that have a single central **cilium**.
 - c. They empty at the **area cribrosa**, a region at the apex of each renal pyramid that has 10 to 25 openings through which the urine exits into a minor calyx.

IV. RENAL BLOOD CIRCULATION

The renal blood circulation is extensive, with total blood flow through both kidneys of about 1200 mL per minute. At this rate, all of the circulating blood in the body passes through the kidneys every 4 to 5 minutes.

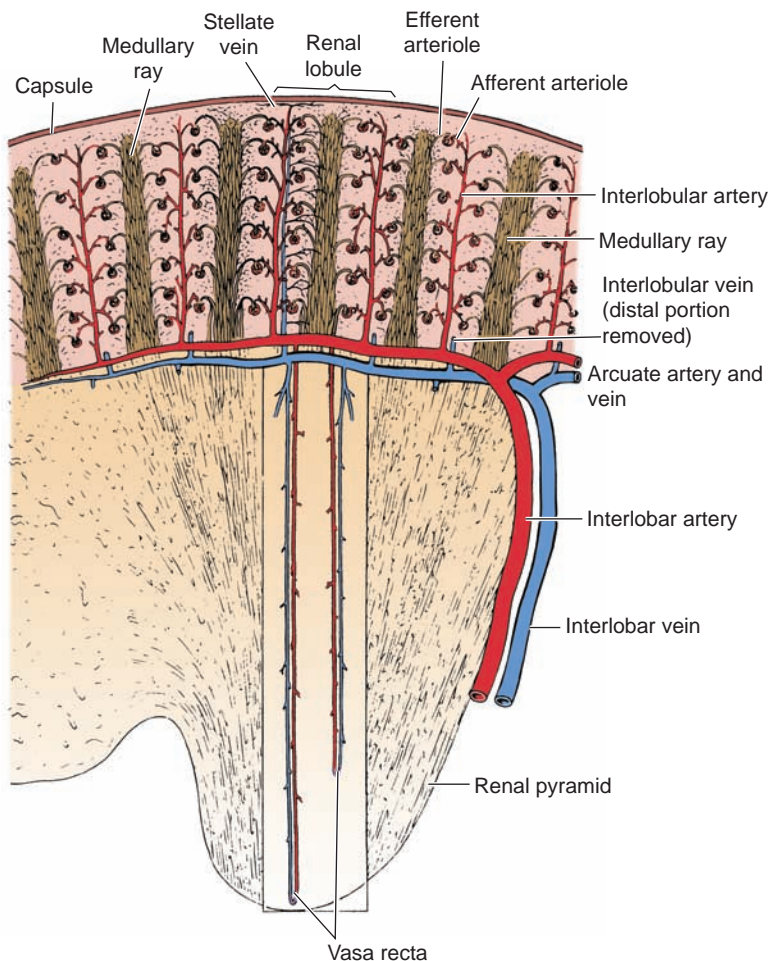

FIGURE 18.8. Blood circulation in the kidney. Arteries are shown in red and veins in blue. Adjacent interlobular arteries, which extend outward from the arcuate artery, define the boundaries of a renal lobule. (Reprinted with permission from Junqueira LC, Carneiro J, Kelley RO: *Basic Histology*, 9th ed. Stamford, CT, Appleton & Lange, 1998, p 375.)

A. Arterial supply to the kidney (Figure 18.8)

1. **Branches of the renal artery** enter each kidney at the hilum and give rise to interlobar arteries.
2. **Interlobar arteries** travel between the renal pyramids and divide into several **arcuate arteries**, which run along the corticomedullary junction parallel to the kidney's surface.
3. **Interlobular arteries**
 - a. Interlobular arteries are smaller vessels that arise from the arcuate arteries.
 - b. They enter the cortical tissue and travel outward **between adjacent medullary rays**. Adjacent interlobular arteries delimit a renal lobule.
 - c. They give rise to **afferent (glomerular) arterioles** and send branches to the interstitium just deep to the renal capsule.
4. **Afferent arterioles** are branches of the interlobular arteries that **supply the glomerular capillaries**.
5. **Efferent arterioles** arise from the glomerular capillaries and are associated with cortical and midcortical nephrons. They leave the glomerulus and give rise to an extensive **peritubular capillary network** that supplies the cortical labyrinth.
6. **Vasa recta**
 - a. The vasa recta arise from the efferent arterioles supplying **juxtamedullary nephrons**.

- b. These long, thin vessels (**arteriolae rectae**) follow a straight path into the medulla and renal papilla, where they form capillaries and then loop back and increase in diameter toward the corticomedullary boundary (**venulae rectae**).
- c. They are closely **associated with the Henle loops**, to which they supply nutrients and oxygen.
- d. These vessels play a critical role in countercurrent exchanges with the interstitium.

B. Venous drainage of the kidney (Figure 18.8)

1. **Stellate veins** are formed by convergence of **superficial cortical veins**, which drain the outermost layers of the cortex.
2. **Deep cortical veins** drain the deeper regions of the cortex.
3. **Interlobular veins**
 - a. Interlobular veins receive both stellate and deep cortical veins.
 - b. They join arcuate veins, which empty into interlobar veins. These then converge to form a branch of the renal vein, which exits the kidney at the hilum.

V. REGULATION OF URINE CONCENTRATION

A. Overview

1. The regulation of urine concentration results in the excretion of large amounts of dilute (**hypotonic**) urine when water intake is high (**diuresis**) and of concentrated (**hypertonic**) urine when body water needs to be conserved (**antidiuresis**).
2. This regulation depends on events that occur in the loops of Henle, vasa recta, and collecting tubules.
3. It is affected by the presence or absence of **antidiuretic hormone (ADH)**, which is secreted from the pars nervosa of the pituitary gland when water must be conserved.

B. The countercurrent multiplier system (Figure 18.9) refers to the establishment of an **increasing osmotic concentration gradient** in the renal interstitium that extends from the outer medulla

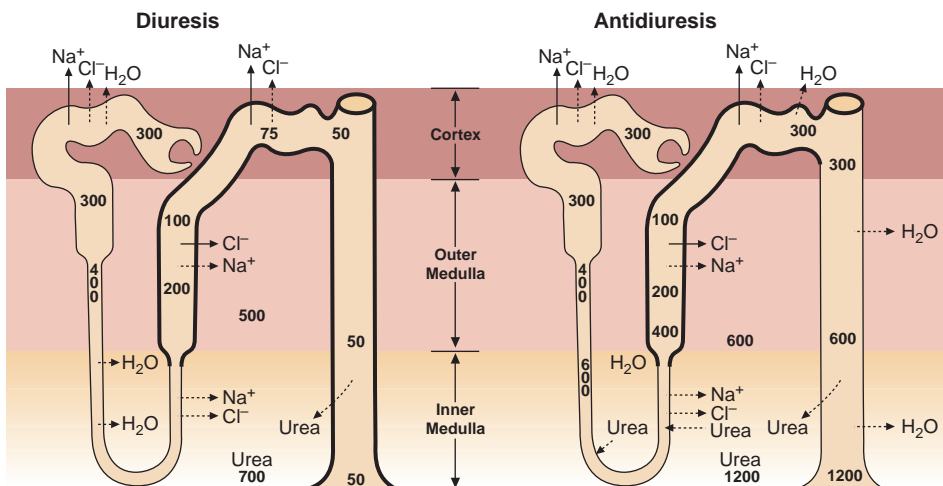

FIGURE 18.9. Summary of ion and water exchanges that occur in the uriniferous tubule in the absence (*left*) and presence (*right*) of antidiuretic hormone. The countercurrent multiplier system involving the loop of Henle produces an osmotic gradient in the medullary interstitium. Numbers refer to the local concentration in milliosmoles per liter. Segments of the tubule freely permeable to water are drawn with a thin line; impermeable segments are drawn with a thick line. In the distal convoluted tubule, some water follows sodium into the interstitium; sodium transport here is regulated by aldosterone. (Reprinted with permission from Weiss L: *Cell and Tissue Biology*, 6th ed. Baltimore, Urban & Schwarzenberg, 1988, p 840.)

to the renal papillae. It is produced by **ion and water exchanges** between the **filtrate in different parts of the loop of Henle** and the **renal interstitium**:

1. **In the descending limb of the loop of Henle,**
 - a. the **isotonic** filtrate coming from the proximal convoluted tubules loses water to the interstitium and gains Na^+ and Cl^- .
 - b. the filtrate becomes **hypertonic**.
2. **In the ascending thick limb of the loop of Henle,**
 - a. no water is lost from the filtrate because this part of the nephron is **impermeable to water** in the presence or absence of ADH.
 - b. Cl^- is **actively transported** from the filtrate into the interstitium, and Na^+ follows.
 - c. an **osmotic gradient** thus is established in the **interstitium** of the outer medulla.
 - d. the filtrate becomes **hypotonic**.
3. **In the distal convoluted tubule,** active resorption of Na^+ from the filtrate may occur in response to aldosterone, resulting in some water loss as well.

C. Role of collecting tubules

1. In the **absence of ADH**, the collecting tubules are **impermeable to water**. Thus, the hypotonic filtrate coming from the ascending limb of the loop of Henle is not changed, and **hypotonic** urine is excreted.
2. In the **presence of ADH**, the collecting tubules become **permeable to water**. Thus, the isotonic filtrate entering them from the distal convoluted tubule loses water, and **hypertonic** (concentrated) urine is produced.

CLINICAL CONSIDERATIONS

Diabetes insipidus

1. Diabetes insipidus results from destruction of the supraoptic and paraventricular nuclei in the hypothalamus, which synthesize ADH (vasopressin) (see Figure 13.1).
2. It is associated with a **decreased ability of the kidney to concentrate urine** in the collecting tubules because levels of ADH are reduced.
3. Signs and symptoms include dehydration, excessive thirst (**polydipsia**), and excretion of **high volumes of dilute urine**.

D. Countercurrent exchange system (Figure 18.10)

1. The countercurrent exchange system involves passive ion and water exchanges between the renal interstitium and the blood in the vasa recta, the small straight vessels associated with the loops of Henle.
2. This exchange acts to maintain the interstitial osmotic gradient created by changes taking place in the Henle loop.

E. Effect of urea (Figure 18.9) is to aid in the production and maintenance of the interstitial osmotic gradient, mostly in the inner medulla.

1. **Urea concentrations** in the filtrate progressively increase as water is lost from the medullary collecting tubules, causing the urea to diffuse out into the interstitium and contributing to the interstitial osmolarity.
2. A high-protein diet increases urea levels in the filtrate and its entrapment in the interstitium, thus enhancing the kidney's ability to concentrate the urine.

VI. EXCRETORY PASSAGES

A. Overview (Table 18.2)

1. The excretory passages include the minor and major **calyces** and the **renal pelvis**, located within each kidney, and the **ureters**, **urinary bladder**, and **urethra**, located outside the kidneys.

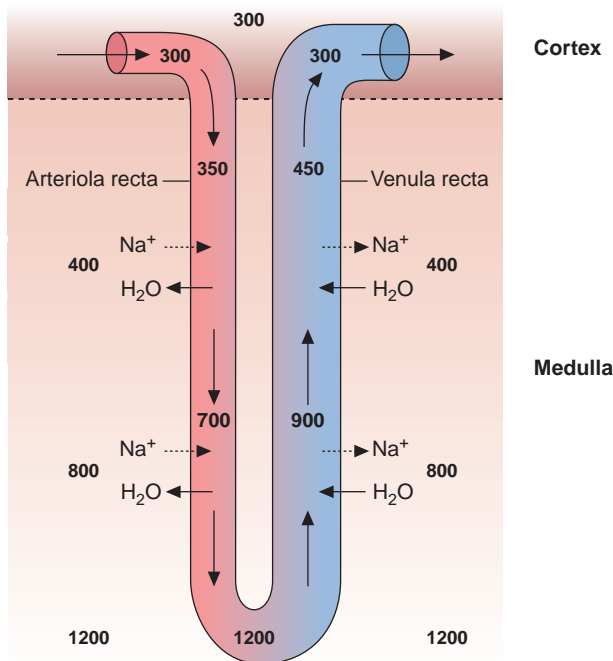

FIGURE 18.10. Countercurrent exchange mechanism. Summary of water and ion exchanges between the medullary interstitium and blood in the vasa recta. These countercurrent exchanges are *passive* and do not disturb the osmotic gradient in the interstitial tissue. Numbers refer to the local osmolarity per liter. (Adapted with permission from Junqueira LC, Carneiro J, Kelley RO: *Basic Histology*, 7th ed. Norwalk, CT, Appleton & Lange, 1992, p 390.)

2. These structures generally possess a three-layer wall composed of a **mucosa of transitional epithelium** (except in the urethra) lying on a lamina propria of connective tissue, a **muscularis (smooth muscle)**, and an **adventitia**.

B. Ureter

1. The ureter conveys urine from the renal pelvis of each kidney to the urinary bladder.
2. It has a **transitional epithelium** that is thicker and contains more cell layers than that of the renal calyces.
3. It possesses a **two-layer muscularis** (an inner longitudinal and outer circular layer of smooth muscle) in its upper two-thirds. The lowest third possesses an additional outer longitudinal layer of smooth muscle.
4. It contracts its muscle layers, producing **peristaltic waves** that propel the urine so that it enters the bladder in spurts.

C. Urinary bladder. (Figure 18.11) The **urinary bladder** possesses a **transitional epithelium** with a morphology that differs in the relaxed (empty) and distended states, a thin lamina propria of **fibroelastic** connective tissue, and a **three-layer muscularis**.

1. **Epithelium of the relaxed bladder** is five to six cell layers thick and has **rounded dome-shaped cells** that bulge into the lumen. These cells contain unique **plaques** (having a highly ordered substructure) in their thick luminal plasma membrane and flattened **elliptical vesicles** in their cytoplasm.
2. **Epithelium of the distended bladder**
 - a. The epithelium of the distended bladder is only three to four cell layers thick.
 - b. It has **squamous** superficial cells.
 - c. It is much thinner and has a larger luminal surface than the relaxed bladder; this results from insertion of the elliptical vesicles into the luminal plasma membrane of the surface cells.

table 18.2 Features of Excretory Passages

Region	Epithelium	Lamina Propria	Muscularis	Comments
Calyces, minor, major	Transitional epithelium	Reticular, elastic fibers	A few inner longitudinal and outer circular smooth muscle fibers	Urine from collecting tubules (ducts of Bellini) empty into minor calyces.
Renal pelvis	Transitional epithelium	Reticular, elastic fibers	Inner longitudinal, outer circular layer of smooth muscle	Expanded upper portion of ureter receives urine from the major calyces.
Ureters	Transitional epithelium lines stellate lumen	Collagen, elastic fibers	Inner longitudinal, outer circular layer of smooth muscle; lower third has additional outermost longitudinal layer	Peristaltic waves propel urine, so it enters bladder in spurts.
Urinary bladder	Transitional epithelium: 5 or 6 cell layers in empty bladder; 3 or 4 cell layers in distended bladder Trigone: triangular region; apices are openings of ureters and urethra	Fibroelastic connective tissue rich in blood vessels	Three poorly defined layers of smooth muscle; inner longitudinal, middle circular, outer longitudinal	Plasmalemma of dome-shaped cells in epithelium has unique plaques, elliptical vesicles underlying remarkable (empty vs. full) transition. Trigone, unlike most of bladder mucosa, always presents smooth surface.
Urethra female	Transitional epithelium near bladder; remainder stratified squamous	Fibroelastic vascular connective tissue; mucus-secreting glands of Littre	Inner longitudinal, outer circular layer of smooth muscle; skeletal muscle sphincter surrounds urethra at urogenital diaphragm	Female urethra is conduit for urine. External sphincter of skeletal muscle permits voluntary control of micturition.
Urethra male prostatic	Transitional epithelium near bladder; pseudostratified or stratified columnar	Fibromuscular stroma of prostate gland; a few glands of Littre	Inner longitudinal, outer circular layer of smooth muscle	Conduit for urine and semen. Receives secretions from prostate glands, paired ejaculatory ducts.
Urethra male membranous	Pseudostratified or stratified columnar	Fibroelastic stroma; a few glands of Littre	Striated muscle fibers of urogenital diaphragm form external sphincter	Conduit for urine and semen. External sphincter of skeletal muscle permits voluntary control of micturition.
Urethra male cavernous	Pseudostratified or stratified columnar; at fossa navicularis stratified squamous	Replaced by erectile tissue of corpus spongiosum; many glands of Littre	Replaced by sparse smooth muscle, many elastic fibers in septa lining vascular spaces in erectile tissue	Conduit for urine and semen. Receives secretions of bulbourethral glands present in urogenital diaphragm.

CLINICAL CONSIDERATIONS

Bladder cancer is two to three times more common in men than in women. More than 90% of bladder cancers originate in the transitional epithelium lining the organ. The most common sign of bladder cancer is blood in the urine (hematuria), which may not be visible to the naked eye. Frequent urination and/or pain during urination are sometimes present but often the disease is symptomless. **Cystoscopy** is used to examine the lining of the bladder, to take tissue samples in order to characterize the tumor, and to determine the extent to which it has penetrated into the bladder wall. Superficial bladder cancer (limited to the epithelial layer) has a 5-year survival rate of about 85%, but invasive bladder cancer has a less favorable prognosis.

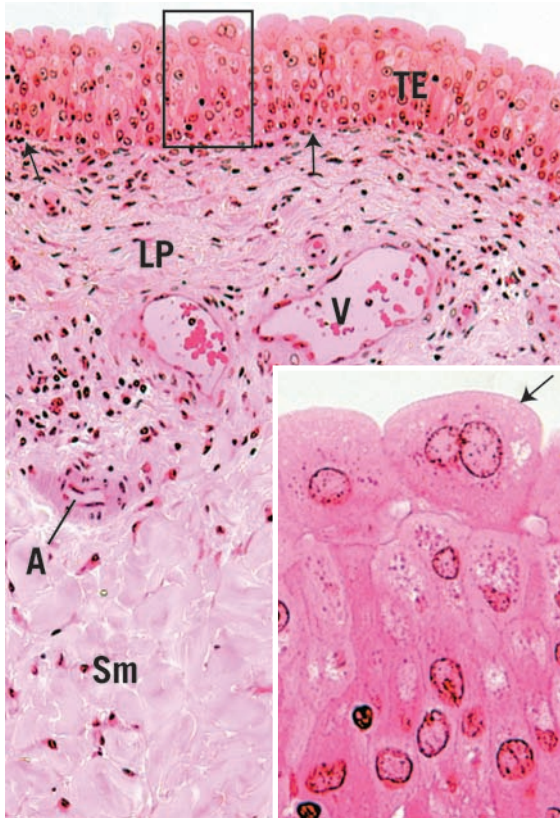

FIGURE 18.11. A light micrograph of the urinary bladder in a relaxed (empty) state. It is lined by transitional epithelium (TE) with dome-shaped surface cells and is separated from the underlying connective tissue by a basal lamina (arrows). A lamina propria (LP) of cellular, loose connective tissue may be distinguished from the submucosa (Sm) of dense connective tissue possessing many large collagen fibers. Note the venules (V) and an arteriole present in the lamina propria ($\times 132$). *Inset.* The boxed region of transitional epithelium is here shown at higher magnification to demonstrate the large, dome-shaped surface cells (arrow), one of which is binucleated ($\times 540$). The transitional epithelium undergoes marked changes. In contrast to the relaxed state of the bladder shown here, when the bladder is distended and full of urine, the dome-shaped surface cells become squamous due to the insertion of unusual “elliptical-shaped vesicles” into their plasma membrane, and the entire epithelium is often reduced to only three cell layers in thickness.

D. Urethra

1. Overview

- The urethra conveys urine from the bladder outside the body. In males, the urethra also carries semen during ejaculation.
- It has a **two-layer muscularis** consisting of an inner longitudinal and an outer circular layer of smooth muscle.
- It is surrounded at some point by an **external sphincter of skeletal muscle**, which permits its voluntary closure.

2. Male urethra

- The male urethra is about 20 cm long and is divided into **prostatic**, **membranous**, and **cavernous** portions.
- It is lined by **transitional epithelium** in the prostatic portion and by **pseudostratified or stratified columnar epithelium** in the other two portions. The **fossa navicularis**, located at the distal end of the cavernous urethra, is lined by **stratified squamous epithelium**.
- It contains mucus-secreting **glands of Littre** in the lamina propria.

3. Female urethra

- The female urethra is much shorter (4–5 cm long) than the male urethra.
- It is lined primarily by **stratified squamous epithelium**, although patches of pseudostratified columnar epithelium are present.
- It may contain **glands of Littre** in the lamina propria.

Review Test

Directions: Each of the numbered items or incomplete statements in this section is followed by answers or completions of the statement. Select the ONE lettered answer that is BEST in each case.

1. Which of the following statements concerning the structure of medullary rays is true?
 - (A) They contain arched collecting tubules.
 - (B) They contain proximal convoluted tubules.
 - (C) They do not extend into the renal cortex.
 - (D) They lie at the center of a renal lobule.
 - (E) They contain thin limbs of the loops of Henle.
2. Which one of the following structures is located in the renal cortex?
 - (A) Vasa recta
 - (B) Thin limbs of the loops of Henle
 - (C) Afferent arterioles
 - (D) Interlobar veins
 - (E) Area cribrosa
3. Which of the following structures is present in the male urethra but is not present in the female urethra?
 - (A) Stratified squamous epithelium
 - (B) Transitional epithelium
 - (C) Glands of Littre
 - (D) External sphincter of skeletal muscle
 - (E) Connective tissue layer underlying the epithelium
4. Which of the following statements concerning cortical collecting tubules is always true?
 - (A) They are lined by a simple epithelium containing two types of cells.
 - (B) They are also known as the ducts of Bellini.
 - (C) They empty on the area cribrosa.
 - (D) They are permeable to water.
 - (E) They are continuous with the ascending thick limb of the Henle loop.
5. A 35-year-old woman had surgery to remove a cerebral tumor. A month after the procedure, she reports being excessively thirsty and drinking several liters of water per day. She must also urinate so frequently that she avoids leaving the house. Laboratory tests indicate that her urine has very low specific gravity. What is the most likely diagnosis of this woman's condition?
 - (A) Acute renal failure
 - (B) Glomerulonephritis
 - (C) Chronic renal failure
 - (D) Diabetes insipidus
 - (E) Urinary incontinence
6. The countercurrent multiplier system in the kidney involves the exchange of water and ions between the renal interstitium and
 - (A) the blood in the vasa recta.
 - (B) the blood in the peritubular capillary network.
 - (C) the filtrate in the proximal convoluted tubule.
 - (D) the filtrate in the loop of Henle.
 - (E) the filtrate in the medullary collecting tubule.
7. As the glomerular filtrate passes through the uriniferous tubule, ions and water are exchanged (actively or passively) with the renal interstitium, resulting in the filtrate being isotonic, hypotonic, or hypertonic relative to blood plasma. During a condition of antidiuresis, which part of the uriniferous tubule would contain a hypertonic filtrate?
 - (A) Ascending thick limb of the loop of Henle
 - (B) Bowman (capsular) space
 - (C) Cortical collecting tubule
 - (D) Medullary collecting tubule
 - (E) Proximal convoluted tubule

8. As the glomerular filtrate passes through the uriniferous tubule, ions and water are exchanged (actively or passively) with the renal interstitium, resulting in the filtrate being isotonic, hypotonic, or hypertonic relative to blood plasma. During a condition of antidiuresis, which part of the uriniferous tubule would contain an isotonic filtrate?

- (A) Ascending thick limb of the loop of Henle
- (B) Bottom of descending thin limb of loop of Henle
- (C) Bowman (capsular) space
- (D) Medullary collecting tubule
- (E) Papillary collecting tubule

9. As the glomerular filtrate passes through the uriniferous tubule, ions and water are exchanged (actively or passively) with the renal interstitium, resulting in the filtrate being isotonic, hypotonic, or hypertonic relative to blood plasma. During a condition of antidiuresis, which one of the following

parts of the uriniferous tubule would contain a hypotonic filtrate?

- (A) Bowman (capsular) space
- (B) Cortical collecting tubule
- (C) Distal portion of the ascending thick limb of the loop of Henle
- (D) Medullary collecting tubule
- (E) Proximal convoluted tubule

10. As the glomerular filtrate passes through the uriniferous tubule, ions and water are exchanged (actively or passively) with the renal interstitium, resulting in the filtrate being isotonic, hypotonic, or hypertonic relative to blood plasma. During a condition of antidiuresis, which part of the uriniferous tubule would contain a hypertonic filtrate?

- (A) Bottom of descending thin limb of loop of Henle
- (B) Bowman (capsular) space
- (C) Distal portion of the ascending thick limb of the loop of Henle
- (D) Pars recta of the proximal tubule
- (E) Proximal convoluted tubule

Answers and Explanations

1. **D.** A medullary ray contains the straight portions of tubules projecting from the medulla into the cortex, giving the appearance of striations or rays. A renal lobule consists of a central medullary ray and its closely associated cortical tissue (see Chapter 18 II E).
2. **C.** Afferent arterioles, which arise from interlobular arteries and supply the glomerular capillaries, are located in the renal cortex (see Chapter 18 III A 5).
3. **B.** Only the male urethra contains transitional epithelium (in the prostatic portion). Stratified squamous epithelium lines most of the female urethra and the distal end of the cavernous urethra in males. Mucus-secreting glands of Littre are always present in the male urethra and may be present in the female urethra (see Chapter 18 VI D).
4. **A.** Cortical collecting tubules are lined by a simple epithelium containing principal (light) cells and intercalated (dark) cells. They are permeable to water only in the presence of ADH; in the absence of this hormone, they are impermeable to water. The large papillary collecting tubules, called ducts of Bellini, empty on the area cribrosa at the apex of each renal papilla (see Chapter 18 III B).
5. **D.** This woman has diabetes insipidus. Surgical removal of the cerebral tumor likely damaged her hypothalamus, which in turn greatly reduced or eliminated the production of ADH. Therefore, her kidney collecting tubules and distal tubules fail to resorb water, resulting in the production of vast quantities of dilute urine and causing excessive thirst (see Chapter 18 V C Clinical Considerations).
6. **D.** The countercurrent multiplier system in the loop of Henle involves ion and water exchanges between the filtrate and the interstitium. It establishes an osmotic gradient in the interstitium of the medulla, which is greatest at the papilla (see Chapter 18 V B).
7. **D.** The filtrate that enters the cortical collecting tubules is nearly isotonic. When antidiuretic hormone is present (antidiuresis), water is removed from the filtrate in the collecting tubules, making the filtrate hypertonic by the time it reaches the medullary collecting tubules (see Chapter 18 V C).
8. **C.** Filtration of blood in the renal corpuscle yields an isotonic ultrafiltrate that enters the Bowman (capsular) space (see Chapter 18 V B).
9. **C.** The ascending thick limb of the loop of Henle is impermeable to water even in the presence of ADH, but it actively transports Cl^- from the filtrate into the interstitium (Na^+ follows passively). As a result, the filtrate becomes hypotonic as it approaches the distal convoluted tubule (see Chapter 18 V B).
10. **A.** The filtrate remains isotonic from the Bowman space throughout the proximal tubule, including the pars recta (also called the thick descending limb of the loop of Henle). As it passes through the descending thin limb of the loop of Henle, the filtrate loses water to the interstitium and gains Na^+ and Cl^- , becoming hypertonic (see Chapter 18 V B).

Female Reproductive System

I. OVERVIEW—FEMALE REPRODUCTIVE SYSTEM

- A. The female reproductive system consists of the paired **ovaries** and **oviducts**; the **uterus**, **vagina**, and **external genitalia**; and the paired **mammary glands**.
- B. It undergoes marked changes at the onset of puberty, which is initiated by **menarche**.
- C. It exhibits monthly menstrual cycles and menses from puberty until the end of the reproductive years, which terminate at **menopause**.

II. OVARIES (Figures 19.1 and 19.2)

A. Overview

1. Ovaries are covered by a simple cuboidal epithelium called the **germinal epithelium**.
 2. Deep to the germinal epithelium, the ovaries possess a capsule, the **tunica albuginea**, that is composed of a dense, irregular collagenous connective tissue.
 3. Each ovary is subdivided into a **cortex** and a **medulla**, which are not sharply delineated.
- B. The **ovarian cortex** consists of **ovarian follicles** in various stages of development and a connective tissue **stroma** containing cells that respond in unique ways to hormonal stimuli.
1. **Ovarian follicles** (Figures 19.1 and 19.2; Table 19.1)
 - a. **Primordial follicles** are composed of a **primary oocyte** enveloped by a single layer of flat **follicular cells** (Figure 19.2).
 - (1) Primary oocytes
 - (a) display a prominent, acentric, vesicular-appearing nucleus (**germinal vesicle**) possessing a single nucleolus.
 - (b) have many Golgi complexes, mitochondria, profiles of rough endoplasmic reticulum (RER), and well-developed annulate lamellae.
 - (c) become **arrested in prophase of meiosis I** by paracrine factors produced by the follicular cells during fetal life and remain in this stage until ovulation (perhaps for years).
 - (2) Follicular cells
 - (a) are attached to one another by **desmosomes**.
 - (b) are separated from the surrounding stroma by a basal lamina.
 - b. **Growing follicles**
 - (1) Primary follicles are **not dependent on follicle-stimulating hormone (FSH)** for their development. They possess an amorphous layer (**zona pellucida**) surrounding and produced by the primary oocyte; a basal lamina is present at the interface of the follicular cells with the stroma.



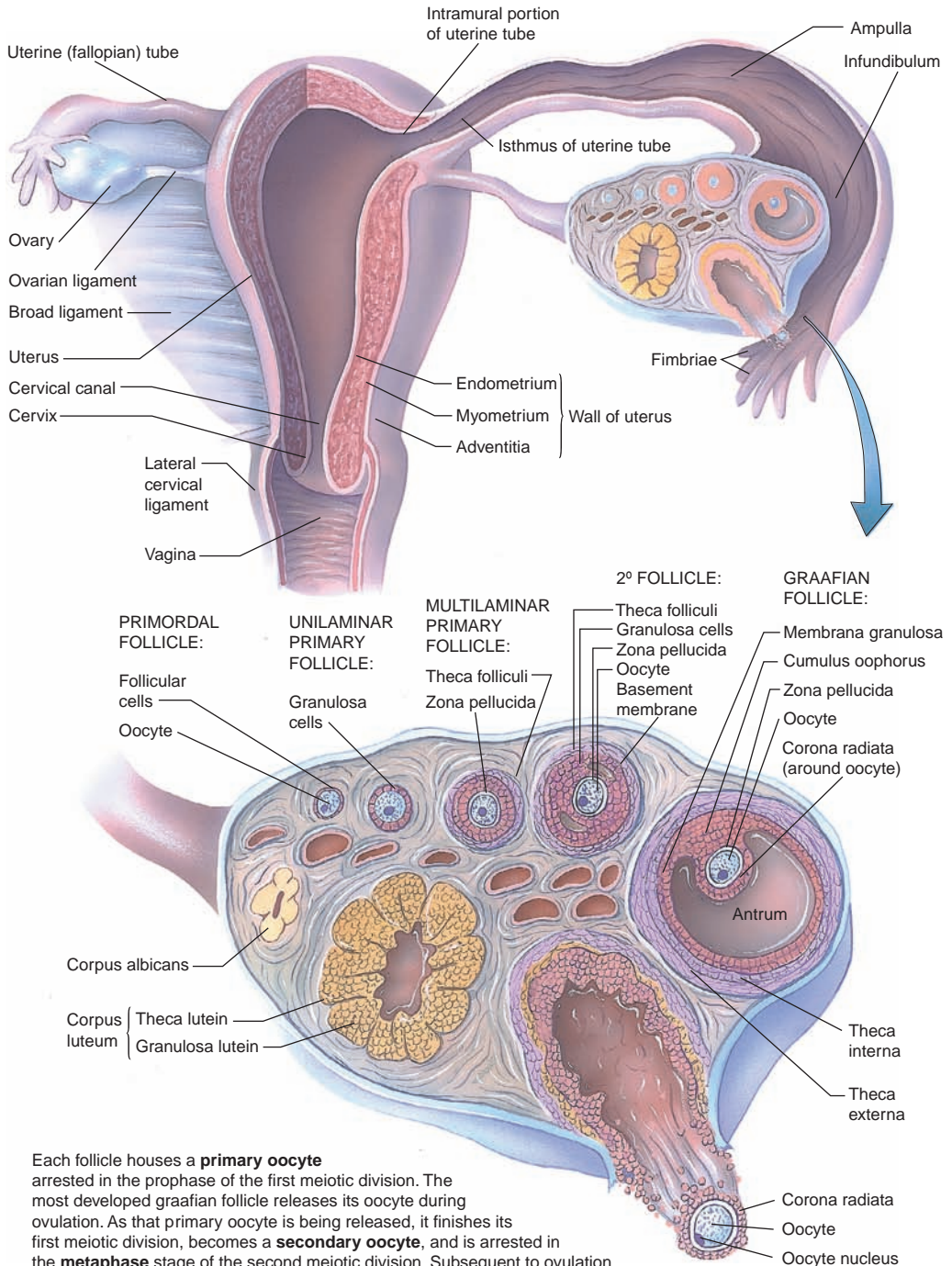

Each follicle houses a **primary oocyte** arrested in the prophase of the first meiotic division. The most developed graafian follicle releases its oocyte during ovulation. As that primary oocyte is being released, it finishes its first meiotic division, becomes a **secondary oocyte**, and is arrested in the **metaphase** stage of the second meiotic division. Subsequent to ovulation, the graafian follicle differentiates into the **corpus luteum**, which will eventually degenerate into the **corpus albicans**.

FIGURE 19.1. Structural features of the ovary. Follicles and corpus luteum are in different stages of development. Each follicle houses a **primary oocyte** arrested in the prophase of the first meiotic division. The most developed graafian follicle releases its oocyte during ovulation. As that primary oocyte is being released, it finishes its first meiotic division, becomes a **secondary oocyte**, and is arrested in the **metaphase** stage of the second meiotic division. Subsequent to ovulation, the graafian follicle differentiates into the **corpus luteum**, which will eventually degenerate into the **corpus albicans**. (Reprinted with permission from Gartner LP, Hiatt JL: *Color Atlas of Histology*, 3rd ed. Baltimore, Lippincott Williams & Wilkins, 2000, p 342.)

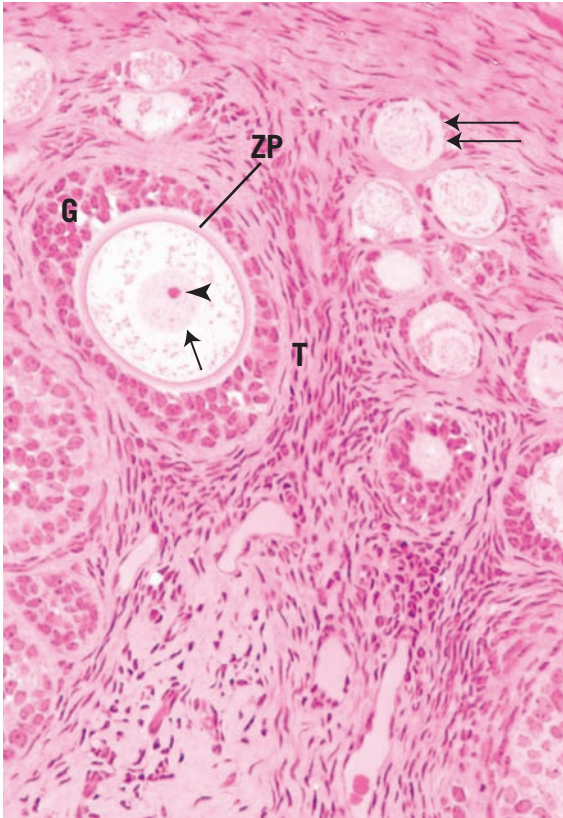

FIGURE 19.2. The cortex of this monkey ovary displays the presence of primordial follicles (*double arrows*) as well as several multilaminar primary follicles, one of whose constituent structures are labeled. Nucleus (*arrow*), nucleolus (*arrowhead*), zona pellucida (ZP), granulosa cells (G), and theca (T) ($\times 270$).

- (a) Unilaminar primary follicles
 - (i) develop from primordial follicles.
 - (ii) are composed of a single layer of **cuboidal** follicular cells surrounding the primary oocyte.
- (b) Multilaminar primary follicles (Figure 19.2)
 - (i) develop from unilaminar follicles by proliferation of follicular cells.
 - (ii) proliferate because of **activin**, a product of the primary oocyte.
 - (iii) consist of several layers of follicular cells; these follicular cells are now also known as **granulosa cells**.

t a b l e 19.1 Stages in the Development of Ovarian Follicles					
Stage	Zona Pellucida	Follicular Cell Layer (Granulosa)	Liquor Folliculi	Theca	Hormone Dependency
Primordial follicle	Not present	Single layer of flat cells	Not present	Not present	Dependent on local factors
Unilaminar primary follicle	Present	Single layer of cuboidal cells	Not present	Not present	Dependent on local factors
Multilaminar primary follicle	Present	Multiple layers of granulosa cells	Not present	Interna, externa present	Dependent on local factors
Secondary follicle	Present	Spaces among granulosa cells	Accumulates in spaces among granulosa cells	Interna, externa present	FSH dependent
Graafian follicle	Present	Forms membrana granulosa, cumulus oophorus	Fills the antrum	Interna, externa present	FSH dependent until becomes dominant follicle

FSH, follicle-stimulating hormone.

- (iv) are circumscribed by two layers of stromal cells: an inner cellular layer (**theca interna**) and an outer fibrous layer (**theca externa**). The theca interna is separated from the granulosa cells by a basal lamina. Cells of the theca interna manufacture **androstenedione** (male sex hormone) and express **luteinizing hormone (LH) receptors** on their cell membranes. Androstenedione penetrates the basal lamina, enters the granulosa cells where the enzyme **aromatase** converts the male hormone into **estradiol**, the female hormone.

(2) Secondary (antral) follicles

- (a) Secondary follicles are established when fluid (**liquor folliculi**, an exudate of plasma containing various hormones, such as activin, estradiol, follistatin, inhibin, and progesterone) begins to accumulate in the spaces between granulosa cells. The fluid-filled spaces will begin to coalesce, eventually to form a single large cavity called an antrum.
- (b) Secondary follicles are **dependent on FSH**.
- (c) Narrow **processes** extend from the granulosa cells into the zona pellucida.
- (d) Granulosa cells contact each other via gap junctions and also form gap junctions with the cell membrane of the primary oocyte.

c. Graafian (mature) follicle

- (1) The dominant graafian follicle is the one follicle among the secondary follicles that **will ovulate**. It is FSH independent and manufactures the hormone **inhibin** that shuts off FSH release by the basophils of the anterior pituitary, causing atresia of the other developing follicles (secondary and nondominant graafian follicles).
- (2) It measures approximately 2.5 cm in diameter and is evident as a large bulge on the surface of the ovary.
- (3) The primary oocyte is positioned off center on a small mound of granulosa cells (**cumulus oophorus**) that projects into the **liquor folliculi**-containing **antrum** of the follicle. Granulosa cells surround the zona pellucida. Those contacting the zona pellucida are known as the **corona radiata**. Other granulosa cells line the antrum, forming the **membrana granulosa**.
- (4) Theca interna cells manufacture **androgens**, which are transferred to granulosa cells, where they are converted into **estrogens**.
- (5) The **theca externa** is mostly collagenous. It contains a few smooth muscle cells and many blood vessels, which provide nourishment to the theca interna.
- (6) Ovulation
 - (a) An LH surge from the pituitary gland, along with the local factor, **meiosis-inducing substance**, triggers the **primary oocyte** to complete its first meiotic division just prior to ovulation, forming a **secondary oocyte** and the **first polar body**. The second meiotic division is triggered by the presence of local meiosis-inducing factors but is blocked at metaphase.
 - (b) Ovulation also occurs in response to the LH surge. The secondary oocyte and its **corona radiata** cells leave the ruptured follicle at the ovarian surface to enter the fimbriated end of the oviduct.

2. The **corpus hemorrhagicus** is formed from the remnants of the graafian follicle.

3. **Corpus luteum**

a. **Overview**

- (1) The corpus luteum is formed from the corpus hemorrhagicus.
- (2) It is composed of **granulosa lutein cells** (modified granulosa cells) and **theca lutein cells** (modified theca interna cells).
- (3) The formation of this richly vascularized **temporary endocrine gland** is dependent on LH.

b. **Granulosa lutein cells**

- (1) Granulosa lutein cells are large (30 μm in diameter), pale cells that possess an abundance of smooth endoplasmic reticulum (SER), RER, many mitochondria, a well-developed Golgi complex, and lipid droplets.

- (2) They are derived from cells of the membrana granulosa.
- (3) Function. Granulosa lutein cells manufacture most of the body's **progesterone** and convert androgens formed by the theca lutein cells into **estrogens**.

c. Theca lutein cells

- (1) These small (15 μm in diameter) cells are concentrated mainly along the periphery of the corpus luteum.
 - (2) They are derived from cells of the theca interna.
 - (3) Function. Theca lutein cells manufacture **progesterone** and **androgens** and small amounts of estrogen.
4. The **corpus albicans** is the remnant of the degenerated corpus luteum. Its formation is due to the hypoxic conditions present in the corpus luteum as fibroblasts manufacture an overabundance of collagen. The fibrotic event elicits the arrival of **T cells** that release **interferon- γ** , a chemoattractant for macrophages. These cells release **tumor necrosis factor α** , a cytokine that drives both granulosa lutein and theca lutein cells into apoptosis. As the cell death and fibrosis progresses, the corpus albicans contracts and becomes a small scar on the surface of the ovary.
5. **Atretic follicles**
- a. Atretic follicles are follicles (in various stages of maturation) that are undergoing degeneration.
 - b. They are commonly present in the ovary; after a dominant graafian follicle ovulates, the remaining graafian and secondary follicles degenerate.
 - c. They often show pyknotic changes in the nuclei of the granulosa cells and other degenerative changes.

- C.** The **ovarian medulla** contains large blood vessels, lymphatic vessels, and nerve fibers in a loose connective tissue stroma. They also possess a small number of **estrogen-secreting interstitial cells** and a few **androgen-secreting hilus cells**.

D. Hormonal regulation (Figure 19.3)

1. Control of follicle maturation and ovulation

- a. The primary oocyte of unilaminar primary follicles secretes **activin**, which facilitates proliferation of granulosa cells.
- b. **Luteinizing hormone–releasing hormone (LHRH)** (also known gonadotropin-releasing hormone or GnRH) from the hypothalamus causes the release of FSH and LH from the pars distalis of the pituitary gland.
- c. **FSH** stimulates the growth and development of secondary (but not earlier stage) ovarian follicles and the appearance of LH receptors on the granulosa cell plasmalemma. The regulation of FSH and LH is influenced by the following:
 - (1) Theca interna cells manufacture androgens, which are converted to estrogens by granulosa cells.
 - (2) Granulosa cells also secrete inhibin, follistatin, and activin, all of which (in addition to estrogen) regulate FSH secretion.
 - (3) By approximately day 14 of the menstrual cycle, estrogen blood levels are sufficiently high to facilitate a sudden, brief surge of LH.

d. Surge of LH

- (1) A surge of LH triggers the primary oocyte of the **dominant** graafian follicle to complete meiosis I and to enter meiosis II, where it is arrested at metaphase.
 - (2) The dominant graafian follicle is no longer FSH dependent, and it releases the hormone **inhibin** that shuts off FSH release by the anterior pituitary, causing **atresia** of all developing FSH-dependent follicles.
 - (3) The LH surge initiates ovulation of the secondary oocyte from the graafian follicle.
 - (4) The LH surge promotes formation of the corpus luteum.
- 2. Fate of the corpus luteum**
- a. Luteal hormones**
- (1) **Progesterone**, the major hormone secreted by the corpus luteum, inhibits the release of LH by suppressing the release of LHRH but promotes development of the uterine endometrium.

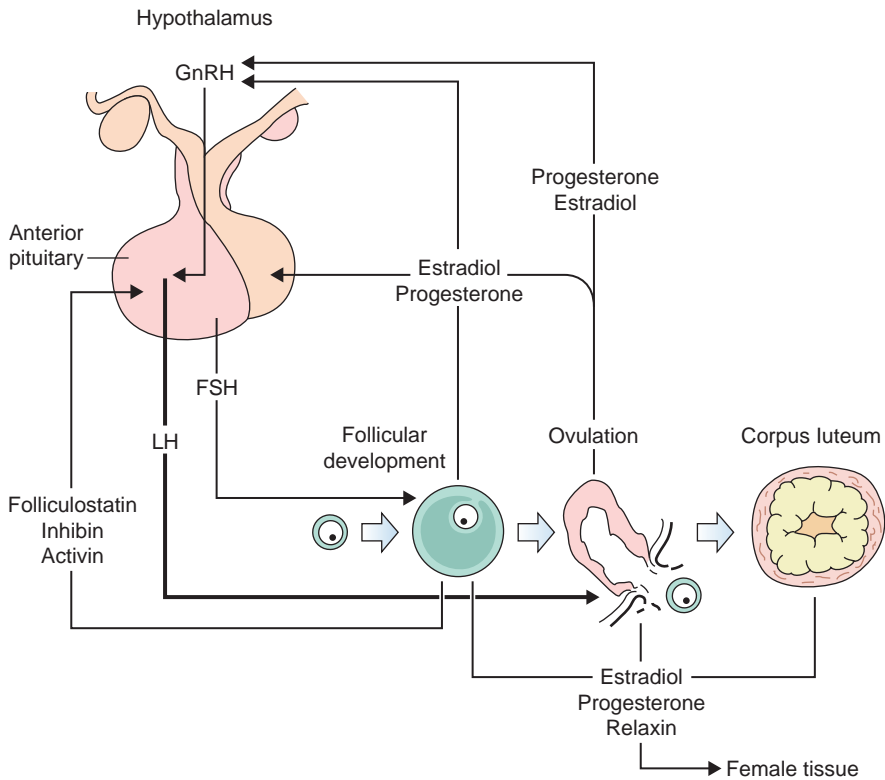

FIGURE 19.3. The hormonal relationship between the hypophysis and the reproductive system. The preferred term for gonadotropin-releasing hormone (GnRH) is LHRH, luteinizing hormone-releasing hormone. FSH, follicle-stimulating hormone; LH, luteinizing hormone. (Adapted with permission from Gartner LP, Hiatt JL: *Color Textbook of Histology*. Philadelphia, Saunders, 1997, p 389.)

- (2) **Estrogen** inhibits the release of FSH by suppressing the release of LHRH.
- (3) **Relaxin** facilitates parturition.
- b. In the event of pregnancy,**
 - (1) the syncytiotrophoblast of the developing placenta manufactures **human chorionic gonadotropin (hCG)** and **human chorionic somatomammotropin (hCS)**.
 - (2) **hCG** maintains the corpus luteum of pregnancy for about 3 months, at which time the placenta takes over the production of progesterone, estrogen, and relaxin.
- c. In the absence of pregnancy,**
 - (1) neither LH nor hCG is present, and the **corpus luteum begins to atrophy**.
 - (2) lack of estrogen and progesterone also triggers the release of FSH from the pituitary, thus reinitiating the menstrual cycle.
- 3.** In each menstrual cycle, up to 50 primordial follicles begin to mature; fewer than five reach the graafian follicle stage; and usually only the **dominant follicle** undergoes ovulation. As mentioned above, the dominant follicle is FSH independent; it produces a surge of **inhibin** that suppresses FSH production and leads to atrophy of the other maturing follicles.

III. OVIDUCTS (FALLOPIAN TUBES)

Each of the two **oviducts** is subdivided into four regions: the **infundibulum**, which has a **fimbriated end**; the **ampulla**, which is the most common site of fertilization; the **isthmus**; and the **intramural portion**, which traverses the wall of the uterus. The wall of each oviduct consists of a **mucosa**, **muscularis**, and **serosa**.

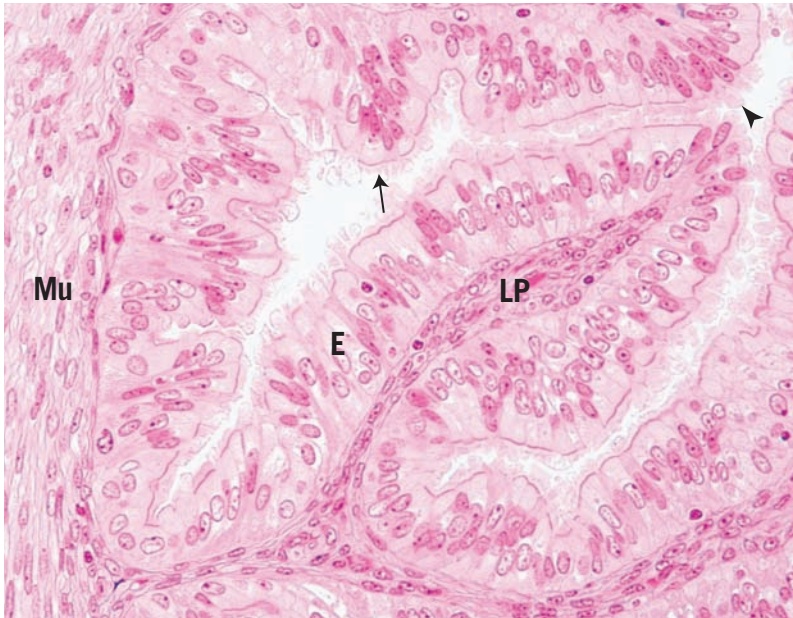

FIGURE 19.4. The mucosa of the ovary is highly convoluted, forming fingerlike processes, whose epithelial lining (E) is composed of two cell types, ciliated columnar cells (*arrow*) and peg cells (*arrowhead*). The richly vascularized lamina propria (LP) and the surrounding smooth muscle (Mu) coat are clearly evident ($\times 270$).

A. The **mucosa** has extensive **longitudinal folds** in the infundibulum. The degree of folding progressively decreases in the remaining three regions of the oviduct (Figure 19.4).

1. The **epithelium** is **simple columnar** and consists of peg cells and ciliated cells.

a. Peg cells

(1) **Peg cells** (Figure 19.4) secrete a **nutrient-rich medium** that nourishes the spermatozoa (and preimplantation embryo), as well as cytokines that aid in the **capacitation** of spermatozoa.

(2) Their cytoplasm contains abundant RER, a well-developed Golgi complex, and many apical electron-dense secretory granules.

b. Ciliated cells

(1) **Ciliated cells** (Figure 19.4) possess many cilia, which beat mostly toward the lumen of the uterus.

(2) **Function.** Ciliated cells aid in the transport of the developing embryo to the uterus.

2. The **lamina propria** (Figure 19.4) consists of loose connective tissue containing reticular fibers, fibroblasts, mast cells, and lymphoid cells.

B. Muscularis

1. The muscularis (Figure 19.4) is composed of an ill-defined inner circular and an outer longitudinal layer of smooth muscle.

2. **Function.** By contracting rhythmically, the muscularis probably assists in moving the embryo toward the uterus.

C. The **serosa**, which is composed of a simple squamous epithelium overlying a thin connective tissue layer, covers the outer surface of the oviduct.

IV. UTERUS

The uterus has three regions, the **fundus**, **body (corpus)**, and **cervix**.

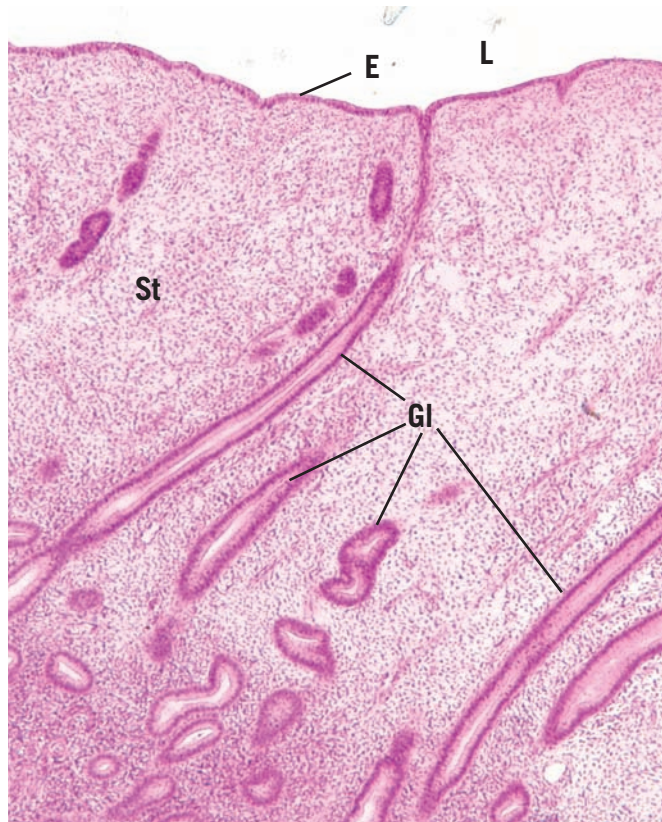

FIGURE 19.5. The uterine mucosa is in the process of being rebuilt during the follicular phase. The connective tissue stroma (St) is well developed, and uterine glands (GI) are being formed and are beginning to become coiled. A simple columnar epithelium (E) lines the lumen (L) of the uterus ($\times 53$).

A. The **uterine wall** consists of the **endometrium**, **myometrium**, and **adventitia** (or serosa).

1. Endometrium

a. Overview

- (1) The endometrium (Figure 19.5), composed of an epithelial lining and a gland-rich connective tissue stroma, undergoes hormone-modulated cyclic alterations during the **menstrual cycle**.
- (2) It is lined by a **simple columnar** epithelium containing **secretory** and **ciliated cells**.
- (3) Its stroma resembles mesenchymal connective tissue, with **stellate cells** and an abundance of **reticular fibers**. Macrophages and leukocytes are also present. The stroma houses the **simple tubular glands** of the endometrium.

b. Layers of the endometrium

- (1) The **functional layer (functionalis)** is the thick superficial layer of the endometrium that is sloughed and reestablished monthly as a result of hormonal changes during the menstrual cycle.
- (2) The **basal layer (basalis)** is the deeper layer of the endometrium that is preserved during menstruation. It has endometrial **glands**, which have basal cells that provide a source for **reepithelialization** of the endometrium after the functional layer is shed.

c. The **endometrial vascular supply** consists of two types of arteries derived from vessels in the stratum vasculare of the myometrium.

- (1) **Coiled arteries** extend into the functional layer and undergo pronounced changes during various stages of the menstrual cycle.
- (2) **Straight arteries** do not undergo cyclic changes and terminate in the basal layer.

CLINICAL CONSIDERATIONS

Endometriosis is a condition in which the pelvic peritoneal cavity contains uterine endometrial tissue. It is associated with hormone-induced changes in the ectopic endometrium during the menstrual cycle. As the endometrium is shed, bleeding occurs in the peritoneal cavity, causing severe pain and the formation of cysts and adhesions. It may lead to **sterility** because the ovaries and oviducts become deformed and embedded in scar tissue.

2. Myometrium

- a. The myometrium is the thick smooth muscle tunic of the uterus.
- b. It is composed of inner and outer longitudinal layers and a thick middle circular layer. The circular layer is richly **vascularized** and is often referred to as the **stratum vasculare**.
- c. The myometrium thickens during pregnancy because of the hypertrophy and hyperplasia of individual smooth muscle cells.
- d. Near the end of pregnancy, the myometrium develops many gap junctions between its smooth muscle cells. These junctions coordinate contraction of the muscle cells during parturition.
- e. At parturition, the myometrium undergoes powerful contractions triggered by the hormone **oxytocin** and by **prostaglandins** (both of which are increased at term).
- f. After parturition, the myometrium shrinks because many of the smooth muscle cells become deprived of estrogen and, therefore, undergo **apoptosis**.

3. External covering

- a. **Serosa** is present over surfaces of the uterus bulging into the peritoneal cavity.
- b. **Adventitia** is present along the retroperitoneal surfaces of the uterus.

B. The menstrual cycle begins on the day menstrual bleeding appears.

1. **Menstrual phase (days 1–4)** is characterized by a **hemorrhagic discharge (menses)** of the functional layer of the endometrium.
 - a. It is triggered by **spasms of contraction** and **relaxation** of the coiled arteries (caused by low levels of progesterone and estrogen). Long-term (2–3 days) **vasoconstriction** of these arteries causes ischemia and eventual necrosis.
 - b. Vasoconstriction is followed by sudden, intermittent **vasodilation** of the coiled arteries, which ruptures their walls, flooding the stroma with blood, detaching the functional layer, and dislodging the necrotic tissue.
 - c. Because the basal layer is supplied by short straight vessels that do not undergo prolonged vasoconstriction, it is not sloughed and does not become necrotic.
2. The **proliferative (follicular) phase** (Figure 19.5), **days 4 to 14**, follows the menstrual phase and involves **renewal of the entire functional layer**, including the repair of glands, connective tissue, and vascular elements (specifically, the coiled arteries).
 - a. The epithelium that lines the luminal surface of the uterus is renewed by mitotic activity of cells remaining in uterine glands of the basal layer of the endometrium.
 - b. Glands are straight and lined by a simple columnar epithelium.
 - c. Stromal cells divide, accumulate glycogen, and enlarge.
 - d. Coiled arteries extend approximately two-thirds of the way into the endometrium.
3. The **secretory (luteal) phase (days 15–28)** begins shortly after ovulation and is characterized by a **thickening of the endometrium**, resulting from edema and secretion by the endometrial glands.
 - a. Glands become coiled; their lumina become filled with a secretion of glycoprotein material; and their cells accumulate large amounts of glycogen, in the basal aspect of their cytoplasm.
 - b. Coiled arteries become not only more highly coiled but also longer, extending into the superficial aspects of the functional layer.

V. CERVIX

- A. The cervix does not participate in menstruation, but its **secretions change** during various stages of the menstrual cycle.
- B. The cervical wall is composed mainly of dense collagenous connective tissue interspersed with numerous elastic fibers and a few smooth muscle cells.
- C. The cervix has a **simple columnar (mucus-secreting) epithelium** except for the inferior portion (continuous with the lining of the vagina), which is covered by a **stratified squamous nonkeratinized epithelium**.
- D. Branched **cervical glands** secrete a serous fluid near the time of ovulation that facilitates the entry of spermatozoa into the uterine lumen. During pregnancy, cervical glands produce a thick, viscous secretion that hinders the entry of spermatozoa (and microorganisms) into the uterus.
- E. Prior to parturition, the cervix dilates and softens as a result of the lysis of the collagen fiber bundles in response to the hormone **relaxin**.

CLINICAL CONSIDERATIONS

1. In a **Papanicolaou (Pap) smear**, epithelial cells are scraped from the lining of the cervix (or vagina) and are examined to detect cervical cancer. A Pap smear shows **variation in cell populations** with stages of the menstrual cycle.
2. **Carcinoma of the cervix** originates from stratified squamous nonkeratinized epithelial cells. It may be contained within the epithelium and not invade the underlying stroma (**carcinoma in situ**), or it may penetrate the basal lamina and metastasize to other parts of the body (**invasive carcinoma**). It occurs at a relatively high frequency but may be cured by surgery if discovered early (by Pap smear), before it becomes invasive.

VI. FERTILIZATION AND IMPLANTATION

A. Fertilization

1. Fertilization usually takes place within the ampulla **of the oviduct**.
2. It occurs when a spermatozoon penetrates the corona radiata and the zona pellucida and pierces the plasma membrane of a **secondary oocyte**.
3. It triggers the resumption and completion of the second meiotic division with the formation of two new cells, the **ovum** and the second polar body.
4. It is completed when the male haploid (n) pronucleus (derived from the spermatozoon) and the female haploid (n) pronucleus (derived from the ovum) fuse, forming a diploid (2n) cell known as a **zygote**.

CLINICAL CONSIDERATIONS

The default **gender** of the embryo is female and in order for a male embryo to be developed, the presence of the **SRY gene (sex-determining region of the Y chromosome)** and **SOX9**, both carried on the Y chromosome, are required. The SRY gene codes for the **testis-determining factor**, which is responsible for the formation of the testes putatively because it inhibits the female determining genes, **DAX1** and **WNT4**, located on the X chromosomes. It is interesting to note that even as minor a mutation as a base-pair alteration in the SRY gene results in the development of a female rather than a male and, with an overabundance of DAX1 genes, a genotypical male (XY) is phenotypically a female. Moreover, recent studies have demonstrated that numerous other genes located on a number of chromosomes may play anywhere from significant to secondary roles in gender expression.

B. Implantation

1. The **zygote** undergoes mitotic cell division (known as **cleavage** during the early stages of embryogenesis) and is transformed into a multicellular structure called a **morula**, which requires about 3 days to travel through the oviduct and enter the uterus.
2. The **conceptus** (the preimplantation embryo and its surrounding membranes) acquires a fluid-filled cavity and becomes a blastocyst.
3. The **blastocyst** implants in the endometrium of the uterus and is surrounded by an inner cellular layer, the **cytotrophoblast**, and an outer multinucleated layer, the **syncytiotrophoblast**.
4. The **syncytiotrophoblast** further invades the endometrium in the wall of the uterus by the sixth day after fertilization. Formation of the placenta then begins.

CLINICAL CONSIDERATIONS

1. **Ectopic (tubal) pregnancy** is the **implantation** of the early **embryo** in an abnormal site (e.g., **wall of the oviduct**). It can be **fatal** without immediate medical intervention.
2. **Teratomas** are germ cell tumors that fall into three groups: mature, monodermal, and immature.
 - a. **Mature teratomas** are benign (although occasionally they may become malignant) and are usually present in young women. These are cysts with walls that frequently contain hair and other epidermal structures such as sebaceous glands, as well as bone, tooth, and cartilage fragments.
 - b. **Monodermal teratomas** are rare tumors that are also known as specialized teratomas. The two most frequent types of these tumors are struma ovarii and ovarian carcinoid. **Struma ovarii** is an ovarian tumor composed of well-developed thyroid follicles that produce thyroid hormone and may be responsible for hyperthyroidism. **Ovarian carcinoid** is a tumor that usually produces serotonin (5-OH-tryptamine).
 - c. **Immature teratomas** are fast-growing malignant tumors with a histology that resembles that of fetal rather than mature tissues. They are usually present in adolescents and very young women.

VII. PLACENTA

- A. The placenta is a **transient** structure, consisting of a **maternal portion** and a **fetal portion**.

B. Function

1. The placenta permits the exchange of various materials between the maternal and fetal circulatory systems. This exchange occurs **without** mixing of the two separate blood supplies.
2. It secretes **progesterone**, **hCG**, **chorionic thyrotropin**, and **hCS**, a lactogenic and growth-promoting hormone.
3. It also produces **estrogen** with the assistance of the liver and adrenal cortex of the fetus.
4. Decidual cells of the stroma produce **prostaglandins** and **prolactin**.

CLINICAL CONSIDERATIONS

The polypeptide hormone **prolactin**, manufactured by basophils of the adenohypophysis (anterior pituitary), causes an increase in breast size in the pregnant female and induces milk formation as well as lactation in the mammary glands of the postpartum female. Interestingly, it also causes the feeling of sexual gratification subsequent to the sexual act. Because progesterone has been shown to alleviate the symptoms of multiple sclerosis (MS) in the pregnant female, recent investigations using a mouse model demonstrated that treatment of MS-afflicted mice with prolactin resulted in remyelination of nerve fibers, whose myelin was destroyed by the disease. It is believed that prolactin stimulates the formation or prooligodendrocytes, which differentiate into oligodendrocytes, cells that are responsible for myelination of axons in the central nervous system.

VIII. VAGINA

A. Overview

1. The vagina is a **fibromuscular canal** with a wall that is composed of three layers: an inner **mucosa**, a middle **muscularis**, and an external **adventitia**.
2. It is circumscribed by a **skeletal muscle** sphincter at its external orifice.
3. It lacks glands throughout its length and is lubricated by secretions from the cervix and by seepage of the extracellular fluid from the vascular supply of the lamina propria.

B. The **mucosa** is composed of a thick, **stratified squamous nonkeratinized epithelium** and a fibroelastic connective tissue, the **lamina propria**.

1. The **epithelium** contains **glycogen**, which is used by the vaginal bacterial flora to produce **lactic acid**, an acid that lowers the pH during the follicular phase of the menstrual cycle and inhibits invasion by pathogens.
2. The **lamina propria** is a fibroelastic connective tissue that is **highly vascular** in its deeper aspect (which is possibly analogous to a submucosa).

C. The **muscularis** is composed of irregularly arranged layers of **smooth muscle** (thin inner circular layer and a thicker outer longitudinal layer) interspersed with **elastic fibers**.

D. The **adventitia** is composed of **fibroelastic** connective tissue. It attaches the vagina to the surrounding structures.

IX. EXTERNAL GENITALIA (VULVA)

A. The **labia majora** are **fat-laden folds of skin**; **hair and** secretions of **sebaceous glands** and **sweat glands** are present on their external surfaces.

B. **Labia minora**

1. The labia minora are folds of skin that possess a core of **highly vascular** connective tissue containing elastic fibers.
2. They lack hair follicles, but their dermis contains numerous **sebaceous glands**, which open directly onto the epithelial surface.

C. The **vestibule** is the space between the two labia minora. **Glands of Bartholin (mucus-secreting glands)** and numerous smaller mucus-secreting glands around the urethra and clitoris (**minor vestibular glands**) open into this space.

D. **Clitoris**

1. The clitoris is composed of two small, cylindrical **erectile bodies**, which terminate in the prepuce-covered **glans clitoridis**.
2. It contains many sensory nerve fibers and specialized nerve endings (e.g., Meissner corpuscles and pacinian corpuscles).

X. MAMMARY GLANDS

Mammary glands of both genders are identical for the first decade or so of life, but when the female reaches puberty, the flow of estrogens and progesterone as well as lactogenic hormone induces the mammary gland to enlarge and develop a system of lobules and terminal ductules as well as an increase in the connective tissue mass and a deposit of adipose tissue. Each mammary gland of the postpubertal female is composed of numerous **compound tubuloalveolar glands**, each with its own lactiferous sinus and a duct that opens at the apex of the nipple.

CLINICAL CONSIDERATIONS

The use of lavender oil and tea tree oil–based products in prepubescent males has been shown to cause gynecomastia, the development of breasts in these individuals. The presence of the breast tissue persisted for several months after the boys stopped using these products and then slowly regressed to its normal condition. It appears that these oil products are able to imitate estrogens and even inhibit the effects of androgens.

A. Resting (nonlactating) mammary glands (in adult, nonpregnant women)

1. Resting mammary glands are composed of **lactiferous sinuses** and **ducts** lined in most areas by a stratified cuboidal epithelium, with a basal layer consisting of scattered **myoepithelial cells**.
2. A basal lamina separates the epithelial components from the underlying stroma.

B. Active (lactating) mammary glands are enlarged during pregnancy by the development of alveoli.

1. **Alveolar cells** (secretory cells) (Figure 19.6)
 - a. Alveolar cells line the alveoli of active mammary glands and are surrounded by an incomplete layer of **myoepithelial cells**.
 - b. They are richly endowed with RER and contain several Golgi complexes, numerous mitochondria, lipid droplets, and vesicles containing milk protein (caseins) and lactose.

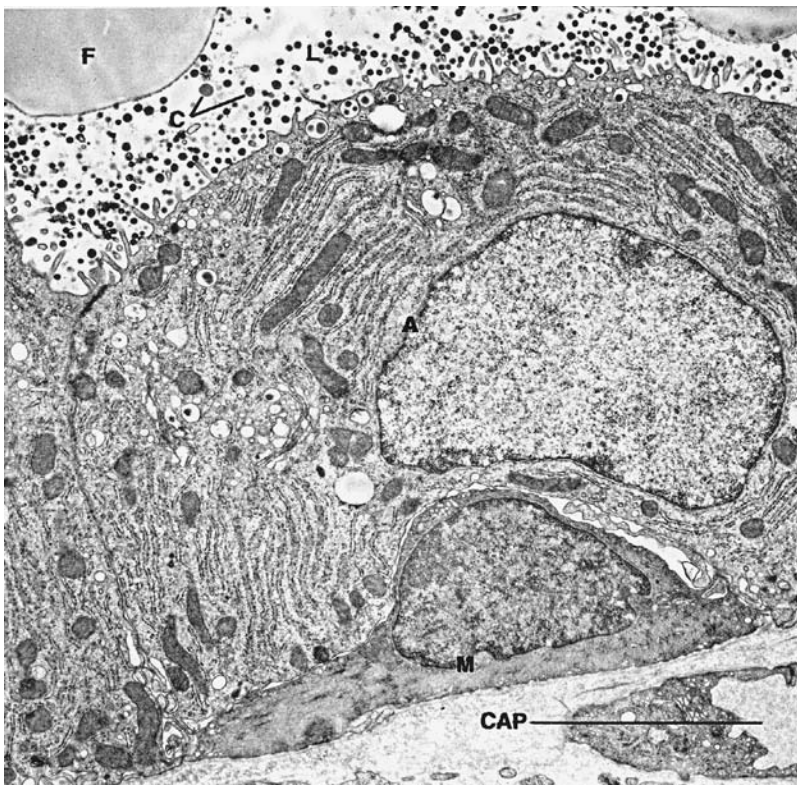

FIGURE 19.6. Transmission electron micrograph showing alveolar epithelial cell (A) from lactating mammary gland and an underlying myoepithelial cell (M). CAP, capillary; L, lumen of alveolus containing milk; F, fat droplet; C, casein. (Reprinted with permission from Strum J: *A Study Atlas of Electron Micrographs*, 3rd ed. Baltimore, University of Maryland School of Medicine, 1992, p 105.)

2. Secretion by alveolar cells

- a. **Lipids** are released into the lumen, perhaps, via the **apocrine** mode of secretion.
- b. **Proteins** and sugars are released into the alveolar lumen via the **merocrine** mode of secretion (exocytosis).

C. Nipple

1. The nipple is composed of dense, irregular collagenous connective tissue interlaced with smooth muscle fibers that act as a **sphincter**.
2. It contains the openings of the lactiferous ducts.
3. It is surrounded by pigmented skin (**areola**) that is more deeply pigmented during and subsequent to pregnancy and contains the **areolar glands (of Montgomery)**.

CLINICAL CONSIDERATIONS

1. **Breast cancer** may originate from the epithelium lining the ducts (**ductal carcinoma**) or the terminal ductules (**lobular carcinoma**). If breast cancer is not treated early, the tumor cells **metastasize** via lymphatic vessels to the axillary nodes near the affected breast and later via the bloodstream to the lungs, bone, and brain. In the United States, 180,000 new cases of breast cancer are diagnosed annually, and every year 43,000 women die of this disease. **Early detection** by self-examination, mammography, or ultrasound has led to a reduction in the mortality rate associated with breast cancer.
2. Deficiency or mutation in the gene **BRCA1** has been shown to decrease the stability or elevate the incidence of the mutation rate of **tumor suppressor genes** such as **p53**. It appears that **mutations in the BRCA1 gene** result in incapacitation of the checkpoint at G2-M of the cell cycle, and concurrently, the number of centrosomes of these cells is increased. Therefore, these mutated cells have the capability to proliferate unchecked.

D. Secretions of the mammary glands

1. **Colostrum (protein-rich yellowish fluid)**
 - a. Colostrum is produced during the first few days after birth.
 - b. It is rich in cells (lymphocytes, monocytes), lactalbumin, fat-soluble vitamins, and minerals and contains **immunoglobulin A (IgA)**.
2. **Milk**
 - a. Milk begins to be secreted by the third or fourth day after birth.
 - b. Milk consists of proteins (caseins, IgA, lactalbumin), many lipid droplets, and lactose.
 - c. It is released from the mammary glands via the **milk ejection reflex** in response to a variety of external stimuli related to suckling. The milk ejection reflex involves release of **oxytocin** (from axons in the pars nervosa of the pituitary gland), which induces contraction of the **myoepithelial cells**, forcing milk into the larger ducts and out of the breast.

Review Test

Directions: Each of the numbered items or incomplete statements in this section is followed by answers or completions of the statement. Select the ONE lettered answer that is BEST in each case.

1. Which of the following statements concerning secondary ovarian follicles is true?
 - (A) They lack liquor folliculi.
 - (B) They contain a secondary oocyte.
 - (C) Their continued maturation requires follicle-stimulating hormone.
 - (D) They lack a theca externa.
 - (E) They have a single layer of cuboidal follicular cells surrounding the oocyte.
2. Colostrum contains which of the following antibodies?
 - (A) IgA
 - (B) IgD
 - (C) IgE
 - (D) IgG
 - (E) IgM
3. Which of the following statements concerning the corpus luteum is true?
 - (A) It produces LH.
 - (B) It produces FSH.
 - (C) It derives its granulosa luteal cells from the theca externa.
 - (D) It becomes the corpus albicans.
 - (E) It is derived from atretic follicles.
4. LH exerts which one of the following physiological effects?
 - (A) It triggers completion of the second meiotic division by secondary oocytes.
 - (B) It triggers ovulation.
 - (C) It suppresses release of estrogens.
 - (D) It induces primary follicles to become secondary follicles.
 - (E) It induces primordial follicles to become primary follicles.
5. The basal layer of the uterine endometrium
 - (A) is sloughed during menstruation.
 - (B) has no glands.
 - (C) is supplied by coiled arteries.
 - (D) is supplied by straight arteries.
 - (E) is avascular.
6. One of the recognized phases of the menstrual cycle is termed the
 - (A) gestational phase.
 - (B) active phase.
 - (C) follicular phase.
 - (D) resting phase.
 - (E) anaphase.
7. During the proliferative phase of the menstrual cycle, the functional layer of the endometrium undergoes which of the following changes?
 - (A) Blood vessels become ischemic.
 - (B) The epithelium is renewed.
 - (C) The stroma swells because of edema.
 - (D) Glands become coiled.
 - (E) Blood vessels break down.
8. Which of the following statements concerning the vaginal mucosa is true?
 - (A) It is lined by stratified columnar epithelium.
 - (B) It is lined by stratified squamous keratinized epithelium.
 - (C) It possesses no elastic fibers.
 - (D) It is lubricated by glands in the cervix.
 - (E) Its cells secrete lactic acid.

9. Which of the following statements concerning the oviduct is true?

- (A) It is lined by a simple cuboidal epithelium.
- (B) Its epithelium contains peg cells.
- (C) It functions in nourishing trilaminar germ discs.
- (D) Fertilization most often occurs in its fimbriated portion.
- (E) Its epithelium contains goblet cells.

10. Which one of the following teratomas is a malignant, fast-growing tumor?

- (A) Mature teratoma
- (B) Monodermal teratoma
- (C) Immature teratoma
- (D) Struma ovarii
- (E) Ovarian carcinoid

Answers and Explanations

1. **C.** Secondary follicles depend on follicle-stimulating hormone for their continued development. They are established when liquor folliculi (an ultrafiltrate of plasma and granulosa cell secretions) begins to accumulate among the granulosa cells. Secondary follicles contain a primary oocyte blocked in the prophase of meiosis I (see Chapter 19 II B 1 b).
2. **A.** IgA antibodies are present in colostrum and milk. IgG antibodies are acquired by the fetus by placental transfer from the mother (see Chapter 19 X D 1).
3. **D.** A corpus albicans is formed from a corpus luteum that has ceased to function. LH and FSH are both produced in the anterior pituitary gland. Granulosa luteal cells are derived from the granulosa cells of an ovulated graafian follicle (see Chapter 19 II B 4).
4. **B.** A sudden surge of LH near the middle of the menstrual cycle triggers ovulation (see Chapter 19 II D 1 d).
5. **D.** The basal layer of the uterine endometrium is supplied by the straight arteries and contains the deeper portions of the uterine glands. Cells from these glands reepithelialize the endometrial surface after the functional layer (supplied by the coiled arteries) has been sloughed (see Chapter 19 IV A 1 b).
6. **C.** The recognized phases of the menstrual cycle are the follicular (proliferative), secretory (luteal), and menstrual phases. The mammary glands are characterized by active (lactating) and resting phases. The term *gestational phase* refers to pregnancy (see Chapter 19 IV B 3).
7. **B.** During the proliferative phase of the menstrual cycle, the entire functional layer of the endometrium is renewed, including the epithelium lining the surface and glands. Edema in the stroma and coiled glands is characteristic of the secretory phase of the cycle, and ischemia is responsible for the menstrual phase (see Chapter 19 IV B 2).
8. **D.** The vagina lacks glands and is lubricated by secretions from cervical glands. It is lined by a stratified squamous nonkeratinized epithelium with cells that release glycogen, which is used by the normal bacterial flora of the vagina to manufacture lactic acid (see Chapter 19 VIII A 3).
9. **B.** The oviduct is lined by a simple columnar epithelium composed of ciliated cells and peg cells but no goblet cells. Fertilization most often occurs in the ampulla of the oviduct, not in the infundibulum, where fimbriae are located. Under normal circumstances, the trilaminar germ disk stage occurs after the blastocyst is implanted in the wall of the uterus and is not present in the oviduct (see Chapter 19 III A 1).
10. **C.** Immature teratomas are fast-growing malignant tumors. The other teratomas listed are usually benign, but even those that do become malignant are slow growing (see Chapter 19 VI B 4).

Male Reproductive System

I. OVERVIEW—MALE REPRODUCTIVE SYSTEM

- A.** The male reproductive system consists of the **testes**, **genital ducts**, accessory genital glands (**seminal vesicles**, **prostate gland**, and **bulbourethral glands**), and the **penis**.
- B. Function.** The male reproductive system produces **spermatozoa** (sperm), **testosterone**, and **seminal fluid**. Seminal fluid transports and nourishes the sperm as they pass through the excretory ducts. The penis delivers sperm to the exterior and also serves as the conduit for excretion of urine from the body.

II. TESTES

Testes develop in the abdominal cavity and later descend into the scrotum, where they are suspended at the ends of the **spermatic cords**. They are the sites of **spermatogenesis** and production of the male **sex hormones**, primarily **testosterone** (Figure 20.1).

CLINICAL CONSIDERATIONS

Cryptorchidism

1. Cryptorchidism is a developmental defect characterized by **failure of the testes to descend** into the scrotum.
2. This condition results in sterility because the temperature of the undescended testes (i.e., normal body temperature) inhibits spermatogenesis; however, it does not affect testosterone production.
3. It is **associated with** a much higher incidence of **testicular malignancy** than in normally descended testes.
4. It can be **surgically corrected**, usually between 5 and 7 years of age. After corrective surgery, however, affected individuals may have abnormal sperm.

A. Testicular tunicae (covering of the testes)

1. The **tunica vaginalis** is a **serous sac** derived from the peritoneum that partially covers the anterior and lateral surfaces of each testis.
2. **Tunica albuginea**
 - a. **Tunica albuginea is the thick, fibrous connective tissue capsule** of the testis.
 - b. It is lined by a highly vascular layer of loose connective tissue, the **tunica vasculosa**.
 - c. It is thickened posteriorly to form the **mediastinum testis**, from which incomplete connective tissue septa arise to divide the organ into approximately 250 compartments (lobuli testis).

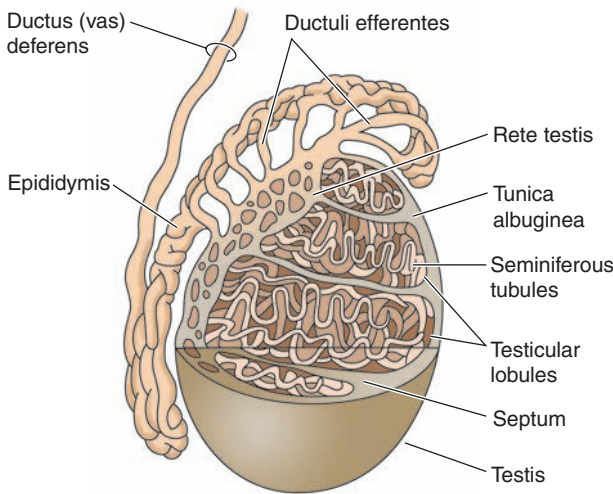

FIGURE 20.1. The testis and epididymis. (Reprinted with permission from Gartner LP, Hiatt JL: *Color Textbook of Histology*, 2nd ed. Philadelphia, Saunders, 2001, p 488.)

B. Lobuli testis (Figure 20.1)

1. The lobuli testes are pyramidal intercommunicating compartments that are separated by incomplete septa.
2. Each contains 1 to 4 **seminiferous tubules**. These tubules are embedded in a meshwork of loose connective tissue containing blood and lymphatic vessels, nerves, and interstitial cells of Leydig.

C. Interstitial cells of Leydig

1. Interstitial cells of Leydig are round to polygonal cells in the interstitial regions between seminiferous tubules.
2. They possess a large central nucleus, numerous mitochondria, a well-developed Golgi complex, and many lipid droplets. The lipid droplets contain cholesterol esters, precursors of testosterone.
3. They are richly supplied with capillaries and lymphatic vessels.
4. **Function.** Interstitial cells of Leydig are **endocrine cells** that produce and secrete **testosterone**. Secretion is stimulated by **luteinizing hormone** (LH; interstitial cell-stimulating hormone) produced in the pituitary gland. These cells mature and begin to secrete during puberty.

D. Seminiferous tubules

1. **Overview** (Figure 20.2)
 - a. Seminiferous tubules are 30 to 70 cm long, with a diameter of 150 to 250 μm .
 - b. They are enveloped by a fibrous connective tissue tunic composed of several layers of fibroblasts and extensive capillary beds.
 - c. They form tortuous pathways through the testicular lobules and then narrow into short, straight segments, the **tubuli recti**, which connect with the **rete testis**.
 - d. They are lined by a thick complex epithelium (**seminiferous** or **germinal epithelium**). This epithelium consists of four to eight cell layers and contains **spermatogenic cells**, from which the germ cells eventually develop (spermatogenesis), and **Sertoli cells**, which have several functions.
2. **Sertoli cells** (Figures 20.2 and 20.3)
 - a. **Structure**
 - (1) Sertoli cells have a pale, oval nucleus that displays frequent indentations; they are highly infolded and possess a large nucleolus.
 - (2) They have a well-developed smooth endoplasmic reticulum (SER), some rough endoplasmic reticulum (RER), an abundance of mitochondria and lysosomes, and an extensive Golgi complex.

FIGURE 20.2 Light micrograph of the seminiferous tubules in the testis ($\times 132$). Observe myoid cells (Mc) and fibroblasts (F) composing the wall of the seminiferous tubules. Spermatogonia (Sg) and the Sertoli cells (SC) lie in the basal compartment. Just superior to this are primary spermatocytes (P). Note that spermatids (S) are located near the lumen.



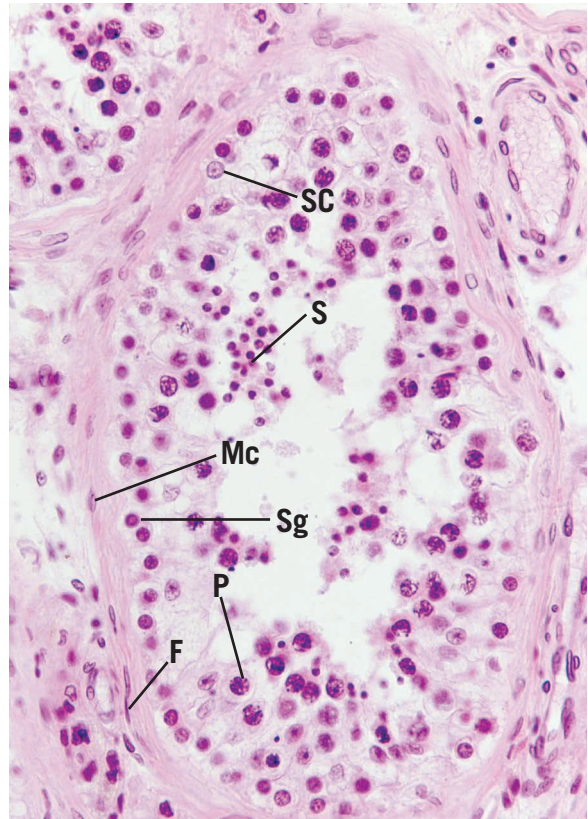

- (3) Receptors for follicle-stimulating hormone (FSH) are present on their plasma membranes.
- (4) They form **zonulae occludentes** (tight junctions) with adjacent Sertoli cells near their bases, thus dividing the lumen of the seminiferous tubule into a **basal** and an **adluminal compartment**. These tight junctions are responsible for the **blood-testis barrier**, which protects developing sperm cells from autoimmune reactions.

b. Function

- (1) Sertoli cells support, protect, and nourish the spermatogenic cells.
- (2) They phagocytose excess cytoplasm discarded by maturing spermatids.
- (3) They secrete a fructose-rich fluid into the lumen that nourishes and facilitates the transport of spermatozoa through the seminiferous tubules to the genital ducts.
- (4) They synthesize **androgen-binding protein (ABP)** under the influence of FSH. **ABP** assists in maintaining the necessary concentration of testosterone in the seminiferous tubule so that spermatogenesis can progress.
- (5) They secrete **inhibin**, a hormone that inhibits the synthesis and release of FSH by the anterior pituitary.
- (6) They establish a blood-testis barrier.
- (7) They synthesize and release **antimüllerian hormone**, which determines maleness.

3. Spermatogenesis

a. Spermatogenesis is the entire process of spermatozoon formation. It is divided into three phases:

- (1) **Spermatocytogenesis**—differentiation of spermatogonia into primary spermatocytes
- (2) **Meiosis**—reduction division to reduce the diploid chromosomal complement of primary spermatocytes to form haploid spermatids (see Chapter 2 XI)

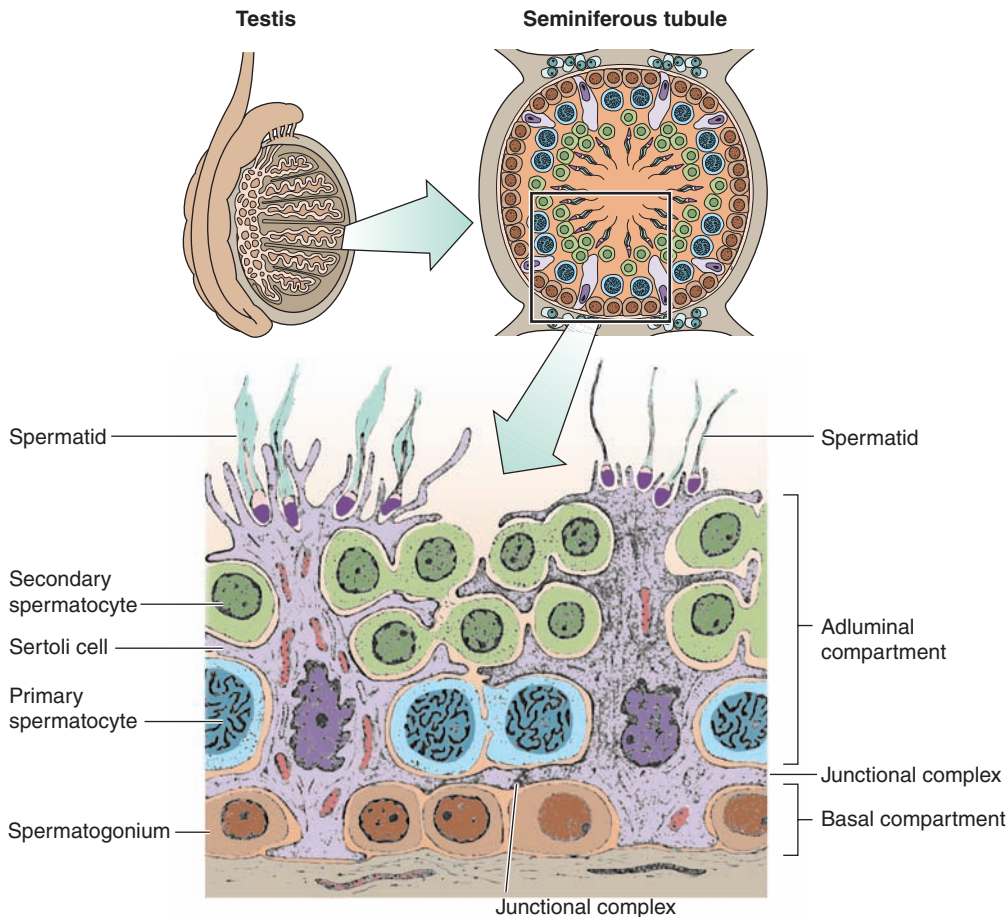

FIGURE 20.3. The seminiferous (germinal) epithelium. Note the intercellular bridges between spermatocytes and the junctional complexes near the bases of adjacent Sertoli cells. These junctional complexes of the Sertoli cells divide the epithelium into an adluminal and a basal compartment. (Reprinted with permission from Krause WJ, Cutts JH: *Concise Text of Histology*, 2nd ed. Baltimore, Williams & Wilkins, 1986, p 414.)

- (3) **Spermiogenesis**—transformation of spermatids into spermatozoa
- b. Spermatogenesis does **not** occur simultaneously or synchronously in all seminiferous tubules, but rather in wavelike sequences of maturation, referred to as **cycles of the seminiferous epithelium**.
- c. During spermatogenesis, daughter cells remain connected to each other via **intercellular bridges**. The resultant **syncytium** may be responsible for the **synchronous development** of germ cells along **any one** seminiferous tubule.
4. **Spermatogenic cells** (Figure 20.2)
 - a. **Spermatogonia** are **diploid** germ cells adjacent to the basal lamina of the seminiferous epithelium. At puberty, testosterone influences them to enter the cell cycle.
 - (1) Pale type A spermatogonia possess a pale-staining nucleus, spherical mitochondria, a small Golgi complex, and abundant, free ribosomes. They are **mitotically active** (starting at puberty) and give rise either to more cells of the same type (to maintain the supply) or to type B spermatogonia.
 - (2) Dark type A spermatogonia represent mitotically **inactive** (reserve) cells (in the G_0 phase of the cell cycle, see Figure 2.6), with dark nuclei; they have the potential to resume mitosis and produce pale type A cells.
 - (3) Type B spermatogonia undergo mitosis and give rise to primary spermatocytes.

b. Spermatocytes

- (1) Primary spermatocytes are large **diploid** cells with 4cDNA content. They undergo the **first meiotic division** (reductional division) to form secondary spermatocytes (see Chapter 2).
- (2) Secondary spermatocytes are **haploid** cells with 2cDNA that quickly undergo the **second meiotic division** (equatorial division), without an intervening S phase, to form spermatids.

c. Spermatids

- (1) Spermatids are small **haploid** cells containing only **1cDNA**.
- (2) They are located near the lumen of the seminiferous tubule.
- (3) Their nuclei often display regions of condensed chromatin.
- (4) They possess a pair of centrioles, mitochondria, free ribosomes, SER, and a well-developed Golgi complex.

5. **Spermiogenesis** is a unique process of **cytodifferentiation** whereby **spermatids** shed much of their cytoplasm and **transform into spermatozoa**, which are released into the lumen of the seminiferous tubule. Spermiogenesis is divided into four phases.

a. Golgi phase

- (1) The Golgi phase is characterized by the formation of an **acrosomal granule**, enclosed within an **acrosomal vesicle**, which becomes attached to the anterior end of the nuclear envelope of a spermatid.
- (2) In this phase, centrioles migrate away from the nucleus to form the **flagellar axoneme**. Centrioles then migrate back toward the nucleus to assist in forming the **connecting piece** associated with the tail.

- b. The **cap phase** is characterized by expansion of the acrosomal vesicle over much of the nucleus, forming the **acrosomal cap**.

c. Acrosomal phase is characterized by the following:

- (1) The **nucleus** becomes condensed, flattened, and located in the head region.
- (2) Mitochondria aggregate around the proximal portion of the flagellum, which develops into the middle piece of the tail.
- (3) The **spermatid** elongates; this process is aided by a temporary cylinder of microtubules called the **manchette**.
- (4) The acrosomal phase, ends as the spermatid is oriented with its acrosome pointing toward the base of the seminiferous tubule.

d. Maturation phase is characterized by the following:

- (1) Loss of excess cytoplasm and intercellular bridges connecting spermatids into a syncytium. The discarded cytoplasm is phagocytized by Sertoli cells.
- (2) Maturation phase ends when the **nonmotile** spermatozoa are released (tail first) into the lumen of the seminiferous tubule. Spermatozoa remain immotile until they leave the epididymis. They become **capacitated** (capable of fertilizing) in the female reproductive system.

6. Spermatozoon**a. Head of the spermatozoon** (Figure 20.4)

- (1) The spermatozoon head is flattened and contains a dense, homogeneous nucleus with 23 chromosomes: (22 plus the Y chromosome or 22 plus the X chromosome).
- (2) It also possesses the acrosome, which contains **hydrolytic enzymes** (e.g., acid phosphatase, neuraminidase, hyaluronidase, and proteases) that assist the sperm in penetrating the corona radiata and zona pellucida of the oocyte (see Chapter 19). Release of these enzymes is termed the **acrosomal reaction**.

b. Tail of the spermatozoon

The tail of the spermatozoon includes the neck, middle piece, principal piece, and the end piece.

- (1) The **neck** includes the centrioles and the **connecting piece**, which is attached to the nine **outer dense fibers** of the remainder of the tail.
- (2) The **middle piece** extends from the neck to the **annulus** and contains the axoneme, nine outer dense fibers, and a spirally arranged **sheath of mitochondria**.

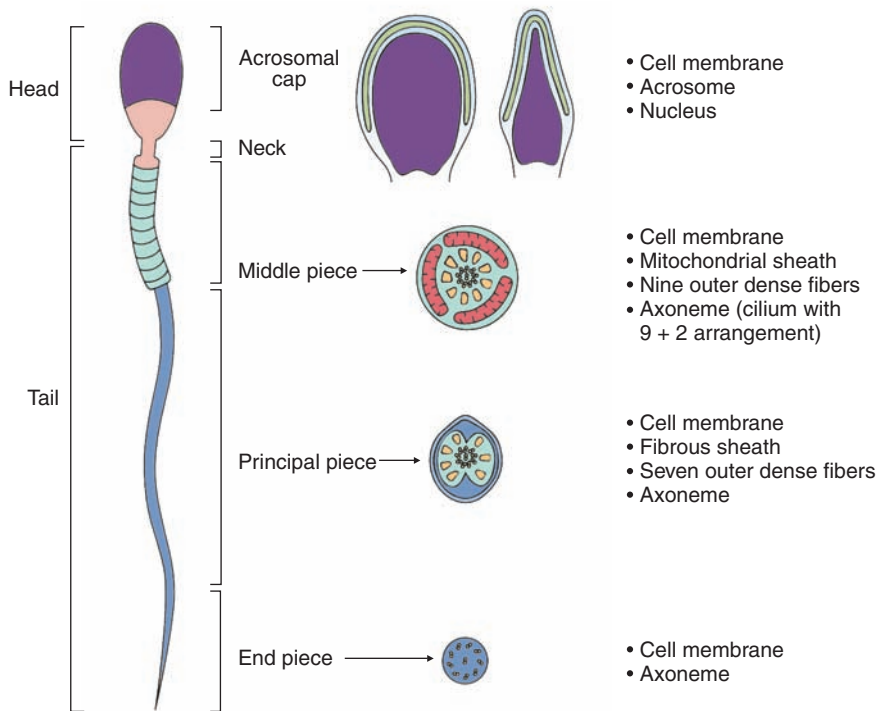

FIGURE 20.4. A human sperm. Regions of the mature sperm are shown on the left. Diagrams of sections through the head and the major segments of the tail are shown on the right. (Reprinted with permission from Henrikson RC, Kaye GI, Mazurkiewicz JE: *Histology National Medical Series for Independent Study*. Baltimore, Williams & Wilkins, 1997, p 399.)

- (3) The **principal piece** extends from the annulus to the end piece and contains the axoneme with its surrounding dense fibers, which in turn are encircled by a **fibrous sheath** that has circumferential ribs.
- (4) The **end piece** consists of the axoneme and the surrounding plasma membrane.

CLINICAL CONSIDERATIONS

Testicular cancer

1. Most often attacks men younger than 40 years of age and is the most common cancer of men between the ages of 20 and 34 years.
2. Usually present as swellings in the scrotum.
3. Those with malignancy typically have elevated blood α -fetoprotein and human chorionic gonadotropin (hCG) levels.
4. Surgical removal of the affected testis is the common treatment.
5. Testicular cancer that has metastasized necessitates radiation therapy and chemotherapy.

E. Regulation of spermatogenesis

1. **Critical testicular temperature** is 35°C for spermatogenesis. Testicular arteries that arise from the aorta accompany the testes into the scrotum providing each testis with a vascular supply. As these convoluted arteries approach the testes, they are surrounded by a **pampiniform plexus of veins** that dissipates the heat of the arterial blood resulting in its temperature being reduced to 95°F.
2. **Hormonal interactions** (Figure 20.5)
 - a. **Certain neurons in the hypothalamus** produce luteinizing hormone-releasing hormone (LHRH), also known as gonadotropin-releasing hormone (GnRH). LHRH initiates the release of LH and FSH from the adenohypophysis.
 - b. **Stimulation of testicular hormone production** is effected by these two pituitary gonadotropins.

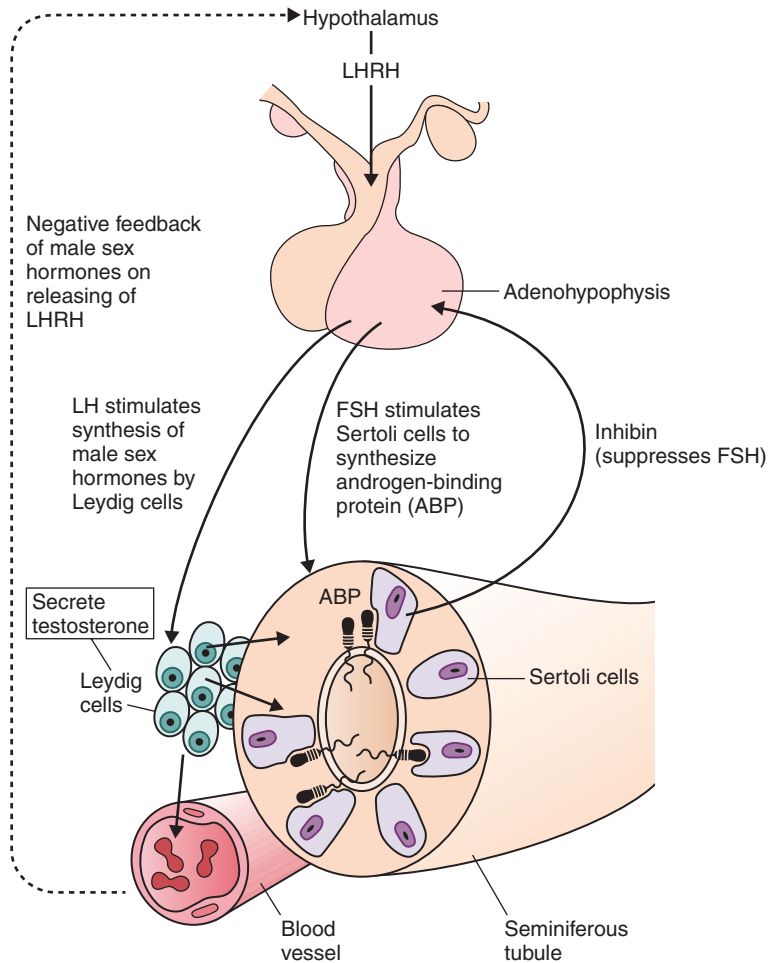

FIGURE 20.5. The hormonal control of testicular function. Note the feedback inhibition of the pituitary by testicular hormones. LHRH, luteinizing hormone-releasing hormone; LH, luteinizing hormone; FSH, follicle-stimulating hormone. (Adapted with permission from Fawcett DW: *Bloom and Fawcett: A Textbook of Histology*, 10th ed. New York, Chapman and Hall, 1975, p 839.)

- (1) LH stimulates the interstitial cells of Leydig to secrete **testosterone**.
- (2) FSH promotes the synthesis of **ABP** by Sertoli cells.
- c. Testosterone** is necessary for the normal development not only of male germ cells but also of secondary sex characteristics.
- d. ABP** binds testosterone and maintains it at a high concentration in the seminiferous tubule; it can also bind estrogens, thus inhibiting spermatogenesis.
- e. Inhibition of FSH and LH release**
 - (1) Excessive levels of testosterone inhibit LH release.
 - (2) Inhibin, a hormone secreted by Sertoli cells, inhibits FSH release.

CLINICAL CONSIDERATIONS

Hyperthermia is a major factor that results in sterility in males. Sperm production is heat sensitive. The optimum temperature for sperm production is 93°F. Hence, the testes are housed in the scrotum as opposed to being housed within the body, where the temperature would be around 98°F. It has been reported that males who operate laptop computers situated in their laps for an hour are increasing their intrascrotal temperatures by as much as 2.8°C. Although these studies are not definitive, it might be wise for young males to limit the use of laptop computers in their laps for extended time periods.

III. GENITAL DUCTS (Table 20.1)

A. Intratesticular ducts

- 1. **Tubuli recti** are short, straight tubules lined by a **simple cuboidal epithelium** with **microvilli** and a single **flagellum**.
- 2. **Rete testis** is a labyrinthine plexus of anastomosing channels lined by a **simple cuboidal epithelium**; many of the cells possess a single luminal **flagellum**.

B. Extratesticular ducts

- 1. **Ductuli efferentes**
 - a. Ductuli efferentes are a collection of 10 to 20 tubules leading from the rete testis to the ductus epididymis.
 - b. They possess a thin circular layer of **smooth muscle** beneath the basal lamina of the epithelium.
 - c. They are lined by a **simple epithelium** composed of **alternating clusters** of **nonciliated cuboidal cells** and **ciliated columnar cells**.
 - d. **Function.** Ductuli efferentes reabsorb fluid from the semen.
- 2. **Ductus epididymis** (Figure 20.6)
 - a. Ductus epididymis, together with the ductuli efferentes, constitutes the **epididymis**.
 - b. It is surrounded by **circular layers of smooth muscle** that undergo **peristaltic contractions**, which assist in conveying sperm toward the ductus deferens.
 - c. It is lined by a **pseudostratified columnar epithelium**, which is supported by a basal lamina and contains the following two cell types:
 - (1) Basal cells are round and appear undifferentiated; they apparently serve as precursors of the principal cells.

table 20.1 Histology and Functions of the Male Genital Ducts				
Duct	Epithelium	Connective Tissue	Muscle Layers	Function
Tubuli recti	Sertoli cells in proximal half; simple cuboidal epithelium in distal half	Loose	No smooth muscle	Conduct spermatozoa from seminiferous tubules to rete testis
Rete testis	Simple cuboidal epithelium	Vascular	No smooth muscle	Conduct spermatozoa from tubuli recti to ductuli efferentes
Ductuli efferentes	Regions of ciliated columnar cells alternating with unciliated cuboidal cells	Thin, loose	Thin layer of smooth muscle cells in circles	Conduct spermatozoa from rete testis to epididymis
Epididymis	Pseudostratified epithelium composed of tall principal cells with stereocilia, short basal cells	Thin, loose	Layer of smooth muscle cells in circles	Conduct spermatozoa from ductuli efferentes to ductus deferens
Ductus (vas) deferens	Pseudostratified stereociliated columnar epithelium	Loose, fibroelastic	Thick three-layer smooth muscle coats: inner, outer longitudinal; middle circular	Deliver spermatozoa from tail of epididymis to ejaculatory duct
Ejaculatory duct	Simple columnar epithelium	Subepithelial; thrown into folds, giving lumen irregular appearance	No smooth muscle	Deliver spermatozoa, seminal fluid to prostatic urethra at colliculus seminalis

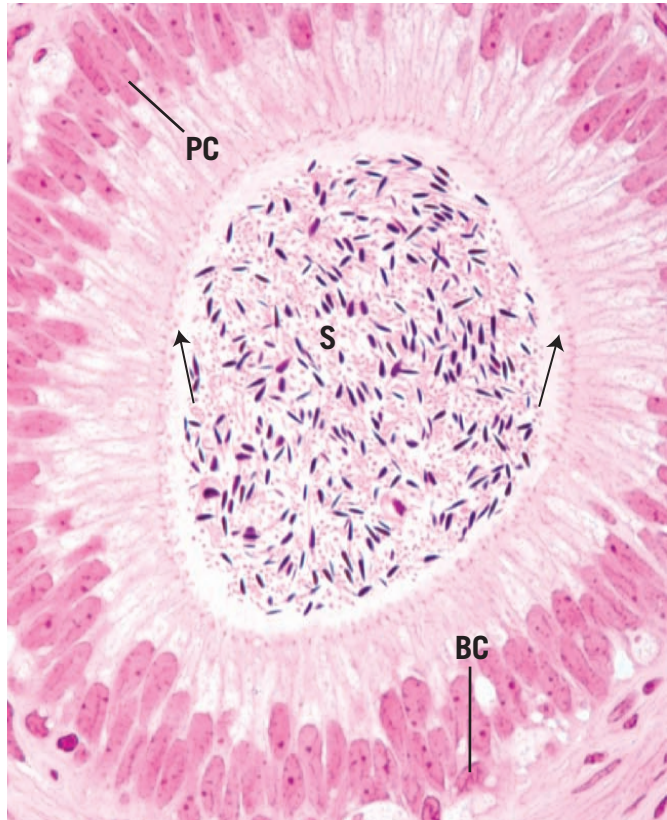

FIGURE 20.6. Light micrograph of the epididymis ($\times 270$). Observe the short basal cells (BC) and the columnar principal cells (PC) lining the lumen of the epididymis. Stereocilia (arrows) project into the lumen packed with spermatozoa (S).

(2) Principal cells, which are columnar and possess nonmotile stereocilia (long, irregular microvilli) on their luminal surfaces

(a) These cells possess a large Golgi complex, RER, lysosomes, and many apical pinocytotic and coated vesicles; the latter suggest that these cells function in **fluid resorption**.

(b) They secrete **glycerophosphocholine**, which inhibits **capacitation** (the process whereby a sperm becomes capable of fertilizing an oocyte). Thus, capacitation occurs only after the sperm enters the female genital tract.

3. Ductus (vas) deferens

a. The ductus deferens has a **thick muscular wall** with inner and outer layers of longitudinal smooth muscle, which are separated from one another by a middle circular layer.

b. It possesses a narrow, irregular lumen lined by **pseudostratified columnar epithelium** similar to that of the ductus epididymis.

4. Ejaculatory duct

a. The ejaculatory duct is the straight continuation of the ductus deferens beyond where it receives the duct of the seminal vesicle.

b. It lacks a muscular wall.

c. It enters the prostate gland and terminates in a slit on the **colliculus seminalis** located in the prostatic urethra.

CLINICAL CONSIDERATIONS

A normal sperm count for a single ejaculate is approximately 50 to 100 million spermatozoa per mL. An individual with a sperm count of less than 20 million spermatozoa per mL of ejaculate is considered to be **sterile**.

IV. ACCESSORY GENITAL GLANDS

A. Seminal vesicles

1. Epithelium

- Epithelium of the seminal vesicles is **pseudostratified columnar**, with a height that varies with testosterone levels; it lines the **extensively folded mucosa**.
 - It contains many **yellow lipochrome pigment granules** and secretory granules, a large Golgi complex, many mitochondria, and abundant RER.
- The **lamina propria** consists of **fibroelastic** connective tissue surrounded by an inner circular and outer longitudinal layer of smooth muscle.
 - The **adventitia** is composed of **fibroelastic** connective tissue.
 - The seminal vesicles **secrete** a yellow, viscous fluid containing substances that **activate sperm** (e.g., fructose); this fluid constitutes about 70% of the human ejaculate.

B. Prostate gland (Figure 20.7)

1. Overview

- The prostate gland surrounds the urethra as it exits the urinary bladder.
- It consists of 30 to 50 discrete **branched tubuloalveolar glands** that empty their contents via excretory ducts into the prostatic urethra. These glands are arranged in three concentric layers (**mucosal**, **submucosal**, and **main**) around the urethra.
- The gland is covered by a **fibroelastic capsule** that contains smooth muscle. Septa from the capsule penetrate the gland and divide it into lobes.

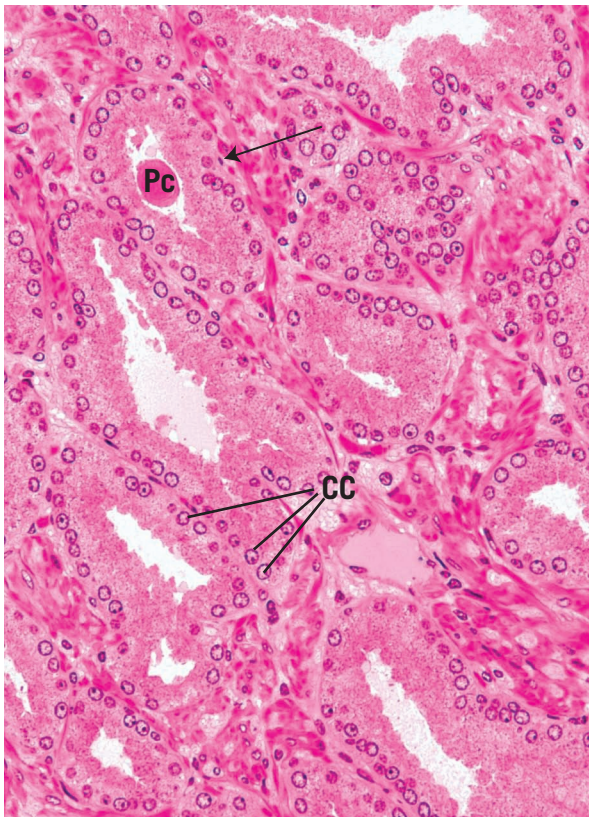

FIGURE 20.7. Light micrograph of the prostate gland ($\times 132$). Note the prostatic concretion (Pc), smooth muscle (*arrow*), and the compressed columnar cells (CC) forming the glandular parenchyma.

2. Epithelium

- a. The epithelium of the prostate gland is **simple** or **pseudostratified columnar** and lines the individual glands that constitute the prostate.
- b. It is composed of cells that contain abundant RER, a well-developed Golgi complex, numerous lysosomes, and many secretory granules.
3. **Corpora amylacea** are prostatic **concretions**, composed of glycoprotein, which may become calcified; their numbers increase with age.
4. The **prostate secretes** a thin whitish fluid, a part of the semen containing proteolytic enzymes, citric acid, acid phosphatase, fibrinolysin, and lipids. The prostatic secretion serves to liquefy the coagulated semen after it is deposited in the female genital tract. Its synthesis and release are regulated by dihydrotestosterone.

CLINICAL CONSIDERATIONS

Benign prostatic hypertrophy (BPH)

1. BPH most commonly involves only an enlargement of the **mucosal glands**.
2. It is frequently associated with an inability to begin and cease urination because the urethra is partially strangulated by the enlarged prostate.
3. It leads to **nocturia** (urination at night) and sensory urgency (the desire to urinate without having to void).
4. This disease is common in older men, occurring in about 50% of men older than 50 years of age and in 95% of those older than 80 years of age. BPH can be confirmed by a digital rectal examination, however, a biopsy must be examined to rule out prostatic cancer.

Adenocarcinoma of the prostate gland

1. Adenocarcinoma of the prostate gland may be indicated by palpation through the rectum. However, a biopsy is required for positive identification of the disease.
2. Although this cancer grows slowly, it commonly **metastasizes to bone** via the circulatory system.
3. It occurs in about one-third of men older 75 years of age and is the second most common form of cancer in men.
4. It is associated with an elevated **prostatic specific antigen (PSA)** level in blood. Men with elevated PSA values are candidates for more aggressive diagnostic tests for prostatic cancer. Surgical removal with or without radiation therapy is the usual treatment, although there may be complications of impotence and/or incontinence. Newer procedures (e.g., brachytherapy includes radioactive seeding within the gland).

C. Bulbourethral (Cowper) glands

1. Bulbourethral glands are adjacent to the membranous urethra.
2. They empty their secretion into the lumen of the membranous urethra to lubricate it.
3. They are lined by a **simple cuboidal** or **columnar epithelium**.
4. They are surrounded by a **fibroelastic capsule** containing smooth and skeletal muscle.

CLINICAL CONSIDERATIONS

Vasectomy is the chosen means of permanent contraception by more than 600,000 US males each year. A physician may perform the procedure in the office where the scrotum is slit open, a portion of the spermatic cord is pulled out, cut, cauterized, and returned to the scrotum. At the conclusion of 6 weeks or so, after the procedure, semen is collected and examined to assure that no spermatozoa are ejaculated. This procedure is nearly 100% effective. The procedure may have a few complications, but they usually dissipate after a short period of time.

V. PENIS

A. Corpora cavernosa

1. Corpora cavernosa are **paired** masses of erectile tissue that contain **irregular vascular spaces** lined by a continuous layer of endothelial cells. These spaces are separated from each other by trabeculae of connective tissue and smooth muscle.
2. The vascular spaces decrease in size toward the periphery of the corpora cavernosa.
3. During erection, the vascular spaces become engorged with blood as a result of **parasympathetic impulses**, which constrict arteriovenous shunts and dilate the helicine arteries, thus increasing flow to the vascular spaces of the two corpora cavernosa and the single corpus spongiosum.

B. Corpus spongiosum

1. The corpus spongiosum is a single mass of **erectile tissue** that contains vascular spaces of uniform size.
2. It possesses **trabeculae** that contain more elastic fibers and less smooth muscle than those of the corpora cavernosa.

C. Connective tissue and skin

1. The **tunica albuginea** is a thick, fibrous connective sheath that surrounds the paired corpora cavernosa and the corpus spongiosum. The arrangement of dense collagen bundles permits extension of the penis during erection.
2. **Glans penis**
 - a. The glans penis is the dilated distal end of the corpus spongiosum.
 - b. It contains dense connective tissue and longitudinal muscle fibers.
 - c. It is covered by retractable skin, the **prepuce**, which is lined by stratified squamous lightly keratinized epithelium.
3. **Glands of Littre** are mucus-secreting glands present throughout the length of the penile urethra.

Review Test

Directions: Each of the numbered items or incomplete statements in this section is followed by answers or by completions of the statement. Select the ONE lettered answer or completion that is BEST in each case.

1. Which one of the following functions is attributed to the Sertoli cells?
 - (A) Secretion of follicle-stimulating hormone
 - (B) Secretion of testosterone
 - (C) Secretion of androgen-binding protein
 - (D) Secretion of LH
 - (E) Secretion of ABP
2. Which of the following statements concerning the cells of Leydig is true?
 - (A) They become functional at puberty.
 - (B) They are within the seminiferous tubules.
 - (C) They are stimulated by FSH.
 - (D) They secrete much of the fluid portion of semen.
 - (E) They respond to inhibin.
3. Type A spermatogonia are germ cells that
 - (A) develop from secondary spermatocytes.
 - (B) undergo meiotic activity subsequent to sexual maturity.
 - (C) develop through meiotic divisions.
 - (D) give rise to primary spermatocytes.
 - (E) may be dark or pale.
4. Which of the following statements is related to the ductus epididymis?
 - (A) It begins at the rete testis.
 - (B) It is lined by a pseudostratified columnar epithelium.
 - (C) It secretes a large volume of fluid into its lumen.
 - (D) It possesses motile cilia.
 - (E) It capacitates spermatozoa.
5. Testosterone is produced by
 - (A) interstitial cells of Leydig.
 - (B) Sertoli cells.
 - (C) spermatogonia.
 - (D) spermatids.
 - (E) spermatocytes.
6. Spermatozoa are conveyed from the seminiferous tubules to the rete testis via the
 - (A) ductus epididymis.
 - (B) tubuli recti.
 - (C) ductuli efferentes.
 - (D) ductus deferens.
 - (E) ejaculatory duct.
7. Manchette formation occurs during which of the following phases of spermiogenesis?
 - (A) Meiotic phase
 - (B) Maturation phase
 - (C) Golgi phase
 - (D) Cap phase
 - (E) Acrosomal phase
8. The structural feature that best distinguishes the ductus deferens from the other genital ducts is its
 - (A) smooth-bore lumen.
 - (B) thick wall containing three muscle layers.
 - (C) lining of transitional epithelium.
 - (D) flattened mucosa.
 - (E) nonmotile stereocilia.
9. Inhibin, a hormone that inhibits synthesis and release of FSH, is secreted by
 - (A) prostate gland.
 - (B) Sertoli cells.
 - (C) seminal vesicles.
 - (D) bulbourethral glands.
 - (E) interstitial cells of Leydig.

10. A 55-year-old man has urinary complications. He complains of difficulty urinating and reduced urinary flow. He also has an elevated prostate-specific antigen (PSA) level, along with palpable hard nodules on the prostate. The possible diagnosis is

- (A) benign prostatic hyperplasia.
- (B) adenocarcinoma of the prostate.
- (C) prostatic concretions.
- (D) initiation of impotence.
- (E) incontinence.

11. A 33-year-old man detected a swelling in his scrotum. Careful palpation did not reveal whether the swelling was associated with his testis. His physician ordered blood tests, and it was determined that he had increased levels of hCG in his blood. A probable diagnosis is

- (A) benign lump.
- (B) hematocele.
- (C) cryptorchidism.
- (D) testicular cancer.
- (E) hydrocele.

Answers and Explanations

1. **C.** Sertoli cells have many functions, including the synthesis of ABP. Testosterone is secreted by the interstitial cells of Leydig, whereas FSH and LH (also known as interstitial cell-stimulating hormone) are secreted by the pituitary gland (see Chapter 20 II D 2).
2. **A.** Interstitial cells of Leydig become functional at puberty as a result of the action of LH produced in the pituitary gland (see Chapter 20 II C).
3. **E.** Type A spermatogonia, which may be pale or dark, are primitive germ cells. Pale type A spermatogonia become mitotically active at puberty and give rise to type B spermatogonia, which undergo mitoses, giving rise to primary spermatocytes (see Chapter 20 II D 4).
4. **B.** The ductus epididymidis begins at the termination of the ductuli efferentes and is lined by a pseudostratified columnar epithelium, which has principal cells that possess nonmotile stereocilia. These cells are involved in fluid resorption and secrete glycerophosphocholine, which inhibits capacitation (see Chapter 20 III B 2).
5. **A.** The hormone testosterone is produced by the interstitial cells of Leydig (see Chapter 20 II C).
6. **B.** The seminiferous tubules are connected to the rete testis by the tubuli recti (see Chapter 20 II D).
7. **E.** Spermiogenesis is the process of cytodifferentiation by which spermatids are transformed into spermatozoa. It does not involve cell division. Manchette formation occurs during the acrosomal phase of spermiogenesis (see Chapter 20 II D 5).
8. **B.** The ductus (vas) deferens possesses three layers of smooth muscle in its wall, whereas the other genital ducts do not. Like the ductus epididymidis, the ductus deferens is lined by a pseudostratified columnar epithelium with principal cells that possess nonmotile stereocilia (see Chapter 20 III B 3).
9. **B.** Inhibin is secreted by Sertoli cells (see Chapter 20 II D 2).
10. **B.** Although some of the symptoms are characteristic of benign prostatic hypertrophy, rectal palpation indicating hard nodules, along with an elevated PSA level, indicates probable prostatic adenocarcinoma (see Chapter 20 IV B Clinical Considerations).
11. **D.** Palpable swellings in the scrotum should be seen by a physician, especially in men younger than 40 years of age. Elevated blood serum levels of hCG and α -fetoprotein are usually associated with testicular cancer (see Chapter 20 II D Clinical Considerations).

I. OVERVIEW—SPECIAL SENSE RECEPTORS

- A.** Special sense receptors are responsible for the five special senses: **taste, smell, seeing, hearing, and feeling** (which includes touch, pressure, temperature, pain, and proprioception). The sense of smell is described in Chapter 15, and the sense of taste is described in Chapter 16. The remaining special senses are described here.
- B. Function.** Special sense receptors **transduce stimuli from the environment into electrical impulses**.

II. SPECIALIZED DIFFUSE RECEPTORS (Figure 21.1)

A. Overview

1. Specialized diffuse receptors are **dendritic nerve endings** in the skin, fascia, muscles, joints, and tendons.
2. They respond to stimuli related to **touch, pressure, temperature, pain, and proprioception**.
3. These receptors are specialized to receive only **one** type of sensory stimulus, although they will respond to other types of stimuli that are intense enough.
4. They are divided morphologically into **free nerve terminals** and **encapsulated nerve endings**, which are ensheathed in a connective tissue capsule.

B. Touch and pressure receptors

1. Pacinian corpuscles

- a. Pacinian corpuscles are large, ellipsoid **encapsulated** receptors in the dermis and hypodermis and in the connective tissue of the mesenteries and joints.
- b. They are especially abundant in the digits and breasts.
- c. They are composed of a **multilayer capsule** consisting of fibroblasts and collagen and bathed in tissue fluid. The capsule surrounds an **inner unmyelinated nerve terminal**.
- d. They **often** resemble a sliced onion in histological sections.
- e. **Function.** Pacinian corpuscles perceive **pressure, touch, and vibration**.

2. Ruffini endings

- a. Ruffini endings are **encapsulated** receptors in the dermis and joints.
- b. They are composed of groups of **branched terminals** from myelinated nerve fibers and are surrounded by a thin connective tissue capsule.
- c. **Function.** Ruffini endings function in **pressure** and **touch** reception.

3. Meissner corpuscles

- a. Meissner corpuscles are ellipsoid, **encapsulated** receptors in the dermal papillae of thick skin, eyelids, lips, and nipples.

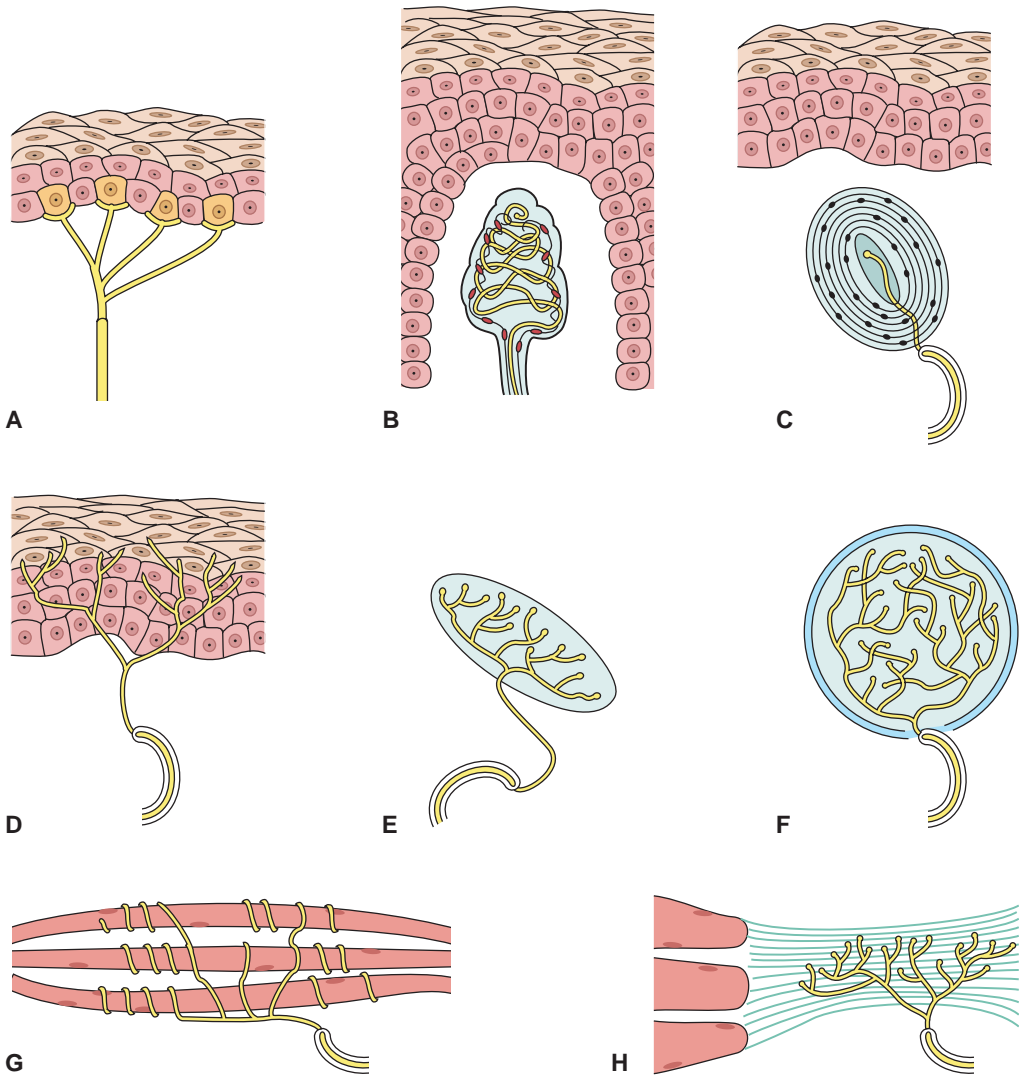

FIGURE 21.1. Various types of specialized receptors. (A) Merkel disk. (B) Meissner corpuscle. (C) Pacinian corpuscle. (D) Free nerve endings, nociceptors, and thermoreceptors. (E) Ruffini corpuscle. (F) Krause end bulb (cold receptor). (G) Neuromuscular spindle. (H) Golgi tendon organ.

b. They possess a connective tissue capsule that envelops the nerve terminal and its associated Schwann cell.

c. **Function.** Meissner corpuscles function in **fine touch** perception.

4. Free nerve endings

a. Free nerve endings are **unencapsulated, unmyelinated** terminations in the skin in longitudinal and circular arrays around most of the hair follicles.

b. **Function.** Free nerve endings function in **touch** perception.

C. Temperature and pain receptors

1. **Cold receptors** respond to temperatures **below 25°C to 30°C**.

2. **Heat receptors** respond to temperatures **above 40°C to 42°C**.

3. Nociceptors

a. Nociceptors are sensitive to **pain stimuli** from mechanical stress, extremes in temperature, or the presence of certain cytokines.

b. They are delicate myelinated fibers that lose their myelin before entering the epidermis.

D. Proprioceptive receptors (see Chapter 8 IV B and C)

1. **Golgi tendon organs** are encapsulated mechanoreceptors sensitive to stretch and tension in tendons.
2. **Muscle spindle receptors** are 3 to 12 small encapsulated intrafusal muscle fibers called **flower spray endings** and **annulospiral endings** that sense differences in muscle length and tension.

III. SENSE OF SIGHT—EYE (Figure 21.2)

A. Overview

1. The eyes, housed in the bony orbits, are the photosensitive organs responsible for vision.
2. Each eye is composed of three tunics: the **tunica fibrosa** (outer layer), **tunica vasculosa** (middle layer), and **retina**.
3. It receives **light** through the **cornea**. The light is focused by the **lens** on the **retina**, which contains specialized cells that encode the various patterns of the image for transmission to the brain via the **optic nerve**.
4. The eye possesses **intrinsic muscles** that adjust the aperture of the iris and alter the lens diameter, permitting **accommodation** for close vision.

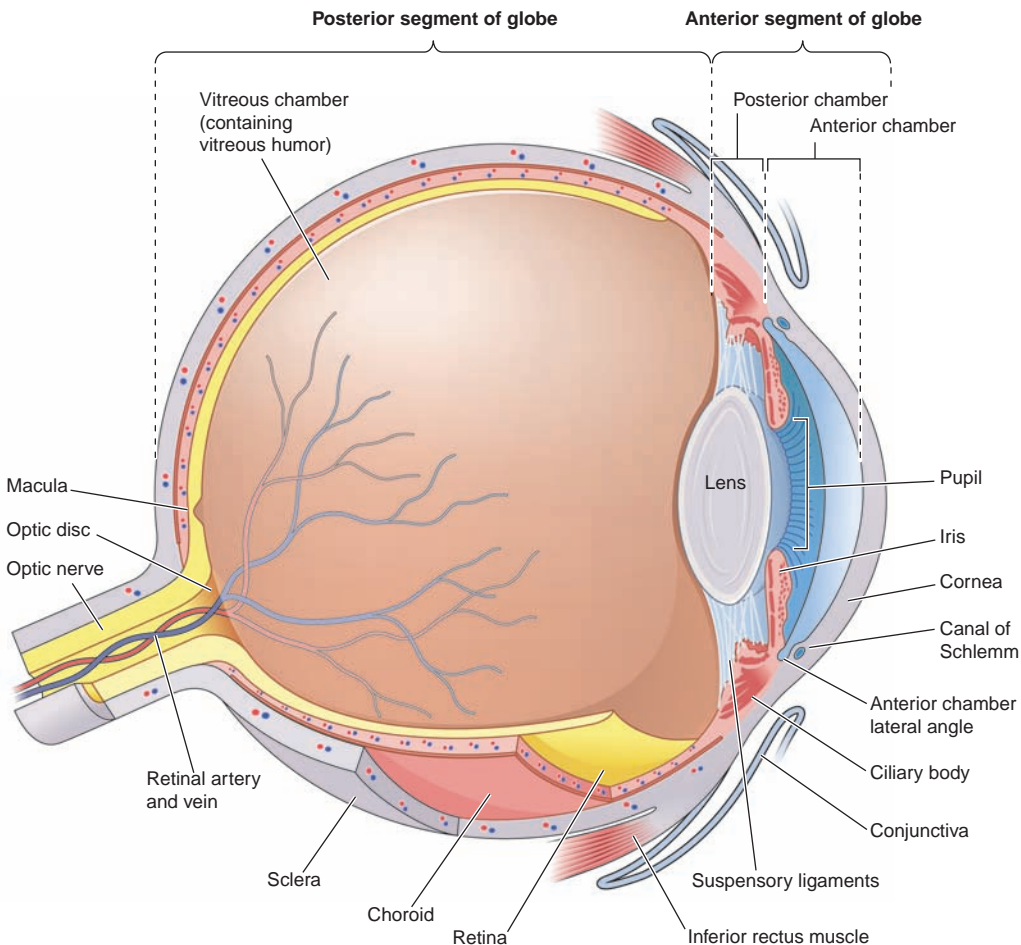

FIGURE 21.2. Anatomy of the eyeball. (Adapted with permission from McConnell TH: *The Nature of Disease*. Baltimore, Lippincott Williams & Wilkins, 2007, Figure 25-2, p 680.)

5. It possesses **extrinsic muscles**, attached to the external aspect of the orb (eyeball), which move the eyes in a coordinated manner to perceive the desired visual fields.
6. The orb is continually moistened on its anterior surface with **lacrimal fluid** (tears) secreted by the **lacrimal gland**.
7. The **eyeball** is covered by the upper and lower eyelids, which protect its anterior surface.

B. Tunica fibrosa

1. The outermost tunica fibrosa is composed of the sclera and the cornea. The **sclera** is an **opaque**, relatively avascular fibrous connective tissue layer that covers the posterior five-sixths of the eyeball. The sclera receives insertions of the extrinsic ocular muscles.
2. The **cornea** is the **transparent**, highly innervated **avascular** anterior one-sixth of the tunica. It joins the sclera in a region called the **limbus**, which is highly vascularized and is composed of five layers.
 - a. **Corneal epithelium**
 - (1) The corneal epithelium lines the **anterior aspect** of the cornea and is continuous with the **conjunctiva** (a mucous membrane covering the anterior sclera and lining the internal surface of the eyelids).
 - (2) It is a **stratified squamous nonkeratinized epithelium**.
 - (3) It possesses **microvilli** in its superficial layer; the microvilli trap moisture, protecting the cornea from dehydration.
 - b. **Bowman membrane** is a homogeneous **noncellular** layer that provides form, stability, and strength to the cornea.
 - c. **Corneal stroma**
 - (1) The corneal stroma is the thickest corneal layer. It is composed of many layers of type I collagen **fibers lying** parallel to each other within each row and at oblique angles to each other in adjoining layers. The collagen fibers are embedded in a ground substance composed mostly of chondroitin sulfate and keratan sulfate. Thin elastic fibers and fibroblasts are also present in the corneal stroma.
 - (2) The stroma has channels in the region of the limbus that are lined by **endothelium**, forming the **canal of Schlemm**. This canal drains fluid (aqueous humor) from the anterior chamber of the eye into the venous system.
 - d. **Descemet membrane** is a thick (5–10 μm) basal lamina separating the stroma from the endothelium lining the cornea.
 - e. **Corneal endothelium**
 - (1) The corneal endothelium lines the **posterior aspect** of the cornea.
 - (2) It is a **simple squamous epithelium** with cells that exhibit numerous **pinocytic vesicles**.
 - (3) It **resorbs fluid** from the stroma, thus contributing to the transparency of the cornea, contributory to light refraction.

C. Tunica vasculosa (uvea, the middle tunic) is composed of three parts:

1. **Choroid**
 - a. The choroid is the **highly vascular, pigmented layer** of the eye on the posterior wall of the orb; its loose connective tissue contains many **melanocytes**.
 - b. It is loosely attached to the tunica fibrosa.
 - c. It possesses a deep **choriocapillary layer** and **Bruch membrane** (basement membrane), which extends from the **optic disk** to the **ora serrata**.
2. **Ciliary body**
 - a. The ciliary body is the wedge-shaped **anterior expansion of the choroid**.
 - b. It completely encircles the lens and separates the ora serrata from the iris.
 - c. It is lined on its inner surface by two layers of cells: an **outer pigmented columnar epithelium** rich in melanin and an **inner nonpigmented simple columnar epithelium**.
 - (1) Ciliary processes
 - (a) are radially arranged extensions (about 70) of the ciliary body.
 - (b) have a connective tissue core containing many **fenestrated capillaries**.
 - (c) are covered by two epithelial layers. The **unpigmented inner layer** transports components from the plasma filtrate in the posterior chamber and thus forms

the **aqueous humor**, which flows to the anterior chamber via the pupillary aperture (see Figure 21.2).

- (d) possess **suspensory ligaments** (zonulae) that arise from the processes and insert into the capsule of the lens, serving to anchor it in place.

(2) Ciliary muscle

- (a) is attached to the sclera and ciliary body in such a manner that its contractions stretch the ciliary body and release tension on the suspensory ligament and lens. Ciliary muscle contraction permits the lens to become more convex, allowing the eye to focus on nearby objects (**accommodation**). With advancing age, the lens loses its elasticity, thereby gradually losing the ability to accommodate.
- (b) The ciliary muscle is innervated via **parasympathetic fibers** of the oculomotor nerve (cranial nerve III).

3. Iris

a. Overview

- (1) The iris is the most anterior extension of the choroid, separating the anterior and posterior chambers of the orb.
- (2) It incompletely covers the anterior surface of the lens, forming an aperture called the **pupil** that is continually adjusted by intrinsic pupillary muscles.
- (3) The iris is covered by an incomplete layer of pigmented cells and fibroblasts on its anterior surface.
- (4) It has a wall composed of loose vascular connective tissue containing melanocytes and fibroblasts.
- (5) The iris is covered on its deep surface by a two-layered epithelium **possessing** pigmented cells that block light from entering the interior of the eye except via the pupil.

- b. **Eye color** is blue if only a few melanocytes are present. Increasing amounts of pigment impart darker colors to the eye.

c. Dilator pupillae muscle

- (1) Dilator pupillae muscle is a **smooth muscle** with fibers that radiate from the periphery of the iris toward the pupil.
- (2) It contracts upon stimulation by **sympathetic** nerve fibers, **dilating the pupil**.

d. Sphincter pupillae muscle

- (1) Sphincter pupillae muscle is **smooth muscle** arranged in concentric rings around the pupillary orifice.
- (2) It contracts upon stimulation by **parasympathetic** nerve fibers of the oculomotor nerve (cranial nerve III), **constricting the pupil**.

D. Refractive media of the eye

1. Aqueous humor

- a. Aqueous humor is a **plasmalike fluid** in the anterior compartment of the eye that is **formed by epithelial cells lining the ciliary processes**.
- b. It is constantly secreted into the posterior chamber of the eye and then flows into the anterior chamber of the eye via the pupillary aperture; from there it enters the venous system via the canal of Schlemm (Figure 21.2).

CLINICAL CONSIDERATIONS

Glaucoma

- 1. Glaucoma is a condition of abnormally **high intraocular pressure**. It is caused by obstructions that prevent drainage of aqueous humor from the eye via the canal of Schlemm.
- 2. **Chronic glaucoma**, the most common form of glaucoma, may be associated with few symptoms except for a gradual loss of peripheral vision. However, usually, this condition can be controlled with medication in the form of eye drops.



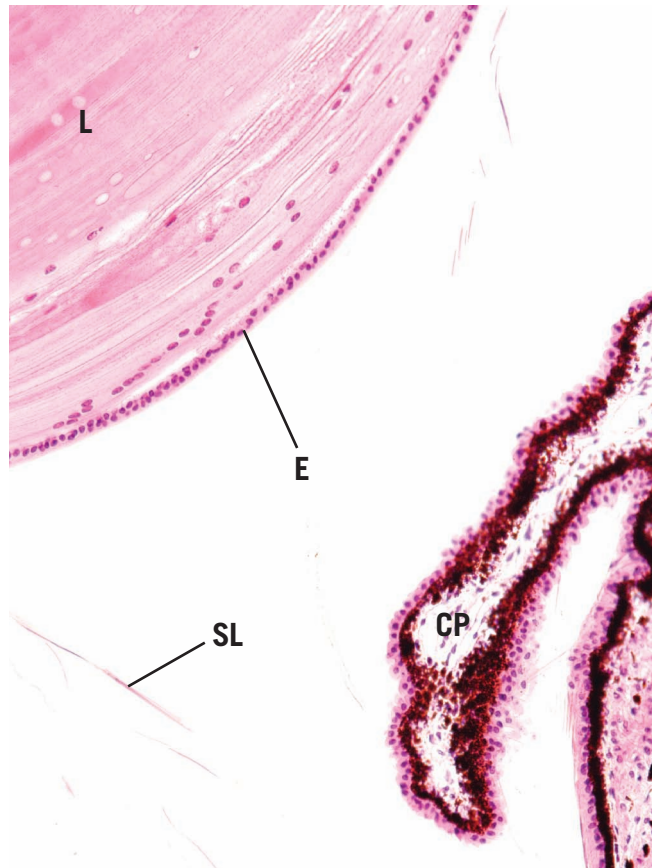

FIGURE 21.3. Light micrograph of the lens of the eye ($\times 132$). Observe the lens (L), epithelium (E), suspensory ligament (SL) of the lens, and the ciliary process (CP).

2. The **lens** is a biconvex **transparent** flexible structure composed of the lens capsule, subcapsular epithelium, and lens fibers (Figure 21.3).
 - a. The **lens capsule** is a thick basal lamina that envelops the entire lens epithelium.
 - b. The **subcapsular epithelium** (on the anterior and lateral lens surfaces only) is composed of a single layer of cuboidal cells that communicate with each other via **gap junctions** and interdigitate with lens fibers.
 - c. **Lens fibers** represent highly differentiated, elongated cells that when mature **lack** both nuclei and organelles. Lens fibers are filled with a group of proteins called **crystallins**.
 - d. The **suspensory ligament** stretches between the lens and the ciliary body, keeping tension on the lens and **enabling it to focus on distant objects**.

CLINICAL CONSIDERATIONS

Cataract

1. A cataract is an **opacity of the lens** resulting from the accumulation of pigment or other substance in the lens fibers.
2. This condition is often associated with **aging**.
3. If untreated, it leads to a gradual loss of vision.

Presbyopia

Presbyopia is the inability of the eye to focus on close objects (accommodation). This is usually associated with aging, since it is related to decreasing elasticity of the lens, which prevents it from assuming a spherical shape.

3. The **vitreous body** is a **refractile gel** composed mainly of water, collagen, and hyaluronic acid. This gel fills the interior of the globe posterior to the lens (Figure 21.2).

CLINICAL CONSIDERATIONS

Eye Floaters (vitreous opacities)

Age-related changes with the gel-like vitreous body becoming more liquid cause debris within it to clump, and as light passes through the vitreous body, the debris forms shadows on the retina that appear as black spots, streaks, strings, spiderwebs, etc., which move about in the visual fields. These are called **eye floaters** that can become an annoyance; however, most people learn to disregard them. Usually, they resolve in a few weeks or so. When eye floaters are accompanied by bright flashes of light or fuzzy vision, an ophthalmologist should be consulted as this may indicate a tear in the retina.

E. Retina (Figures 21.4 and 21.5)

1. Overview

- The retina is the innermost of the three tunicae of the eye and is responsible for **photoreception**.
- It has a shallow depression in its posterior wall that contains only cones; this avascular region, called the **fovea centralis**, whose central region, the **macula**, exhibits the greatest visual acuity (Figure 21.2).
- It displays **10 distinct layers**; later in the chapter, they are discussed in order from the outermost to the innermost.

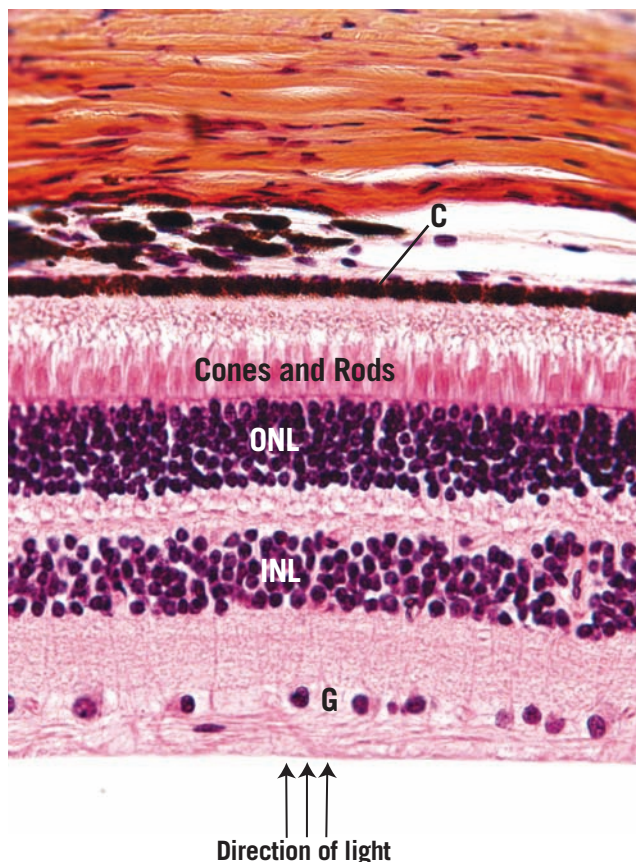

FIGURE 21.4. Light micrograph of the retina ($\times 132$). Observe the choroids superior to the pigmented epithelial layer (C), the rods and cones, outer nuclear layer (ONL), the inner nuclear layer (INL), and the ganglion layer (G).

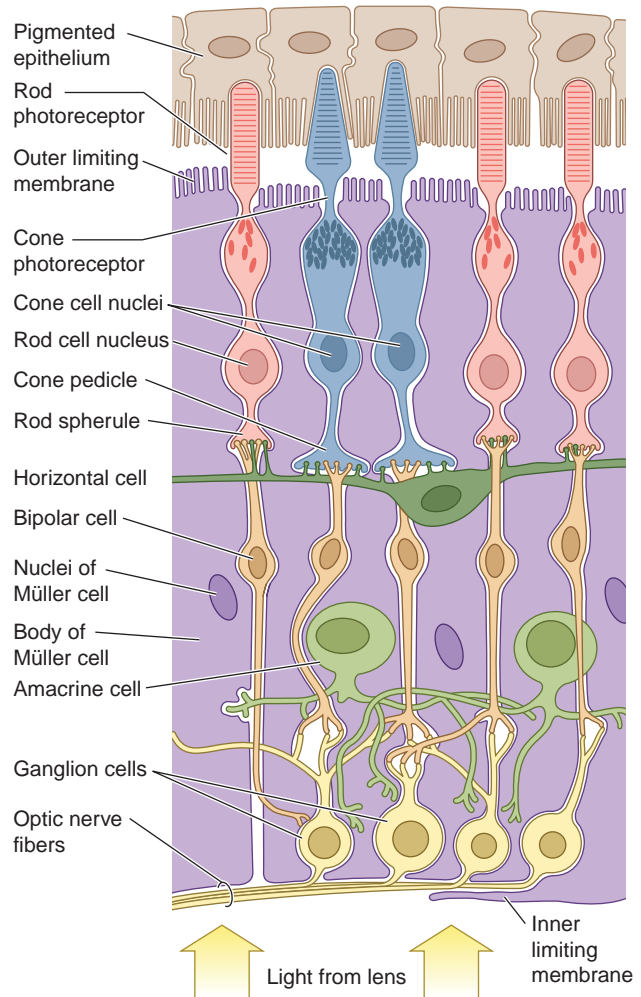

FIGURE 21.5. The layers of the retina. (Adapted with permission from Gartner LP, Hiatt JL: *Color Textbook of Histology*, 2nd ed. Philadelphia, Saunders, 2001, p 518.)

- d. Only certain of these 10 cell layers are composed of neurons that receive, integrate, and relay or transmit impulses to the brain for processing. These include photoreceptor rods and cones, bipolar cells, and ganglion cells. Cells of the remaining layers function in supporting the architecture of the retina.
2. The **retinal pigment epithelium** is a layer of **columnar cells** firmly attached to the **Bruch membrane**.
 - a. **Structure**
 - (1) Retinal pigment epithelial cells have **junctional complexes** and **basal invaginations** that contain mitochondria, suggesting the involvement of these cells in ion transport.
 - (2) They contain smooth endoplasmic reticulum (SER) and many **melanin granules** located apically in cellular processes.
 - (3) They extend **pigment-filled microvillus processes** that invest the tips of the rods and cones.
 - b. **Function**
 - (1) Retinal pigment epithelial cells **esterify vitamin A** (used in the formation of visual pigment by rods and cones).
 - (2) They **phagocytize** the shed tips of the outer segments of rods.
 - (3) They **synthesize melanin**, which absorbs light after the rods and cones have been stimulated.

3. The **photoreceptor layer** consists of **neurons (photoreceptor cells)** called **rods** and **cones**. Their dendrites interdigitate with cells of the pigmented epithelium, and their bases form synapses with cells of the bipolar layer.

a. **Rods (sensitive to light of low intensity)** (Figure 21.5)

(1) Overview

- (a) Rods have **outer** and **inner segments**, a **nuclear region**, and a **synaptic region**.
- (b) They may synapse with bipolar cells, giving rise to **summation**.
- (c) They contain an **incomplete cilium** terminating in a basal body within the inner segment.
- (d) They face the back of the eye; therefore, light must pass through all of the other retinal layers before reaching the photosensitive region.

(2) The **outer segments of rods**

- (a) consist mainly of hundreds of **flattened membranous disks** that contain **rhodopsin**.
- (b) eventually shed their disks, which are subsequently phagocytized by the pigment epithelial cells.

(3) The **inner segments of rods** possess mitochondria, glycogen, polyribosomes, and proteins, which migrate to the outer segments to be incorporated into the membranous disks.

(4) Photoreception by rods is initiated by the interaction of **light** with **rhodopsin (visual purple)**, which is composed of the integral membrane protein **opsin** bound to **retinal**, the aldehyde form of vitamin A.

- (a) The retinal moiety of rhodopsin **absorbs light** in the visible range.
- (b) Retinal dissociates from opsin. This reaction, called **bleaching**, eventually closes the Na^+ channels, thus permitting diffusion of bound Ca^{2+} ions into the cytoplasm of the outer segment of a rod cell.
- (c) Excess Ca^{2+} acts to **hyperpolarize** the cell because Na^+ is prevented from entering the cell.
- (d) **Ionic alterations** in the rod generate electrical activity, which is relayed to other rods via gap junctions.
- (e) Dissociated retinal and opsin **reassemble** by an active process in which Müller and pigment epithelial cells also participate.
- (f) Ca^{2+} is recaptured by the membranous disks, leading to reopening of the Na^+ channels and **reestablishment** of the normal resting membrane potential.

b. **Cones (sensitive to light of high intensity)** (Figure 21.5)

(1) Cones are **much less numerous than rods** but produce **greater visual acuity** than do rods; thus, the macula is populated only by cones.

(2) They are generally similar in structure to rods and mediate photoreception in the same way, with the following exceptions:

- (a) The membranous disks in the outer segments of cones are invaginations of the plasma membrane, whereas in rods they are not.
- (b) The proteins synthesized in the inner segments of cones are passed to the entire outer segment, whereas in rods they are added only to newly forming disks.
- (c) Cones possess **iodopsin** in their disks. The amount of this photopigment varies in different cones, making them differentially sensitive to red, green, or blue light.
- (d) Each cone synapses with a **single** bipolar neuron, whereas each rod may synapse with several bipolar neurons.

CLINICAL CONSIDERATIONS

Age-related macular degeneration (AMD) is a disease of the retina located in the central region of the macula, hence affecting central vision.

As its name implies, it is a disease of aging, occurring usually after the age of 50 years. There are two forms: dry and wet AMD. **Dry macular degeneration**, the most common, is where the central vision is affected so that objects become very blurred. This is caused by cellular debris (drusen) that appears

as yellow spots deposited between the choroids and the retina. **Wet macular degeneration**, the most severe, results when small blood vessels, formed between the choroid and the retina, leak into this space causing the retina to die, as a result a blind spot forms in the center of the visual field. Wet macular degeneration exhibits a quick onset with a small blind spot that may quickly progress to a larger blind spot. Although an AMD patient may be unable to recognize a face in the center of vision, it is interesting to note that peripheral vision is unaffected by macular degeneration. While there is no cure, certain vitamins and high doses of antioxidants and zinc may be of some benefit for dry AMD, whereas laser surgery and injections of antiangiogenesis drugs are used to manage wet AMD.

4. External limiting membrane

- a. The external limiting membrane is not a true membrane but an area where **zonulae adherentes** (belt desmosomes) are located between the photoreceptor cells and the retinal Müller cells (glial cells).
- b. This membrane also contains microvilli that project from the Müller cells.

5. The outer nuclear layer consists primarily of the **nuclei of the rods and cones**.

6. Outer plexiform layer

- a. The outer plexiform layer contains **axodendritic synapses** between the axons of photoreceptor cells and the dendrites of bipolar and horizontal cells.
- b. It displays **synaptic ribbons** within the rod and cone cells at synaptic sites.

7. The inner nuclear layer contains the **cell bodies of bipolar neurons**, horizontal cells, amacrine cells, and the nuclei of Müller cells.

8. Inner plexiform layer

- a. The inner plexiform layer contains **axodendritic synapses** between the axons of bipolar cells and the dendrites of ganglion cells.
- b. The processes of amacrine cells are located in this layer.

9. The **ganglion cell layer** contains the **somata of ganglion cells**, which form the final link in the retina's neural chain.

a. Structure—Ganglion cells

- (1) Ganglion cells are typical neurons that project their axons to a specific region of the retina called the **optic disk**.

- (2) These cells are **midget**, **diffuse**, and **stratified ganglion cells**.

- b. **Function—Ganglion cells.** Ganglion cells are activated by **hyperpolarization of rods and cones** and generate an **action potential**, which is transmitted to horizontal and amacrine cells and carried to the visual relay system in the brain.

10. The **optic nerve fiber layer** consists primarily of the **unmyelinated axons** of ganglion cells, which form the fibers of the **optic nerve**. As each fiber pierces the sclera, it acquires a myelin sheath.

11. The **inner limiting membrane** consists of the terminations of Müller cell processes and their basement membranes.

CLINICAL CONSIDERATIONS

Detachment of the retina

1. Retinal detachment occurs when the neural and pigmented layers separate from each other, for example, as a result from a sudden hard jolt.
2. This condition can sometimes be treated successfully by laser surgery. But extensive separation requires cryosurgery to produce successful adhesion of the two layers. If retinal detachment is left untreated, blindness may occur, and often even with treatment the rods and cones die, leaving blind spots in the visual field.

F. Accessory structures of the eye

1. Conjunctiva (transparent mucous membrane)

- a. The conjunctiva lines the eyelids and is reflected onto the anterior portion of the orb up to the cornea, where it becomes continuous with the corneal epithelium.

- b. It is a **stratified columnar epithelium** possessing many **goblet cells**.
- c. It is separated by a basal lamina from an underlying lamina propria of loose connective tissue.

CLINICAL CONSIDERATIONS

Conjunctivitis

1. Conjunctivitis is an inflammation of the conjunctiva producing red sclera and a discharge.
2. It may be caused by bacteria, viruses, parasites, and allergens.
3. Some forms are contagious and may cause blindness if left untreated.

2. Eyelids

- a. The eyelids are lined internally by conjunctiva and externally by skin that is elastic and covers a supportive framework of **tarsal plates**.
- b. Eyelids contain highly modified **sebaceous glands** (meibomian glands), smaller **modified sebaceous glands** (glands of Zeis), and **sweat glands** (glands of Moll).

3. Lacrimal apparatus (Figure 21.6)

a. Lacrimal gland

- (1) The lacrimal gland is a compound **tubuloalveolar gland** with secretory units that are surrounded by an incomplete layer of **myoepithelial cells**.
- (2) **Lacrimal fluid (tears)** is mostly water, and contains **lysozyme**, an antibacterial enzyme. Tears drain from the lacrimal gland via 6 to 12 ducts into the conjunctival **fornix**, from which the tears flow over the cornea and conjunctiva, keeping

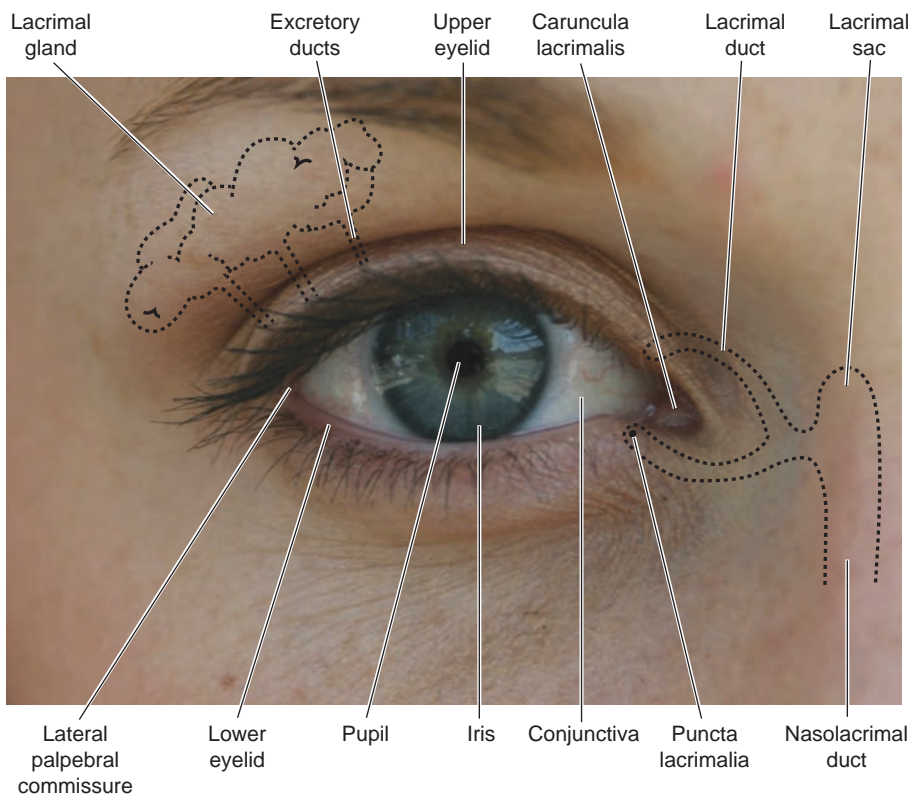

FIGURE 21.6. External anatomy of the eye. (Reprinted with permission from Hiatt JL, Gartner LP: *Textbook of Head and Neck Anatomy*, 4th ed. Baltimore, Lippincott Williams & Wilkins, 2010, Figure 10-2, p 164.)

them moist. Tears then enter the lacrimal puncta, leading to the lacrimal canaliculi.

- b. **Lacrimal canaliculi** are lined by a **stratified squamous epithelium** and unite to form a common canaliculus, which empties into the lacrimal sac.
- c. The **lacrimal sac** is lined by a **pseudostratified ciliated columnar epithelium**.
- d. The **nasolacrimal duct** is the inferior continuation of the lacrimal sac and also is lined by a **pseudostratified ciliated columnar epithelium**. The duct empties into the floor of the nasal cavity.

IV. SENSE OF HEARING—EAR (VESTIBULOCOCHLEAR APPARATUS)

The ear consists of three parts: the **external ear**, which receives sound waves; the **middle ear**, through which sound waves are transmitted; and the **internal ear**, where sound waves are transduced into nerve impulses. The vestibular organ, responsible for equilibrium, is also in the inner ear.

A. External ear (Figure 21.7)

1. The **auricle (pinna)** is composed of irregular plates of **elastic cartilage** covered by **thin skin**.
2. The **external auditory meatus** is lined by **skin** containing hair follicles, sebaceous glands, and **ceruminous glands**, which are modified sweat glands that produce **earwax (cerumen)**.
3. **Tympanic membrane (eardrum)**
 - a. The tympanic membrane is covered by **skin** on its external surface and by a **simple cuboidal epithelium** on its inner surface.

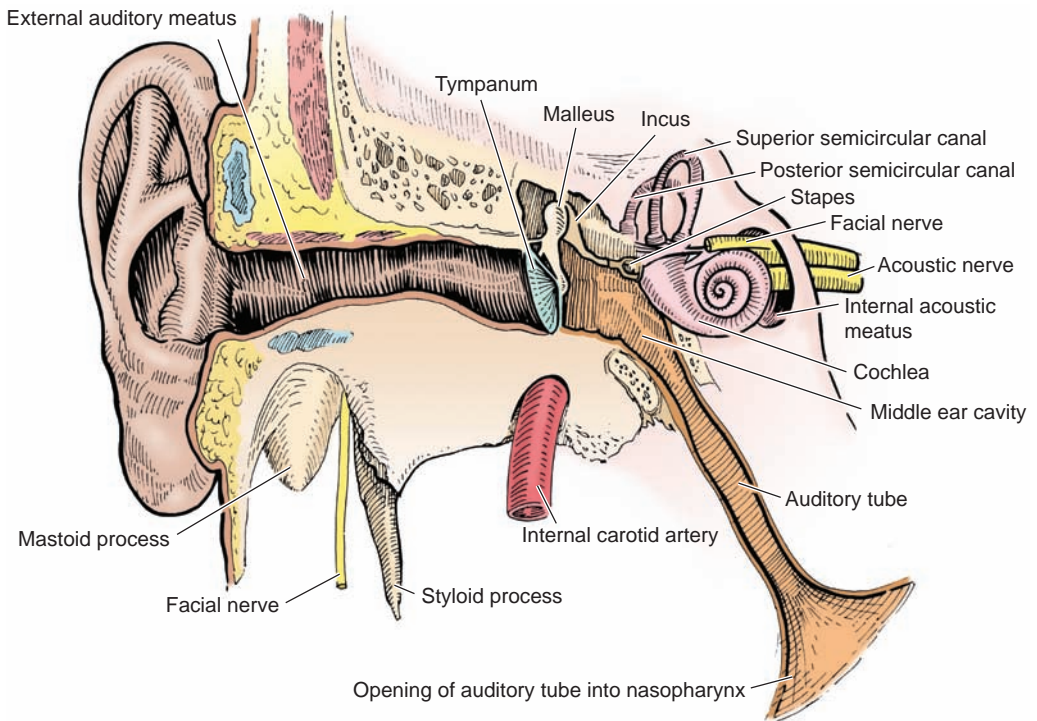

FIGURE 21.7. The external, middle, and inner ears. (Reprinted with permission from Hiatt JL, Gartner LP: *Textbook of Head and Neck Anatomy*, 2nd ed. Baltimore, Williams & Wilkins, 1987, p 309.)

- b. It possesses **fibroelastic connective tissue** interposed between its two epithelial coverings.
- c. **Function.** The tympanic membrane **transmits sound vibrations** that enter the ear to the ossicles in the middle ear.

B. Middle ear (tympanic cavity) (Figure 21.7)

1. The tympanic cavity contains the three bony **ossicles** (**malleus**, **incus**, and **stapes**), which **transmit movements of the tympanic membrane (eardrum) to the oval window** (a membrane-covered opening in the bony wall of the **cochlea**).
2. The middle ear is connected to the pharynx via the **auditory tube (eustachian tube)**.
3. It is lined by a **simple squamous epithelium**, which changes to **pseudostratified ciliated columnar epithelium** near its opening to the auditory tube.
4. It has a **lamina propria** composed of dense connective tissue tightly adherent to the bony wall.

CLINICAL CONSIDERATIONS

Conductive hearing loss

1. Conductive hearing loss results from a defect in the conduction of sound waves in the external or middle ear.
2. It may be caused by **otitis media**, a common inflammation of the middle ear; **obstruction** by a foreign body; or **otosclerosis** of the middle ear.

C. Internal ear (a bony labyrinth within the temporal bone) (Figure 21.7)

1. The **bony labyrinth**, composed of the semicircular canals, vestibule, and cochlea are filled with **perilymph**, and house the **membranous labyrinth** filled with **endolymph**.
 - a. **Semicircular canals** house the **semicircular ducts** of the membranous labyrinth.
 - b. The **vestibule** houses the **saccul**e and **utricle**.
 - c. **Cochlea**
 - (1) The cochlea winds two and a half times around a bony core (the **modiolus**), which contains blood vessels and the spiral ganglion.
 - (2) It is subdivided into three spaces: the **scala vestibuli** and **scala tympani**, which are both filled with perilymph, and the **scala media**, or cochlear duct, which is filled with endolymph.
2. The **membranous labyrinth** is filled with **endolymph** and possesses various **sensory structures** that are **specializations of the epithelium**.
 - a. **Saccul**e and **utricle** (within the vestibule)
 - (1) Overview
 - (a) The saccule and utricle are saclike bodies composed of a thin sheath of connective tissue lined by **simple squamous epithelium**.
 - (b) Each gives rise to a duct; the two ducts join, forming the **endolymphatic sac**.
 - (c) They possess small, specialized regions, called **maculae**, which contain type I and type II neuroepithelial hair cells, supporting cells, and a gelatinous layer (**otolithic membrane**).
 - (2) Vestibular hair cells
 - (a) These **neuroepithelial cells** contain many mitochondria and a well-developed Golgi complex.
 - (b) They possess 50 to 100 elongated, **rigid stereocilia** (sensory microvilli) arranged in rows and a single cilium (**kinocilium**). These cilia extend from the apical surface of the hair cells into the otolithic membrane. They function in the **detection of linear acceleration**.
 - (c) **Types** of vestibular hair cells include the following:
 - (i) **Type I hair cells** (bulbar), which are almost completely surrounded by a **cup-shaped afferent nerve ending**
 - (ii) **Type II hair cells** (columnar), which make contact with **small afferent terminals** containing synaptic vesicles

- (3) Supporting cells are generally columnar and possess a round basal nucleus, many microtubules, and an extensive terminal web.
- (4) The **otolith membrane** is a **gelatinous layer** of glycoprotein that contains small calcified particles called **otoliths** or **otoconia**.
- b. Semicircular ducts** are continuous with and arise from the utricle. The three semicircular ducts are perpendicular to each other so that they can **detect angular acceleration** of the head in three-dimensional space.
 - (1) The **ampullae** are dilated regions of the semicircular ducts near their junctions with the utricle.
 - (2) Cristae ampullares
 - (a) are specialized **sensory regions** within the ampullae of the semicircular ducts.
 - (b) are similar to maculae but have a thicker, conical glycoprotein layer (**cupula**), which does not contain otoliths.
- c.** The **endolymphatic duct** ends in the expanded endolymphatic sac.
- d. Endolymphatic sac**
 - (1) The endolymphatic sac has an epithelial lining containing **electron-dense** columnar cells, which have an irregularly shaped nucleus, and **electron-lucent** columnar cells, which possess long microvilli, many pinocytotic vesicles, and vacuoles.
 - (2) It contains **phagocytic cells** (macrophages, neutrophils) in its lumen.
 - (3) Function. The endolymphatic sac may function in **resorption of endolymph**.
- e. Cochlear duct** (Figures 21.8 and 21.9)
 - (1) Overview
 - (a) The cochlear duct is a specialized diverticulum of the saccule that contains the **spiral organ of Corti**.
 - (b) It is bordered above by the **scala vestibuli** and below by the **scala tympani** of the bony cochlea. These scalae, which contain perilymph, communicate with each other at the **helicotrema** at the apex of the cochlea.
 - (2) Vestibular (Reissner) membrane

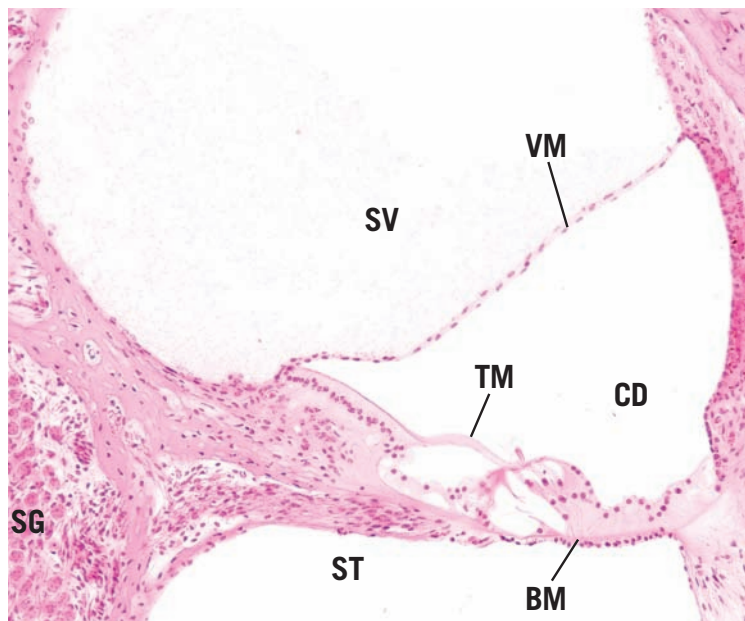

FIGURE 21.8. Light micrograph of the cochlea ($\times 132$). Note the spiral ganglion (SG), scala tympani (ST), basilar membrane (SM), scala vascularis (SV), vestibular membrane (VM), tectorial membrane (TM), and the cochlear duct (CD).

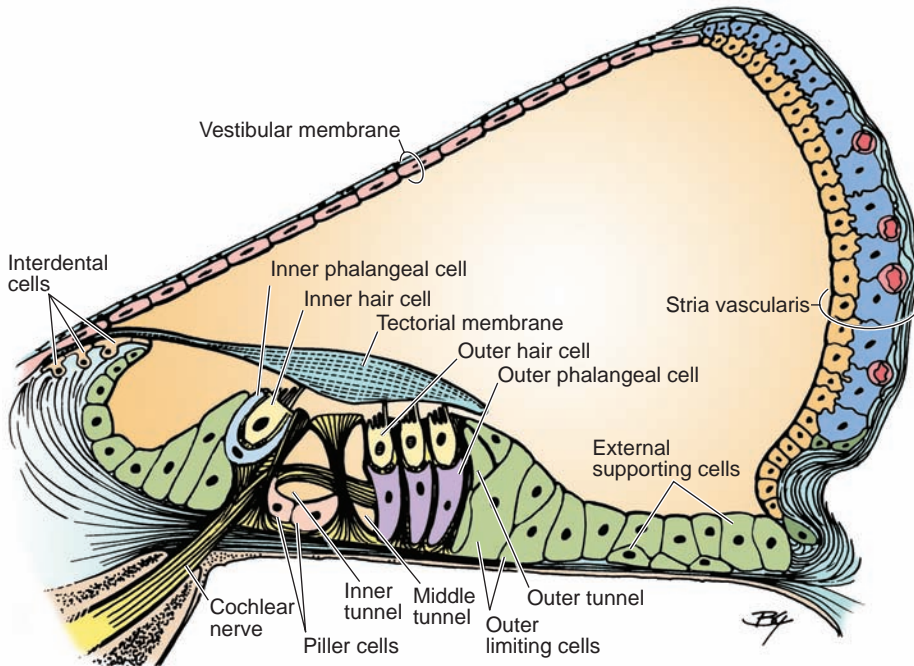

FIGURE 21.9. The cochlear duct and the spiral organ of Corti. (Adapted with permission from Dellmann HD: *Text-book of Veterinary Histology*, 4th ed. Baltimore, Williams & Wilkins, 1993, p 332.)

- (a) is composed of two layers of flattened squamous epithelium separated by an intervening basement membrane.
- (b) helps maintain the high ionic gradients between the perilymph in the scala vestibuli and the endolymph in the cochlear duct.
- (3) Stria vascularis
 - (a) is a **vascularized** pseudostratified epithelium that lines the lateral aspect of the cochlear duct.
 - (b) is composed of basal, intermediate, and marginal cells.
 - (c) may **secrete endolymph**.
- (4) Spiral prominence
 - (a) The spiral prominence is an epithelium-covered protuberance that extends the length of the cochlear duct. This epithelium is continuous with that of the stria vascularis and is reflected onto the basilar membrane, where it follows an indentation to form the **external spiral sulcus**.
 - (b) Its cells become cuboidal and continue onto the basilar membrane, where they are known as the **cells of Claudius**, which overlie the polyhedral **cells of Boettcher**.
- (5) Basilar membrane
 - (a) is a thick layer of amorphous material containing **keratinlike fibers**.
 - (b) extends from the spiral ligament to the tympanic lip of the limbus spiralis.
 - (c) has two zones: the medial **zona arcuata** and the lateral **zona pectinata**.
- (6) Tectorial membrane
 - (a) **makes contact with the processes of the hair cells**.
 - (b) is secreted by the interstitial cells of the spiral sulcus.
- (7) Spiral organ of Corti
 - (a) lies upon both parts of the basilar membrane.
 - (b) displays the **inner tunnel of Corti** and the **outer tunnel (space of Nuel)**, which communicate with each other via intercellular spaces.
 - (c) is composed of **hair cells** and various **supporting cells**.

- (8) **Hair cells** of the organ of Corti
 - (a) are **neuroepithelial cells** containing a round basal nucleus surrounded by many mitochondria.
 - (b) possess many long, **stiff stereocilia** (arranged in a W formation) on their free surfaces, as well as a **basal body** (but no kinocilium).
 - (c) are divided into two types: **Inner hair cells** are organized in a **single row** along the entire length of the cochlear duct and receive numerous afferent synaptic terminals on their basal surface. **Outer hair cells** are organized in **three or more rows** and are ensconced within a cup-shaped afferent nerve ending, where synaptic contacts are made.
 - (d) **function** in the **reception of sound** and can respond to different sound frequencies.
- (9) Inner and outer pillar cells of the organ of Corti
 - (a) are intimately associated with each other; both types rest on the basilar membrane.
 - (b) enclose and support the inner tunnel of Corti, which lies between the inner and outer pillar cells.
 - (c) possess a wide base and have elongated processes, which contain microtubules, intermediate filaments, and actin filaments.
- (10) Inner and outer phalangeal cells of the organ of Corti
 - (a) are intimately associated with the inner and outer hair cells, respectively.
 - (b) support the slender nerve fibers that form synapses with the hair cells.
- (11) Cells of Hensen and border cells of the organ of Corti delineate the inner and outer borders of the spiral organ of Corti.

CLINICAL CONSIDERATIONS

Nerve deafness

1. Nerve deafness results from a **lesion** in any of the nerves transmitting impulses from the spiral organ of Corti to the brain.
2. It may be caused by disease, exposure to drugs, or prolonged exposure to loud noises.

3. Auditory function of the inner ear

- a. Movement of the stapes at the oval window causes disturbances in the perilymph, which cause deflection of the **basilar membrane**. Oscillations set in motion at the oval window are dissipated at the secondary tympanic membrane covering the round window of the cochlea. (At a very loud concert, the amount of energy absorbed is very high, and it may take up to 72 hours for it to be dissipated. A residual humming noise may be heard for 2–3 days.)
- b. Large areas of the basilar membrane vibrate at many frequencies. However, optimal vibrations are detected at only specific areas. Sound waves of low frequency are detected farther away from the oval window.
- c. The **pillar cells** attached to the basilar membrane move laterally in response to this deflection, in turn causing a lateral shearing of the stereocilia of the sensory hair cells of the organ of Corti against the tectorial membrane.
- d. **Movement of the stereocilia** is transduced into electrical impulses that travel via the **cochlear nerve** to the brain.

4. Vestibular function of the inner ear

- a. A change in the position of the head causes a flow of the endolymph in the semicircular ducts (**circular movement**) or in the saccules and utricles (**linear movement**).
- b. Movement of the endolymph in the semicircular ducts displaces the cupula overlying the **cristae ampullares**, causing bending of the stereocilia of the sensory hair cells.
- c. Movement of the endolymph in the saccules and utricles displaces the **otoliths**. This deformation is transmitted to the **maculae** via the overlying gelatinous layer, causing bending of the stereocilia of the sensory hair cells.

- d. In both cases, **movement of the stereocilia** is transduced into **electrical impulses**, which are transmitted to the brain via **vestibular nerve fibers**.

CLINICAL CONSIDERATIONS

Ménière disease

1. **Ménière disease** is an inner ear disorder causing hearing loss, vertigo, nausea, tinnitus, and vomiting. It is related to excess fluid in the endolymphatic duct.
2. Drugs are used to treat the vertigo and nausea, but in severe cases, surgery may be required for vestibular neuroectomy.

Review Test

Directions: Each of the numbered items or incomplete statements in this section is followed by answers or by completions of the statement. Select the ONE lettered answer or completion that is BEST in each case.

1. Which of the following specialized receptors exhibits a large ovoid capsule consisting of many concentric lamellae each separated by a space containing tissue fluid?
(A) Cold receptors
(B) Pacinian corpuscles
(C) Ruffini endings
(D) Meissner corpuscles
(E) Krause end bulb
2. Aqueous humor drains from the eye by passing
(A) into the ciliary processes.
(B) from the anterior chamber into the posterior chamber.
(C) through the canal of Schlemm.
(D) into the vitreous body.
(E) through the pupil.
3. Which of the following statements is characteristic of the choroid?
(A) It is avascular.
(B) It is the posterior portion of the tunica fibrosa.
(C) It is tightly attached to the sclera.
(D) It contains many melanocytes.
(E) It is not pigmented.
4. Communication of the scala vestibuli and scala tympani occurs at the
(A) round window.
(B) oval window.
(C) helicotrema.
(D) endolymphatic sac.
(E) inner tunnel.
5. The bony ossicles of the middle ear cavity are arranged in a series bridging the tympanic cavity beginning at the tympanic membrane and ending at the
(A) endolymphatic duct.
(B) round window.
(C) helicotrema.
(D) oval window.
(E) cochlear duct.
6. Which of the following cells in the inner ear are involved in detecting movements of the head?
(A) Hair cells in the maculae
(B) Outer pillar cells
(C) Inner pillar cells
(D) Cells of Hensen
(E) Hair cells in the organ of Corti
7. Rods and cones form synapses with which of the following cells?
(A) Amacrine
(B) Bipolar
(C) Ganglion
(D) Müller
(E) Pigmented epithelium
8. Which of the following statements is characteristic of the cornea?
(A) It represents the anterior portion of the tunica vasculosa.
(B) It is composed of three layers.
(C) It forms the anterior boundary of the posterior chamber of the eye.
(D) It is devoid of nerve endings.
(E) It is the anterior transparent portion of the tunica fibrosa.

9. A patient exhibiting a high intraocular pressure in both eyes is symptomatic for

- (A) cataract.
- (B) detached retina.
- (C) glaucoma.
- (D) conjunctivitis.
- (E) presbyopia.

10. Aqueous humor is produced by

- (A) the corneal epithelium.
- (B) the canal of Schlemm.
- (C) ciliary epithelium.
- (D) conjunctiva.
- (E) ora serrata.

11. Which one of the following is related to an overabundance of fluid in the endolymphatic duct?

- (A) Glaucoma
- (B) Vertigo
- (C) Otis media
- (D) Conductive hearing loss
- (E) Nerve deafness

Answers and Explanations

1. **B.** Pacinian corpuscles are usually macroscopic. Their capsules are composed of several lamellae containing fibroblasts and collagen fibers. The lamellae are separated by sparse amounts of tissue fluid. Pacinian corpuscles respond to vibrations and pressure that distort the lamellae. Meissner corpuscles, responsible for touch, are tapered terminals at the tips of dermal papillae. Ruffini endings, which are sensitive to mechanical stresses, possess a thin connective-tissue capsule that surrounds a fluid-filled space. Cold receptors are naked nerve endings that respond to temperatures below 25°C to 30°C (see Chapter 21 II B).
2. **C.** Aqueous humor exits the eye by passing into the canal of Schlemm. The vitreous body is a refractile gel that fills the chamber of the globe posterior to the lens and is not related to the aqueous humor (see Chapter 21 III D 1).
3. **D.** The choroid is the vascular tunic of the eye that loosely adheres to the sclera of the tunica fibrosa. It contains many melanocytes, which impart dark pigment to the eye (see Chapter 21 III C 1).
4. **C.** The scala vestibuli and the scala tympani are actually one perilymphatic space separated by the cochlear duct (scala media). The scala vestibuli and tympani communicate with each other at the helicotrema (see Chapter 21 IV C 2 e).
5. **D.** The bony ossicles of the middle ear cavity articulate in a series from the tympanic membrane to the oval window (see Chapter 21 IV B).
6. **A.** Neuroepithelial hair cells in the maculae of the saccule and the utricle detect linear movement of the head. These cells are connected to the vestibular portion of the acoustic nerve (see Chapter 21 IV C 2).
7. **B.** Rods and cones synapse with bipolar cells and horizontal cells (see Chapter 21 III E 3).
8. **E.** The cornea is the transparent anterior portion of the tunica fibrosa, the outer covering of the eye; thus it forms the anterior wall of the anterior chamber of the eye. It is also rich in sensory nerve endings. The sclera is the posterior portion of the tunica fibrosa. The tunica vasculosa (middle coat) is composed of the choroid and ciliary body and the iris (see Chapter 21 III B).
9. **C.** High intraocular pressure is a symptom of glaucoma. This condition prohibits the aqueous humor from escaping from the anterior chamber of the eye via the canal of Schlemm. If it is left untreated, a gradual loss of peripheral sight occurs; over time, blindness results. People with cataract have opacity of the lens that blurs the vision. Conjunctivitis is an inflammation of the conjunctiva of the eye with severe reddening of the sclera and the conjunctival surface of the lids, perhaps with a discharge. This condition may be contagious, and if left untreated, blindness may occur (see Chapter 21 III D).
10. **C.** The ciliary epithelium that lines the ciliary processes secretes the aqueous humor into the posterior chamber of the eye between the iris and the lens. The aqueous humor then flows through the pupil and into the anterior chamber of the eye and finally leaves the anterior chamber by entering the venous system via the canal of Schlemm (see Chapter 21 III D 1).
11. **B.** An overabundance of endolymph in the endolymphatic duct causes vertigo, nausea, hearing loss, tinnitus, and vomiting, all symptoms of **Ménière disease** (see Chapter 21 IV C 4).

Comprehensive Examination

Directions: Each of the numbered items or incomplete statements in this section is followed by answers or by completions of the statement. Select the ONE lettered answer or completion that is BEST in each case.

1. Which of the following statements concerning ribonucleic acid (RNA) synthesis is true?
 - (A) RNA synthesis does not require deoxyribonucleic acid to act as a template.
 - (B) Syntheses of ribosomal RNA, messenger RNA, and transfer RNA are all catalyzed by the same RNA polymerase.
 - (C) To yield messenger ribonucleoproteins, introns are excised, whereas exons are spliced together.
 - (D) Protein moieties are removed from messenger ribonucleoproteins within the nucleolus, yielding functional messenger RNAs to exit via the nuclear pores.
 - (E) The start codon for RNA synthesis is UAG.
2. Which of the following factors is primarily responsible for causing osteoporosis in older women?
 - (A) Decreased bone formation
 - (B) Lack of physical exercise
 - (C) Diminished estrogen secretion
 - (D) Calcium deficiency
 - (E) Increased bone formation
3. Which of the following bases that make up deoxyribonucleic acid and ribonucleic acid (RNA) is unique to RNA?
 - (A) Thymine
 - (B) Adenine
 - (C) Cytosine
 - (D) Guanine
 - (E) Uracil
4. The centroacinar cells of the pancreas secrete
 - (A) an alkaline enzyme-poor fluid.
 - (B) pancreatic digestive enzymes.
 - (C) secretin.
 - (D) cholecystokinin.
 - (E) glucagon.
5. The zona fasciculata of the adrenal cortex synthesizes and secretes
 - (A) mineralocorticoids.
 - (B) glucagon.
 - (C) epinephrine.
 - (D) aldosterone.
 - (E) glucocorticoids.
6. Which of the following statements about bony joints is true?
 - (A) Long bones are generally united by synarthroses.
 - (B) Diarthroses are classified as synovial joints.
 - (C) Type A cells of the synovial membrane secrete synovial fluid.
 - (D) Type B cells of the synovial membrane are phagocytic.
 - (E) Synarthroses are usually surrounded by a two-layered capsule.
7. All of the following characteristics can be used to distinguish neutrophils and basophils histologically except one. Which one is the exception?
 - (A) Size of specific granules
 - (B) Shape of the nucleus
 - (C) Number of azurophilic granules
 - (D) The presence or absence of peroxidase
 - (E) The presence of mitochondria

8. A long-time user of chewing tobacco noticed several whitish, thick, painless patches on the lining of his cheeks. The most probable diagnosis is

- (A) aphthous ulcers.
- (B) adenocarcinoma.
- (C) keloids.
- (D) oral leukoplakia.
- (E) epidermolysis bullosa.

9. Primordial follicles of the ovary possess

- (A) a layer of cuboidal follicular cells.
- (B) an oocyte arrested in prophase of meiosis I.
- (C) an oocyte arrested in metaphase of meiosis II.
- (D) well-defined thecae interna and externa.
- (E) a thick zona pellucida.

10. All of the following statements regarding the membranous labyrinth of the inner ear are true except for one. Which is that exception?

- (A) It contains the saccule and utricle.
- (B) Maculae contain neuroepithelial cells, which possess numerous stereocilia and a single kinocilium.
- (C) Cristae ampullares in the semicircular canals detect angular acceleration of the head.
- (D) The otolithic membrane contains small calcified particles.
- (E) It contains the vestibular membrane.

11. Which of the following statements concerning euchromatin is true?

- (A) It constitutes about 90% of the chromatin.
- (B) It appears as basophilic clumps of nucleoprotein when seen under the light microscope.
- (C) It is concentrated near the periphery of the nucleus.
- (D) It is transcriptionally active.
- (E) It is transcriptionally inactive.

12. Intercalated disks function in which one of the following?

- (A) End-to-end attachments of smooth muscle cells
- (B) Intercellular movement of large proteins
- (C) Ionic coupling of cardiac muscle cells
- (D) Storage of Ca^{2+}
- (E) Release of neurotransmitters

13. Release of thyroid hormones from the follicular cells of the thyroid gland depends on thyroid-stimulating hormone (TSH). TSH stimulation involves

- (A) binding of TSH to receptors on the apical plasma membrane.
- (B) formation of apical microvilli.
- (C) exocytosis of colloid droplets.
- (D) change in cell shape from flattened to columnar.
- (E) secretion of lysosomes from the basal cell surface.

14. Which one of the following statements about the development of the tooth crown is true?

- (A) The enamel organ is derived from ectomesenchyme (neural crest).
- (B) The dental papilla is derived from the epithelium.
- (C) The four-layer enamel organ appears during the cap stage.
- (D) Dentin and enamel are formed during the appositional stage.
- (E) Cementum is formed at the same time as enamel.

15. Which one of the following statements concerning liver sinusoids is true?

- (A) Their lining includes Ito cells (fat-storing cells).
- (B) They receive bile from the hepatocytes.
- (C) They are lined by nonfenestrated endothelial cells.
- (D) The space of Disse is located between sinusoidal cells and hepatocytes.
- (E) Sinusoids convey blood from the central vein to the portal vein.

16. A young college student had nausea, vomiting, visual disorders, and muscular paralysis after eating canned tuna fish. The probable diagnosis is botulism, caused by ingestion of the *Clostridium botulinum* toxin. The physiological effect of this toxin is to

- (A) inactivate acetylcholinesterase.
- (B) bind to and thus inactivate acetylcholine receptors at myoneural junctions.
- (C) prevent release of calcium ions from the sarcoplasmic reticulum, thus inhibiting muscle contraction.
- (D) inhibit release of acetylcholine from presynaptic membranes.
- (E) inhibit hydrolysis of adenosine triphosphate during the contraction cycle.

17. Which of the following statements about nucleosomes is true?

- (A) Histones form the nucleosome core around which the double helix deoxyribonucleic acid is wound.
- (B) Nucleosomes without histones form the structural unit of the chromosome.
- (C) Nucleosomes are composed of ribonucleic acid (RNA) molecules and two copies each of four different histones.
- (D) Histone H1 forms the core of the nucleosome.
- (E) Nucleosomes are linked together with RNA.

18. A high school student complains of fatigue and a sore throat. She has swollen, tender lymph nodes and a fever. Blood test results show an increased white blood cell count with many atypical lymphocytes; the number and appearance of the erythrocytes are normal. This student is likely to have

- (A) AIDS.
- (B) pernicious anemia.
- (C) infectious mononucleosis.
- (D) Hodgkin disease.
- (E) factor VIII deficiency.

19. Which one of the following statements about the gallbladder is true?

- (A) The gallbladder dilutes bile.
- (B) Bile enters the gallbladder via the common bile duct.
- (C) Bile leaves the gallbladder via the cystic duct.
- (D) The gallbladder is lined by a simple squamous epithelium.
- (E) Secretin stimulates the wall of the gallbladder to contract, forcing bile from its lumen.

20. Which one of the following statements concerning mitochondria is true?

- (A) They change from the orthodox to the condensed form in response to the uncoupling of oxidation from phosphorylation.
- (B) They are unable to divide.
- (C) They possess the enzymes of the Krebs cycle in their cristae.
- (D) They contain elementary particles in their matrix.
- (E) They do not contain deoxyribonucleic acid.

21. Which one of the following components is present in muscular arteries but absent from elastic arteries?

- (A) Fenestrated membranes
- (B) Vasa vasorum
- (C) Factor VIII
- (D) A thick, complete internal elastic lamina
- (E) Smooth muscle cells

22. Which one of the following statements concerning the pancreas is true?

- (A) Islets of Langerhans secrete enzymes.
- (B) It possesses mucous acinar cells.
- (C) The endocrine pancreas has more β -cells than δ -cells.
- (D) Its α -cells secrete insulin.
- (E) Its δ -cells secrete amylase.

23. Which one of the following stimulates the production of hydrochloric acid in the stomach?

- (A) Somatostatin
- (B) Gastrin
- (C) Secretin
- (D) Cholecystokinin
- (E) Urogastrone

24. A deficiency or an excess of which of the following vitamins results in short stature?

- (A) Vitamin A
- (B) Vitamin C
- (C) Vitamin D
- (D) Vitamin K
- (E) Vitamin B

25. The intercellular spaces in the stratum spinosum of the epidermis contain lipid-containing sheets that are impermeable to water. This material is released from

- (A) keratohyalin granules.
- (B) Langerhans cells.
- (C) membrane-coating granules.
- (D) sebaceous glands.
- (E) melanosomes.

26. Which of the following statements concerning basophilic erythroblasts is true?

- (A) The nucleus has a fine chromatin network.
- (B) The nucleus is in the process of being extruded.
- (C) The cytoplasm contains specific granules.
- (D) The cytoplasm is pink and reveals a dense reticulum.
- (E) The nucleus is bilobed.

27. The ileum includes which of the following structures?

- (A) Rugae
- (B) Peyer patches
- (C) Brunner glands
- (D) Parietal cells
- (E) Chief cells

28. A 25-year-old woman complains about a frequently recurring painful lesion on her upper lip that exudes a clear fluid. She probably has

- (A) oral leukoplakia.
- (B) herpetic stomatitis.
- (C) aphthous ulcer.
- (D) bullous pemphigoid.
- (E) malignant melanoma.

29. Which of the following statements concerning the functions of the skin is true?

- (A) Infrared radiation, necessary for synthesis of vitamin D, is absorbed by the skin.
- (B) The skin provides no protection against desiccation.
- (C) The skin contains temperature receptors and plays a role in regulating body temperature.
- (D) Melanin is synthesized by melanocytes, which are located in the dermis.
- (E) Sunscreen with a sun protection factor rating of 15 or higher protects the skin from harmful effects caused by ultraviolet light.

30. A person with glomerulonephritis will have which of the following signs or symptoms?

- (A) Hypotonic urine
- (B) Polyuria
- (C) Proteinuria
- (D) Dehydration
- (E) Polydipsia

31. Stratified squamous keratinized epithelium is always present in the

- (A) rectum.
- (B) esophagus.
- (C) pyloric stomach.
- (D) jejunum.
- (E) anus.

32. Which of the following properties is exhibited in all three types of cartilage?

- (A) It is involved in bone formation.
- (B) It possesses type II collagen.
- (C) It possesses type I collagen.
- (D) It grows interstitially and appositionally.
- (E) It has an identifiable perichondrium.

33. Which of the following is a receptor for fine touch?

- (A) Pacinian corpuscle
- (B) Crista ampullaris
- (C) Ruffini ending
- (D) Krause end bulb
- (E) Meissner corpuscle

34. A premature infant has labored breathing, which is eventually alleviated by administration of glucocorticoids. The most probable diagnosis is

- (A) immotile cilia syndrome.
- (B) emphysema.
- (C) hyaline membrane disease.
- (D) asthma.
- (E) chronic bronchitis.

35. Which of the following statements concerning the cribriform plate is true?

- (A) It is the inner layer of the alveolar bone.
- (B) It lacks Sharpey fibers.
- (C) It is also known as the spongiosa.
- (D) It is composed of cancellous bone.
- (E) Normally it is fused with cementum

36. Which one of the following substances is synthesized in the pituitary gland?

- (A) Oxytocin
- (B) Antidiuretic hormone
- (C) Somatotropin
- (D) Neurophysin
- (E) Vasopressin

37. Which one of the following is true in breast cancer cells that involve the BRCA1 gene?

- (A) Mutated cells are unable to divide because of increased expression of the BRCA1 gene.
- (B) Mutated cells fail to reach the G1-S checkpoint.
- (C) Mutated cells have an abnormal number of endosomes.
- (D) Mutated cells lose their G2-M cell cycle checkpoint.
- (E) Mutated cells become haploid due to the interaction of the BRCA1 and p53 genes.

The following clinical consideration is the basis of questions 38 to 40.

A 42-year-old man arrives in the emergency department with a rash over much of his face, hands, and arms. He states that he was gardening and pulled out a number of weeds. On questioning the patient, the physician realized that the patient inadvertently came in contact with poison ivy.

38. Which of the following cells is responsible for the release of the pharmacological agents that caused the rash?

- (A) Diffuse neuroendocrine system cells
- (B) Myofibroblasts
- (C) Mast cells
- (D) Pericytes
- (E) Plasma cells

39. Which of the following is a secondary mediator produced by the cell in question 38?

- (A) Histamine
- (B) Chondroitin sulfate
- (C) Neutral protease
- (D) Bradykinin
- (E) Aryl sulfatase

40. Which of the following white blood cells can also participate in the reaction of this patient to poison ivy?

- (A) T cells
- (B) B cells
- (C) Neutrophils
- (D) Basophils
- (E) Eosinophils

41. A 26-year-old woman goes to the dentist because of a toothache. On examination, the dentist notes that the patient has a carious lesion that involves not only the enamel but also the dentin and the cementum of the tooth. Which of these substances cannot repair itself?

- (A) Dentin
- (B) Enamel
- (C) Cementum
- (D) Dentin and cementum
- (E) Dentin, cementum, and enamel

42. Lisa is small and thin in stature. She spends her days indoors and rarely eats dairy products. When she became pregnant at 25 years of age, she had severe lower back and leg pain and tenderness when pressure was applied over bony regions of her body. Radiographs revealed excessive amounts of poorly mineralized osteoid in both femurs. Beneficial treatment of her condition involved high doses of vitamin D, calcium, and phosphorus, a regimen that continued after successful delivery of her baby. Which of the following describes Lisa's disease?

- (A) Osteogenesis imperfecta
- (B) Osteoporosis
- (C) Osteomalacia
- (D) Osteopetrosis
- (E) Osteopenia

43. Michael had visual problems within a day after being hit in the head with a ball during a soccer game. He saw large floaters and **noticed** that a dark film was blocking part of the vision in his right eye. An examination by an ophthalmologist revealed that he had a **detached** retina, and emergency surgery was done to save the vision in that eye. Which of the following retinal layers were separated from **one** another to cause Michael's condition?

- (A) Layer 1 from layer 2
- (B) Layer 2 from layer 3
- (C) Layer 3 from layer 4
- (D) Layer 5 from layer 6
- (E) Layer 6 from layer 7

44. Blood coagulation entails a cascade of reactions that occur in two interrelated pathways, the extrinsic and intrinsic. All of the following are associated with the intrinsic pathway of blood coagulation *except*

- (A) conversion of fibrinogen to fibrin.
- (B) platelet aggregation.
- (C) release of tissue thromboplastin.
- (D) von Willebrand factor.
- (E) calcium.

45. A scientist spent a summer in a remote region of Africa, where he studied exotic plants. On returning to the United States, he developed a cough and fever that would not go away. Laboratory tests revealed that he had contracted a roundworm, *Ascaris lumbricoides*. Which of the following cells would be expected to be significantly elevated in a differential count of his blood?

- (A) Erythrocytes
- (B) Lymphocytes
- (C) Monocytes
- (D) Eosinophils
- (E) Neutrophils

46. A 45-year-old musician who played guitar for 26 years in a rock band noticed he was having difficulty hearing. An otolaryngologist confirmed his loss of hearing and associated it with prolonged exposure to loud sounds. Which of the following structures would show degenerative changes that would account for this man's hearing loss?

- (A) The epithelium lining the inner portion of the tympanic membrane
- (B) Hair cells in the ampullae of the semicircular ducts
- (C) The auditory (eustachian) tube extending to the middle ear cavity
- (D) Hair cells of the organ of Corti
- (E) Ossicles in the middle ear

47. Which of the following is a protein circulating in the blood that functions in wound healing?

- (A) Chondronectin
- (B) Plasma fibronectin
- (C) Osteonectin
- (D) Matrix fibronectin
- (E) Laminin

48. Which of the following is an adhesive glycoprotein that forms fibrils in the extracellular matrix?

- (A) Chondronectin
- (B) Plasma fibronectin
- (C) Osteonectin
- (D) Matrix fibronectin
- (E) Laminin

49. Which of the following is a multifunctional protein that attaches chondrocytes to type II collagen?

- (A) Laminin
- (B) Plasma fibronectin
- (C) Osteonectin
- (D) Matrix fibronectin
- (E) Chondronectin

50. Which of the following cells in the connective tissue is an antibody-manufacturing cell?

- (A) Pericytes
- (B) Macrophages
- (C) T lymphocytes
- (D) Plasma cells
- (E) Mast cells

51. Principal phagocytes of connective tissue are the

- (A) pericytes.
- (B) macrophages.
- (C) T lymphocytes.
- (D) plasma cells.
- (E) mast cells.

52. Cells in the connective tissue that can bind immunoglobulin E antibodies and mediate immediate hypersensitivity reactions are

- (A) pericytes.
- (B) macrophages.
- (C) T lymphocytes.
- (D) plasma cells.
- (E) mast cells.

53. Connective tissue cells responsible for initiating cell-mediated immune responses are

- (A) pericytes.
- (B) macrophages.
- (C) T lymphocytes.
- (D) plasma cells.
- (E) mast cells.

54. Pluripotential cells located primarily along capillaries in the connective tissue are

- (A) pericytes.
- (B) macrophages.
- (C) T lymphocytes.
- (D) plasma cells.
- (E) mast cells.

- 55.** Which of the following functions in activation of secondary messenger systems?
- (A) Phospholipid
 - (B) Glycocalyx
 - (C) Carrier protein
 - (D) Band 3 protein
 - (E) G protein
- 56.** Which of the following is primarily responsible for establishing the potential difference across the plasma membrane?
- (A) K^+ leak channel
 - (B) Glycocalyx
 - (C) Carrier protein
 - (D) Band 3 protein
 - (E) G protein
- 57.** Which of the following is an amphipathic molecule?
- (A) Phospholipid
 - (B) Glycocalyx
 - (C) Carrier protein
 - (D) Band 3 protein
 - (E) G protein
- 58.** Which of the following is a carbohydrate-containing covering associated with the outer leaflet of the plasma membrane?
- (A) Phospholipid
 - (B) Glycocalyx
 - (C) Carrier protein
 - (D) Band 3 protein
 - (E) G protein
- 59.** Which of the following functions in antiport transport?
- (A) Phospholipid
 - (B) Glycocalyx
 - (C) Carrier protein
 - (D) Band 3 protein
 - (E) G protein
- 60.** Which of the following is a surface marker on T killer cells (CTL)?
- (A) CD4
 - (B) CD8
 - (C) Interleukin 1
 - (D) Interleukin 2
 - (E) Perforin
- 61.** Which of the following is a surface marker on T helper cells?
- (A) CD4
 - (B) CD8
 - (C) Interleukin 1
 - (D) Interleukin 2
 - (E) Perforin
- 62.** Which of the following mediates lysis of tumor cells?
- (A) CD4
 - (B) CD8
 - (C) Interleukin 1
 - (D) Interleukin 2
 - (E) Perforin
- 63.** Which of the following is released by macrophages and stimulates activated T helper cells?
- (A) CD4
 - (B) CD8
 - (C) Interleukin 1
 - (D) Interleukin 2
 - (E) Interferon- γ
- 64.** Which of the following stimulates activation of natural killer cells?
- (A) CD4
 - (B) Interferon- γ
 - (C) Interleukin 1
 - (D) Interleukin 2
 - (E) Perforin
- 65.** Identify the cells that replicate their deoxyribonucleic acid during the S phase of the cell cycle and undergo meiosis.
- (A) Sertoli cells
 - (B) Primary spermatocytes
 - (C) Secondary spermatocytes
 - (D) Interstitial cells of Leydig
 - (E) Spermatids
- 66.** Identify the cells that form a temporary cylinder of microtubules called the manchette.
- (A) Sertoli cells
 - (B) Primary spermatocytes
 - (C) Secondary spermatocytes
 - (D) Interstitial cells of Leydig
 - (E) Spermatids

67. Identify the cells that possess receptors for luteinizing hormone (LH) and produce testosterone in response to binding of LH.

- (A) Sertoli cells
- (B) Primary spermatocytes
- (C) Secondary spermatocytes
- (D) Interstitial cells of Leydig
- (E) Spermatids

68. Identify the cells that are responsible for formation of the blood-testis barrier.

- (A) Sertoli cells
- (B) Primary spermatocytes
- (C) Secondary spermatocytes
- (D) Interstitial cells of Leydig
- (E) Spermatids

69. Identify the cells that synthesize androgen-binding protein when stimulated by follicle-stimulating hormone.

- (A) Sertoli cells
- (B) Primary spermatocytes
- (C) Secondary spermatocytes
- (D) Interstitial cells of Leydig
- (E) Spermatids

70. Which of the following organelles possesses mixed-function oxidases that detoxify phenobarbital and other drugs?

- (A) Rough endoplasmic reticulum
- (B) Smooth endoplasmic reticulum
- (C) Mitochondrion
- (D) Annulate lamella
- (E) Lysosome

71. Which of the following organelles contains ribophorins?

- (A) Rough endoplasmic reticulum
- (B) Smooth endoplasmic reticulum
- (C) Mitochondrion
- (D) Polyribosome
- (E) Lysosome

72. Which of the following is the site where degradation of foreign material ingested by the cell takes place?

- (A) Rough endoplasmic reticulum
- (B) Smooth endoplasmic reticulum
- (C) Mitochondrion
- (D) Annulate lamellae
- (E) Lysosome

73. Which of the following organelles contains adenosine triphosphate synthase?

- (A) Rough endoplasmic reticulum
- (B) Smooth endoplasmic reticulum
- (C) Mitochondrion
- (D) Annulate lamellae
- (E) Lysosome

74. Which of the following stimulates secretion of pepsinogen?

- (A) Gastrin
- (B) Somatostatin
- (C) Motilin
- (D) Pepsinogen
- (E) Lysozyme

75. Which of the following is produced by Brunner glands and inhibits hydrochloric acid secretion by parietal cells?

- (A) Gastrin
- (B) Somatostatin
- (C) Urogastrone
- (D) Pepsinogen
- (E) Lysozyme

76. Which of the following functions as an antibacterial agent?

- (A) Gastrin
- (B) Somatostatin
- (C) Motilin
- (D) Pepsinogen
- (E) Lysozyme

77. Which of the following stimulates contraction of smooth muscle in the wall of the digestive tract?

- (A) Gastrin
- (B) Somatostatin
- (C) Motilin
- (D) Pepsinogen
- (E) Lysozyme

78. Which of the following inhibits secretion by nearby enteroendocrine cells?

- (A) Gastrin
- (B) Somatostatin
- (C) Motilin
- (D) Pepsinogen
- (E) Lysozyme

- 79.** Which of the following is involved in forming cross-links between adjacent tropocollagen molecules?
- (A) Lysine
 - (B) Desmosine
 - (C) Hydroxyproline
 - (D) Arginine
 - (E) Proline
- 80.** Which of the following cross-links elastin molecules to form an extensive network?
- (A) Lysine
 - (B) Fibrillin
 - (C) Hydroxyproline
 - (D) Arginine
 - (E) Proline
- 81.** Inadequate amounts of iodine in the diet leads to which one of the following conditions?
- (A) Simple goiter
 - (B) Exophthalmic goiter
 - (C) Graves disease
 - (D) Addison disease
 - (E) Hyperparathyroidism
- 82.** Which of the following conditions is associated with the destruction of the adrenal cortex?
- (A) Simple goiter
 - (B) Exophthalmic goiter
 - (C) Graves disease
 - (D) Addison disease
 - (E) Hyperparathyroidism
- 83.** Which of the following hydrolyzes adenosine triphosphate?
- (A) Troponin C
 - (B) Globular head (S1 fragment) of myosin
 - (C) Myoglobin
 - (D) Actin
 - (E) Tropomodulin
- 84.** Which of the following binds oxygen?
- (A) Troponin C
 - (B) Globular head (S1 fragment) of myosin
 - (C) Myoglobin
 - (D) Actin
 - (E) Tropomodulin
- 85.** Which of the following binds Ca^{2+} ?
- (A) Troponin C
 - (B) Globular head (S1 fragment) of myosin
 - (C) Myoglobin
 - (D) Actin
 - (E) Tropomodulin
- 86.** Which of the following is a rare form of skin cancer that may be fatal?
- (A) Epidermolysis bullosa
 - (B) Basal cell carcinoma
 - (C) Malignant melanoma
 - (D) Psoriasis
 - (E) Warts
- 87.** Which of the following is a hereditary skin disease characterized by blister formation after minor trauma?
- (A) Epidermolysis bullosa
 - (B) Basal cell carcinoma
 - (C) Malignant melanoma
 - (D) Psoriasis
 - (E) Warts
- 88.** Which of the following regions of the respiratory system would concern a patient with an adenoid?
- (A) Trachea
 - (B) Nasopharynx
 - (C) Terminal bronchiole
 - (D) Alveolar duct
 - (E) Intrapulmonary bronchi
- 89.** Which of the following possesses C-shaped rings of hyaline cartilage?
- (A) Trachea
 - (B) Nasopharynx
 - (C) Terminal bronchiole
 - (D) Alveolar duct
 - (E) Intrapulmonary bronchi
- 90.** Which of the following contains smooth muscle at the openings into alveoli?
- (A) Trachea
 - (B) Nasopharynx
 - (C) Terminal bronchiole
 - (D) Alveolar duct
 - (E) Intrapulmonary bronchi

91. Which of the following is lined by an epithelium containing ciliated cells and Clara cells?

- (A) Trachea
- (B) Nasopharynx
- (C) Terminal bronchiole
- (D) Alveolar duct
- (E) Intrapulmonary bronchi

92. Which of the following is associated with rupture of the oviduct and hemorrhaging into the peritoneal cavity?

- (A) Endometriosis
- (B) Cervical cancer
- (C) Ectopic tubal pregnancy
- (D) Breast cancer
- (E) Teratomas

93. Which of the following may be classified as lobular carcinoma?

- (A) Endometriosis
- (B) Cervical cancer
- (C) Ectopic tubal pregnancy
- (D) Breast cancer
- (E) Teratomas

94. Which of the following may be detected by a Papanicolaou smear?

- (A) Endometriosis
- (B) Cervical cancer
- (C) Ectopic tubal pregnancy
- (D) Breast cancer
- (E) Teratomas

95. Which of the following commonly results in hemorrhaging into the peritoneal cavity dependent on the stage of the menstrual cycle?

- (A) Endometriosis
- (B) Cervical cancer
- (C) Ectopic tubal pregnancy
- (D) Breast cancer
- (E) Teratomas

96. Which of the following facilitates the absorption of vitamin B₁₂?

- (A) Pepsin
- (B) Enzyme associated with the glycocalyx of the intestinal striated border
- (C) Lipase
- (D) Chylomicron
- (E) Gastric intrinsic factor

97. Which of the following functions in the digestion of carbohydrates?

- (A) Pepsin
- (B) Enzyme associated with the glycocalyx of the intestinal striated border
- (C) Lipase
- (D) Chylomicron
- (E) Gastric intrinsic factor

98. Which of the following functions in the digestion of proteins?

- (A) Pepsin
- (B) Enzyme associated with the glycocalyx of the intestinal striated border
- (C) Lipase
- (D) Chylomicron
- (E) Gastric intrinsic factor

99. Which of the following functions in the transport of triglycerides into lacteals?

- (A) Pepsin
- (B) Enzyme associated with the glycocalyx of the intestinal striated border
- (C) Lipase
- (D) Chylomicron
- (E) Gastric intrinsic factor

100. Which of the following is manufactured and released by parietal cells?

- (A) Pepsin
- (B) Enzyme associated with the glycocalyx of the intestinal striated border
- (C) Lipase
- (D) Chylomicron
- (E) Gastric intrinsic factor

Answers and Explanations

1. **C.** To yield messenger ribonucleoproteins (mRNPs), introns are excised, whereas exons are spliced together. Deoxyribonucleic acid does act as the template for the synthesis of ribonucleic acid (RNA). Three RNA polymerases (I, II, and III) are needed to synthesize ribosomal RNA, messenger RNA, and transfer RNA, respectively. Protein moieties are removed from the mRNPs as they leave the nucleus to yield functional mRNAs outside the nucleus. (See Chapter 2 VIII A.)
2. **C.** The most common cause of osteoporosis in older women is diminished estrogen secretion. (See Chapter 7 II J Clinical Consideration.)
3. **E.** Although adenine, cytosine, and guanine are found in both deoxyribonucleic acid (DNA) and ribonucleic acid (RNA), uracil is found only in RNA. Uracil substitutes for the base thymine in DNA. (See Chapter 2 VIII.)
4. **A.** Pancreatic centroacinar cells form the initial segment of the intercalated duct and are part of the exocrine pancreas. They secrete an enzyme-poor alkaline fluid when stimulated by secretin. Pancreatic digestive enzymes are synthesized by the acinar cells of the exocrine pancreas; their release is stimulated by cholecystokinin. Glucagon is produced in the endocrine pancreas (islets of Langerhans). (See Chapter 17 III A 2.)
5. **E.** The zona fasciculata, the largest region of the adrenal cortex, produces glucocorticoids (cortisol and corticosterone). The zona glomerulosa produces mineralocorticoids, primarily aldosterone. Epinephrine is produced in the adrenal medulla. Glucagon is produced in the pancreas, not in the adrenal gland. (See Chapter 13 VI A 2.)
6. **B.** Diarthroses, the type of joint connecting two long bones, are classified as synovial joints, which are surrounded by a two-layered capsule housing a synovial membrane. Type A cells of the synovial membrane are phagocytic, whereas type B cells secrete the synovial fluid. Synarthrosis joints are those found joining the bones of the skull, which are immovable. (See Chapter 7 III B.)
7. **E.** Neutrophils have a nucleus with three or four lobes, many azurophilic granules, and small specific granules that lack peroxidase. In contrast, basophils have an S-shaped nucleus, few azurophilic granules, and large specific granules that contain peroxidase. Both neutrophils and basophils possess mitochondria. (See Table 10.2.)
8. **D.** Oral leukoplakia, which results from epithelial hyperkeratosis, is usually of unknown etiology but often is associated with the use of chewing tobacco. Although the characteristic painless lesions are benign, they may transform into squamous cell carcinoma. Aphthous ulcers are painful lesions of the oral mucosa that are surrounded by a red border. Adenocarcinoma is a form of cancer arising in glandular tissue. Keloids are swellings in the skin that arise from increased collagen formation in hyperplastic scar tissue. Epidermolysis bullosa is a group of hereditary skin diseases characterized by blister formation after minor trauma. (See Chapter 16 II.)
9. **B.** A primordial follicle is composed of a flattened layer of follicular cells surrounding a primary oocyte, which is arrested in prophase of meiosis I. Well-defined thecal layers and a thick zona pellucida are found in growing follicles. A graafian (mature) follicle possesses a secondary oocyte, which becomes arrested in metaphase of meiosis II just before ovulation. (See Chapter 19 II B 1.)
10. **E.** The first four statements are true. Linear acceleration of the head is detected by the neuroepithelial hair cells of the maculae, which are specialized regions of the saccule and utricle. However, the vestibular membrane is a part of the organ of Corti. (See Chapter 21 IV C 2.)

11. **D.** Euchromatin, the transcriptionally active form of chromatin, represents only about 10% of the chromatin. In the light microscope, it appears as a light-staining, dispersed region of the nucleus. (See Chapter 2 V 2.)
12. **C.** Large protein molecules cannot move across intercalated disks (the steplike junctional complexes present in cardiac, not smooth, muscle). These junctional structures possess three specializations: desmosomes, which provide end-to-end attachment of cardiac muscle cells; fascia adherentes, to which the thin myofilaments attach; and gap junctions, which permit intercellular movement of small molecules and ions (ionic coupling). (See Chapter 8 V B 6.)
13. **D.** Flattened squamous cells are characteristic of an unstimulated, inactive thyroid gland. Thyroid-stimulating hormone (TSH) binds to G protein-linked receptors on the basal surface of follicular cells. Under TSH stimulation, thyroid follicular cells become columnar and form pseudopods, which engulf colloid. Lysosomal enzymes split thyroxine and triiodothyronine from thyroglobulin; the hormones are then released basally. (See Chapter 13 IV B 2.)
14. **D.** The enamel organ is epithelially derived, whereas the dental papilla comes from ectomesenchyme. The bell, not the cap, stage of odontogenesis is characterized by possessing a fourth layer in its enamel organ. Formation of dentin and enamel occurs during the appositional stage of tooth development. Cementum is located on the root and is formed only after the crown is complete and enamel ceases to be elaborated. (See Chapter 16 II C 3.)
15. **D.** Liver sinusoids convey blood to the central vein. Their endothelial cells are fenestrated, and material from the sinusoids may enter the space of Disse through the fenestrae, where it may be endocytosed by hepatocytes. The space of Disse houses Ito cells (fat-storing cells). Because bile is the exocrine secretion of hepatocytes, it does not enter the sinusoids. (See Chapter 17 IV B 2.)
16. **D.** The toxin from *Clostridium botulinum* inhibits the release of acetylcholine, the neurotransmitter at myoneural junctions. As a result, motor nerve impulses cannot be transmitted across the junction, and muscle cells are not stimulated to contract. (See Chapter 8 IV 2 Clinical Considerations.)
17. **A.** The nucleosome, the structural unit of chromatin packing, does not contain ribonucleic acid. In extended chromatin, two copies each of histones H2A, H2B, H3, and H4 form the nucleosome core around which a deoxyribonucleic acid molecule is wound. Condensed chromatin contains additional histones (H1), which bind to nucleosomes, forming the condensed 30-nm chromatin fiber. (See Chapter 2 VI A.)
18. **C.** Only infectious mononucleosis is characterized by all of the signs and symptoms indicated. AIDS is associated with a decreased lymphocyte count, particularly of T helper cells. Pernicious anemia is associated with a decreased red blood cell count. Hodgkin disease is associated with fatigue and enlarged lymph nodes, but the nodes are not painful, and the presence of Reed–Sternberg cells is diagnostic of this disease. Factor VIII deficiency, a coagulation disorder, is not associated with any of these signs and symptoms. (See Chapter 10 II B 2 Clinical Considerations.)
19. **C.** The gallbladder, which concentrates and stores bile, is lined by a simple columnar epithelium. Cholecystikinin stimulates contraction of the gallbladder wall, forcing bile from the lumen into the cystic duct; this joins the common hepatic duct to form the common bile duct, which delivers bile to the duodenum. (See Chapter 17 III A 2.)
20. **A.** Uncoupling of oxidation from phosphorylation induces mitochondria to change from the orthodox to the condensed form. Condensed mitochondria are often present in brown fat cells, which produce heat rather than adenosine triphosphate. Mitochondria possess circular deoxyribonucleic acid, and they reproduce (divide) by fission. (See Chapter 3 II 6 e.)

21. **D.** Muscular (distributing) arteries have a thick, complete internal elastic lamina in the tunica intima, whereas elastic (conducting) arteries have an incomplete internal elastic lamina. Both types of arteries have vasa vasorum, factor VIII, and smooth muscle cells in their walls. Muscular arteries possess numerous layers of muscle cells in the tunica media, but elastic arteries do not. Only elastic arteries possess fenestrated (elastic) membranes in the tunica media, in which smooth muscle cells are dispersed. (See Chapter 11 I B 1 b.)
22. **C.** In the endocrine pancreas, β -cells account for about 70% of the secretory cells; α -cells about 20%; and δ -cells less than 5%. Polypeptide hormones are synthesized by and released from the islets of Langerhans (endocrine pancreas). The exocrine pancreas possesses serous (not mucous) acinar cells. Insulin is produced by β -cells. (See Chapter 17 III B 3.)
23. **B.** Somatostatin and urogastrone both inhibit the production of hydrochloric acid, whereas gastrin enhances it. Secretin and cholecystokinin act on the pancreas to facilitate secretion of buffer and pancreatic enzymes, respectively. (See Chapter 16 III B 2.)
24. **A.** A deficiency of vitamin A inhibits bone formation and growth, whereas an excess stimulates ossification of the epiphyseal plates, thus leading to premature closure of the plates. Both conditions result in short stature. A deficiency of vitamin D reduces calcium absorption from the small intestine and results in soft bones, whereas an excess of vitamin D stimulates bone resorption. A deficiency of vitamin C results in poor bone growth and fracture repair. Vitamin K plays no role in bone formation. (See Chapter 7 II I.)
25. **C.** Membrane-coating granules are present in keratinocytes in the stratum spinosum (and stratum granulosum). The contents of these granules are released into the intercellular spaces to help waterproof the skin. Keratinocytes in the stratum granulosum also possess keratohyalin granules; these contain proteins that bind keratin filaments together. (See Chapter 14 II B 2.)
26. **A.** The nucleus of erythroblasts is not in the process of being extruded and is round with a very fine chromatin network. The cytoplasm is blue and possesses no granules. (See Chapter 10 VI C.)
27. **B.** The ileum includes Peyer patches. Rugae, parietal cells, and chief cells are located in the stomach. Brunner glands are present in the submucosa of the duodenum. (See Table 16.1.)
28. **B.** Herpetic stomatitis is characterized by painful fever blisters on the lips or near the nostrils. These blisters exude a clear fluid. Aphthous ulcers (canker sores) do not exude fluid. Bullous pemphigoid is an autoimmune disease marked by chronic generalized blisters in the skin. (See Chapter 16 II B Clinical Considerations.)
29. **C.** The skin, which consists of the epidermis and dermis, is important in the regulation of body temperature and contains temperature receptors in the dermis. Ultraviolet (not infrared) radiation absorbed by the skin is necessary for the synthesis of vitamin D. Protection against desiccation is provided by the contents of the membrane-coating granules of the epidermis. Melanocytes are located in the deepest layer of the epidermis (stratum basale). Sunscreen with sun protection factor rating of 15 or higher offers no protection against ultraviolet light of longer wavelengths, that is, in the UVA spectrum. (See Chapter 14 I E.)
30. **C.** Patients with glomerulonephritis excrete protein in their urine. All of the other symptoms are characteristic of patients with diabetes insipidus, who are incapable of producing adequate amounts of antidiuretic hormone and therefore have polyuria (large volume of hypotonic urine production), polydipsia, and dehydration. (See Chapter 18 III A Clinical Considerations.)
31. **E.** The anus is lined by stratified squamous keratinized epithelium. The rectum, jejunum, and pyloric stomach are lined by simple columnar epithelium. The esophagus is lined by stratified squamous (nonkeratinized) epithelium. (See Chapter 16 III D 4.)

- 32. D.** Hyaline cartilage, elastic cartilage, and fibrocartilage all exhibit both interstitial and appositional growth. Hyaline cartilage and elastic cartilage have type II collagen in their matrix and are surrounded by a perichondrium, whereas fibrocartilage has type I collagen and lacks an identifiable perichondrium. Only hyaline cartilage is involved in endochondral bone formation. (See Chapter 7 I A, B, C.)
- 33. E.** Meissner corpuscles, in the papillary layer of the dermis, are fine touch receptors. Pacinian corpuscles perceive pressure, touch, and vibration; they are located in the dermis, hypodermis, and connective tissue of mesenteries and joints. Cristae ampullares are special regions of the semicircular canals that detect circular movements of the head. Ruffini endings, in the dermis and joints, function in pressure and touch perception. Krause end bulbs are cold and pressure receptors in the dermis. (See Chapter 14 III A.)
- 34. C.** Hyaline membrane disease, which results from inadequate amounts of pulmonary surfactant, is characterized by labored breathing and typically is observed in premature infants. Glucocorticoids stimulate synthesis of surfactant and can correct the condition. (See Chapter 15 VIII D Clinical Considerations.)
- 35. A.** The cribriform plate, the inner layer of the alveolar bone, is composed of compact bone. It is attached to the principal fiber groups of the periodontal ligament via Sharpey fibers. The outer layer of the alveolar bone is the cortical plate. The spongiosa is the region of cancellous (spongy) bone enclosed between the cortical and cribriform plates. (See Chapter 16 II D 3.)
- 36. C.** Somatotropin (growth hormone) is synthesized by cells called somatotrophs, which are acidophils located in the pars distalis of the anterior lobe of the pituitary gland. Oxytocin and antidiuretic hormone (also called vasopressin) are produced in the hypothalamus and transported to the pars nervosa of the pituitary. Neurophysin, a binding protein, aids in this transport. (See Chapter 13 III A 1 a.)
- 37. D.** Mutations in the BRCA1 gene, a breast tumor suppressor gene, are the major cause of breast cancer. In most breast cancers involving this gene, deoxyribonucleic acid synthesis proceeds, indicating that the G1-S checkpoint is not affected; however, the mutated cells cannot control the transition between G2 and M. Moreover, the mutated cells had abnormal centrosome numbers and their nuclear division did not proceed normally, leading to aneuploidy and genetic instability of the daughter cells. (See Chapter 19 X C Clinical Considerations.)
- 38. C.** The patient has an immediate (type I) hypersensitivity reaction. The cells responsible for releasing the primary and secondary mediators are the mast cells. (See Chapter 6 III D.)
- 39. D.** Bradykinins are the only listed pharmacological agents that are produced via the arachidonic acid pathway. All of the others are primary mediators because they are stored in the storage granules of mast cells. (See Chapter 6 III D.)
- 40. D.** Basophils are very similar in function to mast cells. They also participate in the immediate (type I) hypersensitivity reaction. (See Chapter 6 III H 3.)
- 41. B.** The only hard tissue of the tooth that cannot be repaired by the body is enamel because ameloblasts, the cells that manufacture enamel, are eliminated as the tooth emerges into the oral cavity. (See Chapter 16 II C 2.)
- 42. C.** Osteomalacia, or adult rickets, is Lisa's disorder. It is characterized by a failure of newly formed osteoid to calcify because there is a lack of calcium, vitamin D, and phosphorus. The bones gradually soften and bend, and pain accompanies the condition, which often becomes severe during pregnancy as the fetus removes calcium from the mother's body. Osteogenesis imperfecta is a genetic condition affecting the synthesis of type I collagen in the bone matrix and results in extreme bone fragility and breakage. Osteoporosis is a disease characterized by low bone mineral density and structural deterioration, making bone more susceptible to fracture, and osteopenia is reduced bone mass caused by inadequate osteoid synthesis. Osteopetrosis is the excessive formation of bone, which obliterates the marrow cavities and thus impairs the formation of blood cells. (See Chapter 7 II I Clinical Consideration.)

- 43. **A.** The pigmented epithelium (layer 1) was separated from the layer of rods and cones (layer 2), which make up the light-sensitive part of the neural retina. (See Chapter 21 III E Clinical Consideration.)
- 44. **C.** The extrinsic pathway is initiated by the release of tissue thromboplastin after trauma to extravascular tissue. Platelet aggregation is promoted by von Willebrand factor, which is associated with the intrinsic pathway only. Calcium is required in both pathways, and the final reaction—the conversion of fibrinogen to fibrin—is the same in both. (See Chapter 10 III D 1.)
- 45. **D.** Eosinophils are increased in parasitic infections and allergic reactions. Both eosinophils and basophils have receptors for immunoglobulin E, which seems to be important in the destruction of parasites. Both neutrophils and monocytes lack immunoglobulin E receptors. (See Table 10.2.)
- 46. **D.** The inner ear is where sound waves are transduced into nerve impulses that convey auditory information to the brain, and the hair cells of the organ of Corti play a key role in this process. Sound waves are initially received by the outer ear and transmitted via the tympanic membrane (eardrum) to the middle ear, where ossicles transmit the vibrations to the inner ear. The inner ear has an auditory system for hearing (the organ of Corti) and a vestibular system of semicircular ducts that control equilibrium and spatial orientation. (See Chapter 21 IV C e 8.)
- 47. **B.** Plasma fibronectin functions in wound healing, blood clotting, and phagocytosis of material from the blood. (See Chapter 4 II C 1.)
- 48. **D.** Matrix fibronectin mediates cell adhesion to the extracellular matrix by binding to fibronectin receptors on the plasma membrane. (See Chapter 4 II C 1.)
- 49. **E.** Chondronectin has binding sites for type II collagen, proteoglycans, and chondrocyte cell-surface receptors. (See Chapter 4 II C 5.)
- 50. **D.** Plasma cells, which arise from antigen-activated B lymphocytes, produce antibodies and thus are directly responsible for humoral-mediated immunity. (See Chapter 6 III G.)
- 51. **B.** Macrophages, the principal phagocytes of connective tissue, remove large particulate matter and assist in the immune response by acting as antigen-presenting cells. (See Chapter 6 III E.)
- 52. **E.** Mast cells (and basophils) have receptors for immunoglobulin E antibodies on their surface. These cells release histamine, heparin, leukotriene C (slow-reacting substance of anaphylaxis), and eosinophil chemotactic factor, which have effects that constitute immediate hypersensitivity reactions. (See Chapter 6 III D.)
- 53. **C.** T lymphocytes initiate cell-mediated immune responses. (See Chapter 6 III E)
- 54. **A.** Pericytes are smaller than fibroblasts and are located along capillaries. When necessary, they assume the pluripotential role of embryonic mesenchymal cells. (See Chapter 6 III B.)
- 55. **E.** G proteins are membrane proteins that are linked to certain cell surface receptors. Upon binding of a signaling molecule to the receptor, the G protein functions as a signal transducer by activating a secondary messenger system that leads to a cellular response. (See Chapter 1 IV B 2 c.)
- 56. **A.** K^+ leak channels are ion channels that are responsible for establishing a potential difference across the plasma membrane. (See Chapter 1 III C 1.)
- 57. **A.** The term “amphipathic” refers to molecules, such as phospholipids, that possess both hydrophobic (nonpolar) and hydrophilic (polar) properties. The plasma membrane contains two phospholipid layers (leaflets) with the hydrophobic tails of the molecules projecting into the interior of the membrane and the hydrophilic heads facing outward. (See Chapter 1 II A 2.)

58. **B.** The glycocalyx (cell coat) is associated with the outer leaflet of the plasma membrane. It is composed primarily of proteoglycans, which possess polysaccharide side chains. (See Chapter 1 II C 1.)
59. **C.** Membrane carrier proteins are highly folded transmembrane proteins that undergo reversible conformational alterations, resulting in transport of specific molecules across the membrane. The $\text{Na}^+ - \text{K}^+$ pump is a carrier protein that mediates antiport transport, the transport of two molecules concurrently in opposite directions. (See Chapter 1 II B 1.)
60. **B.** T killer cells (cytotoxic T lymphocytes) have CD8 marker molecules on their surfaces. (See Chapter 12 II B 3.)
61. **A.** T helper cells have CD4 marker molecules on their surfaces. (See Chapter 12 II B 3.)
62. **E.** Perforin, which is released by cytotoxic T cells, mediates lysis of tumor cells and virus-infected cells. (See Chapter 12 II B 3.)
63. **C.** Interleukin 1, which is produced by macrophages, stimulates activated T helper cells. In turn, activated T helper cells produce interleukin 2 and other cytokines involved in the immune response. (See Chapter 12 II E 2.)
64. **B.** Interferon- γ (macrophage-activating factor) stimulates activation of natural killer cells and macrophages, thereby increasing their cytotoxic and/or phagocytic activity. (See Chapter 12 II D 3.)
65. **B.** Primary spermatocytes undergo the first meiotic division following deoxyribonucleic acid replication in the S phase. The resulting secondary spermatocytes undergo the second meiotic division, without an intervening S phase, forming spermatids. (See Chapter 20 II D 4 b.)
66. **E.** During spermiogenesis, the manchette is formed. This temporary structure aids in elongation of the spermatid. (See Chapter 20 II D 5 c.)
67. **D.** Interstitial cells of Leydig produce testosterone when they are stimulated by luteinizing hormone. (See Chapter 20 II C 4.)
68. **A.** Sertoli cells are columnar cells that extend from the basal lamina to the lumen of the seminiferous tubules. Adjacent Sertoli cells form basal tight junctions, which are responsible for the blood-testis barrier, thus protecting the developing sperm cells from autoimmune reactions. (See Chapter 20 II D 2.)
69. **A.** Sertoli cells produce androgen-binding protein, which binds testosterone and maintains it at a high level in the seminiferous tubules. (See Chapter 20 II D 2.)
70. **B.** Smooth endoplasmic reticulum possesses mixed-function oxidases that detoxify phenobarbital and certain other drugs. (See Chapter 3 II 4.)
71. **A.** The membrane of the rough endoplasmic reticulum contains ribophorins, receptors that bind the large ribosome subunit. (See Chapter 3 II A 3.)
72. **E.** The lysosome is the organelle where the degradation of foreign material takes place in the cell. The term “heterophagy” refers to the ingestion and degradation of foreign material, in contrast to autophagy, where parts of the cell itself are digested and degraded. (See Chapter 3 III C 2.)
73. **C.** The inner membrane of the mitochondrion contains adenosine triphosphate synthase, a special enzyme consisting of a head portion and a transmembrane H^+ carrier; as H^+ passes through adenosine triphosphate synthase, the enzyme uses the energy of the proton flow to drive the production of adenosine triphosphate. (See Chapter 3 II A 6 d.)
74. **A.** Gastrin, a paracrine hormone secreted in the pylorus and duodenum, stimulates pepsinogen secretion by chief cells in the gastric glands. (See Chapter 16 III B 2.)
75. **C.** Urogastrone, produced by Brunner glands in the duodenum, inhibits gastric hydrochloric acid secretion and enhances division of epithelial cells. (See Chapter 16 III C 4.)

- 76. **E.** Lysozyme, manufactured by Paneth cells in the crypts of Lieberkühn, is an enzyme that has antibacterial activity. (See Chapter 16 III C 3 b (3) a)
- 77. **C.** Motilin, a paracrine hormone secreted by cells in the small intestine, increases gut motility by stimulating smooth muscle contraction. (See Table 16.2.)
- 78. **B.** Somatostatin, produced by enteroendocrine cells in the pylorus and duodenum, inhibits secretion by nearby enteroendocrine cells. (See Table 16.2.)
- 79. **A.** Lysine and hydroxylysine residues within and between tropocollagen molecules form cross-links with each other or with other lysines or hydroxylysines. These covalent links add great tensile strength to the newly formed fibril. (See Chapter 4 III A 1.)
- 80. **A.** Lysine cross-links elastin molecules, forming a network. Fibrillin is the glycoprotein that organizes elastin into fibers. (See Chapter 4 III B 1.)
- 81. **A.** Simple goiter is an enlargement of the thyroid gland resulting from inadequate dietary iodine (less than 10 $\mu\text{g}/\text{d}$). It is common where the food supply is low in iodine. (See Chapter 13 IV D Clinical Considerations.)
- 82. **D.** Addison disease is most commonly caused by an autoimmunity that destroys the adrenal cortex. As a result, inadequate amounts of glucocorticoids and mineralocorticoids are produced. Unless these are replaced by steroid therapy, the disease is fatal. (See Chapter 13 VI A Clinical Considerations.)
- 83. **B.** The globular head of the myosin molecule has adenosine triphosphatase (ATPase) activity, but interaction with actin is required for the non-covalently bound reaction products adenosine diphosphate (ADP) and P_i to be released. This ATPase activity is retained by the S1 fragment resulting from digestion of myosin with proteases. (See Chapter 8 II F 2.)
- 84. **C.** Myoglobin, a sarcoplasmic protein, like hemoglobin, can bind and store oxygen. The myoglobin content of red (slow) muscle fibers is higher than that of white (fast) muscle fibers. (See Chapter 8 II B 2.)
- 85. **A.** Troponin C is one of the three subunits of troponin that along with tropomyosin binds to actin (thin) filaments in skeletal muscle. Binding of Ca^{2+} by troponin C results in unmasking of the myosin-binding sites on thin filaments. (See Chapter 8 II F 2.)
- 86. **C.** Malignant melanoma, a relatively rare form of skin cancer, arises from melanocytes. It is aggressive and invasive. Surgery and chemotherapy usually are necessary for successful treatment of this cancer. (See Chapter 14 II B Clinical Considerations.)
- 87. **A.** Epidermolysis bullosa is a group of hereditary skin diseases characterized by the separation of the layers in skin with consequent blister formation. (See Chapter 14 II D Clinical Considerations.)
- 88. **B.** The nasopharynx is the site of the pharyngeal tonsil; when enlarged and infected, this tonsil is known as an adenoid. (See Chapter 15 II B.)
- 89. **A.** The trachea and extrapulmonary (primary) bronchi have walls supported by C-shaped hyaline cartilages (C-rings), whose open ends face posteriorly. (See Chapter 15 II D.)
- 90. **D.** The alveolar duct has alveoli with openings that are rimmed by sphincters of smooth muscle. Alveoli more distal than these have only elastic and reticular fibers in their walls. (See Chapter 15 III B.)
- 91. **C.** Terminal bronchioles are lined by a simple cuboidal epithelium containing ciliated cells and Clara cells. Clara cells can divide and regenerate both cell types. (See Chapter 15 II F 2.)
- 92. **C.** An ectopic tubal pregnancy occurs when the embryo implants in the wall of the oviduct (rather than in the uterus). Because the oviduct cannot support the developing embryo, the duct eventually bursts, causing hemorrhaging into the peritoneal cavity. (See Chapter 19 VI B Clinical Considerations)

- 93. D.** Breast cancer that originates from the epithelium lining the terminal ductules of the mammary gland is classified as lobular carcinoma. (See Chapter 19 X C Clinical Considerations)
- 94. B.** Abnormal cells associated with cervical cancer are revealed in a Papanicolaou smear, providing a simple method for the early detection of this cancer. (See Chapter 19 V E Clinical Considerations)
- 95. A.** Endometriosis is a condition in which uterine endometrial tissue is located in the pelvic peritoneal cavity. The misplaced endometrial tissue undergoes cyclic hormone-induced changes, including menstrual breakdown and bleeding. (See Chapter 19 IV A 1 c Clinical Considerations)
- 96. E.** Gastric intrinsic factor, which is produced by parietal cells in the gastric glands, is necessary for absorption of vitamin B₁₂ in the ileum. (See Chapter 16 III B 2.)
- 97. B.** Disaccharidases in the glycocalyx of the striated border hydrolyze disaccharides to monosaccharides. (See Chapter 16 IV A 2.)
- 98. A.** Digestion of proteins begins with the action of pepsin in the stomach, forming a mixture of polypeptides. Activation of pepsinogen to pepsin only occurs at a low pH. (See Chapter 16 IV B 1.)
- 99. D.** After free fatty acids and monoglycerides in micelles enter the surface absorptive cells of the small intestine, they are reesterified to form triglycerides. These are complexed with proteins, forming chylomicrons, which are released from the lateral cell membrane and enter lacteals in the lamina propria. (See Chapter 16 IV C 2.)
- 100. E.** Parietal cells are responsible for establishing the low pH of the stomach by manufacturing hydrochloric acid. Another function of parietal cells is the synthesis and release of gastric intrinsic factor, necessary for the absorption of vitamin B₁₂ in the ileum. (See Chapter 16 III B 2 a.)

Note: Page numbers followed by f denote figure; those followed by t denote table.

- A
- Acquired immunodeficiency syndrome (AIDS), 127, 183
 - Acromegaly, 105
 - Acrosomal reaction, 315
 - Actin filaments, 44
 - Active transport, 5
 - ATP-binding cassette transporters, 6
 - glucose transport, 6
 - Na⁺-K⁺ pump, 5–6
 - Adaptive immune system, 178
 - Addison disease, 208
 - Adenocarcinomas, 75
 - Adenoid, 230
 - Adenosine triphosphate (ATP) synthase, 34
 - Adipose cells, 80
 - multilocular adipose cells, 82
 - unilocular adipose cells, 81
 - Adipose tissue, 87
 - brown adipose tissue, 88
 - white adipose tissue, 87
 - Adipose tumors, 88
 - ADP-ribosylation factor (ARF), 39
 - Adrenal glands, 207
 - adrenal cortex, 207, 208f
 - zona fasciculata, 208, 209f, 210f
 - zona glomerulosa, 208
 - zona reticularis, 208
 - adrenal medulla, 209
 - catecholamine release, 209
 - chromaffin cells, 209
 - sympathetic ganglion cells, 209
 - blood supply to, 210
 - cortical blood supply, 210
 - medullary blood supply, 210
 - cells and hormones, 207t
 - Adrenoleukodystrophy, 42
 - Age pigment, 43
 - Age-related macular degeneration (AMD), 334–335
 - Alzheimer disease, 131
 - Amyloid β -derived diffusible ligands (ADDLs), 266
 - Amyotrophic lateral sclerosis (ALS), 117
 - Anabolic steroid use, 112
 - Anaphylactic shock, 84–85
 - Androgen-binding protein (ABP), 313, 317
 - Anencephaly, 127
 - Aneuploidy, 28
 - Aneurysm, 168
 - Angiotensin I, 172
 - Angiotensin II, 173
 - Angular cheilitis, 245
 - Annexins, 4
 - Annulate lamellae, 34
 - Antibody-dependent cell-mediated cytotoxicity (ADCC), 185
 - Anticodon, 20
 - Antidiuretic hormone (ADH), 173, 286, 287
 - Aorta, 164, 165f, 166f
 - Aortic bodies, 172
 - Apoptosis, 26
 - Appendicitis, 257
 - Aquaporins, 5
 - Areolar tissue, 86
 - Arginine vasotocin, 211
 - Arteriosclerosis, 167
 - Arthritis, 93
 - Asbestosis, 237
 - Asthma, 84, 232
 - Atherosclerosis, 45, 167
 - ATP-binding cassette transporters (ABC-transporters), 6
 - Atrial natriuretic peptide, 163
 - Autocrine hormones, 7
 - Autoimmune diseases, 7
 - Autophagic vacuoles, 42, 42f, 52
 - Autosomes, 19
- B
- Bacterial flora of oral cavity, action of, 245
 - Band 3 proteins, 9
 - Benign prostatic hypertrophy (BPH), 321
 - Bile, 268–270
 - Bile ducts, 269
 - Bladder cancer, 20, 289
 - Blood and hemopoiesis, 148
 - blood coagulation, 153
 - bone marrow, 154–155
 - erythrocytes (red blood cells)
 - general features of, 148–150
 - hematocrit, 150
 - hemoglobin (Hb), 150
 - transport of CO₂ and O₂ by, 150
 - hemopoietic growth factors, 158t, 159
 - leukocytes (white blood cells), 149f, 149t, 151
 - agranulocytes, 151–152, 152t
 - granulocytes, 151, 151t
 - plasma, 148
 - plasma proteins, 148
 - serum, 148
 - platelets (thrombocytes), 149f, 149t, 153, 153t
 - postnatal hemopoiesis
 - blood formation, initial steps in, 155–156
 - erythrocyte formation, 156
 - granulocyte formation, 156
 - lymphocyte formation, 159
 - monocyte formation, 156–157
 - platelet formation, 158–159
 - precursor cells, 155
 - progenitor cells, 155
 - stem cells, 155
 - prenatal hemopoiesis, 155
 - review test, 160–161
 - answers and explanations, 162
 - Blood-gas barrier, lung, 238–239
 - Blood vascular system, 163. *See also* Lymphatic vascular system
 - arteries, 164, 166f
 - arterioles, 167
 - elastic arteries, 164
 - metarterioles, 167
 - muscular arteries, 164, 167
 - sensory mechanisms in, 172
 - vasoconstriction, 167
 - vasodilation, 168
 - and veins, comparison of, 171, 172f
 - wall, layers of, 164, 165t
 - capillaries, 168, 169f
 - blood flow to capillary beds, 170–171, 170f
 - bypassing capillary bed, 171
 - capillary endothelial cells, 168

- Blood vascular system (*continued*)
 - continuous (somatic) capillaries, 168
 - fenestrated (visceral) capillaries, 168
 - metabolic functions of, 170
 - permeability of, 170
 - sinusoidal capillaries, 170
- heart, 163
 - atrioventricular (AV) valves, 163–164
 - cardiac layers, 163
 - fibrous skeleton of, 163
 - impulse-generating and impulse-conducting system, 164
 - pericardium, 163
 - semilunar valves, 164
- hormonal control of low blood pressure, 172–173
- review test, 174–175
 - answers and explanations, 176–177
- veins, 171
 - large veins, 171
 - small and medium-sized veins, 171
 - venules, 171
 - walls, layers of, 171, 171t
- B lymphocytes, 184
- Bone, 95
 - cells
 - osteoblasts, 96
 - osteoclasts, 96–98, 98f
 - osteocytes, 96
 - osteoprogenitor cells, 96
 - classification of, 98
 - compact (dense) bone, 98
 - primary bone, 98
 - secondary bone, 99
 - spongy (cancellous) bone, 98
 - formation
 - hormones role in, 105
 - vitamins role in, 104
 - fracture, repair of, 104
 - histogenesis of, 100
 - calcification of bones, 103
 - endochondral bone formation, 101–103
 - intramembranous bone formation, 100–101, 101f
 - zones of epiphyseal plates, 103
 - organization of lamellae in
 - haversian systems, 99
 - interstitial lamellae, 99
 - outer and inner circumferential lamellae, 100
 - remodeling, 103–104
 - review test, 106–107
 - answers and explanations, 108
 - structure
 - bone matrix, 95–96
 - endosteum, 96
 - periosteum, 96
- Bone morphogenic protein (BMP) family, 96
- Bone repair, 104
- Botox, 39, 221
- Botulism, 117
- Breast cancer, 307
- Brown fat cells, 35
- Brunner glands, 254
- Bullous pemphigoid, 72
- Burkitt lymphoma, 152
- C
 - Calcitonin, 105
 - Cancers, oral region, 245
 - Carbon monoxide poisoning, 239
 - Carcinoma of cervix, 303
 - Carcinomas, 75
 - Cardiac muscle cells, 117, 118t
 - features of, 117–118
 - intercalated disks, 118–119, 119f
 - structural components of, 118–120
 - Carotid body, 172
 - Carotid sinus, 172
 - Carrier proteins, 5
 - Cartilage, 92
 - elastic cartilage, 95
 - fibrocartilage, 95
 - hyaline cartilage, 92–95
 - review test, 106–107
 - answers and explanations, 108
 - types of, 92, 93t, 94f
 - Caspases, 26
 - Cataract, 331
 - Cell cycle, 23, 23f
 - interphase, 23
 - control factors, 24
 - G₁ phase, 24
 - G₂ phase, 24
 - S phase, 24
 - mitosis, 24, 24f
 - anaphase, 25
 - metaphase, 25
 - prometaphase, 25
 - prophase, 24–25
 - stages of, 25t
 - telophase, 25
 - Centriole, 9 + 0 configuration, 74f
 - Centrosome
 - function, 43–44
 - polymerization of tubulin, 43f
 - structure, 43
 - Chemiosmotic coupling mechanism, mitochondria, 35, 35f
 - Chloride shift, 150
 - Cholecystitis, 271
 - Cholera-induced diarrhea, 255
 - Cholera toxin, 9
 - Chondroblasts, 92
 - Chondrocytes, 92
 - Chondroitin sulfate, 56
 - Chronic glaucoma, 330
 - Chylomicrons, 87
 - Chyme, 249
 - Cigarette smoking, and lung cancer, 231
 - Circulatory System. *See* Blood vascular system; Lymphatic vascular system
 - Clara cells, 232
 - Cleavage, 304
 - Coagulation disorders, 154
 - Coated vesicles
 - caveolin-coated vesicles
 - function, 39
 - structure, 39
 - clathrin-coated vesicles, 38f
 - function, 39
 - structure, 38–39
 - coatomer-coated vesicles
 - function, 39, 40f
 - structure, 39
 - Codon, 19
 - Collagen, 59
 - fibers, 79
 - synthesis, 60, 61f
 - extracellular events in, 60, 61f, 62f, 63f
 - intracellular events in, 59–60
 - type IV collagen, synthesis of, 61–62
 - types, 60t
 - Colorectal carcinoma, 256
 - Colostrum, 307
 - Common variable immunodeficiency, 184
 - Concentric contraction, 116
 - Conductive hearing loss, 338
 - Congenital immunodeficiency disorders, 178
 - Congenital malformations, 127
 - Congenital thymic aplasia. *See* DiGeorge syndrome
 - Conjunctiva, 335–336
 - Conjunctivitis, 336
 - Connective tissue
 - classification of

- connective tissue proper, 86–88
- embryonic connective tissue, 86
- specialized connective tissue, 88
- extracellular matrix, 79
 - fibers, 79–80
 - ground substance, 79
- fixed cells of
 - adipose cells, 80–82
 - fibroblasts, 80
 - mast cells, 82–84
 - pericytes, 80
- function, 79
- origin of tissue cells, 81f
- review test, 89–90
 - answers and explanations, 91
- structure, 79
- transient cells of, 85
 - granulocytes, 85–86
 - lymphoid cells, 85
 - macrophages, 85
 - plasma cells, 85
- Cornea, 329
 - Bowman membrane, 329
 - corneal endothelium, 329
 - corneal epithelium, 329
 - corneal stroma, 329
 - descemet membrane, 329
- Cryptorchidism, 311
- Crypts of Lieberkühn, 253
- C-shaped hyaline cartilages, trachea, 230
- Cyclin-dependent kinases (CDKs), 24
- Cystinuria, 5
- Cytoplasm, 32
 - cytoskeleton, 44
 - actin filaments (microfilaments), 44
 - intermediate filaments, 44, 45t
 - microtubules, 44
 - inclusions, 43
 - centrosome, 43–44
 - glycogen, 43
 - lipid droplets, 43
 - lipofuscin, 43
 - interactions among organelles, 45
 - intracellular digestion, 51–52
 - protein synthesis, 46–51
 - uptake and release of material by cells, 45–46
 - organelles, 33f
 - annulate lamellae, 34
 - coated vesicles, 38–39, 38f
 - Golgi apparatus, 36–38, 36f, 37f
 - lysosomes, 39–42
 - mitochondria, 34–36
 - peroxisomes, 42
 - plasma membrane, 32
 - ribosomes, 32
 - rough endoplasmic reticulum (RER), 32–33, 33f, 34f
 - smooth endoplasmic reticulum (SER), 34
 - review test, 53–54
 - answers and explanations, 53–54
 - structural components, 32
- D
- Defective G_s proteins, 9
- Dense connective tissue, 86
- Deoxyribonucleic acid (DNA), 14
 - structure of, 19
- Desmin-related myopathy (DRM), 110
- Diabetes insipidus, 201, 287
- Diffuse axonal injury, 10
- Diffuse lymphoid tissue, 187
- Diffuse neuroendocrine system (DNES) cells, 196, 205, 219, 231, 250, 253
- DiGeorge syndrome, 191
- Digestive system, 244
 - alimentary canal, 248–249
 - esophagus, 249
 - histological features of, 248t
 - hormones secreted by cells of, 251t
 - immune system of, 254
 - large intestine, 254–257
 - small intestine, 251–254
 - stomach, 249–251
 - digestion and absorption
 - carbohydrates, 257
 - fats, 257–258
 - proteins, 257
 - water and electrolytes, 258
 - function of, 244
 - oral region
 - dental-supporting structures, 246
 - lips, 244
 - palate, 244–245
 - teeth, 245–246
 - tongue, 246–247
 - review test, 259–260
 - answers and explanations, 261
- Diploid zygotes, 26
- Down syndrome, 28
- Duchenne muscular dystrophy (DMD), 113
- Dystrophin, 113
- E
- Ectopic pregnancy, 304
- Edema, 86, 173
- Effector T cells, 181–182
- Ehlers-Danlos type IV syndrome, 61
- Elastic fibers, 62
- Elastic tissue, 86
- Elastin, 62
- Emphysema, 238
- Endocrine system, 196
 - adrenal glands (*see* Adrenal glands)
 - function of, 196
 - glands of, 196
 - hormones, 196
 - lipid-soluble hormones, 196
 - water-soluble hormones, 196
 - parathyroid glands, 206, 206f
 - chief cells, 206–207
 - oxyphil cells, 207
 - parathyroid hormone (PTH), 207
 - pineal gland, 211
 - neuroglial cells, 211
 - pinealocytes, 211
 - pituitary gland (*see* Pituitary gland)
 - review test, 212–213
 - answers and explanations, 214
 - thyroid gland, 201–202, 202f
 - follicular cells, 203, 204f
 - parafollicular cells, 205, 205f
 - thyroid follicles, 202–203, 203f
 - thyroid hormones, physiological effects of, 205–206
- Endocytic pathways used by cells, 47
- Endocytosis, 45
 - phagocytosis, 46
 - pinocytosis, 45
 - receptor-mediated endocytosis, 45
- Endometriosis, 302
- Enteric nervous system, 249
- Epidermolysis bullosa, 220
- Epithelia, 67
 - apical epithelial surfaces, 72–73
 - cilia, 72–73, 73f
 - microvilli, 72
 - stereocilia, 72
 - basal epithelial surfaces, 71–72
 - basal lamina, 71, 71f
 - basal plasma membrane infoldings, 72
 - hemidesmosomes, 72
 - classification, 67, 68f, 68t

- Epithelia (*continued*)
 function, 67
 glands, 73
 classification, 75
 structure, 73
 lateral epithelial surfaces, 69–71
 gap junction, 71
 junctional complex, 69, 70f, 71
 lateral interdigitations, 71
 pseudostratified epithelia, 67, 69f
 review test, 76–77
 answers and explanations, 78
 structure, 67
 Epithelial cell tumors, 75
 Epitopes, 185, 186
 Epstein–Barr virus (EBV), 152
 Erythrocyte precursor cells, 156, 156t
 Estrogen, 299
 Examination, comprehensive, 346–355
 answers and explanations, 356–363
 Exocrine glands, 75
 Exocytosis, 46
 Exons, 19
 Extracellular matrix
 fibers
 collagen, 59–62
 elastic fibers, 62
 functions, 56
 ground substance
 fibronectin receptors, 58–59, 59f
 glycoproteins, 57–58
 glycosaminoglycans (GAGs), 56, 57t
 proteoglycans, 57
 review test, 64–65
 answers and explanations, 66
 structure, 56, 57f
 Eye floaters, 332
 Eyelids, 336
- F
- Facilitated diffusion of ions, 6
 gated ion channels, 6
 ionophores, 6
 K⁺ leak channels, 6
 Factor VIII deficiency (hemophilia A), 154
 Familial hypercholesterolemia, 45
 Female reproductive system, 294
 cervix, 303
 fertilization and implantation, 303–304
 mammary glands, 305
 active, 306–307
 nipple, 307
 resting, 306
 secretions of, 307
 ovaries (*see* Ovaries)
 oviducts (fallopian tubes), 299
 mucosa, 300, 300f
 muscularis, 300, 300f
 serosa, 300
 placenta, 304
 review test, 308–309
 answers and explanations, 310
 uterus (*see* Uterus)
 vagina, 305
 vulva, 305
 Fibers, connective tissue, 79
 collagen fibers, 79
 elastic fibers, 80
 reticular fibers, 79–80
 Fibrillin, 62, 63
 Fibroblasts, 80
 Fibronectin receptors, 58–59, 59f
 First-degree burns, 67
 Follicle-stimulating hormone (FSH), 294, 298
- G
- Gallstones, 271
 Gap junctions, 71
 Gated ion channels, 6
 ligand-gated channels, 6
 mechanically gated channels, 6
 voltage-gated channels, 6
 Gene, 19
 Genome, 19
 Glands of digestive system, 262
 gallbladder, 270–271
 liver, 266
 blood and bile flow, 268–269, 269f
 function of, 266
 hepatic functions, 270
 hepatocytes, 269
 liver lobules, 266, 267f, 268
 pancreas, 263
 digestive enzymes by, 264
 exocrine pancreas, 264
 exocrine pancreatic secretions, 264
 islet cells, 264
 islet hormones, 264
 islets of Langerhans, 264, 265f, 265t
 pancreatic acinar cells, 264
 pancreatic ducts, 264
 review test, 272–273
 answers and explanations, 274
 salivary glands, 262
 ducts, 263
 function of, 262
 saliva, 263
 salivary gland acini, 262–263
 structure of, 262–263
 Glaucoma, 330
 Glucosamine, 56
 Gluten enteropathy, 255
 Glycocalyx (cell coat), 1
 composition, 4
 function, 4
 Glycogen, 43
 Glycogen storage diseases, 52
 Glycolipids, plasma membrane, 1
 Glycoproteins, 57
 chondronectin, 58
 entactin, 58
 fibronectin, 58
 laminin, 58
 osteonectin, 58
 tenascin, 58
 Goblet cells, 253
 Goiter, 206
 Golgi apparatus, 36f, 37f
 functions, 38
 regions, 36
 structure, 36
 G protein–linked receptors, 8–9
 heterotrimeric G proteins, 8, 8t, 9f
 monomeric G proteins, 8
 Granulocytes, 85
 basophils, 86
 eosinophils, 85
 neutrophils, 85
 Graves disease, 7, 203
 Gynecomastia, 306
- H
- Hay fever, 84
 Hemorrhoids, 256
 Hepatitis, 270
 Hepatocytes, 269
 Hereditary spherocytosis, 10
 Herpetic stomatitis, 245
 Heterophagy, 41f, 51
 Hirschsprung disease, 127
 Hodgkin disease, 184

- Human chorionic gonadotropin (hCG), 299
 Human chorionic somatomammotropin (hCS), 299
 Human Genome Study, 19
 Huntington chorea, 133
 Hurler syndrome, 52
 Hyaline cartilage, 92, 93t, 94f, 95f
 degeneration of, 93
 effects of hormones and vitamins on, 93t
 histogenesis of, 93
 appositional growth, 93
 interstitial growth, 93
 structure of
 chondroblasts, 92
 chondrocytes, 92
 matrix, 92
 perichondrium, 92
 Hyaline membrane disease, 236
 Hyperhidrosis, 221
 Hyperparathyroidism, 207
 Hyperthermia, 317
- I**
 Immotile cilia syndrome, 73
 Immunogens, 185
 endogenous immunogens, 185–186
 exogenous immunogens, 185
 Immunoglobulins, 186
 classes, 186
 IgA, 186
 IgD and IgE, 186
 IgG, 186–187
 IgM, 187
 structure, 186
 Infant respiratory distress syndrome (IRDS), 236
 Infectious mononucleosis, 152
 Innate immune system, 178
 Inner leaflet, plasma membrane, 1
 Insulin, 87
 Insulinomas, 266
 Integral proteins
 freeze-fracturing and, 4f
 plasma membrane, 1, 3
 Interchromatin granules, 17
 Intermediate filaments, 44
 classes of, 45t
 Internal ear, 337f, 338
 auditory function of, 341
 bony labyrinth, 338
 membranous labyrinth, 338
 cochlear duct, 339–341
 endolymphatic duct, 339
 endolymphatic sac, 339
 saccul and utricle, 338–339
 semicircular ducts, 339
 vestibular function of, 341–342
 Intracellular digestion
 lysosomal digestion, 41f, 51
 autophagy, 52
 crinophagy, 52
 heterophagy, 51
 nonlysosomal digestion, 51
 Intracellular second messenger system, 4
 Introns, 19
 Ion channel proteins, 5
 Ionophores, 6
 Ischemic heart disease, 167
 Isometric contraction, 116
- J**
 Jaundice, 270
 Joints
 diarthroses (synovial joints), 105
 synarthroses, 105
 Junctional complex, epithelia, 69, 70f
 desmosome, 69–71
 intermediate junction, 69
 tight junction, 69
- K**
 Kaposi sarcoma, 183
 Karyotype, 19
 Keloids, 220
 Klinefelter syndrome, 28
- L**
 Lacrimal apparatus, 336–337
 Lactating mammary glands, 306–307
 Large intestine, 254
 anal canal, 255–256
 appendix, 256–257
 cecum and colon, 255
 function of, 254
 rectum, 255
 Larynx, 230
 Lens, eye, 331, 331f
 Leptin, 87
 and obesity, 88
 Leukemias, 152
 Ligand-gated ions channels, 6
 Lipid bilayer, plasma membrane, 2f
 fluidity of, 2–3
 molecular structure
 cholesterol, 2
 glycolipids, 1
 phospholipids, 1
 Lipid rafts, 2
 Lipid-to-protein ratio, in plasma membranes, 4
 Lipofuscin, 43
 Lipomas, 88
 Lipoprotein lipase, 87
 Liposarcomas, 88
 Lou Gehrig disease. *See* Amyotrophic lateral sclerosis (ALS)
 Lung cancer, 231
 Luteinizing hormone (LH), 298, 312
 Luteinizing hormone–releasing hormone (LHRH), 298, 316
 Lymphatic vascular system, 173
 large lymphatic vessels, 173
 lymphatic capillaries, 173
 Lymph nodes, 188, 188f
 function, 188
 structure, 188–189
 Lymphocytes, 151, 152, 152t
 Lymphoid cells, 85
 B lymphocytes (B cells), 85
 natural killer cells (NK cells), 85
 T lymphocytes (T cells), 85
 Lymphoid (immune) system, 178
 adaptive immune system, 178
 antigen presentation and role of MHC molecules
 HLA restriction, 186
 immunogens, 185–186
 MHC, 185
 B lymphocytes, 184
 cells of, 179, 180f, 181f
 diffuse lymphoid tissue, 187
 immunoglobulins, 186–187
 innate immune system, 178
 lymphoid organs
 lymph node, 188–189
 spleen, 191–192
 thymus, 189–190
 tonsils, 192
 macrophages, 185
 NK cells, 184–185
 review test, 193–194
 answers and explanations, 195
 T lymphocytes, 179
 maturation of, 179–180
 types and subtypes of, 180–183

- Lymphoid nodules, 187
 - primary nodules, 187
 - secondary nodules, 187
- Lysosomal storage diseases, 52
- Lysosomes
 - formation, 40
 - early endosomes, 40–41
 - late endosomes, 41
 - structure, 39–40
 - types, 41
 - autophagolysosomes, 42
 - multivesicular bodies, 41
 - phagolysosomes, 42
 - residual bodies, 42
- M
- Macrophages, 46, 85
- Major histocompatibility complex (MHC), 179, 185
- Malabsorption disorders, 255
- Male reproductive system, 311
 - accessory genital glands
 - bulbourethral glands, 321
 - prostate gland, 320–321, 320f
 - seminal vesicles, 320
 - function of, 311
 - genital ducts
 - ductuli efferentes, 318
 - ductus deferens, 319
 - ductus epididymis, 318–319
 - ejaculatory duct, 319
 - extratesticular ducts, 318–319
 - histology and functions of, 318t
 - intratesticular ducts, 318
 - penis
 - connective tissue and skin, 322
 - corpora cavernosa, 322
 - corpus spongiosum, 322
 - review test, 323–324
 - answers and explanations, 325
 - testes, 311, 312f
 - interstitial cells of Leydig, 312
 - lobuli testes, 312
 - regulation of spermatogenesis, 316–317
 - seminiferous epithelium, 314f
 - seminiferous tubules, 312
 - Sertoli cells, 312–313
 - spermatogenesis, 313–314
 - spermatogenic cells, 314–315
 - spermatozoon, 315–316
 - spermiogenesis, 315
 - testicular tunicae, 311
- Marfan syndrome, 63
- Mast cells, 82
 - activation and degranulation of, 84f
 - mediators released by, 83t
- Matrix, hyaline cartilage, 92
- Meiosis, 26, 27f
 - equatorial division (meiosis II), 28
 - reductional division (meiosis I), 26
 - anaphase I, 27
 - metaphase I, 27
 - prophase I, 27
 - telophase I, 28
- Melatonin, 211
- Membrane proteins, plasma membrane
 - functional characteristics of, 3
 - integral proteins, 3
 - peripheral proteins, 3
- Membrane receptors
 - domains of, 7
 - functions of, 7
 - types of
 - catalytic receptors, 7–8
 - channel-linked receptors, 7
 - G protein-linked receptors, 8
- Membrane recycling, 46
- Memory T cells, 180
- Ménière disease, 342
- Meningitis, 136–137
- Menopause, 294
- Mesenchymal tissue, 86
- Messenger RNA (mRNA), 14, 20
- Metaplasia, 75
- Microbodies. *See* Peroxisomes
- MicroRNAs (miRNAs), 23
- Microtubules
 - function, 44
 - structure, 44
- Milk, mammary glands, 307
- Mitochondria, 33f, 34f
 - ATP synthesis, 35, 35f
 - condensed, 35–36
 - enzymes and genetic apparatus
 - elementary particles, 34–35
 - genetic apparatus, 35
 - Krebs cycle, enzymes of, 34
 - origin and proliferation, 35
 - structure, 34
- Mitosis. *See* Cell cycle
- Mixed nerves, 137
- Motor nerves, 137
- Mucosa
 - alimentary canal, 248
 - appendix, 256–257
 - gallbladder, 270, 271f
 - oral cavity, 244
 - respiratory system, 231
 - small intestine, 253–254
- Mucosa-associated lymphoid tissue (MALT). *See* Diffuse lymphoid tissue
- Mucous tissue (Wharton jelly), 86
- Multidrug-resistant proteins (MDR proteins), 6
- Multipass proteins. *See* Transmembrane proteins
- Multiple sclerosis (MS), 135–136
- Muscle, 109
 - cardiac muscle, 117–120
 - contractile nonmuscle cells, 122
 - review test, 123–124
 - answers and explanations, 125
 - skeletal muscle
 - contraction of, 114–116
 - innervation of, 116–117
 - structure of, 109–114
 - smooth muscle, 120–122
- Myasthenia gravis, 117
- Myocardial infarct, 120
- Myoepithelial cells, 122
- Myofibroblasts, 122
- Myofilaments, molecular organization of
 - thick filaments
 - C protein, 114
 - myomesin, 114
 - myosin II, 113–114
 - titin, 114
 - thin filaments, 113
 - F-actin, 113
 - nebulin, 113
 - tropomodulin, 113
 - tropomyosin, 113
 - troponin, 113
- Myostatin, 112
- N
- Naïve T cells, 180
- Nephrons, 276
 - cortical nephrons, 276
 - distal convoluted tubule, 283–284
 - JG apparatus, 282–283
 - juxtamedullary nephrons, 276
 - loop of Henle, 281f, 282
 - proximal convoluted tubule, 280–282

- renal corpuscle, 276, 278f
 - Bowman capsule, 276–277
 - podocytes, 277, 279
 - renal filtration barrier, 279f, 280
 - renal glomerulus, 279
- Nephrotoxic acute tubular necrosis, 284
- Nerve deafness, 341
- Nervous system, 126
 - autonomic nervous system (ANS), 139
 - autonomic nerve chains, 139
 - parasympathetic system, 140
 - sympathetic system, 139–140
 - cells of
 - neuroglial cells, 131–132
 - neurons, 127–130
 - central nervous system (CNS), 126, 140–141
 - cerebrospinal fluid (CSF), 141
 - meninges, 141
 - white matter and gray matter, 140–141
 - degeneration and regeneration of nerve tissue
 - neuronal death, 141, 143
 - peripheral nerve regeneration, 142f
 - transection of peripheral axons, 143
 - ganglia, 137
 - autonomic ganglia, 137
 - craniospinal ganglia, 138
 - histogenesis of, 126, 127f
 - histophysiology of
 - action potential, 138–139
 - axonal transport of materials, 139
 - resting membrane potential, 138
 - trophic function of nervous tissue, 139
 - nerve fibers, 134
 - internodes, 135
 - myelin sheath, 134, 135f
 - nodes of Ranvier, 134–135
 - nerves, 136, 136f, 137f
 - connective tissue investments, 136
 - functional classification of, 137
 - peripheral nervous system (PNS), 126
 - review test, 144–145
 - answers and explanations, 146–147
 - somatic nervous system, 139
 - synapses, 132–134
- Neural crest cells, 126
- Neural tube, 126
- Neuroglial cells, 131
 - general characteristics of, 131
 - types of, 131f
 - astrocytes, 131–132
 - ependymal cells, 132
 - microglial cells, 132
 - oligodendrocytes, 132
 - Schwann cells, 132
- Neuroglial tumors, 127
- Neurons, 127
 - functional classification of
 - interneurons, 128
 - motor neurons, 128
 - sensory neurons, 128
 - morphologic classification of, 128f
 - bipolar neurons, 128
 - multipolar neurons, 128
 - pseudounipolar neurons, 128
 - unipolar neurons, 127
 - structure of, 129f
 - axons, 130
 - dendrites, 130
 - neuronal cell body, 129–130
- Neurotransmitters, 133, 134, 134t
- Neutrophil precursor cells, 157t
- Nitric oxide, 150, 168
- NK cells, 184–185
- Nondisjunction of chromosomes, 28
- Nonerythroid cells, cytoskeleton of, 9, 10f
- Non-Hodgkin lymphoma, 183
- Nuclear basket, 16
- Nuclear localization segments (NLS), 16
- Nuclear pore complex (NPC)
 - function of, 16
 - structure of, 16
 - cytoplasmic ring, 16
 - luminal ring, 16
 - nucleoplasmic ring, 16
 - transport mechanisms, 16
- Nucleocytoplasmic shuttling (NS) signals, 16
- Nucleolar organizer regions (NORs), 16
- Nucleoplasmic reticulum, 17
- Nucleoporins, 16
- Nucleotides, 19
- Nucleus, 14, 15f
 - chromatin, 17–18
 - euchromatin, 18
 - heterochromatin, 18
 - chromosomes, 18f
 - condensed chromatin, 19
 - extended chromatin, 19
 - G-banding, 19
 - genome, 19
 - karyotype, 19
 - structure of, 18–19
 - DNA, 19
 - function of, 14
 - nuclear envelope
 - inner nuclear membrane, 14
 - nuclear pore complex (NPC), 15f, 16
 - nuclear pores, 16
 - outer nuclear membrane, 14
 - perinuclear cisterna, 14, 16
 - nucleolus, 16–17
 - nucleoplasm, 17
 - nuclear matrix, 17
 - nuclear particles, 17
 - review test, 29–30
 - answers and explanations, 31
 - RNA, 20–22
 - structure of, 14
- O
- Obesity, 88
- Olfactory cells, 230
- Oncogenes, 20
- Optic nerve, 328
- Osteoarthritis, 93
- Osteomalacia, 104
- Osteopetrosis, 98
- Osteoporosis, 105
- Outer leaflet, plasma membrane, 1
- Ovarian carcinoid, 304
- Ovaries, 294, 295f
 - germinal epithelium, 294
 - hormonal regulation, 298, 299f
 - dominant follicle, ovulation of, 299
 - fate of corpus luteum, 298–299
 - follicle maturation and ovulation, control of, 298
 - ovarian cortex, 294, 296f
 - atretic follicles, 298
 - corpus albicans, 298
 - corpus hemorrhagicus, 297
 - corpus luteum, 297–298
 - graafian follicle, 297
 - growing follicles, 294, 296, 297
 - ovarian follicles, 294, 296t
 - primordial follicles, 294, 296f
 - ovarian medulla, 298
- P
- Pancreatic cancer, 266
- Paneth cells, 253
- Papanicolaou (Pap) smear, 303
- Paracrine glands, 75

- Paracrine hormones, 7
- Parathyroid hormone, 105
- Parkinson disease, 133
- Passive transport, 5, 5f
 - facilitated diffusion, 5
 - simple diffusion, 5
- Peptidyl transferase, 32
- Perichondrium, 92
- Perichromatin granules, 17
- Pericytes, 80
- Peripheral proteins, plasma membrane, 1, 3–4
- Pernicious anemia, 151
- Peroxisomal diseases, 42
- Peroxisomes
 - function, 42
 - structure, 42
- Pertussis toxin, 9
- Peyer patches, 253
- Phenobarbital, 34
- Pheochromocytoma, 209
- Phospholipids, plasma membrane, 1
- Pituitary adenomas, 200
- Pituitary gland, 196, 197f
 - adenohypophysis, 198, 198f
 - pars distalis, 198–200
 - pars intermedia, 200
 - pars tuberalis, 200
 - neurohypophysis, 201
 - hypothalamohypophyseal tract, 201
 - pars nervosa, 201
 - pituitocytes, 201
 - pars distalis, regulation of, 201
 - pituitary hormones, physiological effects of, 200
 - vascularization of, 201
- Pituitary growth hormone (somatotropin), 105
- Plasma cells, 85
- Plasma membrane, 1, 32
 - cell-to-cell communication
 - membrane receptors, 7–9
 - signaling molecules, 7
 - fluid mosaic model of, 1–4
 - glycocalyx (cell coat), 4
 - lipid bilayer, 1–3
 - membrane proteins, 3–4
 - function of, 1
 - plasmalemma–cytoskeleton association, 9
 - nonerythroid cells, 9
 - red blood cells, 9
 - review test, 11–12
 - answers and explanations, 13
 - structure of, 1
 - transport processes, 4–6
 - active transport, 5–6
 - facilitated diffusion of ions, 6
 - passive transport, 5
- Polysome, 32
- Precursor mRNA (pre-mRNA), 17
- Presbyopia, 331
- Progesterone, 298
- Prolactin, 304
- Prostate gland, adenocarcinoma of, 321
- Protein synthesis, 46, 48f
 - cytosolic proteins, synthesis of, 51
 - membrane-packaged proteins, synthesis of, 46
 - posttranslational modification in RER, 49
 - protein processing in Golgi complex, 50f, 51
 - protein transport from RER to cis Golgi, 49–51
 - sorting of proteins in TGN, 50f, 51
 - translation of mRNAs, 46
 - transport of peptide into RER cisterna, 46, 49, 49f
 - transmembrane proteins, synthesis of, 51
- Proteoglycans, 4
- Proto-oncogenes, 20
- Psoriasis, 218
- Pupil, 330
- Purkinje fibers, 120, 164
- Pus, 85
- R
 - Receptor-mediated endocytosis, of ligand, 37f, 45
 - Red blood cell, cytoskeleton of, 9, 10f
 - Red marrow, 154–155
 - Relaxin, 299
 - Respiratory system, 228
 - bronchial arteries and veins, 239
 - components of, 229t
 - conducting portion of, 228
 - intrapulmonary bronchi, 231, 232f
 - larynx, 230
 - nasal cavity, 228, 230
 - nasopharynx, 230
 - primary bronchioles, 232, 233f
 - terminal bronchioles, 232
 - trachea and extrapulmonary bronchi, 230–231
 - lung lobules, 239
 - pulmonary artery, 239
 - pulmonary nerve supply, 240
 - pulmonary veins, 239
 - respiratory portion of, 233, 234f
 - alveolar ducts, 233, 235f
 - alveolar macrophages, 237
 - alveolar sacs, 233, 235f
 - alveoli, 233, 236
 - blood-gas barrier in lung, 238
 - interalveolar septum, 238–239
 - respiratory bronchioles, 233, 235f
 - type I pneumocytes, 236
 - type II pneumocytes, 236, 237f
 - review test, 241–242
 - answers and explanations, 243
- Reticular tissue, 86–87, 87f
- Retina, 332–333, 332f
 - detachment of, 335
 - external limiting membrane, 335
 - ganglion cell layer, 335
 - inner limiting membrane, 335
 - inner nuclear layer, 335
 - inner plexiform layer, 335
 - optic nerve fiber layer, 335
 - outer nuclear layer, 335
 - outer plexiform layer, 335
 - photoreceptor layer, 334
 - cones, 333f, 334
 - rods, 333f, 334
 - retinal pigment epithelium, 333
- Rheumatic heart valve disease, 164
- Rheumatoid arthritis, 93
- Ribonucleic acid (RNA), 20
 - mRNA, 20, 21f
 - rRNA, 21, 22f
 - tRNA, 20
- Ribophorins, 33
- Ribosomal ribonucleic acid (rRNA), 14, 21, 22f
- Ribosomes, 14
 - composition, 33t
 - function, 32
 - polyribosome, 32
 - structure, 32
- Rickets, 104
- Rigor mortis, 115
- Rough endoplasmic reticulum (RER), 33f, 34f
 - function, 33
 - structure, 32–33
- S
 - Saliva, 263
 - Salivary calculus, 263
 - Sarcoplasmic reticulum (SR), 34, 110
 - Scurvy, 60
 - Seminiferous tubules, 312, 313f
 - Sertoli cells, 312–313
 - function of, 313
 - spermatogenic cells, 312
 - Sense receptors, special, 326
 - ear, 337, 337f

- external ear, 337–338
- internal ear, 338–342
- middle ear, 338
- eye, 328–329
 - accessory structures of, 335–337
 - anatomy of eyeball, 328f
 - external anatomy of, 336f
 - iris, 330
 - refractive media of, 330–332
 - retina, 332–335
 - tunica fibrosa, 329
 - tunica vasculosa, 329–330
- function of, 326
- review test, 343–344
 - answers and explanations, 345
- specialized diffuse receptors, 326, 327f
- proprioceptive receptors, 328
- temperature and pain receptors, 327
- touch and pressure receptors, 326–327
- Sensory nerves, 137
- Serotonin, 211
- Sex chromosomes, 19
- Sickle cell anemia, 150–151
- Signal hypothesis, 46, 49, 49f
- Signaling molecules
 - example of, 7
 - function of, 7
 - hydrophilic, 7
 - lipid-soluble, 7
- Sinoatrial (SA) node, 164
- Sjögren syndrome, 263
- Skeletal muscle, 111f
 - contraction of, 114, 115f
 - Huxley's sliding-filament model, 114, 115f
 - initiation and regulation of, 114
 - muscle cells of motor unit, 116
 - and relaxation, 115
 - innervation of, 116
 - Golgi tendon organ, 117
 - muscle spindles, 117
 - myoneural junctions, 116–117
 - structure of
 - connective tissue investments, 109
 - cross-striations, 112–113
 - myofilaments, 113–114
 - red and white muscle fibers, characteristics of, 110t
 - satellite cells, 110
 - skeletal muscle cells, 109–110, 111f, 112f
 - types of skeletal muscle cells, 109
- Skin, 215, 222f
 - arrector pili muscle, 223, 223f
 - cancers, 217
 - dermis, 220
 - dermal papillary layer, 220
 - dermal reticular layer, 220
 - epidermis, 215
 - Langerhans cells, 219
 - layers of, 215, 216f, 216t, 217
 - long melanosome-containing processes, 218–219
 - melanocytes, 218
 - Merkel cells, 219
 - nonkeratinocytes in, 218–219
 - stratum basale, 217
 - stratum corneum, 217, 218f
 - stratum granulosum, 217
 - stratum lucidum, 217
 - stratum spinosum, 217
 - functions of, 215
 - glands in
 - apocrine sweat glands, 221
 - eccrine sweat glands, 220–221, 221f
 - sebaceous glands, 222
 - hair follicle, 222–223, 223f
 - histological features of, 216t
 - nails, 223–224
 - review test, 225–226
 - answers and explanations, 227
 - thick and thin skin, distinction between, 219
 - UV radiation and, 217
- Small cell (oat cell) carcinoma, 231
- Small intestine
 - external layer of, 254
 - function of, 251
 - luminal surface of, 251
 - intestinal villi, 251, 252f, 253
 - microvilli, 253
 - plicae circulares, 251
 - mucosa of
 - epithelium of, 253
 - lamina propria, 253–254
 - muscularis mucosae, 254
 - muscularis externa of, 254
 - regions of, 251
 - submucosa of, 254
- Small nuclear RNPs (snRNPs), 17
- Smooth endoplasmic reticulum (SER)
 - function, 34
 - structure, 34
- Smooth muscle, 118t
 - cells, structure of
 - cytoplasmic densities, 121
 - cytoplasmic organelles, 120–121
 - filaments, 121
 - gap junctions, 121
 - nucleus, 120
 - contraction of, 121–122
 - innervation of, 122
- SNARES, 39
 - v-SNARES and t-SNARES interaction, 39
- Spectrin, 4, 9, 10
- Spermatogenesis, 313–314
 - meiosis, 313
 - regulation of, 316–317, 317f
 - spermatocytogenesis, 313
 - spermiogenesis, 314
- Spermatogenic cells, 314
 - spermatids, 315
 - spermatocytes, 315
 - spermatogonia, 314
- Spermatozoon, 316f
 - head of, 315
 - tail of, 315–316
- Sperm count, normal, 319
- Spina bifida, 127
- Spleen
 - function of, 191
 - marginal zone, 191, 191f, 192
 - red pulp of, 192
 - smooth capsule of human spleen, 191f
 - vascularization of, 191–192
 - white pulp of, 192
- Spontaneous pneumothorax, 236
- Squamous cell carcinoma, 231
- SRY gene, 303
- Stomach, 249
 - gastric glands, 250
 - cardiac and pyloric glands, 251
 - fundic glands, cells of, 250–251
 - gastric juice, 251
 - gastric pits, 249, 249f
 - gastric mucosa, 249–250
 - gastric muscularis externa, 250
 - gastric submucosa, 250
 - serosa, 250
 - gastric secretion, regulation of, 251
- Struma ovarii, 304
- Synapses, 132
 - classification on basis of
 - method of signal transmission, 133
 - site of synaptic contact, 132
 - neurotransmitters, 134, 134t
 - synaptic morphology, 133–134

- Synapsin I, 4
 Synaptic ribbons, 211
- T
- Taste sensation, 247
 Tay-Sachs disease, 52
 T-cell receptors (TCRs), 179
 Teeth, 245
 cementum, 246
 crown formation, 246
 dental pulp, 246
 dental-supporting structures, 246
 dentin, 246
 enamel, 245
 root formation, 246
 Teratomas, 304
 Testicular cancer, 316
 Testosterone, 312, 317
 Tetany, 207
 Tetralogy of Fallot, 163
 Thymus, 189, 189f
 thymic cortex, 189
 blood-thymus barrier, 190
 epithelial reticular cells, 190
 thymocytes, 190
 thymic medulla, 190
 Toll-like receptors (TLRs), 178, 179t
 Tongue, 246
 lingual papillae, 246
 lingual tonsil, 247
 muscular core of, 247
 taste buds, 247
 Tonsils, 192
 lingual tonsil, 192, 247
 palatine tonsils, 192
 pharyngeal tonsil, 192, 230
 Transfer RNA (tRNA), 14, 20
 Transformed cells, 26
 Transmembrane proteins, 3
 Tumor diagnosis, 44
 Tumor necrosis factor (TNF), 26
 Turner syndrome, 28
 Type I diabetes mellitus (IDDM), 266
 Type II diabetes mellitus (NIDDM), 266
- U
- Urethra, 290
 female urethra, 290
 male urethra, 290
 Urinary system, 275
 excretory passages, 287–288, 289t
 ureter, 288
 urethra, 290
 urinary bladder, 288, 290f
 function of, 275
 kidneys, 275, 276f
 renal cortex, 275
 renal hilum, 275
 renal interstitium, 276
 renal lobe and lobule, 276
 renal medulla, 275
 renal pelvis, 275
 renal blood circulation, 284, 285f
 arterial supply to kidney, 285–286
 venous drainage of kidney, 286
 review test, 291–292
 answers and explanations, 293
 urine concentration, regulation of, 286
 collecting tubules, role of, 287
 countercurrent exchange system, 287, 288f
 countercurrent multiplier system, 286–287, 286f
 effect of urea, 287
 uriniferous tubules, 277t
 collecting tubules, 284
 nephrons (*see* Nephrons)
- Uterus, 300
 endometrium, 301, 301f
 layers of, 301
 vascular supply of, 301
 external covering, 302
 menstrual cycle
 menstrual phase, 302
 proliferative (follicular) phase, 302
 secretory (luteal) phase, 302
 myometrium, 302
 uterine wall, 301
- V
- Varicose veins, 171
 Vasectomy, 321
 Venoms, 7
 Very-low-density lipoproteins (VLDLs), 87
 Vesicular-tubular clusters (VTC), 36
 Vinca alkaloids, 26
 Viral hepatitis A, 270
 Viral hepatitis B, 270
 Viral hepatitis C, 270
 Vitamin B₁₂, malabsorption of, 255
 Vitamin K, role in clotting process, 151
 Vocal cords, 230
 von Willebrand disease, 154
- W
- Warts, 224
 Wound healing, 58
- X
- Xenobiotics, 6
 X-linked agammaglobulinemia, 178
- Y
- Yellow marrow, 154
- Z
- Zellweger syndrome, 42
 Zygote, 303